

Treating MS after surviving PML: Discrete strategies for rescue, remission, and recovery patient 2

From the National Multiple Sclerosis Society Case Conference Proceedings

Roberto Alejandro Cruz, MD, Nick Hogan, MD, PhD, Jayne Sconzert, PT, LLC, Megan Sconzert, BSN, RN, Eugene O. Major, PhD, Robert P. Lisak, MD,* Esther Melamed, MD, PhD, Thomas C. Varkey, BS, MBA,* Ethan Meltzer, MD, Andrew Goodman, MD, Oleg Komogortsev, PhD, Matthew S. Parsons, PhD, Kathleen Costello, MS, ANP-BC,*§ Jennifer S. Graves, MD, PhD,† Scott Newsome, MD,‡ Scott S. Zamvil, MD, PhD,*† Elliot M. Frohman, MD, PhD,*† and Teresa C. Frohman, MPAS, MSCS, PA-C*†§

Correspondence

Dr. Frohman
Elliot.frohman@austin.utexas.edu

Neurol Neuroimmunol Neuroinflamm 2021;8:e930. doi:10.1212/NXI.0000000000000930

Case presentation

The patient is a right-handed White woman with relapsing-remitting MS diagnosed subsequent to left acute optic neuritis (AON). She described a previous transient episode of severe, electrical, and paroxysmal facial pain consistent with trigeminal neuralgia. Initial MRI demonstrated supratentorial hyperintensities consistent with plaques of inflammatory demyelination. CSF analysis demonstrated oligoclonal bands that were not present in blood samples.

The patient's medical history was significant for multiple evanescent white dot syndrome (MEWDS) in her left eye and a left hemianopic defect at baseline. MEWDS, typically affects young women, is commonly unilateral and secondary to viral illness. Transient white dots are observed at the level of the retinal pigmented epithelium and result in painless, sudden monocular visual field loss localized to the central field.

The patient was adherent with azathioprine as an MS disease-modifying therapy (DMT), and she remained neurologically stable for 8 years from her initial episode of AON until she developed a second episode of painful left AON. Believed to represent breakthrough activity in the patient's MS, she was transitioned to a combination therapy regimen comprising weekly IM interferon β -1a and mycophenolate mofetil (figure 1).

She remained stable for an additional 12 years until she developed a third episode of painful left AON. Further investigations, including cell-based assay assessments for both aquaporin 4 and antimyelin oligodendrocyte glycoprotein antibodies, were unrevealing. The patient's DMT regimen at this point was changed to fingolimod, with a clinical course complicated by herpes

RELATED ARTICLE

Treating MS after surviving PML: Discrete strategies for rescue, remission, and recovery patient 1

Page e929

*National Multiple Sclerosis Society Case Conference Proceedings Faculty.

†Editor-in-Chief: Scott S. Zamvil, MD, PhD, Elliot M. Frohman, MD, PhD, and Teresa C. Frohman, MPAS, MSCS, PA-C.

‡Assistant Editor: Jennifer S. Graves, MD, PhD and Scott Newsome, DO.

§Managing Editors: Teresa C. Frohman, MPAS, MSCS, PA-C and Kathleen Costello, MS, ANP-BC.

From the Department of Neurology (R.A.C., E. Melamed, T.C.V., E. Meltzer), Dell Medical School, University of Texas at Austin; Department of Ophthalmology (N.H.), University of Texas Southwestern, Dallas; Wellness Care Centers and Pediatric Rehabilitation (J.S.), Denton, TX; Ascension Seton Medical Center (M.S.), Austin, TX; National Institutes of Health (E.O.M.), Bethesda, MD; Departments of Neurology, and Biochemistry, Microbiology and Immunology (R.P.L.), Wayne State University, Detroit, MI; Colangelo College of Business (T.C.V.), Grand Canyon University, Phoenix, AZ; Department of Neurology (A.G.), University of Rochester, NY; Department of Computer Science (O.K.), Texas State University, San Marcos; Division of Microbiology and Immunology (M.S.P.), Yerkes National Primate Research Center, and Department of Pathology and Laboratory Medicine (M.S.P.), Emory University, Atlanta, GA; The National Multiple Sclerosis Society (K.C.), New York, NY; Department of Neurology (J.S.G.), University of California at San Diego; Department of Neurology (S.N.), Johns Hopkins Hospital, Bethesda, MD; Department of Neurology and Program in Immunology (S.S.Z.), University of California, San Francisco; and Departments of Neurology, Ophthalmology & Neurosurgery (E.M.F., T.C.F.), Dell Medical School at the University of Texas at Austin.

Go to [Neurology.org/NN](https://www.neurology.org/NN) for full disclosures. Funding information is provided at the end of the article.

The Article Processing Charge was funded by *Neurology*® *Neuroimmunology* & *Neuroinflammation*.

This is an open access article distributed under the terms of the Creative Commons Attribution-NonCommercial-NoDerivatives License 4.0 (CC BY-NC-ND), which permits downloading and sharing the work provided it is properly cited. The work cannot be changed in any way or used commercially without permission from the journal.

Figure 1 Chronological heat map



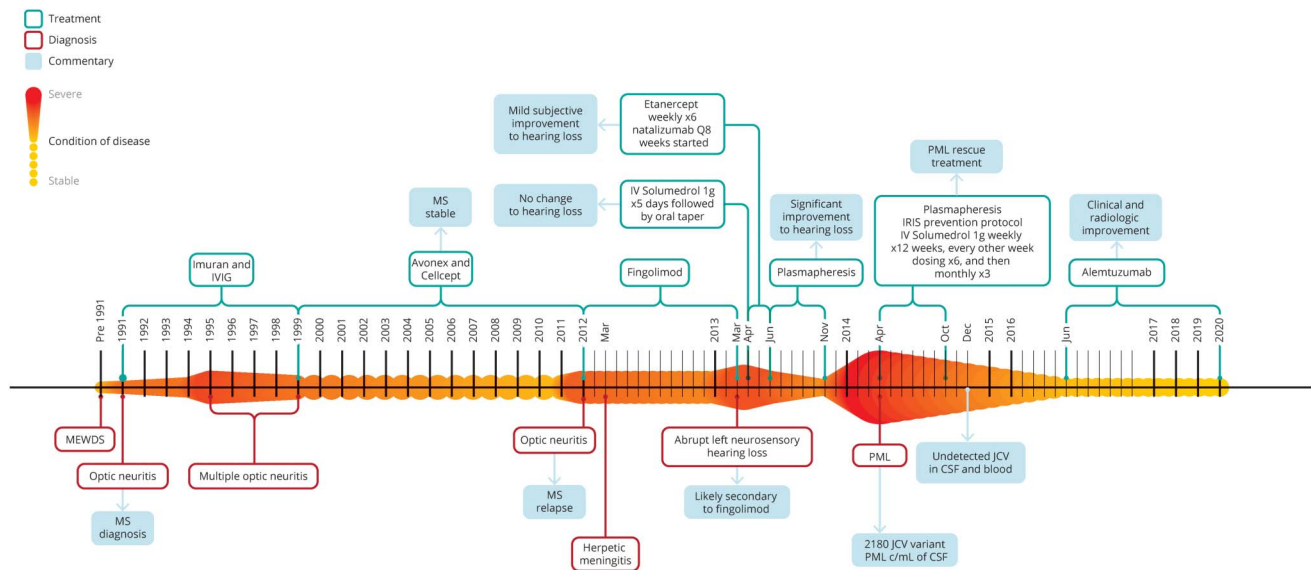

In this figure, we detail the condition of the patient over time. The longitudinal axis (left to right) depicts the condition of disease, where the smaller amplitude and lighter color indicates greater stability of MS. Alternately, the expanded amplitude of the colored heat map (above and below the horizontal linear axis over time) designates increased disease activity (whether on a clinical or paraclinical basis) or complications of the treatment of disease (e.g., PML). Four other fields of information are added either above or below the heat map and include information about treatments, diagnoses, commentaries adding contextual perspectives, and results from specific test assessments; including representative MRI images from each most relevant period of clinical decision-making, Humphrey automated visual field analysis and pure tone audiometry hearing thresholds over time and in response to therapeutic interventions. Each field is consistently color coded throughout as defined in the figure legend. IVIG = IV immunoglobulin; JCV = John Cunningham virus; MEWDS = multiple evanescent white dot syndrome; PML = progressive multifocal leukoencephalopathy.

simplex 1 meningitis 3 months after initiation of this new therapy and recovered after a course of IV acyclovir.

Fingolimod was continued for 12 months until she developed the abrupt onset of profound hearing loss on the left. Investigations confirmed central hearing loss, with an approximately 90 dB threshold on the left (figure 1). MRI failed to exhibit any new or active lesions, and MR angiographies of the carotid and vertebral basilar circulations were normal.

In the absence of any improvement in her hearing after the administration of both IV and oral corticosteroids, we intensified her therapy with punctuated cycles of plasma exchange (PLEX). These treatments resulted in an improvement of 10–20 dB of hearing threshold after each of 3 cycles of plasma exchange (each consisting of 5 full volume exchanges), rescuing about 50 of the 90 dB threshold derangement that characterized her left-sided hearing loss (figure 1).

Given concern of auditory complications as a drug side effect of fingolimod,^{1–4} it was discontinued. The patient was started on weekly etanercept, an antitumor necrosis factor (TNF) agent with audiologic protective effects.⁴ Specifically, TNF modulatory medications are beneficial in treating severe neurosensory hearing loss,⁴ autoimmune labyrinthitis, noise-related hearing loss, and in promoting

recovery after facial nerve injury.⁵ Alternately, TNF blockers have been associated with the CNS and peripheral nervous system demyelinating syndromes.⁶

In lieu of this risk that etanercept might precipitate an MS exacerbation, we further intensified the patient's MS DMT with natalizumab. Given the patient's positive John Cunningham (JC) virus immunoglobulin G status, we decided to administer every 8-week extended interval dosing (EID) of natalizumab, given that evidence was emerging to demonstrate that such a longer latency between treatments was not associated with a compromise in clinical or paraclinical measures of MS disease activity⁷ while simultaneously mitigating the risk of progressive multifocal leukoencephalopathy (PML), when compared with standard interval dosing of every 4-week treatments.^{8,9} The first infusion was strategically administered 1 week before inception of etanercept treatment.

Ten months after the inception of EID of natalizumab, etanercept, and cycles of PLEX, our patient noticed diminished coordination and volitional control when attempting to use her right arm, and 2 months henceforth, she developed dysarthric speech and intermittent falls.

Urgent examination demonstrated downbeat nystagmus and saccadic dysmetria. Eccentric gaze holding to the right revealed gaze-evoked nystagmus, consistent with a "leaky"

neural integrator (implicating cerebellar flocculus dysfunction). Furthermore, we observed low-gain smooth pursuit eye movements to the right and a reduced vestibulo-ocular reflex suppression (VORS) on attempted head/eye combined motion to the right in conjunction with a course tremor in the right arm.

Brain MRI revealed many “punctate” enhancing lesions spanning all 3 levels of the brainstem, albeit most significantly affected was the right pons and the right cerebellum (figure 2).

Differential diagnosis

The constellation of punctate enhancements was reminiscent of chronic lymphocytic inflammation with pontine perivascular enhancement responsive to steroids (CLIPPERS). We failed to detect the 68kd inner ear antigen antibody (also known as heat shock protein 70); a potential etiology of inner ear autoimmune disease. Given the administration of intensive immune therapies, a diagnosis of PML was most likely and was confirmed when CSF analysis revealed the presence of 2180 JC virions/mL (figure 1).^{10–12}

Final diagnosis

The patient was diagnosed with PML, and treatment was aimed at first promoting an attenuated immune reconstitution to avoid CNS damage from the immune reconstitution inflammatory syndrome (IRIS), then followed by the initiation of a new MS DMT.

Natalizumab was discontinued and 3 courses of PLEX (at 1 full volume daily for a total of 3 days) were performed to remove natalizumab. To reduce the risk of CNS IRIS, we initiated 12 weeks of IV methylprednisolone dosed 1 g per week, then followed by every other week infusions of methylprednisolone for 6 doses, and then monthly for 3 final doses.¹³

After PLEX and corticosteroids, the patient demonstrated improvement of her saccadic dysmetria, right arm coarse tremor, VOR cancellation, down beating nystagmus, and dysarthria. Notwithstanding improvements she exhibited substantial neurologic deficits including dependency on a cane and walker for ambulation. Seven months after corticosteroid therapy, JC virus was undetectable in both blood and CSF (figure 1).

In June 2016, it was decided to commence MS DMT with alemtuzumab, an anti-CD52 monoclonal antibody. After cellular depletion, bone marrow mobilization of B lymphocytes in large numbers occurs producing a discordant B cell hyper-repopulation (generally within 3–6 months) with T cells approximating baseline levels at 12–24 months. This period of B cell hyper-repopulation includes the presence of CD20⁺ T cells—exhibiting a proinflammatory phenotype, which has been hypothesized to promote B cell antigen presentation in the absence of T cell help—a time where B cells cannot differentiate between self and non-self-

Figure 2 Cataclysmic disease activity associated with PML is abolished with intensive immunotherapy



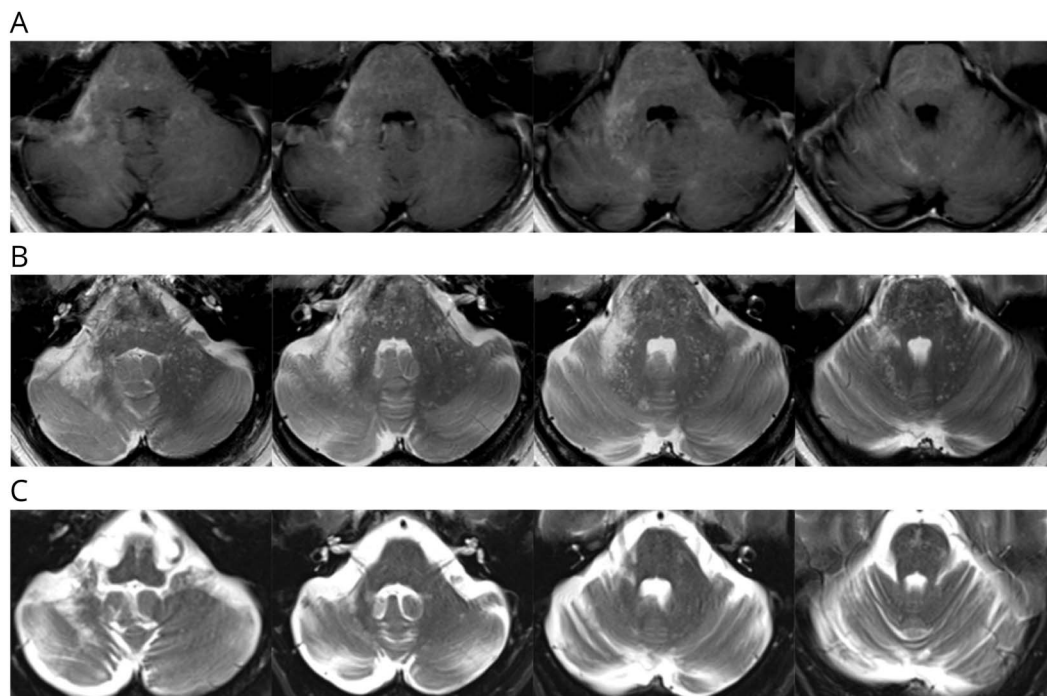

(A) T1-weighted postgadolinium MRI images performed on April 2014. (B) T2-weighted MRI images performed on April 2014. (C) T2-FLAIR MRI images performed on July 2019 and revealing striking resolution of the disease processes previously active from PML, and potentially with some component of IRIS. FLAIR = fluid-attenuated inversion recovery; IRIS = immune reconstitution inflammatory syndrome; PML = progressive multifocal leukoencephalopathy.

epitopes; and which may be mechanistically germane to the high incidence of secondary autoimmunity associated with alemtuzumab DMT in MS.¹⁴

A recently published report theorized that a “Whack-A-Mole” B cell depletion strategy involving the punctuated administration of 100 mg of rituximab, temporally synchronized with the return of B lymphocytes, may be capable of mitigating secondary autoimmunity associated with alemtuzumab DMT for MS by abolishing the discordant and precocious B cell hyper-repopulation while also deleting CD20⁺ T cells.

Our patient received 1 course of alemtuzumab (5 consecutive days of IV treatment). Furthermore, she was treated with the “Whack-A-Mole” B cell depletion regimen with 100 mg of rituximab when her CD19⁺ cells approximated 40%–50% of baseline levels.¹⁴

One year after alemtuzumab therapy, our patient’s dysarthria resolved, and she recovered her ability to ambulate independently. All of her cerebellar and brainstem signs and symptoms disappeared. Likewise, marked improvements on her brain MRI (figure 2) and near resolution of her left eye hemianopic field defect was documented (figure 3). Fifty-one months since the inception of alemtuzumab treatment, our patient exhibits “no evidence of MS-related disease activity,” and she remains free of any evidence of secondary autoimmunity.

Discussion

Our patient’s disease course was characterized by multiple inflammatory exacerbations despite adherence to different treatment strategies, including long periods of combination therapy. While on fingolimod, she developed herpetic meningitis and, about a year later, left-sided neurosensory hearing loss. A broad diagnostic series of investigations for infectious, vascular, inflammatory/demyelinating, neoplastic, paraneoplastic, and autoimmune disorders failed to elucidate an explanation, other than an adverse manifestation of fingolimod.

The principal objectives for the aggressive interventions characterized in our case report, were first aimed at achieving remission of the disease process responsible for our patient’s neurosensory hearing loss, followed by our attempt to promote recovery in her hearing on the left.

At the time of beginning the every 8-week dosing of natalizumab, there was already report of a cohort of patients with MS treated with EID of natalizumab with no documented cases of PML.^{8,15} Nevertheless, the previous utilization of immune suppressive therapies in the context of etanercept and steroid therapy—along with the coadministration of natalizumab (even at 8-week dosing)—likely combined to escalate the risk for the development of PML in our patient.

Our case highlights the importance of recognizing side effects from common DMTs and the need for closely monitoring patients undergoing transitions across immunotherapies. We believe that the timely identification of PML, followed by prompt intervention with PLEX and employment with one of the AIDS-PML corticosteroid IRIS-dampening regimens in those undergoing highly active antiretroviral therapy¹³ were paramount to mitigating both our patient’s morbidity and

Figure 3 Serial pattern deviation plots from Humphrey automated perimetry reveals recovery following intensive immunotherapy



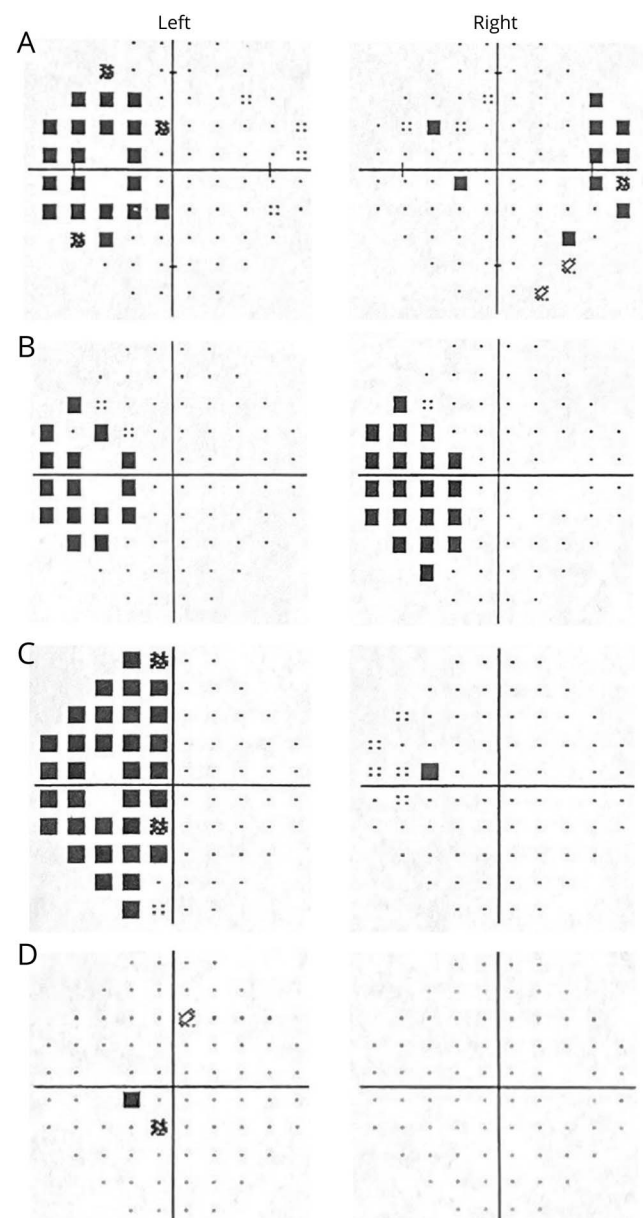

(A) Pattern deviation for automated Humphrey visual fields (HVF) using the 30-2 test from July 1996. (B) Pattern deviation for automated HVF 30-2 from January 2000. (C) Pattern deviation for automated HVF 30-2 from July 2016. (D) Pattern deviation for automated HVF 30-2 from February 2020 demonstrating striking resolution of the previously protracted visual field suppression in a left homonymous hemianopic pattern.

mortality. Furthermore, alemtuzumab therapy in conjunction with our “Whack-A-Mole” B-cell depletion strategy¹⁴ was used for purposes of promoting a durable remission and potentially to obviate the development of alemtuzumab-associated secondary autoimmunity.

Acknowledgment

The authors thank medical illustrators Mr. Jason Ooi and Dr. Matthew Parsons for their creation of the chronological heat map (figure 1) and for the organization of both figures 2 and 3.

Study funding

The National Multiple Sclerosis Society Case Conference Proceedings is both a live educational Webinar, in conjunction with a peer review publishing initiative from the monthly “Diagnostic and Treatment Challenges in MS and Neuroimmunology Webinars”; sponsored by the National Multiple Sclerosis Society Fellowship Training Program.

Disclosure

R.A. Cruz has received speaker fees from Genzyme. N. Hogan, J. Sconzert, and M. Sconzert have nothing to disclose. E.O. Major: PML Adjudication Committees for Takeda/Millennium Pharma; Roche/Genentech, GSK, and Shire; consult PolpharmaBiologics, S.A. R.P. Lisak serves as a member of the Editorial Board of *Clinical Neuropharmacology*; he serves on the Medical Advisory Committee of the Myasthenia Gravis Foundation of America and on its Grants Review Committee, on the Clinical Advisory Committee of the GBS/CIDP Foundation, International and its Research/Grants Committee and its Committee on Centers of Excellence, the Board of Trustees of the Michigan Chapter of the National Multiple Sclerosis Society and is Health Care Advisory Committee and on the Board of Trustees of the DMC Foundation; he has served as a consultant for Argonex, Novartis, Janssen, GLG Consulting, Guidepoint Consulting, Third Bridge Consulting, and Globe Life Sciences; he chaired the adjudication committee for a medDay Pharmaceutical clinical trial; he receives research funding (with salary support paid directly to Wayne State University) from NIH, Argonex, UCB Ra Pharmaceuticals and Alexion; and he has received royalties from Wiley-Blackwell (*International Neurology*) and Oxford University Press (*Neuroimmunology*). Unrelated to the current work, E. Melamed has served as a consultant on advisory boards for EMD Serono and Genentech and has received honoraria for patient educational lectures for MS Society and MS Association of America. T.C. Varkey has nothing to declare. E. Meltzer served as a consultant for Genzyme and received honoraria from Novartis. A. Goodman received personal compensation for consulting from Teva and Adamas; received research support from Biogen, Genentech-Roche, Sanofi-Genzyme, and Teva. O. Komogortsev, M.S. Parsons, and K. Costello have nothing to declare. Unrelated to the current work, J.S. Graves over the past year has grant/contract research support from the National MS Society, Biogen, and Octave Biosciences; she serves on a steering

committee for a trial supported by Novartis; she has received honoraria for a non-promotional, educational activity for Sanofi-Genzyme; and she has received speaker fees from Alexion and BMS and served on an advisory board for Genentech. S. Newsome has received consultant fees for scientific advisory boards from Biogen, Genentech, Celgene, EMD Serono, Novartis, Greenwich Biosciences, is an advisor for Autobahn Therapeutics and BioIncept, a clinical adjudication committee member for a medDay Pharmaceuticals clinical trial and has received research funding (paid directly to institution) from Biogen, Novartis, Genentech, National MS Society, Department of Defense, and Patient Centered Outcomes Institute. S.S. Zamvil is Deputy Editor of *Neurology: Neuroimmunology & Neuroinflammation* and is an Associate Editor for *Frontiers in Immunology* and *Frontiers in Neurology*; he serves on the Advisory Committee for the American Congress on Treatment and Research in Multiple Sclerosis (ACTRIMS) and is a standing member of the research grant review committee for the National Multiple Sclerosis Society (NMSS); he has served on the Editorial Board of the *Journal of Clinical Investigation*, *The Journal of Immunology* and *The Journal of Neurological Sciences*; and has been a charter member of the grant review committee for the NIH Clinical Neuroimmunology and Brain Tumors (CNBT); he has served, or serves, as a consultant and received honoraria from Alexion, Biogen-Idec, EMD-Serono, Genzyme, Novartis, Roche/Genentech, and Teva Pharmaceuticals Inc., and has served on Data Safety Monitoring Boards for Lilly, BioMS, Teva and Opexa Therapeutics; currently, S.S. Zamvil receives research grant support from the NIH, NMSS, Weill Institute, Race to Erase MS and the Maisin Foundation. E.M. Frohman has received speaker honoraria from Genzyme, Novartis, Alexion and Acorda. T.C. Frohman has received Advisory Board fees from Alexion. Go to Neurology.org/NN for full disclosures.

Publication history

Received by *Neurology: Neuroimmunology & Neuroinflammation* October 7, 2020. Accepted in final form October 21, 2020.

Appendix Authors

Name	Location	Contribution
Roberto Alejandro Cruz, MD	Department of Neurology, Dell Medical School at the University of Texas at Austin	Conception and critical revision of the manuscript for intellectual content
Nick Hogan, MD, PhD	Department of Ophthalmology; UT Southwestern School of Medicine, Dallas	Conception and critical revision of the manuscript for intellectual content
Jayne Sconzert, PT, LLC	Wellness Care Centers and Pediatric Rehabilitation, Denton, TX	Conception and critical revision of the manuscript for accuracy of the clinical course and for intellectual content

Continued

Appendix (continued)

Name	Location	Contribution
Megan Sconzert, BS, RN	Ascension Seton Medical Center, Austin Texas	Conception and critical revision of the manuscript for accuracy of the clinical course and for intellectual content
Eugene O. Major, PhD	Laboratory of Molecular Medicine and Neuroscience, Neurological Institute of Neurological Disorder and Stroke, Bethesda, MD	Conception and critical revision of the manuscript for intellectual content
Robert P. Lisak, MD	Department of Neurology, Wayne State University, Detroit, MI	Conception and critical revision of the manuscript for intellectual content
Esther Melamed, MD, PhD	Department of Neurology, Dell Medical School at the University of Texas at Austin, Austin, TX	Critical revision of the manuscript for intellectual content
Thomas C. Varkey, BS, MBA	Department of Neurology, Dell Medical School at the University of Texas at Austin and 3rd Year Medical Student at Dell Medical School; Colangelo College of Business, Grand Canyon University, Phoenix, AZ	Critical revision of the manuscript for intellectual content
Ethan Meltzer, MD	Department of Neurology, Dell Medical School at the University of Texas at Austin	Critical revision of the manuscript for intellectual content
Andrew Goodman, MD	Department of Neurology, University of Rochester, Rochester, NY	Conception and critical revision of the manuscript for intellectual content
Oleg Komogortsev, PhD	Department of Computer Science, Texas State University, San Marcos	Conception and critical revision of the manuscript for accuracy related to the ocular motor and cerebellar manifestations affecting this patient, her clinical course, and for intellectual content
Matthew S. Parsons, PhD	Division of Microbiology and Immunology, Yerkes National Primate Research Center, Department of Pathology and Laboratory Medicine, Emory University, Atlanta, GA	Conception and critical revision of the manuscript for intellectual content
Kathleen Costello, MS, ANP-BC	National MS Society, New York, NY	Conception and critical revision of the manuscript for intellectual content
Jennifer S. Graves, MD, PhD	Department of Neuroscience, UC San Diego	Critical revision of the manuscript for intellectual content
Scott Newsome, DO	Department of Neurology, Johns Hopkins University School of Medicine, Baltimore, MD	Critical revision of the manuscript for intellectual content

Appendix (continued)

Name	Location	Contribution
Scott S. Zamvil, MD, PhD	Department of Neurology & Program in Immunology, University of California, San Francisco	Conception and critical revision of the manuscript for intellectual content
Elliot M. Frohman, MD, PhD	MS & Neuroimmunology CTR; Departments of Neurology, Neurosurgery & Ophthalmology, Dell Medical School, University of Texas at Austin	Conception and critical revision of the manuscript for intellectual content. Final revision, size reduction, and critical review with T.C. Frohman and S.S. Zamvil.
Teresa C. Frohman, MPAS, MSCS, PA-C	MS & Neuroimmunology CTR; Departments of Neurology, Neurosurgery & Ophthalmology, Dell Medical School, University of Texas at Austin	Conception and critical revision of the manuscript for intellectual content. Final revision, organizational review, reduction in the size of the study, and elimination of redundancies.

References

- MacLennan AJ, Benner SJ, Andringa A, et al. The S1P2 sphingosine 1-phosphate receptor is essential for auditory and vestibular function. *Hearing Res* 2006;220:38–48.
- Herr DR, Grillet N, Schwander M, Rivera R, Müller U, Chun J. Sphingosine 1-phosphate (S1P) signaling is required for maintenance of hair cells mainly via activation of S1P2. *J Neurosci* 2007;27:1474–1478.
- Kono M, Belyantseva IA, Skoura A, et al. Deafness and stria vascularis defects in S1P2 receptor-null mice. *J Biol Chem* 2007;282:10690–10696.
- Street I, Jobanputra P, Proops DW. Etanercept, a tumour necrosis factor α receptor antagonist, and methotrexate in acute sensorineural hearing loss. *J Laryngol Otol* 2006;120:1064–1066.
- Topdag M, Iseri M, Topdag DO, Kokturk S, Ozturk M, Iseri P. The effect of etanercept and methylprednisolone on functional recovery of the facial nerve after crush injury. *Otol Neurotol* 2014;35:1277–1283.
- Kemanetzoglou E, Andreadou E. CNS demyelination with TNF- α blockers. *Curr Neurol Neurosci Rep* 2017;17:36.
- Zhovtis Ryerson L, Frohman TC, Foley J, et al. Extended interval dosing of natalizumab in multiple sclerosis. *J Neurol Neurosurg Psychiatry* 2016;87:885–889.
- Ryerson LZ, Foley J, Chang I, et al. Risk of natalizumab-associated PML in patients with MS is reduced with extended interval dosing. *Neurology* 2019;93:e1452–e1462. doi: 10.1212/WNL.0000000000008243.
- Clerico M, De Mercanti SF, Signori A, et al. Extending the interval of natalizumab dosing: is efficacy preserved? *Neurotherapeutics* 2020;17:200–207. doi: 10.1007/s13311-019-00776-7.
- Frohman EM, Monaco MC, Remington G, et al. JC virus in CD34+ and CD19+ cells in patients with multiple sclerosis treated with natalizumab. *JAMA Neurol* 2014;71:596–602.
- Major EO, Frohman EM, Douek D. More on JC viremia in natalizumab-treated patients with multiple sclerosis. *N Engl J Med* 2013;369:1280.
- Major EO, Frohman EM, Douek D. JC viremia in natalizumab-treated patients with multiple sclerosis. *N Engl J Med* 2013;368:2240.
- Tan K, Roda R, Ostrow L, McArthur J, Nath A. PML-IRIS in patients with HIV infection: clinical manifestations and treatment with steroids. *Neurology* 2009;72:1458–1464.
- Meltzer E, Campbell S, Ehrenfeld B, et al. Mitigating alemtuzumab-associated autoimmunity in MS: a “whack-a-mole” B-cell depletion strategy. *Neurol Neuroimmunol Neuroinflamm* 2020;7:e868. doi: 10.1212/NXI.0000000000000868.
- Sellner J, Rommer PS. A review of the evidence for a natalizumab exit strategy for patients with multiple sclerosis. *Autoimmun Rev* 2019;18:255–261. doi: 10.1016/j.autrev.2018.09.012.