DOI: 10.1002/ags3.12028

#### MINI REVIEW ARTICLE



# Robotic surgery for esophageal cancer: Merits and demerits

Yasuyuki Seto<sup>1</sup> | Kazuhiko Mori<sup>2</sup> | Susumu Aikou<sup>1</sup>

<sup>1</sup>Department of Gastrointestinal Surgery, The University of Tokyo Hospital, Tokyo, Japan

<sup>2</sup>Department of Surgery, Mitsui Memorial Hospital, Tokyo, Japan

Correspondence

Yasuyuki Seto, Department of Gastrointestinal Surgery, The University of Tokyo Hospital, Tokyo, Japan. Email: seto-tky@umin.ac.jp

#### Abstract

Since the introduction of robotic systems in esophageal surgery in 2000, the number of robotic esophagectomies has been gradually increasing worldwide, although robot-assisted surgery is not yet regarded as standard treatment for esophageal cancer, because of its high cost and the paucity of high-level evidence. In 2016, more than 1800 cases were operated with robot assistance. Early results with small series demonstrated feasibility and safety in both robotic transhiatal (THE) and transthoracic esophagectomies (TTE). Some studies report that the learning curve is approximately 20 cases. Following the initial series, operative results of robotic TTE have shown a tendency to improve, and oncological long-term results are reported to be effective and acceptable: R0 resection approaches 95%, and locoregional recurrence is rare. Several recent studies have demonstrated advantages of robotic esophagectomy in lymphadenectomy compared with the thoracoscopic approach. Such technical innovations as three-dimensional view, articulated instruments with seven degrees of movement, tremor filter etc. have the potential to outperform any conventional procedures. With the aim of preventing postoperative pulmonary complications without diminishing lymphadenectomy performance, a nontransthoracic radical esophagectomy procedure combining a video-assisted cervical approach for the upper mediastinum and a robot-assisted transhiatal approach for the middle and lower mediastinum, transmediastinal esophagectomy, was developed; its short-term outcomes are promising.

Thus, the merits or demerits of robotic surgery in this field remain quite difficult to assess. However, in the near future, the merits will definitely outweigh the demerits because the esophagus is an ideal organ for a robotic approach.

#### KEYWORDS

clinical-malignant, esophageal cancer, esophagus, robotic surgery

# **1** | INTRODUCTION

The first robotic system became available in 1998,<sup>1</sup> and the da Vinci Surgical System (Intuitive Surgical, Inc., Sunnyvale, CA, USA) was approved by the United States Food and Drug Administration in 2000.<sup>2</sup> Robotic surgery for esophageal disease using da Vinci was

started in 2000. Hashizume et al.<sup>3</sup> carried out extraction of an esophageal submucosal tumor under robotic assistance on 1 December 2000 at Kyushu University, Fukuoka, Japan; the same group carried out robot-assisted esophagectomy for esophageal carcinoma on 15 May 2001 (personal communication). The first case of robot-assisted esophagectomy for esophageal carcinoma reported in the literature

This is an open access article under the terms of the Creative Commons Attribution License, which permits use, distribution and reproduction in any medium, provided the original work is properly cited.

<sup>© 2017</sup> The Authors. Annals of Gastroenterological Surgery published by John Wiley & Sons Australia, Ltd on behalf of The Japanese Society of Gastroenterological Surgery

WILEY- AGS Annals of Gastroenterological Surgery

was carried out by Horgan et al.<sup>4</sup> in September 2001 at the University of Illinois, Chicago. Horgan's procedure was a transhiatal esophagectomy (THE). Robotic transthoracic radical esophagolymphadenectomy (a type of TTE) was first done in November 2002 at the University of Iowa Hospital, Iowa City, and reported by Kernstine et al.<sup>5</sup>

Initially, the potential advantages of this technological innovation were thought to allow surgeons to carry out more precise and safer, more minimally invasive procedures, compared with conventional laparoscopic procedures.<sup>6</sup> Also, the esophagus was regarded as an ideal organ for a robotic approach,<sup>7</sup> because the esophagus is anatomically located in a limited and narrow space, the mediastinum, behind such vital organs as the heart and the trachea.

Figure 1 shows growth in the number of robotic esophagectomy procedures using the da Vinci system around the world. Although the numbers are gradually increasing worldwide, robotic esophagectomy for esophageal cancer is not yet regarded as a standard procedure, or as superior for treatment of urological and gynecological malignancies because of the lack of clear benefits.<sup>8</sup> Robotic surgery's advantages and disadvantages for esophageal cancer thus remain controversial. We reviewed this problem focusing on robotic surgery for esophageal carcinoma, although high-level evidence is lacking because of the absence of any except currently ongoing randomized controlled trials.<sup>9</sup>

## 2 | EARLY RESULTS WITH SMALL SERIES OF TRANSHIATAL ESOPHAGECTOMY

Initial small series of reports on transhiatal esophagectomy (THE) are reviewed here. A total of three such papers have been published.<sup>10–12</sup> Respectively, numbers of patients were 18, 23, and 40; mean operative time, estimated blood loss, hospital stay, and lymph node yield were 279 min (231–311), 88 mL (54–100), 9.2 days (9–10), and 17 (14–20). Robotic THE was reported to be safe even after chemoradiotherapy.<sup>12</sup> These reports showed high complication rates, approximately 50%; one patient (1/81, 1.2%) died from pulmonary failure after surgery. Table 1 summarizes the surgical outcomes of these series. One paper reported

a high incidence (19.4%, 7/36) of incarcerated hiatal hernia after robotic THE.<sup>13</sup> Indications for robotic THE were mostly adenocarcinomas located in the distal esophagus and gastroesophageal junctions.<sup>10–12</sup>

## 3 | EARLY RESULTS WITH SMALL SERIES OF TRANSTHORACIC ESOPHAGECTOMY

A total of nine published papers reported initial cases of transthoracic esophagectomy (TTE).<sup>14–22</sup> Numbers of patients ranged from 14 to 50, in total 224 cases; mean operative time, estimated blood loss, length of hospital stay, and lymph node yield were 466 min (210–666), 296 mL (80–950), 11.7 days (8–21), and 21.4 (18–38), respectively. Complication rates varied from 15% to 93%; perioperative mortality was 1.8% (4/224). Surgical outcomes of these series are presented in Table 2. Robot-assisted TTE in the prone position was reported in two papers as initial series.<sup>21,22</sup> Feasibility and safety of intrathoracic hand-sewn anastomosis and lymphadenectomy along the recurrent laryngeal nerves during robotic surgery were shown, as early results, in the studies of Cerfolio et al., Trugeda et al., Suda et al., and Kim et al., respectively.<sup>23–26</sup>

#### 4 | LEARNING CURVE

Some papers focused on the learning curve with robotic surgery. Robotic console time with this innovative procedure was reported to be significantly reduced after the initial six patients.<sup>22</sup> A significant reduction in total operative time was identified after the initial 20 or 30 cases.<sup>27,28</sup>

#### 5 | AFTER THE INITIAL SERIES

To the best of our knowledge, very few or no series of robotic THE have been published following the initial small series; more results of

**FIGURE 1** Growth in the number of robotic surgery procedures worldwide. © Intuitive Surgical, Inc.



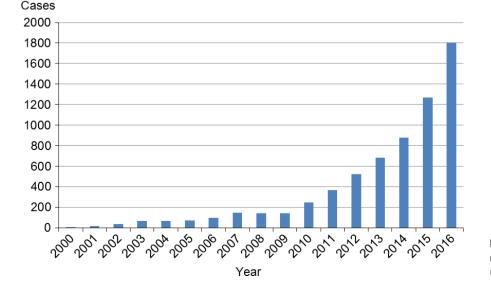

Author	No. cases	Operative time (min)	Blood loss (mL)	Hospital stay (days)	Dissected nodes	Pulmonary complications (%)	Anastomotic leakage (%)	Vocal cord palsy (%)
Galvani et al. <sup>10</sup>	18	267	54	10	14	11	33	5
Dunn et al. <sup>11</sup>	40	311	97	9	20	20	25	30
Coker et al. <sup>12</sup>	23	231	100	9	15	22	9	NA

NA, not available.

TABLE 2 Surgical outcomes of early results of robotic transthoracic esophagectomy (TTE)

Author	No. cases	Operative time (min)	Blood loss (mL)	Hospital stay (days)	Dissected nodes	Pulmonary complications (%)	Anastomotic leakage (%)	Vocal cord palsy (%)
van Hillegersberg et al. <sup>14</sup>	21	450	950	18	20	48	14	14
Anderson et al. <sup>15</sup>	25	482	350	11	22	16	16	4
Kernstine et al. <sup>16</sup>	14	666	400	NA	18	21	14	14
Sarkaria et al. <sup>17</sup>	21	556	307	10	20	14	14	5
de la Fuente et al. <sup>18</sup>	50	445	146	11	20	10	4	NA
Wee et al. <sup>19</sup>	20	455	275	8	23	10	0	NA
Chiu et al. <sup>20</sup>	20	500	356	13	18	5	15	25
Puntambekar et al. <sup>21</sup>	32	210	80	9	20	9	6	6
Kim et al. <sup>22</sup>	21	410	150	21	38	0	19	29

NA, not available

robotic TTE, albeit few, have been published.<sup>29-32</sup> Surgeons still disagree over the relative merits of THE versus TTE. One paper reported seriously high morbidity in both groups.<sup>33</sup> Another paper reported that TTE achieved a higher rate of RO resections, a higher lymph node yield, and resulted in longer survival than THE, especially in advanced cases.<sup>34</sup> Therefore, TTE is putatively more radical and therefore a more definitive treatment for esophageal cancer. The numbers of patients in reported robotic TTE groups range from 47 to 114, in total 329 cases, whose mean operative time, estimated blood loss, hospital stay, and lymph node yield were 355 min (205-450), 193 mL (35-625), 12.8 days (8-18), and 29.5 (18-44), respectively. Complication rates ranged from 19% to 45%; major pulmonary complications, recurrent laryngeal nerve palsy, and anastomotic leakages occurred; perioperative mortality was 2.7% (9/ 329). Table 3 summarizes the surgical outcomes of these series. Recent papers report that robotic esophagectomy is feasible for patients with a high body mass index,<sup>35</sup> the elderly,<sup>36</sup> and patients undergoing neoadjuvant chemoradiotherapy.37 Compared with initial periods, operative time and blood loss have been reduced, and the number of harvested lymph nodes has increased. Indications for robotic TTE are similar to those for conventional procedures, and

tumor locations were mostly the middle esophagus, the lower esophagus, or the gastroesophageal junctions.<sup>29–32</sup> A potential advantage of real-time perfusion assessment using indocyanine green and software built into the robotic console was recently reported:<sup>38</sup> prevention of anastomotic leakage with allegedly easier detection of poorly perfused tissues at the anastomotic site.

Annals of Gastroenterological Surgery

## 6 | ONCOLOGICAL LONG-TERM RESULTS

More than 15 years have passed since robotic surgery began to be used in esophageal cancer treatment, and several papers have reported oncological long-term results. The Utrecht group, one of the pioneers in this field, reported that, based on 108 cases, their radical resection (R0) rate was 95%, 5-year overall survival (OS) was 42%, and locoregional recurrence was only 6%.<sup>39</sup> The Yonsei group, another pioneer, also reported R0 and 3-year OS rates of 95.7% and 85%, respectively.<sup>40</sup> In their series, 3-year OS was 77.8% even in stage IIIA disease. Both groups concluded that robotic TTE is oncologically effective and acceptable with a high R0 rate and adequate lymphadenectomy.

TABLE 3	Surgical o	utcomes of	robotic	transthoracic	esophagectomy	(TTE)	after initial series	
---------	------------	------------	---------	---------------	---------------	-------	----------------------	--

Author	No. cases	Operative time (min)	Blood loss (mL)	Hospital stay (days)	Dissected nodes	Pulmonary complications (%)	Anastomotic leakage (%)	Vocal cord palsy (%)
Boone et al. <sup>29</sup>	47	450	625	18	29	45	21	19
Puntambekar et al. <sup>30</sup>	83	205	87	10	18	1	4	2
Cerfolio et al. <sup>31</sup>	85	360	35	8	22	7	4	NA
Park et al. <sup>32</sup>	114	420	209	16	44	10	15	26

NA, not available

# 7 | COMPARISON WITH CONVENTIONAL PROCEDURES

One experimental study showed that the robot-assisted thoracic approach was associated with improved intraoperative cardiopulmonary function and less stress compared with the open thoracic approach.<sup>41</sup> The study used 12 pigs and evaluated hemodynamics (central venous pressure, pulmonary vascular resistance, cardiac output, and blood gas values), substance P and cortisol levels. One retrospective study reported that the clinical incidence of postoperative delirium was significantly decreased after robotic TTE compared with open transthoracic esophagectomy.42

In comparisons of robotic to thoracoscopic approaches (ie minimally invasive esophagectomy), the first such paper published failed to show any clear advantages.<sup>43</sup> However, it consisted of small series (11 and 26 cases) studied from 2008 to 2009. Several subsequent papers have shown the advantages of robotic procedures in lymphadenectomy compared with the thoracoscopic approach. Suda et al.<sup>25</sup> reported that robotic assistance significantly reduced the incidence of recurrent laryngeal nerve palsy and hoarseness. Park et al.44 reported that the total number of dissected lymph nodes was significantly greater in the robotic than in the thoracoscopic groups, especially in the upper mediastinum and abdomen.

#### 8 **REVIEW ARTICLES**

Several published review articles have focused on robotic esophagectomy.<sup>8,45–47</sup> All of them acknowledge the technical superiority of robotic surgery (ie a three-dimensional view with up to 10fold magnification, articulated instruments with seven degrees of movement, natural hand-eye coordination axis, and tremor filter). The longer operative time was pointed out as a disadvantage. The most important concern is that high-level evidence of robotic esophagectomy's superiority is lacking, despite technical, oncological, and safety advantages over conventional procedures. One reason is that no randomized controlled trial of sufficient size has been conducted to show any clear benefit. Another problem is cost. Some benefit must be shown to outweigh the higher cost. The combination of fluorescence, overlay, or other advanced diagnostic imaging with robotic procedures has additional potential benefits. To conclude, robotically assisted meticulously executed procedures are expected to reduce the development of complications and improve the radicality of lymphadenectomy, which will translate into good short- and long-term outcomes.

#### 9 NOVEL PROCEDURES

With the aim of averting postoperative pulmonary complications without diminishing lymphadenectomy (ie aiming at equivalence transthoracic approach), a nontransthoracic radical to the

esophagectomy procedure has been developed which combines a video-assisted cervical approach for the upper mediastinum (Figure 2A) and a robot-assisted transhiatal approach for the middle (Figure 2B) and lower mediastinum.<sup>48,49</sup> The patient lies in the supine position during the operation. Neither double-lumen intubation nor insufflation of carbon dioxide collapsing the lung, nor any change in the patient's position is necessary. Indications for the procedure were T1-3 N0-1 M0 thoracic esophageal cancer and no suspicion of invasion to adjacent organs. To date, 66 patients have undergone this transmediastinal esophagectomy (TME) at the University of Tokyo Hospital. No postoperative pneumonia occurred among them and oncological equivalence (ie in terms of the number of harvested lymph nodes) to conventional transthoracic surgery was confirmed. The dissection of the middle mediastinum, subcarinal, and main bronchus lymph nodes is the most important advantage of robot assistance in this procedure (cf video; this is a no-cut edition and played at two times normal speed). An ongoing study investigating quality of life after surgery shows better results from the TME group compared with the conventional transthoracic approach group (S. Yoshimura, K. Mori, Y. Yamagata, S. Aikou, K. Yagi, M. Nishida, H. Yamashita, S. Nomura, Y. Seto, submitted). Less pain was observed after TME (Figure 3). This procedure has the potential to

(A)

(B)

#### transcervical view



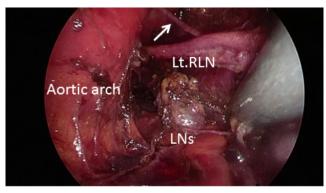

final view by da Vinci

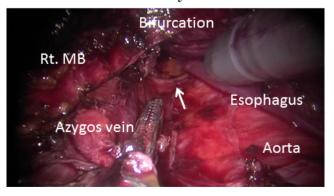

FIGURE 2 (A) Transcervical view. RLN, recurrent laryngeal nerve. Arrow shows communicating branch of RLN. (B) Final view by da Vinci Surgical System (Intuitive Surgical, Inc., Sunnyvale, CA, USA). MB, main bronchus. Arrow shows right bronchial artery



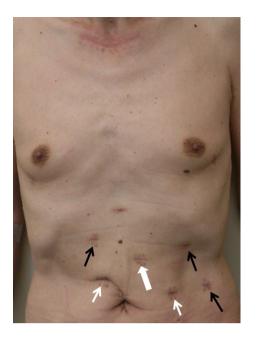

**FIGURE 3** Patient who underwent transmediastinal esophagectomy. Black arrows, ports for robotic arms; bold white arrow, port for robotic camera; white arrows, ports for assistance

become a surgical option with radicality and true minimal invasiveness by applying the advantages of robotic assistance.

#### 10 | COMMENTS

No-one denies the technical innovativeness and advantages of robotic surgery, and the anatomical features of the esophagus make it an ideal organ for robotic surgery. Robotic surgery therefore has merits for esophageal cancer, but it is still not regarded as a standard procedure, as a result of the paucity of definite high-level evidence and its unacceptably high cost. We must wait for the results of ongoing randomized controlled trials to be reported<sup>9</sup> and look forward to seeing competition leading to lower costs. Meanwhile, continuous endeavors to identify and develop additional areas of progress in the technology such as epochal imaging systems or TME applying the strong points of robotic systems.

#### DISCLOSURE

Conflict of Interest: Authors declare no conflicts of interest for this article.

#### ORCID

Yasuyuki Seto () http://orcid.org/0000-0002-6953-8752 Kazuhiko Mori () http://orcid.org/0000-0002-9275-3258

#### REFERENCES

 Broeders IA, Ruurda JP. Robotics in laparoscopic surgery: current status and future perspectives. Scand J Gastroenterol. Suppl. 2002;236:76–80.

Annals of Gastroenterological Surgery

- Watson TJ. Robotic esophagectomy: is it an advance and what is the future? Ann Thorac Surg. 2008;85:S757–9.
- Hashizume M, Shimada M, Tomikawa M, et al. Early experiences of endoscopic procedures in general surgery assisted by a computerenhanced surgical system. Surg Endosc. 2002;16:1187–91.
- 4. Horgan S, Berger RA, Elli EF, Espat NJ. Robotic-assisted minimally invasive transhiatal esophagectomy. Am Surg. 2003;69:624–6.
- Kernstine KH, DeArmond DT, Karimi M, et al. The robotic, 2-stage, 3-field esophagolymphadenectomy. J Thorac Cardiovasc Surg. 2004;127:1847–9.
- Hashizume M, Konishi K, Tsutsumi N, Yamaguchi S, Shimabukuro R. A new era of robotic surgery assisted by a computer-enhanced surgical system. Surgery. 2002;131(1 Suppl):S330–3.
- Bodner JC, Zitt M, Ott H, et al. Robotic-assisted thoracoscopic surgery (RATS) for benign and malignant esophageal tumors. Ann Thorac Surg. 2005;80:1202–6.
- Suda K, Nakauchi M, Inaba K, Ishida Y, Uyama I. Robotic surgery for upper gastrointestinal cancer: current status and future perspectives. Dig Endosc. 2016;28:701–13.
- van der Sluis PC, Ruurda JP, van der Horst S, et al. Robot-assisted minimally invasive thoraco-laparoscopic esophagectomy versus open transthoracic esophagectomy for resectable esophageal cancer, a randomized controlled trial (ROBOT trial). Trials. 2012;30:230.
- Galvani CA, Gorodner MV, Moser F, et al. Robotically assisted laparoscopic transhiatal esophagectomy. Surg Endosc. 2008;22:188– 95.
- Dunn DH, Johnson EM, Morphew JA, Dilworth HP, Krueger JL, Banerji N. Robot-assisted transhiatal esophagectomy: a 3-year singlecenter experience. Dis Esophagus. 2013;26:159–66.
- Coker AM, Barajas-Gamboa JS, Cheverie J, et al. Outcomes of robotic-assisted transhiatal esophagectomy for esophageal cancer after neoadjuvant chemoradiation. J Laparoendosc Adv Surg Tech A. 2014;24:89–94.
- Sutherland J, Banerji N, Morphew J, Johnson E, Dunn D. Postoperative incidence of incarcerated hiatal hernia and its prevention after robotic transhiatal esophagectomy. Surg Endosc. 2011;25:1526–30.
- van Hillegersberg R, Boone J, Draaisma WA, et al. First experience with robot-assisted thoracoscopic esophagolymphadenectomy for esophageal cancer. Surg Endosc. 2006;20:1435–9.
- 15. Anderson C, Hellan M, Kernstine K, et al. Robotic surgery for gastrointestinal malignancies. Int J Med Robot. 2007;3:297–300.
- Kernstine KH, DeArmond DT, Shamoun DM, Campos JH. The first series of completely robotic esophagectomies with three-field lymphadenectomy: initial experience. Surg Endosc. 2007;21:2285–92.
- Sarkaria IS, Rizk NP, Finley DJ, et al. Combined thoracoscopic and laparoscopic robotic-assisted minimally invasive esophagectomy using a four-arm platform: experience, technique and cautions during early procedure development. Eur J Cardiothorac Surg. 2013;43: e107–15.
- de la Fuente SG, Weber J, Hoffe SE, Shridhar R, Karl R, Meredith KL. Initial experience from a large referral center with roboticassisted lvor Lewis esophagogastrectomy for oncologic purposes. Surg Endosc. 2013;27:3339–47.
- Wee JO, Bravo-Iñiguez CE, Jaklitsch MT. Early experience of robotassisted esophagectomy with circular end-to-end stapled anastomosis. Ann Thorac Surg. 2016;102:253–9.
- Chiu PW, Teoh AY, Wong VW, et al. Robotic-assisted minimally invasive esophagectomy for treatment of esophageal carcinoma. J Robot Surg. 2017;11:193–9.

WILEY- AGS Annals of Gastroenterological Surgery

- Puntambekar SP, Rayate N, Joshi S, Agarwal G. Robotic transthoracic esophagectomy in the prone position: experience with 32 patients with esophageal cancer. J Thorac Cardiovasc Surg. 2011; 142:1283–4.
- Kim DJ, Hyung WJ, Lee CY, et al. Thoracoscopic esophagectomy for esophageal cancer: feasibility and safety of robotic assistance in the prone position. J Thorac Cardiovasc Surg. 2010;139:53–9.
- Cerfolio RJ, Bryant AS, Hawn MT. Technical aspects and early results of robotic esophagectomy with chest anastomosis. J Thorac Cardiovasc Surg. 2013;145:90–6.
- Trugeda S, Fernandez-Diaz MJ, Rodriguez-Sanjuan JC, Palazuelos CM, Fernandez-Escalante C, Gomez-Fleitas M. Initial results of robot-assisted lvor-Lewis oesophagectomy with intrathoracic handsewn anastomosis in the prone position. Int J Med Robot. 2014;10:397–403.
- 25. Suda K, Ishida Y, Kawamura Y, et al. Robot-assisted thoracoscopic lymphadenectomy along the left recurrent laryngeal nerve for esophageal squamous cell carcinoma in the prone position: technical report and short-term outcomes. World J Surg. 2012;36:1608–16.
- Kim DJ, Park SY, Lee S, Kim HI, Hyung WJ. Feasibility of a robotassisted thoracoscopic lymphadenectomy along the recurrent laryngeal nerves in radical esophagectomy for esophageal squamous carcinoma. Surg Endosc. 2014;28:1866–73.
- Hernandez JM, Dimou F, Weber J, et al. Defining the learning curve for robotic-assisted esophagogastrectomy. J Gastrointest Surg. 2013;17:1346–51.
- Sarkaria IS, Rizk NP, Grosser R, et al. Attaining proficiency in robotic-assisted minimally invasive esophagectomy while maximizing safety during procedure development. Innovations (Phila). 2016;11:268–73.
- 29. Boone J, Schipper ME, Moojen WA, et al. Robot-assisted thoracoscopic oesophagectomy for cancer. Br J Surg. 2009;96:878–86.
- 30. Puntambekar S, Kenawadekar R, Kumar S, et al. Robotic transthoracic esophagectomy. BMC Surg. 2015;23:47.
- Cerfolio RJ, Wei B, Hawn MT, Minnich DJ. Robotic esophagectomy for cancer: early results and lessons learned. Semin Thorac Cardiovasc Surg. 2016;28:160–9.
- Park SY, Kim DJ, Yu WS, Jung HS. Robot-assisted thoracoscopic esophagectomy with extensive mediastinal lymphadenectomy: experience with 114 consecutive patients with intrathoracic esophageal cancer. Dis Esophagus. 2016;29:326–32.
- Papenfuss WA, Kukar M, Attwood K, et al. Transhiatal versus transthoracic esophagectomy for esophageal cancer: a 2005-2011 NSQIP comparison of modern multicenter results. J Surg Oncol. 2014;110:298–301.
- 34. Kutup A, Nentwich MF, Bollschweiler E, Bogoevski D, Izbicki JR, Holscher AH. What should be the gold standard for the surgical component in the treatment of locally advanced esophageal cancer: transthoracic versus transhiatal esophagectomy. Ann Surg. 2014;260:1016–22.
- 35. Salem AI, Thau MR, Strom TJ, et al. Effect of body mass index on operative outcome after robotic-assisted Ivor-Lewis esophagectomy: retrospective analysis of 129 cases at a single high-volume tertiary care center. Dis Esophagus. 2017;30:1–7.
- Abbott A, Shridhar R, Hoffe S, et al. Robotic assisted Ivor Lewis esophagectomy in the elderly patient. J Gastrointest Oncol. 2015; 6:31–8.

- Shridhar R, Abbott AM, Doepker M, Hoffe SE, Almhanna K, Meredith KL. Perioperative outcomes associated with robotic lvor Lewis esophagectomy in patient's undergoing neoadjuvant chemoradiotherapy. J Gastrointest Oncol. 2016;7:206–12.
- Hodari A, Park KU, Lace B, Tsiouris A, Hammoud Z. Robot-assisted minimally invasive lvor Lewis esophagectomy with real-time perfusion assessment. Ann Thorac Surg. 2015;100:947–53.
- van der Sluis PC, Ruurda JP, Verhage RJ, et al. Oncologic long-term results of robot-assisted minimally invasive thoraco-laparoscopic esophagectomy with two-field lymphadenectomy for esophageal cancer. Ann Surg Oncol. 2015;22(Suppl 3):S1350–6.
- 40. Park SY, Kim DJ, Do YW, Suh J, Lee S. The oncologic outcome of esophageal squamous cell carcinoma patients after robotassisted thoracoscopic esophagectomy with total mediastinal lymphadenectomy. Ann Thorac Surg. 2017;103:1151–7.
- Eisold S, Mehrabi A, Konstantinidis L, et al. Experimental study of cardiorespiratory and stress factors in esophageal surgery using robot-assisted thoracoscopic or open thoracic approach. Arch Surg. 2008;143:156–63.
- 42. Jeong DM, Kim JA, Ahn HJ, Yang M, Heo BY, Lee SH. Decreased incidence of postoperative delirium in robot-assisted thoracoscopic esophagectomy compared with open transthoracic esophagectomy. Surg Laparosc Endosc Percutan Tech. 2016;26:516–22.
- Weksler B, Sharma P, Moudgill N, Chojnacki KA, Rosato EL. Robotassisted minimally invasive esophagectomy is equivalent to thoracoscopic minimally invasive esophagectomy. Dis Esophagus. 2012;25:403–9.
- Park S, Hwang Y, Lee HJ, Park IK, Kim YT, Kang CH. Comparison of robot-assisted esophagectomy and thoracoscopic esophagectomy in esophageal squamous cell carcinoma. J Thorac Dis. 2016;8:2853–61.
- Clark J, Sodergren MH, Purkayastha S, et al. The role of robotic assisted laparoscopy for oesophagogastric oncological resection; an appraisal of the literature. Dis Esophagus. 2011;24:240–50.
- Ruurda JP, van der Sluis PC, van der Horst S, van Hilllegersberg R. Robot-assisted minimally invasive esophagectomy for esophageal cancer: a systematic review. J Surg Oncol. 2015;112:257–65.
- Qureshi YA, Dawas KI, Mughal M, Mohammadi B. Minimally invasive and robotic esophagectomy: evolution and evidence. J Surg Oncol. 2016;114:731–5.
- Mori K, Yamagata Y, Wada I, Shimizu N, Nomura S, Seto Y. Roboticassisted totally transhiatal lymphadenectomy in the middle mediastinum for esophageal cancer. J Robot Surg. 2013;7:385–7.
- Mori K, Yamagata Y, Aikou S, et al. Short-term outcomes of robotic radical esophagectomy for esophageal cancer by a nontransthoracic approach compared with conventional transthoracic surgery. Dis Esophagus. 2016;29:429–34.

How to cite this article: Seto Y, Mori K, Aikou S. Robotic surgery for esophageal cancer: Merits and demerits. *Ann Gastroenterol Surg.* 2017;1:193–198. <u>https://doi.org/10.1002/</u>ags3.12028