# **Synchronous colon cancer after treatment for** rectal follicular lymphoma: A case report

MAKOTO SAITO<sup>1</sup>, HIROKI EGAMI<sup>2</sup>, TAKASHI KATO<sup>2</sup>, EMI YOKOYAMA<sup>1</sup>, KOH IZUMIYAMA<sup>1</sup>, AKIO MORI<sup>1</sup>, MASANOBU MORIOKA<sup>1</sup>, TAKESHI KONDO<sup>1</sup> and ZEN-ICHI TANEI<sup>3</sup>

<sup>1</sup>Blood Disorders Center and <sup>2</sup>Department of Gastroenterology, Aiiku Hospital, Sapporo, Hokkaido 064-0804; <sup>3</sup>Department of Cancer Pathology, Faculty of Medicine, Hokkaido University, Sapporo, Hokkaido 060-8638, Japan

Received April 25, 2022; Accepted June 1, 2022

DOI: 10.3892/mco,2022.2562

Abstract. Colorectal follicular lymphoma (FL) is rare. In addition, it is even rarer that colon cancer develops synchronously with colorectal lymphoma. The present study reports a case of sigmoid colon cancer that developed 6 months after endoscopic resection of rectal FL. A 71-year-old man with a history of developing mucosa-associated lymphoid tissue lymphoma in his stomach at age 48, right neck region at age 59 (the latter later modified as FL) and lung adenocarcinoma at age 60 now suffers from rectal FL. Endoscopic submucosal dissection (ESD) was performed at our hospital (Aiiku Hospital), and 6 months after the treatment, sigmoid colon cancer was confirmed by colonoscopy for the follow-up study. The patient was successfully curatively resected by ESD plus local resection and has survived without a recurrence for >3 years with no treatment. It was speculated that in the present case, cancer-related genes were changed as a carcinogenic mechanism due to decreased immune function associated with the onset of lymphoma.

# Introduction

According to the definition by Gluckman (1), 'synchronous carcinomas' include carcinomas that present either simultaneously or within six months of identifying the original tumor.

Colorectal lymphoma is rare, with less than 0.5% incidence of all colorectal malignancies (2), and follicular lymphoma (FL) is less common (3). In addition, it is rarer for colorectal cancer to co-occur with colorectal lymphoma synchronously, and there was a report that the estimated incidence is  $\sim 0.0002\%$  (4). The etiology is often unclear, and there is no standard treatment strategy. As histopathological subtypes of malignant

Correspondence to: Dr Makoto Saito, Blood Disorders Center, Aiiku Hospital, Minami 4 Nishi 25, Chuo-ku, Sapporo, Hokkaido 064-0804, Japan

Key words: synchronous cancer, follicular lymphoma, colorectal lymphoma, sigmoid colon cancer

E-mail: ikyoku@aiiku-hp.or.jp

lymphoma with colorectal cancer synchronously, diffuse large B-cell lymphoma (DLBCL) (5), mantle cell lymphoma (6), mucosa-associated lymphoid tissue (MALT) lymphoma (7), and extranodal natural killer/T-cell lymphoma (8) have been reported previously. More recently, it has also been reported in FL (9,10). We report a case of sigmoid colon cancer that was found 6 months after endoscopic resection of rectal FL, was resected curatively and survived for more than 3 years without recurrence.

# Case report

A 71-year-old male patient with diabetes mellitus and hypertension was aware of lower abdominal discomfort and underwent colonoscopy at a nearby hospital (Otaru General Hospital, Otaru, Japan). A neoplastic lesion was found in his rectum, and a biopsy suggested malignant lymphoma, so he was referred to our hospital. This patient has a medical history described below (Fig. 1). In June 1995 (at the age of 48), this patient underwent a total gastrectomy with primary gastric MALT lymphoma at another hospital (Otaru Kyokai Hospital, Otaru, Japan). In April 2006 (at the age of 59), a tumor developed at the hard palate, right parotid gland and right submandibular lymph nodes. A biopsy was performed at the department of otorhinolaryngology in Hokkaido University Hospital (Sapporo, Japan), and the pathological diagnosis was consistent with MALT lymphoma. This patient received chemotherapy [3 cycles of rituximab + THP-COP (cyclophosphamide, pirarubicin, vincristine and prednisone)] and radiation (40 Gy) at our hospital and was evaluated for complete remission (CR). The following year, September 2007 (at the age of 60), lung cancer (2 cm in size, poorly differentiated adenocarcinoma) was found during his regular follow-up, and curative resection was performed at our hospital. After that, the visit to our hospital was discontinued.

In April 2018 (at the age of 71), he was admitted to our hospital for the first time in 11 years and re-examined the colonoscopy. As a finding, a flat elevated lesion with a diameter of ~2 cm was confirmed in the rectum (Fig. 2), and endoscopic submucosal dissection (ESD) was performed for the purpose of complete biopsy. Histopathologically, a dense collection of small lymphocytes with positive CD20, mainly from the lamina propria to the submucosa, was confirmed (Fig. 3). The

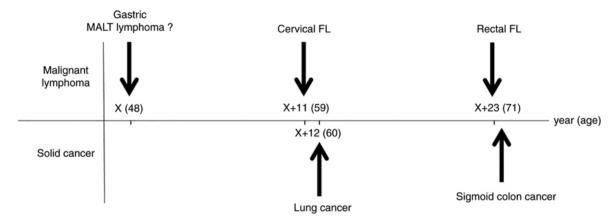

Figure 1. Clinical course. MALT, mucosa-associated lymphoid tissue, FL, follicular lymphoma; X, 1995.

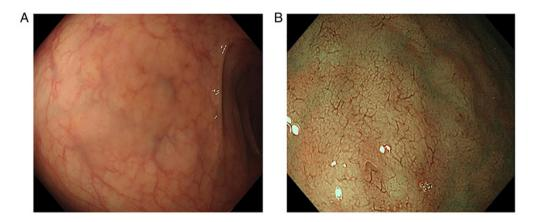

Figure 2. Endoscopic findings of rectal lesions. (A) A flat elevated lesion with a diameter of  $\sim$ 2 cm was observed, in which the image of blood vessels was unclear. (B) In the narrow-band imaging, the microvasculature of the mucosal surface was increased, some vessels were dilated, and the shape looked heterogeneous.

pathological diagnosis was consistent with FL equivalent to Grades 1-2. *IgH/BCL2* was positive (86.1%) in fluorescence in situ hybridization (FISH), confirming the diagnosis of this patient as FL. On the other hand, a tumor in the cervical region 12 years previously was also positive for *IgH/BCL2* in FISH, and the diagnosis was corrected as FL rather than MALT lymphoma. The specimen of gastric lymphoma 23 years ago was no longer left, and its histopathological details were unknown. Regarding this time, small lymph nodes near the lower esophagus and in the diaphragmatic leg were accumulated on the positron emission tomography (PET)-CT (standardized uptake value max 3, not shown), and they were consistent with FL lesions. Rituximab monotherapy was administered 3 times every 2 months, but the treatment was terminated, because he had to continue his daily work.

The patient occasionally continued to have lower abdominal discomfort. In October 2018, a follow-up colonoscopy 6 months after the above endoscopic procedure confirmed a 15-20 mm flat elevated lesion in the sigmoid colon (Fig. 4). A pathological diagnosis of colon cancer was made by biopsy. No abnormalities except for the lymph nodes mentioned above were found on CT, and ESD was performed to completely resect the lesion as stage I colon cancer. Histopathologically, the tumor infiltrated the submucosa, and well-differentiated

adenocarcinoma was predominant, but some components of mucinous carcinoma were found (Fig. 5). Mucus components were found in the vertical stump, and additional local resection was performed at a later date. However, no residual tumor was observed, and as a result, it was determined that the tumor was almost resected endoscopically. After more than 3 years with no treatment, and now at the age of 75, the patient can lead a normal daily life with no recurrence of both colorectal lymphoma and cancer.

# Discussion

As a subtype of FL, it was referred to as 'duodenal-type FL' in the revised 4th edition (11). Epidemiologically, D-FL has been recognized as a rare entity that accounts for  $\sim$ 4% of primary gastrointestinal lymphomas (12). Colorectal involvement of FL is thought to be even less frequent in cases of FL (3). Takata *et al* reported that only 4%, that is, 5 cases, originated from the large intestine (cecum 2, colon 1, rectum 2) among the 125 cases of intestinal FL (13).

In the past, two patients developed FL and adenocarcinoma synchronously in the large intestine (9,10). Both cases were collision tumors that developed in the right large intestine (cecum and hepatic flexure). One patient died of rapid

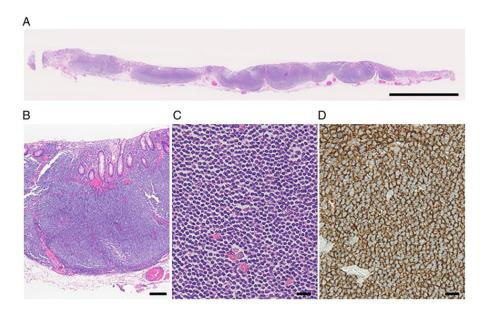

Figure 3. Histopathological findings of excised specimens. (A) Loupe status (Scale bar, 5 mm). (B) Proliferation of lymphoid follicles was observed from the lamina propria to the submucosa (scale bar, 200  $\mu$ m). (C) A dense collection of small lymphocytes was observed (scale bar, 200  $\mu$ m). (D) CD20 immunostaining. The lymphocytes were strongly positive (scale bar, 20  $\mu$ m). Panels A-C were stained using hematoxylin and eosin.

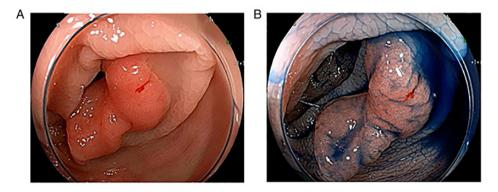

Figure 4. Endoscopic findings of sigmoid colon lesion. (A) Normal observation. (B) After dyeing with indigocarmine. The tumor was laterally spread with a diameter of 15-20 mm, and was a non-granular, reddish, flat-elevated lesion.

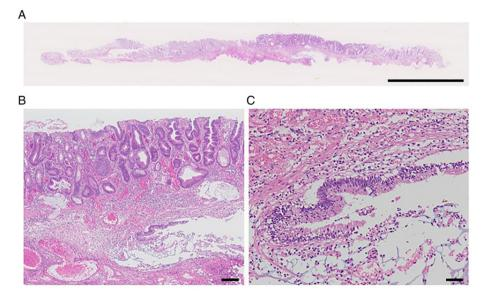

Figure 5. Histopathological findings of excised specimens. (A) Loupe status (Scale bar, 5 mm). (B) Tumor cells had slightly more atypia than adenomas and had infiltrated into submucosal tissue (scale bar, 200  $\mu$ m). (C) Tumor cells were floating in the abundant mucus component in the submucosa (scale bar, 50  $\mu$ m). Panels A-C were stained using hematoxylin and eosin.

progression of FL after treatment with FOLFOX chemotherapy (folinic acid, fluorouracil and oxaliplatin) for adenocarcinoma with a predominant tumor volume (9). The other case was carcinoma in adenoma with FL (10). In our case, the initial colonoscopy diagnosed with rectal FL could have overlooked this sigmoid colon cancer; in particular, precancerous mucosal changes may have already existed. This is the first report of a case in which colorectal FL and adenocarcinoma were resected at an early stage.

After the diagnosis of this rectal FL was confirmed, it became clear that the lymphoma in the cervical region that was treated as MALT lymphoma 11 years previously was actually FL. Meanwhile, the patient underwent total gastrectomy for primary gastric lymphoma 23 years previously. Regarding the treatment of gastric MALT lymphoma, in 1995, it was allowed to be treated by surgical resection instead of Helicobacter pylori eradication, and sometimes by total gastrectomy for the multiple and/or spreading lesions. However, gastric MALT lymphoma at that time may actually have been FL. In either case, our patient had a long-term recurrence of indolent lymphoma from 48 years of age for 23 years in other regions approximately every 10 years and had two solid cancers (lung and colon) in the short term, only six months to one year after the onset of lymphoma. We hypothesize that curative resection of these cancers was possible because we were able to detect them at an early stage by closely following up on the lymphomas. Indolent B-cell lymphoma has repeatedly recurred in different regions without transformation to DLBCL over numerous years. It can be inferred that some of this patient's immunosurveillance mechanisms may be failing. Moreover, a definitive relationship between the onset of lymphoma and carcinoma has not been established. It may be a coincidence that FL and adenocarcinoma developed in the same large intestine synchronously. It is unlikely that administration of rituximab monotherapy after endoscopic excision of lymphoma induced carcinogenesis. According to Haddadi et al, the development of lymphoma may accelerate malignant changes in existing precancerous lesions (14).

This study has several limitations. Firstly, the cervical tumor at age 59 was FL, not MALT Lymphoma. However, since both are in the category of indolent lymphomas, the delay in diagnosis at that time is not considered to have had a negative effect on the subsequent clinical course. Secondly, there is a lack of data related to carcinogenesis, such as immune function at the onset of sigmoid colon cancer, especially natural killer cell activity, or CD8/regulatory T-cells (Treg). In our case, it is speculated that lymphoma developed due to immune dysfunction, such as proliferation of Treg, which may have led to the activation of oncogenes or the inactivation of tumor suppressor genes in the precancerous component.

In conclusion, a patient who was first affected 23 years previously and repeatedly developed indolent lymphoma in another region approximately every 10 years suffered from rectal FL this time. Six months after endoscopic resection, he had sigmoid colon cancer. As a mechanism of this carcinogenesis, it was speculated that the genes involved in cancer development were changed due to the decrease in immune function associated with the onset of lymphoma.

#### Acknowledgements

Not applicable.

# **Funding**

No funding was received.

# Availability of data and materials

All data generated or analyzed during this study are included in this published article.

#### **Authors' contributions**

HE and TK were involved in endoscopic procedure, and ZIT was involved in the pathological procedure. MS and HE confirm the authenticity of all the raw data. MS, HE, TK, EY, KI, AM, MM, TK and ZIT made substantial contributions to conception and design, acquisition of data or analysis and interpretation of data; took part in drafting the article or revising it critically for important intellectual content; gave final approval of the version to be published; and agree to be accountable for all aspects of the work.

# Ethics approval and consent to participate

This study was conducted in accordance with the World Medical Association Declaration of Helsinki, and the Aiiku Hospital Clinical Research Review Board does not require ethical approval for reporting a case report.

# Patient consent for publication

Written informed consent was obtained from the patient for publication of this case report and the accompanying images.

# **Competing interests**

The authors declare that they have no competing interests.

# **Authors' information**

Dr Makoto Saito, ORCID: 0000-0002-2683-9475.

# References

- 1. Gluckman JL, Crissman JD and Donegan JO: Multicentric squamous-cell carcinoma of the upper aerodigestive tract. Head Neck Surg 3: 90-96, 1980.
- Zighelboim J and Larson MV: Primary colonic lymphoma. Clinical presentation, histopathologic features, and outcome with combination chemotherapy. J Clin Gastroenterol 18: 291-297, 1994.
- 3. LeBrun DP, Kamel OW, Cleary ML, Dorfman RF and Warnke RA: Follicular lymphomas of the gastrointestinal tract. Pathologic features in 31 cases and bcl-2 oncogenic protein expression. Am J Pathol 140: 1327-1335, 1992.
- 4. Barron BA and Localio SA: A statistical note on the association of colorectal cancer and lymphoma. Am J Epidemiol 104: 517-522, 1976.
- 5. Wang W and Li P: Coexistence of colon adenocarcinoma, diffuse large B-cell lymphoma, and myelodysplastic syndrome: A case report. Medicine (Baltimore) 98: e16742, 2019.

- 6. Padmanabhan V and Trainer TD: Synchronous adenocarcinoma and mantle cell lymphoma of the colon. Arch Pathol Lab Med 127: E64-E66, 2003.
- 7. Wagle SD, Mohandas KM, Vazifdar KF, Dhir V, Swaroop VS, Jagannath P and Desouza LJ: Synchronous adenocarcinoma and lymphoma of the colon. Indian J Gastroenterol 16: 28-29,
- 8. Tseng CE, Shu TW, Lin CW and Liao KS: Synchronous adenocarcinoma and extranodal natural killer/T-cell lymphoma of the colon: A case report and literature review. World J Gastroenterol 19: 1850-1854, 2013.
- 9. Kus T, Aktas G, Kalender ME, Sari I, Ulker E and Camci C: Collision tumor consisting of primary follicular lymphoma and adenocarcinoma in the cecum: A case report and literature review. Oncol Lett 11: 2801-2805, 2016.
- 10. Lin YS, Hamilton AER, Henderson C and Farzin M: Tiny but mighty: Collision tumor of a superficial adenocarcinoma arising from a tubulovillous adenoma with associated low-grade follicular lymphoma. Int J Surg Pathol 29: 759-763, 2021.

- 11. Jaffe ES, Harris NL, Swerdlow SH, Ott G and Nathwani BN: Follicular lymphoma. In: WHO Classification of Tumours of Haematopietic and Lymphoid Tissues. Revised 4th edition. IARC Press, Lyon, pp266-277, 2017.

  12. Marks E and Shi Y: Duodenal-Type follicular lymphoma: A
- clinicopathologic review. Arch Pathol Lab Med 142: 542-547,
- 13. Takata K, Okada H, Ohmiya N, Nakamura S, Kitadai Y, Tari A, Akamatsu T, Kawai H, Tanaka S, Araki H, et al: Primary gastrointestinal follicular lymphoma involving the duodenal second portion is a distinct entity: A multicenter, retrospective analysis in Japan. Cancer Sci 102: 1532-1536, 2011.
- 14. Haddadi S, Touati R, Graidia N, Ourdane R, Yahia-Messaoud Y and Namaoui Y: Synchronous adenocarcinoma and marginal zone B-cell lymphoma of the colon. A case report. Int J Surg Case Rep 84: 106025, 2021.



This work is licensed under a Creative Commons International (CC BY-NC-ND 4.0) License.