# Primary lung adenocarcinoma with breast metastasis harboring the EML4-ALK fusion: A case report

WENWEN ZHANG<sup>1\*</sup>, YU ZHANG<sup>1\*</sup>, LEI ZHOU<sup>1</sup>, NA TAN<sup>2</sup>, YUJU BAI<sup>1</sup> and SHIYUN XING<sup>1</sup>

<sup>1</sup>Department of Oncology, The Second Affiliated Hospital of Zunyi Medical University; <sup>2</sup>Department of Pathology, Affiliated Hospital of Zunyi Medical University, Zunyi, Guizhou 563000, P.R. China

Received January 31, 2024; Accepted April 3, 2024

DOI: 10.3892/ol.2024.14409

Abstract. Pulmonary adenocarcinoma with breast metastasis is rarely encountered in clinical practice. Therefore, precise clinical diagnosis of patients with this disease is crucial when selecting subsequent treatment modalities and for overall prognosis assessment. The present study reported on a case of lung cancer with breast metastasis harboring the EML4-ALK fusion. The patient was initially diagnosed with triple-negative breast cancer with lung metastasis, but comprehensive breast cancer treatment was ineffective. Reevaluation of the patient's condition via lung biopsy revealed primary lung adenocarcinoma. In addition, the results of genetic testing revealed the EML4-ALK fusion protein in both lung and breast tissues. After treatment with ALK inhibitors, the patient's symptoms improved rapidly. This case highlights the prolonged diagnostic journey from presentation with a breast mass to ultimately being diagnosed with lung cancer with breast metastasis, underscoring the critical need for heightened awareness among clinicians regarding the possibility of rare metastatic patterns. Timely identification of lung cancer with breast metastasis, facilitated by comprehensive genetic testing, not only refines treatment decisions but also emphasizes the importance of interdisciplinary collaboration in navigating complex clinical scenarios. Such insight contributes to the ongoing development of personalized cancer care that guides clinicians toward more effective and tailored therapeutic strategies for patients with similar diagnostic challenges.

*Correspondence to:* Mr. Yuju Bai or Mrs. Shiyun Xing, Department of Oncology, The Second Affiliated Hospital of Zunyi Medical University, Intersection of Xinlong Avenue and Xinpu Avenue, Xinpu New District, Zunyi, Guizhou 563000, P.R. China E-mail: byj6618@163.com E-mail: xingshiyunfsy@163.com

#### \*Contributed equally

*Key words:* breast metastasis, EML4-ALK fusion, immunohistochemistry, next-generation sequencing

# Introduction

According to American Cancer Society estimates of cancer data, primary lung cancer ranked second in incidence and first in mortality in 2023, with distant metastasis being a major contributor to the high fatality rate (1). Lung cancer commonly metastasizes to the brain, bones, adrenal glands and liver; however, metastasis in the breast is relatively uncommon. According to clinical and autopsy findings (2), only 0.5-1.2 and 1.7-6.6% of malignant tumors metastasize to the breast, respectively. Given that breast cancer is the most common cancer type in women and considering the lack of specific features in imaging examinations that can be used to distinguish primary from metastatic tumors (3), patients with lung cancer breast metastasis are often misdiagnosed as having primary breast cancer, leading to erroneous treatment strategies. Immunohistochemistry (IHC) combined with next-generation sequencing (NGS) can increase diagnostic accuracy and provide crucial insight into disease treatment and etiology. Furthermore, NGS has become a powerful tool for diagnosis in challenging cases (4).

The rate of anaplastic lymphoma kinase (ALK) gene mutation in primary lung cancer is ~3-5%, with the EMAP like 4 (EML4)-ALK fusion being the most common anomaly. ALKis an important target for targeted lung cancer therapy. With ongoing research into the molecular mechanisms of tumors and advancements in clinical trials of targeted drugs, various ALK tyrosine kinase inhibitors (TKIs) have proven to be effective treatments for patients with ALK fusion-positive lung cancer; these treatments have provided significant clinical benefits (5-7).

The present study reported on a rare case in which a patient was diagnosed with primary lung adenocarcinoma with breast metastasis through IHC and genomic analysis. The *EML4-ALK* fusion was confirmed, and *ALK* TKI treatment prolonged patient survival. With this case, challenges in accurate diagnosis and treatment were encountered and showcased. Due to the low frequency of breast metastasis in patients with lung cancer and the potential for misdiagnosis, imaging and IHC have certain limitations. Comprehensive genomic testing holds significant importance for identifying effective therapeutic strategies for patients, which can extend progression-free survival, alleviate symptoms and improve the overall quality of life. Furthermore, the present findings

provide evidence that shows the effectiveness of *ALK* TKIs in the treatment of patients with *EML4-ALK* fusion-positive lung cancer. The outcome for this patient suggests the need for more targeted and personalized therapeutic approaches in similar cases.

# **Case report**

A 42-year-old non-smoking female sought medical attention at the Affiliated Hospital of Zunyi Medical University (Zunyi, China) in March 2020 due to a palpable and painful lump in the left breast. Breast MRI revealed multiple nodules in the left breast and axilla. Pathologists described the microscopic characteristics of the H&E-stained sections as follows: Tubular structures were observed; the nuclei of the cancer cells were generally enlarged, with variability in size and shape, including the formation of small nucleoli; and mitotic figures were present. According to the Nottingham grading system (8), the evaluation indicated 3 points for tubular formation, 2 points for nuclear grade and 1 point for mitotic count, resulting in a total of 6 points, indicating grade II (moderately differentiated). IHC (9) was performed on a BOND-MAX Fully Automated IHC and ISH Staining System (Leica Microsystems, GmbH). The ready-to-use primary antibodies, including CK5/6 (cat. no. GT243802), P120 (cat. no. GT209902), CK7 (cat. no. GT244602), E-cadherin (cat. no. GT210702), TTF-1 (cat. no. GT218002), Ki-67 (cat. no. GM724002) and p63 (cat. no. GT253202), were all purchased from Gene Tech Co., Ltd. The secondary antibody and the chromogenic system were included as part of the instrument's kit. IHC revealed negative expression of estrogen receptor (ER), progesterone receptor (PR), human epidermal growth factor receptor (HER)2 and cytokeratin (CK)5/6, but positive expression of P120, CK7, E-cadherin, thyroid transcription factor (TTF)-1 and Ki-67; there was also no p63 expression in tumor-associated myoepithelial cells (Fig. 1A-F). No evidence of metastasis was found in the lymph nodes. The pathologist was initially unaware of the lung nodules, the histological features of the breast specimens were consistent with those of primary breast cancer and TTF-1 positivity was not a concern among the pathologists. Subsequent imaging studies, including chest CT and brain MRI, revealed nodules in the lungs and intracranial regions (Fig. 2A-C). However, the pathologists were not able to distinguish between metastatic breast carcinoma and primary breast carcinoma morphologically. Then, considering the absence of respiratory symptoms in the patient, the greater number and size of breast nodules compared to lung nodules and the 40% occurrence rate of lung metastases in triple-negative breast cancer patients (10), clinicians ultimately diagnosed the patient with triple-negative infiltrating breast cancer (T1N0M1, stage IV) with pulmonary and intracranial metastases following discussions among pathologists and clinicians. Systemic chemotherapy was recommended, but the patient declined and opted for an alternative Traditional Chinese Medicine-based antitumor treatment, which the patient self-administered (details not disclosed).

In August 2020, the patient experienced aggravated symptoms, including lower back pain, without cough. Chest and abdominal CT scans, along with cranial MRI, indicated enlargement of the lesions when compared to previous assessments (Fig. 3A and B). The newly identified metastatic sites included the 8th thoracic vertebra and the 4th lumbar vertebra (Fig. S1A and B), as well as liver metastases (Fig. 3C). Breast ultrasound revealed enlargement of the left breast nodule and emergence of a new nodule in the right breast. Considering the progression of the disease, the patient was referred to the Second Affiliated Hospital of Zunyi Medical University (Zunyi, China). Based on the breast pathology results, following the guidelines for stage IV breast cancer, a salvage chemotherapy regimen comprising taxanes and anthracyclines was initiated [intravenous paclitaxel (albumin-bound) 400 mg + epirubicin 120 mg]. Palliative radiotherapy was administered to alleviate symptoms at the metastatic lesion in the 4th lumbar vertebra.

After the second round of chemotherapy in October 2020, the patient was reevaluated using imaging. The breast and pulmonary lesions showed no significant changes, but increases in the size and number of metastatic tumors were observed in the intracranial and hepatic regions (Fig. 3D-F). A new metastatic lesion in the left scapula was also identified (Fig. S2). Treatment response was assessed and determined as progressive disease according to the Response Evaluation Criteria in Solid Tumors criteria 1.1 (11). Concurrently, the patient experienced severe headaches, prompting palliative whole-brain radiotherapy. Due to the ineffectiveness of breast cancer treatment regimens, the possibility of primary lung cancer with breast metastasis was suspected, and local anesthesia-assisted biopsy of the right lower lung nodule was performed. After examination of the histological features of the specimen, the pathologists were inclined to diagnose the patient with primary lung adenocarcinoma. The ready-to-use antibody reagents for GCDFP-15 (cat. no. GT204902), GATA3 (cat. no. GT218702) and Napsin-A (cat. no. GT218502) were also purchased from Gene Tech Co., Ltd. IHC results indicated positivity for CK7, TTF-1 and Ki-67 but negativity for Napsin-A, ER, PR, HER2, gross cystic disease fluid protein 15 (GCDFP-15) and GATA binding protein 3 (GATA3) (Fig. 4A-G). Further lung tissue detection assays were performed using the Multi-Mutation Gene Diagnostic Kit (Amoy Diagnostics, Co., Ltd.). Using ADx-ARMS® technology, lung tissue DNA was analyzed for EGFR mutations, and ALK and ROS1 gene fusions were evaluated in RNA samples via reverse transcription PCR (12). The results revealed an EML4-ALK mutation, but the specific fusion type could not be determined. This evidence suggested that the lung was the primary site, and clarification was needed to determine whether the breast lesion was primary or metastatic. Previous breast tissue samples were sent to the College of American Pathologists and Clinical Laboratory Improvements Amendments accredited central laboratory at Nanjing Geneseeq Technology, Inc. for analysis. A customized xGen lockdown probe panel (Integrated DNA Technologies) was used for targeted enrichment of 425 predefined genes. The enriched libraries were sequenced on HiSeq 4000 NGS platforms (Illumina, Inc.) (13) to coverage depths of at least x100 and x300 after removing PCR duplicates for tumor and normal tissue, respectively. The results confirmed EML4-ALK fusion (E18:A20). In addition, mutations in breast cancer susceptibility genes, including GATA3, BRCA1, BRCA2, tumor protein 53 and partner and localizer of BRCA2 (PALB2), were negative. Furthermore, the pathologist observed no microacinar

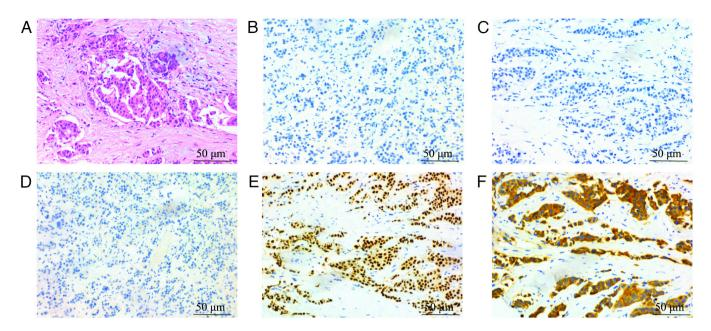

Figure 1. Pathological and IHC findings after breast nodule biopsy. (A) H&E staining revealed Grade I nonspecial invasive carcinoma. (B-D) IHC for (B) progesterone receptor, (C) estrogen receptor and (D) human epidermal growth factor receptor-2 revealed negative results. (E) IHC for thyroid transcription factor-1 showed strong nuclear positivity. (F) IHC for cytokeratin-7 showed strong cytoplasmic positivity. The magnification is x200 in all images (scale bars, 50  $\mu$ m). IHC, immunohistochemistry.

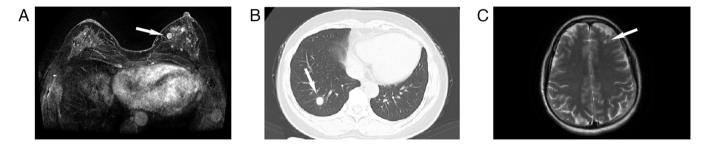

Figure 2. Radiological images at initial diagnosis. (A) Breast MR image revealing multiple irregular masses in the lower inner quadrant of the left breast, with the larger mass measuring  $\sim$ 16x10 mm (arrow). (B) Chest CT image showing multiple nodules in both lungs, with the larger nodule located in the right lower lobe (arrow), measuring  $\sim$ 14x13 mm. (C) Brain MR image showing nodules located on the left frontal lobe (arrow), with a diameter of  $\sim$ 6 mm. CT, computed tomography; MR, magnetic resonance.

structures or signet ring tumor cells in the histology images of the breast and lung tissue specimens (Figs. 1A and 4A). The combined IHC and genetic test results for both the lung and breast tissue samples were comprehensively assessed and it was determined that the patient had right lower lung adenocarcinoma T1bN3M1c-stage IVB (according to the 8th edition of the American Joint Committee on Cancer staging manual) (14) with the *EML4-ALK* fusion. The subsequent treatment plan involved *ALK*-TKI targeted therapy.

Oral treatment with crizotinib capsules [250 mg per os (PO) twice daily] was initiated in November 2020, and remarkably, this targeted therapy demonstrated significant efficacy. The primary lung lesion and other metastatic lesions consistently decreased in size at 6 months post-treatment initiation (Fig. 5A-F). However, after 9 months of targeted therapy, there was an indication of increased lesions in the brain, although no clinical symptoms were reported. The right lower lobe nodule continued to shrink and the other lesions remained stable in size (Fig. 5G-I). During treatment, the patient's quality of life was assessed using a scale developed by the European Organisation for Research and Treatment of Cancer (EORTC), the EORTC QLO-C30 (V3.0) (15). This tool, known for its reliability and validity, covers the essential aspects of health-related quality of life and is suitable for all cancer patients. The results indicated that during the 9 months of crizotinib treatment, the patients' quality of life improved compared to that during the radiotherapy and chemotherapy periods. Specifically, improvements were observed in physical functioning (daily activities, walking, etc.), role functioning, emotional functioning (anxiety, worry, irritability, depression), social functioning and overall health status. However, no significant differences were observed in terms of fatigue, pain or nausea/vomiting. After approximately one year of treatment, the patient's condition deteriorated and she presented with bilateral lower limb numbness and motor abnormalities. MRI revealed multiple new metastases in the cervical and thoracic spinal cord (Fig. 6A-C). Despite no significant changes in the primary lung lesion or other metastatic lesions, disease progression was considered. In November 2021, the patient commenced oral treatment with second-generation ALK-TKI

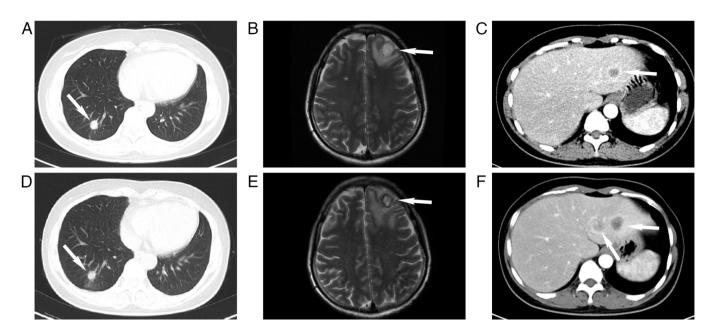

Figure 3. Radiological images of the patient before and after chemoradiotherapy. Before chemotherapy in August 2020: (A) Chest CT image showing the larger nodule, measuring  $\sim$ 15x13 mm and located in the right lower lung lobe (arrow); this finding was similar to that observed in the patient's scans from March 2020. (B) Brain MR image showing a 17x19-mm round lesion in the left frontal lobe (arrow). (C) Abdominal CT image revealing a newly developed round low-density lesion in the left lobe of the liver (arrow) measuring  $\sim$ 16 mm. After chemotherapy in October 2020: (D) Chest CT image showing the nodule in the right lower lobe of the lung (arrow) showed no changes compared to that before therapy. (E) Brain MR image showing the lesion in the left frontal lobe (arrow) was slightly smaller than before, with surrounding edema. (F) Abdominal CT image showing multiple liver lesions of varying sizes and round shapes (arrow), with the larger lesion measuring  $\sim$ 20 mm, and increasing in number and size compared to those before chemotherapy. CT, computed tomography; MR, magnetic resonance.

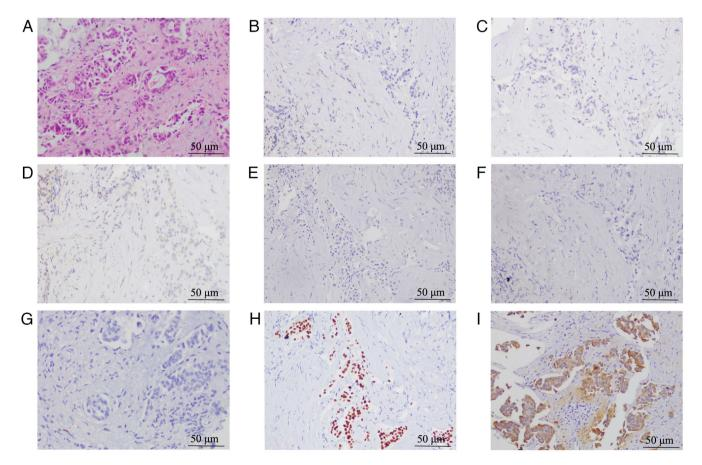

Figure 4. Pathology and immunohistochemical findings of lung nodule biopsy samples. (A) H&E staining revealed a primary adenocarcinoma. (B-G) IHC for (B) progesterone receptor, (C) estrogen receptor, (D) human epidermal growth factor receptor-2, (E) gross cystic disease fluid protein 15, (F) GATA binding protein 3 and (G) Napsin-A; all results were negative. (H) IHC for thyroid transcription factor-1 revealed strong nuclear positivity. (I) IHC for cytokeratin-7 showed strong cytoplasmic positivity. The magnification is x200 in all images (scale bars, 50  $\mu$ m). IHC, immunohistochemistry.

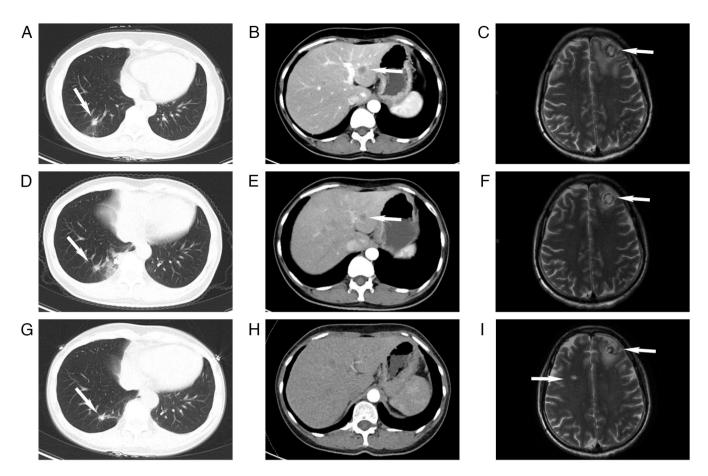

Figure 5. Patient imaging after targeted therapy. After oral administration of crizotinib for 1 month, (A) Chest CT image showing the right lower lobe nodule (arrow) had decreased in size to  $\sim$ 14x11 mm. (B) Abdominal CT image showing a reduction in the size of the left hepatic lobe nodule (arrow), with a diameter of  $\sim$ 14 mm. (C) Brain MR image showing the left frontal lobe lesion (arrow) no significant change. After oral administration of crizotinib for 3 months, (D) Chest CT image showing the right lower lobe nodule (arrow) had decreased in size to  $\sim$ 12x11 mm. (E) Abdominal CT image showing the left hepatic lobe nodule (arrow) was reduced in size, with a diameter of  $\sim$ 10 mm. (F) Brain MR image showing the left frontal lobe lesion (arrow) no significant change. After oral administration of crizotinib for 9 months, (H) chest CT image showing a further reduction in the size of the right lower lobe nodule (arrow), with resulting size of  $\sim$ 8x9 mm. (I) Abdominal CT image showing the left hepatic lesion had disappeared. (G) Brain MR image showing a slight increase in the number of lesions in the bilateral parietal lobes (arrow). CT, computed tomography; MR, magnetic resonance.

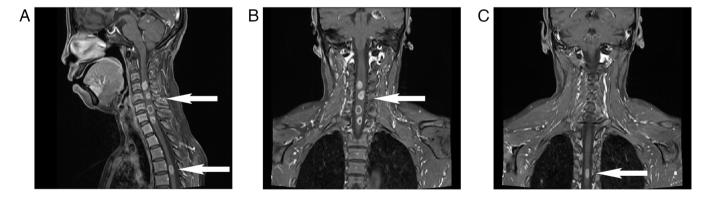

Figure 6. Progression imaging of the neck and thoracic spine in November 2021. (A) T2-weighted sagittal MR images revealed multiple nodules within the cervical and thoracic spinal cords (arrows). (B) T2-weighted coronal MR images showing multiple nodules within cervical spinal cords (arrow). (C) T2-weighted coronal MR images showing a nodule within thoracic spinal cords (arrow). MR, magnetic resonance.

ceritinib capsules (450 mg PO once a day) for targeted therapy. Palliative radiotherapy was administered to the cervical spine and lumbar vertebrae. During radiotherapy, the patient's quality of life gradually decreased, mainly manifested as decreases in physical functioning (sensory disturbances in both lower limbs, urinary and fecal incontinence) and overall health status (Grade III bone marrow suppression, fatigue and severe pain). Consequently, radiotherapy was temporarily stopped and the patient was discharged to continue oral ceritinib treatment. Subsequent telephone follow-ups were performed twice, at 1 and 2 months after discharge, with a total survival period of 22 months and 26 days (the starting point was the date of the patient's first visit to the hospital).

# Discussion

Primary lung adenocarcinoma is a common malignancy with a high mortality rate, and the occurrence of distant metastasis is the most critical factor that impacts clinical treatment and prognosis. Breast metastasis is uncommon in lung adenocarcinoma, and the incidence of metastasis in the breast from non-mammary sources is estimated to not exceed 2% (16). Accurately distinguishing between primary breast cancer and metastatic breast cancer poses a significant challenge.

A clear distinction between primary and secondary tumors is crucial for clinical treatment decision-making and prognostic assessment. Differential diagnosis is challenging to achieve through imaging methods alone, but IHC provides valuable insight. In previous case reports (17-19), IHC was commonly used to determine the tumor origin, which is consistent with the initial diagnostic approach for the patient of the present study. TTF-1 and Napsin-A are robust biological markers for lung adenocarcinoma; they are expressed in ~80% of cases but are rarely expressed in other cancers. The combined use of TTF-1 and Napsin-A promotes the accurate identification of metastatic adenocarcinoma originating from the lungs. HER2, ER, PR, GATA3 and GCDFP-15 are key and characteristic IHC markers for breast cancer. ER and PR are expressed in  $\sim 80$  and 60% of primary breast cancers, respectively (20). GATA3 and GCDFP-15 are recently confirmed markers with high sensitivity in primary breast cancer and are expressed in 67-95 and 60% of cases, respectively (21). These markers are rarely expressed in lung adenocarcinoma and can, to a certain extent, assist in making a diagnosis and differential diagnosis.

However, IHC results lack 100% sensitivity and specificity, and although rare, TTF-1 positivity can occur in patients with primary breast cancer (22). Of note, there are certain differences between the present case and previously reported cases. First, Wang et al (23) integrated data of 7 patients with primary lung cancer breast metastasis and proposed that the combination of TTF-1 and Napsin-A can provide the greatest benefit in clinical practice, suggesting that metastatic breast nodules typically present unilaterally without pain. Ji et al (24) reported two cases of lung adenocarcinoma breast metastasis in which the diagnosis primarily relied on medical history and IHC results, and both patients had a history of lung cancer. In the case of the current study, the patient presented with painful breast nodules as the initial symptom, with breast nodules larger than the pulmonary lesion and no history of lung cancer, thus leading to clinicians' confusion. In addition, Ali et al (25) analyzed 12 cases of non-small cell lung cancer (NSCLC) breast metastasis, 5 of which were initially misinterpreted by pathologists as primary breast cancer (PBC). Distinguishing poorly differentiated lung adenocarcinoma from triple-negative PBC is morphologically challenging, as indicated by their study. Initially, the breast specimen in the present case suggested moderately differentiated adenocarcinoma, and upon learning about the patient's pulmonary nodules, pathologists should have been alerted, prompting further testing for GCDFP-15 or GATA3, as these markers may indeed be expressed in PBC. Furthermore, relying solely on TTF-1 results lacks a certain degree of reliability. In the present case, due to the negative expression of Naspin-A in the lung specimen and the positive expression of TTF-1, in combination with the fact that triple-negative breast cancer is more prone to metastasis compared to other types of breast cancer, it may be reasoned that relying solely on TTF-1 positivity is insufficient to support the diagnosis of primary lung cancer metastasizing to the breast. Initially, chemotherapy with paclitaxel was employed, which is also a frontline chemotherapy drug for lung adenocarcinoma. However, after 2 cycles of treatment, the pulmonary nodules did not shrink, adding to the clinical confusion in terms of diagnosis and treatment.

Genetic testing can assist in addressing this dilemma; it may be used to understand whether a patient carries susceptibility gene mutations for cancer to help confirm diagnostic suspicions and to determine whether the tumor may be sensitive to certain drugs, thus further guiding precise treatment and extending patient survival. As demonstrated in the present case, conducting additional genetic testing on both breast and lung tissue samples did not only provide useful information regarding the ALK mutation, allowing the patient to benefit from targeted therapy, but also demonstrated that the patient tested negative for susceptibility gene mutations associated with breast cancer. This method further strengthens our ability to accurately diagnose patients and guide anticancer treatment. Of note, as NGS is rarely used for primary breast cancer and previous reports seldom utilize NGS to aid in diagnosis, the breast biopsy specimen was not immediately sent for genetic testing at initial diagnosis. However, in similar cases in the future, when the patient is unwilling to clarify the nature of lung lesions, sending breast specimens for NGS may provide more treatment options for patients, leading to prolonged survival. In the future, if a patient presents with both lung and breast lesions, particularly if the breast tumor is triple-negative, regardless of the size of the lesion or the presence of respiratory symptoms, further clarifying the nature of the lung lesion is advisable. If the patient is unwilling to clarify the nature of the lung lesions, breast specimens should be sent for NGS. This approach may offer patients more treatment options and reduce the risk of misdiagnosis.

In the present study, the ARMS-PCR method was utilized to analyze lung specimens and the results revealed the EML4-ALK fusion. Unfortunately, due to the use of PCR for testing lung tissue specimens, it was not possible to determine the type of EML4-ALK variant. With respect to the breast biopsy specimens, 425-panel NGS was performed and the results indicated that the EML4-ALK fusion gene was present (E18:A20). The EML4-ALK fusion gene has been conclusively identified as a characteristic gene in NSCLC. In a study by Fukuyoshi et al (26), 90 patients with breast cancer were assessed, although the EML4-ALK fusion was not detected. Another study (27) reported that in comprehensive genomic analyses, ALK fusions/rearrangements were identified in ~0.5-0.8% of cancers (28,29). Specifically, among patients with NSCLC, the prevalence of ALK fusions/rearrangements exceeds 3%, while the frequency of ALK fusions/rearrangements in non-NSCLC tumors is ~0.2%. This finding suggests that ALK fusions/rearrangements are rare in breast cancer. The positive ALK result in the present case strongly supported the

hypothesis that the primary tumor was NSCLC. Furthermore, genetic analysis of the breast specimen revealed negativity for mutations in breast cancer susceptibility genes such as *BRCA1*, *BRCA2*, *TP53* and *PALB2*, thus providing further evidence that the breast lesion was a metastatic deposit from the primary lung adenocarcinoma rather than a dual-origin tumor (30-32).

In terms of treatment, the ALK fusion protein serves as a crucial target for molecular targeted therapy in lung cancer, with the EML4-ALK fusion being the predominant fusion type, constituting 90-95% of all ALK fusions. There are eight variants of the EML4-ALK fusion protein that are classified into 'long' and 'short' types, with protein stability being the primary biological distinction; these variants ultimately lead to varying responses to ALK TKIs (33,34). Clinical trial results suggest that ALK TKIs are most effective against tumors harboring the V2 variant fusion, while tumors harboring the V3 variant fusion exhibit a shorter duration of response to ALK TKIs. The E18:A20 variant identified in the patient described herein was categorized as the V5 subtype, representing 1.56% of all variants (35,36). Currently, there is no established evidence regarding the potential benefits of ALK-TKI treatment for tumors with the V5 variant fusion. In the present case, the patient was treated with the first-generation ALK-TKI crizotinib and exhibited one-year progression-free survival. This outcome may provide insight into clinical treatment and targeted drug selection for this specific type of mutation.

In conclusion, breast metastatic carcinoma of non-mammary origin is rare and is prone to misdiagnosis and oversight in clinical settings. Vigilance should be maintained for such patients, particularly when encountering situations similar to those experienced by the patient described herein. The patient in this case sought medical attention with a chief complaint of a breast lump, posing a diagnostic challenge because there were no apparent respiratory symptoms. Both the breast and lung lesions exhibited multiple nodules of comparable size, complicating the precision of the diagnosis. In the initial assessment, emphasis should be placed on distinguishing between the primary lesion and metastatic lesions. In addition, heightened attention should be directed toward the application of genetic testing technologies, which promote accurate diagnoses, personalized precision medicine in clinical practice and ultimately prolong patient survival.

### Acknowledgements

Not applicable.

# Funding

This study was supported by the Joint Zunyi City Science and Technology Plan Project [grant no. Zunyi City Kehe HZ Zi (2020) No. 80].

# Availability of data and materials

The data generated in the present study may be requested from the corresponding author. The present manuscript contains original data generated using NGS, which may be found in the Sequence Read Archive (SRA) under accession no. SRR28475470 or at the following URL: https://www.ncbi. nlm.nih.gov/sra/SRR28475470.

# Authors' contributions

SX and YB were primarily responsible for the study and contributed to its conception and design. WZ and YZ obtained and analyzed the patient information and contributed to manuscript drafting and critical revision of the intellectual content. LZ performed the analysis and interpretation of the CT and MRI data. NT performed the histological examination of the tumor. WZ, YZ, LZ, NT, YB and SX confirm the authenticity of all the raw data. All authors have read and approved the final version of the manuscript.

## Ethics approval and consent to participate

This study was conducted at the Second Affiliated Hospital of Zunyi Medical University and was approved by the Institutional Ethics Review Board (Zunyi, China; approval no. KYLL-2023-032). The patient voluntarily agreed to participate in the study and provided written informed consent, which included the publication of this case report.

## Patient consent for publication

Written informed consent for publication of the article, including clinical data and images, was obtained from the patient.

## **Competing interests**

The authors declare that they have no competing interests.

#### References

- Siegel RL, Miller KD, Wagle NS and Jemal A: Cancer statistics, 2023. CA Cancer J Clin 73: 17-48, 2023.
- Wei LY, Kong M, Zhang Z and Zhang XC: Breast metastasis of gastric signet-ring cell carcinoma. J Zhejiang Univ Sci B 18: 1026-1030, 2017.
- Choudhery S, Xiao L and Zingula S: Review of nonmammary metastases to the breast: Imaging and clinical presentation. Curr Probl Diagn Radiol 50: 495-498, 2021.
- 4. Liu C, Ding L, Sun B and Wu S: Bilateral breast adenocarcinomas with EML4-ALK fusion in a patient with multiple metastases successfully treated with crizotinib: Is lung the primary site? Onco Targets Ther 9: 3589-3593, 2016.
- 5. Lei Y, Lei Y, Shi X and Wang J: EML4-ALK fusion gene in non-small cell lung cancer. Oncol Lett 24: 277, 2022.
- Golding B, Luu A, Jones R and Viloria-Petit AM: The function and therapeutic targeting of anaplastic lymphoma kinase (ALK) in non-small cell lung cancer (NSCLC). Mol Cancer 17: 52, 2018.
- Hirsch FR, Suda K, Wiens J and Bunn PA Jr: New and emerging targeted treatments in advanced non-small-cell lung cancer. Lancet 388: 1012-1024, 2016.
- Rakha EA, Alsaleem M, ElSharawy KA, Toss MS, Raafat S, Mihai R, Minhas FA, Green AR, Rajpoot NM, Dalton LW and Mongan NP: Visual histological assessment of morphological features reflects the underlying molecular profile in invasive breast cancer: A morphomolecular study. Histopathology 77: 631-645, 2020.
- Hussaini HM, Seo B and Rich AM: Immunohistochemistry and Immunofluorescence. Methods Mol Biol 2588: 439-450, 2023.
- 10. Schneider C, Fehr MK, Steiner RA, Hagen D, Haller U and Fink D: Frequency and distribution pattern of distant metastases in breast cancer patients at the time of primary presentation. Arch Gynecol Obstet 269: 9-12, 2003.

- Eisenhauer EA, Therasse P, Bogaerts J, Schwartz LH, Sargent D, Ford R, Dancey J, Arbuck S, Gwyther S, Mooney M, *et al*: New response evaluation criteria in solid tumours: Revised RECIST guideline (version 1.1). Eur J Cancer 45: 228-247, 2009.
- Bachman J: Reverse-transcription PCR (RT-PCR). Methods Enzymol 530: 67-74, 2013.
- 13. Liang Z, Wang W, Hu Q, Zhou P, Zhang Y, Tang Y, Wu Q, Fu Y, Li X, Shao Y and Jiang L: Pulmonary large cell carcinoma with neuroendocrine morphology shows genetic similarity to large cell neuroendocrine carcinoma. Diagn Pathol 17: 26, 2022.
- Sui X, Jiang W, Chen H, Yang F, Wang J and Wang Q: Validation of the stage groupings in the eighth edition of the TNM classification for lung cancer. J Thorac Oncol 12: 1679-1686, 2017.
- Cocks K, Wells JR, Johnson C, Schmidt H, Koller M, Oerlemans S, Velikova G, Pinto M, Tomaszewski KA, Aaronson NK, et al: Content validity of the EORTC quality of life questionnaire QLQ-C30 for use in cancer. Eur J Cancer 178: 128-138, 2023.
- Lee SK, Kim WW, Kim SH, Hur SM, Kim S, Choi JH, Cho EY, Han SY, Hahn BK, Choe JH, *et al*: Characteristics of metastasis in the breast from extramammary malignancies. J Surg Oncol 101: 137-140, 2010.
- Babu KS, Roberts F, Bryden F, McCafferty A, Downer P, Hansell DT, Jones R and Milroy R: Metastases to breast from primary lung cancer. J Thorac Oncol 4: 540-542, 2009.
- 18. Cao X, Chen P, Agyekum EA, Zhang Q, Qian X, Wu T, Chambers KH and Yin L: Lung cancer with breast metastasis: A case report and review of the literature. J Int Med Res 51: 3000605231188287, 2023.
- 19. Li J, Liu YS, Liu DD and Li XL: Metastasis to breast from primary lung cancer: A rare case report. Asian J Surg 45: 2562-2563, 2022.
- 20. Li Z, Wei H, Li S, Wu P and Mao X: The role of progesterone receptors in breast cancer. Drug Des Devel Ther 16: 305-314, 2022.
- 21. Ni ÝB, Tsang JYS, Shao MM, Chan SK, Cheung SY, Tong J, To KF and Tse GM: GATA-3 is superior to GCDFP-15 and mammaglobin to identify primary and metastatic breast cancer. Breast Cancer Res Treat 169: 25-32, 2018.
- Robens J, Goldstein L, Gown AM and Schnitt SJ: Thyroid transcription factor-1 expression in breast carcinomas. Am J Surg Pathol 34: 1881-1885, 2010.
- 23. Wang B, Jiang Y, Li SY, Niu RL, Blasberg JD, Kaifi JT, Liu G and Wang ZL: Breast metastases from primary lung cancer: A retrospective case series on clinical, ultrasonographic, and immunohistochemical features. Transl Lung Cancer Res 10: 3226-3235, 2021.
- 24. Ji FF, Gao P, Wang JG, Zhao J and Zhao P: Contralateral breast metastasis from pulmonary adenocarcinoma: Two cases report and literature review. J Thorac Dis 4: 384-389, 2012.
- 25. Ali RH, Taraboanta C, Mohammad T, Hayes MM and Ionescu DN: Metastatic non-small cell lung carcinoma a mimic of primary breast carcinoma-case series and literature review. Virchows Arch 472: 771-777, 2018.

- 26. Fukuyoshi Y, Inoue H, Kita Y, Utsunomiya T, Ishida T and Mori M: EML4-ALK fusion transcript is not found in gastrointestinal and breast cancers. Br J Cancer 98: 1536-1539, 2008.
- 27. Shreenivas A, Janku F, Gouda MA, Chen HZ, George B, Kato S and Kurzrock R: ALK fusions in the pan-cancer setting: Another tumor-agnostic target? NPJ Precis Oncol 7: 101, 2023.
- Ross JS, Ali SM, Fasan O, Block J, Pal S, Elvin JA, Schrock AB, Suh J, Nozad S, Kim S, *et al*: ALK fusions in a wide variety of tumor types respond to anti-ALK targeted therapy. Oncologist 22: 1444-1450, 2017.
- AACR Project GENIE Consortium: AACR project GENIE: Powering precision medicine through an international consortium. Cancer Discov 7: 818-831, 2017.
- Narod SA: Which genes for hereditary breast cancer? N Engl J Med 384: 471-473, 2021.
- Hu C, Hart SN, Gnanaolivu R, Huang H, Lee KY, Na J, Gao C, Lilyquist J, Yadav S, Boddicker NJ, *et al*: A population-based study of genes previously implicated in breast cancer. N Engl J Med 384: 440-451, 2021.
- 32. Breast Cancer Association Consortium; Dorling L, Carvalho S, Allen J, González-Neira A, Luccarini C, Wahlström C, Pooley KA, Parsons MT, Fortuno C, *et al*: Breast cancer risk genes-association analysis in more than 113,000 women. N Engl J Med 384: 428-439, 2021.
- 33. Maddalo D, Manchado E, Concepcion CP, Bonetti C, Vidigal JA, Han YC, Ogrodowski P, Crippa A, Rekhtman N, de Stanchina E, *et al*: In vivo engineering of oncogenic chromosomal rearrangements with the CRISPR/Cas9 system. Nature 516: 423-427, 2014.
- 34. Yoshida T, Oya Y, Tanaka K, Shimizu J, Horio Y, Kuroda H, Sakao Y, Hida T and Yatabe Y: Differential crizotinib response duration among ALK fusion variants in ALK-positive non-small-cell lung cancer. J Clin Oncol 34: 3383-3389, 2016.
- 35. Zhang SS, Nagasaka M, Zhu VW and Ou SHI: Going beneath the tip of the iceberg. Identifying and understanding EML4-ALK variants and TP53 mutations to optimize treatment of ALK fusion positive (ALK+) NSCLC. Lung Cancer 158: 126-136, 2021.
- 36. Tabbò F, Muscarella LA, Gobbini E, Trombetta D, Castellana S, Rigutto A, Galetta D, Maiello E, Martelli O, Tiseo M, et al: Detection of ALK fusion variants by RNA-based NGS and clinical outcome correlation in NSCLC patients treated with ALK-TKI sequences. Eur J Cancer 174: 200-211, 2022.



Copyright © 2024 Zhang et al. This work is licensed under a Creative Commons Attribution-NonCommercial-NoDerivatives 4.0 International (CC BY-NC-ND 4.0) License.