# CASE REPORT – OPEN ACCESS

International Journal of Surgery Case Reports 60 (2019) 156-160



Contents lists available at ScienceDirect

# **International Journal of Surgery Case Reports**

journal homepage: www.casereports.com



# A case of persistent sciatic artery aneurysm with recurrent embolism

Mutsuo Tanaka<sup>a,\*</sup>, Minoru Okamoto<sup>a</sup>, Ken Okamoto<sup>b</sup>, Toshihiro Fukui<sup>b</sup>



- <sup>a</sup> National Hospital Organization Kumamoto Medical Center, Department of Cardiovascular Surgery, 1-5 Ninomaru, Chuo-ku, Kumamoto-shi, Kumamoto Prefecture, 860-0008, Japan
- b Kumamoto University Hospital, Department of Cardiovascular Surgery, 1-1-1 Honjo, Chuo-ku, Kumamoto-shi, Kumamoto Prefecture, 860-8556, Japan

#### ARTICLE INFO

Article history:
Received 19 April 2019
Received in revised form 11 June 2019
Accepted 11 June 2019
Available online 13 June 2019

Keywords: Persistent sciatic artery aneurysm Limb ischemia Peripheral vascular surgery

#### ABSTRACT

*INTRODUCTION:* Persistent sciatic artery (PSA) is a rare congenital vascular anomaly. It has several clinical features with the formation of aneurysms. Among the complications, leg ischemia is severe problem and the management involves revascularization and prevention of recurrence. We herein describe an anatomically annoying case of PSA aneurysm with recurrent embolism that necessitated thrombectomy and bypass surgery. And this work has been reported in line with the SCARE criteria.

CASE PRESENTATION: A 76-year-old woman developed leg embolism twice from PSA aneurysm. PSA was complete type and the popliteal artery ran on the lateral side, which was difficult to approach from the standard medial side. Based on these anatomical conditions, thrombectomy of the posterior-tibial artery (PTA) and femoral-PTA bypass were performed. Additionally, the proximal side of PTA from the anastomosis site was ligated to avoid the recurrence of embolism. Residual PSA aneurysm has not yet been treated, but neither clinical complications nor dilatation have occurred.

DISCUSSION: PSA is a rare disease, but should be remember in acute limb ischemia. Clear treatments have not yet been established; therefore, its plans need to be considered based on clinical symptoms and anatomical conditions.

*CONCLUSION:* Although there were anatomical issues in the present case, thrombectomy and bypass surgery were successful and no complications have occurred one year after surgery.

© 2019 The Author(s). Published by Elsevier Ltd on behalf of IJS Publishing Group Ltd. This is an open access article under the CC BY license (http://creativecommons.org/licenses/by/4.0/).

## 1. Introduction

Persistent sciatic artery (PSA) is a rare congenital vascular anomaly. It has several clinical features due to the formation of aneurysms, leg ischemia, buttock pain or sciatic neuralgia [1,2] and aneurysm rupture [3]. The management of PSA causing leg ischemia involves revascularization and prevention of recurrence. We herein describe a case of PSA aneurysm with recurrent embolism that necessitated thrombectomy and bypass surgery. And this work has been reported in line with the SCARE criteria [4]

#### 2. Case presentation

A 76-year-old woman had been transferred to our hospital because the acute pain in the left lower leg. The lower extremity

Abbreviations: PSA, Persistent sciatic artery; PTA, Posterior-tibial artery; FA, Femoral artery; PA, popliteal artery; EVT, endovascular treatments.

E-mail addresses: mutsuoman620@gmail.com (M. Tanaka), okamoto.minoru.he@mail.hosp.go.jp (M. Okamoto), okaken1967cmk@kuh.kumamoto-u.ac.jp (K. Okamoto), tfukui.cvs@gmail.com (T. Fukui).

of affected side was cyanotic, while regular pulsation was palpable in the femoral artery (FA) and popliteal artery (PA). The previous medical history of this patient was hypertension and right total knee arthroplasty: however, arrhythmia had not been detected. CT scan revealed a left PSA aneurysm (Fig. 1a), the left PA fed from the PSA and the hypoplastic superficial FA (Fig. 1b). These results indicated "complete-type PSA" [1,5]. The PA ran more laterally than the normal pattern (Fig. 1a) and the three artery branches of the lower leg were occluded (Fig. 1b). The underlying cause was identified as embolic ischemia from the PSA aneurysm. Surgery was not performed because clinical symptoms rapidly improved with the administration of heparin. Conservative treatments by oral antiplatelet medicines and the dripped intravenous administration of heparin were continued for one week. MRI examination during hospitalization showed the patency of the posterior-tibial artery (PTA) and peroneal artery (Fig. 2). The patient was reluctant to surgical treatment to the PSA and discharged; however, the same symptoms recurred 6 months later and emergent surgical treatments were performed. Under general anesthesia, thrombectomy of PTA was performed and blood flow from distal side was observed. Next, the bypass between FA-PTA with a reversed saphenous vein graft were performed. Additionally, the proximal side of PTA from the anastomosis site was ligated to avoid the recurrence of embolism.

https://doi.org/10.1016/j.ijscr.2019.06.017

<sup>\*</sup> Corresponding author.

M. Tanaka et al. / International Journal of Surgery Case Reports 60 (2019) 156–160

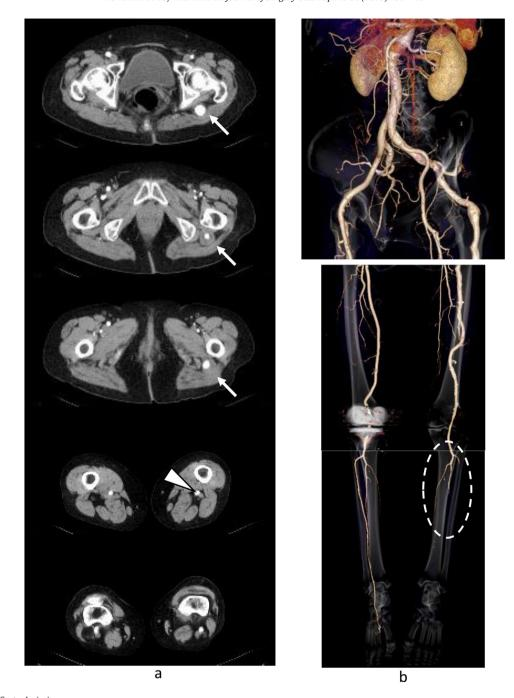

**Fig. 1.** CT images at first admission.

a. CT shows a left persistent sciatic artery (PSA) aneurysm (arrow) and the left popliteal artery located more laterally than the normal pattern (arrow head).

b. Three-dimensional CT shows complete-type PSA, hypoplastic superficial femoral artery (7 mm), and occlusion in the three artery branches of the lower leg (circle).

One year after surgery, the recurrence of embolism and other complications have not occurred, furthermore the aneurysm is occluded by thrombus (Fig. 3).

#### 3. Discussion

PSA has been estimated to occur in 0.01–0.06% of the population [2]. It has some clinical symptoms [1–3], as described in a review by lkezawa et al. [1], these symptoms are related to the formation of PSA aneurysm which occurs in approximately 25–46% of cases [1,5]. Additionally, PSA is generally classified into two types: complete and incomplete. In complete type, PSA is continuous with PA directly and superficial FA is hypoplastic. Conversely,

in incomplete type, PSA is hypoplastic and superficial FA is the major in-flow artery to the lower extremity [1,2]. A previous study reported that approximately 80% of PSA are the complete type [2], and the present case was complete type. These three factors: clinical features, aneurysm formation, and the PSA type influence the treatment plan [2]. A number of treatment methods have been employed, such as surgical resection or endovascular treatments (EVT) [2,6]. However, these remain controversial because of their associated complications. Injury to the sciatic nerve due to surgical resection has been reported, on the other hand, the long-term outcomes of EVT remain unknown [2].

In the present case, the clinical manifestation was ischemia, which is the most frequently reported complication [1]. Since

M. Tanaka et al. / International Journal of Surgery Case Reports 60 (2019) 156-160

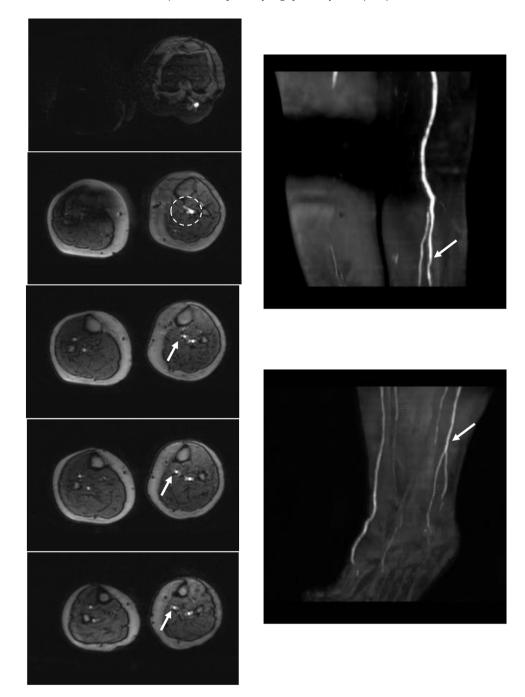

Fig. 2. Magnetic resonance angiography during the first hospitalization.

Magnetic resonance angiography shows the patency of the posterior-tibial artery (PTA) and peroneal artery (arrow) from the tibio-peroneal trunk (circle). The anterior-tibial artery was not detected.

there were no other complications, the aims of treatment were revascularization and prevention of the recurrence. Regarding the treatment plan, there were two anatomical issues: the hypoplastic superficial FA and the location of PA. In the former, the size of superficial FA was considered to be slightly small (diameter of 7 mm) to obtain sufficient bloodstream. In the latter, the standard FA-PA bypass was difficult, because the PA of the affected side ran more laterally than the normal pattern, which was difficult to approach from the conventional medial side. Therefore, three treatment plans were considered. #1: Direct resection and graft replacement of the aneurysm, #2: Bypass from the iliac artery to the PTA and ligation of the internal iliac artery at the proxi-

mal side of PSA and PTA, #3: The same method of present case. Regarding #1, if sciatic nerve injury occurred, gait disturbance may have become worse because this patient had previously undergone total knee arthroplasty on the opposite side. Concerning #2, this was considered to be too long to achieve long-term graft patency. Although method #3 was simple and less invasive, but the hypoplastic superficial FA was worried. However, considering the current condition of this patient, some treatments should be recommended before recurrence. The residual PSA aneurysm has not been treated because other complications have not occurred and the aneurysm is occluded by thrombus

M. Tanaka et al. / International Journal of Surgery Case Reports 60 (2019) 156–160

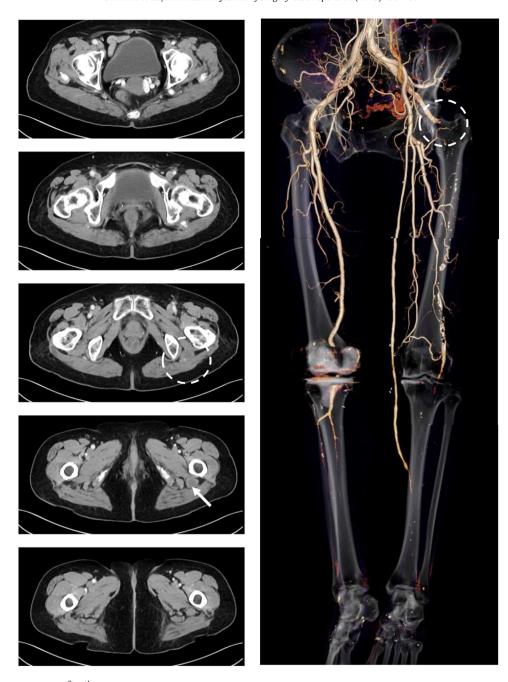

Fig. 3. Enhanced CT images one year after the surgery.

The bypass graft is patient and the artery from sciatic to superficial femoral is occluded at the PSA aneurysm (circle). The dilatation of PSA aneurysm has not been observed, its size is 22 mm in maximum minor-axis diameter (arrow).

## 4. Conclusion

We encountered a case of PSA aneurysm with recurrent embolism. Although PSA is rare, it should remember in the case of acute limb ischemia, and treatment plans need to be considered based on clinical symptoms and anatomical conditions.

# **Declaration of Competing Interest**

There are no conflicts of interest among all authors.

## **Funding**

This research did not receive any specific grant from funding agencies in the public, commercial, or not-for-profit sectors.

## **Ethics approval**

Not applicable for our case report.

#### **Consent**

Written informed consent was obtained from the patient.

#### **Author contributions**

Writing: Mutsuo Tanaka.

Critical review and revision: All authors. Final approval of the article: All authors.

# **CASE REPORT - OPEN ACCESS**

M. Tanaka et al. / International Journal of Surgery Case Reports 60 (2019) 156-160

## Registration of research studies

None.

#### Guarantor

All authors have read and approved and accept full responsibility for the work.

## Provenance and peer review

Not commissioned externally peer reviewed.

#### References

[1] T. Ikezawa, K. Naiki, S. Morimura, S. Ikeda, M. Hirai, Aneurysm of bilateral persistent sciatic arteries with ischemic complications: case report and review of the world literature, J. Vasc. Surg. 20 (1) (1994) 96–103.

- [2] K. Morisaki, T. Yamaoka, K. Iawasa, K. Iwasa, S. Kuma, J. Okazaki, Persistent sciatic artery aneurysm with limb ischemia: a report of two cases, Ann. Vasc. 10 (1) (2017) 44–47.
- [3] K. Ishida, M. Imamaki, A. Ishida, H. Shimura, M. Miyazaki, A ruptured aneursym in persistent sciatic artery, J. Vasc. Surg. 42 (3) (2005) 556–558.
- [4] R.A. Agha, M.R. Borrelli, R. Farwana, K. Koshy, A. Fowler, D.P. Orgill, For the SCARE Group, The SCARE 2018 statement: updating consensus Surgical CAse REport (SCARE) guidelines, Int. J. Surg. 60 (2018) 132–136.
- [5] A. Javdanfar, C. Celentano, Sciatic artery aneurysm, West. J. Emerg. Med. 11 (5) (2010) 516–517.
- [6] N.M. Fearing, A.D. Ammar, S.A. Hutchinson, E.F. Lucas, Endovascular stent graft repair of a persistent sciatic artery aneurysm, Ann. Vasc. Surg. 19 (3) (2005) 438–441.

Open Access

This article is published Open Access at sciencedirect.com. It is distributed under the IJSCR Supplemental terms and conditions, which permits unrestricted non commercial use, distribution, and reproduction in any medium, provided the original authors and source are credited.

160