# Underwater endoscopic mucosal resection: the best solution for treating local recurrence of duodenal adenoma



The prevalence of duodenal adenomas ranges from 0.10% to 0.82% [1,2]. Studies show that underwater endoscopic mucosal resection (EMR) is an efficient technique for the treatment of these kinds of lesions, with 87.5% to 100% complete endoscopic resection [3]. However, its use for the treatment of local recurrence after previous duodenal adenoma resection is yet to be well established. We report the case of an 80-year-old woman who presented with a recurrent non-ampullary duodenal adenoma, initially resected by piecemeal EMR (low grade dysplasia) and hybrid EMR for a first recurrence (at 6 months). At followup endoscopy (2 years later), a new local recurrence was observed and underwater EMR was performed (► Video 1). After filling the duodenal lumen with water, the 4-mm lesion floated up into the snare and was easily grasped and completely cut. The resection was macroscopically complete and there were no complications observed.

To our knowledge, the role of underwater EMR is yet to be clearly established in the context of recurrent non-ampullary duodenal adenoma. Overall, this technique seems promising for increasing the rate of complete resections, potentially leading to lower recurrence rates. Nevertheless, strong evidence supporting its use in the context of recurrent duodenal adenomas is still lacking and further studies are necessary to fully confirm our hypothesis.

Endoscopy\_UCTN\_Code\_CPL\_1AH\_2AZ

# Competing interests

The authors declare that they have no conflict of interest.

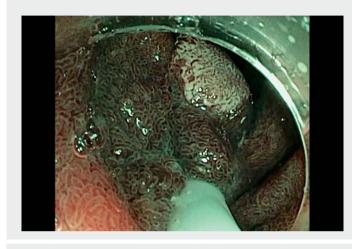



▶ Video 1 Underwater endoscopic mucosal resection: the best solution for treating local recurrence of duodenal adenoma.

# The authors

Mariana Figueiredo<sup>1</sup>, Clara Yzet<sup>1</sup>, Pierre Lafeuille<sup>1</sup> <sup>©</sup>, Nicolas Benech<sup>1</sup>, Jérôme Rivory<sup>1</sup>, Mathieu Pioche<sup>1,2</sup>

- Gastroenterology and Endoscopy Unit, Pavillon L, Edouard Herriot Hospital, Lyon, France
- 2 Inserm U1032, Labtau, Lyon, France

#### Corresponding author

#### Mariana Figueiredo, MD

Service hépato-gastroentérologie, Hopital Edouard Herriot, 5 place d'Arsonval, 69003 Lyon, France mariana.figueiredo.pro@gmail.com

### References

- Höchter W, Weingart J, Seib H-J et al. Duodenalpolypen: Häufigkeit, histologisches Substrat und Bedeutung. DMW – Dtsch Med Wochenschr 2008; 109: 1183–1186
- [2] Jung SH, Chung WC, Kim EJ et al. Evaluation of non-ampullary duodenal polyps: compar-

- ison of non-neoplastic and neoplastic lesions. World J Gastroenterol 2010; 16: 5474–5480
- [3] Yamasaki Y, Uedo N, Takeuchi Y et al. Underwater endoscopic mucosal resection for superficial nonampullary duodenal adenomas. Endoscopy 2017; 50: 154–158. doi:10.1055/s-0043-119214

## **Bibliography**

Endoscopy 2022; 54: E844 DOI 10.1055/a-1838-4030 ISSN 0013-726X published online 25.5.2022 © 2022. The Author(s).

This is an open access article published by Thieme under the terms of the Creative Commons Attribution-NonDerivative-NonCommercial License, permitting copying and reproduction so long as the original work is given appropriate credit. Contents may not be used for commercial purposes, or adapted, remixed, transformed or built upon. (https://creativecommons.org/licenses/by-nc-nd/4.0/)

Georg Thieme Verlag KG, Rüdigerstraße 14, 70469 Stuttgart, Germany

