RESEARCH

Open Access



Tectal glioma as a distinct diagnostic entity: a comprehensive clinical, imaging, histologic and molecular analysis

Anthony P. Y. Liu¹, Julie H. Harreld², Lisa M. Jacola³, Madelyn Gero³, Sahaja Acharya⁴, Yahya Ghazwani¹, Shengjie Wu⁵, Xiaoyu Li⁶, Paul Klimo Jr^{7,8,9,10}, Amar Gajjar¹, Jason Chiang^{6*} and Ibrahim Qaddoumi^{1*}

Abstract

Tectal glioma (TG) is a rare low-grade tumor occurring predominantly in the pediatric population. There has been no detailed analysis of molecular alterations in TG. Risk factors associated with inferior outcome and long-term sequelae of TG have not been well-documented. We retrospectively studied TGs treated or referred for review at St. Jude Children's Research Hospital (SJCRH) between 1986 and 2013. Longitudinal clinical data were summarized, imaging and pathology specimen centrally reviewed, and tumor material analyzed with targeted molecular testing and genome-wide DNA methylation profiling. Forty-five patients with TG were included. Twenty-six (57.8%) were male. Median age at diagnosis was 9.9 years (range, 0.01–20.5). Median follow-up was 7.6 years (range, 0.5–17.0). The most common presenting symptoms were related to increased intracranial pressure. Of the 22 patients treated at SJCRH, 19 (86%) required cerebrospinal fluid diversion and seven (32%) underwent tumor-directed surgery. Five patients (23%) received radiation therapy and four (18%) systemic therapy. Ten-year overall and progression-free survival were $83.9 \pm 10.4\%$ and $48.7 \pm 14.2\%$, respectively. Long-term morbidities included chronic headaches, visual symptoms and neurocognitive impairment. Lesion \geq 3 cm², contrast enhancement and cystic changes at presentation were risk factors for progression. Among those with tumor tissue available, 83% showed growth patterns similar to pilocytic astrocytoma and 17% aligned best with diffuse astrocytoma. BRAF duplication (a marker of KIAA1549-BRAF fusion) and BRAF V600E mutation were detected in 25% and 7.7%, respectively. No case had histone H3 K27M mutation. DNA methylation profile of TG was distinct from other brain tumors. In summary, TG is an indolent, chronic disease with unique clinical and molecular profiles and associated with long term morbidities. Large size, contrast enhancement and cystic changes are risk factors for progression.

Keywords: Tectal glioma, Imaging findings, Prognostic factors, Histopathology, DNA methylation profiling, Longterm follow-up

Introduction

Tectal glioma (TG) is a rare tumor with a predilection for the pediatric population [18]. It involves critical locations in the brainstem including superior and inferior colliculi and the narrow passage of aqueduct of Sylvius. TG may be diagnosed by its typical appearance on imaging and, if biopsied, as a low-grade glioma (LGG)

* Correspondence: jason.chiang@stjude.org; ibrahim.qaddoumi@stjude.org ⁶Department of Pathology, St. Jude Children's Research Hospital, 262 Danny

Thomas Place, MS 250, Memphis 38105-3678, TN, USA

¹Department of Oncology, St. Jude Children's Research Hospital, 262 Danny Thomas Place, MS 260, Memphis 38105-3678, TN, USA

Full list of author information is available at the end of the article

histologically. Given the usual indolent course and risk associated with resection in such an eloquent area, the general recommendation is close observation after CSF diversion for hydrocephalus. Many studies on patient outcome are based on neurosurgical series with possible bias [5, 8, 9, 16, 17, 20, 22, 25, 26, 28, 32, 38, 42, 43, 45, 48]. Data on progression predictors, long-term morbidities, and molecular features of this peculiar group of LGG are lacking. We report comprehensively the clinical, neurocognitive, imaging, histologic and molecular features of TG cases treated or reviewed at St. Jude Children's Research Hospital (SJCRH) over three decades. We found that while clinically indolent, TG is associated



© The Author(s). 2018 Open Access This article is distributed under the terms of the Creative Commons Attribution 4.0 International License (http://creativecommons.org/licenses/by/4.0/), which permits unrestricted use, distribution, and reproduction in any medium, provided you give appropriate credit to the original author(s) and the source, provide a link to the Creative Commons license, and indicate if changes were made. The Creative Commons Public Domain Dedication waiver (http://creativecommons.org/publicdomain/zero/1.0/) applies to the data made available in this article, unless otherwise stated. with significant long-term morbidities. Although morphologically similar to pilocytic astrocytoma (PA) of other sites of the central nervous system, TG shows a distinct DNA methylation profile. We have identified large size, contrast enhancement and cystic changes as risk factors for progression.

Material and methods

Study population

Forty-five patients with TG treated (n = 22) or referred for case review (n = 23) at SJCRH between January 1986 and December 2017 were reviewed. Diagnosis was based on typical imaging findings (tumor intrinsic to or centered in the tectal plate) and supported by histopathology when available. Comprehensive clinical, imaging and histopathologic data were reviewed as available. Long-term morbidities, including those affecting neurocognitive function were summarized.

MRI and image analysis

MR images acquired at diagnosis and first progression, if applicable, were centrally reviewed by a board-certified neuroradiologist (JHH). Each tumor was measured in three orthogonal planes, assessed for T1 and T2 signal intensity and circumscription, and graded for the proportions of cystic and/or enhancing tumor components and enhancement avidity at each time-point. The relative apparent diffusion coefficient (rADC) was calculated relative to normal-appearing cerebellum [23]. Progressive disease (PD) was defined as an increase of $\geq 25\%$ in the product of the two greatest perpendicular diameters compared to baseline [49].

Histopathologic and molecular studies

The histopathology of cases with available tissue (n = 30) was centrally reviewed by a board-certified neuropathologist (JC). For immunohistochemistry, we used antibodies against GFAP (Ventana, 760–4345, prediluted), Olig2 (Cell Marque, 387 M-15, diluted 1:50), neurofilament (Ventana, 760–2661, prediluted), and Ki67 (Dako, M7240, diluted 1:100). Histone H3 K27M mutant proteins were detected with a rabbit polyclonal antibody (EMD Millipore, ABE419, diluted 1:600). *BRAF* V600E mutant protein was detected with a mouse monoclonal antibody (Ventana, 790–4855, prediluted). Chromosome 7q34 duplication, a surrogate marker for *KIAA1549-B-RAF* fusion, was detected by interphase fluorescence in situ hybridization (iFISH) with a probe developed in-house (information available upon request).

Genome-wide DNA methylation profiling and analysis

Genomic DNA (\geq 250 ng from each sample) was extracted from formalin-fixed paraffin-embedded (FFPE) tissue from nine TG samples with adequate tissue and analyzed using Illumina Infinium MethylationEPIC BeadChip arrays in accordance with the manufacturer's instructions. Nineteen non-NF1 hypothalamic PAs (HTPAs, n = 9) and cerebellar PAs (CBPAs, n = 10) were also retrieved from the institutional tumor bank for comparison. Reference methylation profiles of 8 brain tumor entities (rosette-forming glioneuronal tumor, dysembryoplastic neuroepithelial tumor, ganglioglioma, subependymal giant cell astrocytoma, MYB-altered low-grade glioma, histone H3 K27M-mutant diffuse midline glioma, and IDH-mutant diffuse astrocytoma / oligodendroglioma) and normal tissue from the hypothalamus, pons, cerebellum and white matter were obtained from publicly available database for comparison [6]. Array data analysis was performed using R v.3.5.0 with several packages from Bioconductor [36]. Raw signal intensities were obtained from IDAT files by using minfi package v.1.26.0 and normalized by performing background correction and a dve-bias correction for both color channels with the functional normalization method [2, 13]. Poor quality (P > 0.01)and failed probes (n = 29,567) were removed from the downstream analysis. The following filtering criteria were applied: removal of probes targeting the X and Y chromosomes (n = 8971), removal of probes containing single-nucleotide polymorphism (n = 13,776), and removal of probes not mapping uniquely to the human reference genome (hg19) allowing for one mismatch (n = 3965). In total, 400,253 probes targeting CpG sites were kept. Beta-values of the 1000 most variable CpG sites were derived for further analysis. t-SNE analysis was performed using Rtsne package v.0.13 with theta = 0.0 [24, 44]. Agglomerative nesting hierarchical clustering analysis was performed using cluster package v.2.0.7-1 with Euclidean distances and a generalized average method [27].

Neuropsychologic evaluation

Cognitive assessments performed at SJCRH were reviewed (n = 10) for evidence of long-term neurocognitive impairment. For patients with multiple assessments, data from the most recent assessment were used. The cognitive domains most consistently included for analysis were global intelligence, working memory, processing speed, and academics (i.e., word reading and math calculation). Global intelligence (estimated or full-scale IQ score) was assessed with age-appropriate Wechsler scale or the Differential Abilities Scale, Second Edition [11, 47]. Working memory and processing speed were assessed with age appropriate Wechsler scale. Academics were assessed with Woodcock-Johnson Tests of Achievement, Wide Range Achievement Test, or Wechsler Individual Achievement Test [19, 46, 50]. All age-standardized scores were converted to z-scores

(mean = 0 and standard deviation = 1). Impairment was defined as a z-score \geq -1.33 (ninth percentile).

Statistical analysis

Statistical analysis was performed with R v.3.5.0. The date of diagnosis was defined as the date of the MRI on which the tumor was first detected. Progressive disease (PD) was defined by radiologic progression, together with clinical deterioration and/or a need for intervention. Tumor size and rADC were compared between baseline and progression by paired t-test. Survival analysis was performed with the Kaplan-Meier method. Overall survival (OS) was determined as the duration between diagnosis and death from any cause or last follow-up, whichever was earlier. Progression-free survival (PFS) was determined as the duration between diagnosis and the first detection of PD, death from any cause, or last follow-up, whichever was earlier. Variables were analyzed for their impact on survival by the log-rank test or the Cox proportional hazards model.

Results

Demographic and presenting features

Forty-five patients with TG were included in this study (Fig. 1, Additional file 1: Figure S1). Twenty-six (58%) were males, and the median age of diagnosis was 9.9 years (range, 0.01-20.5). Among the 22 patients treated at SJCRH, two had neurofibromatosis type-1 (NF1) and four were diagnosed incidentally: one through antenatal ultrasound and three with failed vision screening (Additional file 2: Table S1). The other patients most commonly presented with headaches (n = 11) (Fig. 1). The median duration of symptoms before diagnosis was 0.46 year (range, 1 week-7.3 years). In the three patients for whom presentation preceded diagnosis by ≥ 6 years, a ventriculoperitoneal (VP) shunt was inserted for hydrocephalus because of a presumed aqueductal stenosis seen on CT; TG was diagnosed only after subsequent MRI (performed because of seizures in two patients and diplopia in one). One out of the 13 patients who underwent complete imaging with MRI brain and spine at diagnosis had evidence of metastasis.

CSF diversion and surgical and nonsurgical interventions

CSF diversion was required in 19/22 (86%) patients, being performed at presentation in all cases (Fig. 1, Table 1). The initial procedure was an endoscopic third ventriculostomy (ETV) in 10 patients and VP shunting in nine; an Ommaya reservoir was also inserted in eight patients who underwent ETV. Of those who underwent VP shunting, six (67%) required shunt revisions (range, 1–12 times) and one eventually required an ETV. Two patients had a subdural hematoma due to over-shunting, requiring evacuation. Of the patients who had ETV upfront, two (20%) experienced failure necessitating VP shunt placement. Tumor-directed surgery was performed in seven (32%) patients treated at SJCRH. Three had biopsies (two upfront, one at progression), three underwent gross-total resection (GTR) (one upfront, two at progression), and one underwent resection of a spinal metastasis at progression. Two of the patients who underwent GTR developed profound neurologic morbidities due to stroke. Five patients (23%) received focal radiotherapy at 54–55.8Gy: as upfront adjuvant therapy in two cases and at progression in three. One patient suffered from symptomatic radionecrosis requiring steroid and bevacizumab. Systemic therapy was used in four patients (18%) at progression, including one who received RT; a carboplatin-containing regimen was adopted in three out of these patients.

Disease progression, patient outcome, and long-term morbidities

During the follow-up period (median, 7.64 years; range, 0.51-16.98), seven patients (32%) treated at SJCRH experienced progression, including two (9%) with metastasis (Table 1). Four patients had a single progression, whereas the remainder experienced two to four progressions. Of the two patients with metastasis, one had known metastatic deposit at the infundibular recess at diagnosis. The second patient did not undergo spinal MRI at diagnosis and was found to have infundibular and spinal metastasis 4 months after diagnosis. The median duration from diagnosis to first progression was 0.68 years (range, 0.28-8.98). Three patients (14%), including two with PD, died (of suicide, obstructive hydrocephalus and suspected shunt failure). This translates into a 5/10-year OS and PFS of 100%/83.9 ± 10.4%, and $76.8 \pm 9.1\%/48.7 \pm 14.2\%$ (Fig. 2). Patients with TG reported significant long-term morbidities, including persistent headaches and visual symptoms (Fig. 1). Cognitive assessments were completed and at a median age of 14.96 years (range, 4.5-24.92) and at a median 5.63 years (range, 0.44-9.55) after diagnosis. Impaired scores were most frequently identified in processing speed (7 out of 7 scores; 100%), working memory (2 out of 7; 28.6%) and academics (math, 3 out of 7, 42.9%). (Fig. 1, Additional file 3: Table S2).

Imaging features and predictors of progression

Imaging was available for review in 22 patients (19 patients treated at SJCRH and 3 seen for review). Images obtained at diagnosis revealed that nine patients (40.9%) had lesions confined to the tectal plate, whereas 13 (59.1%) had lesions extending to adjacent structures such as the tegmentum and thalami (Fig. 1, Additional file 4: Table S3). Mean tumor measurements at diagnosis were $4.3(\pm 4.05)$ cm². All lesions were isointense or hypointense on T1-weighted images and most were

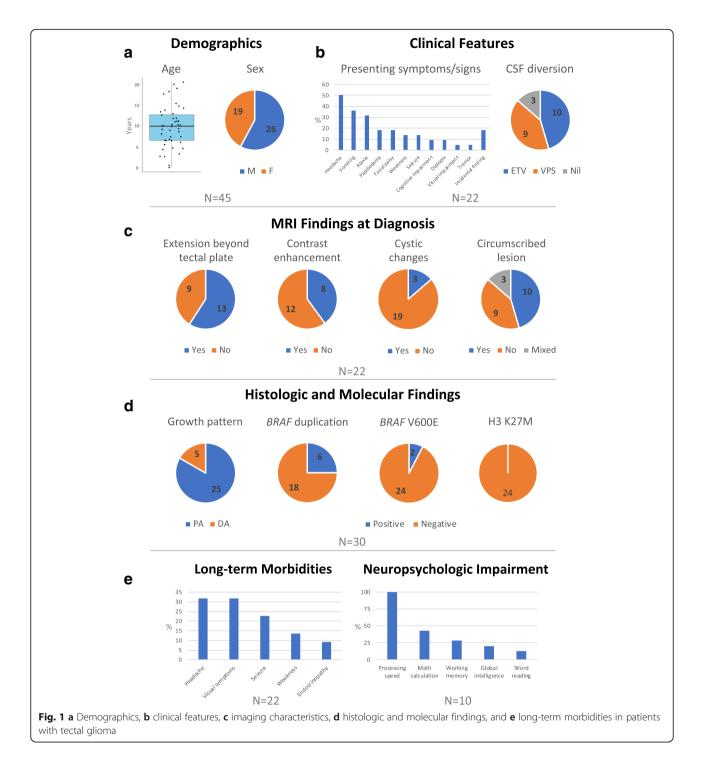

hyperintense on T2-weighted sequences (Fig. 3). Contrast enhancement was detected in 8/20 (40%) and cystic changes in 3/22 (14%), the presence of both were significantly correlated with lesions $\geq 3 \text{cm}^2$ (P = 0.027 and 0.043 respectively). In those who had diffusion-weighted imaging (DWI, n = 18), the mean (±SD) relative apparent diffusion coefficient (rADC) was 1.69 (±0.47). Lesions with measured area greater than 3cm^2 (P = 0.023), contrast enhancement (P = 0.039), and cystic changes (P = 0.037) at diagnosis predicted inferior PFS (Fig. 2). Other radiologic parameters, including tumor extent, tumor circumscription, and rADC values, as well as clinical parameters, namely sex, presenting symptoms, symptom duration before diagnosis and need for CSF diversion, were not significantly associated with PFS. In comparison of sequential MR images at diagnosis

No.	. CSF diversion (no. of revision[s])	Ommaya	Surgery	Chemotherapy	RT	Indication for adjuvant	Long-term sequelae	Outcome	Duration of follow-up (y)
-	VPS (1)	No	Bx upfront	Nil	54 Gy	Upfront	Seizure; memory issues	Alive with SD	12.67
7	VPS (6)	0 Z	Bx at progression, then repeated drainage of cyst; and GTR × 2	POG9060 (ifosfamide)	55.8 Gy	Multiple PD	Learning difficulties	Died of shunt failure	6.78
m	VPS (subdural)	No	Nil	Nil	Zil	N/A	HA + diplopia	Died of obstructive hydrocephalus	7.72
4	VPS (12) → ETV (1)	No	Ĩ	Carboplatin + tamoxifen	Z	D	HA, N, V, nystagmus, OA, VF defect, R CN VII deficit, hypopituitarism	Died of suicide	10.72
S	VPS (subdural)	No	Nil	Nil	Nil	N/A	Nil	Alive with SD	16.98
9	VPS	No	Ĩ	Nil	Z	N/A	Spastic quadriplegic CP, epilepsy, severe mental retardation,	Alive with SD	13.97
\sim	VPS (2)	° Z	Bx upfront, then resection of spinal metastasis at progression	 Carboplatin + vincristine temozolomide Lomustine + procarbazine + vincristine 	Ni	PD (metastasis)	GHD, epilepsy off medications	Alive with SD	11.24
00	Nil	No	Nil		Nil	N/A	Migraine	Alive with SD	11.28
6	ETV → VPS at progression	° Z	Bx upfront, resection Nil at progression (complicated by hemorrhagic stroke)	Zil	54 Gy	Upfront	L hemiparesis, bilateral CN IV and VI palsy	Alive with NED	10.31
10	ETV \rightarrow VPS (1)	Yes	Bx at progression	 Carboplatin + vincristine temozolomide Vinblastine Selumetinib 	Zil	PD (metastasis)	Η	Alive with SD on treatment	9.37
-	VPS (2)	° Z	Bx upfront inconclusive; 2 more Bxs at progression	Ĩ	54 Gy RT necrosis requiring steroid/bevacizumab	D	Pathological fracture due to steroid use	Alive with SD	9.57
12	ΠZ	No	Nil	Nil	54 Gy	D	Headache, L ptosis, xerostomia, ADHD	Alive with SD	7.56
10	VPS (2)	° Z	Nil	ZII	Ni	N/A	Seizure, bilateral exotropia, delay, learning difficulty, NF-1 related	Alive with SD	9.81
14	ETV	Yes	Nil	Nil	Nil	N/A	Nil	Alive with SD	5.46
15	ETV	Yes	II	Nil	Nil	N/A	Intermittent exotropia bilaterally	Alive with SD	5.81
16	Nil	No	Nil	Nil	Nil	N/A	Migraine	Alive with SD	4.94

Liu et al. Acta Neuropathologica Communications (2018) 6:101

NO.	No. CSF diversion Ommaya Surgery (no. of revision[s])	Ommaya	Surgery	Chemotherapy	RT	Indication for adjuvant	Indication for Long-term sequelae adjuvant	Outcome	Duration of follow-up (y)
17	ETV	Yes	Nil	N.	Nil	N/A	Memory problem, NF-1 related	Alive with SD	4.51
18 E	ETV	Yes	Nil	Nil	Nil	N/A	HA? Migraine	Alive with SD	3.64
19 E	ETV	Yes	Nil	Nil	Nil	N/A	Abnormal EEG	Alive with SD	1.49
20 E	ETV	Yes	Nil	Nil	Nil	N/A	Nil	Alive with SD	1.49
21 ETV	ETV	Yes	Nil	Nil	Nil	N/A	Nil	Alive with SD	1.24
22 ETV	-TV	No	Bx upfront	Nil	Nil	N/A	Nil	Alive with SD	0.51

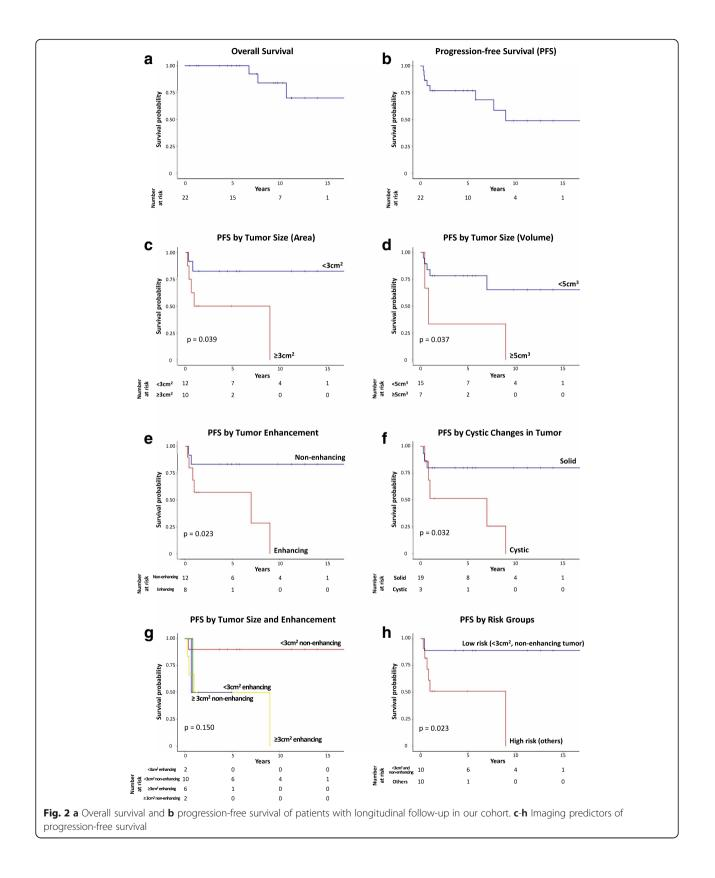

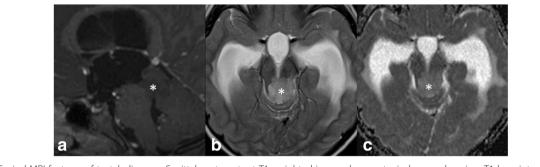

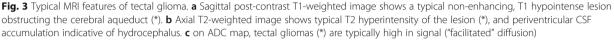

and progression (n = 8) (Additional file 5: Table S4), mean tumor measurements were 5.48 (±5.54) cm² and 9.61 (±8.35) cm², respectively, with mean increase of 88.19 (±51.49) %. All lesions enhanced at progression, with further increases in the extent and avidity of enhancement in those with pre-existing enhancement. One additional lesion (for a total of four out of eight) developed cystic change at progression, and intra-tumoral hemorrhage was evident in one patient. No significant alteration in rADC was observed at progression (P = 0.760).

Histopathologic and molecular features

Thirty patients had tumor tissue available for pathology review. They included seven patients treated at SJCRH and 23 referred for case review (Figs 1 and 4, Additional file 6: Table S5). Sixteen patients had tumor samples from initial diagnosis available and 14 had samples obtained at progression. All specimens were classified as LGG and showed bland cytology. Twenty-five samples (83%) displayed histopathological features similar to PA (WHO grade I). These tumors had a non-infiltrative growth pattern with biphasic, alternating loose and more compact architecture, similar to PAs of other sites. The tumor cells had piloid morphology. Microcystic regions, Rosenthal fibers and eosinophilic granular bodies were frequent findings. Five (17%) had histopathological features aligned best with diffuse astrocytoma (DA) (WHO grade II). These tumors had a diffusely infiltrative growth pattern similar to DAs of other sites. Only 1/14 samples obtained at progression (7.1%) exhibited a DA growth pattern, suggesting that such finding does not equate an increased risk of progression. BRAF duplication consistent with the presence of KIAA1549-BRAF fusion was present in 6/24 samples (25%), whereas BRAF V600E mutation was detected in 2/26 samples (7.7%). All eight samples with BRAF alterations exhibited a PA-like growth pattern. In contrast, none of the 24 samples evaluated harbored the histone H3 K27M mutation.

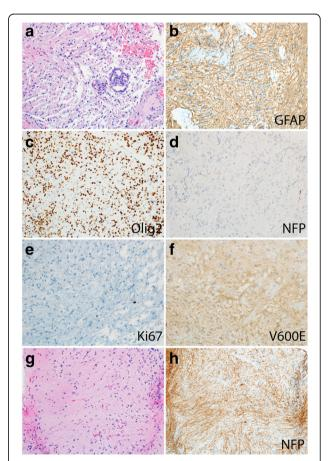

Fig. 4 Histologic features of tectal glioma. **a** Most tectal gliomas demonstrate typical morphologic features of pilocytic astrocytoma, including alternating loose and more compact architecture, bland cytology, Rosenthal fibers, and sclerotic vessels, as well as glomeruloid microvascular proliferation. **b**, **c** The tumor cells are diffusely and strongly positive for GFAP and Olig2. **d** Occasional entrapped axons are highlighted by neurofilament (NFP) staining. **e** Ki67 labeling is minimal. **f** *BRAF* V600E mutant protein is detected by immunohistochemical staining in a few cases. **g** Occasionally, tectal glioma may have a more diffuse growth pattern, similar to that of a diffuse astrocytoma, with numerous entrapped axons (highlighted by NFP staining, **h**)

The prognostic value of *BRAF* alterations could not be meaningfully interpreted with the limited sample size.

Genome-wide DNA methylation profiling

Analysis of genomic DNA methylation profiles by t-SNE plot and unsupervised cluster analysis demonstrated that TG harbors methylation patterns distinct from PAs of nearby sites (cerebellum, CBPA, and hypothalamus, HTPA) and also other brain tumors including rosette-forming glioneuronal tumor (RGNT), dysembryoplastic neuro-epithelial tumor (DNET), ganglioglioma (GG), sube-pendymal giant cell astrocytoma (SEGA), *MYB*-altered LGG, histone H3 K27M-mutant diffuse midline glioma (DMG), and IDH-mutant diffuse astrocytoma (AIDH) / oligodendroglioma (OIDH), and normal tissue from the hypothalamus (Hyp), pons, cerebellum (CB) and white matter (WM) (Fig. 5).

Discussion

We have reported imaging findings, histopathology, molecular analysis and outcomes of children with TG compiled over a period of three decades. The presentation of TG is often typified by symptoms of raised intracranial pressure and delayed diagnosis, with most reports describing a lead time of 3–6 months [1, 4, 5, 8, 15, 16, 37, 39, 41, 43, 45]. Misdiagnosis of TG as aqueductal stenosis based on CT, as in three of our patients, was common and was associated with even longer symptom durations before TG diagnosis [5]. The more widespread application of MRI for neuroimaging has resulted in incidental diagnoses of TG [1, 14, 17, 22, 26, 32–34, 41, 42, 48]. TG was an incidental finding in up to 27% of patients in various series and in an even higher percentage when MRI was part of a structured surveillance, as in children with NF1 [14, 33]. Whether TG diagnosis in this context is truly beneficial for patient outcomes remains uncertain [40].

Initial treatment of pediatric TG presented with obstructive hydrocephalus involves CSF diversion. VPS use has been associated with frequent failures, the need for revision, issues with MR compatibility, and over-shunting [4, 8, 15, 16, 28, 41]. Consequently, ETV has replaced shunt insertion as the preferred method of CSF diversion [9, 20, 26, 48]. Ommaya reservoirs can be safely inserted during ETV, allowing emergent CSF withdrawal in the event of ETV failure [10]. Concomitant tumor resection is best avoided because of its inherent risks [25]. Lapras and colleagues reported their experience in resecting 12 tectal plate lesions upfront, with GTR being achieved in nine patients and partial resection in three [25]. However, this accomplishment was at the expense of a vegetative state and death in one patient and surgical complications requiring early re-operation in four others, as well as other complications including visual-field defects, Parinaud syndrome, and mutism in further patients. Other studies reserved tumor biopsy/resection for disease progression [22, 43].

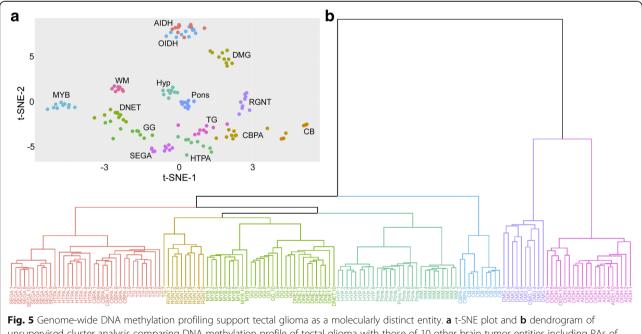

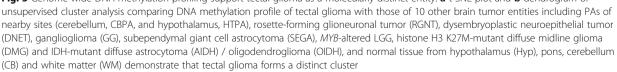

Similar to our cohort, around one-third of patients in the literature eventually required tumor-directed surgery, and visual deficits, gaze palsies, and intracranial hemorrhages remained significant complications. In view of the significant surgical morbidities, biopsy or resection of TG should only be reserved for tumors with an atypical radio-graphic appearance, and for debulking as well as to guide targeted treatment (such as *BRAF* and *MEK* inhibitors) at progression [5, 39, 42].

Adjuvant therapy with chemotherapy and/or focal radiation is often employed in patients with PD [4, 5, 14, 17, 21, 25, 30, 32, 34, 38, 41-43, 45]. In our study, significant predictors of progression included tumor size greater than 3cm², contrast enhancement and cystic changes at diagnosis, confirming the suggestions of previous reports [22, 34, 43]. To evaluate the role of adjuvant therapy and treatment outcome, we extensive reviewed clinical reports on pediatric TG (< 21 years at diagnosis, 5 or more patients) and combined with data from our cohort (Additional file 7: Table S6) [1, 4, 5, 7-9, 14-17, 20-22, 25, 26, 28, 30, 32-34, 37-39, 41-43, 45, 48]. Among 26 studies reporting details of adjuvant therapy, 56/463 patients (12.1%) received focal radiation with doses of 50.2-56.8Gy, whereas 26/463 (5.6%) received systemic therapy [1, 4, 5, 8, 9, 14-17, 21, 25, 26, 28, 30, 32-34, 37-39, 41-43, 45, 48]. Patient outcomes were reported in 28 studies, with 495/508 patients (97.4%) surviving for average durations ranging from 2 to 10 years at follow-up [1, 4, 5, 8, 9, 14-17, 20-22, 25, 26, 28, 30, 32-34, 37-39, 41-43, 45, 48]. In the studies describing PD (n = 24), 121 of 453 patients (26.7%) displayed clinical and/or radiographic PD, with the average duration from diagnosis to progression ranging from 3 months to 7.8 years [1, 4, 5, 8, 9, 14–17, 20–22, 28, 30, 32-34, 38, 39, 41-43, 48]. Of the 13 patients who died, eight died of PD (one had high-grade glioma [HGG]), one died of metastatic neuroblastoma, one died of VPS infection, and three deaths were from our series discussed earlier. These data suggest that the vast majority of children with TG, despite the risk of progression in a quarter, are long-term survivors with salvage adjuvant treatment. Such findings are striking in the context of most TG not being surgically removed and the extent of resection being one of the most important prognostic factors in other LGGs [35].

The unique clinical behavior of TG might be explained by its anatomical location and the differences in tumor biology among LGGs from various body sites. In our study, we for the first time interrogated the molecular distinctiveness of TG by performing targeted studies (of *BRAF* alterations and histone mutations) and genome-wide DNA methylation profiling. The frequency of *KIAA1549-BRAF* fusion (by the presence of *BRAF* locus duplication on iFISH) in TG (25%) appeared to be lower than that in PAs from the cerebellum (92%) and supratentorium (59%), whereas the frequency of BRAF V600E mutation (7.7%) appeared to be intermediate between the two (0% and 10% respectively) [3, 52]. Despite the extra-tectal extension of a proportion of tumors, the lack of histone H3 K27M mutations in all 24 samples supported the biological distinctiveness of TG from other midline diffuse gliomas of the brainstem, which are often characterized by such histone mutations and a more aggressive clinical course. DNA methylation profiling has established a role in defining clinically relevant subgroups in CNS tumors such as medulloblastoma, ependymoma and HGG [12, 31, 51]. Our comparison of the methylation profiles of TG and cerebellar/hypothalamic PAs revealed molecular heterogeneity among these morphologically similar lesions, further supporting the biological uniqueness of TG.

Pediatric TG should be considered a chronic disease, in which care for long-term morbidities is of paramount importance. Caregivers should be informed of the common long term morbidities in patients with TG including chronic headache, persistent visual symptoms and neurocognitive impairments [1, 4, 14, 16, 20, 22, 25, 28, 29, 39, 43, 48]. Neuropsychologic assessments in our cohort suggested areas of deficit in working memory, processing speed and academics, specifically math, thus adding to prior reports of problems in visual attention deficits, behavior problems, and academic achievement, calling for neuropsychologic evaluation as standard of care in patients with TG [1, 14]. Despite the retrospective nature of our analysis and limitation on available material and follow-up information on some of the cases, we comprehensively addressed the clinical, imaging, histologic and molecular distinctiveness of TG. Our findings provide evidence supporting TG as a distinct diagnostic entity.

Conclusion

Tectal glioma is a clinically indolent disease and biologically distinct from other LGGs. Symptoms are frequently due to obstructive hydrocephalus and diagnosis can be made based on typical MRI features. CSF diversion by ETV is sufficient for most patients. Disease progression may be predicted by size, contrast enhancement and cystic change on initial MRI. Long-term follow-up for morbidities including neuropsychologic impairments is necessary for patients with this chronic illness.

Additional files

Additional file 1: Figure S1. Number of patients who underwent clinical, radiologic and pathologic review in our cohort. (TIF 881 kb) Additional file 2: Table S1. Demographics and presenting symptoms in patients treated at SICRH. (DOCX 23 kb) Additional file 3: Table S2. Characteristics of patients who underwent neuropsychologic testing in our cohort. (DOCX 22 kb)

Additional file 4: Table S3. Centrally reviewed diagnostic imaging features in our study cohort. (DOCX 27 kb)

Additional file 5: Table S4. Evolution of imaging features at disease progression. (DOCX 24 kb)

Additional file 6: Table S5. Histopathologic features and molecular findings. (DOCX 24 kb)

Additional file 7: Table S6. Summary of literature on pediatric tectal glioma. (DOCX 47 kb)

Acknowledgements

The authors would like to thank Emily Walker in the Hartwell Center of St. Jude Children's Research Hospital for her technical support on genomic DNA methylation profiling, Raven Holcomb and Alice Slusher in the Department of Pathology for their assistant in performing immunohistochemistry and tissue processing, Susana Raimondi and James Dalton in the Department of Pathology for their assistance in performing fluorescence in situ hybridization, Matthew Lear at St. Jude Biorepository for his assistance in providing study material, Dianne Scott and Stacey Davis in the Department of Pathology for administrative support, and Keith A. Laycock, PhD, ELS for scientific editing of the manuscript.

Funding

JC receives research support from the American Lebanese Syrian Associated Charities (ALSAC) through the Department of Pathology of St. Jude Children's Research Hospital.

Availability of data and materials

The datasets used and/or analyzed during the current study are available from the corresponding authors upon reasonable request.

Authors' contributions

APYL, JHH, LMJ, MG, SA, SW, PK, AG, JC and IQ analyzed and interpreted the results. JHH performed central review of the imaging findings. JC performed central pathology review. LMJ and MG reviewed and analyzed the neuropsychological assessment data. APYL, YG, JC and IQ collected the patient cohort. SW performed statistical analysis. XL and JC performed molecular analysis. APYL, JHH, LMJ, MG, XL, JC and IQ wrote the manuscript. All authors read and approved the final manuscript.

Ethics approval and consent to participate

This study has been approved by Institutional Review Board (XPD15–104, XPD18–006).

Consent for publication

Not applicable.

Competing interests

The authors declare that they have no competing interests.

Publisher's Note

Springer Nature remains neutral with regard to jurisdictional claims in published maps and institutional affiliations.

Author details

¹Department of Oncology, St. Jude Children's Research Hospital, 262 Danny Thomas Place, MS 260, Memphis 38105-3678, TN, USA. ²Department of Diagnostic Imaging, St. Jude Children's Research Hospital, Memphis, TN, USA. ³Department of Psychology, St. Jude Children's Research Hospital, Memphis, TN, USA. ⁴Department of Radiation Oncology, St. Jude Children's Research Hospital, Memphis, TN, USA. ⁵Department of Biostatistics, St. Jude Children's Research Hospital, Memphis, TN, USA. ⁶Department of Pathology, St. Jude Children's Research Hospital, 262 Danny Thomas Place, MS 250, Memphis 38105-3678, TN, USA. ⁷Department of Surgery, St. Jude Children's Research Hospital, Memphis, TN, USA. ⁸Department of Neurosurgery, University of Tennessee Health Science Center, Memphis, TN, USA. ⁹Le Bonheur Neuroscience Institute, Le Bonheur Children's Hospital, Memphis, TN, USA. ¹⁰Semmes Murphey Clinic, Memphis, TN, USA.

Received: 18 September 2018 Accepted: 19 September 2018 Published online: 25 September 2018

References

- Aarsen FK, Arts WF, Van Veelen-Vincent ML, Lequin MH, Catsman-Berrevoets CE (2014) Long-term outcome in children with low grade tectal tumours and obstructive hydrocephalus. Eur J Paediatr Neurol 18:469–474
- Aryee MJ, Jaffe AE, Corrada-Bravo H, Ladd-Acosta C, Feinberg AP, Hansen KD, Irizarry RA (2014) Minfi: a flexible and comprehensive bioconductor package for the analysis of Infinium DNA methylation microarrays. Bioinformatics 30:1363–1369. https://doi.org/10.1093/bioinformatics/btu049
- Bergthold G, Bandopadhayay P, Hoshida Y, Ramkissoon S, Ramkissoon L, Rich B, Maire CL, Paolella BR, Schumacher SE, Tabak B (2015) Expression profiles of 151 pediatric low-grade gliomas reveal molecular differences associated with location and histological subtype. Neuro-Oncology 17: 1486–1496
- Bowers DC, Georgiades C, Aronson LJ, Carson BS, Weingart JD, Wharam MD, Melhem ER, Burger PC, Cohen KJ (2000) Tectal gliomas: natural history of an indolent lesion in pediatric patients. Pediatr Neurosurg 32:24–29
- Boydston WR, Sanford RA, Muhlbauer MS, Kun LE, Kirk E, Dohan JFC, Schweitzer JB (1991) Gliomas of the Tectum and periaqueductal region of the mesencephalon. Pediatr Neurosurg 17:234–238
- Capper D, Jones DTW, Sill M, Hovestadt V, Schrimpf D, Sturm D, Koelsche C, Sahm F, Chavez L, al RDE (2018) DNA methylation-based classification of central nervous system tumours. Nature 555:469–474. https://doi.org/10. 1038/nature26000
- Dabscheck G, Prabhu SP, Manley PE, Goumnerova L, Ullrich NJ (2015) Risk of seizures in children with tectal gliomas. Epilepsia 56:e139–e142. https://doi. org/10.1111/epi.13080
- Dağlıoğlu E, Çataltepe O, Akalan N (2003) Tectal gliomas in children: the implications for natural history and management strategy. Pediatr Neurosurg 38:223–231
- Diaz RJ, Girgis FM, Hamiltonn MG (2014) Endoscopic third ventriculostomy for hydrocephalus due to tectal glioma. Can J Neurol Sci 41:476–481
- Drake J, Chumas P, Kestle J, Pierre-Kahn A, Vinchon M, Brown J, Pollack IF, Arai H (2006) Late rapid deterioration after endoscopic third ventriculostomy: additional cases and review of the literature. J Neurosurg Pediatr 105:118–126
- 11. Elliott CD (2007) Differential ability scales, 2nd edn. Harcourt Assessment, City, San Antonio, TX
- Ellison DW, Kocak M, Dalton J, Megahed H, Lusher ME, Ryan SL, Zhao W, Nicholson SL, Taylor RE, Bailey S et al (2011) Definition of disease-risk stratification groups in childhood medulloblastoma using combined clinical, pathologic, and molecular variables. Journal of clinical oncology : official journal of the American Society of Clinical Oncology 29:1400–1407. https:// doi.org/10.1200/jco.2010.30.2810
- Fortin JP, Labbe A, Lemire M, Zanke BW, Hudson TJ, Fertig EJ, Greenwood CM, Hansen KD (2014) Functional normalization of 450k methylation array data improves replication in large cancer studies. Genome Biol 15:503. https://doi.org/10.1186/s13059-014-0503-2
- Gass D, Dewire M, Chow L, Rose SR, Lawson S, Stevenson C, Pai AL, Jones B, Sutton M, Lane A (2015) Pediatric tectal plate gliomas: a review of clinical outcomes, endocrinopathies, and neuropsychological sequelae. J Neuro-Oncol 122:169–177
- Gomez-Gosalvez F, Menor F, Morant A, Clemente F, Escriva P, Carbonell J, Mulas F (2000) Tectal tumours in paediatrics. A review of eight patients Revista de neurologia 33:605–611
- Grant GA, Avellino AM, Loeser JD, Ellenbogen RG, Berger MS, Roberts TS (1999) Management of intrinsic gliomas of the tectal plate in children. Pediatr Neurosurg 31:170–176
- Griessenauer CJ, Rizk E, Miller JH, Hendrix P, Tubbs RS, Dias MS, Riemenschneider K, Chern JJ (2014) Pediatric tectal plate gliomas: clinical and radiological progression, MR imaging characteristics, and management of hydrocephalus. J Neurosurg Pediatr 13:13–20
- Guillamo J-S, Doz F, Delattre J-Y (2001) Brain stem gliomas. Curr Opin Neurol 14:711–715
- 19. Jastak S, Wilkinson G (1984) Wide Range Achievement Test Revised. Jastak Associates, City, Wilmington, DE

- 20. Javadpour M, Mallucci C (2004) The role of neuroendoscopy in the management of tectal gliomas. Childs Nerv Syst 20:852–857
- Kaufmann A, Gerber NU, Kandels D, Azizi AA, Schmidt R, Warmuth-Metz M, Pietsch T, Kortmann R-D, Gnekow AK, Grotzer MA (2018) Management of Primary Tectal Plate low-Grade Glioma in pediatric patients: results of the multicenter treatment study SIOP-LGG 2004. Neuropediatrics
- Kershenovich A, Silman Z, de Rungs D, Koral K, Gargan L, Weprin B (2016) Tectal lesions in children: a long-term follow-up volumetric tumor growth analysis in surgical and nonsurgical cases. Pediatr Neurosurg 51:69–78
- Koral K, Alford R, Choudhury N, Mossa-Basha M, Gargan L, Gimi B, Gao A, Zhang S, Bowers DC, Koral KM (2014) Applicability of apparent diffusion coefficient ratios in preoperative diagnosis of common pediatric cerebellar tumors across two institutions. Neuroradiology 56:781–788
- 24. Krijthe J (2015) Rtsne: T-Distributed Stochastic Neighbor Embedding using a Barnes-Hut Implementation, https://github.com/jkrijthe/Rtsne
- Lapras C, Bognar L, Turjman F, Villanyi E, Mottolese C, Fischer C, Jouvet A, Guyotat J (1994) Tectal plate gliomas. Part I: microsurgery of the tectal plate gliomas. Acta Neurochir 126:76–83
- Li KW, Roonprapunt C, Lawson HC, Abbott IR, Wisoff J, Epstein F, Jallo GI (2005) Endoscopic third ventriculostomy for hydrocephalus associated with tectal gliomas. Neurosurg Focus 18:1–4
- 27. Maechler M, Rousseeuw P, Struyf A, Hubert M, Hornik K (2018) Cluster: cluster analysis basics and extensions. R package version 2.0.7-1.:
- May PL, Blaser SI, Hoffman HJ, Humphreys RP, Harwood-Nash DC (1991) Benign intrinsic tectal "tumors" in children. J Neurosurg 74:867–871
- Mohme M, Fritzsche FS, Mende KC, Matschke J, Löbel U, Kammler G, Westphal M, Emami P, Martens T (2018) Tectal gliomas: assessment of malignant progression, clinical management, and quality of life in a supposedly benign neoplasm. Neurosurg Focus 44:E15
- Mottolese C, Szathmari A, Beuriat PA, Frappaz D, Jouvet A, Hermier M (2015) Tectal plate tumours. Our experience with a paediatric surgical series Neurochirurgie 61:193–200. https://doi.org/10.1016/j.neuchi.2013.12.007
- Pajtler KW, Witt H, Sill M, Jones DT, Hovestadt V, Kratochwil F, Wani K, Tatevossian R, Punchihewa C, Johann P (2015) Molecular classification of ependymal tumors across all CNS compartments, histopathological grades, and age groups. Cancer Cell 27:728–743
- Pollack IF, Pang D, Albright AL (1994) The long-term outcome in children with late-onset aqueductal stenosis resulting from benign intrinsic tectal tumors. J Neurosurg 80:681–688
- Pollack IF, Shultz B, Mulvihill JJ (1996) The management of brainstem gliomas in patients with neurofibromatosis 1. Neurology 46:1652–1660
- Poussaint TY, Kowal JR, Barnes PD, Zurakowski D, Anthony DC, Goumnerova L, Tarbell NJ (1998) Tectal tumors of childhood: clinical and imaging followup. Am J Neuroradiol 19:977–983
- Qaddoumi I, Sultan I, Gajjar A (2009) Outcome and prognostic features in pediatric gliomas : a review of 6212 cases from the surveillance, epidemiology and end results (SEER) database. Cancer 115:5761–5770. https://doi.org/10.1002/cncr.24663
- 36. R Core Team (2018) R: A language and environment for statistical computing https://www.R-project.org/
- Ramelli GP, Cortesi C, Boscherini D, Faggin R, Bianchetti MG (2011) Agedependent presentation of tectal plate tumors: preliminary observations. J Child Neurol 26:377–380
- Ramina R, Coelho Neto M, Fernandes YB, Borges G, Honorato DC, Arruda WO (2005) Intrinsic tectal low grade astrocytomas: is surgical removal an alternative treatment? Long-term outcome of eight cases. Arq Neuropsiquiatr 63:40–45
- Robertson PL, Muraszko KM, Brunberg JA, Axtell RA, Dauser RC, Turrisi AT (1995) Pediatric midbrain tumors: a benign subgroup of brainstem gliomas. Pediatr Neurosurg 22:65–73
- Roth J, Keating RF, Myseros JS, Yaun AL, Magge SN, Constantini S (2012) Pediatric incidental brain tumors: a growing treatment dilemma. J Neurosurg Pediatr 10:168–174
- 41. Squires LA, Allen JC, Abbott R, Epstein FJ (1994) Focal tectal tumors management and prognosis. Neurology 44:953–953
- 42. Stark AM, Fritsch MJ, Claviez A, Dörner L, Mehdorn HM (2005) Management of tectal glioma in childhood. Pediatr Neurol 33:33–38
- Ternier J, Wray A, Puget S, Bodaert N, Zerah M, Sainte-Rose C (2006) Tectal plate lesions in children. J Neurosurg Pediatr 104:369–376

- 44. van der Maaten LJP, Hinton GE (2008) Visualizing High-Dimensional Data Using t-SNE. Journal of Machine Learning ResearchNov (9): 2579–2605
- Vandertop WP, Hoffman HJ, Drake JM, Humphreys RP, Rutka JT, Amstrong DC, Becker LE (1992) Focal midbrain tumors in children. Neurosurgery 31: 186-194
- 46. Wechsler D (2009) Wechsler individual achievement test, 3rd edn. Psychological Corporation, City, San Antonio, TX
- Wechsler D (2014) Wechsler intelligence scale for children, 5th edn. Pearson, City, Bloomington, MN
- Wellons lii JC, Tubbs RS, Banks JT, Grabb B, Blount JP, Oakes WJ, Grabb PA (2002) Long-term control of hydrocephalus via endoscopic third ventriculostomy in children with tectal plate gliomas. Neurosurgery 51:63–68
- Wen PY, Chang SM, Van den Bent MJ, Vogelbaum MA, Macdonald DR, Lee EQ (2017) Response assessment in Neuro-oncology clinical trials. J Clin Oncol 35:2439–2449. https://doi.org/10.1200/JCO.2017.72.7511
- Woodcock RW, KS MG, Mather N (2001) Woodcock-Johnson III tests of achievement. Riverside Publishing, City, Itasca, IL
- Wu G, Diaz AK, Paugh BS, Rankin SL, Ju B, Li Y, Zhu X, Qu C, Chen X, Zhang J et al (2014) The genomic landscape of diffuse intrinsic pontine glioma and pediatric non-brainstem high-grade glioma. Nat Genet 46:444–450. https://doi.org/10.1038/ng.2938
- Zhang J, Wu G, Miller CP, Tatevossian RG, Dalton JD, Tang B, Orisme W, Punchihewa C, Parker M, al QI (2013) Whole-genome sequencing identifies genetic alterations in pediatric low-grade gliomas. Nat Genet 45:602–612

Ready to submit your research? Choose BMC and benefit from:

- fast, convenient online submission
- thorough peer review by experienced researchers in your field
- rapid publication on acceptance
- support for research data, including large and complex data types
- gold Open Access which fosters wider collaboration and increased citations
- maximum visibility for your research: over 100M website views per year

At BMC, research is always in progress.

Learn more biomedcentral.com/submissions

