Case Report

Diagnostic Genetics

Ann Lab Med 2013;33:217-220 http://dx.doi.org/10.3343/alm.2013.33.3.217 ISSN 2234-3806 eISSN 2234-3814

ANNALS OF LABORATORY MEDICINE

Identification of *ATM* Mutations in Korean Siblings with Ataxia-Telangiectasia

Hee Jae Huh, M.D.^{1,*}, Kyoo-ho Cho, M.D.^{2,*}, Ji Eun Lee, M.D.², Min-Jung Kwon, M.D.¹, Chang-Seok Ki, M.D.¹, and Phil Hyu Lee, M.D.²

Department of Laboratory Medicine and Genetics¹, Samsung Medical Center, Sungkyunkwan University School of Medicine, Seoul; Department of Neurology², Yonsei University College of Medicine, Seoul, Korea

Ataxia-telangiectasia (A-T) is a rare autosomal recessive neurodegenerative disorder. It is characterized by early-onset, progressive cerebellar ataxia, oculomotor apraxia, choreoathetosis, conjunctival telangiectasias, immunodeficiency, and an increased risk of malignancy. Although A-T is known to be the most common cause of progressive cerebellar ataxia in childhood, there have been no confirmed cases in Korea. We report the clinical and genetic findings of Korean siblings who presented with limb and truncal ataxia, oculomotor apraxia, choreoathetosis, and telangiectasias of the eyes. Sequence analysis of the ataxia-telangiectasia mutated (*ATM*) gene revealed a known missense mutation (c.8546G>C; p.Arg2849Pro) and a novel intronic variant of intron 17 (c.2639-19_2639-7del13). Reverse-transcription PCR and sequencing analysis revealed that the c.2639-19_2639-7del13 variant causes a splicing aberration that potentiates skipping exon 18. Because A-T is quite rare in Korea, the diagnosis of A-T in Korean patients can be delayed. We recommend that a diagnosis of A-T should be suspected in Korean patients exhibiting the clinical features of A-T.

Received: June 5, 2012 Revision received: November 16, 2012 Accepted: January 29, 2013

Corresponding author: Chang-Seok Ki Department of Laboratory Medicine and Genetics, Samsung Medical Center, Sungkyunkwan University School of Medicine, 81 Irwon-ro, Gangnam-gu, Seoul 135-710, Korea Tel: +82-2-3410-2709 Fax: +82-2-3410-2719 E-mail: changski@skku.edu

Co-corresponding author: Phil Hyu Lee Department of Neurology, Yonsei University College of Medicine, 50 Yonsei-ro, Seodaemun-gu, Seoul 120-752, Korea Tel: +82-2-2228-1608 Fax: +82-2-393-0705 E-mail: phisland@chol.net

*These two authors contributed equally to the work as first authors.

© The Korean Society for Laboratory Medicine.

This is an Open Access article distributed under the terms of the Creative Commons Attribution Non-Commercial License (http://creativecommons.org/licenses/by-nc/3.0) which permits unrestricted non-commercial use, distribution, and reproduction in any medium, provided the original work is properly cited.

Key Words: Ataxia, Ataxia telangiectasia, Ataxia telangiectasia mutated protein, Korea

INTRODUCTION

Ataxia-telangiectasia (A-T; MIM #208900) is an autosomal recessive, multi-system disorder with onset during childhood that is characterized by progressive cerebellar ataxia, oculomotor apraxia, oculocutaneous telangiectasias, choreoathetosis, immunodeficiency, frequent infections, elevated alpha-fetoprotein (AFP) levels, chromosomal instability, and an increased risk of malignancy, particularly leukemia and lymphoma [1]. A-T cells are hypersensitive to ionizing radiation and radiomimetic chemicals because of defects in cell cycle checkpoints that are normally activated by DNA damage [2].

The ataxia-telangiectasia mutated (*ATM*) gene-localized on chromosome 11 at position q22-23–has been identified by positional cloning [3]. The gene encodes a large protein, *ATM*, with a molecular mass of approximately 350 kDa. The protein encoded by the *ATM* gene belongs to the phosphatidylinositol (PI)3/PI4 kinase family, which is a cell cycle checkpoint kinase.

The protein functions as a regulator of a wide variety of downstream proteins, including tumor suppressor proteins p53 and BRCA1, checkpoint kinase CHK2, checkpoint proteins RAD17 and RAD9, and the DNA repair protein NBS1 [4]. Most *ATM* mutations are private mutations and, to date, no mutational hotspots have been identified in the *ATM* gene.

Although A-T is known in most countries to be the most common cause of progressive cerebellar ataxia in childhood, there have been no confirmed cases in Korea. In this report, we present the clinical features of a pair of Korean siblings with A-T that were found to be heterozygous for two *ATM* gene mutations.

CASE REPORT

1. Clinical findings

An 8-yr-old boy and his 6-yr-old sister presented to the neurology outpatient clinic with a chief complaint of progressive ataxia. The patients displayed progressive limb and truncal ataxia, as well as involuntary movements of the extremities. There was no history of perinatal complications, cognitive dysfunction, or seizures. The proband had developed recurrent respiratory infections. The parents were healthy, non-consanguineous ethnic Koreans. The proband was the first child in his family, and no family history other than the two patients was known.

The proband first presented to the pediatrics clinic four years prior to the neurology visit. A blood test at the initial visit showed mild anemia (11.6 g/dL), thrombocytosis (441×10^9 /L), and an elevated phosphate level (5.2 mg/dL). Serum levels of lactate, pyruvate, and cholesterol were within normal limits. There were no detectable abnormalities in the urine, and the levels of serum amino acids and urine organic amino acids were normal. Left undiagnosed for three years, the patient had only received conservative care and rehabilitation.

When both siblings presented to the department of neurology, the proband exhibited more severe symptoms. A neurological examination revealed the presence of limb and truncal ataxia, oculomotor apraxia with gaze-evoked nystagmus, and choreo-athetosis of the bilateral extremities. There was no cranial nerve dysfunction, motor weakness, or sensory dysfunction. Deep tendon reflexes were decreased. Ophthalmologic evaluation did not reveal telangiectasia in either of the children. The AFP level was increased (119.68 IU/mL) in the proband's serum. No chromosomal abnormalities were found. The number of CAG repeats was not increased in the genes for spinocerebellar ataxia type 1, 2, 3, 6, 7, 8, or 17. Cerebellar atrophy on brain magnetic resonance imaging (MRI) images taken two years prior to the visit

was more prominent than that in the initial image taken 4 yr ago.

2. Molecular genetic analysis

After obtaining informed consent from the parents, the genomic DNA was isolated from peripheral blood leukocytes of the proband and his siblings by using a Wizard genomic DNA purification kit (Promega, Madison, WI, USA). All the coding exons and flanking intronic regions of the *ATM* gene were amplified using primer sets designed by the authors (sequences available upon request). PCR was performed using a thermal cycler (Model 9700; Applied Biosystems, Foster City, CA, USA). Direct sequencing was performed using an ABI Prism 3130xl Genetic Analyzer (Applied Biosystems) with a BigDye Terminator Cycle Sequencing-Ready Reaction Kit (Applied Biosystems).

RNA was extracted to perform reverse-transcription PCR (RT-PCR). cDNA was generated using an RNA PCR kit (Applied Biosystems). RT-PCR–based sequencing was performed using a set of primers (RT-F, 5'-CCAATTCTTCACAGTAATTTTCCTC-3'; RT-R, 5'-CGATACAAAGAACACACATTGGA-3'). The PCR product obtained was subjected to direct sequencing as described above.

The cDNA nucleotide sequences of the gene examined were numbered according to the GenBank accession number NM_000051.3 for *ATM*. The mutation nomenclature used here follows the recommendations of the Human Genome Variation Society (http://www.hgvs.org/mutnomen/).

3. Molecular genetic findings

In the proband, a previously reported heterozygous mutation at position 8,546 (c.8546G>C; p.Arg2849Pro) [5] and a 13-base deletion in intron 17 (c.2639-19_2639-7del13) were identified (Fig. 1). RT-PCR analysis revealed that the intronic variant resulted in a marked increase of an aberrant transcript missing exon 18 (954 bp) that was only faintly observed in normal controls (Fig. 2). These two variants were also present in the affected sister, but they were absent in the proband's healthy brother. In addition, the c.2639-19_2639-7del13 variant was not found in 100 control chromosomes.

DISCUSSION

A-T is a rare neurodegenerative disease, but in most countries, it is the most frequent autosomal recessive cause of progressive cerebellar ataxia in childhood [6]. A-T has a wide ethnic and geographic distribution. The prevalence of A-T has been re-

Sister

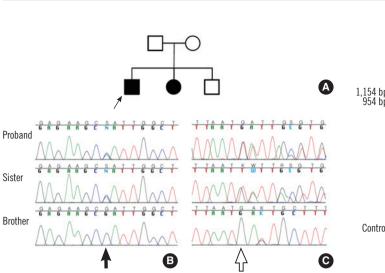

Fig. 1. (A) Pedigree of the family with A-T and (B-C) genomic DNA sequence analysis of the ATM gene in the proband and his siblings. (B) The patient was identified as being compound heterozygous for mutations of the ATM gene. The solid arrow indicates overlapping peaks at nucleotide position 8,546 because of a heterozygous G>C transition (c.8546G>C, p.Arg2849Pro). (C) The open arrow indicates the presence of successive double peaks at nucleotide position 2,639-19, suggesting the deletion of 13 base pairs (c.2639-19 2639-7delGAGTGCTTTTTAT).

Abbreviations: A-T, ataxia-telangiectasia; ATM, ataxia-telangiectasia mutated.

ported to range from 1 in 40,000 to 1 in 300,000 live births, depending on the geographic or ethnic region [7, 8]. Moreover, the type and frequency of specific mutations in different localities can vary widely, with some regions having a specific founder mutation [9, 10]. In Asia, a nationwide survey was conducted to identify A-T patients in Japan, and the first reports of Chinese patients with ATM mutations surfaced in 2006 [11, 12]. The prevalence of A-T in the Korean population appears to be extremely low, with only a few cases reported thus far [13, 14]. The precise incidence, clinical characteristics, and genetics of A-T in the Korean population are unknown because of a lack of epidemiological surveys.

The patients in this study showed signs and symptoms of A-T. such as cerebellar ataxia, oculomotor apraxia, and elevated AFP levels. Contrary to the commonly associated characteristics, these patients' eyes and skin were without telangiectasias. Therefore, variant A-T-defined as the absence or presence later in life of some of the hallmarks of classic A-T-could not be ruled out, although telangiectasia may appear several years after the onset of neurologic symptoms [15-17].

On mutation analysis, our patients were shown to have two heterozygous variants. The c.8546G>C (p.Arg2849Pro) mutation, located in exon 58, is a known mutation that was first described by Sandoval et al. [5]. This mutation was reported to re-

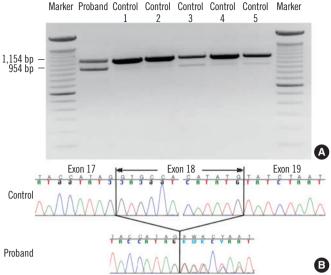

ANNALS OF

FD

ABORATORY

CINE

Fig. 2. RT-PCR sequencing of the ATM gene. (A) Electrophoresis of RT-PCR products using the primer pair described in the Case Report demonstrates an additional band (954 bp), as well as the expected band (1,154 bp), in the proband. The density of the aberrant band is much stronger in the proband than in controls. (B) Sequencing of the RT-PCR products demonstrated the aberrant skipping of exon 18.

Abbreviations: RT-PCR, reverse-transcription polymerase chain reaction; ATM, ataxia-telangiectasia mutated.

side within the kinase domain and to affect residues that are highly conserved in the ATM-homologous proteins of different species. In addition, a novel c.2639-19_2639-7del13 variant in intron 17 was identified. RT-PCR analysis of the ATM mRNA showed that this variant resulted in aberrant skipping of exon 18. Although a small amount of alternatively spliced transcript without exon 18 was detected in normal controls, the amount of aberrant transcript markedly increased with the variant.

The clinical diagnosis of A-T is difficult when typical manifestations such as telangiectasia are absent. In addition, A-T is quite rare in Korea, which could lead to a delay in the diagnosis. Detecting ATM mutations in A-T patients could be useful diagnostically, especially in the early stages or in variant A-T. Although curative treatment strategies are not available for A-T, early diagnosis is of particular importance, given the increased risk of malignancy. The early recognition of A-T is a prerequisite to provide a correct prognosis and appropriate rehabilitation and support, including the avoidance of diagnostic X-ray procedures because of A-T-related radiosensitivity [16, 17].

Unfortunately, we could not confirm the compound heterozygosity of the 2 variants identified in this study, because both parents of the patients refused genetic testing for themselves, and the younger sibling of the patients did not have either of the

ANNALS OF LABORATORY MEDICINE

two variants. Nevertheless, the presence of a novel splicing variant, as well as a known mutation in the two patients with A-T, highly suggests that the two variants might be causative mutations in the siblings.

In conclusion, this study reports Korean siblings with A-T carrying a known mutation and a novel splicing variant of the *ATM* gene. It should be noted that the diagnosis of A-T should be suspected, even in Korea, in patients exhibiting the clinical features of A-T. This study highlights the need for additional research on a large set of patients in this regional population. It is expected that such studies will help us better understand this serious disorder and develop appropriate therapeutic strategies.

Authors' Disclosures of Potential Conflicts of Interest

No potential conflicts of interest relevant to this article were reported.

Acknowledgement

This work was supported by a Samsung Biomedical Research Institute (SBRI) grant (C-B0-206-3).

REFERENCES

- Biton S, Barzilai A, Shiloh Y. The neurological phenotype of ataxia-telangiectasia: solving a persistent puzzle. DNA Repair (Amst) 2008;7:1028-38.
- 2. Beamish H, Khanna KK, Lavin MF. Ionizing radiation and cell cycle progression in ataxia telangiectasia. Radiat Res 1994;138(S1):S130-3.
- Gatti RA, Berkel I, Boder E, Braedt G, Charmley P, Concannon P, et al. Localization of an ataxia-telangiectasia gene to chromosome 11q22-23. Nature 1988;336:577-80.

- Foray N, Marot D, Gabriel A, Randrianarison V, Carr AM, Perricaudet M, et al. A subset of ATM- and ATR-dependent phosphorylation events requires the BRCA1 protein. EMBO J 2003;22:2860-71.
- Sandoval N, Platzer M, Rosenthal A, Dörk T, Bendix R, Skawran B, et al. Characterization of ATM gene mutations in 66 ataxia telangiectasia families. Hum Mol Genet 1999;8:69-79.
- Moreira MC, Barbot C, Tachi N, Kozuka N, Uchida E, Gibson T, et al. The gene mutated in ataxia-ocular apraxia 1 encodes the new HIT/Znfinger protein aprataxin. Nat Genet 2001;29:189-93.
- Verhagen MM, Last JI, Hogervorst FB, Smeets DF, Roeleveld N, Verheijen F, et al. Presence of ATM protein and residual kinase activity correlates with the phenotype in ataxia-telangiectasia: a genotype-phenotype study. Hum Mutat 2012;33:561-71.
- 8. Woods CG, Bundey SE, Taylor AM. Unusual features in the inheritance of ataxia telangiectasia. Hum Genet 1990;84:555-62.
- Campbell C, Mitui M, Eng L, Coutinho G, Thorstenson Y, Gatti RA. ATM mutations on distinct SNP and STR haplotypes in ataxia-telangiectasia patients of differing ethnicities reveal ancestral founder effects. Hum Mutat 2003;21:80-5.
- Telatar M, Teraoka S, Wang Z, Chun HH, Liang T, Castellvi-Bel S, et al. Ataxia-telangiectasia: identification and detection of founder-effect mutations in the ATM gene in ethnic populations. Am J Hum Genet 1998;62:86-97.
- Morio T, Takahashi N, Watanabe F, Honda F, Sato M, Takagi M, et al. Phenotypic variations between affected siblings with ataxia-telangiectasia: ataxia-telangiectasia in Japan. Int J Hematol 2009;90:455-62.
- Jiang H, Tang B, Xia K, Hu Z, Shen L, Tang J, et al. Mutation analysis of the ATM gene in two Chinese patients with ataxia telangiectasia. J Neurol Sci 2006;241:1-6.
- 13. Kang DW, Ahn SS, Jeon BS. A case of ataxia telangiectasia. J Korean Neurol Assoc 1997;15:895-9.
- Song MH, Kim EJ, Sung TJ, Shin SH, Lee KH, Kim HD. A Case of progressive elevation of serum gamma-GTP level in ataxia-telangiectasia. J Korean Child Neurol Soc 2006;14:363-8.
- 15. Saunders-Pullman RJ and Gatti R. Ataxia-telangiectasia: without ataxia or telangiectasia? Neurology 2009;73:414-5.
- Verhagen MM, Abdo WF, Willemsen MA, Hogervorst FB, Smeets DF, Hiel JA, et al. Clinical spectrum of ataxia-telangiectasia in adulthood. Neurology 2009;73:430-7.
- Gilad S, Chessa L, Khosravi R, Russell P, Galanty Y, Piane M, et al. Genotype-phenotype relationships in ataxia-telangiectasia and variants. Am J Hum Genet 1998;62:551-61.