



Since January 2020 Elsevier has created a COVID-19 resource centre with free information in English and Mandarin on the novel coronavirus COVID-19. The COVID-19 resource centre is hosted on Elsevier Connect, the company's public news and information website.

Elsevier hereby grants permission to make all its COVID-19-related research that is available on the COVID-19 resource centre - including this research content - immediately available in PubMed Central and other publicly funded repositories, such as the WHO COVID database with rights for unrestricted research re-use and analyses in any form or by any means with acknowledgement of the original source. These permissions are granted for free by Elsevier for as long as the COVID-19 resource centre remains active.

Brain inflammatory thrombogenic vasculopathy related with SARS-CoV-2 infection



Vasculopatía trombotogénica inflamatoria del cerebro relacionada con la infección del SARS-CoV-2

Dear Editor:

The SARS-CoV-2 virus was first identified in December 2019 in the city of Wuhan, China. This novel betacoronaviridae has been related with several neurological symptoms and complication, as anosmia, headache, seizure and stroke.¹ The relationship with stroke could be explained by coagulopathy and endothelial dysfunction and there is a theoretical risk for large-vessel stroke.² We report a 70-years-old man with subacute encephalopathy due to a multiple brain acute vascular lesions presumably related with Covid-19 vasculopathy.

We present a 70-year-old man with a diagnosis of Bence-Jones light chain disease that was admitted to hospital at the end of March complained about fever and cough. The temperature was 38 °C (100.4 °F). Neurological examination at admission was unremarkable. A chest X-ray was performed, showing new bilateral infiltrates and PCR for SARS-CoV-2 was positive. The patient was started with hydroxychloroquine and support oxygen therapy for 7 days. Ten days later,

the patient experienced began with an episode of subacute disorientation and conduct disorder, without any neurological focal symptomatology. We performed an unenhanced cranial CT that showed multiple low attenuate hypodense brain and cerebellar lesions, and a brain MRI with angiographic sequence acquired a week later confirmed multiple supra and infratentorial subacute ischemic lesions, without large and medium vessel occlusion or stenosis (Fig. 1a and b). An extended study that included transthoracic and transesophageal echocardiography, antiphospholipid antibodies, supra aortic arteries study was normal. Therefore, it was decided to start anticoagulant treatment, with a good evolution until the resolution of the clinical situation. Discussion

We present a patient with Bence-Jones light chain disease and Covid-19 that developed an encephalopathy due to multivascular acute lesions. We hypothesize that the lesions could be related with a SARS-CoV-2 induced vasculopathy. It is well known, that the ACE2 receptor allows the virus that causes COVID-19 to infect and destroy our cells.³ Brain capillaries express ACE2 receptor.⁴ This could induce an inflammatory thrombogenic vasculopathy. This catastrophic microvascular injury syndrome mediated by activation of complement pathways and the associated procoagulant state could explain these findings.⁵ The microvascular injury could be also related with the high incidence of Post-intensive Care Syndrome in Covid-19.⁶ We propose that every patient with encephalopathy, acute neurological non focal symptoms or post-intensive-care syndrome should be studied to rule out a microvascular damage.

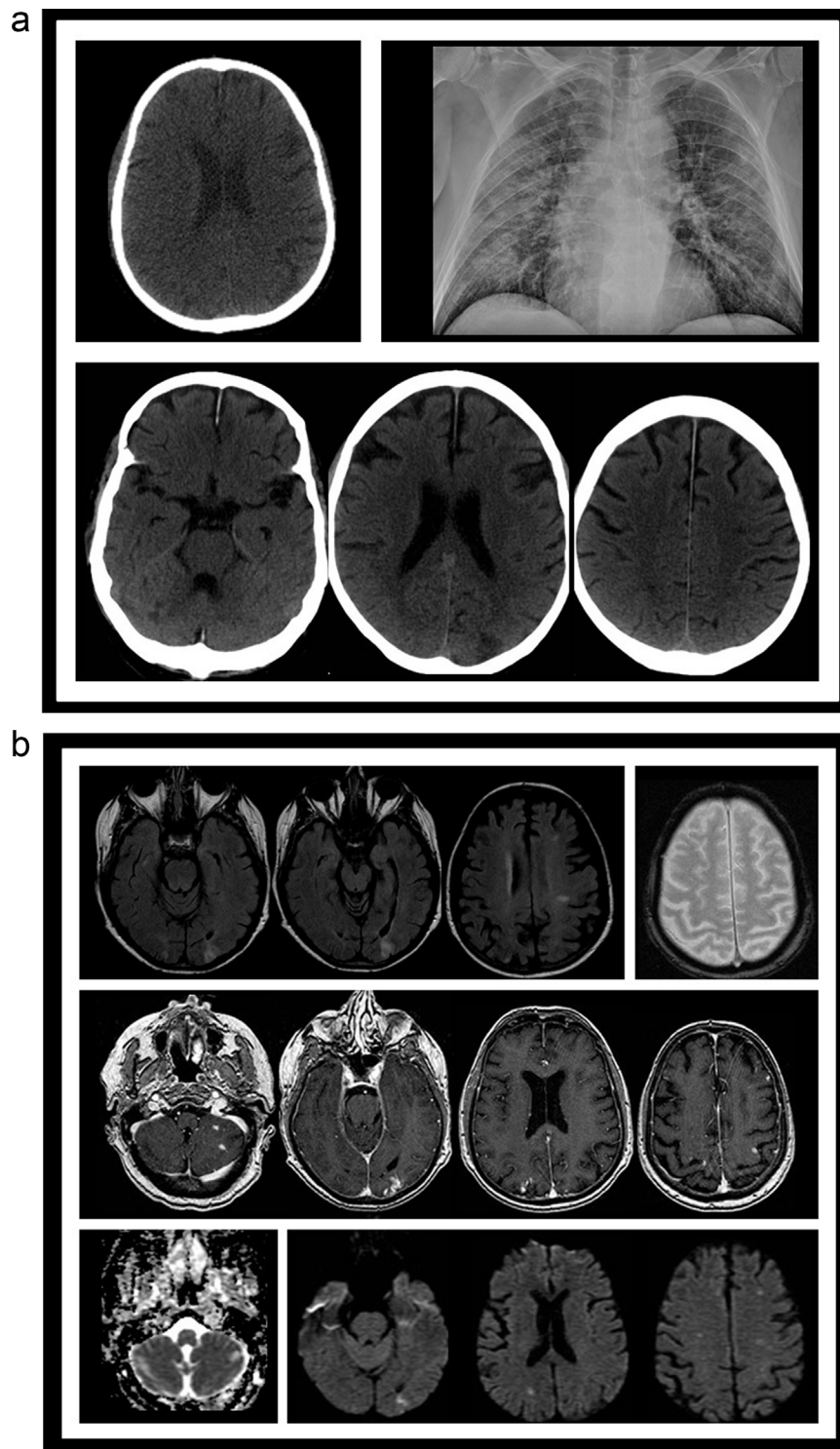

Figure 1 (a) CT image (A) from PET/CT scan evaluation for the light-chain disease showing no abnormality ten days before the onset of fever. Chest RX (B) showing bilateral lung infiltrates. Different slices from head CT (C) obtained after the patient developed neurological symptoms demonstrating several low attenuating lesions (arrows), both cortical and white matter locations. (b) Different sequences from a MRI study obtained a week after the start of the neurological symptoms. FLAIR slices (A), gradient-echo (B), postgadolinium injection 3D FSPGR T1-weighted slices (C), ADC map (D) and diffusion-weighted slices, showing several subacute small infarcts (arrows), with high signal in both T2 and DWI images, contrast enhancement, and decreased ADC values in some of them.

Bibliografía

- Li Y, Li M, Whang M, et al. Acute cerebrovascular disease following COVID-19: a single center, retrospective, observational study [published online ahead of print, 2020 Jul 2]. *Stroke Vasc Neurol*. 2020;svn-2020-000431. 2020, <http://dx.doi.org/10.1136/svn-2020-000431>.
- Oxley TJ, Mocco J, Majidi S, et al. Large-vessel stroke as a presenting feature of covid-19 in the young. *N Engl J Med*. 2020;382:e60, <http://dx.doi.org/10.1056/NEJMc2009787>.
- Hasan A, Paray BA, Hussain A, et al. A review on the cleavage priming of the spike protein on coronavirus by angiotensin-converting enzyme-2 and furin [published online ahead of print, 2020 Apr 22]. *J Biomol Struct Dyn*. 2020:1–9, <http://dx.doi.org/10.1080/07391102.2020.1754293>.
- Mogi M, Horiuchi M. Effect of angiotensin II type 2 receptor on stroke, cognitive impairment and neurodegenerative diseases. *Geriatr Gerontol Int*. 2013;13:13–8, <http://dx.doi.org/10.1111/j.1447-0594.2012.0.x0090>.
- Magro C, Mulvey JJ, Berlin D, et al. Complement associated microvascular injury and thrombosis in the pathogenesis of severe COVID-19 infection: a report of five cases [published online ahead of print, 2020 Apr 15]. *Transl Res*. 2020, <http://dx.doi.org/10.1016/j.trsl.2020.04.007>. S1931-5244(20)30070-0.
- Conklin J, Frosch MP, Mukerji S, et al. Cerebral Microvascular Injury in Severe COVID-19. Preprint medRxiv. 2020; 2020.07.21.20159376. Published 2020 Jul 24. doi:10.1101/2020.07.21.20159376.

J. Porta-Etessam^{a,*}, M. Yus^b, N. González García^a, A. Valcarcel^c, J. Barrado-Cuchillo^c, J. Pérez-Somarriba^c

^a *Neurology Department, Hospital Clínico San Carlos, Madrid, Spain*

^b *Radiology Department, Hospital Clínico San Carlos, Madrid, Spain*

^c *Internal Medicine Department, Hospital Clínico San Carlos, Madrid, Spain*

* Corresponding author.

E-mail address: jporta@yahoo.com (J. Porta-Etessam).

<https://doi.org/10.1016/j.nrl.2020.07.012>

Estatus epiléptico convulsivo como posible síntoma de infección por COVID-19 en un paciente con discapacidad intelectual y trastorno del espectro autista



Convulsive status epilepticus as a possible symptom of COVID-19 in a patient with intellectual disability and autistic spectrum disorder

Sr. Editor:

Se estima que las manifestaciones neurológicas en los pacientes infectados por COVID-19 oscilan entre un 6 y un 34%, siendo las más comunes la cefalea y las mialgias¹. Las crisis epilépticas; en cambio, parecen ser poco frecuentes². Las propiedades neurotrópicas del SARS-CoV-2 aún se desconocen, pero se considera probable que el virus pueda alcanzar el sistema nervioso central (SNC) de forma hematológica³ y/o a través de la vía olfatoria de forma transneuronal⁴.

Presentamos el caso de un paciente de 37 años de edad, con antecedentes médicos de neuropatía del nervio cubital bilateral y neumonías de repetición. A nivel psicopatológico presenta una discapacidad intelectual moderada, un trastorno del espectro autista y un trastorno por control de los impulsos. Se encuentra hospitalizado en una unidad de psiquiatría de larga estancia especializada en trastornos del neurodesarrollo, bajo tratamiento psicofarmacológico con

levomepromazina (250 mg/día), haloperidol (15 mg/día), olanzapina (30 mg/día), quetiapina (1.000 mg/día) y clomipramina (300 mg/día). El paciente desarrolló un cuadro febril asociado a tos y disnea, por lo que se realizó estudio de la reacción en cadena de polimerasa para COVID-19 que resultó positiva. La Rx de tórax objetivó infiltrados basales en pulmón derecho e izquierdo (fig. 1). En la analítica destacó una ligera leucopenia (leucocitos 3.500 Mil/mmcc), parámetros de infección moderadamente altos (proteína C reactiva [PCR]: 45,6 mg/l, ferritina 9186,7 µg/l) y una hipertransaminasemia (ALT: 2.692 UI/l, AST 3.160 UI/l y GGT 127 UI/l), sin evidencia de infección por virus hepatotrópos. La gasometría arterial mostró un pH de 7,49 con una pO₂ de 68,5 mmHg y una pCO₂ de 32,4 mmHg. Bajo la orientación diagnóstica de una neumonía bilateral y una hepatitis secundaria a infección por COVID-19, se ini-

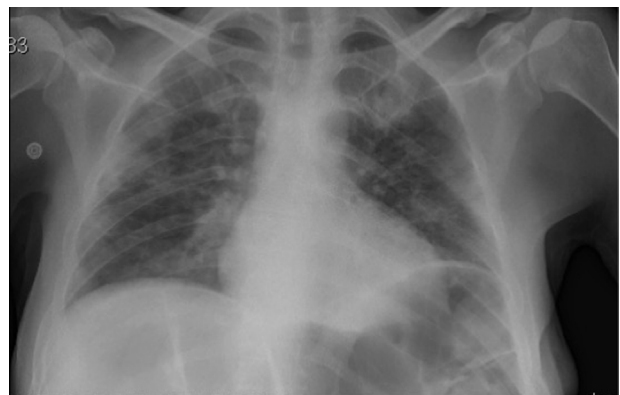

Figura 1 Radiografía de tórax portátil: infiltración bilateral pulmonar.