

Acute and sub-acute sinus node dysfunction following pulmonary vein isolation: a case series

Sérgio Barra¹*, Deepa Gopalan^{2,3}, Jakub Baran^{1,4}, Simon Fynn¹, Patrick Heck¹, and Sharad Agarwal¹

¹Department of Cardiology, Papworth Hospital NHS Foundation Trust, Papworth Everard, Cambridge CB23 3RE, UK; ²Department of Radiology, Imperial College Healthcare NHS Trust, London W2 1NY, UK; ³Department of Radiology, Cambridge University Hospitals, Cambridge CB2 0QQ, UK; and ⁴Department of Cardiology, Grochowski Hospital, Postgraduate Medical School, Warsaw 04-073, Poland

Received 16 June 2017; accepted 8 December 2017; online publish-ahead-of-print 5 January 2018

Abstract

Six patients submitted to paroxysmal atrial fibrillation (AF) ablation presented with long post-reversion sinus pauses between a few hours to 2 months after their procedures, causing recurrent syncope or pre-syncope. Five patients required urgent pacemaker implantation. None of these patients had previous symptoms suggestive of sick sinus syndrome (SSS) or a history of symptomatic bradycardia. Acute or sub-acute sinus node dysfunction (SND) has only recently been suggested as a potential complication of AF ablation. In three of our patients, the sinus node artery (SNA) was exclusively left-sided, running along the high anterior left atrium in close proximity to the ostia of the left and right superior pulmonary veins. In a fourth case, the SNA originated from the right coronary artery and coursed along the high anterior left atrium close to the ostium of the right superior pulmonary vein. In the remaining two cases, a pre-procedural assessment of the SNA was not possible, although a post-procedural CT scan performed in one of these did not reveal any signs of the SNA. Overdrive suppression of the sinus node exacerbated by thermal injury to the SNA may have been implicated. This was supported by (i) the lack of symptoms/signs suggestive of SSS pre-ablation, (ii) post-ablation acute/sub-acute pronounced post-AF reversion sinus pauses, and (iii) the observation that the SNA coursed along areas typically ablated during an AF ablation. Although this case series is hypothesis-generating only, we hope it will raise the awareness for the occurrence of acute/sub-acute SND as a potential complication of AF ablation.

Keywords

Ablation • Atrial fibrillation • Case series • Pacemaker • Sinus node artery • Sick sinus syndrome

Learning points

- Acute or sub-acute sinus node dysfunction (SND) is an unrecognized complication of atrial fibrillation (AF) ablation. This should be mentioned to the patient during the informed consent process.
- The cause of acute or sub-acute SND after an AF ablation is still a matter of debate, but may include overdrive suppression exacerbated by thermal injury of the sinus node artery. Further prospective studies will be required to provide additional insight.

Introduction

Catheter ablation of atrial fibrillation (AF) is superior to antiarrhythmic drug therapy alone in reducing the burden of AF, prolonging the time in sinus rhythm and improving quality of life. Whether ablation *per* se prevents hard outcomes such as stroke and mortality remains a matter of debate, but recent data in the specific setting of heart failure is encouraging.^{1,2} Nevertheless, although acute complication rates have decreased significantly in recent years, AF ablation is still associated with a non-negligible risk of periprocedural complications.³ Vascular access complications constitute the majority, but AF ablation can also associate with cerebrovascular events, cardiac tamponade, phrenic nerve injury, pulmonary vein stenosis, or atrio-oesophageal fistula.

^{*}Corresponding author. Tel: 01480 830541, Email: sergioncbarra@gmail.com. This article was peer reviewed by reviewers when submitted to 'Europace'.

[©] The Author(s) 2018. Published by Oxford University Press on behalf of the European Society of Cardiology.

This is an Open Access article distributed under the terms of the Creative Commons Attribution Non-Commercial License (http://creativecommons.org/licenses/by-nc/4.0/), which permits non-commercial re-use, distribution, and reproduction in any medium, provided the original work is properly cited. For commercial re-use, please contact journals.permissions@oup.com

Timeline	
Timing	Relevant data
Pre-ablation	• Six patients with symptomatic paroxysmal AF
	 No symptoms suggestive of sick sinus syndrome
	on antiarrhythmic medication
	 No significant post-reversion pauses on Holter
	monitoring
Ablation	• Pulmonary vein isolation (radiofrequency ablation
	in five, cryoballoon in one)
	 No acute complications
Post-ablation	 Pronounced post-AF reversion pauses (longest
(between a	up to 12 s)
few hours	 Recurrent syncope and/or pre-syncope
to 2 months)	• Urgent pacemaker implantation in five patients
	(6th patient considered for pacemaker
	implantation)
Retrospective	• Pre-ablation CT scan available in five patients,
assessment of	assessment of sinus node artery course possible
sinus node	in four. Sinus node artery coursing in areas typi-
artery course	cally ablated during pulmonary vein isolation.
	• Post-ablation CT scan available in one patient.
	Sinus node artery not visualised despite good
	image quality.

Recently, some authors have proposed that ablation in the left atrium can also result in sinus node dysfunction (SND) requiring pacing.^{4–6} However, to the best of our knowledge, none of the larger studies assessing complication rates of AF ablation have made a reference to this potential complication thus far.^{3,7,8}

Case series

We assessed all patients submitted to ablation of paroxysmal AF in our high-volume department during a period of 40 months (n = 896) and who required or were considered for urgent unanticipated pacemaker implantation soon after the procedure. A previous history of persistent AF was an exclusion criteria, regardless of whether the patient was in sinus rhythm at the time of the ablation. Six patients fulfilled these criteria. All patients consented to the publication of data regarding their clinical history, AF ablation and computed tomographic (CT) scan. None of them had any signs or symptoms suggestive of SND or a history of symptomatic bradycardia prior to their ablation despite taking antiarrhythmic medication. Table 1 describes the six patients and their procedures. All had a normal baseline ECG and structurally normal hearts apart from one patient with an atrial septal defect with mild right ventricular systolic dysfunction. One patient was having a second procedure. Successful pulmonary vein isolation (PVI) was performed in all, using radiofrequency ablation in five cases and the cryoballoon in one. Table 2 describes the events following the ablation and the outcome. All of the patients presented with long sinus pauses (e.g. Figure 1A and B) following short runs of atrial arrhythmia between a few hours to 2 months after their procedures, causing recurrent syncope and/or pre-syncope. Five patients required urgent pacemaker implantation, while the 6th patient was considered for a pacemaker but his symptoms eventually settled once his paroxysmal tachyarrhythmia was controlled.

All patients except Patient 1 had had a CT scan prior to the AF ablation for an assessment of their left atrial and pulmonary vein morphology. In three cases, the sinus node artery (SNA) was exclusively left-sided (*Figure 2A–C*), running along the high anterior left atrium in close proximity to the ostia of the left and right superior pulmonary veins. In a fourth case, the SNA originated from the right coronary artery and coursed along the high anterior left atrium close to the ostium of the right superior pulmonary vein (*Figure 2D*). All of these areas would have been ablated during a typical PVI procedure. Patient 5 was in AF with fast ventricular rate (~150 b.p.m.) at the time of the CT scan, which precluded any quality assessment of the course of the SNA, while Patient 1 had a CT scan after her AF ablation (for suspected pulmonary embolism) which did not show any signs of the SNA despite good image quality.

Discussion

Prolonged sinus pauses after paroxysms of AF may result from tachycardia-mediated remodelling of the sinus node and can potentially be treated with an AF ablation and cessation of antiarrhythmic drugs.⁹ Regional atrial remodelling near the sinus node area has also been linked with SND.¹⁰ Whereas persistent SND requiring pacemaker implantation has been reported in 7% of patients following ablation of long-standing persistent AF,¹¹ significant bradyarrhythmia following electrical cardioversion of acute AF has been seen to occur in only 1% of patients.¹² Recently, Hai et al.⁴ have made the first report of acute SND following left atrial ablation. Although tachycardia-mediated suppression and remodelling of the sinus node may have contributed to their patient's persistent sinus arrest, the most likely mechanism was direct thermal injury to the SNA.⁴ The authors highlighted the fact that the SNA is exclusively left-sided in up to 30–40% of cases, with more than half of these running along the high anterior left atrium and the remainder either passing behind the left atrial appendage before overlying the roof or rarely running along the posterior left atrium to reach the right atrium.^{13,14}

Acute/sub-acute persistent SND has only very recently been acknowledged as a potential complication of AF ablation,⁵ despite previous isolated case reports.^{4,6} Thermal injury to the SNA with subsequent ischaemia of the sinus node seems to have been at least partly implicated in all of our cases. This hypothesis was supported by (i) the complete lack of symptoms suggestive of sick sinus syndrome prior to the ablation, in particular syncope or pre-syncope, (ii) the lack of iatrogenic symptomatic bradycardia prior to the ablation, (iii) the acute or sub-acute occurrence of pronounced sinus pauses following the ablation, all after short runs of atrial arrhythmia, without any other plausible explanation, and (iv) the observation that the SNA coursed along areas typically ablated during a PVI procedure in those cases where an assessment of the SNA origin and course was possible. Our case series supports the findings of Hai et al.⁴ in their first report of acute SND. In their patient, the SNA originated from the left circumflex artery, running along the anterior left atrial wall, as

Patient	Age	Type of atrial fibrillation	Relevant comorbidities	Pre-proce- dural ECG	Pre-procedural echocardiogram	Medication prior to and after procedure	Procedure	Results of CT scan (retro- spectively assessed)
-	74	Paroxysmal	ASD (ostium secundum)	SR, 55 b.p.m., bor- derline 1st degree AV block	Mild RV dysfunction, ASD, no other sig- nificant abnormalities	PRE: Bisoprolol 1.25 o.d. and Flecainide 50 mg b.i.d.	PVI	Post-procedure. SNA not visualized.
7	66	Paroxysmal	Hypertension, typ- ical atrial flutter	SR, 58 b.p.m., normal	No significant abnormalities	PCS I: Same PRE: Bisoprolol 2.5 mg o.d. and Flecainide as needed	PVI plus CTI line	Pre-procedure. Right-sided SNA arising from the RCA and coursing along the high ante- rior left atrium close to the
m	78	Paroxysmal	Hypertension, previous pul- monary embolism	SR, 60 b.p.m., normal	No significant abnormalities	PRE: Bisoprolol 5 mg o.d. POST: Same	IVI	Pre-procedure. Left-sided SNA arising from the Circumflex artery running along the high anterior left atrium in close proximity to the ostia of the
4	8	Paroxysmal	Hypertension	SR, 51 b.p.m., bor- derline 1st degree AV block	No significant abnormalities	PRE: Sotalol 40 mg b.i.d. POST: Same	Ň	Pre-procedure. Left-sided SNA arising from the Left-sided SNA artery/proximal Circumflex artery and running along the high anterior left atrium in close proximity to the ostia of
ы	68	Paroxysmal	Hypertension, previous AF ablation	SR, 55 b.p.m., normal	No significant abnormalities	PRE: Sotalol 120 mg b.i.d. POST: Same	Re-isolation of right-sided PVs and LIPV	Pre-procedure. Low quality examination as patient was in AF at ~150 b.p.m. SNA not visualized.
vo	20	Paroxysmal	None	SR, 50 b.p.m., normal	No significant abnormalities	PRE: Bisoprolol 2.5 mg o.d. POST: Bisoprolol 2.5 mg o.d. and Flecainide 50 mg b.i.d.	PVI with the cryoballoon	Pre-procedure. Left-sided SNA arising from the Circumflex artery running along the high anterior left atrium in close proximity to the ostia of the left and right superior PVs

Patient	Age	Post-procedure symptoms	ECG findings	Treatment	Percentage of atrial pacing during follow-up	Symptoms during follow-up
1	74	Pre-syncope and syncope 24 h after AF ablation	Long sinus pauses following short runs of atrial arrhythmia	Dual-chamber PM implantation	~92–98%	Total: 18 months Mostly asymptomatic after PM implantation AF burden <1%
2	66	Palpitations, dizziness and pre-syncope 15 days after AF ablation	Long sinus pauses following short runs of atrial arrhythmia	Dual-chamber PM implantation	~90–99%	Total: 12 months Mostly asymptomatic after PM implantation AF burden <1%
3	78	Palpitations and dizziness a few hours after AF ablation, with complete initial resolution. Recurrent pre-syncope 1 month later.	Long sinus pauses following short runs of atrial arrhythmia	Dual-chamber PM implantation	<1%	Total: 12 months Mostly asymptomatic after PM implantation AF burden <1%
4	80	Dizziness and pre- syncope a few hours after AF ablation	Long sinus pauses following short runs of atrial arrhythmia	Dual-chamber PM implantation	~47–58%	Total: 24 months Recurrent symptoms after 9 months; AF burden 4.4% AV node ablation per- formed at month 22. Patient subsequently asymptomatic.
5	68	Palpitations and syncope 2 months after AF ablation	Long sinus pauses following short runs of atrial arrhythmia	Dual-chamber PM implantation	~18%	Total: 3 months Asymptomatic after PM implantation AF burden <1%
6	50	Palpitations and pre- syncope 1 week after AF ablation	Long sinus pauses following short runs of atrial arrhythmia	Dual-chamber PM implantation considered	-	Total: 3 months PM implantation was no required as symptoms of palpitations and pre syncope settled after the 1st month

 Table 2
 Outcome of the six patients included in this case series

AF, atrial fibrillation; AV, atrioventricular; PM, pacemaker.

we have documented in three of our patients. Left-sided sinus node arteries are probably more likely to be injured in the context of radiofrequency AF ablation due to their longer course along the base of the appendage or ridge, anterior or posterior roof and close to the ostia of both superior pulmonary veins. Such injury is then more likely to result in SND if the vessel is the sole supply to the sinus node. However, injury to the SNA can still occur when this vessel originates from the right coronary artery, in which case the artery could be damaged when ablating close to the ostium of the right superior pulmonary vein, as shown in one of our patients and a previous report by Leftheriotis *et al.*⁶ Furthermore, one of our patients had an AF ablation with the cryoballoon, suggesting this complication is not confined to radiofrequency ablation. The fact that all of our patients

presented with post-reversion pauses rather than transient sinus bradycardia or sinoatrial arrest not preceded by a tachyarrhythmia may be possibly suggestive of ischaemia of the sinus node triggered by a tachyarrhythmia in the context of a partly damaged/occluded SNA. We cannot exclude that ablation of ganglionated plexi in the left atrium may have also played a role by transiently modifying autonomic tone, yet it is unlikely that this would have manifested as long post-reversion pauses up to 2 months post-ablation. Overdrive suppression is often the mechanism underlying post-reversion pauses in AF patients, and it is possible this may have been exacerbated in the context of ischaemia of the sinus node.

The reader should take into account some limitations of this case series when interpreting its results. Firstly, the lack of symptoms prior

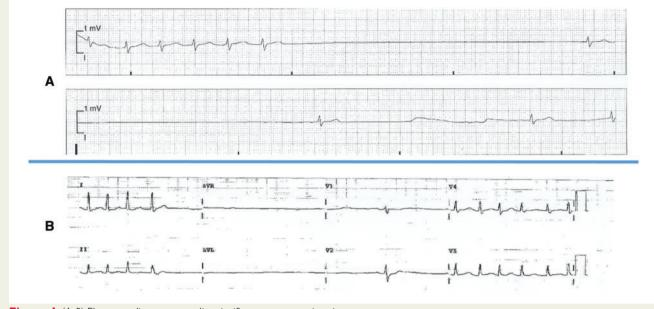

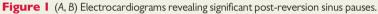

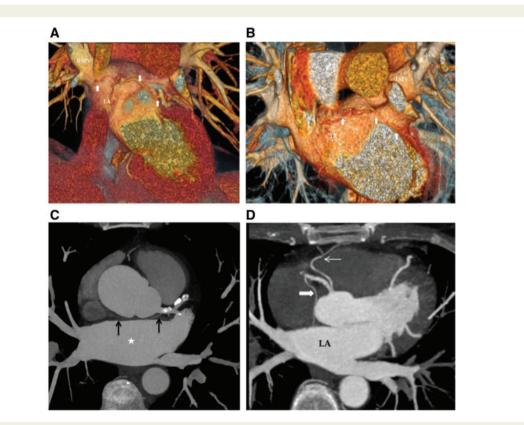

Figure 2 (A) Electrocardiogram gated cardiac computed tomography, volume rendered view. Thick white arrows: Sinus node artery arising from the circumflex artery, coursing close to the base of the left atrial appendage, anterior roof of the left atrium and close to the ostium of the right superior pulmonary vein. (B) Electrocardiogram gated cardiac computed tomography, volume rendered view. Thick white arrows: sinus node artery arising from the circumflex artery, coursing close to the base of the left atrial appendage and anterior roof of the left atrium. Note the close relation of the vessel to the ostium of the left superior pulmonary vein. (C) Axial view of an electrocardiogram gated cardiac computed tomography, maximum intensity projection. Left sided origin of sinus nodal artery (black arrows). The vessel courses along the roof of left atrium (white star). (D) Axial view of an electrocardiogram gated cardiac computed tomography, maximum intensity projection. Thick white arrow: sinus node artery arising from the right coronary artery. Thin white arrow: Conus branch. LA, left atrium.

to the ablation cannot exclude the occurrence of significant bradycardia or pauses. Indeed, SND is often coexisting with AF. Still, the severe presentation with recurrent syncope or pre-syncope in patients with no such symptoms prior to their ablation suggests a cause-effect mechanism. Secondly, we recognize the possibility that some (rare) cases with a presentation beyond the first 24 hours postprocedure and follow-up at a different hospital may have been missed. Thirdly, patients with de novo or exacerbated SND after their ablation but with a milder presentation would not have received urgent pacemaker implantation and would have been preferentially treated with repeat ablation. As such, the reader should be aware that post-AF ablation SND may be more frequent than our numbers (6 patients out of 896) may suggest. Fourthly, we did not routinely request any CT scan after the ablation to confirm the disappearance of the SNA, as the additional radiation exposure would not be easily justifiable unless it had an impact on the patients' management (Patient 1 had a post-procedure CT scan requested for a different reason). Therefore, this single-centre case series is hypothesisgenerating only, and further studies will be required to clarify the mechanism underlying the SND post-AF ablation. Nevertheless, we hope this article will raise the awareness for the occurrence of acute/ sub-acute SND as a potential complication of AF ablation.

In summary, acute or sub-acute SND is an unrecognized complication of paroxysmal AF ablation. Its underlying causes are a matter of debate, potentially including, but not limited to, overdrive suppression exacerbated by thermal injury of the SNA, and further prospective studies will be required to provide additional insight.

Consent: The author/s confirm that written consent for submission and publication of this case report including image(s) and associated text has been obtained from the patient in line with COPE guidance.

Conflict of interest: none declared.

References

 Di Biase L, Mohanty P, Mohanty S, Santangeli P, Trivedi C, Lakkireddy D, Reddy M, Jais P, Themistoclakis S, Dello Russo A, Casella M, Pelargonio G, Narducci ML, Schweikert R, Neuzil P, Sanchez J, Horton R, Beheiry S, Hongo R, Hao S, Rossillo A, Forleo G, Tondo C, Burkhardt JD, Haissaguerre M, Natale A. Ablation versus amiodarone for treatment of persistent atrial fibrillation in patients with congestive heart failure and an implanted device: results from the AATAC multicenter randomized trial. *Circulation* 2016;**133**:1637–1644.

- Nassir M. Catheter ablation versus standard conventional treatment in patients with left ventricular dysfunction and atrial fibrillation: the CASTLE-AF trial. Study presented at European Society of Cardiology Congress 2017. Barcelona.
- Gupta A, Perera T, Ganesan A, Sullivan T, Lau DH, Roberts-Thomson KC, Brooks AG, Sanders P. Complications of catheter ablation of atrial fibrillation: a systematic review. *Circ Arrhythm Electrophysiol* 2013;6:1082–1088.
- Hai JJ, Mulpuru SK, Williamson EE, Foley TA, Brady PA. Sinus nodal dysfunction after left atrial flutter ablation. A preventable complication. *Circ Arrhythm Electrophysiol* 2014;**7**:360–361.
- Killu AM, Fender EA, Deshmukh AJ, Munger TM, Araoz P, Brady PA, Cha Y-M, Packer DL, Friedman PA, Asirvatham SJ, Noseworthy PA, Mulpuru SK. Acute sinus node dysfunction after atrial ablation: incidence, risk factors, and management. *Pacing Clin Electrophysiol* 2016;**39**:1116–1125.
- Leftheriotis D, Flevari P, Mademli M, Anastasiou-Nana M. Permanent sinus dysfunction after pulmonary vein isolation ablation: observation and potential mechanisms. *Can J Cardiol* 2014;**30**:1249.e13-5.
- Baman TS, Jongnarangsin K, Chugh A, Suwanagool A, Guiot A, Madenci A, Walsh S, Ilg KJ, Gupta SK, Latchamsetty R, Bagwe S, Myles JD, Crawford T, Good E, Bogun F, Pelosi F Jr, Morady F, Oral H. Prevalence and predictors of complications of radiofrequency catheter ablation for atrial fibrillation. J Cardiovasc Electrophysiol 2011;22:626–631.
- Cappato R, Calkins H, Chen SA, Davies W, Iesaka Y, Kalman J, Kim YH, Klein G, Natale A, Packer D, Skanes A, Ambrogi F, Biganzoli E. Updated worldwide survey on the methods, efficacy, and safety of catheter ablation for human atrial fibrillation. *Circ Arrhythm Electrophysiol* 2010;**3**:32–38.
- Hocini M, Sanders P, Deisenhofer I, Jaïs P, Hsu LF, Scavée C, Weerasoriya R, Raybaud F, Macle L, Shah DC, Garrigue S, Le Metayer P, Clémenty J, Haïssaguerre M. Reverse remodeling of sinus node function after catheter ablation of atrial fibrillation in patients with prolonged sinus pauses. *Circulation* 2003; **108**:1172–1175.
- Sairaku A, Nakano Y, Oda N, Makita Y, Kajihara K, Tokuyama T, Motoda C, Fujiwara M, Kihara Y. Prediction of sinus node dysfunction in patients with persistent atrial flutter using the flutter cycle length. *Europace* 2012;**14**:380–387.
- Chang HY, Lin YJ, Lo LW, Chang SL, Hu YF, Li CH, Chao TF, Yin WH, Chen SA. Sinus node dysfunction in atrial fibrillation patients: the evidence of regional atrial substrate remodeling. *Europace* 2013;15:205–211.
- Grönberg T, Nuotio I, Nikkinen M, Ylitalo A, Vasankari T, Hartikainen JE, Airaksinen KE. Arrhythmic complications after electrical cardioversion of acute atrial fibrillation: the FinCV study. *Europace* 2013;**15**:1432–1435.
- Yokokawa M, Sundaram B, Oral H, Morady F, Chugh A. The course of the sinus node artery and its impact on achieving linear block at the left atrial roof in patients with persistent atrial fibrillation. *Heart Rhythm* 2012;9:1395–1402.
- Ozturk E, Saglam M, Bozlar U, Kemal Sivrioglu A, Karaman B, Onat L, Cinar Basekim C. Arterial supply of the sinoatrial node: a CT coronary angiographic study. Int J Cardiovasc Imaging 2011;27:619–627.