Journal of Dermatology 2021; 48: e74-e75

LETTER TO THE EDITOR

Dupilumab probably reduces transepidermal water loss but does not increase stratum corneum hydration in atopic dermatitis

Dear Editor,

e74

Atopic dermatitis (AD) is a common and pruritic inflammatory skin disease, which has been widely treated by dupilumab. 1 It contributes to the treatment of adolescent AD patients with unmet high medical needs 2 and studies on the efficacy and safety in children as young as 6 years of age are in progress. 3 However, it is not yet known whether dupilumab restores skin

barrier function in AD patients. Therefore, we investigated the extent to which skin barrier function was restored following treatment with dupilumab, using transepidermal water loss (TEWL) and stratum corneum hydration (SCH). A total of seven patients (aged 40.4 ± 15.8 years) and seven age-matched healthy volunteers (aged 35.4 ± 11.7 years) were enrolled in this study. Patients continued to use the same moisturizers

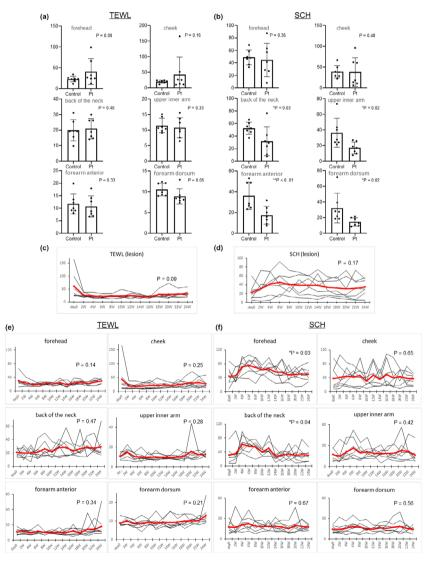

Figure 1. (a,b) Comparison of transepidermal water loss (TEWL) and stratum corneum hydration (SCH) between atopic dermatitis (AD) patients (Pt) and agematched controls (n = 7). Each site was measured three times, and the mean was used for analysis (Student's t-test). (c,d) Changes in TEWL and SCH levels in the lesions (hand, forehead, forearm anterior, forehead, cheek and forehead). Analyses were performed with two-way ANOVA and Dunnett's test. (e) Changes in TEWL levels in six sites from the index date to 24 weeks. Analyses were performed with two-way ANOVA and Dunnett's test. (f) Changes in SCH levels in six sites from the index date to 24 weeks.

Correspondence: Takuya Furuhashi, M.D., Ph.D., Department of Dermatology, Kasugai Municipal Hospital, 1-1-1 Takaki-cho, Kasugai, Aichi 486-8510, Japan. Email: furutaku523@gmail.com

and topical treatments that they had used before the study. The study was approved by the ethics committee of Kasugai Municipal Hospital, Kasugai, Japan. TEWL was measured by a VapoMeter[®] (Delfin Technologies, Kuopio, Finland) with a closed unventilated chamber system. SCH was measured with a MoistureMeter SC[®] (Delfin Technologies). Statistical analyses were performed using GraphPad Prism software version 7 (GraphPad, San Diego, CA, USA).

Although TEWL tended to be high on the forehead (controls vs patients, 22.7 \pm 6.9 versus 40.7 \pm 30.7) and cheek (20.2 \pm 4.7 vs 43.5 \pm 55.5), surprisingly none of the patients had high TEWL on their neck and arm (back of the neck, 20.0 ± 6.8 vs 20.9 ± 6.5 ; upper inner arm, 11.5 ± 2.3 vs 10.8 \pm 3.3; forearm anterior, 11.7 \pm 4.1 vs 10.7 \pm 4.3; and forearm dorsum, 10.5 \pm 1.6 vs 8.9 \pm 1.8) (Fig. 1a). Furthermore, SCH was also significantly lower on their neck and arm (back of the neck, 52.6 \pm 9.4 vs 31.6 \pm 23.0; upper inner arm, 36.4 \pm 18.4 vs 17.0 \pm 7.5; forearm anterior, 36.2 \pm 13.1 versus 17.4 \pm 8.6; and forearm dorsum, 32.2 \pm 18.9 vs 14.4 ± 5.3) (Fig. 1b). Following treatment with dupilumab, TEWL in the lesions decreased guickly (Fig. 1c), while SCH was not increased over half a year (Fig. 1d). Next, we investigated the changes in TEWL and SCH among six sites including non-lesional. The SCH of the forehead and neck was increased temporarily, but returned to the baseline after approximately 14 weeks. We considered that dupilumab did not continue the beneficial effects for dry skin conditions (Fig. 1e,f). It may be difficult to express all skin barrier functions using TEWL and SCH measured with these devices, and a more precise instrument such as Raman spectroscopy may improve the accuracy of skin barrier function measurement.4

In this study, the SCH of patients was significantly lower but not increased by dupilumab. Clinically, we also experience patients treated with dupilumab who have recovered from their dry skin condition. Because of the small sample size in this study, further studies are needed. SCH is very useful to objectively show dryness and maintain the patient's motivation to moisturize. Although many new drugs for AD are expected to

be developed in the future,⁵ it is important to consider how long remission can be maintained after the treatment is finished. Therefore, we conclude that it is necessary to continue skin care instruction during and after the treatment of dupilumab.

ACKNOWLEDGMENTS: We wish to thank Dr S. Nakashima and Ms Y. Hattori for their assistance with this study.

CONFLICT OF INTEREST: None declared.

Takuya FURUHASHI, ¹ D Takao ODA, ² Kan TORII, ² Emi NISHIDA, ² Akimichi MORITA ² Department of Dermatology, Kasugai Municipal Hospital, Kasugai and

²Department of Dermatology, Kasugai Municipal Hospital, Kasugai and ²Department of Geriatric and Environmental Dermatology, Nagoya City University Graduate School of Medical Sciences, Nagoya, Japan

doi: 10.1111/1346-8138.15638

REFERENCES

- 1 Gooderham MJ, Hong HC, Eshtiaghi P, Papp KA. Dupilumab: a review of its use in the treatment of atopic dermatitis. J Am Acad Dermatol 2018; 78: S28–S36.
- 2 Cork MJ, Thaçi D, Eichenfield LF et al. Dupilumab in adolescents with uncontrolled moderate-to-severe atopic dermatitis: results from a Phase IIa open-label trial and subsequent phase III open-label extension. Br J Dermatol 2020; 182: 85–96.
- 3 Paller AS, Siegfried EC, Thaçi D et al. Efficacy and safety of dupilumab with concomitant topical corticosteroids in children 6 to 11 years old with severe atopic dermatitis: A randomized, double-blinded, placebo-controlled Phase 3 trial. J Am Acad Dermatol 2020; https://doi.org/10.1016/j.jaad.2020.06.054
- 4 Ho CJH, Yew YW, Dinish US et al. Handheld confocal Raman spectroscopy (CRS) for objective assessment of skin barrier function and stratification of severity in atopic dermatitis (AD) patients. J Dermatol Sci 2020; 98: 20–25.
- 5 Kabashima K, Matsumura T, Komazaki H et al. Trial of Nemolizumab and topical agents for atopic dermatitis with pruritus. N Engl J Med 2020; 383: 141–150.