

Somatic mutations and copy number variations in breast cancers with heterogeneous *HER2* amplification

Mieke R. Van Bockstal¹ , Marie Colombe Agahozo¹, Ronald van Marion¹, Peggy N. Atmodimedjo¹, Hein F. B. M. Sleddens¹, Winand N. M. Dinjens¹, Lindy L. Visser², Esther H. Lips², Jelle Wesseling^{2,3} and Carolien H. M. van Deurzen¹

- 1 Department of Pathology, Erasmus MC Cancer Institute Rotterdam, The Netherlands
- 2 Division of Molecular Pathology, The Netherlands Cancer Institute, Amsterdam, The Netherlands
- 3 Department of Pathology, The Netherlands Cancer Institute, Amsterdam, The Netherlands

Keywords

breast cancer; copy number variations; HER2 amplification; intratumour heterogeneity; next-generation sequencing; somatic mutation

Correspondence

M. R. Van Bockstal, Department of Pathology, Cliniques Universitaires Saint-Luc Bruxelles, Avenue Hippocrate 10, Woluwé-Saint-Lambert, Belgium Emails: mieke.vanbockstal@uclouvain.be, m.vanbockstal@erasmusmc.nl

(Received 8 December 2019, revised 13 January 2020, accepted 13 February 2020, available online 5 March 2020)

doi:10.1002/1878-0261.12650

Intratumour heterogeneity fuels carcinogenesis and allows circumventing specific targeted therapies. HER2 gene amplification is associated with poor outcome in invasive breast cancer. Heterogeneous HER2 amplification has been described in 5-41% of breast cancers. Here, we investigated the genetic differences between HER2-positive and HER2-negative admixed breast cancer components. We performed an in-depth analysis to explore the potential heterogeneity in the somatic mutational landscape of each individual tumour component. Formalin-fixed, paraffin-embedded breast cancer tissue of ten patients with at least one HER2-negative and at least one HER2-positive component was microdissected. Targeted next-generation sequencing was performed using a customized 53-gene panel. Somatic mutations and copy number variations were analysed. Overall, the tumours showed a heterogeneous distribution of 12 deletions, 9 insertions, 32 missense variants and 7 nonsense variants in 26 different genes, which are (likely) pathogenic. Three splice site alterations were identified. One patient had an EGFR copy number gain restricted to a HER2-negative in situ component, resulting in EGFR protein overexpression. Two patients had FGFR1 copy number gains in at least one tumour component. Two patients had an 8q24 gain in at least one tumour component, resulting in a copy number increase in MYC and PVT1. One patient had a CCND1 copy number gain restricted to a HER2negative tumour component. No common alternative drivers were identified in the HER2-negative tumour components. This series of 10 breast cancers with heterogeneous HER2 gene amplification illustrates that HER2 positivity is not an unconditional prerequisite for the maintenance of tumour growth. Many other molecular aberrations are likely to act as alternative or collaborative drivers. This study demonstrates that breast carcinogenesis is a dynamically evolving process characterized by a versatile somatic mutational profile, of which some genetic aberrations will be crucial for cancer progression, and others will be mere 'passenger' molecular anomalies.

Abbreviations

ASCO/CAP, American Society of Clinical Oncology/College of American Pathologists; CNV, copy number variation; DCIS, ductal carcinoma in situ; ER, oestrogen receptor; FEDERA, Federation of Dutch Medical Scientific Societies; FFPE, formalin-fixed, paraffin-embedded; ILC, invasive lobular carcinoma; LCIS, lobular carcinoma in situ; IncRNA, long noncoding RNA; NGS, next-generation sequencing; NST, no special type; PR, progesterone receptor; SNP, single nucleotide polymorphism.

1. Introduction

Cancer is a genetic disease, resulting from an accumulation of successive somatic gene mutations that drive cancer cell proliferation (Tomasetti et al., 2017). Invasive breast cancer is heterogeneous and comprises different molecular subtypes (Perou et al., 2000). Around 12-20% of invasive breast cancers have a HER2 gene amplification, which generally results in overexpression of the HER2 protein (Kraus et al., 1987; Ross, 2010; Venter et al., 1987). The HER2 gene, located at 17q12-21, encodes a 185 kDa transmembrane tyrosine kinase receptor. The HER2 receptor has no known ligand of its own but activates other receptors of the HER family by heterodimerization (Barros et al., 2010). HER2 amplification is associated with shorter disease-free and overall survival in patients with node-negative and node-positive invasive breast cancer treated with adjuvant chemotherapy and/or local radiation (Slamon et al., 1987, 1989). With the advent of the humanized monoclonal anti-HER2 antibody trastuzumab (Herceptin; Genentech, San Francisco, CA, USA), HER2 has evolved from a mere prognostic marker to a predictive marker and a target for therapy (Ross and Fletcher, 1999). Since then, the anti-HER2 treatment arsenal has substantially expanded, and current therapeutic options include trastuzumab, pertuzumab (Perjeta; Genentech), trastuzumab emtansine or T-DM1 (Kadcyla; Genentech) and lapatinib (Tykerb; GlaxoSmithKline, Brentford, UK).

Most HER2-positive carcinomas, both in situ and invasive, present with homogeneous HER2 overexpression and amplification, implying that it is a key molecular event that propels cancer cell proliferation. Such genetic events occur early in the process of carcinogenesis and are designated 'truncal' somatic events (McGranahan et al., 2015). However, an intratumoral heterogeneous pattern of HER2 amplification is not uncommon. Heterogeneity has been described in 5-41% of HER2-positive breast cancers, depending on its definition (Cottu et al., 2008; Ng et al., 2015; Ohlschlegel et al., 2011). The latest ASCO/CAP guidelines do not define intratumour heterogeneity (Wolff et al., 2018), but previous studies discerned regional from genetic heterogeneity (Bartlett et al., 2011; Hanna et al., 2014; Seol et al., 2012; Vance et al., 2009). Genetic *HER2* heterogeneity is defined as > 5% and < 50% of infiltrating tumour cells presenting with a HER2 copy number ≥ 6 (Pekar et al., 2019; Vance et al., 2009). Regional heterogeneity comprises an amplified tumour component admixed with a negative and/or equivocal tumour component based on immunohistochemistry and ISH studies (Bartlett et al.,

2011; Cottu *et al.*, 2008; Seol *et al.*, 2012). The observed heterogeneity suggests that in some tumours, not all cancer cells are depending on the *HER2* oncogene. Other genomic aberrations might act as potent alternative drivers of cancer cell proliferation and invasion in HER2-negative subclones, such as the previously identified *BRF2* and *DSN1* gene amplification and the *HER2* p.1767M somatic mutation (Ng *et al.*, 2015).

In the current study, we aimed to further explore the landscape of somatic mutations and copy number variations (CNVs) in HER2-heterogeneous breast cancers. We performed an in-depth analysis of ten breast cancers containing at least two distinct components with different HER2 expression and copy number profiles, designated regional HER2 heterogeneity. We investigated whether these immunohistochemically distinct components were clonally related and whether the HER2-negative components were associated with specific molecular aberrations that might act as alternative drivers of carcinogenesis.

2. Materials and methods

2.1. Patient samples

This retrospective study collected formalin-fixed, paraffin-embedded (FFPE) tissue samples from 10 breast cancer patients who were treated between 2010 and 2018 at the Erasmus Medical Center Cancer Institute (Rotterdam, the Netherlands). Coded leftover patient material was used in accordance with the Code of Conduct of the Federation of Medical Scientific Societies in the Netherlands (FEDERA, 2011), as previously described (Agahozo et al., 2019). The study methodologies conformed to the standards set by the Declaration of Helsinki. The study methodologies were approved by the local ethics committee. Both core biopsies and resection specimens were eligible. Any histological type of breast cancer was included, provided that the tumour presented with regional heterogeneous HER2 amplification and corresponding heterogeneous HER2 protein overexpression, as previously described (Seol et al., 2012). Heterogeneous HER2 status was defined as the presence of at least one HER2-positive in situ and/or invasive component and at least one HER2-negative in situ and/or invasive component, as demonstrated by immunohistochemical and in situ hybridization (ISH) analysis. These different components had to be in close proximity of one another: all components were present in a single tissue block (with the exception of axillary lymph node metastases, if present). One representative tissue block was selected for all subsequent analyses.

2.2. Immunohistochemistry

Four-µm-thick FFPE tissue sections were mounted on Superfrost plus slides (Menzel-Gläser, Braunschweig, Germany). Immunohistochemical stainings for oestrogen receptor (ER), progesterone receptor (PR), the myoepithelial cell marker p63, E-cadherin, HER2, FGFR1 and EGFR were performed using an automatic immunostainer (Benchmark XT; Ventana Medical Systems, Tucson, AZ, USA), according to the manufacturer's instructions (Table S1). HER2 expression was assessed according to the ASCO/CAP guidelines (Wolff et al., 2018). ER expression and PR expression were scored as percentages, regardless of the intensity. Hormone receptor status was determined according to the ASCO/CAP guidelines (Hammond et al., 2010). Surrogate molecular intrinsic subtyping was based on the combined ER/PR/HER2 status.

2.3. HER2 in situ hybridization analysis

Automated HER2 ISH analysis was performed on all cases using the BenchMark ULTRA (Ventana Medical Systems). Four- μ m-thick FFPE tissue sections were deparaffinized and incubated with cell conditioning 2 (CC2) buffer at 86 °C for 28 min. Tissue sections were treated with ISH-Protease-3 at 36 °C for 12 min, followed by HER2 probe denaturation at 96 °C for 8 min and hybridization at 80 °C for 6 min. UltraView SISH was used for detection, and haematoxylin II was used as counterstain. Tumour components were considered *HER2*-amplified when a mean *HER2* copy number of \geq 6 per cell was observed, in accordance with the ASCO/CAP guidelines (Wolff *et al.*, 2018).

2.4. DNA extraction

All tissue sections were first reviewed by two breast pathologists (MRVB and CHMVD) who selected tumour areas with an estimated minimum tumour cell percentage of 30%. Ten consecutive FFPE 5-µm-thick tissue sections were deparaffinized and haematoxylinstained prior to microdissection. Selected tumour areas and normal tissue areas were microdissected manually into 5% Chelex 100 Resin (Bio-Rad, Hercules, CA, USA) Cell lysis solution (Promega, Madison, WI, USA), using a sterile scalpel. DNA was extracted by proteinase K (Roche, Mannheim, Germany) digestion by overnight incubation at 56 °C. Proteinase K was inactivated at 95 °C for 10 min. Finally, the samples

were centrifuged for 5 min at 20 000 g to remove remaining cell debris and Chelex resins. The DNA was collected into new tubes and stored at -80 °C until further use. DNA concentrations were measured by a Qubit 2.0 fluorometer (Thermo Fisher Scientific, Waltham, MA, USA).

2.5. Targeted next-generation sequencing

For targeted next-generation sequencing (NGS), a custom-made amplicon panel was applied. This panel 2778 amplicons covering 53 genes (Table S2), including single nucleotide polymorphisms (SNPs) and hotspot mutation regions. Gene selection for this panel was based on two large tumour profiling studies (ICGC/TCGA and METABRIC), as well as frequently found driver mutations in breast cancer (Koboldt et al., 2012; Nik-Zainal et al., 2016). The Ion AmpliSeq Designer tool was used to design amplicons for the multiplex PCR assay, thereby aiming for 150bp amplicons and allowing efficient amplification of fragmented DNA isolated from FFPE tissue. Full sequence coverage of large exons required amplification and sequencing of overlapping amplicons. Therefore, the multiplexed PCR was split into two reactions, using 10 ng of DNA for each reaction. The Ion AmpliSeq Library Kit Plus (Thermo Fisher Scientific) protocol was used to process the samples analysed by the Ion AmpliSeq custom 53-gene panel, according to the manufacturer's instructions. Each sample was barcoded using IonXpress barcode adapters, allowing multiplexed sequencing. A total of 18 PCR cycles were performed. Ten samples were multiplexed on an Ion 540 Chip and sequenced on the Ion S5XL Semiconductor Sequencer (Thermo Fisher Scientific, Waltham, MA, USA).

2.6. Mutation analysis

The VARIANT CALLER v5.6.0.4 (Thermo Fisher Scientific) was used for variant calling. Filtering was performed by the 'somatic low stringency' default of the Torrent Variant Caller. Variants were annotated in a local Galaxy pipeline (www.galaxyproject.org) using ANNOVAR (Wang et al., 2010). Exonic and splice site variations were selected for analysis. Synonymous point mutations, as well as variants identified as common polymorphisms in the 1000 Genomes database (with a frequency of > 1%), were removed from the dataset. Variants were kept in the dataset if they had a minimum read depth of 100 reads and if they were present within a tumour component with a frequency higher than 10%. Variants were excluded if a strand

artefact was suspected (forward/reverse or reverse/forward ratio of < 1/10). For each case, a patient-matched normal tissue sample was analysed to verify whether the identified variants were somatic or germline. Pathogenic and likely pathogenic variants were considered germline if their variant allele frequency ranged within 45–55% in the normal tissue sample.

Four prediction algorithms, MUTATIONTASTER (http:// www.mutationtaster.org/), PROVEAN (http://provean.jc vi.org/index.php), UMD-PREDICTOR (http://umd-predic tor.eu/) and sift (https://sift.bii.a-star.edu.sg/), were used to predict the effects of coding nonsynonymous variants. The Catalogue of Somatic Mutations in Cancer (COSMIC; https://cancer.sanger.ac.uk/cosmic) was interrogated to assess for previous reports on the selected variants. Variants were selected when at least three of the four prediction algorithms indicated that the variant was pathogenic or probably pathogenic. If this criterion was not met, the variant was retained only if the COSMIC database indicated it was a known pathogenic or likely pathogenic variant. All variants were reported at the cDNA level (c. annotation) and the protein level (p. annotation) according to the Human Genome Variation Society (HGVS) nomenclature (Richards et al., 2015).

2.7. Copy number variation analysis

The presence of high-level gene copy number gains was investigated by using the relative coverage, as previously described (Eijkelenboom et al., 2019). Sample normalization was performed to correct for differences in the number of total reads. The normal tissue samples of all patients constituted the reference series. The normalized coverage of the reference series was calculated by dividing the number of reads for each amplicon by the total number of reads for each normal tissue sample. The arithmetic mean was calculated for each amplicon, based on all samples in the reference series. The coverage of each amplicon from the tumour tissue samples was normalized by dividing the number of reads by the total number of reads per tumour tissue sample. The relative coverage for each amplicon of the tumour tissue samples was calculated by dividing the normalized coverage of the sample by the mean normalized coverage of the reference series (Eijkelenboom *et al.*, 2019). Copy number gains were suspected when at least five amplicons clustered together, provided that the log2 scale of the relative coverage amounted > 1.5. Copy number losses were not investigated as the presence of background (due to the use of FFPE tissue samples) hampered reliable interpretation of the presence of copy number losses. Visualization of CNVs was achieved by the construction of scatter plots in MS Office Excel (Windows, Washington, WA, USA).

3. Results

3.1. Patient population

Ten patients with a breast cancer with spatially heterogeneous HER2 amplification were included in this study. This series included eight patients with invasive carcinoma of no special type (NST) and associated ductal carcinoma in situ (DCIS), one patient with invasive lobular carcinoma (ILC) and associated lobular carcinoma in situ (LCIS), and one patient with metaplastic carcinoma (MC; spindle cell type) and associated DCIS. Figure 1 illustrates the presence of a HER2-positive and a HER2-negative DCIS component, associated with a HER2-positive invasive MC (patient #1). Figure 2 demonstrates the presence of a HER2-positive and HER2-negative LCIS component associated with a HER2-negative invasive component (patient #3). In some patients, heterogeneous HER2 amplification was associated with heterogeneous hormone receptor status as well (Fig. S1; Table 1). All patients underwent nodal staging. Six patients had no sentinel lymph node metastases. Patient #10 had seven axillary macrometastases, with sufficient tissue available for targeted NGS. Patients #4, #9 and #5 had a sentinel lymph node with isolated tumour cells, a single micrometastasis and a single macrometastasis, respectively. These metastases were not analysed due to insufficient amounts of available tumour tissue.

Fig. 1. Heterogeneous CNVs and heterogeneous HER2 and EGFR expression in the tumour of patient #1. The scatter plot illustrates the presence of a HER2 copy number gain in one DCIS component and in the MC, as well as an EGFR copy number gain in the HER2-negative DCIS component (A). Immunohistochemistry for HER2, with an overview of breast cancer #1 (B; original magnification $12.5 \times -$ scale bar size = 2.5 mm), and detailed microphotographs of the HER2-positive DCIS (C), the HER2-positive MC (D) and the HER2-negative DCIS (E; original magnification $100 \times -$ scale bar size = 250 μ m). Immunohistochemistry for EGFR, which was positive in the HER2-negative DCIS component (F) and negative in the HER2-positive DCIS (G) and in the HER2-positive MC (H; original magnification $100 \times -$ scale bar size 300μ m).

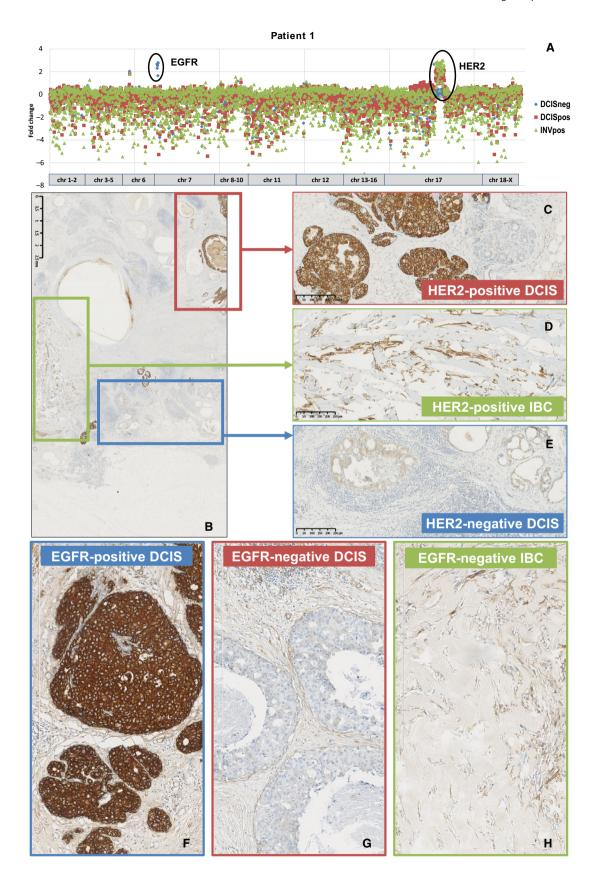

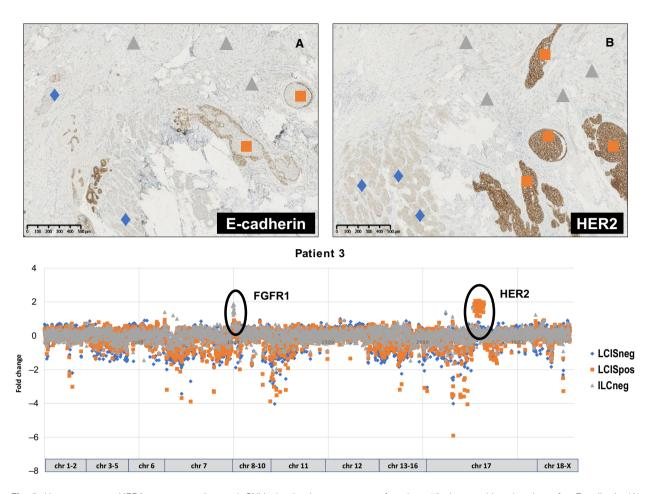

Fig. 2. Heterogeneous HER2 overexpression and CNVs in the breast cancer of patient #3. Immunohistochemistry for E-cadherin (A) illustrates the absence of expression in all tumour components (original magnification $50 \times -$ scale bar size = $500 \mu m$). Immunohistochemistry for HER2 (B) demonstrates a positive 3+ score in the HER2-amplified LCIS component (orange squares) and an equivocal 2+ score in the HER2 nonamplified LCIS component (blue diamond) and the ILC of classic type (grey triangle; original magnification $50 \times -$ scale bar size = $500 \mu m$). The scatter plot confirms the HER2 copy number gain in the HER2-positive LCIS (indicated by orange squares) and its absence in the HER2-negative components (C). Additionally, the presence of an FGFR1 copy number gain in the ILC is noted (indicated by grey triangles).

3.2. Coverage and mutation analysis

Sufficient DNA for sequencing was extracted from all but two microdissected tissue samples (Table 1). The mean percentage of amplicons with at least 100 and 500 reads was 94.4% and 78.5%, respectively, with an average base coverage depth of 2216 (Table S3). No pathogenic or likely pathogenic somatic variants were detected in *ARID1B*, *BRCA2*, *CCND3*, *CHECK2*, *ERBB2*, *ERBB3*, *MAP2K4*, *MLL*, *NCOR1*, *NOTCH1*, *PBRM1* and *PDGFRA*. Overall, germline pathogenic variants were not observed.

We identified 63 pathogenic or probably pathogenic variants in 26 different genes (Table S4), based on four prediction tools and the COSMIC database. These variants included 12 deletions, 9 insertions, 32

missense variants, 7 nonsense variants (with introduction of a stop codon) and 3 splice site alterations. These somatic aberrations were commonly found in ARID1A, MLL3, NF1, PIK3CA and TP53 (Fig. 3). The tumour suppressor gene TP53 was mutated in at least one component in 7 out of 10 breast cancers (70%). The TP53 aberrations included five missense variants, two deletions and one splice site change. The presence of a TP53 mutation was homogeneously present in all components of the breast cancers of patients #4, #5 and #8. Patients #1, #2, #7 and #10 each presented with a tumour with heterogeneous presence of a TP53 mutation (Table 2). Patient #1 presented a p.R248W TP53 mutation in the HER2-negative DCIS component and the HER2-positive invasive component, which was absent in the HER2-positive DCIS

Table 1. Detailed patient and tumour characteristics. Hormone receptor status and HER2 receptor status are indicated for each *in situ* and invasive tumour component. ER+, oestrogen receptor-positive; ER-, oestrogen receptor-negative; ID, patient pseudonym; NAC, neoadjuvant chemotherapy; NST, invasive carcinoma of no special type; PR+, progesterone receptor-positive; PR-, progesterone receptor-negative.

	Patient age at	s Nottingham grade	Invasive tumour size (mm) ^a	Tumour and node stage	DCIS grade	Analysed specimen	NAC	In situ component Hormone receptor status		Invasive component Hormone receptor status	
ID	diagnosis (years)							HER2- negative	HER2- positive	HER2- negative	HER2 -positive
1	50	3	7	pT1bN0	3	Resection	No	DCIS ER- PR-	DCIS ER- PR-	_	MC ER- PR-
2	35	3	16	ypT1c(2) N0	3	Resection	Yes ^b	_	DCIS ER- PR-	NST <i>ER+ PR+</i>	NST <i>ER- PR-</i>
3	51	2	15	pT1c N0	-	Resection	No	LCIS <i>ER+ PR+</i>	LCIS <i>ER+ PR+</i>	ILC <i>ER+ PR+</i>	_
4	51	2	11	pT1c N0 (i+)	3	Resection	No	-	DCIS ER+ PR+	NST <i>ER+ PR+</i>	NST <i>ER+ PR+</i>
5	55	3	24	pT2 N1a	3	Resection	No	DCIS ER+ PR+	_	NST <i>ER+ PR+</i>	NST <i>ER+ PR+</i>
3	50	2	12	ypT1c N0	3	Biopsy	Yes	_	DCIS° ER+ PR-	NST <i>ER+ PR+</i>	NST <i>ER- PR-</i>
7	51	1	21	pT2 N0	2	Resection	No	_	DCIS ER+ PR-	NST <i>ER+ PR+</i>	_
3	56	3	18	pT1c N0	3	Resection	No	DCIS ER+ PR+	DCIS ER+ PR-	NST <i>ER+ PR</i>	NST <i>ER+ PR</i> –
9	55	2	18	pT1c N1 (mi)	3	Resection	No	DCIS ^c ER+ PR+	DCIS ER+ PR	NST <i>ER+ PR+</i>	-
10	42	3	19	pT1c N2b	3	Resection	No	-	DCIS ER- PR-	NST ER- PR- Axillary	metastasis ER- PR-

^aAs measured in the resection specimen.

component. However, the latter presented with a p.Y234H *TP53* mutation. Patient #2 presented with a p.S241fs deletion in both the HER2-positive DCIS and the HER2-positive invasive component, whereas the HER2-negative DCIS component harboured a p.R273C missense variant. Patient #7 showed a p.R209fs *TP53* deletion in the HER2-positive DCIS component, which was not detected in the associated HER2-negative invasive component. Patient #10 showed a p.D259V missense variant in the HER2-negative invasive component, which was not detected in the HER2-positive DCIS, nor in the HER2-negative axillary metastasis.

Seven out of ten (70%) breast cancers harboured a *PIK3CA* mutation in at least one tumour component. Patients #1, #4, #5, #7 and #9 presented with a breast cancer with homogeneous presence of a *PIK3CA* mutation in each individual tumour component, whereas *PIK3CA* mutations were heterogeneously

distributed in the tumours of patients #3 and #6 (Table 2). Patient #3 showed a p.G1049R missense mutation in the HER2-negative invasive component, which was not detected in the DCIS components, irrespective of their HER2 status. Patient #6 showed a p.Q546E PIK3CA mutation which was present in the HER2-negative invasive component and absent in the admixed HER2-positive invasive component. Patient #4 had a p.H1047R PIK3CA mutation in each tumour component, but the HER2-negative invasive component harboured an additional p.W1057X mutation, which was not detected in the other tumour components. Somatic ARID1A, MLL3 and NF1 mutations were found in at least one component in three, six and four breast tumours, respectively, and the presence of these mutations was unrelated to the HER2 status (Fig. S2, Table 2). For instance, patient #1 showed a p.C327F MLL3 mutation in the HER2-positive carcinoma component, which was absent in both DCIS

^bMiller-Payne response grade 3

cSingle duct, which disappeared during tissue sectioning; not included in this study because of insufficient material for targeted sequencing.

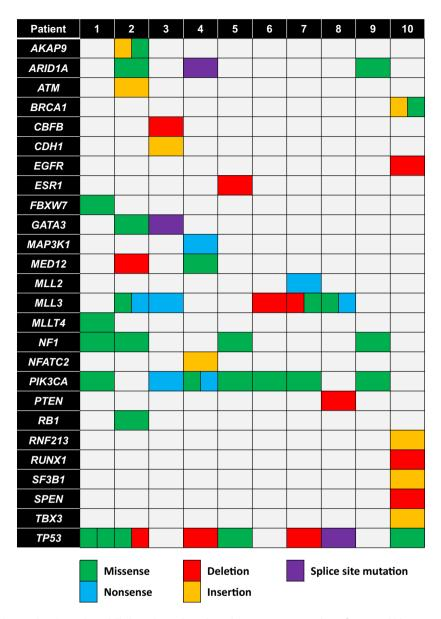

Fig. 3. Overview of detected pathogenic and likely pathogenic variants in 26 genes per patient. Green and blue squares indicate missense and nonsense mutations, respectively. Red and orange squares indicate deletions and insertions, respectively. Splice site mutations are indicated by purple squares.

components. Patient #3 had a nonsense mutation in the HER2-negative invasive component, which was lacking in both DCIS components. Patient #8 had a missense *MLL3* mutation in the HER2-positive DCIS and HER2-negative invasive component, whereas the HER2-negative DCIS component presented with a different nonsense *MLL3* mutation.

Less common somatic variants were observed in AKAP9, ATM, BRCA1, CBFB, CDH1, EGFR, ESR1, FBXW7, GATA3, MAP3K1, MED12, MLL2, MLLT4, NFATC2, PTEN, RB1, RNF213, RUNX1, SF3B1,

SPEN and TBX3 (Table S5). Somatic mutations in these genes were often heterogeneously present throughout the different tumour components, and their presence seemed unrelated to the HER2 amplification status, except for GATA3 mutations. Somatic GATA3 mutations occurred in HER2-positive tumour components. Patient #2 had a GATA3 mutation in the HER2-positive in situ and invasive components, which was absent in the HER2-negative invasive carcinoma component. Patient #3 had a GATA3 splice site mutation in the HER2-positive LCIS component, which

Table 2. Detailed information on the presence of somatic mutations in the more frequently mutated genes per patient and per tumour component. Chr. chromosome; FS: frameshift; ID: identity; Pt: patient pseudonym

				Genbank transcript				Mutation		Presence in situ component	in	Presence invasive component	t Bi
Ŧ	Gene	Chr	Exon	ID	Mutation	Protein change	COSMIC ID	consequence	FS	HER2-	HER2+	HER2-	HER2+
_	WLL3	7	7	NM_170606	c.980G>T	p.C327F	COSM340281	Missense	9 8	Absent	Absent	1	Present
_	PIK3CA	က	10	NM_006218	c.1624G>A	p.E542K	COSM760	Missense	9 Z	Present	Present	ı	Present
<u></u>	TP53	17	7	NM_000546	c.700T>C	p.Y234H	COSM2744649	Missense	9 2	Absent	Present	1	Absent
<u></u>	TP53	17	7	NM_000546	c.742C>T	p.R248W	COSM10656	Missense	9 N	Present	Absent	1	Present
2	ARID1A	1	က	NM_006015	c.1778C>T	p.S593F	I	Missense	9 8	1	Absent ^a	Absent ^a	Present
2	WLL3	7	7	NM_170606	c.851G>A	p.R284Q	COSM1179107	Missense	9 2		Present	Absent	Present
2	WLL3	7	36	NM_170606	c.6439C>T	p. Q2147X	I	Nonsense	Yes		Absent	Present	Absent
2	RB1	13	00	NM_000321	c.748C>T	p.P250S	COSM5730807	Missense	9 2	1	Absent ^a	Present	Absent
2	RB1	13	œ	NM_000321	c.784C>T	p.R262W	COSM5047280	Missense	9 2	1	Absent ^a	Present	Absent
2	<i>TP53</i>	17	7	NM_000546	c.723deIC	p.S241fs	COSM45831	Deletion	Yes	1	Present	Absent	Present
7	TP53	17	∞	NM_000546	c.817C>T	p.R273C	COSM10659	Missense	9 2	1	Absent	Present	Absent
က	WLL3	7	14	NM_170606	c.2447dupA	p.Y816_1817delinsX	I	Nonsense	Yes	Absent	Absent	Present	ı
က	PIK3CA	က	21	NM_006218	c.3145G>C	p.G1049R	COSM12597	Missense	2	Absent	Absent	Present	ı
4	ARID1A	1	12	NM_006015	c.3425_3430AGGGC	p.?	I	Splice site change	ر	1	Present	Present	Present
4	PIK3CA	က	21	NM_006218	c.3140A>G	p.H1047R	COSM775	Missense	8	1	Present	Present	Present
4	PIK3CA	က	21	NM_006218	c.3170G>A	p.W1057X	I	Nonsense	Yes		Absent	Present	Absent
4	TP53	17	9	NM_000546	c.578delA	p.H193fs	COSM45856	Deletion	Yes	ı	Present	Present	Present
2	PIK3CA	ო	21	NM_006218	c.3140A>G	p.H1047R	COSM775	Missense	9 N	Present	ı	Present	Present
2	<i>TP53</i>	17	00	NM_000546	c.824G>A	p.C275Y	COSM10893	Missense	9 N	Present	ı	Present	Present
9	WLL3	7	43	NM_170606	c.10224_10225del	p. Q3408fs	I	Deletion	Yes	ı	ı	Absent	Present
9	PIK3CA	ო	10	NM_006218	c.1636C>G	p. Q546E	COSM6147	Missense	9 8	ı	ı	Present	Absent
7	WLL3	7	20	NM_170606	c.3258deIC	p.S1086fs	I	Deletion	Yes	1	Absent	Present	ı
_	WLL3	7	14	NM_170606	c.2468T>C	p.1823T	COSM6506545	Missense	9	1	Present	Present	ı
_	PIK3CA	က	10	NM_006218	c.1633G>A	p.E545K	COSM760	Missense	9	1	Present	Present	ı
7	<i>TP53</i>	17	9	NM_000546	c.626_627del	p.R209fs	COSM45817	Deletion	Yes	ı	Present	Absent	ı
∞	WLL3	7	7	NM_170606	c.851G>A	p.R284Q	COSM1179107	Missense	2 N	Absent	Present	Present	Absent
∞	WLL3	7	14	NM_170606	c.2447dupA	p.Y816_1817delinsX	I	Nonsense	Yes	Present	Absent	Absent	Absent
∞	<i>TP53</i>	17	(intron)	NM_000546	c.782+1G>T	p.?	COSM473431	Splice site change		Present	Present	Present	Present
0	ARID1A	1	က	NM_006015	c.1778C>T	p.S593F	I	Missense	9 8	ı	Absent	Present	ı
6	PIK3CA	ო	21	NM_006218	c.3140A>G	p.H1047R	COSM775	Missense	9	ı	Present	Present	ı
10	<i>TP53</i>	17	7	NM_000546	c.776A>T	p.D259V	COSM43724	Missense	9 2	1	Absent	Present ^b	ı

^a Low coverage of the corresponding amplicon (i.e. < 100 reads).

^b The mutation was not detected in the HER2-negative axillary metastasis.

was not observed in the HER2-negative *in situ* and invasive components.

3.3. Copy number variation analysis

The presence of high-level CNVs was investigated, and confirmed the presence of HER2 amplification in all HER2-positive carcinoma samples, which served as an internal quality control (Figs 1 and 2; Figs S1 and S2). Additionally, we observed an EGFR copy number gain in the HER2-negative DCIS component of patient #1 (Fig. 1). Patients #3 and #5 had an FGFR1 copy number gain in at least one tumour component. In patient #3, the HER2-negative ILC harboured this FGFR1 amplification (Fig. 2), which was absent in the HER2negative and HER2-positive LCIS components. In patient #5, all tumour components displayed the FGFR1 copy number gain. Patients #9 and #10 both had a HER2-negative tumour component with a gain of 8q24, which comprised a copy number gain of both MYC and the adjacent long noncoding RNA (lncRNA) plasmacytoma variant translocation 1 (PVT1). Patient #9 also had a CCND1 copy number gain in the HER2-negative tumour component. The potential presence of copy number losses was difficult to interpret with certainty, as some amplicons showed a consistently lower coverage throughout this series. The use of FFPE samples caused a relatively high background, which further hampered the assessment of any potentially relevant deletions.

3.4. Complementary immunohistochemical analysis

Immunohistochemistry for EGFR was performed on all tumour tissue samples. In patient #1, the identified EGFR amplification in the HER2-negative DCIS component was associated with EGFR protein overexpression (Fig. 1F–H). No EGFR protein overexpression was noted in the other tumours (data not shown). Immunohistochemistry for FGFR1 was performed on tumour tissue samples of patients #3 and #5, which revealed no apparent positivity in either of the tumour components (data not shown).

4. Discussion

Carcinogenesis is an evolutionary process governed by the principles of Darwinian dynamics (Gillies *et al.*, 2012). Tumours are clonal proliferations, originating from a single cell that acquired genomic instability through an accumulation of somatic mutations. Early genomic anomalies, including crucial oncogenic drivers, will therefore be present in all tumour cells and constitute clonal molecular aberrations. Acquisition of additional oncogenic drivers and passenger mutations will result in subpopulations of cancer cells with different genotypes and phenotypes, and these subclonal aberrations contribute to intratumour heterogeneity (McDonald et al., 2019). This heterogeneity is caused by somatic mutations and CNVs, as well as differences in epigenetics (Assenov et al., 2018; Easwaran et al., 2014). Somatic evolution is driven by a combination of genetic instability and a selective tumour microenvironment, including acidosis, hypoxia and cytotoxic stress imposed by chemotherapy, hormonal therapy and/or targeted therapies (Gillies et al., 2012). HER2-targeted therapies impose an evolutionary selection pressure on HER2-positive cancer cells. Those cancer cell populations that are not exclusively dependent on the overexpression of the HER2 oncogene will be able to constitute an anti-HER2 therapyresistant subclone, regardless of their HER2 status. These subclones harbour alternative and/or collaborative drivers of carcinogenesis, which circumvent the blockade of the HER2-driven pathways. The high prevalence of both intrinsic and acquired resistance to single-agent treatment regimens already caused a shift towards dual HER2-targeted therapy, such as pertuzumab or T-DM1 (Konecny, 2013; Pernas et al., 2018).

Interestingly, 5–41% of HER2-positive breast cancers present with regional heterogeneous HER2 amplification (Cottu et al., 2008; Ng et al., 2015), although this percentage depends on the applied definition. In this study, we subjected ten breast cancers with spatially heterogeneous HER2 amplification and corresponding HER2 overexpression to targeted NGS. We investigated the potential heterogeneity in the somatic mutational landscape of each individual tumour component. Some mutations were, if present, homogeneously found in each component. For instance, four of seven tumours with a PIK3CA mutation presented this mutation in each component. Somatic TP53 mutations seemed more often heterogeneously distributed, and their presence seemed generally unrelated to the HER2 amplification status.

Two breast cancers in this series harboured a gain of the 8q24 region, comprising both *MYC* and the adjacent lncRNA *PVT1*, which stabilizes the MYC protein and enhances its activity (Tseng and Bagchi, 2015). Co-amplified *MYC* and *PVT1* genes have been identified as candidate oncogenes in ER-positive, HER2-positive breast cancers (Sircoulomb *et al.*, 2010). A recent meta-analysis concluded that increased PVT1 expression was associated with lower overall

survival in a wide variety of solid tumours, including breast cancer (Zou *et al.*, 2019). High PVT1 expression was associated with clinicopathological markers of poor prognosis, such as larger tumour size, higher TNM stage and the presence of both lymph node and distant metastases (Zou *et al.*, 2019). *In vitro* studies demonstrated that PVT1 expression drives cancer cell proliferation through promotion of the KLF5/BAP1/ beta-catenin signalling pathway (Tang *et al.*, 2018).

One patient had a *CCND1* copy number gain in a HER2-negative invasive tumour component. *CCND1* amplification is associated with a particular gene expression profile and decreased survival in ER-positive, HER2-negative node-negative breast cancer patients (Lundberg *et al.*, 2019), indicating that *CCND1* amplification might act as an alternative driver of carcinogenesis. Similar observations have been reported for *FGFR1* amplification within breast cancer and other types of carcinoma (Helsten *et al.*, 2016).

By using targeted NGS with a 53-gene panel, we identified a plethora of somatic mutations and CNVs within the HER2-negative components in this series of ten HER2 heterogeneous breast cancers. The genetic heterogeneity within both the HER2-negative and HER2-positive components of a single tumour suggests that a wide range of different somatic mutations and/or CNVs may act as potential alternative drivers. These genetic aberrations might counterbalance the absence of HER2 amplification in the HER2-negative components. Of note, this targeted NGS-driven study focussed only on a subset of 53 breast cancer-related genes in a limited series of ten breast cancer patients. Since we did not apply whole-genome sequencing on a large patient series, it is impossible to exclude the existence of a more commonly present alternative driver in HER2-negative tumour components. Due to the use of FFPE material, we were confronted with high levels of background in some tumour tissue samples, which precluded an in-depth analysis of potentially important copy number losses. Nevertheless, our findings are in accordance with the observations of the TCGA network, who described a high frequency of TP53 (55%) and PIK3CA (31%) mutations, and an low frequency of mutations in RUNX1 (1%), PTEN (0%), NCOR (0%) and CDH1 (3%) in 75 clinically HER2-positive breast cancers (Koboldt et al., 2012). The TCGA network identified a high frequency of TP53 mutations in ER-negative, HER2-positive breast cancers, whereas ER-positive, HER2-positive breast cancers displayed more often a GATA3 mutation (Koboldt et al., 2012). This hormone receptor-dependent duality was not observed in our series, which might be due to its small size.

The limited gene panel precludes strong statements regarding the clonal relationship of all components within a single tumour. However, the integration of histopathological and immunohistochemical features, together with the uniform presence of some well-defined pathogenic mutations (such as TP53 or PIK3CA mutations), suggests a common progenitor for most heterogeneous lesions in this series. Based on the frequent homogeneous presence of the observed variants, it was estimated that the tumours of patients #1, #3, #4, #5, #7 and #9 were likely to have a common progenitor. The tumours of patients #2, #6 and #10 were considered to be less likely related to one another (i.e., a collision tumour of two independent neoplastic lesions), or to have a common progenitor with very early divergence of the subclones. Despite its limited size, this series of ten breast cancers demonstrates that regional heterogeneity in HER2 status is associated with further heterogeneity at the molecular level, and sometimes also at the protein level, since some tumour components presented with different hormone receptor status and/or EGFR protein expression status. Although regional HER2 heterogeneity is uncommon, this series illustrates that not all cells within one tumour depend exclusively on HER2 amplification and overexpression.

Due to its relatively high prevalence in invasive breast cancer and its association with worse prognosis, HER2 overexpression is suspected to play a major role as a driver of mammary carcinogenesis. HER2-positive invasive breast cancer more often presents with an associated in situ component, and if present, this DCIS component is substantially larger than in HER2-negative tumours (Doebar et al., 2016). The prevalence of HER2 overexpression amounts 35% in pure DCIS, which is paradoxically higher than its prevalence in invasive breast cancer (Siziopikou et al., 2013). Overall, HER2 expression profiles are highly concordant between admixed in situ and invasive breast cancer, but overexpression/amplification is less common in the DCIS component of admixed lesions than in pure DCIS (Burkhardt et al., 2010; Lambein et al., 2017; Latta et al., 2002; Park et al., 2006). One in three women with a HER2-positive pure DCIS lesion develops a subsequent HER2-negative invasive breast cancer (Visser et al., 2019), although the clonal relationship between primary and recurrent lesions was not investigated in that study. Taken together, these observations indicate that HER2 overexpression is more likely to play a role as an instigator of tumour cell proliferation, rather than being a crucial driver of cancer cell invasion (Sanati, 2019). The series of pathogenic and likely pathogenic somatic variants that we describe here yields a wide range of potential alternative drivers of cancer cell proliferation and invasion. Moreover, some genetic anomalies (such as *PIK3CA* and *GATA3* mutations, or *FGFR1* copy number gain) might drive resistance to treatment (Pernas *et al.*, 2018; Turner *et al.*, 2010).

5. Conclusion

The HER2-negative components of HER2 heterogeneous breast cancers display a variety of somatic mutations and CNVs within 53 breast cancer-related genes. Although these somatic mutations and CNVs were often present in the HER2-positive component as well, they might act as potential alternative drivers to counterbalance the absence of HER2 amplification. Since these potential alternative drivers may have the capacity to circumvent HER2 pathway blockade, their widespread presence throughout these HER2 heterogeneous cancers might explain the high level of innate and acquired resistance to HER2-targeted therapies in breast cancer. Our findings indirectly imply that a targeted monotherapy is unlikely to have high efficacy in the long term, since it causes cytotoxic distress and selection of those resistant clones that already harbour alternative drivers of carcinogenesis. Future translational breast cancer research should focus on how to handle this molecular heterogeneity in the clinical setting.

Conflict of interest

MRVB is supported by the Mathilde Horlait-Dapsens Foundation (Brussels, Belgium) and the non-for-profit organization Foundation Against Cancer (Grant 2019-089, Brussels, Belgium). The other authors report that they have no conflicts of interest to disclose.

Author contributions

MRVB and MCA performed the mutation analysis and copy number variation analysis, and designed the figures and tables of the manuscript. MRVB and CHMD performed the histopathological review and interpreted immunohistochemical and SISH analyses. RM, PNA and WNMD were responsible for performing tissue microdissection, DNA isolation, library preparation and targeted next-generation sequencing. HFBMS was responsible for HER2 ISH analysis. EHL, LLV and JW designed the breast-specific gene panel used for targeted next-generation sequencing. CHMD was responsible for the study design and patient selection. MRVB wrote the first draft of the

manuscript. All contributors reviewed and edited the manuscript, and approved its final version.

Data availability

All data generated and/or analysed during the current study are available from the corresponding author on reasonable request.

References

- Agahozo MC, Sieuwerts AM, Doebar SC, Verhoef EI, Beaufort CM, Ruigrok-Ritstier K, de Weerd V, Sleddens HFBM, Dinjens WNM, Martens JWM *et al.* (2019) PIK3CA mutations in ductal carcinoma in situ and adjacent invasive breast cancer. *Endocr Relat Cancer* **26**, 471–482.
- Assenov Y, Brocks D and Gerhäuser C (2018) Intratumor heterogeneity in epigenetic patterns. *Semin Cancer Biol* **51**, 12–21.
- Barros FFT, Powe DG, Ellis IO and Green AR (2010) Understanding the HER family in breast cancer: interaction with ligands, dimerization and treatments. *Histopathology* **56**, 560–572.
- Bartlett AI, Starcyznski J, Robson T, Maclellan A, Campbell FM, van de Velde CJ, Hasenburg A, Markopoulos C, Seynaeve C, Rea D *et al.* (2011) Heterogeneous HER2 gene amplification: Impact on patient outcome and a clinically relevant definition. *Am J Clin Pathol* 136, 266–274.
- Burkhardt L, Grob TJ, Hermann I, Burandt E, Choschzick M, Jänicke F, Müller V, Bokemeyer C, Simon R, Sauter G *et al.* (2010) Gene amplification in ductal carcinoma in situ of the breast. *Breast Cancer Res Treat* **123**, 757–765.
- Cottu PH, Asselah J, Lae M, Pierga JY, Diéras V, Mignot L, Sigal-Zafrani B and Vincent-Salomon A (2008) Intratumoral heterogeneity of HER2/neu expression and its consequences for the management of advanced breast cancer. *Ann Oncol* 19, 596–597.
- Doebar SC, van den Broek EC, Koppert LB, Jager A and Baaijens MHA, Obdeijn I-MAM and van Deurzen CHM (2016) Extent of ductal carcinoma in situ according to breast cancer subtypes: a population-based cohort study. *Breast Cancer Res Treat* **158**, 179–187
- Easwaran H, Tsai HC and Baylin SB (2014) Cancer epigenetics: tumor heterogeneity, plasticity of stem-like states, and drug resistance. *Mol Cell* **54**, 716–727.
- Eijkelenboom A, Tops BBJ, van den Berg A, van den Brule AJC, Dinjens WNM, Dubbink HJ, Ter Elst A, Geurts-Giele WRR, Groenen PJTA, Groenendijk FH *et al.* (2019) Recommendations for the clinical interpretation and reporting of copy number gains

- using gene panel NGS analysis in routine diagnostics. *Virchows Arch* **474**, 673–680.
- FEDERA (2011) Human Tissue and Medical Research: Code of Conduct for Responsible Use. Retrieved from https://www.federa.org/codes-conduct
- Gillies RJ, Verduzco D and Gatenby RA (2012)
 Evolutionary dynamics of carcinogenesis and why targeted therapy does not work. *Nat Rev Cancer* 12, 487–493.
- Hammond ME, Hayes DF, Dowsett M, Allred DC, Hagerty KL, Badve S, Fitzgibbons PL, Francis G, Goldstein NS, Hayes M *et al.* (2010) American Society of Clinical Oncology/College of American Pathologists guideline recommendations for immunohistochemical testing of estrogen and progesterone receptors in breast cancer (unabridged version). *Arch Pathol Lab Med* 134, e48–e72.
- Hanna WM, Rüschoff J, Bilous M, Coudry RA, Dowsett M, Osamura RY, Penault-Llorca F, van de Vijver M and Viale G (2014) HER2 in situ hybridization in breast cancer: clinical implications of polysomy 17 and genetic heterogeneity. *Mod Pathol* 27, 4–18.
- Helsten T, Elkin S, Arthur E, Tomson BN, Carter J and Kurzrock R (2016) The FGFR landscape in cancer: analysis of 4,853 tumors by next-generation sequencing. *Clin Cancer Res* **22**, 259–267.
- Koboldt DC, Fulton RS, McLellan MD, Schmidt H, Kalicki-Veizer J, McMichael JF, Fulton LL, Dooling DJ, Ding L, Mardis ER et al. (2012) Comprehensive molecular portraits of human breast tumours. *Nature* 490, 61–70.
- Konecny GE (2013) Emerging strategies for the dual inhibition of HER2-positive breast cancer. *Curr Opin Obstet Gynecol* **25**, 55–65.
- Kraus MH, Popescu NC, Amsbaugh SC and King CR (1987) Overexpression of the EGF receptor-related proto-oncogene erbB-2 in human mammary tumor cell lines by different molecular mechanisms. *EMBO J* **6**, 605–10.
- Lambein K, Van Bockstal M, Vandemaele L, Van den Broecke R, Cocquyt V, Geenen S, Denys H and Libbrecht L (2017) Comparison of HER2 amplification status among breast cancer subgroups offers new insights in pathways of breast cancer progression. Virchows Arch 471, 575–587.
- Latta EK, Tjan S, Parkes RK and O'Malley FP (2002) The role of HER2/neu overexpression/amplification in the progression of ductal carcinoma in situ to invasive carcinoma of the breast. *Mod Pathol* **15**, 1318–1325.
- Lundberg A, Lindström LS, Li J, Harrell JC, Darai-Ramqvist E, Sifakis EG, Foukakis T, Perou CM, Czene K, Bergh J *et al.* (2019) The long-term prognostic and predictive capacity of cyclin D1 gene amplification in 2305 breast tumours. *Breast Cancer Res* 21, 34.

- McDonald KA, Kawaguchi T, Qi Q, Peng X, Asaoka M, Young J, Opyrchal M, Yan L, Patnaik S, Otsuji E *et al.* (2019) Tumor heterogeneity correlates with less immune response and worse survival in breast cancer patients. *Ann Surg Oncol* **26**, 2191–2199.
- McGranahan N, Favero F, De Bruin EC, Birkbak NJ, Szallasi Z and Swanton C (2015) Clonal status of actionable driver events and the timing of mutational processes in cancer evolution. *Sci Transl Med* 7, 283ra54.
- Ng CK, Martelotto LG, Gauthier A, Wen HC, Piscuoglio S, Lim RS, Cowell CF, Wilkerson PM, Wai P, Rodrigues DN *et al.* (2015) Intra-tumor genetic heterogeneity and alternative driver genetic alterations in breast cancers with heterogeneous HER2 gene amplification. *Genome Biol* 16, 1–21.
- Nik-Zainal S, Davies H, Staaf J, Ramakrishna M, Glodzik D, Zou X, Martincorena I, Alexandrov LB, Martin S, Wedge DC et al. (2016) Landscape of somatic mutations in 560 breast cancer whole-genome sequences. Nature 534, 47–54.
- Ohlschlegel C, Zahel K, Kradolfer D, Hell M and Jochum W (2011) HER2 genetic heterogeneity in breast carcinoma. *J Clin Pathol* **64**, 1112–1116.
- Park K, Han S, Kim HJ, Kim J and Shin E (2006) HER2 status in pure ductal carcinoma in situ and in the intraductal and invasive components of invasive ductal carcinoma determined by fluorescence in situ hybridization and immunohistochemistry.

 Histopathology 48, 702–707.
- Pekar G, Kasselaki I, Pekar-Lukacs A, Dekany C, Hellberg D and Tot T (2019) Equivocal (HER2 IHC 2+) breast carcinomas: gene-protein assay testing reveals association between genetic heterogeneity, individual cell amplification status and potential treatment benefits. *Histopathology* 74, 300–310.
- Pernas S, Barroso-Sousa R and Tolaney SM (2018) Optimal treatment of early stage HER2-positive breast cancer. *Cancer* **124**, 4455–4466.
- Perou CM, Sørlie T, Eisen MB, van de Rijn M, Jeffrey SS, Rees CA, Pollack JR, Ross DT, Johnsen H, Akslen LA *et al.* (2000) Molecular portraits of human breast tumours. *Nature* **406**, 747–752.
- Richards S, Aziz N, Bale S, Bick D, Das S, Gastier-Foster J, Grody WW, Hegde M, Lyon E, Spector E *et al.* (2015) Standards and guidelines for the interpretation of sequence variants: a joint consensus recommendation of the American College of Medical Genetics and Genomics and the Association for Molecular Pathology. *Genet Med* 17, 405–424.
- Ross JS (2010) Human epidermal growth factor receptor 2 testing in 2010: does chromosome 17 centromere copy number make any difference? *J Clin Oncol* **28**, 4293–4295.

- Ross JS and Fletcher JA (1999) The HER-2/neu oncogene: prognostic factor, predictive factor and target for therapy. *Semin Cancer Biol* **9**, 125–138.
- Sanati S (2019) Morphologic and molecular features of breast ductal carcinoma in situ. Am J Pathol 189, 946– 955.
- Seol H, Lee HJ, Choi Y, Lee HE, Kim YJ, Kim JH, Kang E, Kim SW and Park SY (2012) Intratumoral heterogeneity of HER2 gene amplification in breast cancer: its clinicopathological significance. *Mod Pathol* **25**, 938–948.
- Sircoulomb F, Bekhouche I, Finetti P, Adélaïde J, Ben Hamida A, Bonansea J, Raynaud S, Innocenti C, Charafe-Jauffret E, Tarpin C *et al.* (2010) Genome profiling of ERBB2-amplified breast cancers. *BMC Cancer* 10, 539.
- Siziopikou KP, Anderson SJ, Cobleigh MA, Julian TB, Arthur DW, Zheng P, Mamounas EP, Pajon ER, Behrens RJ, Eakle JF *et al.* (2013) Preliminary results of centralized HER2 testing in ductal carcinoma in situ (DCIS): NSABP B-43. *Breast Cancer Res Treat* **142**, 415–421.
- Slamon DJ, Clark GM, Wong SG, Levin WJ, Ullrich A and McGuire WL (1987) Human breast cancer: correlation of relapse and survival with amplification of the HER-2/neu oncogene. *Science* **235**, 177–182.
- Slamon DJ, Godolphin W, Jones LA, Holt JA, Wong SG, Keith DE, Levin WJ, Stuart SG, Udove J, Ullrich A et al. (1989) Studies of the HER-2/neu proto-oncogene in human breast and ovarian cancer. Science 244, 707– 712.
- Tang J, Li Y, Sang Y, Yu B, Lv D, Zhang W and Feng H (2018) LncRNA PVT1 regulates triple-negative breast cancer through KLF5/beta-catenin signaling. *Oncogene* 37, 4723–4734.
- Tomasetti C, Li L and Vogelstein B (2017) Stem cell divisions, somatic mutations, cancer etiology, and cancer prevention. *Science* **355**, 1330–1334.
- Tseng YY and Bagchi A (2015) The PVT1-MYC duet in cancer. *Mol Cell Oncol* **2**, e974467.
- Turner N, Pearson A, Sharpe R, Lambros M, Geyer F, Lopez-Garcia MA, Natrajan R, Marchio C, Iorns E, Mackay A *et al.* (2010) FGFR1 amplification drives endocrine therapy resistance and is a therapeutic target in breast cancer. *Cancer Res* **70**, 2085–2094.
- Vance GH, Barry TS, Bloom KJ, Fitzgibbons PL, Hicks DG, Jenkins RB, Persons DL, Tubbs RR, Hammond ME and College of American Pathologists (2009)
 Genetic heterogeneity in HER2 testing in breast cancer panel summary and guidelines. *Arch Pathol Lab Med* 133, 611–612.
- Venter DJ, Kumar S, Tuzi NL and Gullick WJ (1987) Overexpression of the c-erbB-2 oncoprotein in human breast carcinomas: immunohistological assessment correlates with gene amplification. *Lancet* **330**, 69–72.

- Visser LL, Elshof LE, Van de Vijver K, Groen EJ, Almekinders MM, Sanders J, Bierman C, Peters D, Hofland I, Broeks A et al. (2019) Discordant marker expression between invasive breast carcinoma and corresponding synchronous and preceding DCIS. Am J Surg Pathol 43, 1574–1582.
- Wang K, Li M and Hakonarson H (2010) ANNOVAR: functional annotation of genetic variants from highthroughput sequencing data. *Nucleic Acids Res* 38, e164.
- Wolff AC, Hammond MEH, Allison KH, Harvey BE, Mangu PB, Bartlett JMS, Bilous M, Ellis IO, Fitzgibbons P, Hanna W et al. (2018) Human epidermal growth factor receptor 2 testing in breast cancer: American Society of Clinical Oncology/ College of American Pathologists Clinical Practice Guideline Focused Update. *J Clin Oncol* 36, 2105–2122.
- Zou B, Wang D, Xu K, Liu J-L, Yuan D-Y, Meng Z and Zhang B (2019) Prognostic value of long non-coding RNA plasmacytoma variant translocation1 in human solid tumors: a meta-analysis. *Medicine (Baltimore)* 98, e16087.

Supporting information

Additional supporting information may be found online in the Supporting Information section at the end of the article.

- **Fig. S1.** Copy number variations, HER2 status and hormone receptor status in the breast cancer of patient #6. The scatter plot confirms the presence of a HER2 copy number gain in the HER2-positive invasive carcinoma component (A; indicated by red squares). Immunohistochemistry for HER2 (B), oestrogen receptor (C) and progesterone receptor (D) illustrate opposite protein expression profiles in both invasive carcinoma components (original magnification 12,5x scale bar size = 2,5 mm).
- Fig. S2. Copy number variations in the breast cancers of patients #5, #9 and #10. The scatter plot of patient #5 (A) confirms a HER2 copy number gain in the HER2-positive invasive carcinoma component (indicated by green triangles), and demonstrates an FGFR1 copy number gain (cytogenetic location: 8p11.23) in each tumour component. The tumour of patient #9 harbours a neighbouring copy number gain located at 8q24 in all carcinoma components, which comprises both the MYC and PVT1 genes, as well as a CCND1 copy number gain in the HER2-negative invasive carcinoma component (B). A similar 8q24 copy number gain was noted in the HER2-negative invasive carcinoma component (indicated by red

triangles) of patient #10 (C). In patient #9, this coamplification was present in both the HER2-positive DCIS and the HER2-negative invasive carcinoma components, indicating that this genetic aberration can occur as an early event in carcinogenesis. However, this co-amplification was not present in the HER2-positive DCIS component and the HER2-negative axillary metastasis.

Table S1. Materials and methods for immunohistochemistry.

Table S2. List of genes included in the panel used for targeted next-generation sequencing.

Table S3. Detailed information on base coverage and number of reads for targeted next-generation sequencing of normal and tumour tissue samples of ten breast cancers with regional HER2 heterogeneity.

Table S4. Mutation analysis.

Table S5. Detailed information on the presence of somatic mutations in the less frequently mutated genes per patient and per tumour component.