



## Porphyromonas gingivalis Promotes 4-Nitroquinoline-1-Oxide-Induced Oral Carcinogenesis With an Alteration of Fatty Acid Metabolism

Jia-shun Wu<sup>1†</sup>, Min Zheng<sup>2†</sup>, Mei Zhang<sup>1</sup>, Xin Pang<sup>1</sup>, Li Li<sup>2</sup>, Sha-sha Wang<sup>1</sup>, Xiao Yang<sup>1</sup>, Jing-biao Wu<sup>1</sup>, Ya-jie Tang<sup>3</sup>, Ya-ling Tang<sup>1\*</sup> and Xin-hua Liang<sup>1\*</sup>

### OPEN ACCESS

#### Edited by:

Marie-Joelle Virolle, Centre National de la Recherche Scientifique (CNRS), France

### Reviewed by:

Takuji Tanaka, Gifu University, Japan Stephen B. Keysar, University of Colorado Denver, United States

### \*Correspondence:

Ya-ling Tang tangyaling@scu.edu.cn Xin-hua Liang Ixh88866@scu.edu.cn <sup>†</sup>These authors have contributed equally to this work

#### Specialty section:

This article was submitted to Microbial Physiology and Metabolism, a section of the journal Frontiers in Microbiology

> Received: 16 April 2018 Accepted: 14 August 2018 Published: 04 September 2018

#### Citation:

 Wu J-s, Zheng M, Zhang M, Pang X, Li L, Wang S-s, Yang X, Wu J-b, Tang Y-j, Tang Y-I and Liang X-h (2018) Porphyromonas gingivalis Promotes
4-Nitroquinoline-1-Oxide-Induced Oral Carcinogenesis With an Alteration of Fatty Acid Metabolism. Front. Microbiol. 9:2081. doi: 10.3389/fmicb.2018.02081 <sup>1</sup> State Key Laboratory of Oral Diseases, National Clinical Research Center for Oral Diseases, Department of Oral and Maxillofacial Surgery, West China Hospital of Stomatology, Sichuan University, Chengdu, China, <sup>2</sup> Department of Stomatology, Zhoushan Hospital, Wenzhou Medical University, Zhejiang, China, <sup>3</sup> Key Laboratory of Fermentation Engineering (Ministry of Education), Hubei Provincial Cooperative Innovation Center of Industrial Fermentation, Hubei Key Laboratory of Industrial Microbiology, Hubei University of Technology, Wuhan, China

Microbiota has been widely considered to play a critical role in human carcinogenesis. Human papilloma virus, hepatitis B and C virus, and Helicobacter pylori are implicated in the pathogenesis of cancer of uterine cervix, liver, and stomach, respectively. However, whether Porphyromonas gingivalis (P. gingivalis), a common Gram negative oral bacteria, is associated with oral carcinogenesis still remains unclear and its underlying mechanism needs to be addressed. Here, we established a combined experimental system of 4NQO-induced oral carcinoma model and chronic periodontitis model and investigated the effects of P. gingivalis infection on oral carcinogenesis and fatty acid metabolism during oral carcinogenesis. The data showed that in this animal model, P. gingivalis infection induced mice periodontitis, increased the tongue lesion size and multiplicity of each mouse and promoted oral cancer development. P. gingivalis treatment significantly increased the level of free fatty acids and altered the fatty acid profile in tongue tissues and the serum of mice. And P. gingivalis induced the formation of fatty liver of the mice. Besides, immunohistochemical analysis and gRT-PCR showed that the expression of fatty-acid synthase and acetyl-CoA carboxylase 1 were increased in the tongue and liver tissues of 4NQO-treated mice infected with P. gingivalis. These results showed that P. gingivalis promoted oral carcinogenesis and aggravated disturbance of fatty acid metabolism, indicating a close association among P. gingivalis, lipid metabolic and oral carcinogenesis.

## Keywords: fatty acids, fatty acid synthases, mouse models, oral squamous cell carcinoma, *Porphyromonas gingivalis*, 4-nitroquinoline-1-oxide

Abbreviations: 4NQO, 4-nitroquinoline-1-oxide; ACC1, acetyl-CoA carboxylase 1; FA, fatty acid; FASN, fatty-acid synthase; FFAs, free fatty acids; GC–MS, gas chromatography–mass spectrometry; OSCC, oral squamous cell carcinoma; *P. gingivalis, Porphyromonas gingivalis.* 

## INTRODUCTION

Porphyromonas gingivalis, a common Gram negative oral bacteria, is a major periodontal pathogen. Apart from gingival biofilm, P. gingivalis is abundantly present on other sites of oral cavity including tongue dorsum (Faveri et al., 2006). Recently, there is increasing evidence supporting that P. gingivalis is involved in the development and progression of several types of gastrointestinal tract cancers, including colon, pancreatic, and oral cancers (Tezal et al., 2007; Ahn et al., 2012; Michaud, 2013; Michaud et al., 2013). P. gingivalis can penetrate and invade various epithelial cells and attach to different gingival carcinoma cell lines (Hirose et al., 1996). Moreover, there are similar symptoms between oral cancer and periodontal lesions, such as swelling, bleeding, tooth mobility, deep periodontal pocket, and bone destruction (Fitzpatrick and Katz, 2010; Yang et al., 2018). It has been reported that each millimeter of alveolar bone loss of chronic periodontitis is associated with a 5.23-fold increase in the risk of tongue cancer, and P. gingivalis infection was an independent prognostic factor for the overall survival of the patients with orodigestive cancer (Tezal et al., 2007; Ahn et al., 2012). P. gingivalis has been shown to inhibit the apoptosis of epithelial cells and induce the alteration of epithelial cells to neoplastic forms by promoting cell proliferation and survival (Katz et al., 2011). These indicated that P. gingivalis might be an important etiological factor of OSCC. However, the role and its molecular mechanism of P. gingivalis in the development and progression of OSCC still remain unclear.

Oral squamous cell carcinoma is one of the most common cancers with a high propensity for local recurrence and metastasis, most commonly in the neck lymph nodes (Petersen, 2009). Risk factors for OSCC include tobacco, alcohol, human papillomavirus, and poor hygiene (Leemans et al., 2011; McCormick et al., 2015). Despite continuing advances in therapy, the 5-year survival rate of OSCC patients has still remained at approximately 50% (Torre et al., 2015). Cellular metabolism alteration is one of the hallmarks of cancer, and FA metabolism in OSCC have increasingly attracted interests of researchers (Warburg, 1956; Currie et al., 2013). The FA profile was showed to be significantly different between OSCC and normal tissues, and the levels of eicosapentaenoic acid and docosahexaenoic acid can be regarded as diagnostic and prognostic biomarkers (Askari et al., 2015). FA binding protein 4 and 5 was overexpressed in OSCC, and FABP4-specific siRNA inhibited the cell growth of OSCC through the MAPK pathway, whereas overexpression of FABP5 enhanced cell proliferation and invasiveness by upregulating the expression of MMP-9 (Fang et al., 2010; Lee et al., 2014). These indicated that FA metabolism products and related signaling pathway may be prognostic biomarkers and therapeutic targets for oral cancer (Askari et al., 2015; Harjes et al., 2016).

Importantly, chronic periodontitis and *P. gingivalis* were showed to be associated with lipid metabolic diseases, including atherosclerosis and fatty liver (Hayashi et al., 2011; Li et al., 2013). New Zealand White rabbits with periodontitis induced by *P. gingivalis* had more extensive accumulations of lipids in the aorta than nonperiodontitis animals (Jain et al., 2003). Moreover,

the links between *P. gingivalis* and hepatic steatosis were observed in an experimental periodontitis mice model (Nakajima et al., 2016). Although the effects of *P. gingivalis* on lipid metabolism were recognized, whether *P. gingivalis* has similar influences on FA metabolism during oral cancer development remains unclear.

Here, to investigate the role of *P. gingivalis* in oral carcinogenesis and its association with FFA metabolism, we used 4NQO and *P. gingivalis* to establish a mice model of chronic infection-associated oral tumorigenesis. GC–MS was applied to examine the FA profile in the serum and tongue tissues. In addition, IHC and quantitative reverse transcription polymerase chain reaction (qRT-PCR) were used to detect the expression of FASN and ACC1 to investigate the change of *de novo* FA synthesis pathways. This will provide some helpful evidence to support address whether there is a close association among *P. gingivalis*, lipid metabolic and oral carcinogenesis.

### MATERIALS AND METHODS

### **Animals and Experimental Design**

A total of 65, 6- to 8-week-old female wild-type C57BL/6 mice (Dashuo Co., Ltd., Chengdu, China) matched for age and weight were used. The animals were housed in State Key Laboratory of Oral Diseases, West China Hospital of Stomatology (Sichuan University) at standard laboratory conditions. After a week of acclimation, mice were randomly divided into four experimental groups; control group (n = 10), P.g group (n = 15), 4NQO group (n = 20), and P. gingivalis + 4NQO group (n = 20). A stock solution of 4NQO (Sigma, St. Louis, MO, United States) was prepared at 0.5 mg/mL and added to the drinking water to obtain working concentration of 100 µg/mL. Mice in 4NQO and 4NQO + P.g group were given 100 µg/mL 4NQO for 8 weeks, and then switched to distilled water for 10 weeks. The animals in P.g and 4NQO + P.g group was repeatedly infected with P. gingivalis (strain 381) (200 µL of 10<sup>10</sup> bacteria/mL) that suspended in 2% carboxymethylcellulose, as described previously (Currie et al., 2013). Mice in these groups were given P. gingivalis infection (three times/week) for 2 weeks prior to 4NQO administration in 4NQO + P.g group; after 8-weeks 4NQO treatment, infection was continued for these groups (twice a week) for 10 weeks. Mice in control group didn't treat with 4NQO or P.g Diagram of the experimental protocol was shown in Figure 1.

At the end of the experimental period, mice were anesthetized using isoflurane, and blood, tongue, maxillary, and liver tissues were collected. Blood samples in vacutainer vials containing heparin were obtained and immediately centrifuged at  $3,000 \times g$ for 10 min and separated serum samples were then stored at  $-80^{\circ}$ C before analysis. Tongue were collected and then longitudinally bisected. One part of each tongue tissue was fixed in 10% buffered formalin immediately and embedded with paraffin. The other part was immediately snap-frozen and stored at  $-80^{\circ}$ C for FFAs analysis or qRT-PCR. The maxillary and liver tissues from each group were collected and fixed in 10% buffered formalin for 24 h. The maxillary was decalcified in 15% EDTA

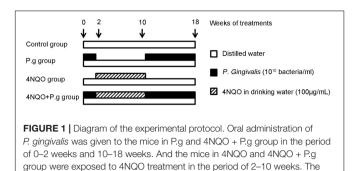

and then embedded in paraffin after dehydration using a graded ethanol series.

### **Ethics Statement**

control mice were treated with vehicle alone.

All animal experiments were conducted according to the procedures approved by the Subcommittee on Research and Animal Care (SRAC) of Sichuan University.

## Detection of *P. gingivalis* in Mouse Tongues by PCR

After 24 h of *P. gingivalis* administration, a sterile cotton swab was used to collect samples by rubbing against the tongue surface of each group mice for 30 s. The collected samples were vortexed in 200  $\mu$ L of sterile ultrapure water for 5 s and then boiled for 10 min, following by a centrifugation at 12,000 *g* for 10 min to collect the supernatant (DNA template). DNA amplification was performed by KOD-Plus High fidelity PCR polymerase (Toyobo Co., Ltd. Life Science Department, Osaka Japan) according to the manufacturers' instructions and with primers specific for *P. gingivalis* 16S rRNA. PCR conditions were as follows: an initial denaturation step at 95°C for 10 min, 30 cycles of denaturation at 94°C for 15 s, hybridization at 61°C for 30 s, and elongation at 72°C for 30 s. The primers used were as follows: forward: 5'-GT GAGGTAACGGCTCAC CAA-3', reverse: 5'-GTATCGCCCGTTATTCCCGT-3'.

### **Histopathological Analysis**

A total of  $5-\mu m$  sections of tongue, gingival, and liver tissues from different groups were processed for HE staining for histopathology. Histopathological examination was performed by an experienced oral pathologist in a blind manner basically according to the criteria described by Kramer et al. (1978).

### Immunohistochemical Analysis

Tongue sections at 5- $\mu$ m were deparaffinized and rehydrated in a graded ethanol series to distilled water. For antigen retrieval, slides were immersed in 0.01 M sodium citrate buffer, and heated in a steamer for 30 min. After inhibition of endogenous peroxidases by 3% hydrogen peroxide and blocking with goat serum albumin, sections were incubated overnight at 4°C with anti-FASN antibody (1:100, Proteintech Group, Chicago, IL, United States), anti-ACC1 antibody (1:100, Proteintech Group, Chicago, IL, United States). The slides were incubated with biotinylated secondary antibody and then with peroxidase–streptavidin (ZSGB-Bio, China), followed by stain of 3,3'-diaminobenzidine tetrahydrocloride (DAB) for 5 min. Finally, nuclei were counterstained with hematoxylin. As negative controls, tissue sections were processed in parallel by incubating with PBS instead of the primary antibody.

The semiquantitative assessment of IHC staining was performed by evaluating the staining intensity and the percentage of positive cells. The intensity was graded as 0 (no staining), 1 (mild staining), 2 (moderate staining), and 3 (strong staining). The percentage of positive cells was evaluated as: 0 (negative), 1 (0–10% positive), 2 (10–30% positive), or 3 (>30% positive). The index of staining was calculated as the percentage of staining multiplied by staining intensity.

### qRT-PCR

Total RNA was extracted from tongue tissues of each experimental group using a mini RNeasy kit (Qiagen). A total of 700 ng of RNA was reverse transcribed using the High-Capacity cDNA kit Reverse Transcription (Applied Biosystems, United States) according to the manufacturer's instructions. PCR amplification was performed for determinate the expression of FASN and ACC1 using TaqMan chemistry (TaqMan Master Mix Fast, Applied Biosystems, United States). The PCR program included 50°C for 2 min, 95°C for 10 min, 40 cycles at 95°C for 15 s, and 60°C for 1 min. The primers used were as follows: forward: 5'-ATGGGGAAGGTGAAGGTCG-3' and reverse: 5'-TAAAAGCAGCC CTGGTGSACC-3' for GAPDH; forward: 5'-TCGTGGGCTACAGC ATGGT-3' and reverse: 5'-GC CCTCTGAAGTCGAAGAAGAA-3' for FASN; forward: 5'-ATCATT GCTCCTCCT GAG CGC-3' and reverse: 5'-TCTGAAAGCTTTCAGTCTCTA-3' for ACC1. Finally, the expression of each gene was calculated using the  $2^{-\Delta\Delta CT}$ method and GAPDH was used as the internal control (Livak and Schmittgen, 2001).

### Micro-CT Analysis of Alveolar Bone Loss

Maxillary hemi-jaws of each group mice were examined by a micro-CT system (mCT 40, Scanco Medical, Bassersdorf, Switzerland) at a resolution of 12  $\mu$ m in all three spatial dimensions as described previously (Wilensky et al., 2005). The sagittal plane of the maxillary hemi-jaws was set parallel to the X-ray beam axis.

### Analysis of FFA Composition in Serum and Tongue Tissues

Fatty acid compositions in serum and tongue tissues were measured by GC–MS, as described previously (Gieng et al., 2005; Currie et al., 2013). A total of 50 mg minced tissues fraction or aliquots (200  $\mu$ L) of serum was mixed with 2 mL of 10% H<sub>2</sub>SO<sub>4</sub>–CH<sub>3</sub>OH and then kept in a water bath of 70°C for 2 h. Then 2 mL of hexane and saturated sodium chloride solution were sequentially added into the solution to obtain the FA methyl esters. Organic phases were collected and dried under N<sub>2</sub> and samples were dissolved in 100  $\mu$ L hexane and then analyzed by GC–MS. The relative content of each FA composition was

determined by the percentages of its peak areas to total FAs in the GC-MS chromatogram.

# Analysis of FFAs Concentration in Serum and Tongue Tissues

A total of 10  $\mu$ L serum and 20 mg tongue tissues was taken to measure FFAs concentration using a Free Fatty Acid Quantification Colorimetric Kit (BioVision, Milpitas, CA, United States) according to the manufacturers' instructions.

### **Statistical Analysis**

Data were analyzed with the Statistical Package for Social Science version 22.0 (SPSS; Chicago, IL, United States) and GraphPad Prism (version 5.03; San Diego, CA, United States). The quantitative data were expressed as mean  $\pm$  standard deviations (SD) and were analyzed by one way ANOVA. Tukey test was performed for multiple testing between the two different groups. Differences between proportions were performed using Chi-square test. *P*-values <0.05 were considered statistically significant.

## RESULTS

### **General Observations of Animal**

To elucidate the role of *P. gingivalis* in OSCC development, a combined experimental system of 4NQO-induced oral carcinoma model and *P. gingivalis*-induced chronic periodontitis model was established as described previously (Binder Gallimidi et al., 2015; Wang et al., 2016). The consumption of water and basal diet per mouse of each group was comparable. The body weights of 4NQO-exposed group were significantly lower than that without 4NQO treatment at the end of 13 and 18 weeks (**Figure 2A**). However, there was no significant difference in body weights among the mice with or without *P. gingivalis* oral administration, which indicated that the mice were tolerant of *P. gingivalis* administration.

# The Mice Periodontitis Induced by *P. gingivalis*

Colony PCR was used to detect the presence of P. gingivalis in mouse tongues by oral challenge after 24 h of oral administration. The results showed that P. gingivalis was detected both in P.g. and 4NQO + P.g group, but neither in control nor in 4NQO group (Figure 2B). P. gingivalis was detected in the 92% mice of P.g group and 96% in 4NQO + P.g group. Histological examination revealed that gingival tissues in P.g and 4NQO + P.g. group had some inflammatory cell infiltration compared with control group. However, inflammatory cell infiltration was hardly observed in 4NQO group (Figure 2C). Micro-CT analysis of bone loss was conducted to examine the development of periodontal disease in the model. The mean crestal bone loss in P.g and 4NQO + P.g group was (0.22  $\pm$  0.02) mm and  $(0.24 \pm 0.03)$  mm, respectively, and was significantly severer than the control mice  $(0.15 \pm 0.02)$  mm (Figures 2D,E). These findings suggested that oral administration of P. gingivalis was

an effective approach to induce periodontitis of mice, consistent with previous study (Polak et al., 2009; Binder Gallimidi et al., 2015).

## *P. gingivalis* Infection Enhanced Tongue Carcinogenesis in 4NQO-Treated Mice

The gross examination of tongue lesions showed no visible lesion in P.g and control group. However, 4NQO-treated mice (4NQO and 4NQO + P.g group) developed obvious precancerous and cancerous lesions. A total of 80% (16/20) mice in 4NQO + P.g group showed oral lesions compared with 55% (11/20) mice in the 4NQO group. In 4NQO group, the tumor lesion was (1.98  $\pm$  1.92) mm on average and the average number of lesion per mouse was (1.1  $\pm$  1.2). However, in 4NQO + P.g group the tumor lesion was (3.27  $\pm$  1.83) mm on average and the average number of lesion per mouse was 2.4  $\pm$  1.6, which showed that P.g contributed to the formation of tongue lesion induced by 4NQO (**Figures 3A,B**).

Then, HE staining showed that 4NQO-treated mice exhibited different stages of oral carcinogenesis compared with normal epithelia in control group. All samples were divided into the following six types: normal epithelium, hyperplasia, mild dysplasia, moderate dysplasia, severe dysplasia, and carcinoma (Figure 3C). The results of histopathological analysis of 4NQO and 4NQO + P.g group were summarized in Table 1. A total of 65% (13/20) mice in the 4NQO + P.g group developed squamous cell carcinoma compared with 45% (9/20) mice in the 4NOO group. A two-category system (normal/hyperplasia/mild or moderate dysplasia: low risk; severe dysplasia/carcinoma: high risk) was used to analyze the oral cancer risks of mice in the two groups, according to previous studies (Warnakulasuriya et al., 2008; Tang et al., 2009). In the 4NQO + P.g group, 80% of the mice showed a high risk of oral carcinogenesis, compared with 50% of the mice in the 4NQO group (P < 0.05). These indicated that P. gingivalis infection enhanced 4NQO-induced tongue carcinogenesis.

### *P. gingivalis* Affected the Levels and Compositions of Free Fatty Acid in Mice Tongue Tissues

To measure the effect of *P. gingivalis* infection on FFA metabolism in mice tongue tissues, FFA levels and compositions were determined by a Free Fatty Acid Quantification Colorimetric Kit and GC-MS, respectively. Our results showed that both 4NQO treatment and *P. gingivalis* administration significantly increased the total concentration of FFAs, and 4NQO + P.g group showed the highest level of FFAs among the four groups (**Figure 4A**). The individual FFA levels of each group were shown in **Table 2**. Totally, the levels of 13 FFAs (C12:0, C14:0, C17:0, C18:1, C18:0, C20:5, C20:3, C20:2, C20:1, C20:0, C22:6, C22:4, and C22:0) showed significant differences among the four groups. The level of C20:5 increased in P.g group compared with control group, whereas the level of C20:1 decreased in P.g group.

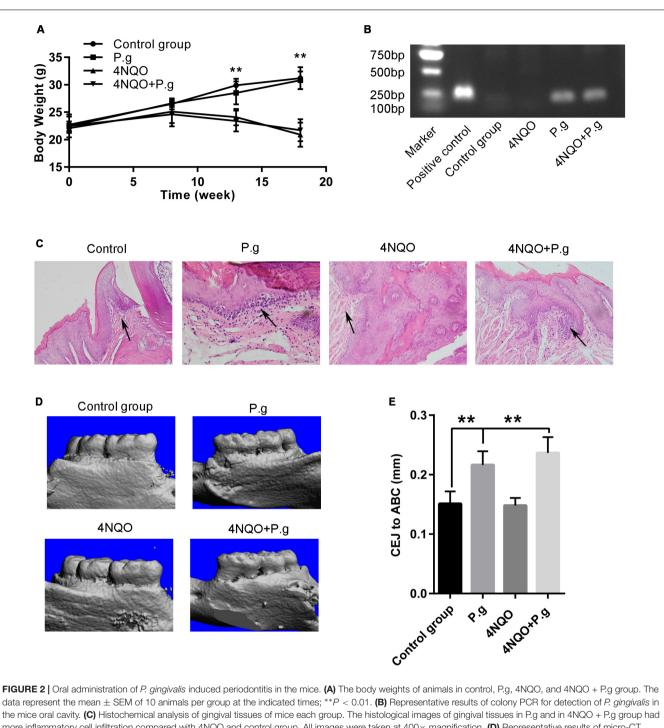

the mice oral cavity. **(C)** Histochemical analysis of gingival tissues of mice each group. The histological images of gingival tissues in P.g and in 4NQO + P.g group had more inflammatory cell infiltration compared with 4NQO and control group. All images were taken at  $400 \times$  magnification. **(D)** Representative results of micro-CT analysis of maxillary hemi-jaws in mice from each group. The levels of alveolar bone crest (ABC) in mice of control and 4NQO group were at the cement-enamel junction (CEJ), whereas severe bone absorption was observed in mice of P.g and 4NQO + P.g group. **(E)** The quantitative data of alveolar bone loss was measured as distance from the CEJ to the ABC. The columns represent the mean  $\pm$  SEM of 10 animals per group; \*\**P* < 0.001.

Nine specific FFAs levels (C12:0, C14:0, C17:0, C18:1, C20:5, C20:3, C20:2, C20:0, and C22:6) showed significant differences between 4NQO and control group. Specifically, seven FFAs showed significant higher levels in 4NQO group, whereas two FFAs showed lower levels. Interestingly, among

the FFAs increased by 4NQO treatment, six FFAs (C12:0, C14:0, C17:0, C20:5, C20:3, and C20:0) showed higher levels in 4NQO + P.g group compared with 4NQO group, indicating P.g infection can further aggravate the increases of these FFAs.

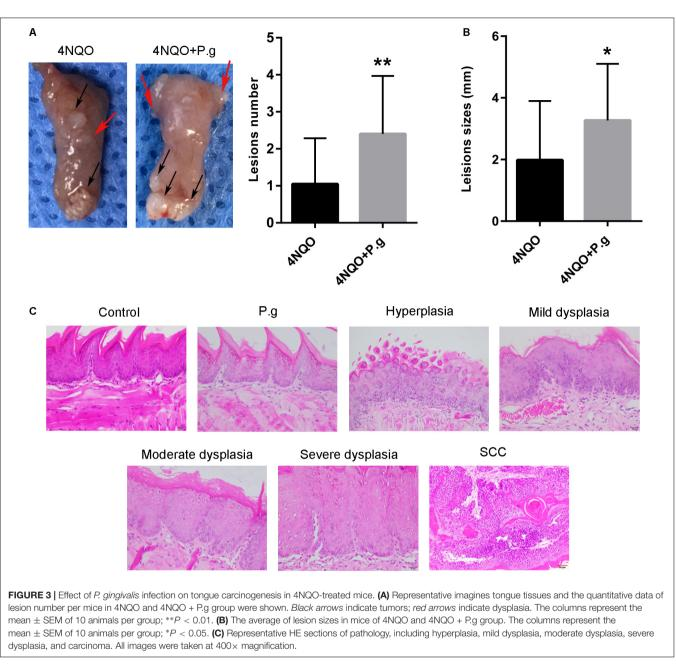

TABLE 1 | Histopathological examination of tongue lesions in various 4-NQO-treated mice groups.

Group	Mice No.	Normal epithelium	Hyperplasia	Dysplasia			Squamous cell carcinoma
				Mild dysplasia	Moderate dysplasia	Severe dysplasia	
4NQO	20	0	3 (15%)	3 (15%)	4 (20%)	1 (5%)	9 (45%)
4NQO + P.g	20	0	2 (10%)	1 (5%)	1 (5%)	3 (15%)	13 (65%)

### *P. gingivalis* Affected General Lipid Metabolism and Induced Fatty Liver in 4NQO-Treated Mice

We further determined FFAs concentration and compositions in mice serum of each group. Similarly, both 4NQO treatment and

*P. gingivalis* administration increased the total concentration of serum FFAs, and 4NQO + P.g group showed the highest level of FFAs among the four groups (**Figure 4B**). The individual FFA levels were shown in **Table 3**. Totally, the levels of seven FFAs (C14:0, C18:2, C18:0, C20:4, C20:5, C20:1, and C22:6) showed significant difference among the four groups.

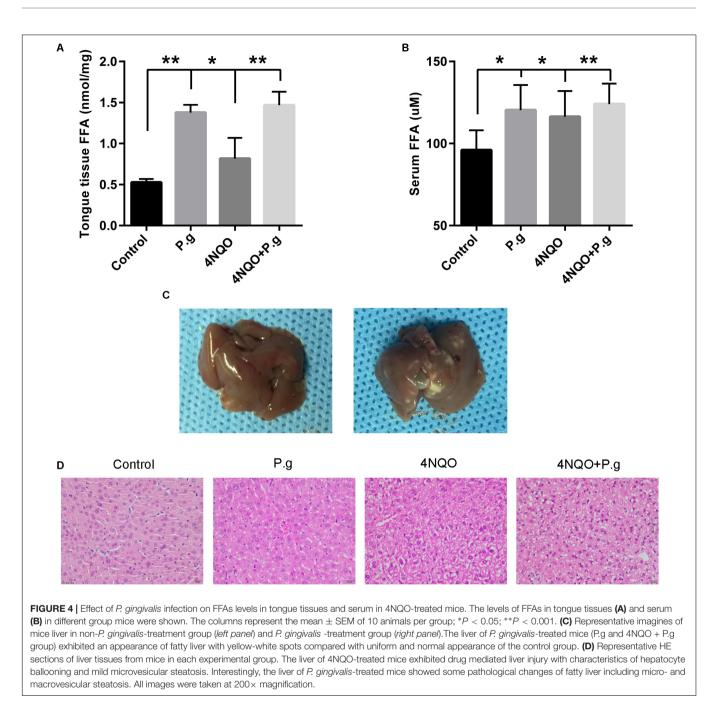

The levels of C20:5 and C22:6 increased in 4NQO group compared with control group, whereas the level of C20:4 decreased. Six FFAs levels (C14:0, C18:2, C18:0, C20:4, C20:5, and C22:6) showed significant differences between 4NQO + P.g group and control group. Specifically, four FFAs (C14:0, C18:2, C20:5, and C22:6) showed significant higher levels in 4NQO + P.g group, whereas two FFAs (C18:0 and C20:4) showed significant lower levels. Interestingly, *P. gingivalis*-treated mice exhibited yellow-white spots on the livers compared with normal appearance of control group (**Figure 4C**). Under the microscopy, the mouse livers in 4NQO + P.g group exhibited severe micro- and macrovesicular steatosis consistent with a

previous study (Nakajima et al., 2016). However, 4NQO-treated mice exhibited the characteristics of hepatocyte ballooning and mild microvesicular steatosis (**Figure 4D**). These results indicted the *P. gingivalis* infection might impair general lipid metabolism and induce fatty liver in 4NQO-treated mice.

## *P. gingivalis* Infection Upregulated *de novo* FA Synthesis Pathways in OSCC

The expression of FASN and ACC1 in tongue tissues of each group mice was examined by immunochemistry and qRT-PCR to determinate the effects of *P. gingivalis* infection on *de novo* 

#### TABLE 2 | Fatty acid composition of tongue tissues in each group mice.

FFA (%)	Control group	P.g group	4NQO group	4NQO @ P.g group	ANOVA values
C12:0	0.13 + 0.03	0.18 + 0.02	$0.28 + 0.05^{a}$	0.54 + 0.16 <sup>aa,bb,cc</sup>	<0.001
C14:0	0.53 + 0.07	0.74 + 0.10	0.96 + 0.11 <sup>aa</sup>	1.82 + 0.35 <sup>aa,bb,cc</sup>	< 0.001
C16:1	0.61 + 0.13	0.59 + 0.07	0.65 + 0.24	0.58 + 0.24	0.847
C16:0	19.28 + 3.67	20.15 + 2.26	19.46 + 3.57	19.77 + 4.88	0.956
C17:0	0.21 + 0.06	0.31 + 0.06	$0.37 + 0.04^{a}$	$0.49 + 0.09^{aa,bb,c}$	< 0.001
C18:2	12.06 + 3.28	13.8 + 2.93	13.85 + 2.41	14.91 + 3.26	0.216
C18:1	15.44 + 1.45	15.45 + 1.55	18.77 + 2.02 <sup>a,b</sup>	19.43 + 3.35 <sup>a,b</sup>	< 0.001
C18:0	19.45 + 2.42	18.94 + 2.32	17.56 + 3.12	15.81 + 1.87 <sup>a,b</sup>	0.01
C20:4	5.19 + 1.00	5.83 + 1.09	6.02 + 1.37	5.2 + 1.15	0.269
C20:5	0.21 + 0.03	0.51 + 0.03 <sup>aa</sup>	$0.34 + 0.06^{aa,bb}$	$0.53 + 0.04^{aa,cc}$	< 0.001
C20:3	0.65 + 0.06	0.7 + 0.08	1.16 + 0.37 <sup>a,b</sup>	1.53 + 0.42 <sup>aa,bb,c</sup>	< 0.001
C20:2	0.52 + 0.1	0.46 + 0.13	$1.49 + 0.36^{aa,bb}$	$1.36 + 0.23^{aa,bb}$	< 0.001
C20:1	0.36 + 0.11	$0.15 + 0.04^{aa}$	$0.32 + 0.08^{bb}$	$0.18 + 0.03^{aa,c}$	< 0.001
C20:0	0.29 + 0.07	0.34 + 0.05	$0.42 + 0.08^{a}$	0.57 + 0.17 <sup>aa,bb,c</sup>	< 0.001
C22:6	24.28 + 5.77	21.03 + 1.92	17.21 + 3.70 <sup>a</sup>	15.27 + 2.33 <sup>aa,b</sup>	< 0.001
C22:4	0.31 + 0.15	0.29 + 0.15	0.38 + 0.13	0.51 + 0.21 <sup>b</sup>	0.022
C22:0	0.48 + 0.87	0.52 + 0.11	0.76 + 0.22	$1.5 + 0.45^{aa,bb,cc}$	< 0.001

<sup>a</sup>Significantly different from negative control group by one way ANOVA, P < 0.05. <sup>aa</sup>Significantly different from negative control group by one way ANOVA, P < 0.001.

<sup>b</sup>Significantly different from P. gingivalis group by one way ANOVA, P < 0.05.

<sup>bb</sup>Significantly different from P. gingivalis group by one way ANOVA, P < 0.001.

<sup>c</sup> Significantly different from 4NQO group by one way ANOVA, P < 0.05.

 $^{\rm cc}$  Significantly different from 4NQO group by one way ANOVA, P < 0.001.

TABLE 3 | Serum fatty acid composition in each group mice.

FFA (%)	Control group	P.g group	4NQO group	4NQO + P.g group	ANOVA values
C12:0	0.51 ± 0.15	0.39 ± 0.14	0.52 ± 0.32	0.58 ± 0.33	0.395
C14:0	$0.46 \pm 0.12$	$0.44 \pm 0.10$	$0.91 \pm 0.19$	$1.62 \pm 0.77^{aa,bb,c}$	< 0.001
C16:1	$0.62 \pm 0.26$	$0.38 \pm 0.11$	$0.46 \pm 0.20$	$0.55 \pm 0.27$	0.087
C16:0	$29.93 \pm 10.64$	$29.21 \pm 12.25$	$29.34 \pm 11.99$	$28.23 \pm 7.68$	0.988
C18:2	$18.75 \pm 4.58$	$23.45 \pm 4.30$	$23.97 \pm 4.59$	$24.59 \pm 4.01^{a}$	0.02
C18:1	$13.04 \pm 5.15$	$12.79 \pm 3.25$	$12.13 \pm 2.99$	$12.97 \pm 1.85$	0.936
C18:0	$18.01 \pm 4.84$	$14.85 \pm 2.78$	$13.83 \pm 3.89$	$12.52 \pm 4.07^{a}$	0.025
C20:4	$9.94 \pm 2.17$	$8.9 \pm 1.46$	$6.9 \pm 1.35^{\text{a}}$	$4.85 \pm 1.90^{\rm aa,bb,c}$	<0.001
C20:5	$1.1 \pm 0.49$	$1.23 \pm 0.56$	$1.95 \pm 0.46^{a,b}$	$2.44 \pm 0.50^{aa,bb}$	<0.001
C20:3	$1.33 \pm 0.42$	$1.28 \pm 0.38$	$1.32 \pm 0.34$	$1.64 \pm 0.45$	0.178
C20:1	$0.72 \pm 0.23$	$0.53 \pm 0.17$	$0.62 \pm 0.12$	$0.78 \pm 0.28^{b}$	0.049
C22:6	$4.75 \pm 1.86$	$5.29 \pm 2.75$	$7.9\pm3.35^{\text{a}}$	$8.61 \pm 2.64^{a,b}$	0.002
C22:5	$0.84 \pm 0.26$	$0.66 \pm 0.23$	$0.76 \pm 0.32$	$0.62 \pm 0.27$	0.281

<sup>a</sup>Significantly different from negative control group by one way ANOVA, P < 0.05.

 $^{aa}Significantly different from negative control group by one way ANOVA, <math display="inline">P < 0.001.$  .

<sup>b</sup>Significantly different from P. gingivalis group by one way ANOVA, P < 0.05.

<sup>bb</sup>Significantly different from P. gingivalis group by one way ANOVA, P < 0.001.

<sup>c</sup>Significantly different from 4NQO group by one way ANOVA, P < 0.05.

<sup>cc</sup>Significantly different from 4NQO group by one way ANOVA, P < 0.001.

FA synthesis pathways. FASN staining was mainly observed in the cytoplasm of the cells and ACC1-positive staining was primary localized in nuclear and infrequently in cytoplasm (**Figures 5A,B**). The expression of FASN was increased more than threefold in the P.g group, and 2.9-fold in the 4NQO group compared to control group samples (P < 0.05). The expression of FASN in the 4NQO + P.g group was increased 1.8-fold compared to the 4NQO group (P < 0.05). Similarly, we observed that the expression of ACC1 was increased 2.5-fold in the P.g group, and 1.7-fold in the 4NQO group compared to control group. The expression of ACC1 was increased 2.1-fold in 4NQO + P.g group compared to the 4NQO group (P < 0.05) (**Figures 5A,B**). mRNA expression levels of FASN and ACC1 in tongue tissues were verified by qRT-PCR. FASN and ACC1 levels were significantly greater in the 4NQO and P.g group than in the control group, and further significantly increased in the

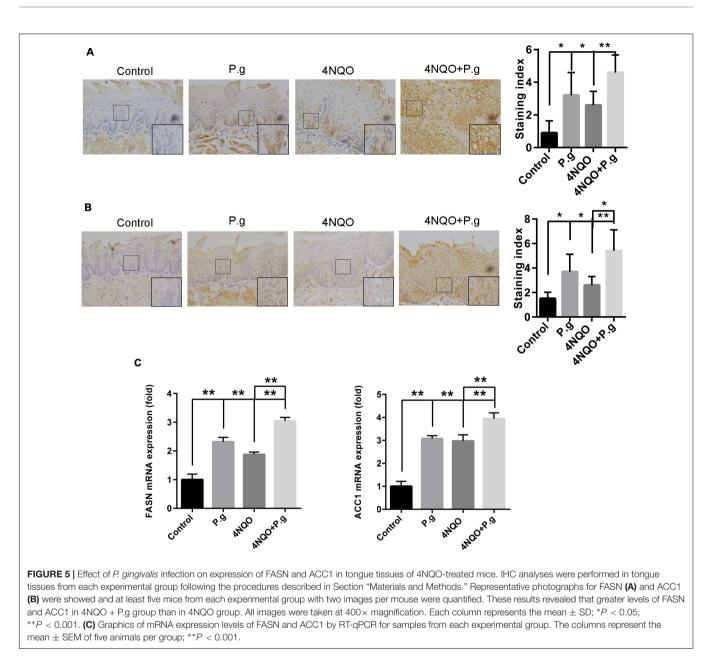

4NQO + P.g group (**Figure 5C**). Immunohistochemical analysis was also performed to examine the expression of FASN and ACC1 in liver tissues of each group mice. Similarly, 4NQO treatment or P.g infection significantly increased the levels of FASN and ACC1 in mice liver tissues, which had a further increase in the 4NQO + P.g group (**Supplementary Figure S1**). Overall, these results suggested that *de novo* FA synthesis pathways might be activated in oral carcinogenesis induced by 4NQO and further upregulated by *P. gingivalis* infection.

## DISCUSSION

Microbiota has been thought to play an important role in cancer development (Coffelt and de Visser, 2014; Barber, 2015;

Marchesi et al., 2016). For example, human papilloma virus, hepatitis B and C virus and *Helicobacter pylori* are associated with occurrence of uterine cervix cancer, liver cancer, and stomach cancer, respectively (Jemal et al., 2011; Beaugerie et al., 2013; Berman and Schiller, 2017). Therefore, we hypothesized that *P. gingivalis* might be also involved in oral cancer development. In the present study, the data demonstrated that *P. gingivalis* infection enhanced tongue carcinogenesis in 4NQO-treated mice. In 2016, Nakajima et al. (2016) reported that oral administration of *P. gingivalis* upregulated the genes associated with lipid droplet formation and gluconeogenesis in the liver, suggesting a link between *P. gingivalis* and lipid metabolism. Then, we applied GC–MS to examine the effect of *P. gingivalis* infection on FFA metabolism in 4NQO-treated mice. We found that *P. gingivalis* treatment significantly increased the level of

FFAs and altered the FA profile in tongue tissues and the serum of mice. And *P. gingivalis* induced the formation of fatty liver. The expression of FASN and ACC1 was increased in the mice infected with *P. gingivalis*. These showed that *P. gingivalis* promoted oral carcinogenesis and aggravated disturbance of FA metabolism during oral carcinogenesis. To the best of our knowledge these findings demonstrated, for the first time, that *P. gingivalis* was involved in FA metabolism of oral carcinogenesis.

In the present study, a mice model of chronic infectionassociated oral tumorigenesis induced by 4NQO and P. gingivalis was used to investigate the roles of P. gingivalis in oral cancer development. A greater proportion of the mice in 4NQO + P.ggroup exhibited tongue tumors with a significant increase in lesion size and multiplicity compared with 4NQO group. Furthermore, 80% of the mice in the 4NQO + P.g group showed a high risk of oral carcinogenesis, compared with 50% in the 4NQO group. These results indicated that P. gingivalis promoted 4NQO-induced oral cancer, consistent with a previous study (Binder Gallimidi et al., 2015), in which the combined administration of P. gingivalis and Fusobacterium enhanced oral 4NQO-induced tumorigenesis. The study demonstrated that these two periodontal pathogens interacted with oral epithelial cells through Toll-like receptors and enhanced OSCC proliferation via IL-6-STAT3 axis. It has been reported that P. gingivalis can attach and invade into both gingiva epithelial cells and gingival cancer cells, and as a result cell survival and cellular proliferation are enhanced (Hirose et al., 1996; Kuboniwa et al., 2008). Oral cancer cells infected by P. gingivalis exhibited an epithelial-to-mesenchymal transition phenotype, along with acquisition of stemness and tumorigenic properties (Ha et al., 2015). In addition, expression of MMP-9, a well-recognized factor in cancer invasion and metastasis, can be stimulated by P. gingivalis and its lipopolysaccharide (Hakki et al., 2009; Inaba et al., 2014).

Then, FFAs concentration in serum and tongue tissues was determined during oral cancer development. Interestingly, P. gingivalis administration increased the levels of FFAs and altered its composition in mice tongue tissues, and further aggravated the changes of FFA metabolism during oral cancer development. In a previous study, Nakajima et al. (2016) found that oral administration of *P. gingivalis* to mice improved insulin sensitivity in adipose tissue and upregulated the genes associated with lipid droplet formation and gluconeogenesis. Furthermore, in our study, the levels and profile of serum FA changed during 4NQO-induced carcinogenesis, which further aggravated by P. gingivalis infection. Besides, pathological features of fatty liver were observed in P. gingivalis-treated mice. These results are in line with previous studies, which have proved that cancer cells can internalize and utilize exogenous FFA, which arises from intracellular hydrolysis of triglyceride, or from intravascular release of FFA transported by lipoproteins and uptaken by CD36 (Febbraio et al., 1999; Goldberg et al., 2009). A recent prospective study revealed increased risk of breast cancer in subjects consuming high total and saturated dietary fat which increased tumorigenesis and accelerated tumor growth in animal models (Freedman et al., 1990; Sieri et al., 2014). These supported that cancer cell can also utilize circulating FFA from

their environment, and general metabolic alteration provides a favorable microenvironment for tumorigenesis by fueling for cancer cell survival and proliferation (Rosenfeldt and Ryan, 2011; Harjes et al., 2016; Trivedi et al., 2016).

Moreover, we examined the effects of P. gingivalis infection on de novo FA synthesis pathways, and found that P. gingivalis increased the expression of FASN in the mice treated with 4NQO. FASN is involved in *de novo* FA synthesis pathways by elongating of FAs and producing FA palmitate from acetyl-CoA (De Schrijver et al., 2003; Liu et al., 2010), which is required for cell malignant transformation and tumor formation (Bauer et al., 2005; Hatzivassiliou et al., 2005). FASN an enzyme responsible for the endogenous synthesis of saturated long-chain FAs, was found to be overexpressed in OSCC, which was identified as a poor prognosis of the patients (Krontiras et al., 1999; Silva et al., 2008). The specific inhibitor of FASN was able to reduce the proliferation of OSCC cells and metastasis of orthotopic tongue squamous cell carcinomas (Agostini et al., 2004, 2014). In addition, FASN has been demonstrated to play an important role in carcinogenesis by enhancing cells proliferation and protecting cells from apoptosis (Menendez and Lupu, 2007; Migita et al., 2009). Further, our results showed that the expression of ACC1 was increased in 4NQO + P.g group compared with 4NQO group. ACC1 is another essential enzyme in the synthesis of FAs that carboxylates the 2-carbon acetyl-CoA substrate to yield the 3-carbon product, malonyl-CoA, as the rate-limiting step in long chain FA synthesis (Brownsey et al., 2006; Wakil and Abu-Elheiga, 2009). Strong expression of phosphorylated ACC1 was found to be a prognostic marker for patients with nodepositive head and neck carcinoma (Su et al., 2014). Upregulation of ACC1 has also been found in prostate cancer (Swinnen et al., 2000), breast cancer (Chajes et al., 2006; Yoon et al., 2007), and liver cancer (Calvisi et al., 2011). Furthermore, inhibition of ACC1 prevented tumor growth and induced cell apoptosis in prostate cancer (Brusselmans et al., 2005). These suggested that P. gingivalis might regulate de novo FA synthesis pathways to change the lipid metabolism of oral cancer.

In summary, this study demonstrated that *P. gingivalis* stimulated 4NQO-induced oral cancer and altered FFA metabolism in blood and tongue tissues of 4NQO-induced mice, which may involve in *de novo* FA synthesis pathways by upregulating the expression of FASN and ACC1. Additional work needs to be done to identify the mechanism by which *P. gingivalis* affects the FFA metabolism during oral tumorigenesis in the future.

### DATA AVAILABILITY

All data generated or analyzed during this study are included in this published article.

### **AUTHOR CONTRIBUTIONS**

carried most J-SW and MIZ out of experiments and drafted the manuscript. X-HL and Y-LT conducted the study and participated in its design.

MEZ, LL, S-SW, XY, J-BW, and Y-JT assisted in acquisition and statistical analysis of data. All authors read and approved the final manuscript.

### FUNDING

This work was supported by National Natural Science Foundation of China grants (Nos. 81672672, 81502357, 81572650, 81772891, and 81372891) by National Program on Key Research Project of China (2016YFC0902700), and by Natural Science Foundation of Zhejiang Province (Q142114001).

### REFERENCES

- Agostini, M., Almeida, L. Y., Bastos, D. C., Ortega, R. M., Moreira, F. S., Seguin, F., et al. (2014). The fatty acid synthase inhibitor orlistat reduces the growth and metastasis of orthotopic tongue oral squamous cell carcinomas. *Mol. Cancer Ther.* 13, 585–595. doi: 10.1158/1535-7163.mct-12-1136
- Agostini, M., Silva, S. D., Zecchin, K. G., Coletta, R. D., Jorge, J., Loda, M., et al. (2004). Fatty acid synthase is required for the proliferation of human oral squamous carcinoma cells. *Oral Oncol.* 40, 728–735. doi: 10.1016/j. oraloncology.2004.01.011
- Ahn, J., Segers, S., and Hayes, R. B. (2012). Periodontal disease, *Porphyromonas gingivalis* serum antibody levels and orodigestive cancer mortality. *Carcinogenesis* 33, 1055–1058. doi: 10.1093/carcin/bgs112
- Askari, M., Darabi, M., Zare Mahmudabadi, R., Oboodiat, M., Fayezi, S., Mostakhdemin Hosseini, Z., et al. (2015). Tissue fatty acid composition and secretory phospholipase-A2 activity in oral squamous cell carcinoma. *Clin. Transl. Oncol.* 17, 378–383. doi: 10.1007/s12094-014-1242-2
- Barber, G. N. (2015). STING: infection, inflammation and cancer. Nat. Rev. Immunol. 15, 760-770. doi: 10.1038/nri3921
- Bauer, D. E., Hatzivassiliou, G., Zhao, F., Andreadis, C., and Thompson, C. B. (2005). ATP citrate lyase is an important component of cell growth and transformation. *Oncogene* 24, 6314–6322. doi: 10.1038/sj.onc.1208773
- Beaugerie, L., Svrcek, M., Seksik, P., Bouvier, A. M., Simon, T., Allez, M., et al. (2013). Risk of colorectal high-grade dysplasia and cancer in a prospective observational cohort of patients with inflammatory bowel disease. *Gastroenterology* 145, 166.e168–175.e168. doi: 10.1053/j.gastro.2013. 03.044
- Berman, T. A., and Schiller, J. T. (2017). Human papillomavirus in cervical cancer and oropharyngeal cancer: one cause, two diseases. *Cancer* 123, 2219–2229. doi: 10.1002/cncr.30588
- Binder Gallimidi, A., Fischman, S., Revach, B., Bulvik, R., Maliutina, A., Rubinstein, A. M., et al. (2015). Periodontal pathogens *Porphyromonas gingivalis* and *Fusobacterium nucleatum* promote tumor progression in an oral-specific chemical carcinogenesis model. *Oncotarget* 6, 22613–22623. doi: 10.18632/ oncotarget.4209
- Brownsey, R. W., Boone, A. N., Elliott, J. E., Kulpa, J. E., and Lee, W. M. (2006). Regulation of acetyl-CoA carboxylase. *Biochem. Soc. Trans.* 34(Pt 2), 223–227. doi: 10.1042/bst20060223
- Brusselmans, K., De Schrijver, E., Verhoeven, G., and Swinnen, J. V. (2005). RNA interference-mediated silencing of the acetyl-CoA-carboxylasealpha gene induces growth inhibition and apoptosis of prostate cancer cells. *Cancer Res.* 65, 6719–6725. doi: 10.1158/0008-5472.can-05-0571
- Calvisi, D. F., Wang, C., Ho, C., Ladu, S., Lee, S. A., Mattu, S., et al. (2011). Increased lipogenesis, induced by AKT-mTORC1-RPS6 signaling, promotes development of human hepatocellular carcinoma. *Gastroenterology* 140, 1071–1083. doi: 10.1053/j.gastro.2010.12.006

### SUPPLEMENTARY MATERIAL

The Supplementary Material for this article can be found online at: https://www.frontiersin.org/articles/10.3389/fmicb. 2018.02081/full#supplementary-material

**FIGURE S1** Effect of *P. gingivalis* infection on expression of FASN and ACC1 in liver tissues of 4NQO-treated mice. IHC analyses were performed in liver tissues from each experimental group. Representative photographs for FASN (**A**) and ACC1 (**B**) were showed and at least five mice from each experimental group with two images per mouse were quantified. Greater levels of FASN and ACC1 were observed in 4NQO + P.g group than in 4NQO group. All images were taken at 400× magnification. Each column represents the mean  $\pm$  SD; \**P* < 0.05; \*\**P* < 0.001.

- Chajes, V., Cambot, M., Moreau, K., Lenoir, G. M., and Joulin, V. (2006). Acetyl-CoA carboxylase alpha is essential to breast cancer cell survival. *Cancer Res.* 66, 5287–5294. doi: 10.1158/0008-5472.can-05-1489
- Coffelt, S. B., and de Visser, K. E. (2014). Cancer: inflammation lights the way to metastasis. *Nature* 507, 48–49. doi: 10.1038/nature 13062
- Currie, E., Schulze, A., Zechner, R., Walther, T. C., et al. (2013). Cellular fatty acid metabolism and cancer. *Cell Metab.* 18, 153–161. doi: 10.1016/j.cmet.2013. 05.017
- De Schrijver, E., Brusselmans, K., Heyns, W., Verhoeven, G., and Swinnen, J. V. (2003). RNA interference-mediated silencing of the fatty acid synthase gene attenuates growth and induces morphological changes and apoptosis of LNCaP prostate cancer cells. *Cancer Res.* 63, 3799–3804.
- Fang, L. Y., Wong, T. Y., Chiang, W. F., and Chen, Y. L. (2010). Fatty-acidbinding protein 5 promotes cell proliferation and invasion in oral squamous cell carcinoma. *J. Oral Pathol. Med.* 39, 342–348. doi: 10.1111/j.1600-0714.2009. 00836.x
- Faveri, M., Feres, M., Shibli, J. A., Hayacibara, R. F., Hayacibara, M. M., and de Figueiredo, L. C. (2006). Microbiota of the dorsum of the tongue after plaque accumulation: an experimental study in humans. *J. Periodontol.* 77, 1539–1546. doi: 10.1902/jop.2006.050366
- Febbraio, M., Abumrad, N. A., Hajjar, D. P., Sharma, K., Cheng, W., Pearce, S. F., et al. (1999). A null mutation in murine CD36 reveals an important role in fatty acid and lipoprotein metabolism. *J. Biol. Chem.* 274, 19055–19062. doi: 10.1074/jbc.274.27.19055
- Fitzpatrick, S. G., and Katz, J. (2010). The association between periodontal disease and cancer: a review of the literature. J. Dent. 38, 83–95. doi: 10.1016/j.jdent. 2009.10.007
- Freedman, L. S., Clifford, C., and Messina, M. (1990). Analysis of dietary fat, calories, body weight, and the development of mammary tumors in rats and mice: a review. *Cancer Res.* 50, 5710–5719.
- Gieng, S. H., Raila, J., and Rosales, F. J. (2005). Accumulation of retinol in the liver after prolonged hyporetinolemia in the vitamin A-sufficient rat. J. Lipid Res. 46, 641–649. doi: 10.1194/jlr.M400415-JLR200
- Goldberg, I. J., Eckel, R. H., and Abumrad, N. A. (2009). Regulation of fatty acid uptake into tissues: lipoprotein lipase- and CD36-mediated pathways. J. Lipid Res. 50(Suppl.), S86–S90. doi: 10.1194/jlr.R800085-JLR200
- Ha, N. H., Woo, B. H., Kim, D. J., Ha, E. S., Choi, J. I., Kim, S. J., et al. (2015). Prolonged and repetitive exposure to *Porphyromonas gingivalis* increases aggressiveness of oral cancer cells by promoting acquisition of cancer stem cell properties. *Tumour Biol.* 36, 9947–9960. doi: 10.1007/s13277-015-3764-9
- Hakki, S. S., Hakki, E. E., and Nohutcu, R. M. (2009). Regulation of matrix metalloproteinases and tissue inhibitors of matrix metalloproteinases by basic fibroblast growth factor and dexamethasone in periodontal ligament cells. J. Periodontal Res. 44, 794–802. doi: 10.1111/j.1600-0765.2008. 01192.x

- Harjes, U., Kalucka, J., and Carmeliet, P. (2016). Targeting fatty acid metabolism in cancer and endothelial cells. *Crit. Rev. Oncol. Hematol.* 97, 15–21. doi: 10.1016/ j.critrevonc.2015.10.011
- Hatzivassiliou, G., Zhao, F., Bauer, D. E., Andreadis, C., Shaw, A. N., Dhanak, D., et al. (2005). ATP citrate lyase inhibition can suppress tumor cell growth. *Cancer Cell* 8, 311–321. doi: 10.1016/j.ccr.2005.09.008
- Hayashi, C., Viereck, J., Hua, N., Phinikaridou, A., Madrigal, A. G., Gibson, F. C., et al. (2011). *Porphyromonas gingivalis* accelerates inflammatory atherosclerosis in the innominate artery of ApoE deficient mice. *Atherosclerosis* 215, 52–59. doi: 10.1016/j.atherosclerosis.2010.12.009
- Hirose, K., Isogai, E., Mizugai, H., and Ueda, I. (1996). Adhesion of *Porphyromonas gingivalis* fimbriae to human gingival cell line Ca9-22. *Oral Microbiol. Immunol.* 11, 402–406. doi: 10.1111/j.1399-302X.1996.tb00202.x
- Inaba, H., Sugita, H., Kuboniwa, M., Iwai, S., Hamada, M., Noda, T., et al. (2014). *Porphyromonas gingivalis* promotes invasion of oral squamous cell carcinoma through induction of proMMP9 and its activation. *Cell Microbiol.* 16, 131–145. doi: 10.1111/cmi.12211
- Jain, A., Batista, E. L. Jr., Serhan, C., Stahl, G. L., and Van Dyke, T. E. (2003). Role for periodontitis in the progression of lipid deposition in an animal model. *Infect. Immun.* 71, 6012–6018. doi: 10.1128/IAI.71.10.6012-6018.2003
- Jemal, A., Bray, F., Center, M. M., Ferlay, J., Ward, E., and Forman, D. (2011). Global cancer statistics. *CA Cancer J. Clin.* 61, 69–90. doi: 10.3322/caac.20107
- Katz, J., Onate, M. D., Pauley, K. M., Bhattacharyya, I., and Cha, S. (2011). Presence of *Porphyromonas gingivalis* in gingival squamous cell carcinoma. *Int. J. Oral Sci.* 3, 209–215. doi: 10.4248/IJOS11075
- Kramer, I. R., Lucas, R. B., Pindborg, J. J., and Sobin, L. H. (1978). Definition of leukoplakia and related lesions: an aid to studies on oral precancer. Oral Surg. Oral Med. Oral Pathol. 46, 518–539. doi: 10.1016/0030-4220(78)90383-3
- Krontiras, H., Roye, G. D., Beenken, S. E., Myers, R. B., Mayo, M. S., Peters, G. E., et al. (1999). Fatty acid synthase expression is increased in neoplastic lesions of the oral tongue. *Head Neck* 21, 325–329. doi: 10.1002/(SICI)1097-0347(199907) 21:4<325::AID-HED6>3.0.CO;2-P
- Kuboniwa, M., Hasegawa, Y., Mao, S., Shizukuishi, S., Amano, A., Lamont, R. J., et al. (2008). *P. gingivalis* accelerates gingival epithelial cell progression through the cell cycle. *Microbes Infect.* 10, 122–128. doi: 10.1016/j.micinf.2007. 10.011
- Lee, D., Wada, K., Taniguchi, Y., Al-Shareef, H., Masuda, T., Usami, Y., et al. (2014). Expression of fatty acid binding protein 4 is involved in the cell growth of oral squamous cell carcinoma. *Oncol. Rep.* 31, 1116–1120. doi: 10.3892/or. 2014.2975
- Leemans, C. R., Braakhuis, B. J., and Brakenhoff, R. H. (2011). The molecular biology of head and neck cancer. Nat. Rev. Cancer 11, 9–22. doi: 10.1038/ nrc2982
- Li, X. Y., Wang, C., Xiang, X. R., Chen, F. C., Yang, C. M., and Wu, J. (2013). Porphyromonas gingivalis lipopolysaccharide increases lipid accumulation by affecting CD36 and ATP-binding cassette transporter A1 in macrophages. Oncol. Rep. 30, 1329–1336. doi: 10.1128/iai.02444-14
- Liu, H., Liu, J. Y., Wu, X., and Zhang, J. T. (2010). Biochemistry, molecular biology, and pharmacology of fatty acid synthase, an emerging therapeutic target and diagnosis/prognosis marker. *Int. J. Biochem. Mol. Biol.* 1, 69–89.
- Livak, K. J., and Schmittgen, T. D. (2001). Analysis of relative gene expression data using real-time quantitative PCR and the 2(-Delta Delta C(T)) Method. *Methods* 25, 402–408. doi: 10.1006/meth.2001. 1262
- Marchesi, J. R., Adams, D. H., Fava, F., Hermes, G. D., Hirschfield, G. M., Hold, G., et al. (2016). The gut microbiota and host health: a new clinical frontier. *Gut* 65, 330–339. doi: 10.1136/gutjnl-2015-309990
- McCormick, D. L., Horn, T. L., Johnson, W. D., Peng, X., Lubet, R. A., and Steele, V. E. (2015). Suppression of rat oral carcinogenesis by agonists of peroxisome proliferator activated receptor gamma. *PLoS One* 10:e0141849. doi: 10.1371/ journal.pone.0141849
- Menendez, J. A., and Lupu, R. (2007). Fatty acid synthase and the lipogenic phenotype in cancer pathogenesis. *Nat. Rev. Cancer* 7, 763–777. doi: 10.1038/ nrc2222
- Michaud, D. S. (2013). Role of bacterial infections in pancreatic cancer. *Carcinogenesis* 34, 2193–2197. doi: 10.1093/carcin/bgt249

- Michaud, D. S., Izard, J., Wilhelm-Benartzi, C. S., You, D. H., Grote, V. A., Tjonneland, A., et al. (2013). Plasma antibodies to oral bacteria and risk of pancreatic cancer in a large European prospective cohort study. *Gut* 62, 1764–1770. doi: 10.1136/gutjnl-2012-303006
- Migita, T., Ruiz, S., Fornari, A., Fiorentino, M., Priolo, C., Zadra, G., et al. (2009). Fatty acid synthase: a metabolic enzyme and candidate oncogene in prostate cancer. J. Natl. Cancer Inst. 101, 519–532. doi: 10.1093/jnci/ djp030
- Nakajima, M., Arimatsu, K., Minagawa, T., Matsuda, Y., Sato, K., Takahashi, N., et al. (2016). Brazilian propolis mitigates impaired glucose and lipid metabolism in experimental periodontitis in mice. *BMC Complement. Altern. Med.* 16:329. doi: 10.1186/s12906-016-1305-8
- Petersen, P. E. (2009). Oral cancer prevention and control the approach of the World Health Organization. Oral Oncol. 45, 454–460. doi: 10.1016/j. oraloncology.2008.05.023
- Polak, D., Wilensky, A., Shapira, L., Halabi, A., Goldstein, D., Weiss, E. I., et al. (2009). Mouse model of experimental periodontitis induced by *Porphyromonas gingivalis/Fusobacterium nucleatum* infection: bone loss and host response. J. Clin. Periodontol. 36, 406–410. doi: 10.1111/j.1600-051X.2009. 01393.x
- Rosenfeldt, M. T., and Ryan, K. M. (2011). The multiple roles of autophagy in cancer. *Carcinogenesis* 32, 955–963. doi: 10.1093/carcin/bgr031
- Sieri, S., Chiodini, P., Agnoli, C., Pala, V., Berrino, F., Trichopoulou, A., et al. (2014). Dietary fat intake and development of specific breast cancer subtypes. *J. Natl. Cancer Inst.* 106:dju068. doi: 10.1093/jnci/dju068
- Silva, S. D., Perez, D. E., Nishimoto, I. N., Alves, F. A., Pinto, C. A., Kowalski, L. P., et al. (2008). Fatty acid synthase expression in squamous cell carcinoma of the tongue: clinicopathological findings. *Oral Dis.* 14, 376–382. doi: 10.1111/j.1601-0825.2007.01395.x
- Su, Y. W., Lin, Y. H., Pai, M. H., Lo, A. C., Lee, Y. C., Fang, I. C., et al. (2014). Association between phosphorylated AMP-activated protein kinase and acetyl-CoA carboxylase expression and outcome in patients with squamous cell carcinoma of the head and neck. *PLoS One* 9:e96183. doi: 10.1371/journal.pone. 0096183
- Swinnen, J. V., Vanderhoydonc, F., Elgamal, A. A., Eelen, M., Vercaeren, I., Joniau, S., et al. (2000). Selective activation of the fatty acid synthesis pathway in human prostate cancer. *Int. J. Cancer* 88, 176–179. doi: 10.1002/1097-0215(20001015)88:2<176::AID-IJC5>3.0.CO;2-3
- Tang, X. H., Albert, M., Scognamiglio, T., and Gudas, L. J. (2009). A DNA methyltransferase inhibitor and all-trans retinoic acid reduce oral cavity carcinogenesis induced by the carcinogen 4-nitroquinoline 1-oxide. *Cancer Prev. Res. (Phila)* 2, 1100–1110. doi: 10.1158/1940-6207.capr-09-0136
- Tezal, M., Sullivan, M. A., Reid, M. E., Marshall, J. R., Hyland, A., Loree, T., et al. (2007). Chronic periodontitis and the risk of tongue cancer. Arch. Otolaryngol. Head Neck Surg. 133, 450–454. doi: 10.1001/archotol.133.5.450
- Torre, L. A., Bray, F., Siegel, R. L., Ferlay, J., Lortet-Tieulent, J., and Jemal, A. (2015). Global cancer statistics, 2012. CA Cancer J. Clin. 65, 87–108. doi: 10.3322/caac. 21262
- Trivedi, P. P., Jena, G. B., Tikoo, K. B., and Kumar, V. (2016). Melatonin modulated autophagy and Nrf2 signaling pathways in mice with colitis-associated colon carcinogenesis. *Mol. Carcinog.* 55, 255–267. doi: 10.1002/mc.22274
- Wakil, S. J., and Abu-Elheiga, L. A. (2009). Fatty acid metabolism: target for metabolic syndrome. J. Lipid Res. 50(Suppl.), S138–S143. doi: 10.1194/jlr. R800079-JLR200
- Wang, L. E., Li, C., Xiong, P., Gershenwald, J. E., Prieto, V. G., Duvic, M., et al. (2016). 4-nitroquinoline-1-oxide-induced mutagen sensitivity and risk of cutaneous melanoma: a case-control analysis. *Melanoma Res.* 26, 181–187. doi: 10.1097/cmr.00000000000106
- Warburg, O. (1956). On the origin of cancer cells. *Science* 123, 309–314. doi: 10.1126/science.123.3191.309
- Warnakulasuriya, S., Reibel, J., Bouquot, J., and Dabelsteen, E. (2008). Oral epithelial dysplasia classification systems: predictive value, utility, weaknesses and scope for improvement. *J. Oral Pathol. Med.* 37, 127–133. doi: 10.1111/j. 1600-0714.2007.00584.x
- Wilensky, A., Gabet, Y., Yumoto, H., Houri-Haddad, Y., and Shapira, L. (2005). Three-dimensional quantification of alveolar bone loss in *Porphyromonas*

gingivalis-infected mice using micro-computed tomography. J. Periodontol. 76, 1282–1286. doi: 10.1902/jop.2005.76.8.1282

- Yang, C. Y., Yeh, Y. M., Yu, H. Y., Chin, C. Y., Hsu, C. W., Liu, H., et al. (2018). Oral microbiota community dynamics associated with oral squamous cell carcinoma staging. *Front. Microbiol.* 9:862. doi: 10.3389/fmicb.2018. 00862
- Yoon, S., Lee, M. Y., Park, S. W., Moon, J. S., Koh, Y. K., Ahn, Y. H., et al. (2007). Up-regulation of acetyl-CoA carboxylase alpha and fatty acid synthase by human epidermal growth factor receptor 2 at the translational level in breast cancer cells. *J. Biol. Chem.* 282, 26122–26131. doi: 10.1074/jbc.M7028 54200

**Conflict of Interest Statement:** The authors declare that the research was conducted in the absence of any commercial or financial relationships that could be construed as a potential conflict of interest.

Copyright © 2018 Wu, Zheng, Zhang, Pang, Li, Wang, Yang, Wu, Tang, Tang and Liang. This is an open-access article distributed under the terms of the Creative Commons Attribution License (CC BY). The use, distribution or reproduction in other forums is permitted, provided the original author(s) and the copyright owner(s) are credited and that the original publication in this journal is cited, in accordance with accepted academic practice. No use, distribution or reproduction is permitted which does not comply with these terms.