Check for updates

# GOPEN ACCESS

**Citation:** Cennamo G, Solari D, Montorio D, Scala MR, D'Andrea L, Tranfa F, et al. (2021) The role of OCT- angiography in predicting anatomical and functional recovery after endoscopic endonasal pituitary surgery: A 1-year longitudinal study. PLoS ONE 16(12): e0260029. https://doi.org/10.1371/journal.pone.0260029

Editor: Radouil Tzekov, Roskamp Institute, UNITED STATES

Received: May 18, 2021

Accepted: October 31, 2021

Published: December 2, 2021

**Copyright:** © 2021 Cennamo et al. This is an open access article distributed under the terms of the Creative Commons Attribution License, which permits unrestricted use, distribution, and reproduction in any medium, provided the original author and source are credited.

Data Availability Statement: All relevant data are within the manuscript.

**Funding:** The authors received no specific funding for this work.

**Competing interests:** The authors have declared that no competing interests exist.

RESEARCH ARTICLE

# The role of OCT- angiography in predicting anatomical and functional recovery after endoscopic endonasal pituitary surgery: A 1year longitudinal study

G. Cennamo<sup>1</sup>, D. Solari<sup>2\*</sup>, D. Montorio<sup>3</sup>, M. R. Scala<sup>2</sup>, L. D'Andrea<sup>3</sup>, F. Tranfa<sup>3</sup>, L. M. Cavallo<sup>2</sup>

1 Public Health Department, Università degli Studi di Napoli "Federico II", Naples, Italy, 2 Division of Neurosurgery, Department of Neurosciences, Reproductive Sciences and Odontostomatological Sciences, Università degli Studi di Napoli "Federico II", Naples, Italy, 3 Department of Neurosciences, Reproductive Sciences and Dentistry, Eye Clinic, University of Naples "Federico II", Naples, Italy

\* domenico.solari@unina.it

# Abstract

# Purpose

The purpose of this study was to investigate the changes in structural spectral-domain optical coherence tomography (SD-OCT), OCT Angiography (OCTA) parameters, and visual acuity, 1 year after endoscopic endonasal approach for the removal of an intra-suprasellar pituitary adenoma compressing optic chiasm and compare outcomes with 48 hours postoperative data.

# Methods

Sixteen eyes of eight patients (4 males, 4 females, mean age 52 ± 11 years) were enrolled in this prospective study. The primary outcome was to evaluate the changes over time before and after surgery, analyzing the Best Corrected Visual Acuity (BCVA), Ganglion Cell Complex (GCC), Retinal Nerve Fiber Layer (RNFL) thicknesses, the retinal vessel density (VD) of Superficial Capillary Plexus (SCP), Deep Capillary Plexus (DCP), Radial Peripapillary Capillary (RPC) and the Foveal Avascular Zone (FAZ). The secondary outcome was to identify potential biomarkers that could predict visual acuity changes after 1-year follow-up.

# Results

When comparing SD-OCT and OCTA measurements obtained after 1 year with those observed 48 hours after surgery, GCC and RNFL were significantly improved. After a significant reduction at 48 hours, GCC thickness showed a significant increase at 1 year after surgery (p = 0.007), while a significant restoration of RNFL thickness was found at 1 year (p = 0.005), as well as the VD of SCP, DCP, and RPC values. FAZ area did not change over time. BCVA significantly improved at each time after surgery (p = 0.037, p = 0.013). A

statistically significant correlation was found between the preoperative BCVA, VD of SCP, DCP, RPC, and the postoperative BCVA at 1 year (p = 0.017, p = 0.029, p = 0.031, p = 0.023).

#### Conclusion

SD-OCT and OCTA provide helpful information to identify the retinal structural and vascular improvements 1 year after surgery. OCTA parameters could serve as potential predictive markers for visual acuity recovery at long-term follow-up.

#### Introduction

Anterior visual pathway compression is a common feature of intra-suprasellar masses and may lead to visual disturbances of various entities [1]. The pressure on retinal ganglion cell (RGC) axons caused by a growing tumor can cause visual field defects, preeminently bitemporal hemianopsia, and reduced visual acuity [2]. Endoscopic endonasal surgery, allowing an optimal decompression, offers the best results in terms of surgical resection and outcomes for treating these lesions, e.g., pituitary adenomas, Rathke cleft cysts, craniopharyngiomas, accounting for up to 10–15% of all intracranial tumors, respect to other techniques, such as microsurgical one [3–5].

The acknowledgement of new methods to enlarge our understanding of morphological and functional changes in the retina and its vascular structure before and after the surgery is still needed. The reconstruction of the three-dimensional anatomical and chorioretinal vascular structures for the diagnosis of optic neuropathy has become possible using the noninvasive optical coherence tomography and, in particular, by its angiography protocol [6–12].

We recently described the predictive role of optical coherence tomography angiography (OCT-A) regarding visual recovery by investigating the early vessel density modifications at 48 hours after endoscopic endonasal pituitary surgery. Considering the data, we had assumed that early modifications in vessel density obtained by OCT-A examination might precede the OCT parameters normalization [13].

Our study aims to evaluate the changes that occur over time after pituitary adenoma removal, defining anatomical and functional retinal status with OCT and OCT -A at one-year follow-up throughout comparison of previous data.

### Materials and methods

#### Population and study design

In this prospective study, we enrolled 8 patients (sixteen eyes) who underwent endoscopic endonasal approach (EEA) for the removal of intra-suprasellar pituitary adenoma compressing the optic chiasm at the Division of Neurosurgery of the University of Naples "Federico II" from January to March 2019.

Inclusion criteria were evidence of lesion compressing the chiasm at magnetic resonance imaging (MRI), the preoperative visual field (VF) defect, and the absence of previous endo-scopic endonasal surgery.

Exclusion criteria were previous treatment for lesions compressing the chiasm, previous ocular surgery, congenital eye disease, high myopia (>6 diopters), diagnosis of glaucoma, any optic disc anomaly, and macula disease, low-quality OCT and OCTA images.

Each patient underwent preoperative and postoperative (48 hours and 1 year after) ophthalmological assessment, including the measurement of best-corrected visual acuity (BCVA) according to the Early Treatment of Diabetic Retinopathy Study (ETDRS) [14] (the BCVA was converted into logarithm of the Minimum Angle of Resolution (log MAR) scale for statistical calculations), slit-lamp biomicroscopy, fundus examination, structural Spectral Domain (SD)-OCT parameters (Ganglion Cell Complex and Retinal Nerve Fiber Layer) and OCTA.

The study was approved by the Institutional Review Board of the University of Naples "Federico II" (clinical trials: NCT04840771), and all investigations adhered to the tenets of the Declaration of Helsinki. Written informed consent was obtained from the patients enrolled in the study.

#### Spectral-domain optical coherence tomography

SD-OCT (software RTVue XR version 2017.1.0.151, Optovue Inc., Fremont, CA, USA) was used to examine the retinal nerve fiber layer (RNFL) and ganglion cell complex thickness in all patients. The optic nerve head (ONH) analysis measured the retinal nerve fiber layer thickness, calculated along a 3.45-mm diameter circle around the optic disc. The ganglion cell complex thickness was evaluated from the internal limiting membrane to the outer boundary of the inner plexiform layer in a  $7 \times 7$  mm grid of the macula centered 1-mm temporal to the fovea, located in the posterior pole [15]. OCTA images with a signal strength index (SSI) less than 80, and residual motion artifacts were excluded from the analysis.

#### Optical coherence tomography angiography

All the subjects underwent OCTA evaluation (Optovue Angiovue System, software ReVue XR version 2017.1.0.151, Optovue Inc., Fremont, CA, USA).

The macular capillary network was evaluated in scans centered on the fovea by performing a 6 mm  $\times$  6 mm area divided, according to the ETDRS classification of diabetic retinopathy, in the whole image, fovea, and parafovea.

The AngioAnalytic<sup>™</sup> software automatically analyzed the vessel density (VD) in two different retinal vascular networks: superficial capillary plexus (SCP) and deep capillary plexus (DCP) as previously described [16, 17].

The VD of the radial peripapillary capillary (RPC) plexus, analyzing the whole papillary region with an area scan of  $4.5 \times 4.5$  mm, was automatically calculated by the Angio Vue disc mode [18].

The VD was defined as the percentage area occupied by the microvasculature in the whole scan area and all sections [17].

Angio Vue software automatically calculated the foveal avascular zone (FAZ) area in square millimeters over the 6 mm  $\times$  6 mm macular area in the full retinal plexus [19].

The 3D Projection Artifact Removal (PAR) algorithm, included in the software to remove projection artifacts, improved the quality of OCTA images.

#### Statistical analysis

Statistical analysis was performed with the Statistical Package for Social Sciences (Version 25 for Windows; SPSS Inc, Chicago, Ill, USA). Normality distribution was assessed through Shapiro-wilk test. We explored VD changes over time in each retinal vascular network (SCP, DCP, and RPC), as well as structural SD-OCT parameters (GCC average and RNFL average), changes through general linear models (GLM), including age, sex as covariates, and time points as a factor of interest. Subject ID was included in all models as a random factor to account for within-subject inter-eye correlation. The multiple linear regression model was used to investigate the correlation between preoperative SD-OCT, OCTA parameters, BCVA, and postoperative BCVA. A p-value < 0.05 was considered statistically significant.

#### Results

A total of sixteen eyes of eight patients (4 males, 4 females, mean age  $52 \pm 11$  years) with optic chiasm compression signs due to an intra and suprasellar lesion were enrolled in this study. Mean follow-up after surgery was  $12.5 \pm 2$  months.

BCVA after 48 hours and 1 year showed significant improvement compared to baseline ( $\beta$  = -0.014, p = 0.037;  $\beta$  = -0.098, p = 0.013).

After a significant reduction at 48 hours post-surgery, GCC thickness was significantly increased as compared to baseline ( $\beta = 4.571$ , p = 0.007), whereas RNFL thickening was observed only at 1-year follow-up ( $\beta = 6.786$ , p = 0.005).

After a slight increase at 48 hours, OCTA analysis revealed a significant increase in VD of SCP and DCP in each macular sector at 1 year after baseline (SCP whole:  $\beta = 4.350$ , p<0.001; DCP whole:  $\beta = 5.957$ , p = 0.023).

RPC measurements showed a significant rise in VD at 48 hours and 1 year after surgery ( $\beta$  = 1.950. p = 0.017;  $\beta$  = 4.500, p<0.001), while FAZ area did not change over time.

When comparing SD-OCT and OCTA measurements obtained after 1 year with those observed 48 hours after surgery, GCC and RNFL were significantly increased ( $\beta$  = 6.790, p = 0.017;  $\beta$  = 7.360, p = 0.002), as well as the VD of SCP, DCP, and RPC (Table 1, Fig 1).

Multiple linear regression analysis revealed a significant relationship between improved BCVA, increased GCC, RNFL thicknesses, VD of SCP, DCP, RPC at baseline, and a better BCVA 1-year post-surgery. In contrast, no significant relationship was found between GCC, RNFL, FAZ area, and BCVA (Table 2, Fig 2).

#### Discussion

Over time, several factors or methods have been considered to expand knowledge and identify potential predictive factors for visual recovery after optic apparatus decompression, i.e., intrinsic and anatomopathological characteristics of the tumor (size, morphology, consistency,

	Baseline	48 hours	1 year	Baseline vs 48 hours		Baseline vs 1 year		48 hours vs 1 year	
				β	p-value	β	p-value	β	p-value
OCTA parameters (%)									
SCP Whole	$48.81 \pm 4.30$	49.68 ± 3.10	$54.18 \pm 2.71$	0.314	0.789	4.350	< 0.001*	4.036	0.001*
SCP Parafovea	51.11 ± 7.06	$51.37 \pm 5.80$	56.56 ± 4.71	0.621	0.756	4.371	0.029*	3.750	0.041*
SCP Fovea	22.83 ± 7.72	$23.61 \pm 5.82$	$28.56 \pm 5.04$	0.543	0.330	4.757	0.023*	6.800	0.001*
DCP Whole	$51.01 \pm 8.65$	$52.62 \pm 7.67$	58.31 ± 7.03	1.036	0.694	5.957	0.023*	6.993	0.008*
DCP Parafovea	56.36 ± 6.01	$57.34 \pm 6.94$	58.68 ± 5.42	2.366	0.309	2.964	0.017*	5.300	0.021*
DCP Fovea	$41.06 \pm 9.94$	$43.66 \pm 8.02$	51.37 ± 9.10	2.893	0.304	10.121	< 0.001*	7.229	0.010*
RPC Whole	$47.22 \pm 2.73$	$50.08 \pm 2.66$	53.50 ± 3.22	1.950	0.017*	4.500	< 0.001*	2.500	0.002*
FAZ area (mm <sup>2</sup> )	0.296 ± 0.10	$0.301 \pm 0.14$	$0.297 \pm 0.08$	0.016	0.572	0.024	0.413	0.070	0.800
OCT parameters (µm)									
GCC average	95.31 ± 8.71	93.81 ± 7.06	103.81 ± 7.73	-2.210	0.005*	4.571	0.007*	6.790	0.017*
RNFL average	97.12 ± 6.15	96.87 ± 8.12	106.18 ± 9.65	-0.570	0.473	6.786	0.005*	7.360	0.002*
BCVA (logMAR)	-0.11 ± 0.11	$-0.21 \pm 0.14$	-0.29 ± 0.05	-0.014	0.037*	-0.098	0.013*	-0.083	0.034*

 Table 1. Differences in OCTA, SD-OCT and BCVA before and each time point after surgery via endoscopic endonasal approach.

Data expressed as mean  $\pm$  standard deviation.

OCTA: Optical Coherence Tomography Angiography; SCP: Superficial Capillary Plexus; DCP: Deep Capillary Plexus; RPC: Radial Peripapillary Capillary; FAZ: foveal avascular zone; OCT: Optical Coherence Tomography; GCC: Ganglion Cell Complex; RNFL: Retinal Nerve Fiber Layer; BCVA: best corrected visual acuity. \*p<0.05.

https://doi.org/10.1371/journal.pone.0260029.t001

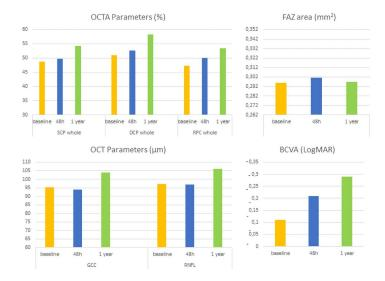

Fig 1. Schematic graphs of OCT and OCTA parameters measurements, and best corrected visual acuity (BCVA) at baseline, at 48 hours after surgery, and at 1-year post-surgery.

https://doi.org/10.1371/journal.pone.0260029.g001

	r	ANOVA	β	p value	
		p value			
BCVA*-all parameters	0.762	0.012			
BCVA*-SCP whole image			-0.216	0.017	
BCVA*-DCP whole image			-2.124	0.029	
BCVA*-RPC whole image			-1.232	0.031	
BCVA*-FAZ area			0.255	0.327	
BCVA*-GCC average			-1.702	0.315	
BCVA*-RNFL average			-0.924	0.229	
BCVA*-BCVA			1.345	0.023	

Table 2. Multiple linear regression model between OCTA, SD-OCT and BCVA parameters at baseline and BCVA after surgery via endoscopic endonasal approach.

BCVA: best corrected visual acuity at baseline; BCVA\*: BCVA after surgery. SCP: superficial capillary plexus; DCP: deep capillary plexus; RPC: radial peripapillary capillary plexus; FAZ: foveal avascular zone; GCC: ganglion cell complex; RNFL: retinal nerve fiber layer.

Multiple linear regression model; statistical significance P <0.05.

https://doi.org/10.1371/journal.pone.0260029.t002

invasiveness, Knosp grade), time course prior than decompression, optic pathway diffusion tensor tractography, etc. [20]. Among clinical and ophthalmological predictive criteria, the severity of preoperative visual impairment and visual field deficits and a short period from symptom onset have been reported as favorable factors for visual restoration [21–23]. Nevertheless, none of the aforementioned factors can help the neurosurgeon to estimate the exact postoperative course in case of optic chiasm compression.

In addition, visual field alterations or BVCA assessments may be misleading because they cannot discriminate between dead or dysfunctional ganglion cells [24].

Hence, the importance of new techniques continuous development, such as the noninvasive optical coherence tomography, to expand our possibilities spectrum, as we previously

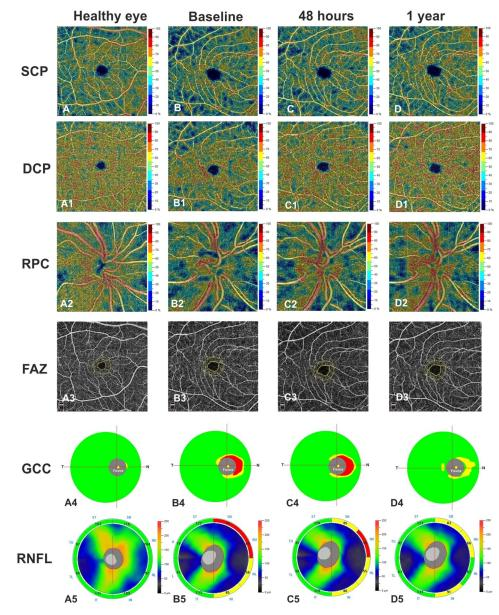

**Fig 2.** Right eye of a healthy subject (48 years-old man) shows normal vessel density of the superficial capillary plexus (SCP) (A), deep capillary plexus (DCP) (A1), radial peripapillary capillary (RPC) plexus (A2), and foveal avascular zone (FAZ) area (A3) at Optical Coherence Tomography Angiography (OCTA). Right eye of a patient (51 years-old man) with pituitary adenoma before surgery reveals a reduction of vessel density in SCP (B), DCP (B1), RPC (B2) and an increase of FAZ area (B3) compared to healthy subject. At 48 hours after endoscopic endonasal surgery, a slight increase was found in vessel density of the SCP (C), DCP (C1), while a significant increase was shown in vessel density of the RCP (C2) compared to baseline. At 1 year of follow up a significant improvement of vessel density in macular and papillary regions was found compared to other time points (D-D2). FAZ area did not change over time (B3, C3, D3). Structural Spectral Domain OCT (SD-OCT) reveals normal thickness of the Ganglion Cell Complex (GCC) (A4) and Retinal Nerve Fiber Layer (RNFL) (A5) in right eye of the healthy control. The patient shows a focal reduction in GCC and RNFL (B4, B5) at baseline, a slight decrease in GCC (C4) and an absence of changes in RNFL (C5) at 48 hours after surgery. At 1 year of follow up a significant improvement was found in both SD-OCT parameters (D4, D5).

https://doi.org/10.1371/journal.pone.0260029.g002

reported. OCT provides valuable information in regards to the entity of compression also in patients without any visual field defects [25].

Blanch et al. [26], in their series, reported that GCC thickness detected compression disease of the chiasm before visual defects became apparent on standard automated visual field testing. Without OCT, their patients would have been labeled as having normal visual functions with no evidence of optic neuropathy.

However, the OCT-GCC parameter is reliable only for lesions with a slow growth pattern, such as pituitary adenomas, because when the damage is established abruptly, clinical evidence is frank, whereas the SD-OCT parameters can still be in a normal range [26].

In our prospective study, we explored, through a comprehensive ophthalmological examination, the changes over time of structural SD-OCT parameters (GCC average and RNFL average) and each retinal vascular network (SCP, DCP, and RPC) with the OCT-A, as well as Best Corrected Visual Acuity (BCVA), in patients that underwent trans-nasal endoscopic approach for pituitary adenomas with evidence of optic chiasm compression. Every patient was studied prospectively before, at 48 hours, and 1 year after surgery lesion removal.

Since its introduction, OCT has granted the opportunity to reconstruct the retinal morphological structure easily, while the OCTA ensured the depth-resolved visualization of all retinal vascular layers; both techniques have been applied for a wide-ranging spectrum of retinal disorders and other optic nerve diseases [27–36]. In agreement with previous studies, our preoperative values of BCVA, VD of the SCP, DCP in all macular sectors, and the VD of the RPC were significantly decreased, along with RNFL and GCC [24, 37].

As we recently described [13], the only OCT-A parameter that significantly improved in early stages after surgery was the RPC density ( $\beta = 1.950$ . p = 0.017), whose normalization persisted at one year of follow-up ( $\beta = 4.500$ , p<0.001). Accordingly, we have assumed that the initial damage triggered by chiasmal compression is due to mechanical forces that lead to lower retinal perfusion, followed by a reduced metabolic demand due to the optic injury. Consequently, we alleged that the early examination of the eventual normalization of VD could provide a prognostic factor on visual outcomes compared to the current ones such as RNFL or GCC or visual fields alteration. We decided to set to 48 hours the initial postoperative measurement to balance between the reasonable patient's collaboration and the detection of the initial benefits of the decompression to evaluate the early retinal changes.

According to our findings, GCC and RFNL thickness were significantly increased only at 1 year of follow-up ( $\beta$  = 4.571, p = 0.007;  $\beta$  = 6.786, p = 0.005), along with a significant improvement in VD of SCP and DCP in each macular sector, confirming the sign of a successful decompression achieved.

Therefore, we can suppose that OCT parameters reveal structural changes, mirroring a condition of neuronal loss that requires more time to be restabilized.

It is consistent with other studies that described the association between RNFL and GCC thickness and the severity of visual impairment [23, 38, 39].

Conversely, OCTA assessment, evaluating the capillary flow, may allow the early detection of reduced cellular functions that may occur even before clinical symptoms, allowing a precise preoperative diagnosis. Simultaneously, it can be considered a viable instrument to assess early signs of successful blood vessels flow recovery and an accurate perspective over the functional and anatomical optic apparatus.

Finally, our multiple linear regression analysis revealed a significant relationship between improved BCVA, increased GCC, RNFL thicknesses, VD of SCP, DCP, RPC at baseline; this is in contrast with a previous paper [37], where a statistically significant correlation was noted for the OCTA parameters and not between preoperative OCT parameters (GCC and RFNL) and postoperative visual field recovery. Considering that, the resection was also made via

trans-sphenoidal route, it may be partially attributed to differences in the preoperative characteristics of their patients enrolled, i.e., patients' age, disease duration, and severity of chiasm compression, and also to the shorter period of follow-up compared to our series (three months vs 1 year), which is consistent with our theory of the longer time needed for SD-OCT parameters to normalize [2].

These findings have important implications for patient counseling regarding the expected benefits of surgery and should be incorporated into the preoperative evaluation of patients with pituitary suprasellar lesions and in their postoperative assessment for a quantifiable definition of their visual prognosis.

#### Conclusions

Multidisciplinary treatment of patients is mandatory and a preoperative and postoperative exhaustive ophthalmologic assessment of the patient affected by suprasellar lesion compressing the chiasm is strictly advisable. Preoperative OCT and OCT-A devices allow noninvasive and fast vascular and anatomical retinal examination, also detecting subclinical optic alterations. Trans-nasal endoscopic surgery represents a sound and effective strategy for pituitary tumor removal. Although several factors should be taken into consideration, we retain that SD-OCT and OCTA provide helpful information to identify the retinal structural and vascular improvement after surgery. OCTA parameters, RPC in particular, could be routinely used and be claimed as a reliable predicting factor for visual recovery in those patients presenting radiological chiasm compression at onset, even without referred visual disturbances.

The limitation of this study concerns the low sample size and the absence of a control group. Longitudinal studies on larger cohorts are needed to detect the possible progression of retinal vascular alterations on long-term follow-up.

#### **Author Contributions**

Conceptualization: G. Cennamo, D. Solari.

Data curation: D. Montorio, M. R. Scala, L. D'Andrea.

Formal analysis: D. Montorio, M. R. Scala, L. D'Andrea.

Supervision: G. Cennamo, D. Solari.

Validation: L. M. Cavallo.

Visualization: F. Tranfa, L. M. Cavallo.

Writing - original draft: D. Montorio, M. R. Scala.

Writing - review & editing: G. Cennamo, D. Solari.

#### References

- 1. Grković D, Bedov T. [Outcome of visual acuity after surgical removal of pituitary adenomas]. Srp Arh Celok Lek. 2013; 141(5–6):296–303. https://doi.org/10.2298/sarh1306296g PMID: 23858796.
- Lee GI, Park KA, Oh SY, Kong DS. Analysis of Optic Chiasmal Compression Caused by Brain Tumors Using Optical Coherence Tomography Angiography. Sci Rep. 2020; 10(1):2088. Epub 2020/02/07. https://doi.org/10.1038/s41598-020-59158-1 PMID: 32034270
- Lake MG, Krook LS, Cruz SV. Pituitary adenomas: an overview. Am Fam Physician. 2013; 88(5):319– 27. PMID: 24010395.
- Yu SY, Du Q, Yao SY, Zhang KN, Wang J, Zhu Z, et al. Outcomes of endoscopic and microscopic transsphenoidal surgery on non-functioning pituitary adenomas: a systematic review and meta-analysis. J Cell Mol Med. 2018; 22(3):2023–7. Epub 2018/01/04. https://doi.org/10.1111/jcmm.13445 PMID: 29314715

- Trevisi G, Vigo V, Morena MG, Grieco DL, Rigante M, Anile C, et al. Comparison of Endoscopic Versus Microsurgical Resection of Pituitary Adenomas with Parasellar Extension and Evaluation of the Predictive Value of a Simple 4-Quadrant Radiologic Classification. World Neurosurg. 2019; 121:e769–e74. Epub 2018/10/09. https://doi.org/10.1016/j.wneu.2018.09.215 PMID: 30312824.
- Huang Y, Zhang Q, Thorell MR, An L, Durbin MK, Laron M, et al. Swept-source OCT angiography of the retinal vasculature using intensity differentiation-based optical microangiography algorithms. Ophthalmic Surg Lasers Imaging Retina. 2014; 45(5):382–9. <u>https://doi.org/10.3928/23258160-20140909-08</u> PMID: 25230403
- Schwartz DM, Fingler J, Kim DY, Zawadzki RJ, Morse LS, Park SS, et al. Phase-variance optical coherence tomography: a technique for noninvasive angiography. Ophthalmology. 2014; 121(1):180–7. Epub 2013/10/21. https://doi.org/10.1016/j.ophtha.2013.09.002 PMID: 24156929
- Jia Y, Bailey ST, Hwang TS, McClintic SM, Gao SS, Pennesi ME, et al. Quantitative optical coherence tomography angiography of vascular abnormalities in the living human eye. Proc Natl Acad Sci U S A. 2015; 112(18):E2395–402. Epub 2015/04/20. https://doi.org/10.1073/pnas.1500185112 PMID: 25897021
- Miura M, Hong YJ, Yasuno Y, Muramatsu D, Iwasaki T, Goto H. Three-dimensional vascular imaging of proliferative diabetic retinopathy by Doppler optical coherence tomography. Am J Ophthalmol. 2015; 159(3):528–38.e3. Epub 2014/12/09. https://doi.org/10.1016/j.ajo.2014.12.002 PMID: 25498353.
- Ishibazawa A, Nagaoka T, Takahashi A, Omae T, Tani T, Sogawa K, et al. Optical Coherence Tomography Angiography in Diabetic Retinopathy: A Prospective Pilot Study. Am J Ophthalmol. 2015; 160 (1):35–44.e1. Epub 2015/04/18. https://doi.org/10.1016/j.ajo.2015.04.021 PMID: 25896459.
- de Carlo TE, Salz DA, Waheed NK, Baumal CR, Duker JS, Witkin AJ. Visualization of the Retinal Vasculature Using Wide-Field Montage Optical Coherence Tomography Angiography. Ophthalmic Surg Lasers Imaging Retina. 2015; 46(6):611–6. https://doi.org/10.3928/23258160-20150610-03 PMID: 26172062.
- Tan PE, Balaratnasingam C, Xu J, Mammo Z, Han SX, Mackenzie P, et al. Quantitative Comparison of Retinal Capillary Images Derived By Speckle Variance Optical Coherence Tomography With Histology. Invest Ophthalmol Vis Sci. 2015; 56(6):3989–96. https://doi.org/10.1167/iovs.14-15879 PMID: 26098464.
- Cennamo G, Solari D, Montorio D, Scala MR, Melenzane A, Fossataro F, et al. Early vascular modifications after endoscopic endonasal pituitary surgery: The role of OCT-angiography. PLoS One. 2020; 15 (10):e0241295. Epub 2020/10/29. https://doi.org/10.1371/journal.pone.0241295 PMID: 33119707
- Kniestedt C, Stamper RL. Visual acuity and its measurement. Ophthalmol Clin North Am. 2003; 16 (2):155–70, v. https://doi.org/10.1016/s0896-1549(03)00013-0 PMID: 12809155.
- Cennamo G, Montorio D, Velotti N, Sparnelli F, Reibaldi M. Optical coherence tomography angiography in pre-perimetric open-angle glaucoma. Graefes Arch Clin Exp Ophthalmol. 2017; 255(9):1787–93. Epub 2017/06/19. https://doi.org/10.1007/s00417-017-3709-7 PMID: 28631244.
- Jia Y, Tan O, Tokayer J, Potsaid B, Wang Y, Liu JJ, et al. Split-spectrum amplitude-decorrelation angiography with optical coherence tomography. Opt Express. 2012; 20(4):4710–25. <u>https://doi.org/10.1364/OE.20.004710 PMID: 22418228</u>
- Huang D, Jia Y, Gao SS, Lumbroso B, Rispoli M. Optical Coherence Tomography Angiography Using the Optovue Device. Dev Ophthalmol. 2016; 56:6–12. Epub 2016/03/15. <u>https://doi.org/10.1159/</u> 000442770 PMID: 27022989.
- Rao HL, Pradhan ZS, Weinreb RN, Reddy HB, Riyazuddin M, Dasari S, et al. Regional Comparisons of Optical Coherence Tomography Angiography Vessel Density in Primary Open-Angle Glaucoma. Am J Ophthalmol. 2016; 171:75–83. Epub 2016/08/30. https://doi.org/10.1016/j.ajo.2016.08.030 PMID: 27590118.
- Moein HR, Novais EA, Rebhun CB, Cole ED, Louzada RN, Witkin AJ, et al. OPTICAL COHERENCE TOMOGRAPHY ANGIOGRAPHY TO DETECT MACULAR CAPILLARY ISCHEMIA IN PATIENTS WITH INNER RETINAL CHANGES AFTER RESOLVED DIABETIC MACULAR EDEMA. Retina. 2018; 38(12):2277–84. https://doi.org/10.1097/IAE.000000000001902 PMID: 29068912.
- 20. Thotakura AK, Patibandla MR, Panigrahi MK, Addagada GC. Predictors of visual outcome with transsphenoidal excision of pituitary adenomas having suprasellar extension: A prospective series of 100 cases and brief review of the literature. Asian J Neurosurg. 2017; 12(1):1–5. https://doi.org/10.4103/ 1793-5482.149995 PMID: 28413523
- Butenschoen VM, Schwendinger N, von Werder A, Bette S, Wienke M, Meyer B, et al. Visual acuity and its postoperative outcome after transsphenoidal adenoma resection. Neurosurg Rev. 2020. Epub 2020/ 10/10. https://doi.org/10.1007/s10143-020-01408-x PMID: 33040306.
- Hajiabadi M, Samii M, Fahlbusch R. A preliminary study of the clinical application of optic pathway diffusion tensor tractography in suprasellar tumor surgery: preoperative, intraoperative, and postoperative assessment. J Neurosurg. 2016; 125(3):759–65. Epub 2015/12/18. <u>https://doi.org/10.3171/2015.6.</u> JNS1546 PMID: 26684774.

- Park SH, Kang MS, Kim SY, Lee JE, Shin JH, Choi H, et al. Analysis of factors affecting visual field recovery following surgery for pituitary adenoma. Int Ophthalmol. 2021. Epub 2021/02/24. https://doi. org/10.1007/s10792-021-01757-6 PMID: 33625650.
- Dallorto L, Lavia C, Jeannerot AL, Shor N, Jublanc C, Boch AL, et al. Retinal microvasculature in pituitary adenoma patients: is optical coherence tomography angiography useful? Acta Ophthalmol. 2019. Epub 2019/12/06. https://doi.org/10.1111/aos.14322 PMID: 31808290.
- 25. Solari D, Cennamo G, Amoroso F, Frio F, Donna P, Iodice D'enza A, et al. Predicting the early visual outcomes in sellar-suprasellar lesions compressing the chiasm: the role of SD-OCT series of 20 patients operated via endoscopic endonasal approach. J Neurosurg Sci. 2019. Epub 2019/07/23. https://doi.org/10.23736/S0390-5616.19.04687-3 PMID: 31339115.
- Blanch RJ, Micieli JA, Oyesiku NM, Newman NJ, Biousse V. Optical coherence tomography retinal ganglion cell complex analysis for the detection of early chiasmal compression. Pituitary. 2018; 21(5):515– 23. https://doi.org/10.1007/s11102-018-0906-2 PMID: 30097827.
- Rabiolo A, Gelormini F, Sacconi R, Cicinelli MV, Triolo G, Bettin P, et al. Comparison of methods to quantify macular and peripapillary vessel density in optical coherence tomography angiography. PLoS One. 2018; 13(10):e0205773. Epub 2018/10/18. https://doi.org/10.1371/journal.pone.0205773 PMID: 30335815
- Durbin MK, An L, Shemonski ND, Soares M, Santos T, Lopes M, et al. Quantification of Retinal Microvascular Density in Optical Coherence Tomographic Angiography Images in Diabetic Retinopathy. JAMA Ophthalmol. 2017; 135(4):370–6. https://doi.org/10.1001/jamaophthalmol.2017.0080 PMID: 28301651
- Samara WA, Shahlaee A, Adam MK, Khan MA, Chiang A, Maguire JI, et al. Quantification of Diabetic Macular Ischemia Using Optical Coherence Tomography Angiography and Its Relationship with Visual Acuity. Ophthalmology. 2017; 124(2):235–44. Epub 2016/11/23. <u>https://doi.org/10.1016/j.ophtha.2016</u>. 10.008 PMID: 27887743.
- Samara WA, Shahlaee A, Sridhar J, Khan MA, Ho AC, Hsu J. Quantitative Optical Coherence Tomography Angiography Features and Visual Function in Eyes With Branch Retinal Vein Occlusion. Am J Ophthalmol. 2016; 166:76–83. Epub 2016/03/31. https://doi.org/10.1016/j.ajo.2016.03.033 PMID: 27038893.
- Cicinelli MV, Rabiolo A, Sacconi R, Lamanna F, Querques L, Bandello F, et al. Retinal vascular alterations in reticular pseudodrusen with and without outer retinal atrophy assessed by optical coherence tomography angiography. Br J Ophthalmol. 2018; 102(9):1192–8. Epub 2018/01/23. <u>https://doi.org/10. 1136/bjophthalmol-2017-311317 PMID: 29363531.</u>
- Battaglia Parodi M, Cicinelli MV, Rabiolo A, Pierro L, Bolognesi G, Bandello F. Vascular abnormalities in patients with Stargardt disease assessed with optical coherence tomography angiography. Br J Ophthalmol. 2017; 101(6):780–5. Epub 2016/09/14. https://doi.org/10.1136/bjophthalmol-2016-308869 PMID: 27628426.
- Battaglia Parodi M, Cicinelli MV, Rabiolo A, Pierro L, Gagliardi M, Bolognesi G, et al. Vessel density analysis in patients with retinitis pigmentosa by means of optical coherence tomography angiography. Br J Ophthalmol. 2017; 101(4):428–32. Epub 2016/06/24. https://doi.org/10.1136/bjophthalmol-2016-308925 PMID: 27343210.
- Battaglia Parodi M, Rabiolo A, Cicinelli MV, Iacono P, Romano F, Bandello F. QUANTITATIVE ANALY-SIS OF OPTICAL COHERENCE TOMOGRAPHY ANGIOGRAPHY IN ADULT-ONSET FOVEOMA-CULAR VITELLIFORM DYSTROPHY. Retina. 2018; 38(2):237–44. <u>https://doi.org/10.1097/IAE.</u> 000000000001539 PMID: 28145974.
- Battaglia Parodi M, Romano F, Cicinelli MV, Rabiolo A, Arrigo A, Pierro L, et al. Retinal Vascular Impairment in Best Vitelliform Macular Dystrophy Assessed by Means of Optical Coherence Tomography Angiography. Am J Ophthalmol. 2018; 187:61–70. Epub 2017/12/27. https://doi.org/10.1016/j.ajo. 2017.12.013 PMID: 29288639.
- Lo C, Vuong LN, Micieli JA. Recent advances and future directions on the use of optical coherence tomography in neuro-ophthalmology. Taiwan J Ophthalmol. 2021; 11(1):3–15. Epub 2021/01/20. https://doi.org/10.4103/tjo.tjo\_76\_20 PMID: 33767951
- Lee GI, Park KA, Oh SY, Kong DS. Parafoveal and Peripapillary Perfusion Predict Visual Field Recovery ery in Chiasmal Compression due to Pituitary Tumors. J Clin Med. 2020; 9(3). Epub 2020/03/04. <u>https:// doi.org/10.3390/jcm9030697</u> PMID: 32143464
- Ohkubo S, Higashide T, Takeda H, Murotani E, Hayashi Y, Sugiyama K. Relationship between macular ganglion cell complex parameters and visual field parameters after tumor resection in chiasmal compression. Jpn J Ophthalmol. 2012; 56(1):68–75. https://doi.org/10.1007/s10384-011-0093-4 PMID: 21975828.
- Iqbal M, Irfan S, Goyal JL, Singh D, Singh H, Dutta G. An Analysis of Retinal Nerve Fiber Layer Thickness before and after Pituitary Adenoma Surgery and its Correlation with Visual Acuity. Neurol India. 2020. Epub 2020/03/19. https://doi.org/10.4103/0028-3886.280634 PMID: 32189695.