

Case Report

Spontaneous Conversion of Atrial Fibrillation to Normal Sinus Rhythm Following Recurrent Cerebral Infarctions

Kyungmi Oh, M.D., Ph.D., Jeong-Yoon Choi, M.D., Byung-Jo Kim, M.D., Ph.D.

Department of Neurology, Korea University Medical Center, Korea University College of Medicine, Seoul, Korea

Post-stroke atrial fibrillation has been frequently reported especially in the patients with right insular infarct as an evidence of cerebrogenic mechanism affecting on cardiac rhythm. However, conversion to normal sinus rhythm after stroke in patients who had atrial fibrillation has not been reported. A 88-year-old men who had untreated atrial fibrillation was admitted to hospital due to left middle cerebral artery territory infarction. During admission, second ischemic attack occurred in right middle cerebral artery territory. At that time, his atrial fibrillation converted spontaneously to normal sinus rhythm. Restored sinus rhythm sustained until he died due to sepsis. This case is evidence supporting a theory that brain is associated with control of cardiac rhythm. If no risk factor is revealed by intensive investigation in patients with acute cerebral infarctions that cardioembolism is strongly suspected as a cause, physicians should concern transformation of atrial fibrillation to normal sinus rhythm after stroke.

Key Words : Atrial fibrillation · Cerebral infarction · Autonomic nervous system.

INTRODUCTION

It has been frequently described that acute stroke is associated with increased incidence of arrhythmias^{1,9,10,19}. One of the most common arrhythmia following stroke is atrial fibrillation²³. Although the pathogenesis of these arrhythmias is still obscure, they are obviously associated with impairment of cardiac autonomic balance between the sympathetic^{8,9,11,15} and the parasympathetic^{9,10,15} nervous system¹³.

Arrhythmia immediately after stroke has been reported in patients with both hemispheric^{9,10} and brainstem cerebral infarcts⁸. Most post-stroke arrhythmias appear in patients with right-sided hemispheric infarcts^{12,15,22}, especially in patients with right insular infarcts^{2,3,14,17,22}. However, conversion of arrhythmia to normal sinus rhythm following acute cerebral infarct has not been reported. We present here a patient who had spontaneous conversion of atrial fibrillation to normal sinus rhythm after recurrent cerebral infarcts.

CASE REPORT

A 88-year-old men was brought to emergency room with

right hemiparesis and aphasia. Six years ago, he was admitted to hospital due to transient ischemic attack and diagnosed of atrial fibrillation, hypertension, hyperlipidemia, gout and chronic renal insufficiency. At that time, brain MRI showed old basal ganglia lacunar infarct without any abnormality in intracranial and extracranial vascular structures. Thereafter, he had regularly visited outpatient clinic of internal medicine with medication including antiplatelet agent. He had not been administered any medication for permanent atrial fibrillation which was continued at regular check-up.

On admission, he was mild drowsy and not communicated. Neurological examinations showed right hemiparesis of grade IV (Medical Research Council grade) and aphasia. Gaze deviation or visual field defect was not detected. Diffusion-weighted MRI showed multiple small cortical infarcts in left middle cerebral artery territory without involvement of insular cortex (Fig. 1A). Electrocardiogram (12 leads) revealed atrial fibrillation with rapid ventricular rhythm (Fig. 2). Echocardiogram revealed moderate aortic valve regurgitation and left atrial enlargement with diameter of 44.7 mm (Aorta, 28.1 mm) on M-mode study. However, ejection fraction was normal and thrombus was not observed in the atrium or ventricle. We started treatment with

• Received : November 30, 2012 • Revised : April 3, 2013 • Accepted : June 19, 2013

• Address for reprints : Byung-Jo Kim, M.D., Ph.D.

Department of Neurology, Korea University Medical Center, 73 Incheon-ro, Seongbuk-gu, Seoul 136-705, Korea
Tel : +82-2-920-6619, Fax : +82-2-925-2472, E-mail : nukbj@korea.ac.kr

• This is an Open Access article distributed under the terms of the Creative Commons Attribution Non-Commercial License (<http://creativecommons.org/licenses/by-nc/3.0>) which permits unrestricted non-commercial use, distribution, and reproduction in any medium, provided the original work is properly cited.

heparin and digoxin for atrial fibrillation with rapid ventricular rhythm, but did not use antiarrhythmic agent. After few days, digoxin was stopped due to decrement of heart rate less than 40/min. Seven days after admission, anticoagulation was stopped because of gross hematuria. Eighteen days after admission, intubation was performed due to purulent sputum and severe stridor induced by epiglottitis. His right-sided weakness progressed to hemiplegia of grade III, but other neurologic symptoms did not deteriorate.

Approximate 1 month after admission, his consciousness was suddenly decreased to stuporous state. On neurologic examination, eyeball was deviated to right side, and left side hemiparesis of grade I was newly developed. Emergent diffusion-weighted MRI revealed that right-sided diffuse subcortical infarcts of middle cerebral artery territory (Fig. 1B). However, insular cortex was not directly involved. Immediately after second ischemic attack, his atrial fibrillation converted spontaneously to normal sinus rhythm which detected by intensive care unit monitoring and ECG follow-up (Fig. 3). Cardiac enzymes were normal and follow-up echocardiogram was not different to previous exam. Normal sinus rhythm was sustained until he died due to sepsis on 11 days after second attack.

DISCUSSION

Although there have been many reports about acute onset arrhythmias following stroke, spontaneous conversion of arrhythmia to normal sinus rhythm after stroke has not been described. Post-stroke arrhythmia has been reported to develop a few hours to 3 days after stroke and then spontaneously reversed to normal sinus rhythm after a few days to possibly even a few months^{16,19,23}. Cerebrogenic mechanism of post-stroke arrhythmias was suggested by the temporal relation between stroke and arrhythmia. In our case, conversion of atrial fibrillation to normal sinus rhythm immediately following second stroke attacks may also support the theory of “cerebral arrhythmogenesis”. However, it is obscure whether this conversion to normal sinus rhythm was prolonged effect because our patient died during acute period of second stroke attack.

Several experimental or clinical evidences that acute stroke deranges cardiovascular autonomic regulatory system and results in electrocardiographic changes or arrhythmias have been reported^{11,19}. This finding was shown in patients with subarachnoid hemorrhage, subdural hematoma, brainstem hemorrhages and

infarcts, and both hemispheric hemorrhages and infarcts irrespective of cortical or subcortical areas^{1,7,22}. Many investigations for cortical lateralization indicated that the right-side hemispheric stroke was more arrhythmogenic than left-side lesion^{4,11,14,23,24}. In particular, right-side insular cortex was suggested as cardiovascular regulation center in brain through few case reports with cerebral infarctions^{2,3,14,17,20}. However, post-stroke arrhythmias were found more commonly in patients with subarachnoid hemorrhage or intracranial hematoma without notion of any specific localization or vascular territory^{5,8,23}. Our case showed bilateral hemispheric infarctions within the middle cerebral artery territories. After right hemispheric infarction, his atrial fibrillation was converted spontaneously to normal sinus rhythm. This finding supports the hypothesis that cardiovascular regulation center in

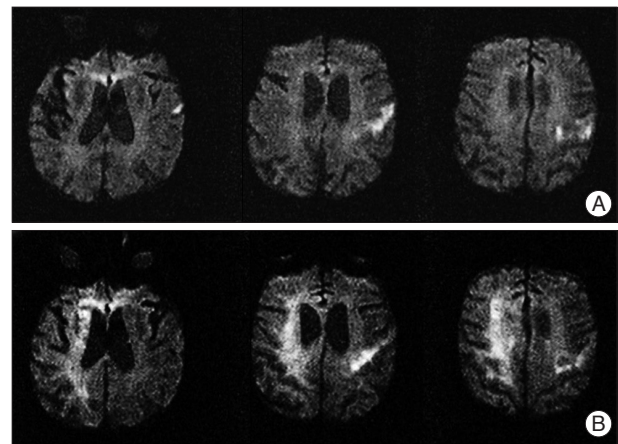

Fig. 1. Diffusion-weighted images ($b=1000$). A : The images performed at the first attack show acute cerebral cortical infarction on left fronto-temporal areas. B : Follow-up study at the second attack reveals diffuse subcortical infarct in right middle cerebral artery territory and left-sided lesion developed at the first attack.

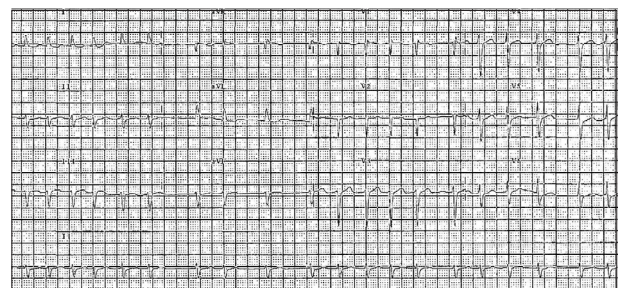

Fig. 2. Electrocardiogram (12 leads) which was performed on admission reveals atrial fibrillation with rapid ventricular rhythm.

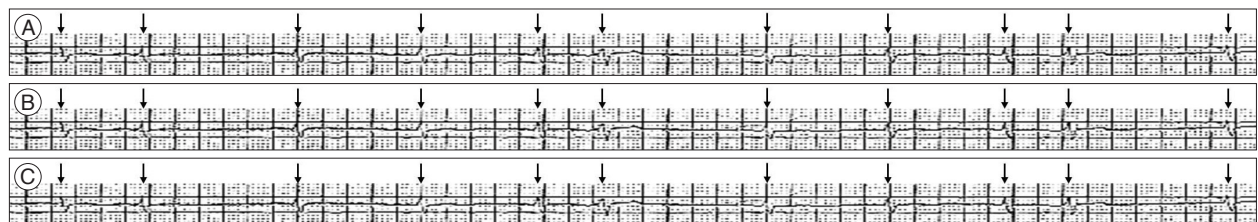

Fig. 3. Electrocardiograms (lead II) which were performed at intensive care unit before (A) and immediately after (B) the second cerebral infarct developed. The sinus rhythm is sustained until 6 days after the normalization (C). Arrows mark on R of QRS rhythms.

the brain is more lateralized to right hemisphere. A possible mechanism of cardioversion in our patient can be suggested by previous reports. Increased QT interval, which means the prolongation of action potential, is the main mechanism for arrhythmia conversion of class IA anti-arrhythmic agent such as quinidine, procainamide. The prolongation of QT interval following right hemispheric infarction has reported by previous studies^{6,20}. Although exact mechanism of conversion to normal sinus rhythm is not clearly understood, the possible prolongation of QT interval after the second stroke in right hemisphere may contribute to the spontaneous cardioversion in our case.

Many cerebral infarcts are classified as an undetermined mechanism according to TOAST classification, even the cases are thought clinically to be caused by cardioembolism. Arrhythmia such as atrial fibrillation is a major underlying condition for cardioembolism^{7,21}.

CONCLUSION

Our case may suggests possibility that physicians could miss the risk factor due to immediate conversion of arrhythmia to normal sinus rhythm after cerebral infarcts on admission. If no risk factor was revealed by intensive investigation, physicians should concern arrhythmia as a possible etiology of stroke even if the patient has normal sinus rhythm.

References

1. Cardiac and cardiovascular findings in patients with nervous system disease in Caplan LR, Hurst JW, Chimowitz MI (eds) : *Clinical Neurocardiology*. New York : Marcel Dekker, Inc., 1999, pp298-312
2. Cheung RT, Hachinski V : The insula and cerebrogenic sudden death. *Arch Neurol* 57 : 1685-1688, 2000
3. Colivicchi F, Bassi A, Santini M, Caltagirone C : Cardiac autonomic derangement and arrhythmias in right-sided stroke with insular involvement. *Stroke* 35 : 2094-2098, 2004
4. Colivicchi F, Bassi A, Santini M, Caltagirone C : Prognostic implications of right-sided insular damage, cardiac autonomic derangement, and arrhythmias after acute ischemic stroke. *Stroke* 36 : 1710-1715, 2005
5. Di Pasquale G, Pinelli G, Andreoli A, Manini G, Grazi P, Tognetti F : Holter detection of cardiac arrhythmias in intracranial subarachnoid hemorrhage. *Am J Cardiol* 59 : 596-600, 1987
6. Hachinski VC, Oppenheimer SM, Wilson JX, Guiraudon C, Cechetto DF : Asymmetry of sympathetic consequences of experimental stroke. *Arch Neurol* 49 : 697-702, 1992
7. Kim D, Chung JW, Kim CK, Ryu WS, Park ES, Lee SH, et al. : Impact of CHADS(2) Score on Neurological Severity and Long-Term Outcome in Atrial Fibrillation-Related Ischemic Stroke. *J Clin Neurol* 8 : 251-258, 2012
8. Korpelainen JT, Huikuri HV, Sotaniemi KA, Myllylä VV : Abnormal heart rate variability reflecting autonomic dysfunction in brainstem infarction. *Acta Neurol Scand* 94 : 337-342, 1996
9. Korpelainen JT, Sotaniemi KA, Huikuri HV, Myllylä VV : Abnormal heart rate variability as a manifestation of autonomic dysfunction in hemispheric brain infarction. *Stroke* 27 : 2059-2063, 1996
10. Korpelainen JT, Sotaniemi KA, Mäkikallio A, Huikuri HV, Myllylä VV : Dynamic behavior of heart rate in ischemic stroke. *Stroke* 30 : 1008-1013, 1999
11. Korpelainen JT, Sotaniemi KA, Suominen K, Tolonen U, Myllylä VV : Cardiovascular autonomic reflexes in brain infarction. *Stroke* 25 : 787-792, 1994
12. Lane RD, Wallace JD, Petrosky PP, Schwartz GE, Gradman AH : Supraventricular tachycardia in patients with right hemisphere strokes. *Stroke* 23 : 362-366, 1992
13. Low PA, Tomalia VA, Park KJ : Autonomic function tests : some clinical applications. *J Clin Neurol* 9 : 1-8, 2013
14. Meyer S, Strittmatter M, Fischer C, Georg T, Schmitz B : Lateralization in autonomic dysfunction in ischemic stroke involving the insular cortex. *Neuroreport* 15 : 357-361, 2004
15. Naver HK, Blomstrand C, Wallin BG : Reduced heart rate variability after right-sided stroke. *Stroke* 27 : 247-251, 1996
16. Oppenheimer SM, Cechetto DF, Hachinski VC : Cerebrogenic cardiac arrhythmias. Cerebral electrocardiographic influences and their role in sudden death. *Arch Neurol* 47 : 513-519, 1990
17. Oppenheimer SM, Gelb A, Girvin JP, Hachinski VC : Cardiovascular effects of human insular cortex stimulation. *Neurology* 42 : 1727-1732, 1992
18. Oppenheimer SM, Hachinski VC : The cardiac consequences of stroke. *Neurol Clin* 10 : 167-176, 1992
19. Oppenheimer SM, Lima J : Neurology and the heart. *J Neurol Neurosurg Psychiatry* 64 : 289-297, 1998
20. Sander D, Klingelhöfer J : Changes of circadian blood pressure patterns and cardiovascular parameters indicate lateralization of sympathetic activation following hemispheric brain infarction. *J Neurol* 242 : 313-318, 1995
21. Takashima S, Nakagawa K, Hirai T, Dougu N, Taguchi Y, Sasahara E, et al. : Transesophageal echocardiographic findings are independent and relevant predictors of ischemic stroke in patients with nonvalvular atrial fibrillation. *J Clin Neurol* 8 : 170-176, 2012
22. Tokgözoğlu SL, Batur MK, Top uoğlu MA, Saribas O, Kes S, Oto A : Effects of stroke localization on cardiac autonomic balance and sudden death. *Stroke* 30 : 1307-1311, 1999
23. Vingerhoets F, Bogousslavsky J, Regli F, Van Melle G : Atrial fibrillation after acute stroke. *Stroke* 24 : 26-30, 1993
24. Yoon BW, Morillo CA, Cechetto DF, Hachinski V : Cerebral hemispheric lateralization in cardiac autonomic control. *Arch Neurol* 54 : 741-744, 1997
25. Zamrini EY, Meador KJ, Loring DW, Nichols FT, Lee GP, Figueroa RE, et al. : Unilateral cerebral inactivation produces differential left/right heart rate responses. *Neurology* 40 : 1408-1411, 1990