# **Case Report**

Korean J Transplant 2020;34:279-285 https://doi.org/10.4285/kjt.20.0017

Received May 19, 2020 Revised June 30, 2020 Accepted August 10, 2020

Corresponding author: Young II Choi Department of Surgery, Kosin University College of Medicine, 262 Gamcheon-ro, Seo-gu, Busan 49267, Korea Tel: +82-51-990-6462 Fax: +82-51-246-6093 E-mail: tsojc@naver.com

© The Korean Society for Transplantation This is an Open Access article distributed under the terms of the Creative Commons Attribution Non-Commercial License (http://creativecommons.org/licenses/ by-nc/4.0/) which permits unrestricted non-commercial use, distribution, and reproduction in any medium, provided the original work is properly cited.

# Liver transplantation for azithromycin-induced severe liver injury

pISSN 2671-8790 eISSN 2671-8804

Hyun Joon Park<sup>1</sup>, Kwang II Seo<sup>1</sup>, Young II Choi<sup>2</sup>

<sup>1</sup>Department of Internal Medicine, Kosin University Gospel Hospital, Kosin University College of Medicine, Busan, Korea

<sup>2</sup>Department of Surgery, Kosin University Gospel Hospital, Kosin University College of Medicine, Busan, Korea

Drug-induced liver injury is the most common cause of acute liver failure in Western countries by prescription drugs and herbal medications. Liver injury due to azithromycin has rarely been reported. This is a brief report of a patient administered azithromycin and who developed acute liver failure leading to liver transplantation. We report the case of a 68-year-old woman who developed jaundice 1 week after she started taking a azithromycin. On the 3rd day of hospitalization, her hepatic function rapidly deteriorated and level of consciousness decreased to drowsiness. The model for end-stage liver disease score was confirmed to be 33, and liver transplantation was considered. On the 8th day of hospitalization, she underwent emergency living donor liver transplantation, receiving a right lobe liver graft from a 35-year-old male donor, the patient's son. Currently, she is alive with good liver function after 25 months of transplant. This case suggests that azithromycin may cause rare hepatitis with liver failure. Therefore, at the beginning of the azithromycin treatment, patients should visit the hospital immediately if symptoms such as jaundice and abdominal pain are experienced.

Keywords: Drug induced liver injury; Liver failure; Liver transplantation

### INTRODUCTION

Drug-induced liver injury (DILI) is an important liver disease with a worldwide incidence of 14 to 19 cases per 100,000 persons [1,2]. Approximately 3%–5% of hospital admissions for jaundice and 10% of acute hepatitis cases are associated with DILI [3]. DILI is the most common cause of acute liver failure (ALF) in Western society [4,5]. Azithromycin, a semisynthetic macrolides derived from erythromycin, was approved in 1994 [6]. It is extensively prescribed for treating otitis media, upper respiratory tract infections, bronchitis, and community-acquired pneumonia [7]. Azithromycin is frequently selected to first line antibiotics in patients with respiratory infection in Korea. The prescription rate of macrolide including azithromycin was higher (46.8%–49.0%) than that of penicillin (2.1%–2.5%) or third-generation cephalosporin (18.2%–19.5%) during 2011–2015 [8]. Common adverse effects of azithromycin include nausea, vomiting, abdominal pain and diarrhea [9].

Azithromycin-induced liver failure needed to liver transplantation has rarely been reported. In the United States, a 60-year-old woman with underlying nonalcoholic steatohepatitis was treated for a respiratory tract infection with azithromycin for 3 days and developed fatigue, anorexia and nausea 4 days later, followed by jaundice and deterioration of mental status. She underwent liver transplantation 1 month after the initial presentation, and recovered from progressive liver failure [10]. Herein, we

#### HIGHLIGHTS

 This case report is the first published report to proceed to liver transplantation after taking azithromycin in patients who have had no previous liver disease.

report a first case of liver transplantation for azithromycin-induced liver failure in a patient without previous liver disease in Korea.

#### **CASE REPORT**

This study was approved by the Institutional Review Board of Kosin University Gospel Hospital (IRB No. 2020-05-014). Informed consent was waived by the Review Board due the retrospective case report. This study was conducted in compliance with the principles of the Declaration of Helsinki.

A 68-year-old woman with jaundice was admitted to our hospital. Jaundice had developed 3 days before the visit. She manifested general weakness, fatigue, and decreased appetite. Although icteric sclera was observed, no other abnormal findings were noted on physical examination. On hospitalization, all her vital signs were normal range. Computed tomography (CT) and bronchoscopy revealed acute bronchitis, and she was administered tranexamic acid (250 mg), N-acetylcysteine (200 mg), dihydrocodeine, and azithromycin (250 mg) for a week. She had no history of allergic diseases and denied alcohol consumption and smoking.

Initial laboratory test results were as follows: white blood cell count, 9,100/mm<sup>3</sup>; hemoglobin level, 13.7 g/dL; platelet count, 149,000/mm<sup>3</sup>; aspartate aminotransferase level, 1,631 IU/L; alanine aminotransferase (ALT) level, 1,711 IU/L; total bilirubin level, 24.20 mg/dL; direct bilirubin level, 14.99 mg/dL; alkaline phosphatase (ALP) level, 226 IU/L; gamma-glutamyl transferase level, 232 U/L; total protein concentration, 5.3 g/dL; albumin level, 3.1 g/dL; blood urea nitrogen level, 6.4 mg/dL; creatinine level, 0.5 mg/dL; sodium concentration, 142 mmol/L; potassium concentration, 3.7 mmol/L; amylase level, 29 IU/L; lipase level, 53 IU/L; and ammonia concentration, 163 µMol/L. Prothrombin time was extended to 37.5 seconds and partial thromboplastin time was extended to 55.9 seconds. The high sensitivity C-reactive protein level was 0.932 mg/dL. Fig. 1 summarizes the time course of blood tests for liver function. Hepatitis A virus immunoglobulin M (IgM) antibody, hepatitis B surface antigen, anti-HCV, Epstein-Barr virus (EBV) viral capsid antigen-IgM, EBV early antigen-diffuse restrict IgM, cytomegalovirus (CMV) IgM, and CMV real-time polymerase chain reaction tests were all negative. Herpes simplex virus (HSV)-IgM (enzyme immunoassay [ELISA]) was positive at 1.4 and HSV-immunoglobulin G (IgG; ELISA) was also positive at 23.5. Toxoplasma IgM and human immunodeficiency virus serum tests were found to be negative. In addition, antinuclear antibody, anti-mitochondrial antibody, anti-smooth muscle antibody and liver kidney microsomal antibody tests were all negative. The IgG serum level was normal at 774.6 mg/dL.

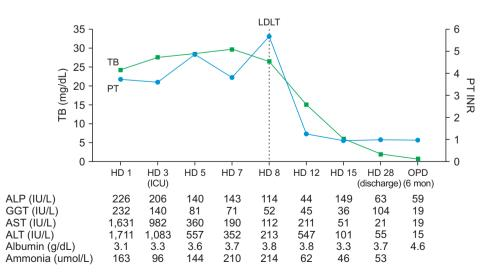

The CT image obtained of the liver in the week before

Fig. 1. Trends in liver function test results of the case patient during hospitalization period and follow-up visit. TB, total bilirubin; PT, prothrombin time; LDLT, living donor liver transplantation; INR, international normalized ratio; HD, hospital day; ICU, intensive care unit; OPD, outpatient department; ALP, alkaline phosphatase; GGT, gamma-glutamyl transferase; AST, aspartate aminotransferase; ALT, alanine aminotransferase.

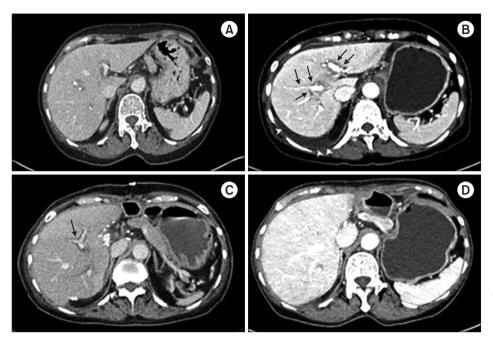

**Fig. 2.** Axial computed tomography scan images of the case patient. (A) Before initiating azithromycin therapy. (B) On the admission day, periportal edema (black arrows) is observed. (C) After 6 days of liver transplantation, mild periportal edema (black arrow) is observed. (D) After 1 year of discharge.

initiating azithromycin treatment showed normal findings (Fig. 2A). However, on the day of admission, periportal edema, gallbladder wall edema, and small amount of ascites were observed in the abdominal CT scan (Fig. 2B).

She was clinically suspected of having azithromycin-induced liver injury and all medications were discontinued. The Roussel Uclaf Causality Assessment Method (RUCAM) scores for tranexamic acid. N-acetvlcvsteine, and dihvdrocodeine were all 4 (possible), and the RUCAM score for azithromycin was 7 (probable) (Table 1) [11]. The R value for phenotype assessment was more than 5 and was considered to be a hepatocellular type [10]. The diagnosis of azithromycin-induced liver injury and ALF was made. The patient received medical treatment. However, laboratory test values had worsened (Fig. 1). On the 3rd day of hospitalization, flapping tremor was observed, and the level of consciousness decreased to drowsiness. Hepatic encephalopathy persisted and the consciousness deteriorated to semi-coma. On the 8th day, she underwent emergency living donor liver transplantation, receiving a 950 g right lobe liver graft from a 35-year-old male donor, the patient's son. Gradual recovery of consciousness and liver function was observed after the transplant. The patient was discharged from the hospital after 20 days of transplant. Currently, she is alive, asymptomatic, and with adequate liver graft function after 25 months of transplant (Fig. 2C and D). Histological examination of the explanted liver revealed fulminant hepatitis, zone 3 necrosis, and extensive hepatocyte

death (Fig. 3).

#### DISCUSSION

DILI is typically classified as direct or idiosyncratic. Direct hepatotoxicity is common, predictable, and dosedependent. However, idiosyncratic hepatotoxicity can rarely occur due to agents with little or no intrinsic toxicity. It develops independently of drug route or duration of administration or drug dose [12]. Azithromycin, a culprit drug in this study, induced hepatotoxicity that is typically classified to idiosyncratic mechanism [10].

Based on the R value, idiosyncratic hepatotoxicity is classified into three phenotypes: hepatocellular (R  $\geq$ 5), cholestatic (R  $\leq$ 2), and mixed (2 $\leq$  R  $\leq$ 5) [13]. The R value is the ratio of ALT to ALP relative to their respective normal upper limits—[serum (AST/ALT the upper limit of normal [ULN])÷(ALP/ALP ULN)] [10]. Hepatocellular phenotype is the most common and is characterized by a marked increase in ALT and a slight increase in ALP [12,14]. According to Hy's law by Hyman J. Zimmerman, the mortality rate of cholestatic phenotype with jaundice is low; however, the mortality rate of hepatocellular phenotype with jaundice is high, usually 10% or higher [15]. We reported a case of woman without previous liver disease who developed azithromycin-induced ALF. This case represents a

# KJT

### Table 1. RUCAM for the hepatocellular injury of DILI

Item for hepatocellular injury	Score	Result	Result	Result	Result
		(azithromycin)	(tranexamic acid)	(N-acetyl-cysteine)	(dihydro-codeine)
1. Time to onset from the beginning of the drug	-				
• 5–90 Days (rechallenge, 1–15 days)	+2	6	~	6	~
• <5 or >90 Days (rechallenge, >15 days)	+1	0	0	0	0
Alternative: time to onset from cessation					
of the drug	. 1				
• ≤15 days (except for slowly metabolized	+1				
chemicals: >15 days) 2. Course of ALT after cessation of the drug					
Percentage difference between ALT peak and N					
• Decrease ≥50% within 8 days	+3	0	0	0	0
• Decrease ≥50% within 30 days	+3	0	0	0	0
No information or continued drug use	0				
• Decrease ≥50% after the 30th day	0				
Decrease <50% after the 30th day or recurrent	-2				
increase	L				
3. Risk factor					
<ul> <li>Alcohol use (current drinks/day: &gt;2 for women,</li> </ul>	+1				
>3 for men)					
• Alcohol use (current drinks/day: ≤2 for women,	0	0	0	0	0
≤3 for men)					
• Age ≥55 years	+1	0	0	0	0
• Age <55 years	0				
4. Concomitant drug(s)					
None or no information	0				
<ul> <li>Concomitant drug with incompatible</li> </ul>	0				
time to onset					
Concomitant drug with compatible or	-1	0			
suggestive time to onset			0	0	0
Concomitant drug known as hepatotoxin and	-2		0	0	0
with compatible or suggestive time to					
onset delete marking right side above • Concomitant drug with evidence for its role in	2				
this case (positive rechallenge or validated test)	-3				
5. Search for alternative causes	Tick if negative	Tick if not done			
Group I (7 causes)	non in negative				
• HAV: anti-HAV-IgM	0				
Hepatobiliary sonography/color Doppler	0				
• HCV: anti-HCV, HCV-RNA	0				
• HEV: anti-HEV-IgM, anti-HEV-IgG, HEV-RNA	0				
Hepatobiliary sonography/color Doppler	0				
sonography of liver vessels/endosonography/					
CT/MRC					
• Alcoholism (AST/ALT ≥2)	0				
<ul> <li>Acute recent hypotension history</li> </ul>	0				
(particularly if underlying heart disease)					

#### Table 1. Continued

Items for Hepatocellular Injury	Score	Result	Result	Result	Result
		(Azithromycin)	(Tranexamic acid)	(N-acetyl-cysteine)	(dihydro-codeine)
Group II (5 causes)					
<ul> <li>Complications of underlying disease(s) such as sepsis,</li> </ul>	0				
metastatic malignancy, autoimmune hepatitis,					
chronic hepatitis B or C, primary biliary cholangitis					
or sclerosing cholangitis, genetic liver diseases					
<ul> <li>Infection suggested by PCR and titer change for</li> </ul>					
<ul> <li>CMV (anti-CMV-IgM, anti-CMV-IgG)</li> </ul>	0				
• EBV (anti-EBV-IgM, anti-EBV-IgG)	0				
<ul> <li>HSV (anti-HSV-IgM, anti-HSV-IgG)</li> </ul>		0			
<ul> <li>VZV (anti-VZV-IgM, anti-VZV-IgG)</li> </ul>		0			
Evaluation of groups I and II					
<ul> <li>All causes-groups I and II—reasonably ruled out</li> </ul>	+2				
<ul> <li>7 causes of group I ruled out</li> </ul>	+1	0	0	0	0
<ul> <li>6 or 5 causes of group I ruled out</li> </ul>	0				
<ul> <li>Less than 5 causes of group I ruled out</li> </ul>	-2				
<ul> <li>Alternative cause highly probable</li> </ul>	-3				
6. Previous hepatotoxicity of the drug					
<ul> <li>Reaction labelled in the product characteristics</li> </ul>	+2	0			
<ul> <li>Reaction published but unlabelled</li> </ul>	+1				
Reaction unknown	0		0	0	
7. Response to unintentional re-exposure					
<ul> <li>Doubling of ALT with the drug alone, provided</li> </ul>	+3				
ALT below 5N before re-exposure					
<ul> <li>Doubling of ALT with the drug(s) already given</li> </ul>	+1				
at the time of first reaction					
<ul> <li>Increase of ALT but less than N in the same</li> </ul>	-2				
conditions as for the first administration					
Other situations	0	0	0	0	0
Total score for the case		7	4	4	

RUCAM, Roussel Uclaf Causality Assessment Method; DILI, drug-induced liver injury; ALT, alanine aminotransferase; N, upper limit of the normal range; HAV, hepatitis A virus; IgM, immunoglobulin M; HCV, hepatitis C virus; HEV, hepatitis E virus; CT, computer tomography; MRC, magnetic resonance cholangiography; AST, aspartate aminotransferase; PCR, polymerase chain reaction; CMV, cytomegalovirus; EBV, Epstein-Barr virus; HSV, herpes simplex virus; VZV, varicella zoster virus.

fatal clinical course with icteric hepatocellular injury.

Azithromycin-induced idiosyncratic hepatotoxicity is predominantly present as cholestatic or mixed phenotype. It has been reported that most of the patients exhibit benign clinical features, rarely patients exhibit fatal or chronic liver injury; however, the exact mechanism of injury is unknown [10]. Herein, we reviewed 22 cases of azithromycin-induced liver injury that were previously reported and classified according to the three phenotypes as follows: hepatocellular, 10 patients (45.5%); cholestatic, 8 patients (36.3%); and mixed, 4 patients (18.2%) (Table 1). The median (range of quartiles) age of all the patients was 46 years (19.8–66), and the proportion of women was 77.3%. In our case, the patient was a 68-year-old woman, older than the median age of all the aforementioned patients as well as the hepatocellular group (53.5 years [36.8–60]). Jaundice developed 4 days after azithromycin prescription, faster than the median (range of quartiles) days of all the cases (17.5 days [8.5–30.8]) as well as the hepatocellular group (20.5 days [15.3–32.5]). The median (range

# KJT

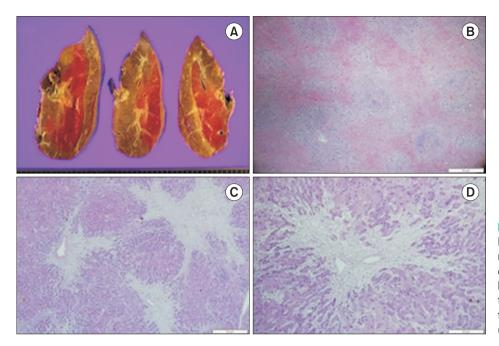

**Fig. 3.** Pathological finding of the explanted liver. (A) Gross examination. The liver is unremarkably without mass or necrosis. (B) Microscopic examination. Submassive loss of hepatocyte, hemorrhage, and ductular reaction (H&E, ×40). (C, D) Microscopic examination. Necrotic areas surrounding central vein (zone 3 necrosis; H&E, ×40 [C] and ×100 [D]).

of quartiles) peak serum levels of ALT and ALP in the hepatocellular group were 1,271.5 IU/L (923.5-3,201.3) and 224.5 IU/L (159.5-444), respectively. In our case, peak ALT and ALP levels were 1,711 IU/L and 226 IU/L, respectively, close to those in the hepatocellular group. The median (interquartile range) peak total bilirubin level in the hepatocellular group was 17 mg/dL (10.8-21.5), whereas in our case it was 29.67 mg/dL. As described earlier, it is thought to be highly related to the fatal clinical course of liver transplantation. Pathologic findings were described in 11 of the 22 patients. Of the 11 patients, four cases showed hepatitis with no visible cholestasis, two cases showed acute cholestasis. Three other cases reported cholestatic hepatitis. Of the remaining two cases, one showed zone 3 necrosis and one showed complex findings. A total of 13 (59.1%) of 19 patients available for follow-up fully recovered, and the recovery period was 4-60 days after drug discontinuation. Four patients (18.2%) showed chronic progression. One patient (4.5%) recovered after liver transplantation, one patient (4.5%) died. To summarize, the latency in our case was much shorter than that of previous cases, and our case patient did not have underlying liver disease compared to patients with previous cases.

In conclusion, we report a case of azithromycin-induced liver failure treated liver transplantation in the patient without underlying liver diseases in Korea. Because azithromycin-induced liver injury is unpredictable, it is important to suspect DILI when a patient manifests acute jaundice and abdominal pain after administering azithromycin.

### ACKNOWLEDGMENTS

#### **Conflict of Interest**

No potential conflict of interest relevant to this article was reported.

#### Funding/Support

This study was supported by research grant from the Korean Society for Transplantation (2020-00-03002-003).

#### ORCID

 Hyun Joon Park
 https://orcid.org/0000-0001-5443-4873

 Kwang II Seo
 https://orcid.org/0000-0001-8854-5205

 Young II Choi
 https://orcid.org/0000-0002-9630-6287

#### **Author Contributions**

Conceptualization: YIC. Data curation: YIC, KIS. Formal analysis & Funding acquisition: YIC. Investigation: HJP, KIS. Methodology: KIS. Project administration & Resources: YIC. Software: HJP, KIS. Supervision: YIC, KIS. Validation & Visualization: YIC. Writing-original draft: HJP. Writingreview & editing: YIC.

## REFERENCES

- Sgro C, Clinard F, Ouazir K, Chanay H, Allard C, Guilleminet C, et al. Incidence of drug-induced hepatic injuries: a French population-based study. Hepatology 2002;36:451-5.
- Björnsson ES, Bergmann OM, Björnsson HK, Kvaran RB, Olafsson S. Incidence, presentation, and outcomes in patients with drug-induced liver injury in the general population of Iceland. Gastroenterology 2013;144:1419-25.
- 3. Vuppalanchi R, Liangpunsakul S, Chalasani N. Etiology of new-onset jaundice: how often is it caused by idiosyncratic drug-induced liver injury in the United States? Am J Gastroenterol 2007;102:558-62.
- 4. Reuben A, Koch DG, Lee WM; Acute Liver Failure Study Group. Drug-induced acute liver failure: results of a U.S. multicenter, prospective study. Hepatology 2010;52:2065-76.
- 5. Wei G, Bergquist A, Broomé U, Lindgren S, Wallerstedt S, Almer S, et al. Acute liver failure in Sweden: etiology and outcome. J Intern Med 2007;262:393-401.
- Zuckerman JM, Qamar F, Bono BR. Macrolides, ketolides, and glycylcyclines: azithromycin, clarithromycin, telithromycin, tigecycline. Infect Dis Clin North Am 2009;23:997-1026.

- Hicks LA, Taylor TH Jr, Hunkler RJ. U.S. outpatient antibiotic prescribing, 2010. N Engl J Med 2013;368:1461-2.
- 8. Lee EJ, Park J, Lee GW, Kim DS. The use of broad-spectrum antibiotics and antibiotics to treat antimicrobial-resistant bacteria. Yakhakhoe Chi 2019;63:43-53.
- 9. Principi N, Esposito S. Comparative tolerability of erythromycin and newer macrolide antibacterials in paediatric patients. Drug Saf 1999;20:25-41.
- Martinez MA, Vuppalanchi R, Fontana RJ, Stolz A, Kleiner DE, Hayashi PH, et al. Clinical and histologic features of azithromycin-induced liver injury. Clin Gastroenterol Hepatol 2015;13:369-76.
- 11. Danan G, Teschke R. RUCAM in drug and herb induced liver injury: the update. Int J Mol Sci 2015;17:14.
- 12. Hoofnagle JH, Björnsson ES. Drug-induced liver injury: types and phenotypes. N Engl J Med 2019;381:264-73.
- 13. Leise MD, Poterucha JJ, Talwalkar JA. Drug-induced liver injury. Mayo Clin Proc 2014;89:95-106.
- 14. Kullak-Ublick GA, Andrade RJ, Merz M, End P, Benesic A, Gerbes AL, et al. Drug-induced liver injury: recent advances in diagnosis and risk assessment. Gut 2017;66:1154-64.
- 15. Temple R. Hy's law: predicting serious hepatotoxicity. Pharmacoepidemiol Drug Saf 2006;15:241-3.