Efficacy and side effects of immune checkpoint inhibitors in the treatment of colorectal cancer

Salomon M. Manz, Marco Losa, Ralph Fritsch and Michael Scharl ២

Abstract: Colorectal cancers (CRCs) remain one of the most common and challenging neoplasia in the Western world. The response rate of immunotherapeutic treatment approaches in a subset of advanced CRCs is remarkable and has sustainably changed treatment regimens. Unfortunately, currently available immunotherapeutics only displayed significant antitumoral activity - in terms of progression free survival (PFS) and objective response rate (ORR) - in microsatellite instability-high (MSI-H)/DNA mismatch repair deficient (dMMR) CRCs. Subsequently, these remarkable results had led to the US Food and Drug Administration's approval of both immune checkpoint inhibitors (ICIs) pembrolizumab and nivolumab in the treatment of advanced MSI-H/dMMR CRCs. However, in microsatellite stable (MSS)/DNA mismatch repair proficient (pMMR) CRCs, ICIs have clearly failed to meet their expectations and are therefore not considered effective. As the vast majority of CRCs display a molecular MSS/pMMR profile, current treatment approaches endeavor to improve tumor immunogenicity that consecutively leads to increased proinflammatory cytokine levels as well as tumor infiltrating T-cells, which in turn may be targeted by various immunotherapeutic agents. Therefore, ongoing studies are investigating novel synergistic therapy modalities and approaches to overcome a "cold" to "hot" tumor conversion in MSS/pMMR CRCs. In this review, we summarize the efficacy and possible immune-related adverse events as well as novel therapeutic approaches of ICIs in the treatment of MSI-H/dMMR and MSS/pMMR CRCs.

Keywords: colorectal carcinoma (CRC), efficacy, immune checkpoint inhibitors (ICIs), side and adverse effects

Received: 10 February 2021; revised manuscript accepted: 17 February 2021.

Introduction

Colorectal cancer (CRC) is the second-leading type of malignancy in the Western world, with an individual lifetime risk of about 6%.¹ Even though CRC is mainly diagnosed in older patients, a worrying increase in incidence and mortality has been observed among patients under the age of 50.² Oligometastatic CRCs confined to a single organ, usually the liver, are suitable for surgical and ablative interventions combined with systemic therapy, and go along with a 5-year and 10-year survival rate of 40% and 20%, respectively.³ In contrast, unresectable metastatic CRCs (mCRCs)

are incurable. Although there have been major advances in the understanding of the tumor biology as well as in treatment options over the last three decades, the overall 5-year survival in mCRC is still only around 20%.⁴ Hence, more efficacious therapeutic strategies are urgently needed in the treatment of mCRC.

In the last years, significant breakthroughs have been accomplished in the understanding of CRC carcinogenesis and its interplay with the host immune system. This knowledge has been successfully translated into novel pharmacological Ther Adv Gastroenterol

2021, Vol. 14: 1–12 DOI: 10.1177/ 17562848211002018

© The Author(s), 2021. Article reuse guidelines: sagepub.com/journalspermissions

Correspondence to: Michael Scharl

Department of Gastroenterology and Hepatology, University Hospital Zurich, University of Zurich, Raemistrasse 100, Zurich, CH-8091, Switzerland

michael.scharl@usz.ch

Salomon M. Manz Marco Losa Department of Gastroenterology and Hepatology, University Hospital Zurich, University of Zurich, Zurich, Switzerland

Ralph Fritsch

Center for Medical Oncology and Hematology, University Hospital Zurich, University of Zurich, Zurich, Switzerland

journals.sagepub.com/home/tag



Creative Commons Non Commercial CC BY-NC: This article is distributed under the terms of the Creative Commons Attribution-NonCommercial 4.0 License (https://creativecommons.org/licenses/by-nc/4.0/) which permits non-commercial use, reproduction and distribution of the work without further permission provided the original work is attributed as specified on the SAGE and Open Access pages (https://us.sagepub.com/en-us/nam/open-access-at-sage).

interventions.⁵ The approval of immune checkpoint inhibitors (ICIs) in melanoma was a complete game changer in cancer therapy. Their paramount success in the treatment of patients with metastatic melanoma has resulted in the introduction of these therapeutic agents in the treatment of many other types of cancer, for example, CRC. Patients with microsatellite instability-high (MSI-H)/DNA mismatch repair deficient (dMMR) mCRC demonstrated unprecedented objective response rates (ORR) and a substantial increase in overall survival after treatment with ICIs.⁶ As a consequence, the US Food and Drug Administration (FDA) approved pembrolizumab (anti-PD-1-antibody) and nivolumab (anti-PD-1-antibody) as monotherapy or combined with ipilimumab (anti-CTLA-4-antibody) in the treatment of MSI-H/dMMR mCRC. Unfortunately, the vast majority of mCRCs (about 96%) are not MSI-H/dMMR but rather microsatellite stable (MSS)/DNA mismatch repair proficient (pMMR). Such patients, however, do not benefit from currently available immunotherapy modalities, which critically limits the impact of ICI for the treatment of CRC so far.7 In line with this, studies in unselected and advanced mCRC patients did not report an improved clinical outcome of cancer immunotherapy interventions.8 Different factors, such as low neoantigen burden, alterations in JAK/STAT pathways, local immunosuppression, among others, are currently believed to be responsible for the limited therapeutic impact of ICIs in these CRC tumors.9 Moreover, biomarkers that predict potential responses in MSS/pMMR mCRCs and side effects of ICI treatment in CRC are currently not available. Therefore, this review article summarizes the current state of the art of ICIs in the treatment of mCRC, particularly focusing on their efficacy and potential immune related adverse events.

The rationale for ICI treatment in colorectal cancer

Mismatch repair (MMR) is an ancient and wellconserved system that detects, repairs and corrects base mismatches which emerge during DNA replication. Loss-of-function mutations in the MMR genes eventually lead to alterations in microsatellite lengths that are considered unstable as a result. A tumor is classified as MSI-H when more than 30% of microsatellites are unstable.¹⁰ MSI-H/dMMR may develop sporadically as part of the driver mutation BRAFV600E sporadic¹¹ or in the context of hereditary non-polyposis colorectal cancer (or Lynch syndrome).12 In clinical MSI/MMR diagnostics routine, polymerase chain reaction of at least five defined mononucleotide loci and immunohistochemistry are used to test for MSI-H/dMMR. Importantly, MSI-H/dMMR tumors represent a distinct CRC molecular subgroup, as they show a higher tumor mutational burden associated with higher neoantigen levels than MSS/pMMR tumors. Hence, dMMR CRCs are considered as being more immunogenic than pMMR CRCs.^{13,14} Moreover, it has been shown that MSI-H/dMMR tumors harbor a higher number of somatic mutations and, therefore, are believed to express an increased number of neoantigens that potentially activate the host's immune system.

The tumor microenvironment (TME) is characterized by the dynamic interaction of cancer cells with their surroundings (e.g. extracellular matrix, vasculature, immune cells and cytokines).¹⁵ But also nutrients, pH, oxygen levels and metabolites are recognized as part of the TME.¹⁶ Moreover, TME is considered to be a driving force in terms of tumor heterogeneity and complexity.¹⁷ One essential element of the TME is the immune system with its cellular components. Immune cells sense the environment for danger signals as well as for "foreign" (neo)antigens that may arise from genetic alterations within the tumor's genome, such as single-nucleotide variants, deletions, insertions, among others.

According to recent reports, a high number of CD3+/CD45RO+ tumor-infiltrating lymphocytes is associated with improved outcome in CRC. Increased progression-free survival (PFS) as well as increased overall survival (OS) was observed in tumors that harbored a high fraction of infiltrating memory and CD8+ T-cells.¹⁸⁻²⁰ These findings led to the development of the widely accepted and validated immunoscore. The immunoscore is calculated by assessing lymphocyte populations (CD3/CD45RO, CD3/CD8 and CD8/CD45RO positivity) in the invasive tumor margin as well as in the tumor core²¹ and ranges from 0 (low density of cell types in both regions) to 4 (high density of cell types in both regions). It provides a validated prognostic parameter for OS, disease free survival and time to recurrence.²² Currently, tumor staging by TNM classification is the gold standard. However, clinical outcome may vary within identical TNM tumor stages, as its prognostic accuracy is limited by the fact that it disregards the host immune response.22

To characterize and standardize molecular subtypes of CRCs, the consensus molecular subtypes (CMS) classification is used and classifies CRCs into four distinct subtypes according to their gene expression pattern.²³ CMS1 is characterized by high mutational load, BRAF mutation or MSI status. About 13% of CRCs are defined as CMS1, which displays a beneficial prognosis.²⁴ CMS2, which accounts for 37% of CRCs, represents a group with increased EGFR expression, activated WNT- and MYC-pathways and high somatic alterations.²⁵ Thirteen percent of CRCs group into CMS3, which is defined by epithelial and metabolic dysregulation and KRAS mutation. Finally, 23% of CRCs are rated CMS4, which represents a group with stromal activation, TGF- β pathway and epithelial-mesenchymal transition and an unfavorable OS. The remaining 14% of CRCs are either mixed subtypes or unclassified patients.²⁶

Upregulation of the major histocompatibility complex (MHC) class I T cell-receptor as well as immune checkpoint proteins, such as programmed cell death 1 (PD-1), programmed cell death ligand 1 (PD-L1) and cytotoxic T-lymphocyte-associated protein 4 (CTLA-4), are used by tumor cells to stifle and therefore evade the immune system. Thus, they represent ideal therapeutic targets. The interaction of CTLA-4 with the surface proteins CD80 and CD86, which are expressed on antigenpresenting cells, dampens the activity of the effector immune cells.²⁷ PD-1 interacts with the two ligands PD-L1 and PD-L2 and promotes selftolerance by suppressing inflammatory activity of T-cells. Therefore, PD-1 not only plays an eminent role in preventing autoimmune diseases but also hinders the immune system in killing cancer cells.²⁸ Overexpression of PD-1 in tumor cells located within an inflammatory microenvironment has been described.²⁹ PD-1/PD-L1 signaling pathway directly inhibits tumor cell apoptosis. Moreover, current data suggest that immunomodulatory druginduced immune cell activation enables peritumoral lymphoid cells to successfully kill cancer cells upon PD-1/PD-L1 signaling pathway inhibition.³⁰ Furthermore, an upregulation of PD-L1 in the TME is associated with higher T-cell infiltration, which makes the tumor susceptible to ICI treatment. In addition, ICI treatment in these cases

CTLA-4 inhibitors

dMMR mCRC.33

cal outcome.

treatment of mCRC

CTLA-4 is expressed on the surface of T-cells and T regulatory cells (Tregs) and serves as a negative regulator of T-cell activation. Ipilimumab binds to CTLA-4 and therefore inhibits the disruption of co-stimulatory signals required for T-cell activation.³⁴ Low-dose (1 mg/kg) ipilimumab in combination with nivolumab is FDA-approved for pre-treated MSI-H/dMMR mCRC based on data from the Checkmate-142 trial. This combination is being further developed for first line treatment for this subgroup of mCRC.35

seems to be beneficial in regard of improved clini-

Both PD-1 and PD-L1 play an essential role in

the inhibition of T-cell function. PD-1 is mainly expressed on T cells.31,32 Pembrolizumab and

nivolumab are two (monoclonal) antibodies that

lead to T-cell activation and proliferation by

binding PD-1, thereby making interaction with

its ligands impossible. Pembrolizumab was the

first ICI approved by the FDA, in 2017. Based on

pooled results from several phase I/II trials it was

approved for the treatment of pre-treated MSI-H/

dMMR metastatic cancers in a tumor-agnostic

fashion.8 More recently, pembrolizumab obtained

first line FDA approval based on the pivotal

Keynote-177 trial demonstrating superior PFS

and ORR for pembrolizumab over combination

chemotherapy in previously untreated MSI-H/

Clinically approved ICIs for the

Anti-PD-1/PD-L1 antibodies

The mode of action of the discussed ICIs is demonstrated in Figure 1.

The efficacy of ICIs in the treatment of CRC

Multiple molecular regulators controlling lymphocyte activation have been identified, and several of these have been studied as therapeutic targets for cancer treatment. As mentioned previously, the currently applied immunomodulatory therapeutics target critical checkpoint molecules that inhibit T-cell activation such as CTLA-4, PD-1 and PD-L1. Nevertheless, a clinical benefit has been demonstrated only in patients with

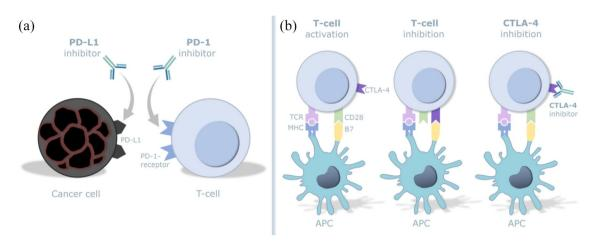

Figure 1. Effect mechanism of PD-1-, PD-L1- and CTLA-4-inhibitors. (a) Interaction of PD-1 on T-cells with PD-L1 on tumor cells is blocked by inhibitors preventing cancer evasion from the immune system. (b) CTLA-4, which mediates immunosuppression *via* the co-stimulatory receptor 28, leads to an activation of the immune system when inhibited.

APC, antigen presenting cell; MHC, major histocompatibility complex; PD-1, programmed cell death 1; PD-L1, programmed cell death ligand 1; CTLA-4, cytotoxic T-lymphocyte-associated protein 4; TCR, T-cell receptor.

MSI-H/dMMR mCRC previously treated with therapeutics that blocked inhibitory checkpoint molecules.⁵

Role of immunotherapy in unselected CRC

Studies that investigated the effects of ICI treatment in unselected CRC patients displayed a poor clinical outcome.⁸ For example, a phase I study that aimed to investigate the efficacy of nivolumab in a total of 19 patients with mCRC could not demonstrate a beneficial clinical response.³⁶ In addition, no significant clinical nor survival benefit was found in patients suffering from MSS/ pMMR mCRC when treated with PD-1 monotherapy or dual checkpoint inhibition.⁵ Although those study results were negative data, they have provided valuable information regarding potential indications of ICI treatment in CRC.

Since the vast majority of CRCs have an MSS/ pMMR profile, novel synergistic therapeutic approaches (e.g. chemotherapy, radiotherapy, targeted monoclonal antibodies, among others), in combination with ICIs, might be required to turn those "cold" tumors "hot".

Role of immunotherapy in selected CRC (MSI-H/dMMR)

As described previously, approximately 4% of mCRCs are MSI-H/dMMR. To date, mainly

anti-PD-1 and anti-CTLA-4 antibodies are applied in the treatment regimen of these selected CRC subtypes. One of the initial attempts to treat MSI-H/dMMR CRCs by immunotherapy was by blocking PD-1 with pembrolizumab. This approach led to remarkable results in mCRC therapy. The ORR in pembrolizumab treated MSI-H/ dMMR tumors was 40% compared with 0% in MSS/pMMR mCRCs. Furthermore, there was a 20-week PFS of 78%.37 To explain this rather large disparity between the two tumor molecular subtypes, whole-exome sequencing was performed on these tumors and revealed an increased rate of somatic mutations among MSI-H/dMMR tumors as a possible explanation. Additional reports have also shown positive effects of another PD-1 inhibitor, nivolumab, in the treatment of MSI-H/dMMR refractory mCRCs that had previously been treated with chemotherapeutic agents such as fluoropyrimidine, oxaliplatin or irinotecan.38 Nivolumab treatment revealed an ORR of 31% and a 1-year PFS of 50%.39 Later, Overman and colleagues also tested the combinatory treatment of nivolumab plus ipilimumab. This therapy consolidation showed positive and even more promising results than nivolumab monotherapy as the ORR increased up to 54.6%. In addition, the 1-year PFS was as high as 71%. Furthermore, the 1-year OS was 12% higher in the dual therapy than in the nivolumab-only treatment.⁴⁰ Despite the above-mentioned promising results, a metaanalysis reported that ipilimumab administration is associated with a greater incidence of adverse events (AEs) compared with pembrolizumab and nivolumab.41 PD-L1 inhibitors such as durvalumab have also been considered in the treatment of dMMR tumors, including mCRCs. A recent phase II study (NCT02870920) raises hope that OS in advanced refractory CRCs may be prolonged by durvalumab in combination with tremelimumab (CTLA-4 inhibitor).42 Nevertheless, more data are needed to draw proper conclusions about its safety and efficacy profile.43 Most recently, Keynote-177, the first randomized trial specifically recruiting MSI-H/dMMR mCRCs, showed superior PFS for patients treated with first line pembrolizumab compared with standard-of-care chemotherapy, establishing first line immunotherapy as standard-of-care for MSI-H/dMMR mCRC.33

Side effects of ICIs in the treatment of CRC

Chemotherapeutics such as antimetabolites and cytotoxic agents have been widely applied in the first line anticancer treatment of oligo- and metastatic CRC in the last decades. It has been well documented in numerous studies that serious side effects may occur upon administration of these broadly acting and rather unspecific agents. Due to their adverse effects these treatment regimens often lead to regrettable therapy delays and treatment refusals, as well as decreased patient compliance.

Immune-related adverse events (irAEs) in response to ICI therapy on the other hand are different from the AEs induced by chemotherapeutic agents. ICIs are somewhat unique regarding their toxicity, organ involvement, severity and onset pattern compared with chemotherapeutic agents.44,45 Immune checkpoints are important in controlling the self-tolerance upon the induction of an immune response.³¹ As anti-CTLA-4, anti-PD-1 and anti-PD-L1 monoclonal antibodies interfere with different stages of T-cell activation, distinct, albeit partially overlapping, toxicity profiles are seen among those drugs.⁴⁶ Nonetheless, the exact pathophysiological mechanisms of irAEs still remain unclear.⁴¹ Severe irAEs are as high as 16% in anti-PD-1 and up to 27% in anti-CTLA-4 antibody treatment. Moreover, in combination, irAEs rise to as much as 55% of the patients.47 Gastrointestinal, hepatic, pulmonary, skin and endocrine toxicity irAEs have been described and defined in multiple randomized controlled trials.41,48,49

Prior to an irAE diagnosis, secondary causes such as tumor progression or infections must be ruled out in cooperation with the respective specialists. Fortunately, most of the irAEs are well controllable by immunosuppressive therapeutics such as glucocorticoids, anti-TNF antibodies, mycophenolate mofetil or cyclophosphamide, among others, and by supportive therapy approaches. Nevertheless, life-threatening and fatal side effects are a serious concern in regard to safety of ICI treatments.³⁶ Most frequent irAEs are summarized in Table 1.

Gastrointestinal and hepatologic toxicity

Diarrhea, which is the most frequent gastrointestinal side effect, is seen in up to 33% of patients treated with ipilimumab and in up to 19% among

Table 1. Summary of the most common irAEs in different organs andsystems.

Organs and systems	Most common irAEs	Typical occurrence (weeks)	Incidence (%)
Gastrointestinal	Diarrhea	6	19-33
	Colitis	6	7
	Hepatitis	8–14	5–10
Dermatological	Rash	2–3	50
	Pruritus	2–3	50
Endocrinological	Hypothyroidism	5	6
	Hypophysitis	8	<5
Pneumological	Pneumonitis	12	5
Rheumatological	Arthritis	20	7
Cardial	(Peri-)myocarditis	Mostly first few months	<1
	Arrhythmias	Mostly first few months	<1
Hematological	(Hemolytic) anemia	No data	5–10
Ocular	Uveitis	8	<1
Nephrological	Interstitial nephritis	8-40	2–5
Neurological	Headache	No data	6–12
	Myasthenia gravis	13	<1
irAE, immune-related adverse event.			

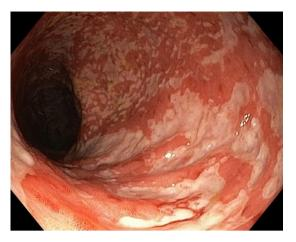

Figure 2. Endoscopic finding of a severe immune checkpoint inhibitor colitis with large ulcers and mucosal erythema.

patients that are under anti-PD-1 antibody monotherapy.50 If nivolumab and ipilimumab are administered in a combinatorial treatment, the incidence increases up to 44%.⁵¹ Colitis, another common irAE, is defined as (bloody) diarrhea with either abdominal complaints or the evidence of inflammatory stigmata in radiographic imaging.52 Depending on the severity, treatment options vary from antidiarrheal drugs to systemic glucocorticoids and discontinuation of the ICI.53 An exemplarily endoscopic picture of an ICI colitis is displayed in Figure 2. As described previously, other causes of diarrhea and colitis, such as infectious diseases, must be excluded. Intriguingly, diarrhea and colitis typically occur 6 weeks after the first ICI administration and are more frequent with anti-CTLA-4 antibody immunotherapy.54 A consensus about the role of the computed tomography (CT) scan in the diagnosis of colitis has not been found yet and is the matter of current debates. If the diagnosis remains unclear (after a CT scan), the performance of a colonoscopy or sigmoidoscopy must be considered with high priority.46 Vomiting, epigastric pain and nausea are clinical symptoms that suggest upper gastrointestinal drug-mediated toxicity. They are less common than lower gastrointestinal toxicity, in which diarrhea is the most common symptom.55

Hepatitis onset is most often seen between 8 and 14 weeks and usually presents with an asymptomatic elevation of alanine aminotransferase and aspartate aminotransferase. Among patients that are treated with anti-CTLA-4, or anti-PD-L1 or anti-PD-1 antibodies, the incidence is as high as 10% and 5%, respectively.⁵⁶ It is reported that hepatitis can occur in as much as 30% of the cases if a combined ICI therapy regimen is applied. The liver synthesis function should be controlled on a regular basis by assessing coagulation factors (INR, aPTT, Factor V) and albumin. Other causes of liver function alteration including extensive metastatic liver disease, alcohol abuse, other drug toxicity or infections, among others, should be considered.

Esophagitis and pancreatitis have been reported as irAEs but are rather rare.

Dermatological toxicity

Almost 50% of patients treated with ICIs develop and suffer from pruritus and skin rashes, making these the most common irAEs.⁵⁴ These symptoms usually occur within the first 3 weeks upon treatment initiation.⁴⁷ They are less frequent in anti-PD-1 and anti-PD-L1 (40%) than in anti-CTLA-4 antibody immunotherapy (50%). In combination therapy, up to 60% of patients suffer from pruritus and skin rashes.⁵⁷ Other cutaneous manifestations such as Stevens–Johnson-syndrome, toxic epidermal necrolysis, different forms of dermatitis and pemphigoid are less common.

Endocrinological toxicity

Although not that often, primary adrenal insufficiency after ICI treatment, which often presents as adrenal crisis, is a life-threatening and serious endocrine irAE and requires in-patient management.⁵⁸ Hypothyroidism (occurring in 6% of the cases) is often asymptomatic or only mildly symptomatic, appears a few weeks after treatment start and is highly associated with the development of antithyroid antibodies.^{47,59} A lifelong hormone substitution is often necessary.⁵⁷ Among some others, type 1 diabetes mellitus, hypophysitis and hyperthyroidism have also been reported as endocrine irAEs.

Cardial, pneumological, hematological, nephrological, rheumatological, ocular and neurological toxicity

Although the incidence of heart failure, myocarditis, pericarditis and arrhythmias is less than 1%, those irAEs are potentially fatal. Whenever these irAEs are suspected due to prominent elevated

troponin levels and conduction system abnormalities in the electrocardiogram, patients need to be hospitalized immediately in order to preclude other causes and to initiate high dose glucocorticoids therapy.^{60,61} Pneumonitis occurs in about 5% of patients that are treated with ICIs. It is usually diagnosed or becomes symptomatic beyond 12 weeks of treatment initiation.⁶² Typical symptoms are wheezing, coughing, dyspnea and exercise intolerance. As pneumonitis is an exclusion diagnosis, secondary causes need to be excluded. Common hematologic irAEs include (hemolytic) anemia, neutropenia, immune thrombocytopenic purpura and disseminated intravascular coagulopathy. The former occurs in 5-10% of ICI treated patients.^{57,61} Due to these possible adverse effects, a complete blood count should always be performed before and within ICI treatment periods.

Inflammatory oligo- and polyarthritis of small, medium and large joints may cause rapid deterioration of the affected joints about 5 months after ICI treatment. It is mostly seen concomitantly to other irAEs and is reported with a frequency of approximately 7% of patients receiving ICIs.⁶¹ Among others, rhabdomyolysis, myositis and giant cell arteritis are other rheumatologic irAEs that may develop upon ICI treatment.

Ocular irAEs include uveitis, conjunctivitis and episcleritis, as well as keratitis. They can occur after 8 weeks after ICI administration.⁶¹ The incidence is comparable to cardial irAEs and concerns less than 1% of patients under ICI treatment. Symptoms that can occur are blurry vision, sicca syndrome and photophobia. Patients should always be seen by an ophthalmologist.

Nephrotoxicity includes different forms of nephritis (e.g. acute interstitial nephritis, "lupus-like" nephritis) and occurs in 2% of patients that are treated with anti-CTLA-4 antibody and in 5% of patients undergoing anti-PD-1 antibody immunotherapy.⁶¹ Anti-PD-L1 agents have not yet been reported to cause nephrotoxicity.⁴⁷ Depending on the respective antibody, toxicity may arise after 2–10 months.

Although rare (<1%), neurological irAEs such as myasthenia gravis and Guillain–Barré syndrome demand immediate treatment to prevent persistent harm. Typical occurrence of these neurological irAEs is about 13 weeks after ICI administration.⁵⁰

Current attempts to achieve "cold-to-hot" tumor conversion

So called "cold" tumors are characterized by low immunogenicity that is defined as reduced tumor antigen burden, inadequate numbers of tumor infiltrating lymphocytes as well as an immunosuppressive TME.63 The latter has been well discussed in numerous reviews.64,65 Moreover, "cold" tumors typically show poor response rates upon immune checkpoint blockade. On the contrary, high levels of proinflammatory cytokines and T-cell infiltration are characteristic for "hot" TMEs, which in general respond well to immunotherapy. Therefore, current efforts in the field lie on converting "cold" CRCs into "hot and inflamed" CRCs that can consecutively be tackled by immunotherapeutic drugs. To conquer a tumor conversion, various approaches in combination with immunotherapy are currently under clinical investigation.

Chemotherapy and immunotherapy

Tumor cell fragmentation is a result of chemotherapy-induced cell death. These fragments are phagocytosed by antigen presenting cells (APCs) followed by consecutive antigen presentation to T-cells, which in turn initiates and increases immune responses.⁵ Many chemotherapeutic drugs target proliferating cells such as bone marrow cells. A side effect of various chemotherapeutics is their capability of suppressing predominantly immune inhibitory cells such as Tregs. This results in a relatively increased proliferation of homeostatic T-cells and an elevated immune response.66 Intriguingly, the combination of oxaliplatin and cyclophosphamide with ICIs has been successfully tested.⁶⁷ Currently, the combination of ICIs with 5-fluorouracil, leucovorin oxaliplatin and (FOLFOX) is under investigation.

Radiotherapy and immunotherapy

The abscopal effect describes a phenomenon where radiation of solitary tumor tissue results in an immune activation also at other, non-irradiated, sites. This leads to an extended antitumoral effect of the radiotherapy.⁵ In a non-randomized phase II study with a total of 22 MSS/pMMR mCRC patients that underwent radiotherapy of metastasis followed by pembrolizumab treatment, only one patient displayed a measurable regression of non-irradiated lesions.⁵ Nevertheless, different studies are currently ongoing to investigate the role of the combination of radio- and immunotherapy in CRC treatment. Results from the ongoing phase II EORTC ILOC study (NCT03 101475) are eagerly awaited.

Combination of immunotherapeutic agents (TLR agonists, TFG- β inhibitors, VEGF and EGFR)

Pathogen recognition receptors such as toll-like receptors (TLRs) are expressed on the surface of innate immune cells. Upon recognition of damage-associated molecular patterns or pathogen-associated molecular patterns an innate immune response is initiated.⁶⁷

In vivo studies are currently assessing the treatment efficacy of TLR agonists in combination with anti-PD-1 antibodies in colon cancers. There is increasing evidence that speaks in favor of this combination, as recent data of murine models of colon cancer revealed a prolonged survival and decreased tumor growth upon TLR agonist and anti-PD-1 antibody treatment.⁶⁸

It has been described that TGF- β exerts an essential role in promoting metastasis in CRCs by inhibiting the process of antigen presentation and by reducing the production of cytolytic factors in dendritic cells (DCs).⁶⁹ According to a recent report, TGF- β inhibition through antibodies leads to a cytotoxic T-cell response in MSS/ pMMR CRCs.⁶⁹ Moreover, preclinical *in vivo* data of TGF- β inhibition in mice with colon cancers show a decreased tumor burden and an increased overall survival among these animals.⁷⁰ Clinical trials harnessing anti-PD-L1 and anti-TGF- β R2 immunoglobulins in the treatment of CRCs are currently ongoing.

The vascular endothelial growth factor (VEGF) expression is not only upregulated in tumor tissue (neoangiogenesis) due to increased nutrition and oxygen demand, but it also seems to play a role in T-cell inhibition and immunomodulation. A decreased number of Tregs, enhanced T-cell function, less tumor infiltration, as well as an augmented differentiation and maturation of DCs is observed upon VEGF inhibition, therefore, enhancing antitumoral immune responses.⁷¹ Due to promising results in MSI-H/dMMR tumors, the combination of ICIs and VEGF inhibition is currently tested in unselected CRCs.⁶ In 2017, the first phase Ib study with a total of 10 MSI-H/

dMMR mCRC patients treated with atezolizumab and bevacizumab was published. An ongoing, randomized, open-label, two-arm, multicenter phase II study is currently investigating the effects of a bevacizumab/oxaliplatin/fluoropyrimidine combination regimen (mFOLFOX-6/ mOXXEL) in addition with valproic acid on PFS in mCRC (REVOLUTION study protocol).72 The phase Ib REGNIVO trial investigating the combination of regorafenib with nivolumab in patients with CRC or gastric cancer displayed an overall ORR of 40% in the entire population and a manageable safety profile.73 Lenvatinib and pembrolizumab were investigated in the LEAP-005 study (NCT03797326, phase II), and showed promising antitumor activity and manageable toxicity across different pretreated tumors. According to the REGOMUNE trial (NCT03475953), a phase II study, the combination of regorafenib and avelumab in non-MSI-H mCRC displayed and increased PFS and OS compared with regorafenib as monotherapy.

Endothelial growth factor receptor (EGFR) antagonists not only improve T-cell-mediated toxicity but also decrease immunosuppressive cells and are therefore believed to augment immunity.⁷⁴ Neoadjuvant anti-EGFR antibody treatment revealed an increased PD-1 expression and CD8+ T-cell infiltration in metastases.⁶⁷ Current studies are investigating the combination of either anti-PD-1 or anti-CTLA-4 with anti-EGFR (panitumumab and cetuximab) in mCRCs.

DNA polymerase epsilon (POLE) and immunotherapy

Enzymes of the DNA polymerase family are responsible for DNA replication and proofreading. POLE mutations are found in as much as 1.5% of CRCs and are associated with an elevated tumor T-cell infiltration and hypermutations that improve their immunogenicity.⁷⁵ Promising response rates to immunotherapy were found in CRC.⁷⁶

Lymphocyte-activation gene 3 (LAG-3) and immunotherapy

The main ligand of the LAG-3 protein is MHC class II and it negatively regulates activation and homeostasis of T-cells.⁷⁷ Furthermore, it suppresses Treg function and is involved in the activation of DCs.⁷⁸ Therefore, the therapeutic effects of anti-LAG-3 monoclonal antibodies in

combination with immunotherapy are currently being investigated not only in mCRCs.⁷⁹ Data of ongoing clinical trials are awaited.

Vaccine therapy

MSI-H leads to an increased antigen burden, which acts as a highly immunogenic stimulator of T-cell activation. Hence, it serves as an ideal target for therapeutic vaccines.¹² DCs ensnare antigens and activate CD4+ and CD8+ T-cells. Furthermore, DCs have an essential role in organizing naïve B cells, natural killer cells and T-cells through secreting cytokines. DC vaccination therapy comprises priming the patient's DCs and exposing them to specific cancer antigens to activate cytotoxic T-cells.⁶⁷ Since CRCs express various tumor specific antigens such as CEA, Mucin 1 and Wilms Tumor 1, they represent an ideal option for DC therapy.⁶⁷ Despite the safety of DC-based immunotherapy, the tumor response rate upon this therapy approach is disappointing and hardly exceeds 15%.80

Conclusions

In this review, we summarize the efficacy and possible immune related AEs of ICIs in the treatment of MSI-H/dMMR and MSS/pMMR CRCs. ICIs changed the game in the treatment of melanoma, non-small cell lung cancer, renal cell carcinoma and MSI-H/dMMR CRC completely, but clearly failed to meet expectations as monotherapy in MSS/pMMR CRC treatment. Therefore, novel and synergistic therapeutic approaches are urgently awaited, as the vast majority of CRCs have a MSS/pMMR profile. Hence, current studies focus on combing ICIs with different and (established) therapeutic approaches, in the hope of overcoming immune resistance and of making them safe and effective regardless of the MSI/ MMR molecular tumor status. Due to the rapid growth of insights in CRC treatment, harnessing numerous (immuno)therapeutic modalities and their combinations, their role and importance is yet to be defined in this common neoplasia.

Conflict of interest statement

The authors declare that there is no conflict of interest.

Funding

The work was supported by a grant from the Stiftung Experimentelle Biomedizin to MS and a grant from the Swiss National Science Foundation to MS (320030_184753).

Michael Scharl D https://orcid.org/0000-0002-6729-1469

References

- Bresalier RS, Grady WM, Markowitz SD, et al. Biomarkers for early detection of colorectal cancer: the early detection research network, a framework for clinical translation. *Cancer Epidemiol Biomarkers Prev* 2020; 29: 2431–2440.
- Miller KD, Nogueira L, Mariotto AB, et al. Cancer treatment and survivorship statistics, 2019. CA Cancer J Clin 2019; 69: 363–385.
- Simmonds PC, Primrose JN, Colquitt JL, et al. Surgical resection of hepatic metastases from colorectal cancer: a systematic review of published studies. Br J Cancer 2006; 94: 982–999.
- Siegel RL, Miller KD and Jemal A. Cancer statistics, 2019. CA Cancer J Clin 2019; 69: 7–34.
- Franke AJ, Skelton WP, Starr JS, et al. Immunotherapy for colorectal cancer: a review of current and novel therapeutic approaches. *J Natl Cancer Inst* 2019; 111: 1131–1141.
- Almquist DR, Ahn DH and Bekaii-Saab TS. The role of immune checkpoint inhibitors in colorectal adenocarcinoma. *BioDrugs* 2020; 34: 349–362.
- Ganesh K, Stadler ZK, Cercek A, et al. Immunotherapy in colorectal cancer: rationale, challenges and potential. Nat Rev Gastroenterol Hepatol 2019; 16: 361–375.
- Le DT, Durham JN, Smith KN, et al. Mismatch repair deficiency predicts response of solid tumors to PD-1 blockade. *Science* 2017; 357: 409–413.
- Kalbasi A and Ribas A. Tumour-intrinsic resistance to immune checkpoint blockade. Nat Rev Immunol 2020; 20: 25–39.
- Wu X, Snir O, Rottmann D, *et al.* Minimal microsatellite shift in microsatellite instability high endometrial cancer: a significant pitfall in diagnostic interpretation. *Mod Pathol* 2019; 32: 650–658.
- Cohen R, Pellat A, Boussion H, *et al.* Immunotherapy and metastatic colorectal cancers with microsatellite instability or mismatch repair deficiency. *Bull Cancer* 2019; 106: 137–142.
- Reuschenbach M, Kloor M, Morak M, et al. Serum antibodies against frameshift peptides in microsatellite unstable colorectal cancer patients with Lynch syndrome. *Fam Cancer* 2010; 9: 173–179.

- Michael-Robinson JM, Biemer-Hüttmann A, Purdie DM, *et al.* Tumour infiltrating lymphocytes and apoptosis are independent features in colorectal cancer stratified according to microsatellite instability status. *Gut* 2001; 48: 360–366.
- Peltomäki P. Role of DNA mismatch repair defects in the pathogenesis of human cancer. *J Clin Oncol* 2003; 21: 1174–1179.
- 15. Hanahan D and Coussens LM. Accessories to the crime: functions of cells recruited to the tumor microenvironment. *Cancer Cell* 2012; 21: 309–322.
- Duan Q, Zhang H, Zheng J, *et al.* Turning cold into hot: firing up the tumor microenvironment. *Trends Cancer* 2020; 6: 605–618.
- Junttila MR and de Sauvage FJ. Influence of tumour micro-environment heterogeneity on therapeutic response. *Nature* 2013; 501: 346–354.
- Pagès F, Kirilovsky A, Mlecnik B, *et al.* In situ cytotoxic and memory T cells predict outcome in patients with early-stage colorectal cancer. *J Clin Oncol* 2009; 27: 5944–5951.
- Mei Z, Liu Y, Liu C, *et al.* Tumour-infiltrating inflammation and prognosis in colorectal cancer: systematic review and meta-analysis. *Br J Cancer* 2014; 110: 1595–1605.
- Becht E, Giraldo NA, Germain C, et al. Immune contexture, immunoscore, and malignant cell molecular subgroups for prognostic and theranostic classifications of cancers. Adv Immunol 2016; 130: 95–190.
- Galon J, Mlecnik B, Bindea G, et al. Towards the introduction of the 'immunoscore' in the classification of malignant tumours. *J Pathol* 2014; 232: 199–209.
- Pagès F, Mlecnik B, Marliot F, et al. International validation of the consensus immunoscore for the classification of colon cancer: a prognostic and accuracy study. *Lancet* 2018; 391: 2128–2139.
- Guinney J, Dienstmann R, Wang X, et al. The consensus molecular subtypes of colorectal cancer. Nat Med 2015; 21: 1350–1356.
- Battaglin F, Naseem M, Lenz HJ, et al. Microsatellite instability in colorectal cancer: overview of its clinical significance and novel perspectives. Clin Adv Hematol Oncol 2018; 16: 735–745.
- Haasnoot KJC, Backes Y, Moons LMG, et al. Associations of non-pedunculated T1 colorectal adenocarcinoma outcome with consensus

molecular subtypes, immunoscore, and microsatellite status: a multicenter case-cohort study. *Mod Pathol* 2020; 33: 2626–2636.

- Dienstmann R, Vermeulen L, Guinney J, et al. Consensus molecular subtypes and the evolution of precision medicine in colorectal cancer. Nat Rev Cancer 2017; 17: 268.
- 27. Sharma P and Allison JP. Immune checkpoint targeting in cancer therapy: toward combination strategies with curative potential. *Cell* 2015; 161: 205–214.
- 28. Syn NL, Teng MWL, Mok TSK, *et al.* De-novo and acquired resistance to immune checkpoint targeting. *Lancet Oncol* 2017; 18: e731–e741.
- Saunders PA, Hendrycks VR, Lidinsky WA, et al. PD-L2:PD-1 involvement in T cell proliferation, cytokine production, and integrin-mediated adhesion. Eur J Immunol 2005; 35: 3561–3569.
- Galon J, Costes A, Sanchez-Cabo F, et al. Type, density, and location of immune cells within human colorectal tumors predict clinical outcome. *Science* 2006; 313: 1960–1964.
- Pardoll DM. The blockade of immune checkpoints in cancer immunotherapy. Nat Rev Cancer 2012; 12: 252–264.
- 32. Alsaab HO, Sau S, Alzhrani R, et al. PD-1 and PD-L1 checkpoint signaling inhibition for cancer immunotherapy: mechanism, combinations, and clinical outcome. Front Pharmacol 2017; 8: 561.
- Andre T, Shiu K-K, Kim TW, et al. Pembrolizumab versus chemotherapy for microsatellite instability-high/mismatch repair deficient metastatic colorectal cancer: the phase 3 KEYNOTE-177 study. J Clin Oncol 2020; 38(Suppl. 18): LBA4.
- 34. Barbee MS, Ogunniyi A, Horvat TZ, et al. Current status and future directions of the immune checkpoint inhibitors ipilimumab, pembrolizumab, and nivolumab in oncology. Ann Pharmacother 2015; 49: 907–937.
- 35. Lenz H-J, Lonardi S, Zagonel V, et al. Nivolumab plus low-dose ipilimumab as first-line therapy in microsatellite instability-high/DNA mismatch repair deficient metastatic colorectal cancer: clinical update. J Clin Oncol 2020; 38(Suppl. 4): 11.
- Topalian SL, Hodi FS, Brahmer JR, et al. Safety, activity, and immune correlates of anti-PD-1 antibody in cancer. N Engl J Med 2012; 366: 2443–2454.
- Le DT, Uram JN, Wang H, et al. PD-1 Blockade in tumors with mismatch-repair deficiency. N Engl J Med 2015; 372: 2509–2520.

- Overman MJ, Ernstoff MS and Morse MA. Where we stand with immunotherapy in colorectal cancer: deficient mismatch repair, proficient mismatch repair, and toxicity management. *Am Soc Clin Oncol Educ Book* 2018; 38: 239–247.
- 39. Overman MJ, McDermott R, Leach JL, et al. Nivolumab in patients with metastatic DNA mismatch repair-deficient or microsatellite instability-high colorectal cancer (CheckMate 142): an open-label, multicentre, phase 2 study. Lancet Oncol 2017; 18: 1182–1191.
- Overman MJ, Lonardi S, Wong KYM, et al. Durable clinical benefit with nivolumab plus ipilimumab in DNA mismatch repair-deficient/ microsatellite instability-high metastatic colorectal cancer. J Clin Oncol 2018; 36: 773–779.
- Xu C, Chen YP, Du XJ, *et al.* Comparative safety of immune checkpoint inhibitors in cancer: systematic review and network meta-analysis. *BMJ* 2018; 363: k4226.
- Chen EX, Jonker DJ, Loree JM, *et al.* Effect of combined immune checkpoint inhibition vs best supportive care alone in patients with advanced colorectal cancer: the Canadian cancer trials group CO.26 study. *JAMA Oncol* 2020; 6: 831–838.
- 43. Thomas J, Leal A and Overman MJ. Clinical development of immunotherapy for deficient mismatch repair colorectal cancer. *Clin Colorectal Cancer* 2020; 19: 73–81.
- 44. Gangadhar TC and Vonderheide RH. Mitigating the toxic effects of anticancer immunotherapy. *Nat Rev Clin Oncol* 2014; 11: 91–99.
- 45. Esfahani K, Meti N, Miller WH, et al. Adverse events associated with immune checkpoint inhibitor treatment for cancer. CMAJ 2019; 191: E40–E46.
- Postow MA, Sidlow R and Hellmann MD. Immune-related adverse events associated with immune checkpoint blockade. N Engl J Med 2018; 378: 158–168.
- Marin-Acevedo JA, Chirila RM and Dronca RS. Immune checkpoint inhibitor toxicities. *Mayo Clin Proc* 2019; 94: 1321–1329.
- Wolchok JD, Chiarion-Sileni V, Gonzalez R, et al. Overall survival with combined nivolumab and ipilimumab in advanced melanoma. N Engl J Med 2017; 377: 1345–1356.
- Reck M, Rodríguez-Abreu D, Robinson AG, et al. Pembrolizumab versus chemotherapy for PD-L1-positive non-small-cell lung cancer. N Engl J Med 2016; 375: 1823–1833.

- Robert C, Schachter J, Long GV, et al. Pembrolizumab versus ipilimumab in advanced melanoma. N Engl J Med 2015; 372: 2521–2532.
- Larkin J, Chiarion-Sileni V, Gonzalez R, et al. Combined nivolumab and ipilimumab or monotherapy in untreated melanoma. N Engl J Med 2015; 373: 23–34.
- 52. Spain L, Diem S and Larkin J. Management of toxicities of immune checkpoint inhibitors. *Cancer Treat Rev* 2016; 44: 51–60.
- 53. Collins M, Soularue E, Marthey L, et al. Management of patients with immune checkpoint inhibitor-induced enterocolitis: a systematic review. *Clin Gastroenterol Hepatol* 2020; 18: 1393–1403.e1.
- 54. Weber JS, Kähler KC and Hauschild A. Management of immune-related adverse events and kinetics of response with ipilimumab. *J Clin* Oncol 2012; 30: 2691–2697.
- Choi J and Lee SY. Clinical characteristics and treatment of immune-related adverse events of immune checkpoint inhibitors. *Immune Netw* 2020; 20: e9.
- 56. Naidoo J, Page DB, Li BT, *et al.* Toxicities of the anti-PD-1 and anti-PD-L1 immune checkpoint antibodies. *Ann Oncol* 2016; 27: 1362.
- Friedman CF, Proverbs-Singh TA and Postow MA. Treatment of the immune-related adverse effects of immune checkpoint inhibitors: a review. *JAMA Oncol* 2016; 2: 1346–1353.
- Barroso-Sousa R, Barry WT, Garrido-Castro AC, et al. Incidence of endocrine dysfunction following the use of different immune checkpoint inhibitor regimens: a systematic review and metaanalysis. *JAMA Oncol* 2018; 4: 173–182.
- Wang Y, Zhou S, Yang F, *et al.* Treatment-related adverse events of PD-1 and PD-L1 inhibitors in clinical trials: a systematic review and metaanalysis. *JAMA Oncol* 2019; 5: 1008–1019.
- Johnson DB, Balko JM, Compton ML, et al. Fulminant myocarditis with combination immune checkpoint blockade. N Engl J Med 2016; 375: 1749–1755.
- Puzanov I, Diab A, Abdallah K, *et al.* Managing toxicities associated with immune checkpoint inhibitors: consensus recommendations from the Society for Immunotherapy of Cancer (SITC) Toxicity management working group. *J Immunother Cancer* 2017; 5: 95.
- 62. Gettinger SN, Horn L, Gandhi L, *et al.* Overall survival and long-term safety of nivolumab (anti-programmed death 1 antibody, BMS-936558,

ONO-4538) in patients with previously treated advanced non-small-cell lung cancer. *J Clin Oncol* 2015; 33: 2004–2012.

- 63. Wu M, Zheng D, Zhang D, *et al.* Converting immune cold into hot by biosynthetic functional vesicles to boost systematic antitumor immunity. *iScience* 2020; 23: 101341.
- Vitale I, Manic G, Coussens LM, et al. Macrophages and metabolism in the tumor microenvironment. Cell Metab 2019; 30: 36–50.
- Vijayan D, Young A, Teng MWL, et al. Targeting immunosuppressive adenosine in cancer. Nat Rev Cancer 2017; 17: 765.
- 66. Sun X, Suo J and Yan J. Immunotherapy in human colorectal cancer: challenges and prospective. *World J Gastroenterol* 2016; 22: 6362–6372.
- 67. Kamal Y, Schmit SL, Frost HR, *et al.* The tumor microenvironment of colorectal cancer metastases: opportunities in cancer immunotherapy. *Immunotherapy* 2020; 12: 1083–1100.
- Eiró N, González L, González LO, *et al.* Study of the expression of toll-like receptors in different histological types of colorectal polyps and their relationship with colorectal cancer. *J Clin Immunol* 2012; 32: 848–854.
- 69. Padua D and Massagué J. Roles of TGFbeta in metastasis. *Cell Res* 2009; 19: 89–102.
- Knudson KM, Hicks KC, Luo X, *et al.* M7824, a novel bifunctional anti-PD-L1/TGFβ trap fusion protein, promotes anti-tumor efficacy as monotherapy and in combination with vaccine. *Oncoimmunology* 2018; 7: e1426519.
- Yang J, Yan J and Liu B. Targeting VEGF/ VEGFR to modulate antitumor immunity. *Front Immunol* 2018; 9: 978.

- 72. Avallone A, Piccirillo MC, Di Gennaro E, et al. Randomized phase II study of valproic acid in combination with bevacizumab and oxaliplatin/ fluoropyrimidine regimens in patients with RAS-mutated metastatic colorectal cancer: the REVOLUTION study protocol. *Ther Adv Med Oncol* 2020; 12: 1758835920929589.
- Fukuoka S, Hara H, Takahashi N, et al. Regorafenib plus nivolumab in patients with advanced gastric or colorectal cancer: an openlabel, dose-escalation, and dose-expansion phase Ib trial (REGONIVO, EPOC1603). J Clin Oncol 2020; 38: 2053–2061.
- MacDonald F and Zaiss DMW. The immune system's contribution to the clinical efficacy of EGFR antagonist treatment. *Front Pharmacol* 2017; 8: 575.
- 75. Guo Y, Guo X-L, Wang S, et al. Genomic alterations of NTRK, POLE, ERBB2, and microsatellite instability status in Chinese patients with colorectal cancer. Oncologist 2020; 25: e1671–e1680.
- 76. Gong J, Wang C, Lee PP, et al. Response to PD-1 blockade in microsatellite stable metastatic colorectal cancer harboring a POLE mutation. *J Natl Compr Canc Netw* 2017; 15: 142–147.
- 77. Huard B, Tournier M, Hercend T, et al. Lymphocyte-activation gene 3/major histocompatibility complex class II interaction modulates the antigenic response of CD4+ T lymphocytes. Eur J Immunol 1994; 24: 3216–3221.
- Huang CT, Workman CJ, Flies D, et al. Role of LAG-3 in regulatory T cells. *Immunity* 2004; 21: 503–513.
- Hoy SM. Sintilimab: first global approval. Drugs 2019; 79: 341–346.
- Anguille S, Smits EL, Lion E, et al. Clinical use of dendritic cells for cancer therapy. Lancet Oncol 2014; 15: e257–e267.

Visit SAGE journals online journals.sagepub.com/

SAGE journals

home/tag