



# Primary Angiitis of the Central Nervous System Mimicking Glioblastoma: A Case Report and Literature Review

Hang Jin<sup>1†</sup>, Yang Qu<sup>1†</sup>, Zhen-Ni Guo<sup>2</sup>, Guo-Zhen Cui<sup>3</sup>, Fu-Liang Zhang<sup>1</sup> and Yi Yang<sup>1,2\*</sup>

<sup>1</sup> Department of Neurology, Stroke Center, The First Hospital of Jilin University, Changchun, China, <sup>2</sup> Department of Neurology, Clinical Trial and Research Center for Stroke, The First Hospital of Jilin University, Changchun, China, <sup>3</sup> Department of Hepatology, Cancer Center, The First Hospital of Jilin University, Changchun, China

Primary angiitis of the central nervous system (PACNS) is a rare disorder resulting in idiopathic inflammation affecting the parenchymal and leptomeningeal vessels confined to the central nervous system (CNS), of which a tumor-like mass lesion is an even rare subtype. We described a case of PACNS initially misdiagnosed as glioblastoma. The patient was a 35 year-old female with right-sided weakness and expressive dysphasia. Brain MRI showed a tumor-like lesion highly suggestive of glioblastoma, therefor surgical removal was done. After a resection and an exhaustive workup, PACNS was ultimately diagnosed. The case illustrates a type of imaging presentation of PACNS that is often misdiagnosed as high-grade glioma. Differentiation between tumor-like PACNS lesions and actual CNS tumors is challenging due to similar MR images. To avoid unnecessary surgical interventions, we summarized previously reported mass-forming PACNS cases in adults from January 1, 2000, to December 31, 2018 and the imaging characteristics of PACNS. Some less commonly used diagnostic methods such as MR spectroscopy may also help clinicians distinguish PACNS from its mimics.

Keywords: primary angiitis of the central nervous system, tumor-like lesion, vasculitis, imaging diagnosis, malignant glioma

## BACKGROUND

Tumor-like mass lesion is a rare presentation of PACNS, accounting for only 5% of all PACNS. Accordingly, it is difficult to differentiate tumor-like PACNS from neoplastic diseases. This report describes a patient presenting with a cerebral mass lesion in the left parietal lobe, clinically consistent on initial neuroimaging with high-grade glioma, which was ultimately diagnosed of PACNS by histopathology. PACNS cases with tumor-like lesion similar to the current patient are rare. This report summarizes these cases from January 1, 2000, to December 31, 2018. Additionally, to avoid unnecessary surgical interventions, this report summarizes the imaging characteristics of tumor-like mass lesion in PACNS and some less commonly used diagnostic methods such as MR spectroscopy that may also help clinicians distinguish PACNS from its mimics.

# CASE PRESENTATION

A 35 year-old Chinese woman was admitted to our hospital 2 days after an acute onset of right-sided weakness and expressive dysphasia. She had no history of infection and vaccination within 6 weeks

### OPEN ACCESS

#### Edited by:

Pamela Ann McCombe, University of Queensland, Australia

## Reviewed by:

Stefan Blum, University of Queensland, Australia Todd Hardy, Concord Repatriation General Hospital, Australia

> \*Correspondence: Yi Yang doctoryangyi@163.com

<sup>†</sup>These authors have contributed equally to this work

#### Specialty section:

This article was submitted to Multiple Sclerosis and Neuroimmunology, a section of the journal Frontiers in Neurology

Received: 22 July 2019 Accepted: 30 October 2019 Published: 13 November 2019

#### Citation:

Jin H, Qu Y, Guo Z-N, Cui G-Z, Zhang F-L and Yang Y (2019) Primary Angiitis of the Central Nervous System Mimicking Glioblastoma: A Case Report and Literature Review. Front. Neurol. 10:1208. doi: 10.3389/fneur.2019.01208 and no other medical history. Her family had no hereditary diseases. The patient was a salesclerk in a bookstore. She never drank alcohol or smoked. A systemic examination was unremarkable. A neurological examination revealed motor aphasia, facial asymmetry, 2/5 strength in the right upper and lower extremities, and a positive right-sided Babinski reflex.

A brain MRI showed a tumor-like lesion with surrounding edema in subcortical of the left parietal lobe highly suggestive of glioma. The mass lesion demonstrated hypodensity on the brain MRI T1 image, hyperintensity on the MRI T2 image, and hypointensity on the fluid-attenuated inversion recovery (FLAIR) sequences. A gadolinium-enhanced MRI showed a solitary 2.8 cm  $\times$  2.6 cm  $\times$  4.1 cm irregular peripheral enhancement mass with a central non-enhancing area centered in the left parietal lobe (Figures 1A-D). Magnetic resonance angiography displayed mildly abnormal with no sign of vasculitis; slight narrowing was observed in the bilateral siphon carotid arteries, bilateral anterior cerebral arteries, and the M1 segment of the left middle cerebral artery. All of the preoperative laboratory findings were within the normal limits: white blood cells were 8.76  $\times$  10<sup>9</sup>/L (normal, 4.0–10.0), red blood cells were 3.93  $\times$  10<sup>12</sup>/L (normal, 3.5–5.1), hemoglobin was 116 g/L (normal, 115-150), and hematocrit was 0.361 (normal, 0.350-0.450). Electrolytes with glucose level, liver function test, arterial blood gas, renal function test, and thyroid function test were within the normal limits. The venereal disease research laboratory (VDRL) test was non-reactive. High-grade glioma was provisionally diagnosed and the patient underwent a mass resection. However, the histopathological examinations revealed a lymphocytic inflammatory infiltrate in the vessel walls and perivascular zones, and parts of the vessels demonstrated necrotic wall damage and contained hyaline microthrombi, consistent with central nervous system vasculitis (Figure 2). Immunohistochemical examinations showed negative staining for Ki-67, P53, GFAP, IDH1, R132H, 01igo-2, MBP, Map2, NeuN, Syn, and CD68. After surgery, the patient's consciousness deteriorated, and a postoperative MRI scan demonstrated flaky extensive perifocal edema that could not be explained by glioma (Figures 1E-H).

Once vasculitis was diagnosed, an evaluation of its secondary causes was pursued. Acute phase reactants, for example, the erythrocyte sedimentation rate (ESR) and C-reactive protein (CRP), and a complete blood count (CBC) were normal. Serum antineutrophil cytoplasmic antibody (ANCA), antinuclear antibodies (ANAs), anticardiolipin antibody (ACA), antidoublestranded DNA, rheumatoid factor (RF), cyclic citrullinated peptide (CCP), complement 3 and 4, immunoglobulin G (IgG), IgM, and IgA remained within the normal ranges. Whole-body fluorodeoxyglucose-PET (FDG-PET) and several serum tumor markers (CA724, CYFRA21-1, CEA, CA242, CA125, NSE, AFP, SCC, CA199, CA153, HCG) suggested no evidence of metastatic tumors. Lumbar puncture showed the patient's intracranial pressure was 390 cm H<sub>2</sub>O (normal range, 80-180) and a cerebrospinal fluid analysis identified lymphocytic predominant pleocytosis (64  $\times$  10<sup>6</sup> cells/L, local reference range, 0-8  $\times$   $10^{6}$ ), elevated protein (0.82 g/L, local reference range, 0.15-0.45), and normal glucose levels (3.40 mmol/L, normal range, 2.3–4.1). Other CSF findings included IgG (39.00 mg/L, normal range, 0–34), IgG index (3.63, normal < 0.85), IgG synthesis (151.2 mg/24 h, normal < 7.0), and oligoclonal bands (positive, normal negative). The results of cytologic studies and bacterial and viral cultures were all negative. Additional testing of the CSF and serum including antibodies in various paraneoplastic neurological syndromes, myelin basic protein (MBP), MBP antibody (MBP-Ab), myelin oligodendrocyte glycoprotein antibody (MOG-Ab), and aquaporin 4 antibody (AQP4-Ab) were all within the normal ranges. Further examinations revealed no evidence of metabolic, autoimmune, or infectious disorders, systemic vasculitis, or neoplastic malignancy. PACNS was diagnosed.

The patient was commenced on intravenous methylprednisolone 1 g daily, halved every 3 days and tapered over 12 days to prednisone 60 mg daily via oral administration with 2.5 mg/week reduction, and the treatment was maintained for approximately 6 months. A repeat brain MRI after 6 months of treatment showed that the lesion had nearly disappeared with the resolution of edema and mass effect (**Figures 1I-L**). At a 1 year follow-up, the patient could walk independently.

## DISCUSSION

Many inflammatory and infectious processes affect the central nervous system (CNS) and can simulate other neurosurgical pathologies (1). This report describes a peculiar case of histopathologically proven PACNS presenting a tumor-like lesion, which was initially misdiagnosed as malignant glioma, and surgical removal was done unnecessarily. This study also summarizes the imaging characteristics of tumor-like mass lesion PACNS to possibly avoid unnecessary surgical interventions.

PACNS, also known as primary central nervous system vasculitis (PCNSV), is a rare disorder resulting in idiopathic inflammation affecting the parenchymal and leptomeningeal vessels confined to the CNS (2). Secondary causes of vasculitis should be ruled out via thorough clinical and laboratory examinations (3). This disorder was first considered a distinct clinical entity in 1959 by Cravioto and Feigin (4). In 1988, Calabrese and Mallek systematically reported eight cases of this disease, named it PACNS, and proposed the preliminary clinical criteria for diagnosis (3). Supplementary clinical diagnoses were proposed by Birnbaum and Hellmann (5). In 2011, Hajj-Ali et al. proposed classification criteria based on clinical manifestations, imaging results, and pathological biopsy findings in brain tissue (6).

PACNS remains a rare disorder. A retrospective analysis of 163 cases from the Mayo Clinic (Rochester, MN, USA) over a 29 year period from 1983 to 2011 revealed that the average annual incidence rate of PACNS was 2.4 cases per 1 million personyears (7). The disease was more common in males. In the Mayo Clinic sample, the male-female ratio was  $\sim$ 0.8 to 1 (7). PACNS may occur at almost any age. Approximately 50% of patients are between 40 and 60 years old. The condition is very uncommon in children (8).

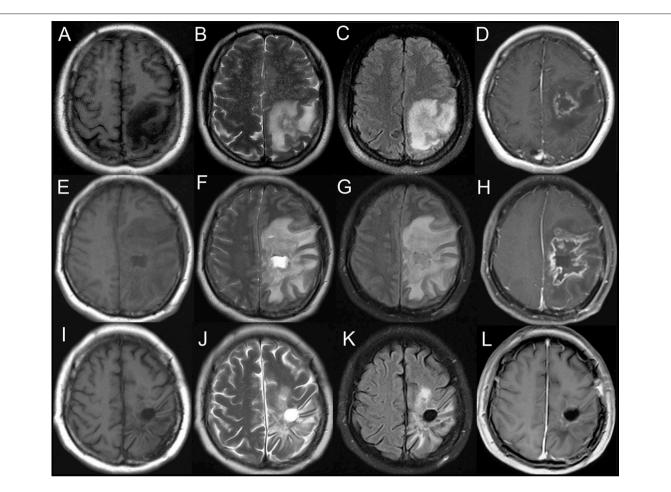

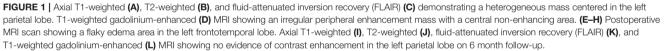

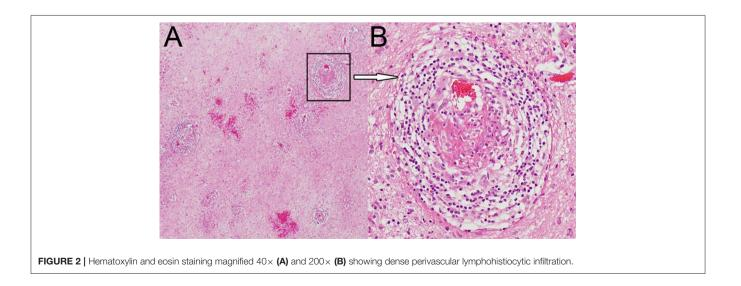

Major symptoms of PACNS at diagnosis are highly variable and non-specific, including headache (60%), altered cognition (50%), and focal neurologic deficits or stroke (for example, hemiparesis, ataxia, aphasia, dysarthria, and visual disturbances) (9, 10). These manifestations are also the initial symptoms in twothirds or more of cases. The onset may be abrupt but is usually gradual and progressive (8). Less common presenting symptoms include seizures, ataxia, coma, and cranial neuropathies (11).

The results of serum and CSF tests are usually normal, which mainly helps to exclude other possible causes of the symptoms (7). A minority of PACNS patients may have mildly elevated acute-phase reactants such as ESR and CPR (7, 12-14). A previous study reported that the clinical findings and outcomes in patients with elevated ESR did not differ from those with normal ESR (7). If other serological findings including ANCA, ANAs, ACA, antidouble-stranded DNA, RF, and complement 3 and 4 are obviously abnormal, secondary factors of vasculitis should be considered. CSF findings are necessary but are generally mild and non-specific. Changes typically consisted of lymphocytic pleocytosis, increased total protein concentrations, and normal glucose levels, parallel with the results of aseptic meningitis, and occasionally with the presence of oligoclonal bands and elevated IgG synthesis (7, 15). Infectious disorder, systemic vasculitides, and neoplastic malignancy were excluded in our patient according to her serum and CSF tests, but she was also part of a small group with positive oligoclonal bands and elevated IgG synthesis.

PACNS imaging methods can be divided into three categories based on the structures examined (16), of which MRI is the most common choice in practice (17). MRI findings of PACNS are sensitive but non-specific, and several studies have reported an MRI sensitivity  $\sim$ 90–100% (7, 14). A wide variety of brain MRI changes occur in PACNS, and 10 of the most common have been listed (18). Most PACNS symptoms present as multiple bilateral asymmetrical segmental inflammation of the small and medium vessels of the CNS (19). However, only 5% of PACNS cases present tumor-like mass lesions (2). One of the mechanisms of the formation of a mass lesion is a breakdown of the blood-brain barrier of the small vessels via the infiltration of inflammatory cells in the perivascular and parenchymal regions, resulting in a mass-mimicking enhanced lesion (20). Amyloid angiopathy may also play a part (21). In the present case, the postsurgical flaky extensive perifocal edema was thought to be associated with vascular and perivascular inflammatory changes.

The solitary tumor-like mass lesions of PACNS are rare, which usually show high signal intensity on T2 and heterogeneously enhancing signals on Gd-enhanced images (17, 22–26). Previously reported mass-forming PACNS cases in adults from 2000 to the present are summarized in the **Table 1**. Most PACNS lesions occur in the supratentorial subcortical and deep white matter similar to the present patient. However, Zhang et al. (20) reported that the first case of PACNS occurring in the cerebellum was initially misdiagnosed as a malignant glioma, and the mass was unnecessarily resected via a retrosigmoid approach. Lee et al. (26) reported another case that manifested as a suprasellar mass, the preoperative diagnosis of which was a malignant tumor. Another case of PACNS that mimicked a malignant brainstem neoplasm disseminating into the ventricles and cervical spinal cord was reported in 2008, unfortunately, the patient died of respiratory dysfunction 2 weeks later (31).

The present patient had a single, tumor-like enhancing lesion associated with extensive vasogenic edema on MR imaging. Conversely, PACNS presenting multiple lesions that also mimic aggressive multifocal cerebral neoplasm have been reported (26, 31–34). A retrospective study of 10 tumor-like PACNS cases in France found that the number of patients with single and multiple lesions was similar (4 and 3 patients, respectively) (35). The Mayo Clinic analysis showed that nearly 83% of the multiple lesions tended to be bilateral (7). Panchal et al. (33) and Michael et al. (36) reported cases in which all of the multiple lesions were confined to one cerebral hemisphere, while the other cerebral hemisphere, cerebellum, and brain stem were completely normal. After the initiation of appropriate therapy, both patients had rapid improvement clinically and on MR imaging.

Studies of the vessel lumen include digital subtraction cerebral angiography (DAS), MRA, computed tomography angiography (CTA), and transcranial doppler (TCD). The sensitivity of these methods is not high, but positive results can be used as evidence for suspected cases of PACNS. When the vessel diameter is <0.2 mm, DSA, currently the superior imaging technique, is often negative. When large blood vessels are involved, especially if the changes are present bilaterally and in multiple arteries, they often show alternating segments of stenosis, referred to as beading, and normal or dilated segments and arterial occlusions (8, 37, 38).

Differentiation between tumor-like PACNS lesions and actual CNS tumors is challenging because of similar MR patterns. The diagnosis is essential for medical intervention strategies because the treatment of these two types of diseases is completely different. If untreated, patients with PACNS will deteriorate rapidly. Early recognition and therapy may help improve outcomes in patients with PACNS. However, the current diagnostic methods lack specificity, and some seldom-used methods may help clinicians distinguish them.

MR spectroscopy may be very beneficial for the evaluation of patients presenting with tumefactive lesions of the CNS. Typical findings in glioma include high choline, low N-acetyl-aspartate (NAA) peaks, and high lactate levels (23). Elevated glutamate and/or glutamine peaks were observed in three case reports, the local accumulation of which was due to the breakdown of both neural and glial elements and the associated adjacent astrocytic response under inflammatory conditions (25, 33, 39). Elevation of these peaks may suggest an inflammatory etiology even if the imaging pattern is more consistent with a neoplastic disorder. Researchers also observed elevated choline/NAA ratios and lipid/lactate peaks to varying degrees. Nonspecific findings were observed in the degree of choline, NAA peaks, and lactate levels (20, 26, 33, 39). Furthermore, the fractional anisotropy (FA) values on DT imaging in a case reported in 2007 were very low in both the peripheral enhancing region and the central necrotic region, which tend to be high for tumors classified as high-grade gliomas (40, 41). This finding enabled us to eliminate a glioblastoma diagnosis and may develop into a new method of identification of PACNS after further study in a

References	Age at diagnosis (years) and gender	Clinical presentation	Laboratory findings	CSF analysis	Type of vasculitis	MRI brain results	Location	Treatment	Outcome
Molloy et al. (2)	43F	Reduced coordination and visuospatial disorientation with right inferior quadrantanopia	Not mentioned	Not mentioned	Lymphocytic	A large contrast enhancing mass with edema and local mass effect	The left parietal lobe	Surgical removal, glucocorticoids, and mycophenolate mofetil	No recurrence on 2 <sup>-</sup> month follow up
Lee et al. (26)	24M	Seizure	Not mentioned	Not mentioned	Lymphocytic	High signal on T2, low signal on T1, increased ADC, normal angiogram	The left frontal lobe	Corticosteroids and lesionectomy	Disappeared multiple-enhancing lesions on 8.1 year follow up
Lee et al. (26)	37F	Sleeping tendency, poor oral intake, and decreased verbal output	Not mentioned	Not mentioned	Lymphocytic	2.3 cm enhancing mass with edema, decreased ADC, MCA M1 occlusion, and left distal ICA stenosis on angiogram		Cyclophosphamide and corticosteroids	Decreased size on 1 year follow up
You et al. (27)	35F	Headache and left- sided weakness	Normal	Increased total protein: 170 mg/dl; MBP 2.23 nmol/l; increased IgG in CSF index 20.5 mg/dl		A tumor-like mass with edema and enhancement	The right parietal lobe	Subtotal resection, prednisolone, and cyclophosphamide	Neurological symptoms disappeared on 6 week follow up
Tanei et al. (24)	60M	Slight disorientation, left hemiparesis, and motor aphasia	Normal	Normal	Granulomatous	A slightly enhanced mass lesion with surrounding edema	The right parietal lobe	Surgical removal only	Improvement with no new lesions on 6 month follow up
Muccio et al. (25)	46F	Progressive confusion, headache, dizziness, and nystagmus	Not mentioned	Not mentioned	Lymphocytic	Increased signal on FLAIR, low signal on T1, and signal intensification with contrast	The right tempora lobe	l Steroids	Regression of the lesion on 3 month follow up
Pizzanelli et al. (28)	50F	Speech disorder, headache, and apathy	Not mentioned	Not mentioned	Lymphocytic	Mixed hyperintensity on T2 with conspicuous edema	The left frontal lobe	Surgical removal, steroids, and cyclophosphamide	Recurrence after one year and 5 months
Killeen et al. (29)	51M	Headache and left homonymous hemianopia	Normal	Mononuclear pleocytosis: 58/L elevated protein: 1400 mg/L	Lymphohistiocytic	Extensive perifocal edema, ring-enhancing and central necrotic mass on MRI	The white matter adjacent to the posterior horn of the right lateral ventricle	Oral prednisolone and cyclophosphamide	Suffered no recurrence on 4 year follow up
Kim et al. (22)	20F	Right facial focal motor seizures	Elevated CRP: 9.80 mg/dL	Not mentioned	Lymphocytic	High signal intensity on T2 and heterogeneous enhancement with contrast	The left posterior frontal area	Surgical removal	No new lesions on 3 year follow up
Sun et al. (30)	42M	Headache, convulsions, and aphasia	Not mentioned	Normal	Lymphocytic	A tumor-like mass with edema and high signal intensity on FLAIR	The left frontotemporal lobe	Surgical removal, methylprednisolone, and subsequent oral prednisolone	Only aphasia on 1 year follow up

(Continued)

Tumor-Like Mass Lesion PACNS

TABLE 1   Continued	ed								
References	Age at diagnosis Clinical (years) and present gender	Clinical presentation	Laboratory findings	CSF analysis	Type of vasculitis	MRI brain results	Location	Treatment	Outcome
Zhu et al. (17)	22 M	Jacksonian epilepsy and weakness in right thumb	Elevated CRP: 10.52 mg/L; elevated ESR: 22 mm/h; ANCA, ANA, and RF (-)	Elevated protein: 0.85g/L	Lymphocytic	Hypodensity on T1, hyperintensity on T2, no enhanced signal on Gd-enhanced image, and mild hyperintensity on FLAIR		The left temporal Methylprednisolone and subsequent oral prednisone	Most symptoms were relieved on 50 day follow up
Zhu et al. (17)	31M	Recurrent Elevated CRP: unconsciousness, right 11.78 mg/L; limb convulsions, elevated ESR: aconuresis or 18 mm/h ANC encopresis, headache, ANA, and RF ( and nausea	Elevated CRP: 11.78 mg/L; elevated ESR: 18 mm/h ANCA, ANA, and RF (-)	Slightly elevated protein: 0.48 g/L	Lymphocytic	Mixed hyperintensity on The left temporal Methylpredhisolone T1 and T2, hyperintensity lobe and subsequent oral on FLAIR, and DM and Gd-enhanced images	The left temporal lobe	Methylprednisolone and subsequent oral prednisone	Only mild memory impairment remained without adverse events on 7 month follow up
Zhang et al. (20)	35F	Severe headache and gait disturbances	Not mentioned	mentioned Not mentioned	Lymphocytic	A tumor-like mass with edema	The left cerebellum	Corticosteroids	Recovered well without residual deficits on 3 month follow up

limited group of patients (39). Some cases also revealed changes in perfusion MR imaging and CT, even so other studies also described their potential usefulness for diagnosis of vasculitis. When conventional MR imaging and angiography are normal, perfusion imaging may provide information related to focal perfusion abnormality (25, 26).

Advances in imaging such as high resolution magnetic resonance imaging (HR-MRI) provide information regarding the vessel lumen and vessel walls, particularly the wall structure of the intracranial blood vessels, which cannot be obtained by luminal imaging (16, 42). Thickening of large vessels and extramural enhancement revealed by HR-MRI may be more specific for the diagnosis of PACNS (43) that is not always seen in neoplastic disorders of the CNS. Although to define specificity and the role of HR-MRI in the diagnostic process, further studies of inflammatory and non-inflammatory vascular disorders are needed (6), HR-MRI can also be used to distinguish tumor-like lesion PACNS and high-grade glioma.

To date, brain biopsy remains the gold standard for the diagnosis of PACNS. Special stains and cultures of pathologic samples are essential to confirm that the lesions do not represent a secondary form of vasculitis. Immunohistochemistry and molecular analysis of T-cell and B-cell clonality should also be considered to exclude CNS lymphoma, a common mimic of PACNS (6, 15). Histological findings in PACNS commonly include a lymphocytic inflammatory reaction with variable numbers of plasma cells, histiocytes, neutrophils, and eosinophils (11). A study showed that 89% of PACNS patients with tumor-like lesions presented lymphocytic patterns, similar to other PACNS subtypes. Granulomatous patterns were next, accounting for approximately 14% (35). Unfortunately, immunohistochemistry and molecular analysis of T-cell and Bcell clonality was not completed in our patient because our neurosurgeons did not doubt the diagnosis of the patient's glioma before surgery. Although glucocorticoid therapy was effective cannot exclude CNS lymphoma, hypermetabolic lesions of the CNS were not found in FDG-PET (44), so CNS lymphoma can also be excluded. Tumefactive demylanting lesions (TDLs), another common mimic of PACNS also need pathologic examination to distinguish. For our patient, according to initial the MRI appearance, TDLs should be considered. It is histological examination that help us to make a clear diagnosis (45).

Of note, after the initiation of therapy, there was a rapid improvement both clinically and on MR imaging in the present case. However, an analysis revealed that for tumor-like PACNS patients, outcomes were favorable in cases involving a combination of glucocorticoids and cyclophosphamide compared to those treated with glucocorticoids alone (35).

## CONCLUSIONS

Tumor-like PACNS cases are rare. Such patients are often misdiagnosed with high-grade gliomas because of T1-weighted low signal intensity, T2-weighted high signal intensity, gadolinium enhancement, and significant edema and mass effect. Preoperative radiological evaluation may not always directly provide the exact diagnosis. Brain biopsy is the gold standard diagnosis, but this is an invasive test accompanied with a small but significant risk of serious complications. Imaging procedures may be a key part of the workup of patients with PACNS. Some uncommonly used methods such as MR spectroscopy may help clinicians distinguish PACNS from its mimics. Furthermore, early combined therapy with aggressive immunosuppressants and steroids may help improve outcomes in PACNS patients.

## **ETHICS STATEMENT**

This study was carried out in accordance with the recommendations of the Human and Research Ethics committees of the First Hospital of Jilin University with written informed consent from the patient. The patient gave

## REFERENCES

- Rapalino O, Mullins ME. Intracranial infectious and inflammatory diseases presenting as neurosurgical pathologies. *Neurosurgery*. (2017) 81:10–28. doi: 10.1093/neuros/nyx201
- Molloy ES, Singhal AB, Calabrese LH. Tumour-like mass lesion: an underrecognised presentation of primary angiitis of the central nervous system. *Ann Rheum Dis.* (2008) 67:1732–5. doi: 10.1136/ard.2008.096800
- Calabrese LH, Mallek JA. Primary angiitis of the central nervous system. Report of 8 new cases, review of the literature, and proposal for diagnostic criteria. *Medicine*. (1988) 67:20–39. doi: 10.1097/00005792-198801000-00002
- Cravioto H, Feigin I. Noninfectious granulomatous angiitis with a predilection for the nervous system. *Neurology*. (1959) 9:599–609. doi: 10.1212/WNL.9.9.599
- 5. Birnbaum J, Hellmann DB. Primary angiitis of the central nervous system. *Arch Neurol.* (2009) 66:704–9. doi: 10.1001/archneurol.2009.76
- Hajj-Ali RA, Singhal AB, Benseler S, Molloy E, Calabrese LH. Primary angiitis of the CNS. *Lancet Neurol.* (2011) 10:561–72. doi: 10.1016/S1474-4422(11)70081-3
- Salvarani C, Brown RD Jr, Christianson T, Miller DV, Giannini C, Huston J, III, et al. An update of the Mayo Clinic cohort of patients with adult primary central nervous system vasculitis: description of 163 patients. *Medicine*. (2015) 94:e738. doi: 10.1097/MD.00000000000738
- Giannini C, Salvarani C, Hunder G, Brown RD. Primary central nervous system vasculitis: pathology and mechanisms. *Acta Neuropathol.* (2012) 123:759–72. doi: 10.1007/s00401-012-0973-9
- 9. Kraemer M, Berlit P. Primary central nervous system vasculitis: clinical experiences with 21 new European cases. *Rheumatol Int.* (2011) 31:463–72. doi: 10.1007/s00296-009-1312-x
- Berlit P, Kraemer M. Cerebral vasculitis in adults: what are the steps in order to establish the diagnosis? Red flags and pitfalls. *Clin Exp Immunol.* (2014) 175:419–24. doi: 10.1111/cei.12221
- Hajj-Ali RA, Calabrese LH. Diagnosis and classification of central nervous system vasculitis. J Autoimmun. (2014) 48–49:149–52. doi: 10.1016/j.jaut.2014.01.007
- Salvarani C, Brown RD Jr, Calamia KT, Christianson TJ, Weigand SD, Miller DV, et al. Primary central nervous system vasculitis: analysis of 101 patients. *Ann Neurol.* (2007) 62:442–51. doi: 10.1002/ana.21226
- Salvarani C, Brown RD, Hunder GG. Adult primary central nervous system vasculitis. Lancet. (2012) 380:767–77. doi: 10.1016/S0140-6736(12)60069-5
- 14. de Boysson H, Zuber M, Naggara O, Neau JP, Gray F, Bousser MG, et al. Primary angiitis of the central nervous system: description of the first fiftytwo adults enrolled in the French cohort of patients with primary vasculitis of the central nervous system. *Arthritis Rheumatol.* (2014) 66:1315–26. doi: 10.1002/art.38340

written informed consent in accordance with the Declaration of Helsinki. Written informed consent was obtained from the patient for the publication of this case report. The protocol was approved by the Human and Research Ethics committees of the First Hospital of Jilin University.

## **AUTHOR CONTRIBUTIONS**

HJ, YQ, and F-LZ: drafted the manuscript. YQ: acquisition of data. HJ, Z-NG, G-ZC, and F-LZ: analysis or interpretation of data. YY: study concept and design.

## **FUNDING**

This project was supported by the National Key R&D Program of China (2016YFC1301600) and JLUSTIRT (2017TD-12) to YY.

- Hajj-Ali RA, Calabrese LH. Primary angiitis of the central nervous system. Autoimmun Rev. (2013) 12:463–6. doi: 10.1016/j.autrev.2012.08.004
- Gomes LJ. The role of imaging in the diagnosis of central nervous system vasculitis. *Curr Allergy Asthma Rep.* (2010) 10:163–70. doi: 10.1007/s11882-010-0102-6
- Zhu DS, Yang XL, Lv HH, Bai CG, Yang PP, Li ZZ, et al. Seizure syndrome as a first manifestation of solitary tumor-like mass lesion of PACNS: Two case reports. *Medicine*. (2017) 96:e6018. doi: 10.1097/MD.000000000006018
- Powers WJ. Primary angiitis of the central nervous system: diagnostic criteria. Neurol Clin. (2015) 33:515–26. doi: 10.1016/j.ncl.2014.12.004
- Campi A, Benndorf G, Filippi M, Reganati P, Martinelli V, Terreni MR. Primary angiitis of the central nervous system: serial MRI of brain and spinal cord. *Neuroradiology*. (2001) 43:599–607. doi: 10.1007/s002340100561
- Zhang G, Yang C, Chang J, Yuan X, Bai Y, Niu J, et al. Primary angiitis of the central nervous system mimicking a cerebellar tumor. *Br J Neurosurg.* (2018) 14:1–3. doi: 10.1080/02688697.2018.1464122
- Tamargo RJ, Connolly ES, McKhann GM, Khandji A, Chang Y, Libien J, et al. Clinicopathological review: primary angiitis of the central nervous system in association with cerebral amyloid angiopathy. *Neurosurgery*. (2003) 53:136–43. doi: 10.1227/01.NEU.0000068864.20655.31
- Kim SI, Kim SH, Cho HJ, Kim H, Chung CK, Choi SH, et al. Mass-forming primary angiitis of central nervous system with Rosai-Dorfmann diseaselike massive histiocytosis with emperipolesis. *Pathol Int.* (2015) 65:420–5. doi: 10.1111/pin.12317
- Gan C, Maingard J, Giles L, Phal PM, Tan KM. Primary angiitis of the central nervous system presenting as a mass lesion. J Clin Neurosci. (2015) 22:1528–31. doi: 10.1016/j.jocn.2015.03.030
- Tanei T, Nakahara N, Takebayashi S, Ito M, Hashizume Y, Wakabayashi T. Primary angiitis of the central nervous system mimicking tumor-like lesion-case report. *Neurol Med Chir.* (2011) 51:56–9. doi: 10.2176/nmc.51.56
- Muccio CF, Di Blasi A, Esposito G, Brunese L, D'Arco F, Caranci F. Perfusion and spectroscopy magnetic resonance imaging in a case of lymphocytic vasculitis mimicking brain tumor. *Pol J Radiol.* (2013) 78:66–9. doi: 10.12659/PJR.884011
- Lee Y, Kim JH, Kim E, Park SH, Yim YJ, Sohn CH, et al. Tumor-mimicking primary angiitis of the central nervous system: initial and follow-up MR features. *Neuroradiology*. (2009) 51:651–9. doi: 10.1007/s00234-009-0546-3
- You G, Yan W, Zhang W, Li S, Li G, Jiang T. Isolated angiitis of the central nervous system with tumor-like lesion, mimicking brain malignant glioma: a case report and review of the literature. *World J Surg Oncol.* (2011) 9:97. doi: 10.1186/1477-7819-9-97
- Pizzanelli C, Tavoni A, Pelliccia V, Catarsi E, Pesaresi I, Caltran E, et al. Multiple life-threatening relapses in a woman with primary angiitis of the central nervous system mimicking brain tumour: a case report. *Clin Exp Rheumatol.* (2014) 32(Suppl. 82):S143–4.

- Killeen T, Jucker D, Went P, Muthurajah V, Woon K, Cesnulis E, et al. Solitary tumour-like mass lesions of the central nervous system: primary angiitis of the CNS and inflammatory pseudotumour. *Clin Neurol Neurosurg.* (2015) 135:34–7. doi: 10.1016/j.clineuro.2015. 05.008
- Sun LI, Zhu L, Zhao T, Wang D, Ma D, Zhang R, et al. A rare case of tumormimicking primary angiitis of the central nervous system. *Mol Clin Oncol.* (2016) 4:827–9. doi: 10.3892/mco.2016.784
- Nabika S, Kiya K, Satoh H, Mizoue T, Araki H, Oshita J, et al. Primary angiitis of the central nervous system mimicking dissemination from brainstem neoplasm: a case report. *Surg Neurol.* (2008) 70:182–5. doi: 10.1016/j.surneu.2007.05.008
- Krummert B, Scherer K, Whitley J, Sirelkhatim A, Panda M. A rare cause of seizure masquerading as neoplasm. *BMJ Case Rep.* (2010) 2010:bcr0720103133. doi: 10.1136/bcr.07.2010.3133
- Panchal NJ, Niku S, Imbesi SG. Lymphocytic vasculitis mimicking aggressive multifocal cerebral neoplasm: mr imaging and MR spectroscopic appearance. *Am J Neuroradiol.* (2005) 26:642–5.
- 34. Ishikawa E, Tsuboi K, Takano S, Kimura H, Aoki T, Mashiko R, et al. Primary cerebral angiitis containing marked xanthoma cells with massive intraparenchymal involvement-case report. *Neurol Med Chir.* (2005) 45:156– 60. doi: 10.2176/nmc.45.156
- de Boysson H, Boulouis G, Dequatre N, Godard S, Neel A, Arquizan C, et al. Tumor-like presentation of primary angiitis of the central nervous system. *Stroke.* (2016) 47:2401–4. doi: 10.1161/STROKEAHA.116.013917
- Ho MG, Chai W, Vinters HV, Hathout G, Mishra S, Yim C, et al. Unilateral hemispheric primary angiitis of the central nervous system. J Neurol. (2011) 258:1714–6. doi: 10.1007/s00415-011-5993-1
- Zuccoli G, Pipitone N, Haldipur A, Brown RD, Jr, Hunder G, Salvarani C. Imaging findings in primary central nervous system vasculitis. *Clin Exp Rheumatol.* (2011) 29(Suppl. 64):S104–9.
- Bai HX, Zou Y, Lee AM, Lancaster E, Yang L. Diagnostic value and safety of brain biopsy in patients with cryptogenic neurological disease: a systematic review and meta-analysis of 831 cases. *Neurosurgery.* (2015) 77:283–95. doi: 10.1227/NEU.0000000000 000756
- 39. Beppu T, Inoue T, Nishimoto H, Nakamura S, Nakazato Y, Ogasawara K, et al. Primary granulomatous angiitis of the central nervous system: findings

of magnetic resonance spectroscopy and fractional anisotropy in diffusion tensor imaging prior to surgery. Case report. *J Neurosurg*. (2007) 107:873–7. doi: 10.3171/jns.2007.107.4.873

- Beppu T, Inoue T, Shibata Y, Kurose A, Arai H, Ogasawara K, et al. Measurement of fractional anisotropy using diffusion tensor MRI in supratentorial astrocytic tumors. *J Neurooncol.* (2003) 63:109–16. doi: 10.1023/a:1023977520909
- Goebell E, Paustenbach S, Vaeterlein O, Ding XQ, Heese O, Fiehler J, et al. Low-grade and anaplastic gliomas: differences in architecture evaluated with diffusion-tensor MR imaging. *Radiology*. (2006) 239:217–22. doi: 10.1148/radiol.2383050059
- Swartz RH, Bhuta SS, Farb RI, Agid R, Willinsky RA, Terbrugge KG, et al. Intracranial arterial wall imaging using high-resolution 3-tesla contrast-enhanced MRI. *Neurology*. (2009) 72:627–34. doi: 10.1212/01.wnl.0000342470.69739.b3
- Noh HJ, Choi JW, Kim JP, Moon GJ, Bang OY. Role of highresolution magnetic resonance imaging in the diagnosis of primary angiitis of the central nervous system. J Clin Neurol. (2014) 10:267–71. doi: 10.3988/jcn.2014.10.3.267
- Zou Y, Tong J, Leng H, Jiang J, Pan M, Chen Z. Diagnostic value of using 18F-FDG PET and PET/CT in immunocompetent patients with primary central nervous system lymphoma: a systematic review and meta-analysis. Oncotarget. (2017) 8:41518–28. doi: 10.18632/oncotarget.17456
- Tan HM, Chan LL, Chuah KL, Goh NS, Tang KK. Monophasic, solitary tumefactive demyelinating lesion: neuroimaging features and neuropathological diagnosis. *Br J Radiol.* (2004) 77:153–6. doi: 10.1259/bjr/26682607

**Conflict of Interest:** The authors declare that the research was conducted in the absence of any commercial or financial relationships that could be construed as a potential conflict of interest.

Copyright © 2019 Jin, Qu, Guo, Cui, Zhang and Yang. This is an open-access article distributed under the terms of the Creative Commons Attribution License (CC BY). The use, distribution or reproduction in other forums is permitted, provided the original author(s) and the copyright owner(s) are credited and that the original publication in this journal is cited, in accordance with accepted academic practice. No use, distribution or reproduction is permitted which does not comply with these terms.