



Formation and activity of NLRP3 inflammasome and histopathological changes in the lung of corpses with COVID-19

Morteza Gholaminejhad^{1,2} · Mehdi Forouzesheh¹ · Babak Ebrahimi² · Seyed Amirhosein Mahdavi¹ · Seyed Davood Mirtorabi¹ · Amirreza Liaghat³ · Seyed Jalil Monabati¹ · Muhammad Obaid Hamza⁴ · Gholamreza Hassanzadeh^{1,2,5}

Received: 11 December 2021 / Accepted: 2 September 2022
© The Author(s), under exclusive licence to Springer Nature B.V. 2022

Abstract

COVID-19 is a contagious disease that attacks many organs but the lungs are the main organs affected. The inflammasome activation results in the exacerbation of inflammatory response in infectious disease. The aim of this study is to investigate the formation and activity of the NLRP3 inflammasome complex and the histopathological changes caused by the coronavirus in the lung of deceased persons with COVID-19. In total, 10 corpses; 5 corpses with no history of any infectious diseases and COVID-19 and 5 corpses with the cause of death of COVID-19 were included in this study. Lung tissue samples were harvested during autopsy under safe conditions. Fresh tissues in each group were used to measure the genes expression and proteins level of NLRP3, ASC, Caspase-1, IL-1 β , IL-6 and TNF- α and a routine hematoxylin and eosin staining was performed for histological assessment. Data are represented as the means \pm SD. Statistical significance difference was accepted at a p-value less than 5%. The NLRP3, ASC, Caspase-1, IL-1 β , IL-6 and TNF- α genes expression and proteins level were elevated in the lung of the COVID-19 group in comparison with the control group. Histological findings presented the increasing number of polymorphonuclear leukocytes, macrophages and also pulmonary fibrosis in the lungs of corpses with the cause of death of COVID-19. High expression of NLRP3 inflammasome components and its relation with the pathophysiology of the coronavirus-infected lung suggested that targeting the NLRP3 inflammasome could be helpful in achieving a more effective treatment in patients with COVID-19.

Keywords COVID-19 · NLRP3 · Inflammasome · Lung · Histopathology · Coronavirus

Introduction

It was late in December 2019 that the first cases of COVID-19 appeared in Wu et al. (2020). Up to April 2021, there have been 127 million cases of COVID-19 and more than 2.79 million deaths. The disease is very contagious and it also attacks many organs in the body (Anderson et al. 2020; Larsen et al. 2020). Lungs are the main organs that get involved and show changes in CT scan both in symptomatic and asymptomatic patients (Pan et al. 2020). Alveolar epithelial cells are the main injury site in the lungs in COVID-19 disease (Li and Ma 2020). Observation of pathological findings revealed the presence of exudative inflammation occurring in the early phase of COVID-19 pneumonia (Gallesi et al. 2020). A lung CT scan is the gold standard diagnostic tool for lung complications (Buonsenso et al. 2020). Unfortunately, we still don't have an effective drug to cure patients with COVID-19 (Brown et al. 2021). It has been

This manuscript is part of topical contents: Viral Infection and Pathogenesis

✉ Gholamreza Hassanzadeh
hassanzadeh@tums.ac.ir

- ¹ Legal Medicine Research Center, Legal Medicine Organization, Tehran, Iran
- ² Department of Anatomy, School of Medicine, Tehran University of Medical Sciences, Tehran, Iran
- ³ Legal Medicine Research Center, Legal Medicine Organization, Mashhad, Iran
- ⁴ Department of Medical Laboratory Techniques, College of Medical Technical, Al-Farahidi University, Baghdad, Iraq
- ⁵ Department of Neuroscience and Addiction Studies, School of Advanced Technologies in Medicine, Tehran University of Medical Sciences, Tehran, Iran

shown that the virus can enter host cells through the ACE2 receptor and cause cell involvement (Ni et al. 2020). The presence of the virus in the body leads to sepsis and the creation of a cytokine storm, eventually leading to the failure of organs such as the lungs as the main hosts of the virus (Mangalmurti and Hunter 2020). This cytokine storm has been thought to be the main reason for mortality in COVID-19 patients (Cron 2021). Inflammasomes are protein complexes that initiate and advance the inflammatory cascade. The NLRP3 (NOD-, LRR- and pyrin domain-containing protein 3) inflammasome is the most well-known type of inflammasome and consists of the NLRP3 scaffold, the ASC (the adaptor molecule apoptosis-associated speck-like protein containing a CARD) adaptor, and caspase-1 (Gholaminejad et al. 2022). Inflammasomes recognize damage signals and a diverse range of viruses, bacteria, stress that result in activation of caspase-1, which subsequently changes pro-interleukin 1 β and pro-interleukin 18 into their active form and cause pyroptosis (a form of cell death) (Schroder and Tschopp 2010; Strowig et al. 2012; Zoete et al. 2014; Guo et al. 2015; Mohammed et al. 2020; Ijaz et al. 2020). These inflammasome actions result in the exacerbation of inflammatory response in infectious disease (Rodrigues et al. 2021). There are still many questions about coronavirus that we do not have answers to. Getting to know more and more about the pathogenic process of the virus is needed to end the nightmare that it caused. Accordingly, this study was designed to investigate the formation and activity of the NLRP3 inflammasome complex and the histopathological changes caused by the coronavirus in the lung of deceased persons with COVID-19.

Materials and methods

Study design

In total, 10 corpses; 5 corpses with no history of any infectious diseases and COVID-19 (Control group, mean age 41 years, range between 34 and 50) and 5 corpses with the cause of death of COVID-19 (COVID-19 group, mean age 56 years, range between 49 and 61) that coronavirus infection was confirmed by positive Real-time PCR and/or CT scan at the Hospitals, were included in this study. These corpses were brought to the Legal Medicine Organization of Tehran Province (Kahrizak, Tehran, Iran). The tissue sampling time was less than 10 h after death. Lung tissue samples were harvested during autopsy under safe conditions. The samples were harvested from the peripheral area of the lungs. The fresh specimens were put in the liquid nitrogen storage tank and then were moved to a -80 freezer and stored until the next molecular tests. The specimens for the

Table 1 Primer sequences and product size (base pair = bp)

		sequence	product size (bp)
NLRP3	Forward	GGAGTGGATGGGTTTACTGGAG	165
	Reverse	CGTGTGTAGCGTTTGTGAGG	
PYCARD (ASC)	Forward	CGTTGAGTGGCTGCTGGATG	95
	Reverse	GCATCTTGCTTGGGTTGGTG	
Caspase-1	Forward	CCAGCTATGCCACATCCTC	201
	Reverse	TGTGATGTCAACCTCAGCTCC	
IL-1 β	Forward	CAGAAGTACCTGAGCTCGCC	153
	Reverse	AGATTCGTAGCTGGATGCCG	
IL-6	Forward	CTTCGGTCCAGTTGCCTTCT	169
	Reverse	GATGCCGTCGAGGATGTACC	
TNF- α	Forward	CTCTTCTGCCTGCTGCACTTTG	135
	Reverse	ATGGGCTACAGGCTTGCACTC	
GAPDH	Forward	GTGGTCTCCTCTGACTTCAAC	97
	Reverse	GGAAATGAGGCTTGACAAAGTGG	

histopathological test were put in the formaldehyde solution 4% for histological staining. The personal information of all the corpses was preserved and the samples were determined with a special code. This study was approved (ethical code: IR.LMO.REC.1399.055) by the Research Ethics Committee of the legal Medicine Organization, Islamic Republic of Iran (Biomedical Research Ethics Committee).

Real-time polymerase chain reaction (real-time PCR)

Fresh lung tissues from corpses in each group were used to measure the gene expression of NLRP3, ASC, Caspase-1, IL-1 β , IL-6 and TNF- α . Total RNA was extracted from lung tissue (n=5 per group, 3-replica) with Trizol reagent according to the manufacturer's instructions (Ribo-ExTM LS, GeneAll, Korea). BioFactTM RT (South Korea) Synthesis Kit was used for reverse transcription of total extracted RNA to obtain cDNA. Real-time PCR was performed using the reaction mixture contained 5 μ l SYBR Green Master Mix (BioFact, South Korea), 0.8 μ l primers (Forward+ Reverse), 0.8 μ l cDNA and 3.4 μ l RNase Free dH₂O (Invitrogen) in a Real-time PCR instrument (QIAGEN Rotor-Gene, Germany). Samples were incubated at 95 $^{\circ}$ C for 10 min for initial denaturation and enzyme activation. Then the following three steps were done: denaturation, at 95 $^{\circ}$ C for 15 s; annealing, at 59–61 $^{\circ}$ C for 25 s; extension and fluorescence acquiring, at 72 $^{\circ}$ C for 30 s. The 2^{- $\Delta\Delta$ Ct} method was applied for the relative quantification of data and normalization of GAPDH as housekeeping. The obtained data were represented as fold change gene expression compared to the control group. Primer sequences are listed in Table 1.

Enzyme-linked immunosorbent assay (ELISA)

To determine the protein level of NLRP3, ASC, Caspase-1, IL-1 β , IL-6 and TNF- α , the ELISA technique was performed. Briefly, the fresh lung tissue (n=5 per group, 3-replica) was homogenized and was used for the analysis of the protein levels using human ELISA kits (NLRP3, MBS917009, MyBioSource, USA; ASC, CSB-EL019114HU, CUSA-BIO, USA; Caspase-1, MBS264676, MyBioSource, USA; IL-1 β , 850.006.096, Diaclone, France; IL-6, 950.030.096, Diaclone, France; TNF- α , 950.090.096, Diaclone, France). According to each company's protocol, the experiments were done.

Histological study

Lung specimens were fixed in formaldehyde solution 4%, buffered, pH 6.9 (Merck, Germany). Lung tissue samples were dehydrated and were embedded in paraffin (Merck, Germany) and sectioned into 5 μ m thickness slices with 25 μ m intervals. A usual hematoxylin and eosin (H&E) staining was performed for histological assessment. Five sections from each corpse were used for evaluations. Two histopathologists, blinded to the groups, evaluated the sections. The sections were visible under a light microscope (LABOMED, Labo America, Inc. USA). A digital camera (LABOMED, USA) was used to take histophotographs. Total histopathological scoring was done according to the following parameters: hemorrhage, thickened wall, inflammatory cells infiltration, and fibrotic changes with a score of None = 0, Mild = 1, Moderate = 2, and Severe = 3 (Gibson-Corley et al. 2013).

Statistical analysis

Statistical analyses were carried out by GraphPad Prism (version 8.0.0 for Windows, GraphPad Software, San Diego, California USA). We used the t-test for two-group comparisons. Data were represented as the means \pm SD. statistical significance difference was accepted in a p-value less than 5%.

Results

Gene expression of NLRP3 inflammasome components and inflammatory cytokines increased in the lung of the COVID-19 group

In the present study, we evaluated the level of NLRP3, ASC, Caspase-1, IL-1 β , IL-6 and TNF- α gene expression by Real-time PCR test. The level of NLRP3 gene expression

in the lung significantly increased as compared to the Control group ($p < 0.0001$). There was a significant difference between the COVID-19 group and the Control group in the level of ASC gene expression ($p = 0.002$). Compared with the Control group, the level of Caspase-1 was statistically increased in the COVID-19 group ($p < 0.0001$). Similar results were obtained in the Real-time PCR analysis, where the expression of IL-1 β and IL-6 genes significantly raised in the COVID-19 group in comparison to the Control group ($p = 0.0012$ and $p < 0.0001$ respectively). Following the Coronavirus disease, the level of TNF- α gene expression in the lung meaningfully raised as compared to the Control group ($p < 0.0001$) (Fig. 1).

The protein level of NLRP3 inflammasome components and inflammatory cytokines increased in the lung of the COVID-19 group

To determine and compare the role of the inflammatory cascade in the lung of COVID-19 and control groups, the level of NLRP3, ASC, Caspase-1, IL-1 β , IL-6 and TNF- α proteins level was examined, via ELISA test. There was a significant difference between the COVID-19 group and the Control group in the level of NLRP3 protein level ($p < 0.0001$). The findings of the present study indicated a significant difference in the level of ASC protein level between the two groups ($p = 0.0014$). COVID-19 caused a meaningful increase in the level of Caspase-1 protein level as compared to the Control group ($p < 0.0001$). Similar results were obtained in the ELISA analysis, where the level of IL-1 β and IL-6 proteins significantly raised in the COVID-19 group in comparison to the Control group ($p < 0.0001$ and $p < 0.0001$ respectively). Following the Coronavirus disease, the level of TNF- α protein in the lung significantly increased as compared to the Control group ($p < 0.0001$) (Fig. 2).

Histopathological changes were observed in the lung of the COVID-19 group

Histological findings of the present study showed an increase in the number of macrophages in the COVID-19 group (Fig. 3f,h,i), and also a higher density of PMNs infiltration was observed in this group (Fig. 3f,h,i) as compared to the Control group (Fig. 3a,b,c). The results revealed that COVID-19 is characterized by the loss of alveolar structures, and high-grade hemorrhage can be seen between the alveoli (Fig. 3f,g,i). The alteration in the structure of alveoli can cause the loss of type II alveolar epithelial cells, which leads to the disturbance of surfactant production. Injury and inflammation of the arterioles, venules or alveolar septal are the main reasons for hemorrhage in the alveoli. Thickened inter-alveolar septa with a high number

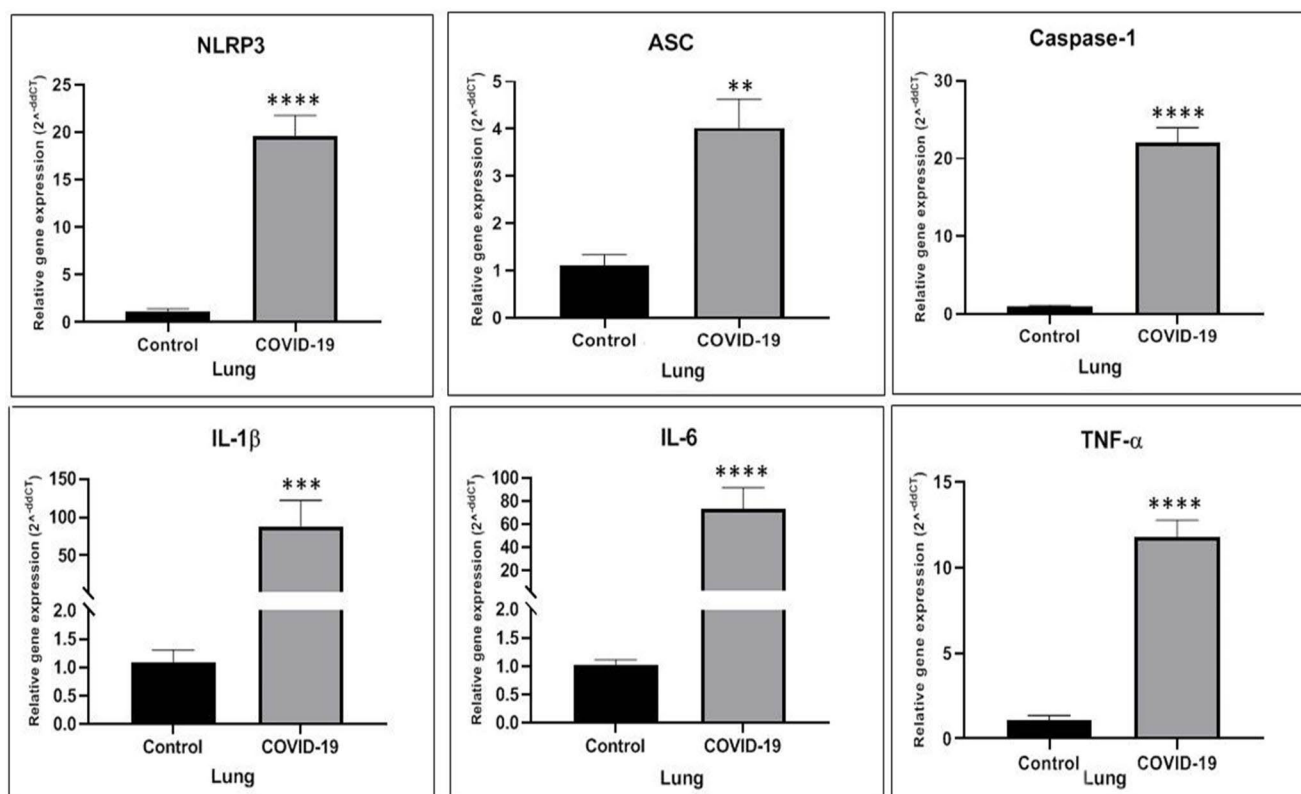

Fig. 1 The NLRP3, ASC, Caspase-1, IL-1 β , IL-6 and TNF- α genes expression elevated in the lung of COVID-19 group in comparison to the Control group. * $p < 0.05$ compared to the Control group, ** $p < 0.01$ compared to the Control group, *** $p < 0.001$ compared to the Control group and **** $p < 0.0001$ compared to the Control group (N = 5 per group, 3 replicates)

of fibroblasts showed fibrotic lung changes (Fig. 3f,h,i) that may lead to blood clots and infections of the lung. Congestion and dilated vessels with lots of blood cells (Fig. 3 g) were observed in the COVID-19 group as compared to the Control group. The total histopathological score was meaningfully higher in the COVID-19 group in comparison with the Control group ($p < 0.001$) (Fig. 3j) (Fig. 3).

Discussion

In the present study, we described and compared the NLRP3, ASC, Caspase-1, IL-1 β , IL-6 and TNF- α genes expression and their proteins level and histological markers in the lungs of COVID-19 and normal corpses. One of the manifestations of several diseases and infections like COVID-19 is the hyperactivation of the inflammasome complex and also it has been proved that different tissues such as lungs, heart, kidneys and liver to be affected in COVID-19 patients (Mokhtari et al. 2020; Russo et al. 2020; Hassanzadeh et al. 2021). Uncontrolled inflammation can lead to an extreme release of cytokines that is called a cytokine storm. This cytokine storm can lead to alveolar damage and finally reduced gas exchange in different ways like increasing the dead cells

and proteins and accumulation of fluid in the lungs which is called edema (Tay et al. 2020). Our results showed that the expression of The NLRP3, ASC, Caspase-1, IL-1 β , IL-6 and TNF- α genes significantly increased in the COVID-19 group as compared to the Control group in the lung. Similar to the findings of this study, the findings of clinical studies by Baines et al. (2011, 2010). Baines et al. (2011). In line with the results of the present study, Toldo et al. in 2021 only showed NLRP3 inflammasome components were increased in formalin 10%-fixed lung tissue by IHC in individuals who passed away from fatal COVID-19, but we showed these in both genes expression and proteins level (by Real-time PCR and ELISA, respectively). In addition, these results only indicated the formation of the NLRP3 inflammasome, and it is not enough to show the inflammatory cascade and its effect on lung histophysiology/histopathology. However, we demonstrated the activity of NLRP3 inflammasome that increased the production and secretion of key proinflammatory/inflammatory cytokines (IL-1b, TNF-a, and IL-6) and their effects on histophysiology/histopathology of lung tissue of deceased individuals through COVID-19 (Toldo et al. 2021). The findings of the present study showed that the level of The NLRP3, ASC, Caspase-1, IL-1 β , IL-6 and TNF- α proteins in the COVID-19 group meaningfully

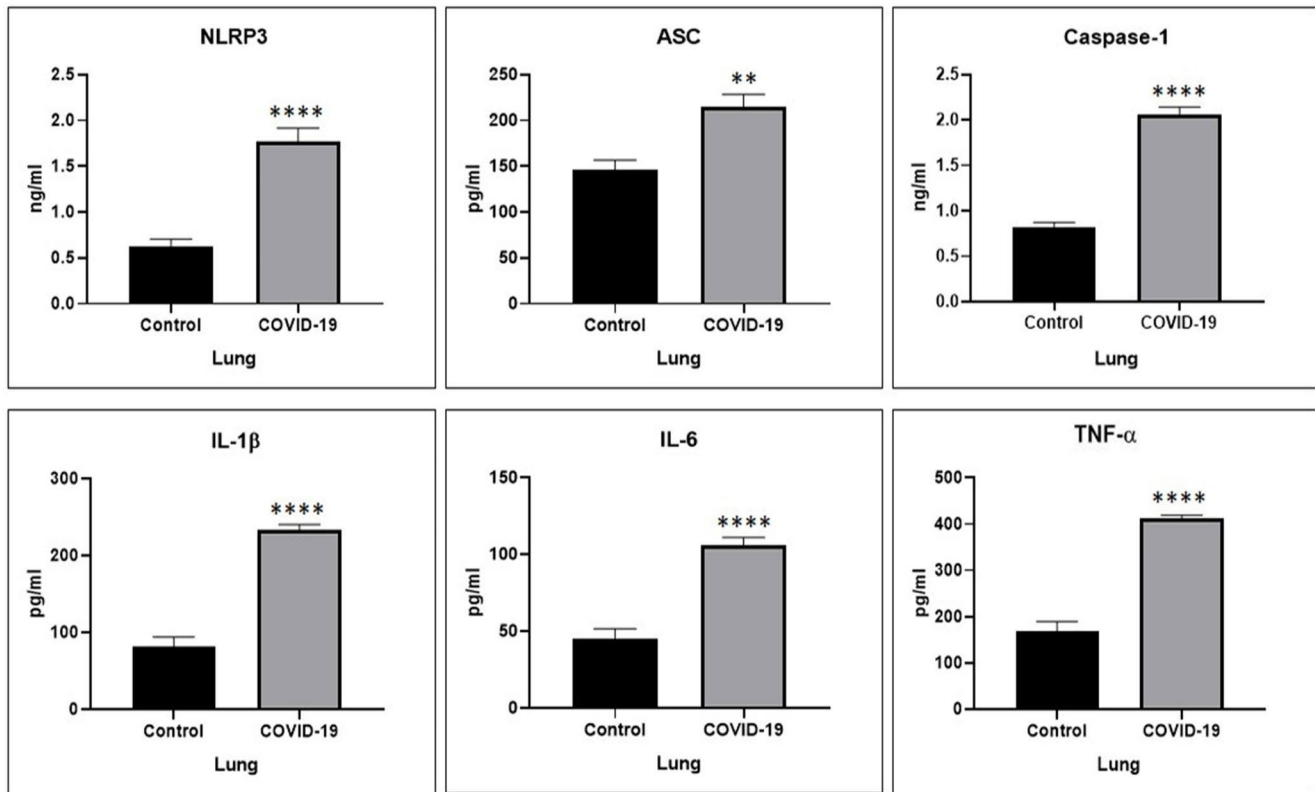

Fig. 2 The NLRP3, ASC, Caspase-1, IL-1 β , IL-6 and TNF- α proteins level elevated in the lung of COVID-19 group in comparison to the Control group. * $p < 0.05$ compared to the Control group, ** $p < 0.01$ compared to the Control group, *** $p < 0.001$ compared to the Control group and **** $p < 0.0001$ compared to the Control group (N = 5 per group, 3 replicates)

increased in comparison with the Control group in the lung. Determining the participation of inflammasome-derived products was one of the main goals of the Huang et al. (2020), Lucas et al. (2020), and Wen et al. (2020) studies in 2020. The results of their studies demonstrated the presence of inflammasome-derived products and also cell death and these findings are in agreement with the results of the present study and exhibit the participation of inflammasome in the COVID-19 disease. Rodrigues et al. (2020). The results of Simpson et al. (2014). Pulmonary fibrosis is a condition that appeared when the lung tissue becomes scarred which is observed in the COVID-19 disease and this scar tissue can damage the normal lung that causes breathing becomes increasingly difficult (George et al. 2020; Spagnolo et al. 2020). White blood cells also called leukocytes are the cells of the immune system that are involved in protecting the body against infectious organisms and PMNs such as neutrophils, eosinophils, basophils, and mast cells are a subtype of them. PMNs are placed in the microvasculature of the lung to respond to inflammatory stimuli (Russo et al. 2020). Histological findings of our study presented the increasing number of PMNs, macrophages and also pulmonary fibrosis in the lungs of corpses with the cause of death of COVID-19. Histopathological findings of Tian et al. (2020), Barton

et al. (2020), Xu et al. (2020), and Yao et al. (2020) studies in 2020 demonstrated the diffuse alveolar damage, intra-alveolar hemorrhage, intra-alveolar neutrophil infiltration and increased stromal cells in pulmonary tissues which are in line with the results of the present study. Kristine et al. in 2020 in a histological study investigated the postmortem lung findings from a 37-year-old man who died of COVID-19 (Konopka et al. 2020). The results of their study exhibited the presence of paucicellular mucus plugs, goblet cell metaplasia and thickening of subepithelial basement membranes in cartilaginous and non-cartilaginous airways. Furin is a transmembrane protein family which is expressed in several organs, like the lungs and preventing the expression of it could be a possible way to prevent COVID-19 infection (AbdelMassih et al. 2020). The NLRP3 inflammasome can be activated by microbial pathogens, like opportunistic bacteria, atypical bacteria and viruses in the lung (Abdul-Sater et al. 2010; Wang et al. 2014). It seems that, in this study, the mechanism that can be mentioned for lung complication is the attachment of the virus to ACE2 and disturbance of host cells which leads to infect them and raise the inflammatory responses and cell death (Mokhtari et al. 2020).

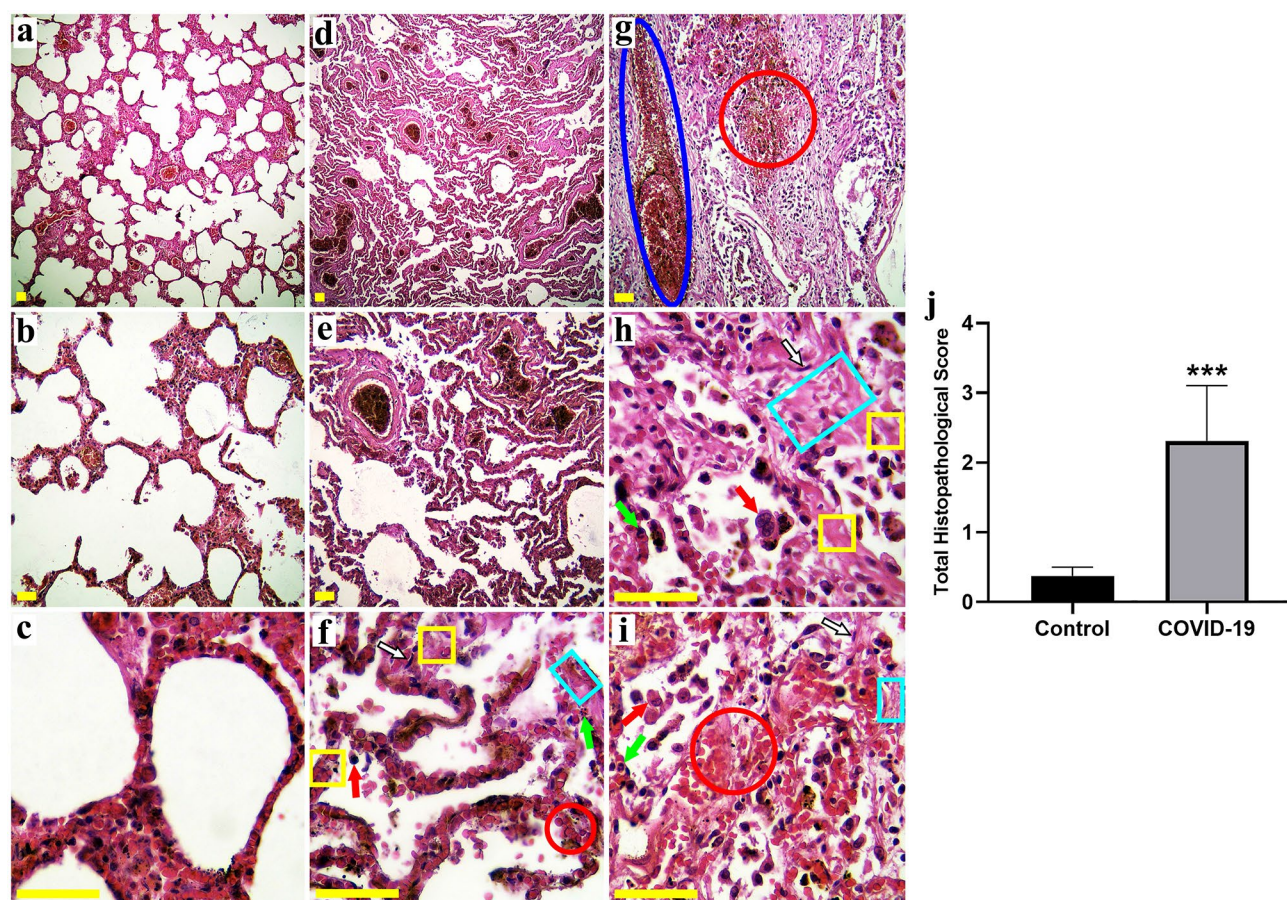

Fig. 3 Photomicrographs showing the pulmonary structure in the Control (a-c) and COVID-19 (d-i) groups. H&E-stained sections showed an increase in the number of macrophages (red arrow) and PMNs infiltration (green arrow) in the COVID-19 group. The results revealed that COVID-19 is characterized by the loss of alveolar structures, and high-grade hemorrhage (red circle) can be seen between the alveoli. Thickened inter-alveolar septa (yellow square) with a high amount of fibroblasts (black-white arrow) showed fibrotic lung changes (light blue rectangular). Congestion and dilated vessels (dark blue ellipsoid) with lots of blood cells were observed in the COVID-19 group. The total histopathological score was significantly higher in the COVID-19 group compared to the Control group (j). (Hematoxylin and eosin stains, a, d $\times 40$, b, e, g $\times 100$, c, f, h, i $\times 400$; Scale bar: All 100 μm), *** $p < 0.001$ compared to the Control group (N=5 per group, 5 sections from each corpse)

Conclusion

Infiltration of PMNs and tissue fibrosis and the inflammatory cascade created due to the high activity of the NLRP3 inflammasome complex are directly related to the pathophysiology of the coronavirus-infected lung and its side effects. It is suggested that further studies and targeting of the NLRP3 inflammasome in patients with COVID-19 could be helpful to the achievement of more effective treatment for this disease.

Acknowledgements We would like to thank the Legal Medicine Research Center, Legal Medicine Organization, Tehran, Iran for financial supports (registration and grant number: M/99/1083).

Author's contribution M Gh: Methodology, Data curation, Investigation, Software, Data analysis, Writing-original draft preparation, M F: Methodology, Study design, B E: Data curation, Writing-original draft preparation, S A M: Validation, Writing-review and editing, S D M: Investigation, Data interpretation, Validation, A L: Writing-original draft

preparation, S J M: Methodology, Data curation, M O H: Data analysis, Gh H: Study design, Conceptualization, Supervision, Data interpretation, Validation, Writing-review and editing, Funding acquisition.

Declarations

Conflict of interest The authors declare that there are no conflicts of interests.

References

- AbdelMassih AF, Ye J, Kamel A, Mishriky F, Ismail H-A, Ragab HA et al (2020) A multicenter consensus: A role of furin in the endothelial tropism in obese patients with COVID-19 infection. *Obesity Medicine*. :100281
- Abdul-Sater AA, Saïd-Sadier N, Padilla EV, Ojcius DM (2010) Chlamydial infection of monocytes stimulates IL-1 β secretion through activation of the NLRP3 inflammasome. *Microbes Infect* 12(8–9):652–661

- Anderson RM, Heesterbeek H, Klinkenberg D, Hollingsworth TD (2020) How will country-based mitigation measures influence the course of the COVID-19 epidemic? *The Lancet* 395(10228):931–934
- Baines KJ, Simpson JL, Wood LG, Scott RJ, Gibson PG (2011) Transcriptional phenotypes of asthma defined by gene expression profiling of induced sputum samples. *J Allergy Clin Immunol* 127(1):153–160 e9
- Barton LM, Duval EJ, Stroberg E, Ghosh S, Mukhopadhyay S (2020) Covid-19 autopsies, oklahoma, usa. *Am J Clin Pathol* 153(6):725–733
- Brown SM, Peltan I, Kumar N, Leither L, Webb BJ, Starr N et al (2021) Hydroxychloroquine versus Azithromycin for Hospitalized Patients with COVID-19. Results of a Randomized, Active Comparator Trial. *Annals of the American Thoracic Society* 18(4):590
- Buonsenso D, Raffaelli F, Tamburrini E, Biasucci D, Salvi S, Smargiassi A et al (2020) Clinical role of lung ultrasound for diagnosis and monitoring of COVID-19 pneumonia in pregnant women. *Ultrasound in Obstetrics & Gynecology* 56(1):106–109
- Cron RQ (2021) COVID-19 cytokine storm: targeting the appropriate cytokine. *The Lancet Rheumatology*.
- de Zoete MR, Palm NW, Zhu S, Flavell RA, Inflammasomes (2014) *Cold Spring Harb Perspect Biol* 6(12):a016287
- Gallelli L, Zhang L, Wang T, Fu F (2020) Severe Acute Lung Injury Related to COVID-19 Infection: A Review and the Possible Role for Escin. *J Clin Pharmacol* 60(7):815–825
- George PM, Wells AU, Jenkins RG (2020) Pulmonary fibrosis and COVID-19: the potential role for antifibrotic therapy. *The Lancet Respiratory Medicine*.
- Gholaminejhad M, Jameie SB, Abdi M, Abolhassani F, Mohammed I, Hassanzadeh G (2022) All-Trans Retinoic Acid-Preconditioned Mesenchymal Stem Cells Improve Motor Function and Alleviate Tissue Damage After Spinal Cord Injury by Inhibition of HMGB1/NF- κ B/NLRP3 Pathway Through Autophagy Activation. *J Mol Neurosci* 72(5):947–962
- Gibson-Corley KN, Olivier AK, Meyerholz DK (2013) Principles for valid histopathologic scoring in research. *Vet Pathol* 50(6):1007–1015
- Guo H, Callaway JB, Ting JP (2015) Inflammasomes: mechanism of action, role in disease, and therapeutics. *Nat Med* 21(7):677–687
- Hassanzadeh N, Ebrahimi B, Moshkdanian G, Hosseinjani E (2021) Cardiac diseases following COVID-19 in children and adults: A narrative review on mechanisms and medical implications. *Iraq Medical Journal*. ; 5(3)
- Hastie AT, Moore WC, Meyers DA, Vestal PL, Li H, Peters SP et al (2010) Analyses of asthma severity phenotypes and inflammatory proteins in subjects stratified by sputum granulocytes. *J Allergy Clin Immunol* 125(5):1028–1036 e13
- Huang C, Wang Y, Li X, Ren L, Zhao J, Hu Y et al (2020) Clinical features of patients infected with 2019 novel coronavirus in Wuhan, China. *The Lancet* 395(10223):497–506
- Ijaz S, Mohammed I, Gholaminejhad M, Mokhtari T, Akbari M, Hassanzadeh G (2020) Modulating pro-inflammatory cytokines, tissue damage magnitude, and motor deficit in spinal cord injury with subventricular zone-derived extracellular vesicles. *J Mol Neurosci* 70(3):458–466
- Konopka KE, Wilson A, Myers JL (2020) Postmortem lung findings in a patient with asthma and coronavirus disease 2019. *Chest* 158(3):e99–e101
- Larsen JR, Martin MR, Martin JD, Kuhn P, Hicks JB (2020) Modeling the Onset of Symptoms of COVID-19. *Front public health* 8:473
- Li X, Ma X (2020) Acute respiratory failure in COVID-19: is it “typical”. *ARDS? Crit Care* 24:1–5
- Lucas C, Wong P, Klein J, Castro TB, Silva J, Sundaram M et al (2020) Longitudinal analyses reveal immunological misfiring in severe COVID-19. *Nature* 584(7821):463–469
- Mangalmurti N, Hunter CA (2020) Cytokine storms: understanding COVID-19. *Immunity*.
- Mohammed I, Ijaz S, Mokhtari T, Gholaminejhad M, Mahdavi-pour M, Jameie B et al (2020) Subventricular zone-derived extracellular vesicles promote functional recovery in rat model of spinal cord injury by inhibition of NLRP3 inflammasome complex formation. *Metab Brain Dis* 35(5):809–818
- Mokhtari T, Hassani F, Ghaffari N, Ebrahimi B, Yarahmadi A, Hassanzadeh G (2020) COVID-19 and multiorgan failure: A narrative review on potential mechanisms. *Journal of molecular histology*. :1–16
- Ni W, Yang X, Yang D, Bao J, Li R, Xiao Y et al (2020) Role of angiotensin-converting enzyme 2 (ACE2) in COVID-19. *Crit Care* 24(1):1–10
- Pan F, Ye T, Sun P, Gui S, Liang B, Li L et al (2020) Time course of lung changes at chest CT during recovery from coronavirus disease 2019 (COVID-19). *Radiology* 295(3):715–721
- Rodrigues TS, de Sá KS, Ishimoto AY, Becerra A, Oliveira S, Almeida L et al (2020) Inflammasomes are activated in response to SARS-CoV-2 infection and are associated with COVID-19 severity in patients. *J Exp Med* 218(3):e20201707
- Rodrigues TS, de Sá KS, Ishimoto AY, Becerra A, Oliveira S, Almeida L et al (2021) Inflammasomes are activated in response to SARS-CoV-2 infection and are associated with COVID-19 severity in patients. *Journal of Experimental Medicine*. ; 218(3)
- Russo V, Bottino R, Carbone A, Rago A, Papa AA, Golino P et al (2020) Covid-19 and heart: from clinical features to pharmacological implications. *J Clin Med* 9(6):1944
- Schroder K, Tschopp J (2010) The inflammasomes. *Cell* 140(6):821–832
- Simpson JL, Phipps S, Baines KJ, Oreo KM, Gunawardhana L, Gibson PG (2014) Elevated expression of the NLRP3 inflammasome in neutrophilic asthma. *Eur Respir J* 43(4):1067–1076
- Spagnolo P, Balestro E, Aliberti S, Coconcelli E, Biondini D, Della Casa G et al (2020) Pulmonary fibrosis secondary to COVID-19: a call to arms? *The Lancet Respiratory Medicine* 8(8):750–752
- Strowig T, Henao-Mejia J, Elinav E, Flavell R (2012) Inflammasomes in health and disease. *Nature* 481(7381):278–286
- Tay MZ, Poh CM, Rénia L, MacAry PA, Ng LF (2020) The trinity of COVID-19: immunity, inflammation and intervention. *Nat Rev Immunol* 20(6):363–374
- Tian S, Xiong Y, Liu H, Niu L, Guo J, Liao M et al (2020) Pathological study of the 2019 novel coronavirus disease (COVID-19) through postmortem core biopsies. *Mod Pathol* 33(6):1007–1014
- Toldo S, Bussani R, Nuzzi V, Bonaventura A, Mauro AG, Cannatà A et al (2021) Inflammasome formation in the lungs of patients with fatal COVID-19. *Inflamm Res* 70(1):7–10
- Wang X, Jiang W, Yan Y, Gong T, Han J, Tian Z et al (2014) RNA viruses promote activation of the NLRP3 inflammasome through a RIP1-RIP3-DRP1 signaling pathway. *Nat Immunol* 15(12):1126–1133
- Wen W, Su W, Tang H, Le W, Zhang X, Zheng Y et al (2020) Immune cell profiling of COVID-19 patients in the recovery stage by single-cell sequencing. *Cell discovery* 6(1):1–18
- Wu Y-C, Chen C-S, Chan Y-J (2020) The outbreak of COVID-19: an overview. *J Chin Med association* 83(3):217
- Xu Z, Shi L, Wang Y, Zhang J, Huang L, Zhang C et al (2020) Pathological findings of COVID-19 associated with acute respiratory distress syndrome. *The Lancet respiratory medicine* 8(4):420–422
- Yao X, Li T, He Z, Ping Y, Liu H, Yu S et al (2020) A pathological report of three COVID-19 cases by minimally invasive autopsies. *Zhonghua bing li xue za zhi = Chinese. J Pathol* 49:E009–E

Publisher's Note Springer Nature remains neutral with regard to jurisdictional claims in published maps and institutional affiliations.

Springer Nature or its licensor holds exclusive rights to this article under

a publishing agreement with the author(s) or other rightsholder(s); author self-archiving of the accepted manuscript version of this article is solely governed by the terms of such publishing agreement and applicable law.