

Case Report: Gene Heterogeneity in the Recurrent and Metastatic Lesions of a Myxoid Chondrosarcoma Patient With Aggressive Transformation

Xuanhong He^{1,2†}, Yitian Wang^{1,2†}, Chang Zou^{1,2}, Chuanxi Zheng^{1,2}, Yi Luo^{1,2}, Yong Zhou^{1,2} and Chongqi Tu^{1,2*}

¹Department of Orthopedics, Orthopedics Research Institute, West China Hospital, Sichuan University, Chengdu, China, ²Bone and Joint 3D-Printing & Biomechanical Laboratory, Department of Orthopedics, West China Hospital, Sichuan University, Chengdu, China

OPEN ACCESS

Edited by:

Chun-Hao Tsai, China Medical University Hospital, Taiwan

Reviewed by:

Yoshiyuki Suehara, Juntendo University, Japan Xiaojuan Sun, Second Hospital of Shanxi Medical University, China

*Correspondence:

Chongqi Tu Tucq@scu.edu.cn

⁺These authors have contributed equally to this work

Specialty section:

This article was submitted to Genetics of Common and Rare Diseases, a section of the journal Frontiers in Genetics

Received: 08 October 2021 Accepted: 23 June 2022 Published: 14 July 2022

Citation:

He X, Wang Y, Zou C, Zheng C, Luo Y, Zhou Y and Tu C (2022) Case Report: Gene Heterogeneity in the Recurrent and Metastatic Lesions of a Myxoid Chondrosarcoma Patient With Aggressive Transformation. Front. Genet. 13:791675. doi: 10.3389/fgene.2022.791675 Extraskeletal myxoid chondrosarcoma (EMC) is a rare soft tissue sarcoma. In view of the indolent course throughout the prolonged natural history of EMC, it was considered as a lowgrade soft-tissue sarcoma. However, recent studies have revealed a high recurrence and metastatic potential in EMC, and the invasiveness of EMC may progress during the protracted clinical course. The mechanism for this aggressive transformation remains unknown. Here, we present a rare case of EMC with aggressive behavior. This case was confirmed *via* pathology and NR4A3 fluorescent *in situ* hybridization. To verify the genetic characteristics of this rare case, a total gene sequencing analyses was performed in the recurrent and metastatic lesions. Intriguingly, different gene mutations were determined in the recurrent and metastatic lesions, which implied the genetic heterogeneity among the different lesions might be related to the aggressiveness of EMC. Furthermore, we discuss a few potential agents against the mutated genes in this case, which may provide novel insights regarding the targeted therapy of EMC.

Keywords: genetic heterogeneity, extraskeletal myxoid chondrosarcoma, NR4A3, treatment, recurrent and metastatic tumor

INTRODUCTION

Extraskeletal myxoid chondrosarcoma (EMC) is a rare mesenchymal malignancy with an incidence of 1 case per 10 million (Wilson et al., 2019; Stacchiotti et al., 2020). EMC mostly affects the deep soft tissue of proximal extremities and limb girdles, while rarely in the foot (Wilson et al., 2019; Stacchiotti et al., 2020). This neoplasm is always described as low-grade tumor because it has an indolent course throughout the prolonged natural history. Nevertheless, recent studies revealed that EMC may be a more aggressive malignant tumor neoplasm owing to the high rate of local recurrence and distant metastasis even after radical resection (Meis-Kindblom et al., 1999; Hisaoka and Hashimoto, 2005; Chiusole et al., 2020). For patients with repeated recurrences, the interval between recurrences was gradually shortened, suggesting that the EMC may become more invasive after relapsed (Paioli et al., 2021). Several clinical features have been shown to be associated with the poor prognosis, including age, tumor size, tumor location, high grade, metastasis, and inappropriate initial surgery (Meis-Kindblom et al., 1999; Kawaguchi et al., 2003; Chiusole et al., 2020; Paioli et al., 2021). However, the prognostic significance of these factors vary in different studies and the mechanism of invasive progression of EMC was seldomly discussed.

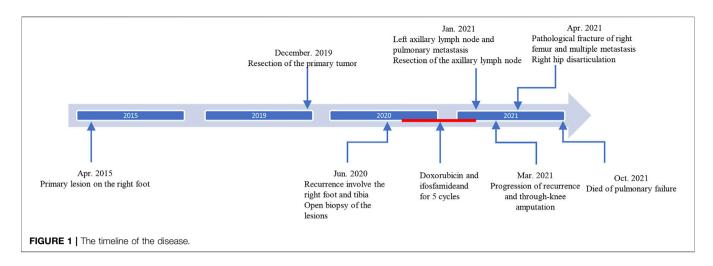

The translocation of the NR4A3 gene is the characteristic of the EMC, in which the NR4A3 mainly fuses with either EWSR1 or TAF15 (Hisaoka and Hashimoto, 2005). Previous studies have reported that the NR4A3-TAF15 genotype has difference in transcriptional profile and response to drugs from NR4A3-EWSR1, and patients with NR4A3-TAF15 always present a poor prognosis (Agaram et al., 2014; Brenca et al., 2019). Besides, genetic analysis of EMC lesions also contributes to the understand the molecular characteristics of EMC and explored potential therapeutic targets (Davis et al., 2017). Therefore, exploring the genetic profile of EMC patients may help further understand the molecular mechanisms and specific genetic features of EMC, especially of the aggressive transformation of this tumor. Whereas, to the best of our knowledge, none of the published cases had investigated the genetic profile of the patient with multiple recurrent lesions and distant metastases. Here, we present a case which initially demonstrated a typical indolent course of EMC, but rapidly progressed after the marginal resection and eventually died of pulmonary failure. At the same time, in order to better understand the clinical course and genetic characteristics of EMC patient, we also investigated the genetic heterogeneity of different lesions using the next -generation sequencing analysis.

CASE DESCRIPTION AND GENETIC ANALYSIS

A 46-year-old male patient complained a painless mass with slow progreesion at the right ankle over 6 years (**Figure 1**). The mass gradually enlarged to $3.1 \text{ cm} \times 3.2 \text{ cm}$ and limited the mobility of the right ankle, then the patient visited local hospital for treatment. The diagnosis of benign soft tissue tumor was considered and a marginial resection of mass was performed. However, the pathological exmation revealed the diagnosis of extraskeletal myxoid chondrosarcoma (**Figure 2A**). The patient was advised regularly follow-up without any further treatment.

After 6 months, a soft tissue mass recured at the first surgical site and the patient was referred to our department. Physical examination revealed multiple soft mass on the dorsum of the right foot, with the largest mass of about $3.4 \text{ cm} \times 3.5 \text{ cm}$. The radiograph showed a mass on the back of the right foot, and a low intensity at the middle of the tibia (Figures 3A,B). Chest Computed tomography (CT) showed no lung metastasis, and Single Photon Emission Computed Tomography (SPECT) only presented diffusely increased activity in the right foot without distant metastasis (Figure 3C). Subsequently, a incisional biopsy of the lesion at the right foot and right tibial was performed. Pathological finding showed a characteristic cellular round cell tumor with a background of abundant myxoid matrix comprised with numerous lipoblasts (Figure 2B). The FISH test identified the translocation of NR4A3, that confirmed the diagnosis of extraskeletal myxoid chondrosarcoma (Figure 2F). Nonetheless, the patient refused further surgical resection, and the chemotherapy consist of doxorubicin and ifosfamideand was administrated for five cycles after Multi-Disciplinary Treatment.

However, the chemotherapy showed limited efficacy in controlling the disease progression. After five cycles chemotherapy, the local recurrent lesion progressed and involved the right foot, tibia, and fibula with a complete loss of right ankle function (Figures 4A-D). In addition, CT and magnetic resonance imaging (MRI) also revealed multiple suspicious metastases in the right inguinal lymph node (Figures 4E,F), pulmnoary (Figure 4G) and the left axillary lymph nodes (Figure 4H). In order to control the disease progression, the patient was manged with through-knee amputation and right inguinal lymph node excision. The pathological result confirmed the metastase of EMC in inguinal lymph node (Figures 2C,D). Unfortunately, a pathological fracture occured in the femur just 1 month after the through-knee amputation. Radiograph showed a new metastase in the middle shaft of the right femur, while CT showed multiple bone metastases including ribs, vertebral body and ilium (Figures 5A,B). Considering the involvement of vascular and nerves, the patients was treated with right hip disarticulation to control the lesion and improve the quality of life (Figure 2E). Eventually, the patient was reluctant to undergo palliative chemotherapy and died of respiratory failure.

To investigate genetic alterations of this rare case, we performed somatic tumor testing on soft tissue metastasis

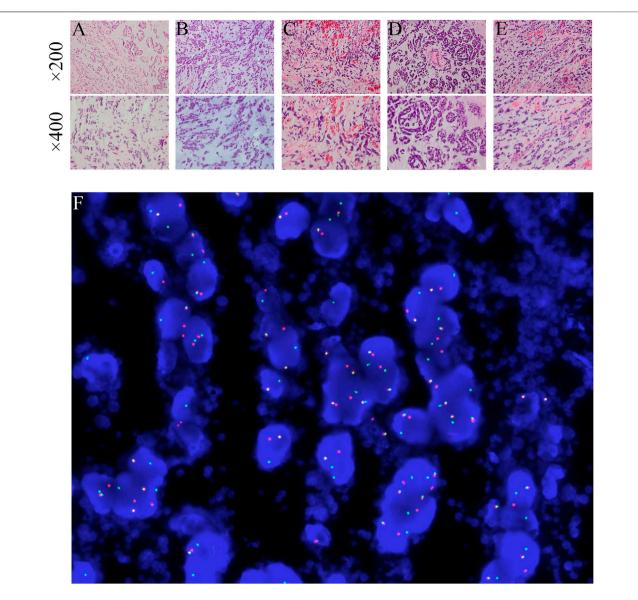

FIGURE 2 | (A–E) The pathological findings of the primary and metastatic tumors obtained from five surgeries (HE staining, ×200 magnification and ×400 magnification). The panels exhibit a characteristic cellular round cell tumor with a background of abundant myxoid matrix comprised with numerous lipoblasts. (F) NR4A3 rearrangement by break-apart FISH showing signals detected in the form of split signals (centromere, orange; telomere, green), in contrast to normal fused signals. DAPI × 1000.

lesions acquired from the recurrent and metastatic lesions. For the reason that the patient received resection of the primary tumor in local hospital, it's unavailable to perform NGS testing to the primary lesion. Cell DNA of tumors (frozen in liquid nitrogen and stored at -80° C) were extracted from fresh biopsies using a DNA extraction kit (TIAN-GEN, Beijing, China). In parallel, genomic DNA was extracted from whole peripheral blood referring standard phenol-chloroform extraction procedures to help determine germline variation. Next generation sequencing (NGS) of 999 oncogenes and tumor suppressor genes from the Cancer Group (illumina NovaSeq 6,000 system, United States) was utilized to assess cancer-specific mutation status. Sequencing depth and Q30 of the NGS were at least 3622X and 92.12%, respectively. The coverage and mapping rate were at least 99.92 and 99.97%, respectively. The NGS gene panel was showed in the **Supplementary Table S1**. Sequencing analysis of the four samples demonstrated that all the lesions were microstatellite-stable tumor with low tumor mutational burden (1.52mut/Mb, <1muts/Mb, <1muts/Mb, 1.92muts/Mb, respectively). Immunohistochemical staining of four samples were negative for PD-L1 expression. Genomic alterations identified in different lesions and possible therapy agents were showed in **Table 1**. Panel sequencing analysis of the 999 genes identified somatic mutation in three gene with therapeutic

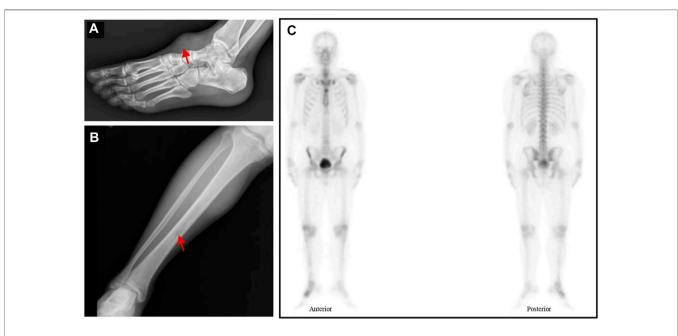

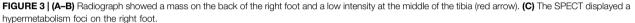

implication, including copy number gain in EGFR, copy number gain in FBXW7, exon4, c.585-2A > T, and copy number gain in MET in the recurrences. Importantly, the therapeutic implication of the somatic mutation indicated that the patient might be sensitive to anti-EGFR monoclonal antibody (anti-EGFRmAb), mTOR inhibitor, and Crizotinibc and Bozitinibc (Table 1). The somatic mutation of MDM4 was variant of uncertain significance (VUS). In addition, the bioinformatic programs, including Sorting Intolerant from Tolerant (SIFT), Polymorphism Pheno-typing v2 (PolyPhen-2) were used to evaluate the possible pathogenicity and the effects on protein function of germline variants. The germline variant of the GLANT12 was predicted as "Tolerated" by SIFT and "Damaging" by PolyPhen-2, and that of the SRC was predicted as "Tolerated" by SIFT and "Tolerated" by PolyPhen-2. However, those two germline mutations in recurrence and metastase were classified as variants of uncertain significance (VUS) in ClinVar (http://www.ncbi.nlm. nih.gov/clinvar).

DISCUSSION

EMC was a low-grade malignancy primary affecting the limbs and limb girdles while seldomly affecting the foot, with 5-years, 10-years, and 15-years survival rates of 82–90%, 65–70%, and 58–60%, respectively (Meis-Kindblom et al., 1999; Stacchiotti et al., 2020). Despite the indolent behavior and a long clinical course, EMC has a high rate of local recurrences and distant metastasis (Chiusole et al., 2020). Here we report a rare EMC deriving from the foot, which developed aggressive during the clinical course with recurrences and multiple metastases (Figure 1). The present case showed that EMC has the potential for a more invasive transition during its protracted clinical course, which may lead to a dismal prognosis.

Due to the extremely low incidence of EMC, there is limited recognition towards the aggressive transition mechanism of EMC. Although factors such as older age, tumor size (>5 cm), tumor location (non-extremities), high grade (increased cell density and atypia), metastatic status, and adequate initial surgery are associated with poor prognosis in different studies, the prognostic significance of those factors remain controversial (Meis-Kindblom et al., 1999; Chiusole et al., 2020). For example, in a univariate analysis of 42 EMC patients, Kawaguchi et al. revealed that adequate initial surgery was the only factor associated with local recurrence (Kawaguchi et al., 2003). Conversely, in a multicenter study of the Italian Sarcoma Group, the distant metastasis-free survival merely depended on the primary tumor size (Paioli et al., 2021). Therefore, there may exist limitations in evaluating the probability of aggressive transformation of EMC with those clinical features. Recently, next generation sequencing showed its potential in identifying the gene difference between primary and metastatic tumors in EMC (Davis et al., 2017). Next generation sequencing technology is an advanced and available tool, and can help to match individual patients' genetic abnormalities with molecular targeted therapy, promoting the practice of personalized molecular targeted therapy. Therefore, we intend to explore the possible molecular characteristics of this aggressive transition through genetic analysis of different recurrent and metastatic lesions.

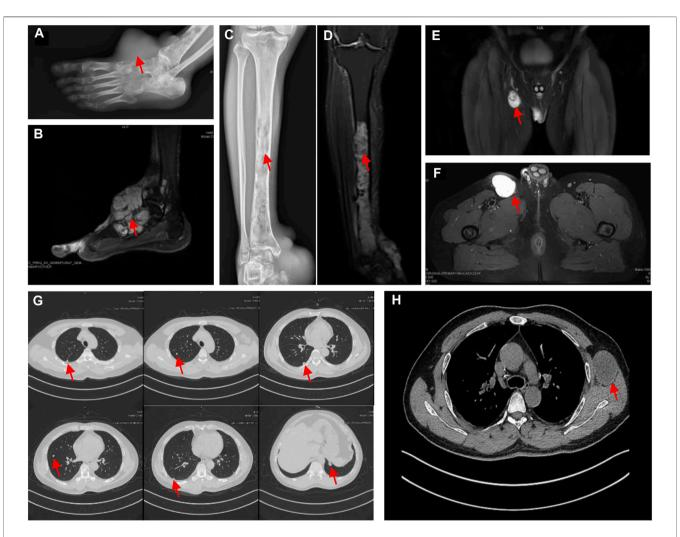

FIGURE 4 | (A) The radiograph showed an increase in size compared with Figure 1A and implication of the tarsus and talus; the radiograph revealed that pathological fracture in the middle of the right femur with a heterogeneous low signal (red arrow) in the medullary cavity. (B) T2-weighted MRI showed a heterogeneous high homogeneous signal in T2WI with a clear border. (C) and (D) the X-ray and MRI revealed the metastasis in the tibia and fibula. Consecutive bone destruction was seen in the middle and lower segment of the tibia and the distal fibula. (E) and (F) The MRI (coronal and transverse sections) displayed the metastasis in right inguinal lymph nodes (G) CT scan of the chest showed the pulmonary metastasis. (H) CT showed the left axillary lymph node metastasis.

In this current case, the results of genetic analysis revealed that gene heterogeneity existed in different recurrences and or metastases (Table 1). Copy number gain in EGFR was founded in recurrences, and was considered to be associated with poor prognosis and have therapeutic implication. EGFR can be structurally activated by the EGFR amplification, which is associated to cell proliferation, migration and differentiation (Yarden and Shilo, 2007; Sun et al., 2009; Grob et al., 2013; Hirsch et al., 2022). In this case, the recurrences exhibited a progressive behavior and developed distal metastases including pulmonary, lymph nodes and bone metastases in a short stage. Except for the aforementioned clinical factors, we speculate that EGFR amplification may also contribute to the development of metastasis in the present EMC case. In a genetic analysis of 55 small cell carcinoma of primary tumors and brain metastases, Menghong et al. found that

EGFR amplification was significantly increased in NSCLC patients with brain metastases (Sun et al., 2009). Synchronously, the frequency of EGFR amplification enlargement in the primary tumor gradually increased with the development of brain metastases (Sun et al., 2009). Those findings suggest that EGFR amplification has an important driven effect on the occurrence of metastases in patients with cancers. Similarly, the copy number gain in EGFR was also founded elevated in the recurrence after the chemotherapy, suggesting that this amplification in EGFR may be one of the contributors to the rapid metastasis. However, no-EGFR mutation was found in other metastatic sites. Consistent with previous study, there exists the heterogeneity in the EGFR coincidence rate between different lesions (Massarelli et al., 2007; Sun et al., 2009). Moreover, this heterogeneity may explain the distinction on different treatment responses, and

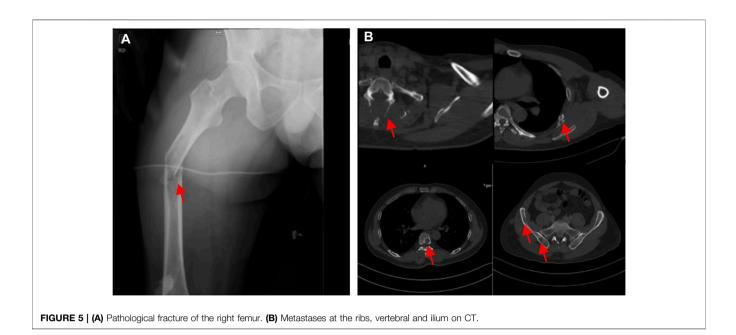

may affect the assessment of anti-EGFR therapy with the mutation of EGFR. Therefore, considering the heterogeneity of EGFR variant in the recurrent and metastatic lesions, the EGFR-mAb therapy may have limited effect in this patient.

Simultaneously, the other significant variant, the copy number gain of MET, was also found in the recurrence. MET amplification is often associated with a propensity to metastasize and poor prognosis in cancer patients, including gastric, esophageal, lung, and head and neck cancers (Lal et al., 2009; Organ and Tsao, 2011; Blumenschein et al., 2012; Kawakami et al., 2014). Additionally, there exist complex relationship between MET and EGFR, which may influence the therapeutic effect of targeted-EGFR drugs. In a study investigating genomic MET status and protein expression in 266 salivary gland carcinomas, Tobias et al. revealed that the copy number gain of MET was positively correlated with copy number gain of EGFR, suggesting that EGFR activation could affect the MET stability (Ach et al., 2013). Interestingly, this effect also seems to be reflected in the therapeutic effect of EGFR inhibitors. Previous studies have shown that EGFR tyrosine kinase inhibitors have limited efficacy in lung cancer patients with high MET levels (Engelman et al., 2007; Cappuzzo et al., 2009; Benedettini et al., 2010; Wu and Shih, 2018). The probably reason may be that MET amplification stimulates the PI3K-AKTmTOR pathway by activating HER3, leading to the tumor growth and invasion independent from the inhibition of EGFR (Engelman et al., 2007). In contrast, additional inhibition of MET may increase the sensitivity to EGFR TKIs, implying that the function of MET also modulates the therapeutic effect of EGFR TKIs (Arteaga, 2007; Engelman et al., 2007). Furthermore, EGFR signaling also appears to be associated with acquired MET kinase inhibitor resistance (Danilkovitch-Miagkova and Zbar, 2002; Cepero et al., 2010). Therefore, for patients with both the mutation of copy number gain in EGFR and MET, the combination of MET and EGFR inhibitors may be beneficial. In this present case, we revealed both EGFR and MET amplification mutations in recurrence, which may co-contribute to the aggressive transformation in this case. Meanwhile, the combination of MET and EGFR inhibitors may benefit this patient.

In addition, missense mutation in FBXW7 was found in the recurrence and femur metastasis. The progression of the recurrence was significantly different from that of the primary lesion which developed slowly. Meanwhile, this patient rapidly developed systemic metastases in a short period of time, in which the femur metastasis even progressed with pathological fracture. Although there are limited studies of FBXW7 in EMC, we found that FBXW7 was correlated with the recurrence and metastasis of several cancers, and even the poor prognosis (Li et al., 2018; Liu et al., 2018). FBXW7 is well-known as a tumor suppressor involved in protein degradation, and inactivation of FBXW7 could lead to abnormal accumulation of oncoproteins, inducing malignant transformation and tumor metastasis (Mao et al., 2008; Welcker and Clurman, 2008; Kar et al., 2021). For example, according to Krittiya et al., the FBXW7 missense mutation was associated with poor prognosis in metastatic colorectal cancer (Korphaisarn et al., 2017). Therefore, we hypothesize that missense mutations in FBXW7 also play a role in the metastatic development in this patient. More important, the mutated FBXW7 could be a potential therapeutic target. As reported, mTOR inhibitor therapy may be suitable for the treatment of patient with FBXW7 inactivation. Interestingly, in several studies about the EGFR monoclonal antibody treatment response in colorectal cancer, FBXW7 mutation was significantly associated with negative treatment response with EGFR monoclonal antibody, indicating that the therapeutic effect of EGFR monoclonal antibody was

TABLE 1 Genomic atterations identified in different lesions with corresponding targeted agents.	terations iden	ttified in differe	ent lesions with cc	orresponding tai	rgeted agent	S.						
Source	Mutation pattern	Gene	Transcript	cHGVS	pHGVS	Exon/ Intron	Mutation abundance	Amplification	Mutation type	SIFT function	Polyphen- 2 function	Therapeutic implication
Recurrence (Right	Somatic	EGFR	NM_005228	I	I	I	I	3.00	copy number dain	I	I	anti-EGFR-mAb ^c , Nimotuzumab ^c , Lanatinih ^d and Catuvimah ^d
treatment)		FBXW7	NM_03632	с.585–2A > т	I	exon4	7.96%	I	missense	I	I	mTOR inhibitor ^d and Belinostat ^d
	Gemline	GLANT12	I	c122G > A	p. R41H	exon1	Ι	I	het	Tolerated	Damaging	NUS
Metastases (Axillary	Gemline	SRC	NM_198291.1	c.175G > A	p. A59T	exon4	0.70%		missense	Tolerated	Tolerated	NUS
Iympri noues) Recurrence (Right foot and tibia most-	Somatic	EGFR	NM_005228.3	I	I	I	I	4.13	copy number dain	I	I	anti-EGFR-mAb ^c , Nimotuzumab ^c , Lanatinih ^d and Catuvimah ^d
treatment)		MET	NM_000245.2	Ι	I	Ι	Ι	2.80	copy .	I	Ι	Crizotinibe ^c , Bozitinibe ^c ,
									number gain			Cabozantinibd ^d , Volitinibd ^d , Capmatinibd ^d , and Tepotinib ^d
		MDM4	NM_002393.4	I	Ι	Ι	Ι	3.00	copy	Ι	Ι	SUV
Metastases (Femoral)	Somatic	FBXW7	NM_033632.3	c.1637C > A	p.S546*	exon10	20.50%	I	number gain missense	I	Ι	mTOR inhibitor ^d
^a FDA-approved therapy ^b Large scale clinical trial-verified therapy ^c Approved in other calcinomas ^d Preclinical studies or case report support; VUS, variants of uncertain significance.	verified therap) 10mas se report supp	y ort; VUS, varia	ants of uncertain sig	jnificance.								

extremely limited in patients with FBXW7 mutation (Lupini et al., 2015; Rachiglio et al., 2019; Mendelaar et al., 2021).

In this present case, we report a rare EMC primary involving the foot, and developing recurrence and metastasis in a short stage. Through the genetic analysis of recurrent and metastatic lesions, we found three significant genetic mutations which may be associated with this aggressive alteration. In addition, our results also revealed the rare variants in the recurrent and metastatic lesions, such as germline heterozygous mutation in GLANT12 and SRC, and somatic mutation in MDM4. The clinical significance of those variants needs to be further verified. In addition, we also review the histological features of different lesions (including the primary tumor), which revealed that the histological features of the primary tumor, recurrence, and metastasis had no significantly difference (Figures 3A-E). This historical result implies that the heterogeneity mainly exists in the gene level while seldom in the histological level. Therefore, genetic heterogeneity may act as a supplementary prognostic predictor to other clinical characteristics, indicating the need for genetic analysis of EMC patients with recurrence or metastases.

We must acknowledge that our study has some limitations. First, patients are treated with doxorubicin and ifosfamide after relapse, and NGS test results may be interfered by DNA damage caused by chemotherapeutic agents. However, anthracyclinebased chemotherapy is the standard front-line regimen for patients with progressing metastatic disease, so it is difficult to exclude the interference of chemotherapy with NGS testing. In contrast, our results reflect the genetic heterogeneity of different lesions in patients treated with chemotherapy, which is more consistent with clinical practice. Second, genetic analysis of the primary tumor could not be performed due to the primary lesion is unavailable for NGS. Whereas, we performed genetic analysis of recurrences or metastases acquired from each resection, revealing that there is genetic heterogeneity between recurrent and metastatic lesions, and this heterogeneity may be responsible for such progressive behavior in this patient.

CONCLUSION

EMC is a low-grade malignancy with indolent behavior, while transformation of invasiveness is still likely to occur during its long-term clinical course. Our results reveal that there is genetic heterogeneity in recurrent and metastatic lesions, in which copy number gain of EGFR, copy number gain of MET, and FBXW7 missense mutation may be responsible for this aggressive transition in this case. This case may help to elucidate the molecular mechanism of EMC tumor development and explore the potential therapeutic targets.

DATA AVAILABILITY STATEMENT

The datasets for this article are not publicly available due to concerns regarding participant/patient anonymity. Requests to access the datasets should be directed to the corresponding author.

ETHICS STATEMENT

Written informed consent was obtained from the individual(s), and minor(s)' legal guardian/next of kin, for the publication of any potentially identifiable images or data included in this article.

AUTHOR CONTRIBUTIONS

XH and YW: wrote the original draft. CZ and CZ: collected the data; YL: analyzed the data. YZ and CT: reviewed and edited the manuscript. All authors contributed to the article and approved the submitted version.

FUNDING

This work was supported, in part, by the Science and Technology Research Program of Sichuan Province (No. 2017SZ0095), National Key Research and Development Program of China

REFERENCES

- Ach, T., Zeitler, K., Schwarz-Furlan, S., Baader, K., Agaimy, A., Rohrmeier, C., et al. (2013). Aberrations of MET Are Associated with Copy Number Gain of EGFR and Loss of PTEN and Predict Poor Outcome in Patients with Salivary Gland Cancer. Virchows Arch. 462 (1), 65–72. Cited in: Pubmed; PMID 23242174. doi:10.1007/s00428-012-1358-0
- Agaram, N. P., Zhang, L., Sung, Y.-S., Singer, S., and Antonescu, C. R. (2014). Extraskeletal Myxoid Chondrosarcoma with Non-EWSR1-nr4a3 Variant Fusions Correlate with Rhabdoid Phenotype and High-Grade Morphology. *Hum. Pathol.* 45 (5), 1084–1091. Cited in: Pubmed; PMID 24746215. doi:10. 1016/j.humpath.2014.01.007
- Arteaga, C. L. (2007). HER3 and Mutant EGFR Meet MET. *Nat. Med.* 13 (6), 675–677. Cited in: Pubmed; PMID 17554333. doi:10.1038/nm0607-675
- Benedettini, E., Sholl, L. M., Peyton, M., Reilly, J., Ware, C., Davis, L., et al. (2010). Met Activation in Non-small Cell Lung Cancer Is Associated with De Novo Resistance to EGFR Inhibitors and the Development of Brain Metastasis. Am. J. pathology 177 (1), 415–423. Cited in: Pubmed; PMID 20489150. doi:10.2353/ ajpath.2010.090863
- Blumenschein, G. R., Jr., Mills, G. B., and Gonzalez-Angulo, A. M. (2012). Targeting the Hepatocyte Growth Factor-cMET axis in Cancer Therapy. *Jco* 30 (26), 3287–3296. Cited in: Pubmed; PMID 22869872. doi:10.1200/jco.2011. 40.3774
- Brenca, M., Stacchiotti, S., Fassetta, K., Sbaraglia, M., Janjusevic, M., Racanelli, D., et al. (2019). NR4A3 Fusion Proteins Trigger an Axon Guidance Switch that Marks the Difference between EWSR1 and TAF15 Translocated Extraskeletal Myxoid Chondrosarcomas. J. Pathol. 249 (1), 90–101. Cited in: Pubmed; PMID 31020999. doi:10.1002/path.5284
- Cappuzzo, F., Jänne, P. A., Skokan, M., Finocchiaro, G., Rossi, E., Ligorio, C., et al. (2009). MET Increased Gene Copy Number and Primary Resistance to Gefitinib Therapy in Non-small-cell Lung Cancer Patients. *Ann. Oncol.* 20 (2), 298–304. Cited in: Pubmed; PMID 18836087. doi:10.1093/annonc/mdn635
- Cepero, V., Sierra, J. R., Corso, S., Ghiso, E., Casorzo, L., Perera, T., et al. (2010). MET and KRAS Gene Amplification Mediates Acquired Resistance to MET Tyrosine Kinase Inhibitors. *Cancer Res.* 70 (19), 7580–7590. Cited in: Pubmed; PMID 20841479. doi:10.1158/0008-5472.can-10-0436
- Chiusole, B., Le Cesne, A., Rastrelli, M., Maruzzo, M., Lorenzi, M., Cappellesso, R., et al. (2020). Extraskeletal Myxoid Chondrosarcoma: Clinical and Molecular Characteristics and Outcomes of Patients Treated at Two Institutions. *Front. Oncol.* 10, 828. Cited in: Pubmed; PMID 32612944. doi:10.3389/fonc.2020. 00828

(No. 2017YFB0702604), the National Natural Science Foundation of China (No. 81801852) and the Chengdu Science and Technology Program Projects (No. 2017-CY02-00032-GX).

ACKNOWLEDGMENTS

We thank the Department of Pathology and the Department of Radiology of the West China Hospital for providing imaging services. We would also like to thank YIN FENG MEDICAL EXAMINATION INSTITUTE for performing next-generation sequencing for this patient.

SUPPLEMENTARY MATERIAL

The Supplementary Material for this article can be found online at: https://www.frontiersin.org/articles/10.3389/fgene.2022.791675/full#supplementary-material

- Danilkovitch-Miagkova, A., and Zbar, B. (2002). Dysregulation of Met Receptor Tyrosine Kinase Activity in Invasive Tumors. J. Clin. Invest. 109 (7), 863–867. Cited in: Pubmed; PMID 11927612. doi:10.1172/jci15418
- Davis, E. J., Wu, Y.-M., Robinson, D., Schuetze, S. M., Baker, L. H., Athanikar, J., et al. (2017). Next Generation Sequencing of Extraskeletal Myxoid Chondrosarcoma. *Oncotarget* 8 (13), 21770–21777. Cited in: Pubmed; PMID 28423517. doi:10.18632/oncotarget.15568
- Engelman, J. A., Zejnullahu, K., Mitsudomi, T., Song, Y., Hyland, C., Park, J. O., et al. (2007). MET Amplification Leads to Gefitinib Resistance in Lung Cancer by Activating ERBB3 Signaling. *Science* 316 (5827), 1039–1043. Cited in: Pubmed; PMID 17463250. doi:10.1126/science.1141478
- Grob, T. J., Hoenig, T., Clauditz, T. S., Atanackovic, D., Koenig, A. M., Vashist, Y. K., et al. (2013). Frequent Intratumoral Heterogeneity of EGFR Gene Copy Gain in Non-small Cell Lung Cancer. *Lung Cancer* 79 (3), 221–227. Cited in: Pubmed; PMID 23238037. doi:10.1016/j.lungcan.2012.11.009
- Hirsch, F. R., Redman, M. W., Moon, J., Agustoni, F., Herbst, R. S., Semrad, T. J., et al. (2022). EGFR High Copy Number Together with High EGFR Protein Expression Predicts Improved Outcome for Cetuximab-Based Therapy in Squamous Cell Lung Cancer: Analysis from SWOG S0819, a Phase III Trial of Chemotherapy with or without Cetuximab in Advanced NSCLC. *Clin. lung cancer* 23 (1), 60–71. Cited in: Pubmed; PMID 34753703. doi:10.1016/j.cllc. 2021.10.002
- Hisaoka, M., and Hashimoto, H. (2005). Extraskeletal Myxoid Chondrosarcoma: Updated Clinicopathological and Molecular Genetic Characteristics. *Pathol. Int.* 55 (8), 453–463. doi:10.1111/j.1440-1827.2005.01853.x
- Kar, R., Jha, S. K., Ojha, S., Sharma, A., Dholpuria, S., Raju, V. S. R., et al. (2021). The FBXW7-NOTCH Interactome: A Ubiquitin Proteasomal System-Induced Crosstalk Modulating Oncogenic Transformation in Human Tissues, *Cancer Rep.(Hoboken, NJ)*, 4 (4), e1369. Cited in: Pubmed; PMID 33822486. doi:10. 1002/cnr2.1369
- Kawaguchi, S., Wada, T., Nagoya, S., Ikeda, T., Isu, K., Yamashiro, K., et al. (2003). Extraskeletal Myxoid Chondrosarcoma. *Cancer* 97 (5), 1285–1292. Cited in: Pubmed; PMID 12599237. doi:10.1002/cncr.11162
- Kawakami, H., Okamoto, I., Okamoto, W., Tanizaki, J., Nakagawa, K., and Nishio, K. (2014). Targeting MET Amplification as a New Oncogenic Driver. *Cancers* 6 (3), 1540–1552. Cited in: Pubmed; PMID 25055117. doi:10.3390/ cancers6031540
- Korphaisarn, K., Morris, V. K., Overman, M. J., Fogelman, D. R., Kee, B. K., Pratap Singh Raghav, K., et al. (2017). FBXW7 Missense Mutation: a Novel Negative Prognostic Factor in Metastatic Colorectal Adenocarcinoma. *Oncotarget* 8 (24), 39268–39279. Cited in: Pubmed; PMID 28424412. doi:10.18632/oncotarget. 16848

- Lal, B., Goodwin, C. R., Sang, Y., Foss, C. A., Cornet, K., Muzamil, S., et al. (2009).
 EGFRvIII and C-Met Pathway Inhibitors Synergize against PTEN-null/
 EGFRvIII+ Glioblastoma Xenografts. *Mol. cancer Ther.* 8 (7), 1751–1760.
 Cited in: Pubmed; PMID 19584231. doi:10.1158/1535-7163.mct-09-0188
- Li, Q., Li, Y., Li, J., Ma, Y., Dai, W., Mo, S., et al. (2018). FBW7 Suppresses Metastasis of Colorectal Cancer by Inhibiting HIF1α/CEACAM5 Functional axis. *Int. J. Biol. Sci.* 14 (7), 726–735. Cited in: Pubmed; PMID 29910683. doi:10. 7150/ijbs.24505
- Liu, H., Wang, K., Fu, H., and Song, J. (2018). Low Expression of the Ubiquitin Ligase FBXW7 Correlates with Poor Prognosis of Patients with Colorectal Cancer. Int. J. Clin. Exp. Pathol. 11 (1), 413–419. eng. Epub 2018/01/01. Cited in: Pubmed; PMID 31938126.
- Lupini, L., Bassi, C., Mlcochova, J., Musa, G., Russo, M., Vychytilova-Faltejskova, P., et al. (2015). Prediction of Response to Anti-EGFR Antibody-Based Therapies by Multigene Sequencing in Colorectal Cancer Patients. *BMC cancer* 2715, 808. Cited in: Pubmed; PMID 26508446. doi:10.1186/s12885-015-1752-5
- Mao, J.-H., Kim, I.-J., Wu, D., Climent, J., Kang, H. C., DelRosario, R., et al. (2008).
 FBXW7 Targets mTOR for Degradation and Cooperates with PTEN in Tumor Suppression. *Science* 321 (5895), 1499–1502. Cited in: Pubmed; PMID 18787170. doi:10.1126/science.1162981
- Massarelli, E., Varella-Garcia, M., Tang, X., Xavier, A. C., Ozburn, N. C., Liu, D. D., et al. KRAS Mutation Is an Important Predictor of Resistance to Therapy with Epidermal Growth Factor Receptor Tyrosine Kinase Inhibitors in Non-small-cell Lung Cancer. *Clin. cancer Res. official J. Am. Assoc. Cancer Res.* 2007;13(10):2890–2896. doi:10. 1158/1078-0432.ccr-06-3043Cited in: Pubmed; PMID 17504988
- Meis-Kindblom, J. M., Bergh, P., Gunterberg, B., and Kindblom, L.-G. (1999). Extraskeletal Myxoid Chondrosarcoma. Am. J. Surg. pathology 23 (6), 636–650. Cited in: Pubmed; PMID 10366145. doi:10.1097/00000478-199906000-00002
- Mendelaar, P. A. J., Smid, M., van Riet, J., Angus, L., Labots, M., Steeghs, N., et al. (2021). Whole Genome Sequencing of Metastatic Colorectal Cancer Reveals Prior Treatment Effects and Specific Metastasis Features. *Nat. Commun.* 12 (1), 574. Cited in: Pubmed; PMID 33495476. doi:10.1038/s41467-020-20887-6
- Organ, S. L., and Tsao, M.-S. (2011). An Overview of the C-MET Signaling Pathway. *Ther. Adv. Med. Oncol.* 3 (1 Suppl. l), S7–s19. Cited in: Pubmed; PMID 22128289. doi:10.1177/1758834011422556
- Paioli, A., Stacchiotti, S., Campanacci, D., Palmerini, E., Frezza, A. M., Longhi, A., et al. (2021). Extraskeletal Myxoid Chondrosarcoma with Molecularly Confirmed Diagnosis: A Multicenter Retrospective Study within the Italian Sarcoma Group. Ann. Surg. Oncol. 28 (2), 1142–1150. Cited in: Pubmed; PMID 32572850. doi:10.1245/s10434-020-08737-7
- Rachiglio, A. M., Lambiase, M., Fenizia, F., Roma, C., Cardone, C., Iannaccone, A., et al. (2019). Genomic Profiling of KRAS/NRAS/BRAF/PIK3CA Wild-type

Metastatic Colorectal Cancer Patients Reveals Novel Mutations in Genes Potentially Associated with Resistance to Anti-EGFR Agents. *Cancers* 11 (6), 859. Cited in: Pubmed; PMID 31226844. doi:10.3390/cancers11060859

- Stacchiotti, S., Baldi, G. G., Morosi, C., Gronchi, A., and Maestro, R. (2020). Extraskeletal Myxoid Chondrosarcoma: State of the Art and Current Research on Biology and Clinical Management. *Cancers* 12 (9), 2703. doi:10.3390/ cancers12092703
- Sun, M., Behrens, C., Feng, L., Ozburn, N., Tang, X., Yin, G., et al. (2009). HER Family Receptor Abnormalities in Lung Cancer Brain Metastases and Corresponding Primary Tumors. *Clin. cancer Res. official J. Am. Assoc. Cancer Res.* 15 (15), 4829–4837. Cited in: Pubmed; PMID 19622585. doi:10. 1158/1078-0432.ccr-08-2921
- Welcker, M., and Clurman, B. E. (2008). FBW7 Ubiquitin Ligase: a Tumour Suppressor at the Crossroads of Cell Division, Growth and Differentiation. *Nat. Rev. Cancer* 8 (2), 83–93. Cited in: Pubmed; PMID 18094723. doi:10.1038/ nrc2290
- Wilson, J. T., Pitts, C., Hess, M., Phillips, S. G., Siegal, G. P., and Johnson, M. D. (2019). Extraskeletal Myxoid Chondrosarcoma of the Midfoot Presenting as Charcot Arthropathy. *JBJS Case Connect.* 9 (4), e0458. Cited in: Pubmed; PMID 31589174. doi:10.2106/JBJS.CC.18.00458
- Wu, S.-G., and Shih, J.-Y. (2018). Management of Acquired Resistance to EGFR TKI-Targeted Therapy in Advanced Non-small Cell Lung Cancer. *Mol. Cancer* 17 (1), 38. Cited in: Pubmed; PMID 29455650. doi:10.1186/s12943-018-0777-1
- Yarden, Y., and Shilo, B.-Z. (2007). SnapShot: EGFR Signaling Pathway. *Cell* 131 (5), e1–1018. Cited in: Pubmed; PMID 18045542. doi:10.1016/j.cell.2007.11.013

Conflict of Interest: The authors declare that the research was conducted in the absence of any commercial or financial relationships that could be construed as a potential conflict of interest.

Publisher's Note: All claims expressed in this article are solely those of the authors and do not necessarily represent those of their affiliated organizations, or those of the publisher, the editors and the reviewers. Any product that may be evaluated in this article, or claim that may be made by its manufacturer, is not guaranteed or endorsed by the publisher.

Copyright © 2022 He, Wang, Zou, Zheng, Luo, Zhou and Tu. This is an open-access article distributed under the terms of the Creative Commons Attribution License (CC BY). The use, distribution or reproduction in other forums is permitted, provided the original author(s) and the copyright owner(s) are credited and that the original publication in this journal is cited, in accordance with accepted academic practice. No use, distribution or reproduction is permitted which does not comply with these terms.