

Vol. 47 (6): 1108-1119, November - December, 2021 doi: 10.1590/S1677-5538.IBJU.2021.99.14



# Use of flaps in inguinal lymphadenectomy in metastatic penile cancer

Roberta Alvares Azevedo <sup>1, 2</sup>, Ana Claudia Roxo <sup>3</sup>, Silvia Helena Baima Alvares <sup>1</sup>, Daniel Pereira Baptista <sup>1</sup>, Luciano A. Favorito <sup>4</sup>

<sup>1</sup> Divisão de Cirurgia Plástica, Hospital Mário Kröeff, Rio de Janeiro, RJ, Brasil; <sup>2</sup> Departamento de Cirurgia Geral, Universidade do Estado do Rio de Janeiro – UERJ, Rio de Janeiro, RJ, Brasil; <sup>3</sup> Divisão de Cirurgia Plástica, Departamento de Cirurgia Geral, Universidade do Estado do Rio de Janeiro – UERJ, Rio de Janeiro, RJ, Brasil; <sup>4</sup> Unidade de Pesquisa Urogenital, Universidade do Estado do Rio de Janeiro – UERJ, Rio de Janeiro, RJ, Brasil

# ABSTRACT

*Purpose:* Reviewing surgical procedures using fasciocutaneous and myocutaneous flaps for inguinal reconstruction after lymphadenectomy in metastatic penile cancer. *Material and Methods:* We reviewed the current literature of the Pubmed database according to PRISMA guidelines. The search terms used were "advanced penile cancer", "groin reconstruction", and "inguinal reconstruction", both alone and in combination. The bibliographic references used in the selected articles were also analyzed to include recent articles into our research.

*Results:* A total of 54 studies were included in this review. About one third of penile cancers are diagnosed with locally advanced disease, often presenting with large lymph node involvement. Defects in the inguinal region resulting from the treatment of metastatic penile cancer are challenging for the surgeon and cause high patient morbidity, rendering primary closure unfeasible. Several fasciocutaneous and myocutaneous flaps of the abdomen and thigh can be used for the reconstruction of the inguinal region, transferring tissue to the affected area, and enabling tensionless closure.

*Conclusions:* The reconstruction of defects in the inguinal region with the aid of flaps allows for faster postoperative recovery and reduces the risk of complications. Thus, the patient will be able to undergo potential necessary adjuvant treatments sooner.

# **ARTICLE INFO**

b Luciano A. Favorito http://orcid.org/0000-0003-1562-6068

#### Keywords:

Penile Neoplasms; Lymph Node Excision; Lymphatic Metastasis

Int Braz J Urol. 2021; 47: 1108-119

Submitted for publication: April 10, 2021

Accepted after revision: May 20, 2021

Published as Ahead of Print: June 10, 2021

#### **INTRODUCTION**

Penile cancer is a rare tumor with a higher incidence in developing countries (1-7). Brazil has one of the highest incidence rates of this neoplasia worldwide. The tumor represents 2% of all types of cancer affecting the male population, with a geographical predominance in the North and Nor-

theast regions of the country (1, 8, 9). This type of cancer is more frequent in the male population over 50 years of age, although it can affect younger men as well (9-15). Squamous carcinoma represents 95% of the cases and its dissemination occurs through the lymphatic system, with initial involvement of the inguinal lymph nodes and later affecting the pelvic lymph nodes (1, 3, 10-

We carried out an extensive literature review according to the PRISMA guidelines using

# cidence of major complications can reach 40-55% (18, 24, 30). The aim of this study is to review the surgical alternatives for inguinal reconstruction using flaps after inguinal lymphadenectomy in metastatic penile cancer.

MATERIALS AND METHODS

val (1, 4, 5, 11, 13, 18, 25, 26). Radical inguinal lymphadenectomy, encompassing the superficial and deep lymph node chains, is indicated as treatment for patients with diagnosed lymph node metastasis and prophylactically for patients with risk factor for lymph node metastasis (1, 3, 6, 15, 17, 24, 27). It is a procedure that presents itself with a high risk of complications such as skin necrosis, seroma, scrotal and lower limb edema, infection, lymphorrhea, lymphocele and thrombophlebitis (3, 10, 11, 25, 28, 29). The in-

involvement become more frequent. The size of the tumor and the degree of tumor differentiation are the main predictors of lymph node metastasis (1, 5, 13, 17, 22, 23). About 10-25% of patients with negative physical examination present micrometastases in the histopathological analysis of inguinal lymphadenectomy (1, 12, 15, 17, 24). The presence of lymph node metastasis is the main prognostic factor for patient survi-

re hinder early diagnosis and delay treatment start (13). About a third of penile cancers are diagnosed at the stage of locally advanced disease (10, 18, 22). As a consequence, tumors with large lymph node

education and the difficulty in accessing healthca-

18). Hematogenic dissemination occurs in less than

completely understood, however, phimosis, low so-

The pathophysiological factors are still not

10% of cases (1, 4-6).

cioeconomic status, and low personal hygiene are blished in the past 60 years in the databases of relevant risk factors for the development of the di-Pubmed, Embase and Scielo, found by using the sease (7, 10, 11, 15, 19, 20). The Human Papilloma key expressions "advanced penile cancer", "groin Virus (HPV) is involved in 30-50% of all cases (6, reconstruction", and "inguinal reconstruction". We 20, 21). In an epidemiological study, Favorito and also retrieved and reviewed the clinical guidelicolleagues (8) found that more than 90% of the cases diagnosed in the Brazilian population originated from the public health system. The low level of

nes of the websites of the National Cancer Institute (INCA-Brazil), National Cancer Institute (NCI--USA), and the European Association of Urology (UAE). Furthermore, we analyzed the bibliographic references in the selected articles to include

the Pubmed database (Figure-1). We limited the

articles selected to publications in English, inclu-

ding reviews and systematic reviews, published

between 2010 and 2020. We analyzed papers pu-

# RESULTS

new articles in our research.

With the outlined strategy and using the search terms individually or in combination, we identified 607 articles in the initial research. Of these publications, we excluded 129 studies due to duplicate reporting. A total of 462 articles were analyzed and excluded after evaluating the titles and abstracts. We reviewed the remaining 16 articles. Of these remaining ones, 4 studies were excluded due to the lack of eligible data. Together with the articles selected from the bibliographic references of the articles analyzed, a total of 54 reports were finally selected for this review (Figure-1).

## **Penile Cancer**

Penile cancer is a disease that carries a very strong social stigma, which contributes to delayed diagnosis and favors the development of locally advanced disease (15, 18, 20, 31). The main justifications for patients to delay seeking medical help are the lack of knowledge about the disease, the fear of severe illness, and the embarrassment of it being an injury to a sexual organ (31).

Currently, new strategies are discussed to reduce lymphadenectomy morbidity, improve survival, and reduce the risk of disease recurrence (7, 19, 26). The use of positron emission tomography - Computed Tomography (PET-CT) in the evaluation of patients with suspected lymphatic involvement has a sensitivity and specificity of 96%

#### Figure 1 - PRISMA flow diagram.

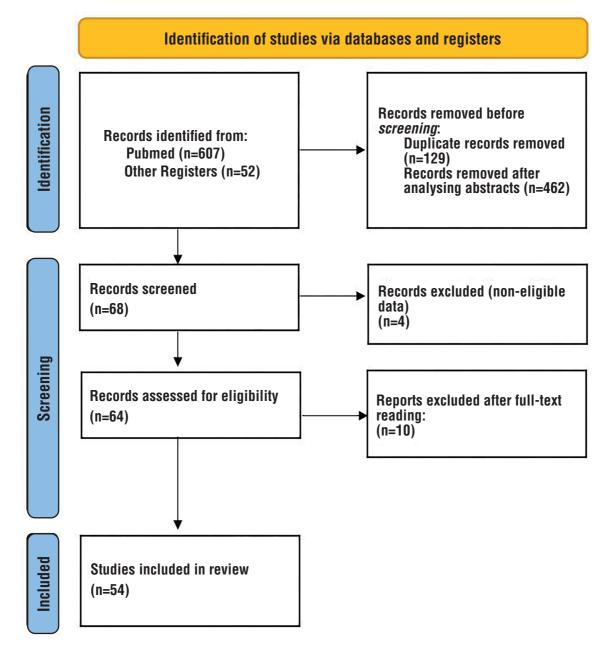

and 100%, respectively (16, 17). An alternative is the evaluation of the sentinel lymph node, which helps in the diagnosis and allows for better selection of patients that are candidates for lymphadenectomy (11, 16, 17).

A less frequent presentation of the patient with metastatic penile cancer is cutaneous involvement in the region of lymph node metastasis, which can progress to local ulceration (10, 22). In these cases, the goal of treatment is local control of the disease to prevent complications such as vascular erosion and exsanguination (10, 22, 28). Patients should be evaluated with regards to the extent of the disease, symptoms, and life expectancy before the operative decision. In some cases, neoadjuvant chemotherapy is indicated in an attempt to regress the tumor (7, 20). The metastasis resection should encompass 3-4 centimeters (cm) of disease-free skin, resulting in complex defects to be reconstructed (10, 22).

### Myocutaneous and fasciocutaneous flaps

Defects in the inguinal region resulting from the treatment of metastatic penile cancer are challenging for the surgeon and cause great morbidity (1, 32, 33). Adequate coverage of noble structures, such as femoral vessels, and synthetic materials, such as vascular prostheses, is necessary (15, 34). Because it is a difficult region to keep clean and dry, and subject to tension due to walking and mobility of the lower limb, primary closure is generally not an option (35-37). It is essential to transfer a soft-tissue flap to close the defect without tension, fill in the dead space, and include well-vascularized tissue, allowing for better healing and a reduction of local complications such as dehiscence and infection (10, 32, 35, 38, 39). Scar delay and chronic wounds are common as a consequence of the high incidence of bacterial contamination and local pressure in the inguinal region, favoring ischemia and necrosis (33, 36, 37, 40, 41). Another important factor that interferes with healing is the cachexia often present in patients with advanced tumors (36).

Multiple fasciocutaneous and myocutaneous flaps are used for reconstructing wounds resulting from large penile or lymph node resections. Several flaps of the abdomen and thigh can be transferred to close the defect (32). The most commonly used are the tensor fascia lata myocutaneous flap (TFL), the anterolateral thigh flap and the vertical rectus abdominis myocutaneous flap (VRAM) (28). Flaps from the rectus femoris, gracilis, and sartorius muscles are viable options in cases of defects with less skin loss.

## Donor-site: Thigh

The TFL myocutaneous flap is a versatile flap and an excellent option for the reconstruction of defects in the inguinal and lower abdominal regions through transferring a skin paddle associated with a strong fascia (10, 28, 33, 38, 42). It has a vascular pedicle with constant anatomy: the ascending branch of the lateral femoral circumflex artery. It is an easy-to-make flap with a skin paddle of an adequate size for most defects, excellent arc of rotation, and low morbidity for the donor site. The flap can be designed up to 10-12cm wide, allowing primary closure of the donor area (28, 38). For larger defects it can be extended with skin grafting in the donor area or performed in combination with other myocutaneous flaps. The flap can reach up to 15x40cm (42). The lower limit of the TFL skin island should be 8-10cm from the knee since longer flaps are unreliable. The literature shows that the incidence of partial flap necrosis can vary from 10-50% (28, 38). (Figures 2-5)

The anterolateral thigh flap can provide good coverage for the inguinal and lower abdominal region (36, 43). It is based on the perforators of the descending branch of the lateral femoral circumflex artery, with the perforators of the flap located halfway between the anterior superior iliac crest and the superolateral edge of the patella, concentrating in a radius of 3-5cm to that reference point (28, 30, 36, 44). The flap can be lifted with several components, including skin, subcutaneous, muscle, nerve, and the fascia of the tensor fascia lata muscle, which is an advantage in cases that involve defects of the lower abdominal wall (28, 43, 44). It can be tunneled to the inguinal region through a tunnel in the subcutaneous or deep to the rectus femoris and sartorius muscles to increase the length of the pedicle (36, 37, 43, 45). It is an excellent option because of its proximity to the donor area and because of the long and constant pedicle that can reach 14-16cm in length (30). It causes low morbidity at the donor site, however some studies report temporary paresis of the lower limb, which usually regresses completely within 6 months (33, 34, 43, 46, 47).

The gracilis muscle flap is an option of flap that can be transferred with or without a skin paddle (39, 47). It can be an alternative in cases where the rectus abdominis musculature is involved and renders the VRAM flap an unviable option (40, 48). The gracilis muscle flap has a main pedicle based on the ascending branch of the medial femoral circumflex artery and segmented secondary pedicles derived from branches of the superficial femoral artery (36, 47). Some studies have shown a high incidence of partial necro-

Figure 2 - Reconstruction of the inguinal region with a tensor fascia lata myocutaneous flap in a 50-year old patient. The patient underwent resection of the left lymph node metastasis.

A) Preoperative; B) Resection of lymph node metastasis; C) Intraoperative defect; D) Inguinal reconstruction with TFL flap on the left.

sis, reaching up to 38% of cases (30, 39, 40, 49). The flap skin island is drawn along the upper two thirds of the gracilis muscle, the location of the musculocutaneous perforators. The flap dissection should include the adjacent fasciocutaneous perforators of the adductor muscles to increase the viability of the flap (36, 39, 49). As its pedicle is limited in length, it is less often used for inguinal reconstruction (37). Its restricted volume and the potential complications at the donor site make its use less common.

The rectus femoris myocutaneous flap offers a favorable arc of rotation for transposition into the inguinal region (39, 50, 51). It is easily elevated after an anterior medial incision in the distal two thirds of the thigh with disinsertion of its distal patellar portion. The flap is elevated in a proximal direction until the identification of its pedicle, the descending branch of the lateral femoral circumflex artery (51). The flap is transferred to the inguinal region through a subcutaneous tunnel connecting the donor area to the defect (39, 50). Although the rectus femoris muscle is narrow, with only 6cm wide, it allows for the transfer of a cutaneous segment of up to 12-15cm (51). The donor area is closed primarily or through partial skin grafting. Many authors report to be afraid to use this flap due to the potential loss of strength in the knee extension (39, 50, 51). This reduction in quadriceps strength can reach 24-28% (39).

The sartorius muscle flap was originally described to cover femoral vessels and obliterate the dead space after inguinal lymphadenectomy (27, 30). This flap is an option for reconstruction of inguinal defects when there is no need for skin island transfer (39). Its proximity to the area to be reconstructed is an advantage, however, its transposition is limited due to the particularity of its pedicle (39, 52). The flap has segmental vascular pedicles composed of six to seven branches of the superficial femoral

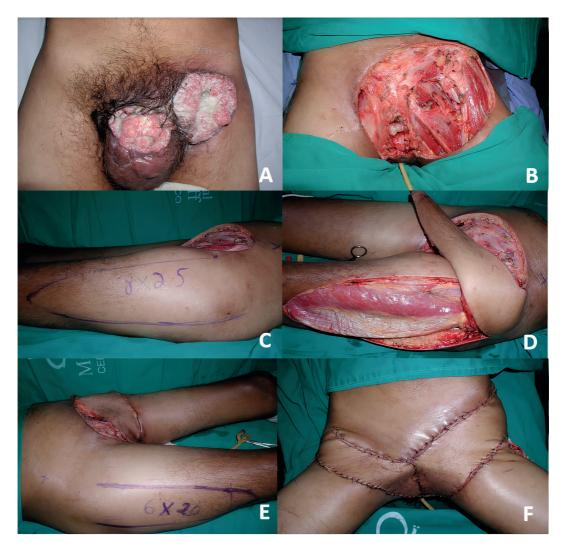

Figure 3 - Reconstruction with a bilateral tensor fascia lata myocutaneous flap in a 47-year-old patient. The patient underwent penectomy and resection of the left lymph node metastasis causing major defect in the inguinal and genital regions.

A) Preoperative; B) Resection of lymph node metastasis; C) Intraoperative defect; D) Inguinal reconstruction with TFL flap on the left.

artery, a characteristic that restricts the flap size and its rotation arc (30, 39, 50, 52).

The fasciocutaneous flap of the medial aspect of the thigh has its vascular pedicle located in the cutaneous projection of the ischial tuberosity. When the internal pudendal artery emerges under the ischial tuberosity, it sends cutaneous branches to the inner side of the thigh and forms a rich anastomotic network, increasing the flap's reliability (48, 53). The reference point for the flap design is the cutaneous projection of the ischial tuberosity. The longest flap axis can extend to the

triangular thigh fossa, while the flap width will depend on the region's bigital clamping maneuver to allow primary closure of the donor area without tension. The flap can reach 15x8cm, including skin, subcutaneous tissue, and the epimysium of the adductor musculature. In most cases, the flap is elevated bilaterally (47, 48). (Figure-6)

#### Donor-site: Lower abdomen

Historically, the VRAM flap is one of the main alternatives for the reconstruction of pelvic, inguinal, and perineal defects (32, 36, 43, 47). Its

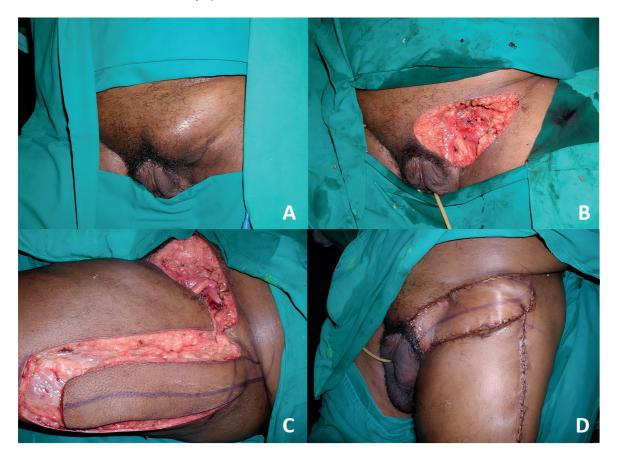

Figure 4 - Reconstruction of the inguinal region with a tensor fascia lata myocutaneous flap in a 69-year-old patient. The patient underwent resection of the left lymph node metastasis.

A) Preoperative; B) Intraoperative defect; C) TFL flap manufacturing; D) Inguinal reconstruction with TFL myocutaneous flap on the left.

main advantages are a reliable vascularization, the transfer of a large skin paddle, and its muscle volume for the closure of large dead spaces (29, 32, 35, 36, 47, 54). The flap pedicle is based on the deep inferior epigastric artery, the dominant artery in the abdominal wall. The flap can be ipsilateral or contralateral, depending on the surgeon's preference or limitation of previous scars or ligation of the flap's nourishing vessels (32, 35, 36, 43). In the traditional VRAM flap, the skin island is designed centered on the rectus abdominis muscle that will be lifted (28, 32, 36). In cases of large defects, the flap can be modified and transferred as an extended flap, drawn obliquely towards the midaxillary line. The extended VRAM flap can take up to 40 x 9cm in size (28, 35, 37).

The dissection of the VRAM flap is done carefully to preserve the largest number of medial and lateral perforators. The rectus abdominis muscle is incised superiorly and raised in connection to a narrow band of the anterior sheath of the musculature. Preservation of one centimeter lateral and medial of the anterior sheath reduces the incidence of bulging of the abdominal wall and hernia (35). The anterior fascia can be closed primarily or with the aid of a mesh (28, 35). In the literature, the incidence of complications at the donor site ranges from 10-40% (32, 37, 43).

The transfer of perforating flaps to the inguinal region is an advantageous alternative as it reduces the morbidity of the donor site when harvesting the flap without harming the adjacent

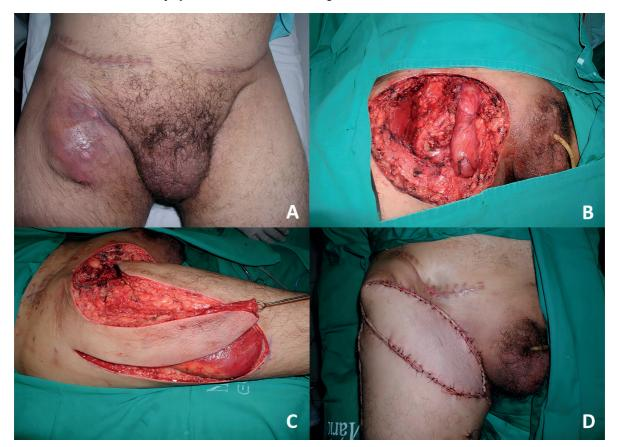

Figure 5 - Reconstruction of the inguinal region with a tensor fascia lata myocutaneous flap in a 40-year-old patient. The patient underwent resection of a lymph node metastasis on the right.

A) Preoperative; B) Intraoperative defect; C) TFL flap manufacturing; D) Inguinal reconstruction with TFL myocutaneous flap on the right.

musculature and its main vessels (39, 45). The perforating flap of the deep lower epigastric artery reduces the morbidity of the abdominal wall, but its skin island is considerably smaller than the one of the VRAM flap (34, 43).

#### Free Flaps

The use of microsurgical flaps is also a possibility for these reconstructions, however, the use of pedicled flaps reduces the operative time, usually don't require a change in the patient's position, and avoid the dissection of vessels that may suffer damage with radiotherapy (28, 35). The microsurgical technique should be reserved for cases where flaps of the abdomen or thigh cannot be used given insufficient pedicle length or excessive pedicle tension (37).

#### CONCLUSIONS

A successful reconstruction in metastatic penile cancer depends on detailed surgical planning involving the Urology and Plastic Surgery teams. The reconstruction of defects of the inguinal region with the aid of flaps contributes to faster postoperative recovery, allows for early ambulation and reduces the risk of complications (28). The use of myocutaneous flaps additionally has the benefit of minimize local morbidity in cases where radiotherapy is associated with treatment, as it reduces the risk of infections and delayed healing (32, 37, 38, 47). The shorter the recovery, the faster the patient will be able to undergo adjuvant treatments if necessary. Figure 6 - Reconstruction with bilateral fasciocutaneous flap based on the internal pudendal artery associated with a tensor fascia lata myocutaneous flap in a 63-year-old patient. The patient was submitted to penectomy and resection of bilateral lymph node metastasis that caused major defect in the inguinal and perineal regions.

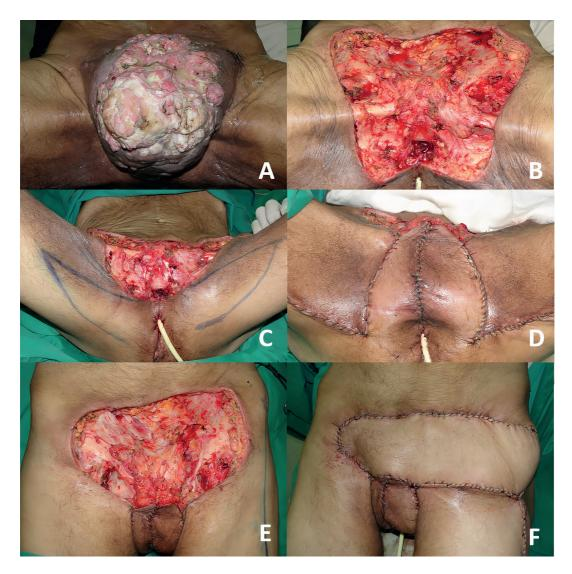

A) Preoperative; B) Intraoperative defect; C) Design of the bilateral fasciocutaneous flaps based on the internal pudendal artery; D) Rotation of the fasciocutaneous flap to the defect; E) Reconstruction of the perineal region; F) Final aspect of the reconstruction combined with TFL myocutaneous flap on the left.

# **ABREVIATIONS**

**cm** = centimeter INCA = Instituto Nacional do Câncer NCH = National Cancer Institute EAU = European Association of Urology PET-CT = Positron Emission Tomography - Computed Tomography TFL = tensor fascia lata myocutaneous flap VRAM = vertical rectus abdominis myocutaneous flap

# **CONFLICT OF INTEREST**

None declared.

## REFERENCES

- Aita GA, Zequi SC, Costa WH, Guimarães GC, Soares FA, Giuliangelis TS. Tumor histologic grade is the most important prognostic factor in patients with penile cancer and clinically negative lymph nodes not submitted to regional lymphadenectomy. Int Braz J Urol. 2016; 42:1136-43.
- [No Authors]. Penile Cancer Treatment (PDQ®)-Health Professional Version. National Cancer Institute 2021. [internet]. Available at. <a href="https://www.cancer.gov/types/penile/hp/penile-treatment-pdq">https://www.cancer.gov/types/penile/hp/penile-treatment-pdq</a>>
- de Carvalho JP, Patrício BF, Medeiros J, Sampaio FJ, Favorito LA. Anatomic aspects of inguinal lymph nodes applied to lymphadenectomy in penile cancer. Adv Urol. 2011;2011:952532.
- da Costa WH, Rosa de Oliveira RA, Santana TB, Benigno BS, da Cunha IW, de Cássio Zequi S, et al. Prognostic factors in patients with penile carcinoma and inguinal lymph node metastasis. Int J Urol. 2015; 22:669-73.
- Ornellas AA, Kinchin EW, Nóbrega BL, Wisnescky A, Koifman N, Quirino R. Surgical treatment of invasive squamous cell carcinoma of the penis: Brazilian National Cancer Institute long-term experience. J Surg Oncol. 2008; 97:487-95.
- 6. Chahoud J, Kohli M, Spiess PE. Management of Advanced Penile Cancer. Mayo Clin Proc. 2021; 96:720-32.
- Ahmed ME, Khalil MI, Kamel MH, Karnes RJ, Spiess PE. Progress on Management of Penile Cancer in 2020. Curr Treat Options Oncol. 2020; 22:4.
- Favorito LA, Nardi AC, Ronalsa M, Zequi SC, Sampaio FJ, Glina S. Epidemiologic study on penile cancer in Brazil. Int Braz J Urol. 2008; 34:587-91; discussion 591-3.
- Câncer de pênis, Tipos de câncer. Instituto Nacional do Câncer (INCA) 2021. [Internet]. Available at. <a href="https://www.inca.gov.br/tipos-de-cancer/cancer-de-penis">https://www.inca.gov.br/tipos-de-cancer/cancer-de-penis</a>
- Culkin DJ, Beer TM. Advanced penile carcinoma. J Urol. 2003; 170 (2 Pt 1):359-65.
- 11. Akers C, Holden F. An overview of the diagnoses and treatments for penile cancer. Br J Nurs. 2020; 29:S6-S14.
- Hakenberg OW, Compérat E, Minhas S, Necchi A, Protzel C, Watkin N. Guidelines Associate: Penile Cancer. European Association of Urology. [Internet]. Available at. <https://uroweb.org/guideline/penile-cancer/>
- Koifman L, Vides AJ, Koifman N, Carvalho JP, Ornellas AA. Epidemiological aspects of penile cancer in Rio de Janeiro: evaluation of 230 cases. Int Braz J Urol. 2011; 37:231-40; discussion 240-3.

- Spiess PE, Horenblas S, Pagliaro LC, Biagioli MC, Crook J, Clark PE, et al. Current concepts in penile cancer. J Natl Compr Canc Netw. 2013; 11:617-24.
- 15. Diorio GJ, Leone AR, Spiess PE. Management of Penile Cancer. Urology. 2016; 96:15-21.
- Johnston MJ, Nigam R. Recent advances in the management of penile cancer. F1000Res. 2019; 8:F1000 Faculty Rev-558.
- Johnson TV, Hsiao W, Delman KA, Jani AB, Brawley OW, Master VA. Extensive inguinal lymphadenectomy improves overall 5-year survival in penile cancer patients: results from the Surveillance, Epidemiology, and End Results program. Cancer. 2010; 116:2960-6.
- O'Brien JS, Perera M, Manning T, Bozin M, Cabarkapa S, Chen E, et al. Penile Cancer: Contemporary Lymph Node Management. J Urol. 2017; 197:1387-95.
- Bandini M, Spiess PE, Pederzoli F, Marandino L, Brouwer OR, Albersen M, et al. A risk calculator predicting recurrence in lymph node metastatic penile cancer. BJU Int. 2020; 126:577-85.
- 20. Shabbir M, Kayes O, Minhas S. Challenges and controversies in the management of penile cancer. Nat Rev Urol. 2014; 11:702-11.
- 21. Brouwer OR, Chade D. Editorial: Updates on penile cancer management: where do we stand, and how to move forward? Curr Opin Urol. 2020; 30:200-201.
- 22. Heinlen JE, Buethe DD, Culkin DJ. Advanced penile cancer. Int Urol Nephrol. 2012; 44:139-48.
- Kroon BK, Horenblas S, Lont AP, Tanis PJ, Gallee MP, Nieweg OE. Patients with penile carcinoma benefit from immediate resection of clinically occult lymph node metastases. J Urol. 2005; 173:816-9.
- 24. Koifman L, Hampl D, Koifman N, Vides AJ, Ornellas AA. Radical open inguinal lymphadenectomy for penile carcinoma: surgical technique, early complications and late outcomes. J Urol. 2013; 190:2086-92.
- Maciel CVM, Machado RD, Morini MA, Mattos PAL, Dos Reis R, Dos Reis RB, et al. External validation of nomogram to predict inguinal lymph node metastasis in patients with penile cancer and clinically negative lymph nodes. Int Braz J Urol. 2019; 45:671-8.
- Chipollini J, Azizi M, Lo Vullo S, Mariani L, Zhu Y, Ye DW, et al. Identifying an optimal lymph node yield for penile squamous cell carcinoma: prognostic impact of surgical dissection. BJU Int. 2020; 125:82-8.
- 27. Delacroix SE Jr, Pettaway CA. Therapeutic strategies for advanced penile carcinoma. Curr Opin Support Palliat Care. 2010; 4:285-92.

- Murthy V, Gopinath KS. Reconstruction of groin defects following radical inguinal lymphadenectomy: an evidence based review. Indian J Surg Oncol. 2012; 3:130-8.
- 29. Sharma P, Zargar H, Spiess PE. Surgical Advances in Inguinal Lymph Node Dissection: Optimizing Treatment Outcomes. Urol Clin North Am. 2016; 43:457-68.
- Gravvanis A, Caulfield RH, Mathur B, Ramakrishnan V. Management of inguinal lymphadenopathy: immediate sartorius transposition and reconstruction of recurrence with pedicled ALT flap. Ann Plast Surg. 2009; 63:307-10.
- Skeppner E, Andersson SO, Johansson JE, Windahl T. Initial symptoms and delay in patients with penile carcinoma. Scand J Urol Nephrol. 2012; 46:319-25.
- Combs PD, Sousa JD, Louie O, Said HK, Neligan PC, Mathes DW. Comparison of vertical and oblique rectus abdominis myocutaneous flaps for pelvic, perineal, and groin reconstruction. Plast Reconstr Surg. 2014; 134:315-23.
- 33. Kotick JD, Sandelin RS, Klein RD. Deep Inferior Epigastric Perforator Free Flaps for Use in Complicated Groin Wound Repair: A Case Report of Severe Groin Scar Contracture and Review of Pedicled and Free Flaps in Groin Wound Repair. J Hand Microsurg. 2017; 9:101-6.
- 34. Arvanitakis M, Schlagnitweit P, Franchi A, Fritsche E, Chen YC, Scaglioni MF. Groin defect reconstruction with perforator flaps: Considerations after a retrospective single-center analysis of 54 consecutive cases. J Plast Reconstr Aesthet Surg. 2019; 72:1795-804.
- Parrett BM, Winograd JM, Garfein ES, Lee WPA, Hornicek FJ, Austen WG Jr. The vertical and extended rectus abdominis myocutaneous flap for irradiated thigh and groin defects. Plast Reconstr Surg. 2008; 122:171-7.
- Weichman KE, Matros E, Disa JJ. Reconstruction of Peripelvic Oncologic Defects. Plast Reconstr Surg. 2017; 140:601e-612e.
- Mericli AF, Martin JP, Campbell CA. An Algorithmic Anatomical Subunit Approach to Pelvic Wound Reconstruction. Plast Reconstr Surg. 2016; 137:1004-17.
- Saito A, Minakawa H, Saito N, Isu K, Hiraga H, Osanai T. Clinical experience using a tensor fascia lata flap in oncology patients. Surg Today. 2014; 44:1438-42.
- Alkon JD, Smith A, Losee JE, Illig KA, Green RM, Serletti JM. Management of complex groin wounds: preferred use of the rectus femoris muscle flap. Plast Reconstr Surg. 2005; 115:776-83; discussion 784-5.

- Weinstein B, King KS, Triggs W, Harrington MA, Pribaz J. Bilobed Gracilis Flap: A Novel Alternative for Pelvic and Perineal Reconstruction. Plast Reconstr Surg. 2020; 145:231-4.
- Sörelius K, Schiraldi L, Giordano S, Oranges CM, Raffoul W, DI Summa PG. Reconstructive Surgery of Inguinal Defects: A Systematic Literature Review of Surgical Etiology and Reconstructive Technique. In Vivo. 2019; 33:1-9.
- 42. Gosain AK, Yan JG, Aydin MA, Das DK, Sanger JR. The vascular supply of the extended tensor fasciae latae flap: how far can the skin paddle extend? Plast Reconstr Surg. 2002; 110:1655-61; discussion 1662-3.
- LoGiudice JA, Haberman K, Sanger JR. The anterolateral thigh flap for groin and lower abdominal defects: a better alternative to the rectus abdominis flap. Plast Reconstr Surg. 2014; 133:162-8.
- 44. Lin CT, Wang CH, Ou KW, Chang SC, Dai NT, Chen SG, et al. Clinical applications of the pedicled anterolateral thigh flap in reconstruction. ANZ J Surg. 2017; 87:499-504.
- Benichou L, Caillot A, Vacher C. Groin reconstruction using a pedicled anterolateral thigh flap. J Visc Surg. 2016; 153:77-80.
- 46. Yazar Ş, Eroğlu M, Gökkaya A, Semerciöz A. The repair of complex penile defect with composite anterolateral thigh and vascularized fascia lata flap. Ulus Travma Acil Cerrahi Derg. 2015; 21:223-7.
- 47. Larson JD, Altman AM, Bentz ML, Larson DL. Pressure ulcers and perineal reconstruction. Plast Reconstr Surg. 2014; 133:39e-48e.
- Robert Jan Bloch. Retalhos Fasciais Fasciocutâneos e Osteomiofasciocutâneos. Thieme Revinter, First Edition. 2001 Chapter 17; pp. 181-5.
- 49. Whetzel TP, Lechtman AN. The gracilis myofasciocutaneous flap: vascular anatomy and clinical application. Plast Reconstr Surg. 1997; 99:1642-52; discussion 1653-5.
- 50. Sbitany H, Koltz PF, Girotto JA, Vega SJ, Langstein HN. Assessment of donor-site morbidity following rectus femoris harvest for infrainguinal reconstruction. Plast Reconstr Surg. 2010; 126:933-40.
- 51. Peters W, Cartotto R, Morris S, Jewett M. The rectus femoris myocutaneous flap for closure of difficult wounds of the abdomen, groin, and trochanteric areas. Ann Plast Surg. 1991; 26:572-6.

- 52. Katsogridakis E, Pokusevski G, Perricone V. The role of sartorius muscle flaps in the management of complex groin wounds. Interact Cardiovasc Thorac Surg. 2019; 28:635-7.
- Hashimoto I, Abe Y, Nakanishi H. The internal pudendal artery perforator flap: free-style pedicle perforator flaps for vulva, vagina, and buttock reconstruction. Plast Reconstr Surg. 2014; 133:924-33.
- 54. Nelson RA, Butler CE. Surgical outcomes of VRAM versus thigh flaps for immediate reconstruction of pelvic and perineal cancer resection defects. Plast Reconstr Surg. 2009; 123:175-83.

Correspondence address: Roberta Alvares Azevedo, MD Avenida Armando Lombardi, 1.000 - BL 02, SL 204 Rio de Janeiro, RJ, 22640-000 E-mail: robertaalvares@live.com