

# Interface infectious keratitis after anterior and posterior lamellar keratoplasty. Clinical features and treatment strategies. A review

Luigi Fontana,<sup>1</sup> Antonio Moramarco,<sup>1</sup> Erika Mandarà,<sup>1</sup> Giuseppe Russello,<sup>2</sup> Alfonso Iovieno<sup>1,3</sup>

### ABSTRACT

<sup>1</sup>Ophthalmology Unit, Azienda USL – IRCCS di Reggio Emilia, Reggio Emilia, Italy <sup>2</sup>Microbiology Unit, Azienda USL – IRCCS di Reggio Emilia, Reggio Emilia, Italy <sup>3</sup>Department of Ophthalmology and Visual Science, University of British Columbia, Vancouver, British Columbia, Canada

#### Correspondence to

Dr Luigi Fontana, Ophthalmology Unit, Azienda USL - IRCCS di Reggio Emilia, Reggio Emilia 42010, Italy; luifonta@gmail.com

Received 23 July 2018 Revised 1 October 2018 Accepted 3 October 2018 Published Online First 24 October 2018

Interface infectious keratitis (IIK) is a novel corneal infection that may develop after any type of lamellar keratoplasty. Onset of infection occurs in the virtual space between the graft and the host where it may remain localised until spreading with possible risk of endophthalmitis. A literature review identified 42 cases of IIK. Thirty-one of them occurred after endothelial keratoplasty and 12 after deep anterior lamellar keratoplasty. Fungi in the form of Candida species were the most common microorganisms involved, with donor to host transmission of infection documented in the majority of cases. Donor rim cultures were useful to address the infectious microorganisms within few days after surgery. Due to the sequestered site of infection, medical treatment, using both topical and systemic antimicrobials drugs, was ineffective on halting the progression of the infection. Injection of antifungals, right at the graft-host interface, was reported successful in some cases. Spreading of the infection with development of endophthalmitis occurred in five cases after Descemet stripping automated endothelial keratoplasty with severe sight loss in three cases. Early excisional penetrating keratoplasty showed to be the treatment with the highest therapeutic efficacy, lowest rate of complications and greater visual outcomes.

#### INTRODUCTION

Microbial infection of a corneal transplant is a complication that is a bane to all corneal surgeons, the sequelae of which can be devastating. Although infrequent, in the early postoperative period, keratitis after keratoplasty may threaten corneal graft clarity and result in severe vision loss and, in worst cases, may cause endophthalmitis with potential need for enucleation.

During the last two decades, lamellar keratoplasty (LK), in the forms of anterior lamellar keratoplasty (ALK) and endothelial keratoplasty (EK), has largely supplanted penetrating keratoplasty (PK) for selective replacement of the diseased corneal stroma or damaged endothelium.<sup>1</sup> Advantages of these techniques are reduced risk of allograft rejection, shorter postoperative steroid treatment, early removal of sutures, no 'open-sky' surgery and preservation of globe integrity.<sup>2</sup> All these benefits contribute to the reduced risk of early and late complications occurring after LK when compared with PK. Common feature to all LK procedures is the formation of a surface of contact between the donor graft and the recipient bed, namely, graft-host interface.<sup>3</sup> Infection arising at this anatomical level represents a rare peculiar complication that may develop after all forms of LK. Diagnosis and treatment of this type of keratitis is a challenge for the surgeon due to the sequestered location of the infection in the deep stroma, with impaired access for microbiological testing and penetration of antimicrobial drugs. For these reasons, diagnosis of the infectious agent may be delayed or remain presumptive and treatment is often initiated empirically.

Cases of corneal interface infection after both anterior and posterior lamellar keratoplasty are reported in the literature. Due to its infrequent occurrence, knowledge of this new form of infection is limited and treatment strategies as well as clinical outcomes widely vary according to different authors.

The purpose of this review is to describe the clinical features of interface infectious keratitis (IIK) occurring after ALK and EK and to analyse the treatment outcomes in order to establish a rationale for therapy.

## METHOD OF LITERATURE SEARCH

We searched PubMed database (1949-2018) and Ovid Medline (1946-2018) for peer-reviewed publications relevant to the topic of corneal interface infection following lamellar keratoplasty. Key words included: keratitis, corneal interface infection, deep anterior lamellar keratoplasty (DALK), endothelial keratoplasty (EK), Descemet stripping automated endothelial keratoplasty (DSAEK) and Descemet membrane endothelial keratoplasty (DMEK). We did not use any date or language restrictions in the electronic searches. Articles in all languages were considered, provided that the non-English articles included English abstracts. The last electronic search was made on June 2018. Data on patients anagraphic, keratoplasty procedure, time to onset of infection, microorganism isolates, therapy and visual acuity were compiled using Microsoft Excel software V.15.25 (Microsoft, Redmond, Washington, USA) and summarised using SPSS software V.20 for Microsoft Windows.

#### RESULTS

The literature search retrieved 122 titles and abstracts in English or with English translations. All papers available were reviewed by two authors (LF and EM) to check for adherence to the topic



Check for updates

© Author(s) (or their employer(s)) 2019. Re-use permitted under CC BY-NC. No commercial re-use. See rights and permissions. Published by BMJ.

To cite: Fontana L, Moramarco A. Mandarà E. et al. Br J Ophthalmol 2019;103:307-314.

interface infection following lamellar keratoplasty. We selected 18 single case reports and eight case series of patients who developed infection originating at the graft-host interface after anterior or posterior LK. Cases where onset of infection did not originate in the graft-host interface were omitted. Single cases, part of case series, not referable to IIK were excluded from the analysis (ie, Tsui *et al*<sup>4</sup> cases 1, 2, 3, 4, 5, 8, 9).

Patient characteristics and clinical outcomes of all cases included in this review are reported separately in tables 1 and 2 according to the type of surgery: DALK and EK. In the latter group, we included patients who underwent either DSAEK or DMEK.

## Deep anterior lamellar keratoplasty

Twelve cases (11 case reports)<sup>5-15</sup> of IIK, developed after DALK, are reported in the literature since 1999 (table 1). The causative microorganism was *Candida* spp in seven cases (63%) and *Klebsiella pneumoniae, Rhodotolura* spp, *Actinomyces* spp and *Mycobacterium* spp in four cases. Infectious organisms were identified from cultures of the excised donor buttons in 10 cases and from the liquid employed to rinse the graft–host interface in one case. Donor rim cultures, obtained in five cases, resulted negative in two cases and positive in three cases, with correspondence to the organisms identified in the recipients. Culture results were available 5–7 days after surgery.

The median time to development of clinical infection, calculated for all patients, was 29 days (range 2-120 days). Infection was managed initially with topical and systemic antifungals in combination with antibiotics. The choice of a specific drug was made on the available information resulting from donor rim and/or excised donor button cultures. None except one patient<sup>15</sup> responded to medical treatment alone and 9 out of 12 patients required excisional PK with removal of the infected donor button and the host Descemet membrane (DM). One case was successfully treated by simply replacing the donor button, while preserving the intact host DM.<sup>5</sup> Irrigation of the donor-host interface with and without antifungals, attempted in six cases, resulted successful in only one case<sup>11</sup> and caused DM rupture in three cases. None of the patients developed endophthalmitis and no recurrence of infection was observed during follow-up. Median best spectacle corrected visual acuity (BSCVA) at 4-6 months follow-up was 20/30 (range 20/630-20/20).

## Endothelial keratoplasty

Thirty-one cases (17 case reports)<sup>16-33</sup> of IIK, developed after EK, are reported in the literature since 2009 (table 2). Twenty-nine of them occurred after DSAEK and two after DMEK. Infectious microorganisms were identified in 28 patients from cultures of the explanted donor lenticules (15 cases) or from aqueous and vitreous taps (13 cases). The remaining three cases were diagnosed and treated empirically as fungal infection on the basis of their clinical appearance.<sup>24 31</sup> Candida spp was isolated in 21 specimens (75%) and Aspergillus fumigatus in one case, while bacteria in the form of Staphylococcus aureus (two cases), Staphylococcus epidermidis (one case), Enterococcus faecalis (one case) and Nocardia spp (one case) were identified in the remaining patients. Donor rim cultures, obtained in 28 cases, resulted negative in 13 cases and positive for Candida spp in the other 15 cases. Correspondence between the infectious microorganisms isolated from specimens and the ones cultured from positive donor rim was found in all patients.

The median time to development of clinical infection, in these patients, was 28 days (range 1–120 days). Rim cultures results

became available after a median time of 5.5 days (range 3–14 days) after surgery.

Despite combined topical and systemic antifungals, medical treatment alone was unsuccessful in halting the progression of the infection in all except one case.<sup>17</sup> Surgical intervention by means of lenticule removal, intracameral and/or intravitreal antifungals injections and eventually PK was required to eradicate the infection in the majority of patients. In three cases, regression of infection was obtained with multiple intrastromal injections of amphotericin B (5 mg/mL) or voriconazole (50 mg/mL) inoculated closest possible to the graft–host interface, causing temporary focal graft detachment.<sup>24 31</sup>

Of all patients, five (16%) developed endophthalmitis and required pars plana vitrectomy and three (9%) developed surgical postoperative complications with severe sight loss. Median BSCVA measured 4–12 months after resolution of infection was 20/40 (range 20/500–20/20).

## DISCUSSION

IIK represents a subset of infectious keratitis originating at the graft-host interface and occurring exclusively after LK procedures. A recent report of the Eye Bank Association of America<sup>34</sup> encompassing 4 years (2017-2010) of activity, reported a cumulated frequency of postkeratoplasty infection of 0.026% for fungal and bacterial agents together, with a higher rate of fungal isolates (63%). The frequency of fungal infections after LK was nearly the double than PK, being 0.023% and 0.012%, respectively. The rate of fungal infection after anterior lamellar keratoplasty was 0.052% and 0.022% after EK. According to this report, there might be an increasing trend of occurrence of postkeratoplasty fungal infection since the introduction of EK as the procedure of choice for the treatment of corneal endothelial failure. A single-centre review of 1088 consecutive DSAEK surgeries, over an 8 years time lapse, reported 10 (0.92%) cases of interface infection, seven of them with culture positive results.<sup>25</sup> We should consider that the overall perception of an increased risk of fungal infection after EK may be the consequence of over-reporting a novel complication occurring after a new surgical procedure. Due to the lack of a physiological hypothesis, whether IIK may represent a significant threat after LK remains is yet to be defined.

Tissue manipulation either in the eye bank or in the operating room does not seem to influence the postoperative risk of bacterial or fungal infection.<sup>34 35</sup> In our review, postoperative interface keratitis occurred using tissues for EK prepared either by surgeons in the operating room (13 cases) or by eye bank technicians (eight cases). Correlation between recipient and donor rim isolates was found for most of the tissues prepared in eye banks, indicating the donor and not the processing as the source of infection. In this respect, Brothers *et al*<sup>36</sup> demonstrated that tissue warming during EK processing is responsible for promoting Candida growth in donor rims, advocating antifungal drug supplementation of storage media. Ritterband *et al*<sup>37</sup> proved the efficacy of added voriconazole to Optisol GS on reducing the rate of positive rim cultures. Organ culture is the preferred method of cornea preservation in Europe. With this storage method, prolonged storage time allows to conduct routine microbiology tests and to identify and discard contaminated corneas before they are issued for transplantation.<sup>38</sup> To date, lack of strong evidence of effectiveness of antifungals in storage media kept at hypothermic temperature ( $2^{\circ}C-8^{\circ}C$ ), along with doubts regarding safety for the corneal endothelial cells, are presently not advising the addition of antifungals to cold storage media.<sup>34</sup>

Table 1	Literature rev	riew of cli	Literature review of clinical cases and case series of interface ke	ries of int	erface keratitis f	ratitis following DALK	ALK				
	Patients (n)	nts Age (years)	Microorganism isolated )	Time to infection onset (day)	Donor rim culture	Time to positive donor rim culture report (day)	Medical treatment topical and /or systemic	Surgical treatment	Endophtha Imitis	Visual outcome (BSCVA Snellen)	Postoperative complications
Panda <i>et al</i> <sup>5</sup>	-	55	Rhodotorula sp (donor button+interface biopsy)	5	Ŀ	E	Topical natamycin 5% Amphotericin B 0.15%	Donor button exchange	No	Ŀ	No
Fontana <i>et al</i> <sup>6</sup>	-	30	<i>Candida albicans</i> (donor button)	28	C. albicans	2	Topical amphotericin B (3 mg/mL) Liposomal amphotericin B (3 mg/kg) IV	Donor button exchange+interface amphotericin B (5 µg/0.1 mL) PK	No	20/25	No
Kanavi <i>et al</i> <sup>7</sup>	2	21	<i>Candida glabrata</i> (donor button)	60	nr	л	Topical amphotericin B, oral ketoconazole 400 mg once in a day	Interface irrigation with DM rupture PK	No	ы	No
		25	C. <i>albicans</i> (donor button)	75	ц	n	Natamycin 5%, oral ketaconazole 400 mg once in a day	PK	No	л	No
Zarei-Ghanavati <i>et al</i> <sup>8</sup>	ati <i>et al</i> <sup>8</sup> 1	35	Klebsiella pneumoniae (donor button)	2	Klebsiella pneumoniae	2	Topical vancomycin (50 mg/mL), ceftazidime (50 mg/mL)	PK	No	20/20	No
Caretti <i>et al</i> <sup>9</sup>	~	21	Actinomyces species (donor button)	9	ц	nr	Topical ofloxacin 0.3%, betamethasone 0.13%+chloramphenicol 0.25%, amphotericin B	PK PK graft exchange	No	20/25	No
Bahadir e <i>t al</i> <sup>10</sup>	-	23	Candida species (donor button)	30	Not performed	па	Topical amphotericin B (5 µg/mL), cefuroxime (1 mg/mL) Liposomal amphotericin B (3 mg/mL) IV Oral itraconazole 200 mg OD	Interface irrigation DM rupture PK	No	'n	No
Sedaghat <i>et al</i> ' <sup>11</sup>	1	18	<i>C. albicans</i> (irrigation liquid)	120	Negative	nr	Topical ceftazidime (50 mg/mL), vancomycin (50 mg/mL), natamycin 5%	<ul> <li>Interface irrigation (amphotericin B 0.15%) DM rupture</li> </ul>	No	20/30	No
Wesse et al <sup>12</sup>	<del>~</del>	39	Candida orthopsilosis (donor button)	ъ	Yeasts	9	Topical voriconazole, oral voriconazole 400 mg two times a day	Interface irrigation voriconazole (0.25 mg/ mL)+amphotericin B (0.5 mg/mL) PK	/ No	20/630	No
Murthy <i>et al</i> <sup>13</sup>	~	26	Atypical Mycobacterium (donor button)	06	ц	nr	Topical amikacin 2.5%	Donor button exchange PK	No	20/40	No
Le <i>et al</i> <sup>14</sup>	-	31	C. glabrata (donor button)	9	Medium culture negative Donor rim culture not performed	ъ	Topical levofloxacin 0.5%, fluconazole 0.5%	Interface irrigation cefuroxime 5%+fluconazole (0.8 g/l) donor button exchange PK	No	20/40	No
Kodavoor <sup>15</sup>	-	32N	Negative	06	nr	nr	Topical voriconazole, natamycin, oral itraconazole 100 mg twice a day	None	No	20/80	Leucomatous scar
	-	-			-		-				

BSCVA, best-spectacle corrected visual acuity; DM, Descemet membrane; PK, penetrating keratoplasty; na, not applicable; nr, not reported.

PatientsAgeType ofDonor18005AEKUncut28005AEKUncut28005AEKncut17205AEKncut28105AEKncut17205AEKncut17605AEKncut17605AEKncut17605AEKncut17605AEKncut17605AEKncut17405AEKncut17405AEKncut26905AEKncut26905AEKncut36905AEKncut405AEKncut17405AEKncut26905AEKncut36905AEKncut405AEKncut56905AEK6905AEKncut76905AEK705AEKncut805AEKncut805AEKncut805AEKncut805AEKncut905AEKncut905AEKncut905AEKncut905AEKncut905AEKncut905AEKncut905AEKncut905AEKncut905AEKncut9	solated	Time to					Vision	
80 DSAEK Uncut 80 DSAEK nr 80 DSAEK nr 72 DSAEK Uncut 76 DSAEK Uncut 76 DSAEK Uncut 76 DSAEK nr 78 nr 69 DSAEK nr		infection onset Donor rim (days) culture	Time to positive donor rim culture report (days)	Medical treatment topical and /or systemic Surgical treatment	Surgical treatment	Endophtha Imitis	visual outcome (BSCVA Snellen)	Postoperative complications
2     80     bsack     IT       80     bsack     in       80     bsack     in       1     72     bsack     Unut       1     75     bsack     Unut       1     76     bsack     Unut       1     76     bsack     In       2     bsack     In     In       3     bsack     In     In       4     bsack     In     In       5     bsack     In     In		C. albicans	5	None	Donor lenticule removal then PK	No	NPL	Phtisis bulbi Enucleation
80     DSAEK     nr       1     72     DSAEK     Uncut       2     81     DSAEK     Uncut       1     76     DSAEK     Uncut       1     76     DSAEK     Uncut       1     76     DSAEK     Uncut       2     DSAEK     Uncut       1     76     DSAEK     Incut       2     DSAEK     Incut       3     DSAEK     Incut	39 (de	C. albicans, Candida glabrata, Streptococcus	3 ata,	Topical amphotericin B 0.15% Oral fluconazole 200 mg two times a day	Donor lenticule exchange+intracameral amphotericin B (5 µg/0.1 mL)	N	20/50	N
172DSAEKUncut281DSAEKPrecut76DSAEKUncut176DSAEKUncut176DSAEKnrut174DSAEKnr269DSAEKPrecut	<i>C. albicans</i> 41 (anterior comeal infiltrate scraping)	C. albicans, C. glabrata, Streptococcus	m	Topical amphotericin B 0.15% Oral fluconazole 200 mg two times a day	Intracameral amphotericin B (5 μg/0.1 mL)×2 Intravitreal amphotericin B (10 μg/0.1 mL) Peripheral patch graft	N	20/40	9
2     81     DSAEK     Precut       76     DSAEK     Uncut       1     76     DSAEK     Uncut       1     76     DSAEK     Incut       1     76     DSAEK     Incut       2     69     DSAEK     Precut	C. <i>parapsilosis</i> 2 (aqueous and vitreous tap)	Negative	па	Topical amphotericin B (1 mg/mL) Oral voriconazole 200 two times a day	Intravitreal amphotericin B (0.1 mg)×3 PK +vitrectomy	Yes	20/40	No
76 DSAEK Uncut 1 76 DSAEK Uncut 1 62 DSAEK nr 1 74 DSAEK nr 2 69 DSAEK Precut	a ticule)	C. glabrata	m	Topical amphotericin B 0.15% Oral voriconazole 100 two times a day	PK+intravitreal amphotericin B (10 µg/0.1 mL)	No	20/25	No
1 76 DSAEK Uncut 1 62 DSAEK nr 1 74 DSAEK nr 2 69 DSAEK Precut	21 :raping)	Negative	7	Topical amphotericin B 0.15% Oral fluconazole 200 mg two times a day	¥	N	NPL	Supra choroidal haemorrhage Phtisis bulbi
1 62 DSAEK nr 1 74 DSAEK nr 2 69 DSAEK Precut	C. albicans 90 (donor lenticule, aqueous+vitreous taps)	Not tested	ца	Voriconazole 200 mg two times a day intravenous Topical voriconazole	Donor lenticule removal+vitrectomy PK+trabeculectomy	Yes	20/200	N
1 74 DSAEK nr 2 69 DSAEK Precut	<i>: fumigatus</i> 30 ticule)	Negative	па	Natamycin 5% Voriconazole 200 mg two times a day	X	No	20/40	No
2 69 DSAEK Precut	34 ap)	C. albicans	ı	Topical voriconazole 1%+micafungin 0.1% Intravenous voriconazole 200 mg two times a day	Donor lenticule removal+posterior stroma debridement 4 months later PK+gonioplasty+intraocular lens exchange	No	20/22	N
	7 ticule)	C. albicans	ıı	Topical amphotericin B+voriconazole Oral fluconazole 200 mg two times a day	Donor lenticule removal Intracameral amphotericin B (5 mg) +vancomycin (1 mg)+ceftazidine (2.2 mg) PK+glaucoma tube	N	20/30	N
54 DSAEK Precut C. <i>albicans</i> (donor lenticule)	49 ticule)	C. albicans	л	Topical amphotericin B (2 mg/mL)+voriconazole 1%. Oral fluconazole 200 mg two times a day	Intravitreal amphotericin B (5 µg/0.1 mL)×4 Lenticule removal PK	No	20/80 (previous RD surgery)	No
Tu 2 66 DSAEK nr Not assessed et al $^{24}$	ed 90	Negative	па	Oral fluconazole 200 mg two times a day	Several intrastromal amphotericin B (5 µg/mL)	No	20/500	Corneal oedema
70 DSAEK nr Not assessed	ed 49	Negative	па	Oral voriconazole 100 mg BD	Intrastiomal voriconazole (50 mg/mL) weekly for 3 weeks	No	20/60	No

Patients (n)	ints Age (years)	Type of surgery	Donor preparation	Microorganism isolated from specimens	Time to infection onset (days)	Donor rim culture	Time to positive donor rim culture report (days)	Medical treatment topical and <i>l</i> or systemic Surgical treatment	Surgical treatment	Endophtha Imitis	Visual outcome (BSCVA Snellen)	Postoperative complications
Nahum 7 et al <sup>25</sup>	52	DSAEK for all	Uncut for all cases	Candida parapsilosis	112	Negative for all cases	na for all cases	Same treatment for all patients.			20/20	No
	83	cases		Staphylococcus aureus	56			Topical fortified antibiotics and antifungals.			20/100	No
	67				21						20/100	No
	70			<i>Candida parapsilosis</i> (donor lenticule)							20/200	No
	63			Nocardia species	28				Same procedure for all patients.	Not for all cases	20/50	No
				Staphylococcus					PK+intracameral amphotericin B amikacin vancomvcin			
	63			<i>C. albicans</i> (donor lenticule)				No	ceftazidime			
	71			Staphylococcus	28			No				
;					711							
Weng <i>et al</i> <sup>26</sup> 1	80	DSAEK	Ĕ	<i>C. glabrata</i> (donor lenticule and vitreous tap)	28	Candida glabrata	و	Topical amphotericin B 0.15%, vancomycin (50 mg/mL), tobramycin (14 mg/mL). Oral fluconazole 200 mg once a day	Lenticule removal+pars plana vitrectomy+intravitreal amphotericin B, vancomycin, ceftazidime	Yes	20/200	Corneal oedema
Hsu <i>et al<sup>27</sup></i> 1	45	DSAEK	È	<i>C. albicans</i> (aqueous tap, donor lenticule)	-	C. albicans	'n	Topical voriconazole 1% Oral fluconazole 200 mg two times a day	Donor lenticule removal+intravitreal voriconazole 100 µg PK+pars plana vitrectomy Repeat vitrectomy+glaucoma tube	Yes	20/100	N
Villarubia <i>et af<sup>a</sup></i> 1	73	DSAEK	Uncut	<i>C. albicans</i> (donor lenticule)	10	C. albicans	10	Topical voriconazole 1% Oral voriconazole 200 mg once a day	Intracameral voriconazole 0.15 PK+intracameral and intravitreal voriconazole 0.1% Repeat PK+pars plana vitrectomy+glaucoma	No	WH	Optic atrophy
Tsui et al <sup>4</sup> 2	85	DSAEK	Precut	<i>C. albicans</i> (donor lenticule)	20	C. albicans	-	Topical amphotericin B 0.15%	Multiple intracameral amphotericin B 5 µg/0.1 mL	No	20/40	No
	75		Precut	<i>C. albicans</i> (donor lenticule)	20	C. glabrata	1	Oral fluconazole 200 mg once a day	Donor lenticule exchange PK	No	20/40	No
Wilde <i>et al</i> <sup>29</sup> 1	57	DSAEK	Uncut	Scopulariopsis gracilis species	2	<i>S. gracilis</i> species	2	Topical amphotericin B 0.15% Topical voriconazole 1% Oral voriconazole 200 mg two times a day	Donor lenticule removal+multiple amphotericin B 5 µg/0.1 mL PK	No	20/40	No
Thompson <i>et al</i> <sup>30</sup> 1	75	DMEK	Prestripped	<i>C. glabrata</i> (donor lenticule)	œ	C. albicans	2	Topical voriconazole 1% Oral voriconazole 100 mg two times a day	Intracameral and intravitreal voriconazole 100 µg Donor lenticule removal DSAEK	N	20/60	N
Tu <i>et al<sup>a</sup>l</i> 1	61	DMEK	nr	Not assessed	30	C. glabrata	14	Oral fluconazole 200 mg two times a day	Two intrastromal amphotericin B 5 µg/0.1 mL	No	20/25	No
Porter <i>et al</i> <sup>32</sup> 1	68	DSAEK	n	Enterococcus faecalis	120	Not tested	na	Topical moxifloxacin 1%	PK Pars plana vitrectomy	Yes	20/50	No
Palioura 2 et al <sup>33</sup>	81	DSAEK	Precut	<i>C. albicans</i> (aqueous tap donor lenticule)	28	C. albicans	7	Topical amphotericin B (5) mg/mL+	Intracameral and	No	20/30	No
	67	DSAEK	Precut	C. albicans (acueous tan)	42	Negative	na	Voriconazole (10 mg/mL		No	20/20	No

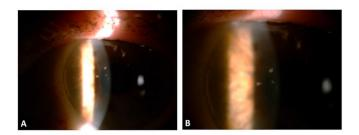

**Figure 1** *Candida glabrata* interface infection developed after Descemet membrane endothelial keratoplasty. (A) Slit-lamp photography showing multiple white infiltrates within the graft—host interface 28 days after surgery. (B) A high magnification view at the slit lamp.

Microorganisms involved in the development of IIK are more commonly fungi, in the form of Candida spp and less frequently bacteria (tables 1 and 2). In both cases, the source of infection is primarily the donor cornea, with a high correspondence between the organisms isolated from the corneoscleral rims and the ones identified in the recipients postoperatively. Regardless of the type of lamellar keratoplasty, early signs of infection may be noticed in the form of deep stromal infiltrates developing on average 1 month after surgery (tables 1 and 2). Onset of infection may occur as early as few days<sup>27</sup> and up to 3 months<sup>11</sup> after surgery, depending on the pathogenicity, microbial load and virulence of the infectious agent. A high index of suspicion is required to diagnose IIK, as it often presents with minimal inflammatory signs and symptoms. At onset, slight ocular pain and redness may be the only symptoms reported by patients, while visual acuity may be unaffected. At slit lamp examination, the cornea is usually clear, single or multiple whitish infiltrates, ranging from less than 0.5-2 mm in diameter,<sup>13</sup> located at the graft-host interface, are the only visible signs of infection (figure 1). The anterior chamber is usually quiet with no inflammation. Anterior segment optic coherence tomography is helpful to confirm the location of

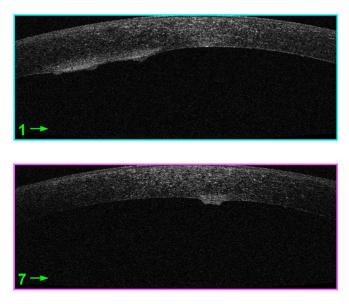

**Figure 2** *Candida glabrata* interface infection. Optical coherence tomography showing infiltrates placed anterior to the Descemet membrane within the area of the Descemet membrane endothelial keratoplasty graft.

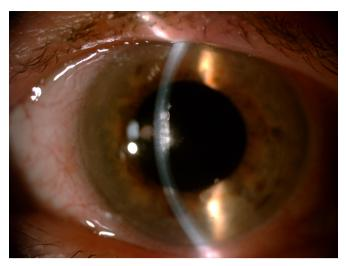

**Figure 3** *Candida glabrata* interface infection developed after Descemet membrane endothelial keratoplasty. Slit-lamp photography showing worsening of the infection with infiltrates enlargement displaying a fluffy appearance.

the infiltrates at the graft-host interface (figure 2),<sup>39 40</sup> but does not offer diagnostic hints of the causative agent.<sup>14 31</sup> In vivo confocal microscopy can be useful in cases where *Candida* spp infection is suspected by detecting hyperreflective round budding-like structures with a granular appearance, measuring 2–4  $\mu$ m, with the absence of hyphae-like structures.<sup>7 14 19 24</sup> Nonetheless, the sensitivity and specificity of this examination are highly dependent on operator experience,<sup>39 40</sup> and its diagnostic capability is yet to be confirmed in the setting of IIK.

Worsening of the infection is characterised by coalescence of the infiltrates that increase in size and assume less-defined margins, with oedema and infiltration of the overlaying stroma. The anterior chamber may show reaction with cells and seldomly hypopyon (figure 3). At this point, ocular pain and photophobia are markedly increased and visual acuity is reduced from previous visits. Hsu *et al*<sup>27</sup> reported a case of *Candida albicans* interface infection after DSAEK rapidly developing corneal perforation and endophthalmitis few days after surgery.

Due to the initial asymptomatic clinical picture and the similarity to epithelial ingrowth, IIK diagnosis and treatment are often postponed until symptoms and signs of spreading of the infection become evident. Early warning of a possible risk of infection may come from donor rim cultures that can address identification and drug sensitivities of the potential infectious microorganism within few days after surgery. This information is particularly useful in the event of an interface infection due to inherent difficulty to obtain microbiological samples, without surgical intervention and to the high correspondence between microorganisms isolated from recipient specimens and the ones cultured from donor rims (tables 1 and 2). This may hold true particularly when donor rims are infected by Candida species<sup>4 34</sup> where the risk of contamination of the donor mate cornea has also to be taken into account.<sup>17 33 34</sup> In our literature review, positive donor rim cultures were highly predictive of the infectious agents isolated from recipients, not only for the majority of fungal but also for the minority of bacterial isolates. Candida species was the isolate most commonly involved in the development of interface keratitis after both DALK and EK (DSAEK and DMEK), suggesting a possible predisposition of this microorganisms for growing in

a sequestered hypoxic environment, protected from the host immune system response.

Therapeutic algorithms for IIK are not yet defined. Conventional approach to the diagnosis and treatment of microbial keratitis is not applicable to IIK due to the deep stromal location of the infiltrates that precludes access for scrapings and cultures and impedes topical drug penetrations. Kitzman et al<sup>17</sup> described a case of IIK after DSAEK, caused by C. albicans, with an unusual extension to the corneal surface, allowing for scraping and cultures, that was successfully treated with topical antimicrobials. On the basis of the clinical appearance and of the available information (donor rim culture), treatment is usually started empirically with broad spectrum antimicrobial drops including antifungals (amphotericin B 0.15% or voriconazole 1%) and, in cases of highly suspected or proved fungal infection, with systemic antifungals (oral voriconazole 100-200 mg two times a day or oral fluconazole 200 mg two times a day). In our literature review, topical and systemic treatments were not successful alone on halting the progression of fungal and bacterial infection in the majority of DALK and EK cases, probably due to the difficulty to reach a therapeutic concentration at the site of infection. In order to provide maximum drug load exactly at the graft-host interface, irrigation of the DM after DALK and injection of antifungal drugs in the deep stroma after EK have been attempted with the aim of salvaging the graft and avoiding PK. Treatment was efficacious in some cases<sup>24 31</sup> but carries a risk of DM rupture (DALK)<sup>7 10 11</sup> or graft dislocation (EK) with a potential hazard for anterior chamber contamination. Furthermore, interface scarring may result after treatment limiting the visual outcome.<sup>24</sup>

Surgical intervention by donor graft removal was carried out in several cases with the dual purpose of reducing the microbial load and provide ample material for microbiology in order to address postoperative treatment. Disadvantage of this procedure is the risk of disseminating the infection into the anterior chamber and causing endophthalmitis. For this reason, donor lenticule removal was often followed by multiple intracameral and/or intravitreal injection of antifungals with a possible risk of toxicity for the intraocular structures. In our review, five patients (16%) with IIK after EK developed endophthalmitis requiring combined PK and pars plana vitrectomy. Among these, three were initially treated by donor lenticule removal.<sup>20 26 27</sup> To the contrary, none of the patients with IIK after DALK developed endophthalmitis, but donor graft exchange, attempted in three cases, was successful only in one.<sup>5</sup> Collected data suggests that in DALK, the host DM is temporary capable to withhold the infection and avoid dissemination, explaining the better visual outcomes and the fewer complication recorded after excisional PK in patients with DALK compared with patients with EK.

Early excisional PK with removal of the sequestered infection may be advocated as a safe and effective measure to treat a post-LK infection of fungal origin. In a large series of IIK cases after DSAEK, Nahum *et al*<sup>25</sup> described the results of early excisional PK with intracameral antimicrobials injection at the end of surgery. None of these patients developed endophthalmitis and most patients retained good visual acuity and a long-term graft clarity. Because the procedure was conducted in relatively quiet eyes, postoperative complications (ie, recurrence of infection, graft failure, macular oedema, glaucoma), frequently developing after longstanding inflammation, were few.

In conclusion, any small whitish interface opacity occurring days to weeks after any kind of LK should be followed closely and considered infectious, especially in the setting of a positive rim culture. Whenever we suspect a IIK, fungal infection by *Candida* species, originating from the donor graft, has to be considered the most likely diagnosis. Donor rim cultures of the grafted cornea as well as the mate cornea should be traced with the help of the eye bank to gather clues of the possible infectious agent. Medical treatment with direct injection of antimicrobials in the graft–host interface can be attempted to spare further surgical intervention. In view of the endophthalmitis risk, early intervention with excisional PK should be considered whenever signs of spreading of the infection become evident despite treatment.

**Contributors** LF contributed to the literature review, data collection and paper writing. EM contributed to the literature review and data collection. AM, GR and AI contributed to the paper writing.

**Funding** The authors have not declared a specific grant for this research from any funding agency in the public, commercial or not-for-profit sectors.

**Disclaimer** Authors of this paper have nothing to disclose in relation to this article. No funding was received for the publication of this article.

Competing interests None declared.

Patient consent Not required.

Provenance and peer review Not commissioned; externally peer reviewed.

**Open access** This is an open access article distributed in accordance with the Creative Commons Attribution Non Commercial (CC BY-NC 4.0) license, which permits others to distribute, remix, adapt, build upon this work non-commercially, and license their derivative works on different terms, provided the original work is properly cited, appropriate credit is given, any changes made indicated, and the use is non-commercial. See: http://creativecommons.org/licenses/by-nc/4.0/

#### REFERENCES

- 1 Tan DT, Dart JK, Holland EJ, et al. Corneal transplantation. Lancet 2012;379:1749–61.
- 2 Kymionis GD, Mikropoulos DG, Portaliou DM, et al. New perspectives on lamellar keratoplasty. Adv Ther 2014;31:494–511.
- 3 Arenas E, Esquenazi S, Anwar M, et al. Lamellar corneal transplantation. Surv Ophthalmol 2012;57:510–29.
- 4 Tsui E, Fogel E, Hansen K, et al. Candida interface infections after descemet stripping automated endothelial keratoplasty. Cornea 2016;35:456–64.
- 5 Panda A, Pushker N, Nainiwal S, *et al*. Rhodotorula sp. Infection in corneal interface following lamellar keratoplasty-a case report. *Acta Ophthalmol Scand* 1999;77:227–8.
- 6 Fontana L, Parente G, Di Pede B, et al. Candida albicans interface infection after deep anterior lamellar keratoplasty. *Cornea* 2007;26:883–5.
- 7 Kanavi MR, Foroutan AR, Kamel MR, et al. Candida interface keratitis after deep anterior lamellar keratoplasty. Cornea 2007;26:913–6.
- 8 Zarei-Ghanavati S, Sedaghat MR, Ghavami-Shahri A. Acute Klebsiella pneumoniae interface keratitis after deep anterior lamellar keratoplasty. *Jpn J Ophthalmol* 2011;55:74–6.
- 9 Caretti L, Babighian S, Rapizzi E, et al. Fungal keratitis following deep lamellar keratoplasty. Semin Ophthalmol 2011;26:33–5.
- Bahadir AE, Bozkurt TK, Kutan SA, et al. Candida interface keratitis following deep anterior lamellar keratoplasty. Int Ophthalmol 2012;32:383–6.
- 11 Sedaghat MR, Hosseinpoor SS. Candida albicans interface infection after deep anterior lamellar keratoplasty. *Indian J Ophthalmol* 2012;60:328–30.
- 12 Wessel JM, Bachmann BO, Meiller R, *et al.* Fungal interface keratitis by Candida orthopsilosis following deep anterior lamellar keratoplasty. *Case Rep Child Meml Hosp Chic* 2013;2013
- 13 Murthy SI, Jain R, Swarup R, et al. Recurrent non-tuberculous mycobacterial keratitis after deep anterior lamellar keratoplasty for keratoconus. BMJ Case Rep 2013;2013:bcr2013200641.
- 14 Le Q, Wu D, Li Y, et al. Early-onset Candida glabrata interface keratitis after deep anterior lamellar keratoplasty. Optom Vis Sci 2015;92:e93–6.
- 15 Kodavoor SK, Dandapani R, Kaushik AR. Interface infectious keratitis following deep anterior lamellar keratoplasty. *Indian J Ophthalmol* 2016;64:597–600.
- 16 Koenig SB, Wirostko WJ, Fish RI, et al. Candida keratitis after descemet stripping and automated endothelial keratoplasty. Cornea 2009;28:471–3.
- 17 Kitzmann AS, Wagoner MD, Syed NA, et al. Donor-related candida keratitis after descemet stripping automated endothelial keratoplasty. *Cornea* 2009:28:825–8.
- 18 Chew AC, Mehta JS, Li L, et al. Fungal endophthalmitis after descemet stripping automated endothelial keratoplasty–a case report. *Cornea* 2010;29:346–9.

## Review

- 19 Lee WB, Foster JB, Kozarsky AM, et al. Interface fungal keratitis after endothelial keratoplasty: a clinicopathological report. Ophthalmic Surg Lasers Imaging 2011;42:e44–8.
- 20 Ortiz-Gomariz A, Higueras-Esteban A, Gutiérrez-Ortega ÁR, et al. Late-onset candida keratitis after descemet stripping automated endothelial keratoplasty: clinical and confocal microscopic report. Eur J Ophthalmol 2011;21:498–502.
- 21 Sharma N, Agarwal PC, Kumar CS, *et al*. Microbial keratitis after descemet stripping automated endothelial keratoplasty. *Eye Contact Lens* 2011;37:320–2.
- 22 Yamazoe K, Den S, Yamaguchi T, et al. Severe donor-related candida keratitis after descemet's stripping automated endothelial keratoplasty. Graefes Arch Clin Exp Ophthalmol 2011;249:1579–82.
- 23 Holz HA, Pirouzian A, Sudesh S, et al. Simultaneous interface candida keratitis in 2 hosts following descemet stripping endothelial keratoplasty with tissue harvested from a single contaminated donor and review of clinical literature. Asia Pac J Ophthalmol 2012;1:162–5.
- 24 Tu EY, Hou J. Intrastromal antifungal injection with secondary lamellar interface infusion for late-onset infectious keratitis after DSAEK. *Cornea* 2014;33:990–3.
- 25 Nahum Y, Russo C, Madi S, *et al*. Interface infection after descemet stripping automated endothelial keratoplasty: outcomes of therapeutic keratoplasty. *Cornea* 2014;33:893–8.
- 26 Weng CY, Parke DW, Walter SD, et al. Candida glabrata endophthalmitis transmitted from graft to host after descemet stripping automated endothelial keratoplasty. JAMA Ophthalmol 2014;132:1381–3.
- 27 Hsu YJ, Huang JS, Tsai JH, et al. Early–onset severe donor-related candida keratitis after descemet stripping automated endothelial keratoplasty. J Formos Med Assoc 2014;113:874–6.
- 28 Villarrubia A, Cano-Ortiz A. Candida keratitis after descemet stripping with automated endothelial keratoplasty. *Eur J Ophthalmol* 2014;24:964–7.
- 29 Wilde C, Messina M, Moshiri T, et al. Interface scopulariopsis gracilis fungal keratitis following Descemet's Stripping Automated Endothelial Keratoplasty (DSAEK) with a contaminated graft. Int Ophthalmol 2018;38:2211–7.

- 30 Thompson M, Carli D. First reported case of donor related candida endophthalmitis after descemet membrane endothelial keratoplasty. Open Ophthalmol J 2017;11:117–21.
- 31 Tu EY, Majmudar PA. Adjuvant stromal amphotericin B injection for late-onset DMEK infection. *Cornea* 2017;36:1556–8.
- 32 Porter AJ, Lee GA, Whitehead K. Infectious crystalline keratopathy after descemetâs stripping endothelial keratoplasty. *BMJ Case Rep* 2017;2017:bcr-2017-220464.
- 33 Palioura S, Sivaraman K, Joag M, et al. Candida endophthalmitis after descemet stripping automated endothelial keratoplasty with grafts from both eyes of a donor with possible systemic candidiasis. Cornea 2018;37:515–8.
- 34 Aldave AJ, DeMatteo J, Glasser DB, et al. Report of the eye bank association of America medical advisory board subcommittee on fungal infection after corneal transplantation. *Cornea* 2013;32:149–54.
- 35 Rauen MP, Goins KM, Sutphin JE, et al. Impact of eye bank lamellar tissue cutting for endothelial keratoplasty on bacterial and fungal corneoscleral donor rim cultures after corneal transplantation. Cornea 2012;31:376–9.
- 36 Brothers KM, Shanks RMQ, Hurlbert S, *et al*. Association between fungal contamination and eye bank–prepared endothelial keratoplasty tissue. *JAMA Ophthalmol* 2017;135:1184–90.
- 37 Ritterband DC, Shah MK, Meskin SW, et al. Efficacy and safety of voriconazole as an additive in optisol GS: a preservation medium for corneal donor tissue. Cornea 2007;26:343–7.
- 38 Fontana L, Errani PG, Zerbinati A, et al. Frequency of positive donor rim cultures after penetrating keratoplasty using hypothermic and organ–cultured donor corneas. Cornea 2007;26:552–6.
- 39 Hau SC, Dart JK, Vesaluoma M, *et al*. Diagnostic accuracy of microbial keratitis with in vivo scanning laser confocal microscopy. *Br J Ophthalmol* 2010;94:982–7.
- 40 Das S, Samant M, Garg P, et al. Role of confocal microscopy in deep fungal keratitis. Cornea 2009;28:11–13.