## Congenital Hair Anomaly in Association with Hypodontia of Permanent Teeth: A Quiz

Karola Maria STIELER<sup>1</sup>, Theodosia BARTZELA<sup>2</sup>, Christian FINKE<sup>2</sup>, Ulrike BLUME-PEYTAVI<sup>1</sup> and Judith FISCHER<sup>3</sup> Department of Dermatology and Allergy, Section Paediatric Dermatology Outpatient Department, Charité – Universitätsmedizin Berlin, Charitéplatz 1, DE-10117 Berlin, <sup>2</sup>Center for Dental and Craniofacial Sciences, Department of Orthodontics, Dentofacial Orthopedics and Pedodontics, Charité – Universitätsmedizin Berlin, CC3, Berlin, and <sup>3</sup>Institute for Human Genetics, University Medical Center Freiburg, Freiburg, Germany. E-mail: karola.stieler@charite.de

A 4-year-old German girl was referred for specialized hair consultation due to short fine, blond sparse hair that had never necessitated a hair-cut and varied in length (max. 7 cm) (Fig. 1a). Assessment of her deciduous teeth appeared within normal age limits. Hair root examination and trichogram from the occipital region showed telogen effluvium at the rate of 70% (Fig. 1b). Possible causative factors were ruled out via complete blood count. A repeated trichogram and root examination after one year resulted in a 49% positive result for telogenic (clubbed) hair roots.

At 9-years of age, the patient presented for a follow-up visit with continued hair growth abnormalities. Conspicuously, only the central maxillary incisors had presented (Fig. 2a). The intraoral examination revealed complete primary dentition; the orthopantomogram (OPG) (Fig. 2b)

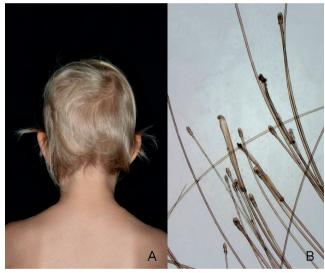

Fig. 1. The girl at the age of 5 years with sparse, fine blond hair (a) with a characteristic telogen hair root pattern in the trichogram (b) with up to 70% telogen hairs (normal rate < 20%).

indicated that only the permanent central maxillary incisors, first mandibular premolars and all second permanent molars were in the early developmental stages. Delayed dental development and oligodontia were the primary characteristics with this patient with twenty permanent teeth absent.

Due to the presence of multiple tooth agenesis (TA) to her permanent dentition, we hypothesized a possible link between the TA and the hair anomalies and initiated a genetic work up.

What is your diagnosis? See next page for answer!

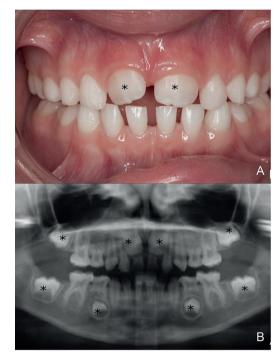

Fig. 2. Primary teeth at the age of 9 years 8 months with only 2 permanent teeth in situ\* (A) showing in the orthopantomogram (OPG) at the age of 9 years, 2 months 8 permanent teeth (\*) (oligodontia) (B).

## **ANSWERS TO QUIZ**

# Congenital Hair Anomaly in Association with Hypodontia of Permanent Teeth: A Commentary

Acta Derm Venereol 2020; 100: adv00223.

#### Diagnosis: Trichodental syndrome

The differential diagnoses of everlasting sparse not-growing hair comprise (*i*) Loose Anagen Hair and (*ii*) Short Anagen Syndrome (SAS). Loose anagen hair has an elevated rate of dystrophic hair roots in trichogram and was ruled out; whereas SAS can be confirmed by anamnesis and a typical clinical picture with short hair that never needed a haircut and a repeatedly elevated rate of telogenic hair roots. However, our patient additionally had tooth anomalies of the permanent denture thus raising the question of a connection between these two lead symptoms. Hereditary hair and teeth anomalies are typical signs of ectodermal dysplasias, leading us to the diagnosis of Trichodental syndrome.

Trichodental syndrome (OMIM: 601453), syn.: trichodental dysplasia, Kersey syndrome (1) is the association of hair anomalies with the developmental absence of teeth (1, 2). It is rarely observed and generally has an autosomal dominant trait, whereas our patient shows an autosomal recessive trait (see below). It can be associated with intellectual disability and microcephaly (2). Described patients show hair anomalies either as SAS or lustreless, slow-growing sparse and fine hair (3).

SAS is a congenital yet usually harmless condition that is easily diagnosed by medical history, clinical examination, a positive hair pull test, and trichogram (4, 5). Affected patients complain of fine short hair that does not grow long, negating the patient's need for hair cutting. The typical patient has fine, blond, diffusely thinned hair, trichoptilosis, a positive hair pull test, and a characteristic trichogram. SAS shows a higher than 50% telogen hair rate in the trichogram hypothesized to be due to a shortened hair growth cycle with an active growth phase length of only few months instead of years (4). SAS tends to improve spontaneously after puberty and is rarely associated with other conditions, such as with our case.

Delayed dental age (6), tooth agenesis of several permanent teeth (6), bigeminism (tooth fusion) of inferior lateral incisors and canines (1), peg-shaped lateral incisors (3), and "generalized shell teeth" have been reported in the existing literature, in association with trichodental syndrome. In our patient, tooth morphologic deviations cannot yet be evaluated due to the patient's dental age.

Analysis of the patient's DNA for mutation was conducted by using multi-gene-panel sequencing by NGS revealed a compound heterozygous mutation in the gene *WNT10A*, one heterozygous nonsense mutation c.321C>A (p.Cys107\*) in exon 2 and one heterozygous missense mutation c.682T>A (p.Phe228IIe) in exon 3. The mother carried the nonsense mutation p.Cys107\* whereas the father carried the missense mutation p.Phe228IIe. It should be underlined that both mutations have been described in patients within the broad spectrum of ectodermal dysplasia (7, 8) including Schöpf-Schultz-Passarge Syndrome (9, 10) and are therefore considered a class 5 pathogenic variant according to the criteria ascribed by the American College of Medical Genetics and Genomics (ACMG) (11). Tooth agenesis patterns related to *WNT10A*-gene mutations can vary from hypodontia (at least one congenitally absent tooth) to anodontia (all teeth congenitally absent) (12). According to the existing literature, more than half of patients with biallelic mutations have clinical symptoms of other ectodermal tissues (2, 13) in addition to tooth agenesis.

We conclude that this case of SAS, which is often underdiagnosed, was associated with anomalies exclusive only to the permanent teeth. To our knowledge, this phenomenon has yet to be reported previously in trichodental syndrome. Our identification of biallelic mutations (compound heterozygous) of the *WNT10A* gene in this case has also not been previously established in trichodental syndromes nor known to be the causative mutation associated with Odonto-Onycho-Dermal-Dysplasia or other ectodermal dysplasias such as Schöpf-Schultz-Passarge Syndrome and severe oligodontia (7).

#### ACKNOWLEDGEMENTS

Julia Küsel (Sequencing) and Andreas Zimmer (Bioinformatics).

### REFERENCES

- 1. Kersey PJ. Tricho-dental syndrome: a disorder with a short hair cycle. Br J Dermatol 1987; 116: 259–263.
- Giannotti A, Digilio MC, Albertini G, Mingarelli R, Dallapiccola B. Sporadic trichodental dysplasia with microcephaly and mental retardation. Clin Dysmorphol 1995; 4: 334–337.
- Salinas CF, Spector M. In: Brown AC, Crounse RG, editors. Hair, Trace Elements, and Human Illness.: New York: Praeger; 1980; p. 240–256.
- Giacomini F, Starace M, Tosti A. Short anagen syndrome. Pediatr Dermatol 2011; 28: 133–134.
- Oberlin, KE, Maddy, AJ, Martinez-Velasco, MA, Vazquez-Herrera, NE, Schachner, LA, Tosti, A. Short anagen syndrome: Case series and literature review. Pediatr Dermatol 2018; 35: 388–391.
- Montalvan E, Mazzone C, Tofsky N, Mupparapu M. Trichodental dysplasia: a rare syndrome with distinct dental findings. Pediatr Dent 2006; 28: 345–349.
- Bohring A, Stamm T, Spaich C, Haase C, Spree K, Hehr U et al. WNT10A mutations are a frequent cause of a broad spectrum of ectodermal dysplasias with sex-biased manifestation pattern in heterozygotes. Am J Hum Genet 2009; 85: 97–105.
- Yang J, Wang SK, Choi M, Reid BM, Hu Y, Lee YL et al. Taurodontism, variations in tooth number, and misshapened crowns in Wnt10a null mice and human kindreds. Mol Genet Genomic Med 2015; 3: 40–58.
- Tziotzios C, Petrof G, Liu L, Verma A, Wedgeworth EK, Mellerio JE et al.Clinical features and WNT10A mutations in seven unrelated cases of Schöpf-Schulz-Passarge syndrome. Br J Dermatol 2014; 171: 1211–1214.
- Castori M, Castiglia D, Brancati F, Foglio M, Heath S, Floriddia G et al.Two families confirm Schöpf-Schulz-Passarge syndrome as a discrete entity within the WNT10A phenotypic spectrum. Clin Genet 2011; 79: 92–95.
- Richards, S, Aziz, N, Bale, S, Bick, D, Das, S, Tastier-Foster, J et al. Standards and guidelines for the interpretation of sequence variants: a joint consensus recommendation of the American College of Medical Genetics and the Association for Molecular Pathology. ACMG Laboratory Quality Assurance Committee Genet Med 2015; 5: 405–424.
- Backaert H, Carels CE. WNT 10A-mutations as explanation for tooth agenesis. Ned Tijdschr Tandheelkd 2014; 121: 541–544.
- Kantaputra P, Kaewgahya M, Kantaputra W. WNT10A mutations also associated with agenesis of the maxillary permanent canines, a separate entity. Am J Med Genet 2014; 164a: 360–363.