# REVIEW ARTICLE

# Advances in Deep Neuropathological Phenotyping of Alzheimer Disease: Past, Present, and Future

Mustafa N. Shakir, BS and Brittany N. Dugger (b), PhD

#### **Abstract**

Alzheimer disease (AD) is a neurodegenerative disorder characterized pathologically by the presence of neurofibrillary tangles and amyloid beta  $(A\beta)$  plaques in the brain. The disease was first described in 1906 by Alois Alzheimer, and since then, there have been many advancements in technologies that have aided in unlocking the secrets of this devastating disease. Such advancements include improving microscopy and staining techniques, refining diagnostic criteria for the disease, and increased appreciation for disease heterogeneity both in neuroanatomic location of abnormalities as well as overlap with other brain diseases; for example, Lewy body disease and vascular dementia. Despite numerous advancements, there is still much to achieve as there is not a cure for AD and postmortem histological analyses is still the gold standard for appreciating AD neuropathologic changes. Recent technological advances such as in-vivo biomarkers and machine learning algorithms permit great strides in disease understanding, and pave the way for potential new therapies and precision medicine approaches. Here, we review the history of human AD neuropathology research to include the notable advancements in understanding common co-pathologies in the setting of AD, and microscopy and staining methods. We also discuss future approaches with a specific focus on deep phenotyping using machine learning.

**Key Words:** Alzheimer disease, Concomitant pathologies, Convolutional neural networks, Deep learning, Immunohistochemistry, Machine learning, Whole slide imaging.

From the Department of Pathology and Laboratory Medicine, University of California, Davis, Sacramento, California, USA (MNS, BND).

Send correspondence to: Brittany N. Dugger, PhD, Department of Pathology and Laboratory Medicine, University of California Davis, 4645 2nd Avenue, 3400A Research Building III, Sacramento, CA 95817, USA; E-mail: bndugger@ucdavis.edu.

This work was supported by the National Institute On Aging of the National Institutes of Health under Award Number AG062517, a research grant from the University of California Office of the President (MRI-19-599956), a medical student research fellowship from UC Davis School of Medicine, and supported by the California Department of Public Health Alzheimer's Disease Program (Grant # 19-10611) with partial funding from the 2019 California Budget Act. The views and opinions expressed in this manuscript are those of the author and do not necessarily reflect the official policy or position of any public health agency of California or of the United States government.

The authors have no duality or conflicts of interest to declare.

#### INTRODUCTION

Alzheimer disease (AD) is a neurodegenerative disease first described by Alois Alzheimer in 1906 in his case report "Über eine eigenartige Erkrankung der Hirnrinde" [About a peculiar disease of the cerebral cortex], which described a 51year-old female patient presenting to clinic with thoughts of jealousy toward her husband and memory weakness (1, 2). "She then showed signs of paranoia, disorientation to time and place, and inability to perform basic tasks to care for herself (1)." His patient died 4.5 years after she was admitted to a mental asylum, and upon examining her brain postmortem, Alzheimer noted "very peculiar changes of neurofibrils are observable... Eventually, the nucleus and the cell disintegrate, and only a tangled bundle of fibrils indicates the place which had formerly been occupied by a ganglion cell" (1). Alzheimer also reported deposition of certain stainable chemical in the ganglion cells, reporting that the fibrils and the depositions seem to go hand in hand (1).

Since that case report, a plethora of publications have advanced the field of AD research. As of August 4, 2021, a simple search on PubMed for "Alzheimer disease" revealed over 173 500 peer reviewed articles on AD. Although great strides have been made (Fig. 1—timeline), the diversity of the pathophysiology processes of the disease is still not completely appreciated or understood. This review delves into the history of human AD neuropathology by examining the neuroanatomic phenotypes of AD, AD heterogeneity, and notable advancements in pathology tools, such as microscopy and staining methods that have advanced AD research. Last, we examine future direction of AD research with a specific focus on deep phenotyping using machine learning to enhance precision medicine approaches.

# AD PATHOLOGIES, LOCATIONS, AND HETEROGENEITIES

Pathological hallmarks of AD consist of the presence of extracellular aggregated amyloid beta  $(A\beta)$  protein in the form of  $A\beta$  plaques and aggregated hyperphosphorylated tau protein in the form of neurofibrillary tangles (NFTs) within the brain (3). With  $A\beta$  plaques, numerous subsets can exist based upon  $A\beta$  morphology and if the plaque is associated with dystrophic neurites (i.e. neuritic plaques) (4). These plaques and NFTs can differ in density, makeup,



FIGURE 1. Timeline of select advancements in understanding the pathology of Alzheimer's disease and deeper phenotyping (orange text) and select advancements in scientific tools (blue text). AD, Alzheimer disease; ADNC, Alzheimer disease neuropathologic changes; Aβ, amyloid beta; cEM, cryoelectron microscopy; CERAD, Consortium to Establish a Registry for Alzheimer's Disease; CNS, central nervous system; dx, diagnosis; IHC, immunohistochemistry; NFT, neurofibrillary tangles; NIA, National Institute of Aging; NIA-AA, National Institute of Aging and Alzheimer's Association; NINCDS-ADRDA, National Institute of Neurological and Communicative Diseases and Stroke/Alzheimer's Disease and Related Disorders Association; LBD, Lewy body disease; LCM, laser capture microdissection; TDP-43, transactive response (TAR) DNA binding protein at 43 kDa; VaD, vascular dementia; WSI, whole slide imaging.

and anatomical distribution (4–10). Both NFTs and A $\beta$  plaques are hypothesized to be distributed in a hierarchical fashion, with certain brain regions being more susceptible to their accumulation (3). An A $\beta$  plaque phase and an NFT staging scheme were developed by Braak and Braak (6) and Thal et al (8), respectively, to denote neuroanatomical progression. Furthermore, a semiquantitative assessment has

been developed through the Consortium to Establish a Registry for Alzheimer's Disease (CERAD) to denote neuritic plaque burden present during neuropathological analysis (11). These systems are incorporated into the current neuropathological diagnostic guidelines for AD put forth by the National Institute on Aging and Alzheimer's Association (NIA-AA) (5, 7).

For Thal Aβ plaque phase, the process starts in the neocortex (designated as "Phase 1"), slowly progressing inferiorly through the diencephalon and brainstem, eventually ending in the cerebellar cortex (designated as "Phase 5") (5, 8). For Braak NFT stages, the process starts at the level of the transentorhinal cortex (termed transentorhinal Stages I and II), moves to the limbic region (Stages III and IV), and finally reaches the association isocortices (Stages V and VI) (6). Additional works hypothesize that tau deposits may occur earlier in areas other than the entorhinal cortices, such as the locus coeruleus (12, 13) and the olfactory bulb and tract (14). Some researchers place greater emphasis on tau deposits in neurites (i.e. neuropil threads) when assessing disease progression (15). To calculate the CERAD neuritic plaques score, semiquantitative assessments are conducted in the densest square millimeter area of neocortex (including superior/middle temporal gyri, middle frontal gyrus, and/or inferior parietal lobule) (11). The scale range is none (no neuritic plaques present), sparse (>0 but <6 neuritic plaques), moderate (between 6 and 20 neuritic plaques), or frequent (having >20 neuritic plaques) (11).

Following these staging/phasing processes, an ABC score is then derived- "A" for Thal amyloid phase, "B" for Braak NFT staging, and "C" for CERAD neuritic plaque densities. This ABC score is then further synthesized to denote the likelihood of AD neuropathologic changes (ADNC) contributing to the clinical presentation of the patient (Not, Low, Intermediate, or High) (5, 7). Unlike previous consensus criteria, such as NIA-Reagan, classifications are independent from clinic presentation of the patient (5, 7). This is significant because, in certain instances, patients can have ADNC and be clinically asymptomatic (5, 7, 16). In addition, some groups have further stratified AD to include "asymptomatic at-risk for AD," "presymptomatic AD," and then "prodromal (i.e. preclinical) AD" (17), further showing the clinical heterogeneity and complexity of the pathophysiology.

Although the spatial dispersion pattern of  $A\beta$  plaques and NFTs is often predictable, there are instances in which the distribution of these pathologies has been variable and did not follow the previously mentioned schematics. These cases have taken on identities such as atypical AD (18). Two neuropathologically defined subtypes of atypical AD have arisen: the hippocampal sparing subtype (18), in which the hippocampus is relatively spared from degeneration relative to the rest of the cortex (19), and the limbic-predominant type AD (18), in which NFT deposition is severe but restricted to the medial temporal lobe relative to the rest of the cortex (20). Furthermore, there have been attempts to classify AD into different subtypes in-vivo using positron emission tomography (PET) imaging patterns (21). For example, Vogel et al (21) proposed subtyping AD into a limbic subtype, a posterior occipitotemporal subtype, a medial temporal lobe sparing subtype, and a temporal lateral subtype. In addition, there have been intriguing studies relating to primary age-related tauopathy (PART) (22). PART is a recently coined term used to describe the presence of NFTs in brains with minimal or no AB plaques, and hence are currently not on the continuum of the AD spectrum (22). PART can be very common among older individuals, regardless of the presence of clinical dementia (22). Previous terms used to describe tauopathy-related changes were either not distinctive enough between clinical and pathological diagnosis, or used pejorative terms like "senile" (22). The transition in language to PART was made to reduce the use of pejorative terminology and to align these changes with the NIA-AA revised diagnostic criteria that separate the clinical presentation from the neuropathological presentation (22).

In the context of the above-mentioned variances of AD, it becomes clear that during postmortem examination, robust, quantitative analyses of the neuroanatomic distribution of pathologies are important to establish deeper phenotyping of AD, and to aid in creating—as one may state—a deeper neuropathologic landscape. Moreover, analyzing the neuroanatomic distribution of AD pathologies can provide insights into potential concomitant pathologies such as Lewy bodies (23, 24). For example, Dugger et al (23) revealed in clinicopathologically diagnosed Lewy body disease (LBD) cases with probable rapid eye movement sleep behavior disorder had a lower Braak NFT stage and were less likely to have frequent neuritic plaques present. Furthermore, within the current recommendations for clinical and pathological diagnosis of dementia with Lewy body (DLB), the degree of ADNC observed (Braak NFT stage) influences the likelihood that Lewy-related pathology findings are associated with a typical DLB clinical syndrome (24).

Although we have focused on hallmark pathologies in this review, other pathophysiological changes have been noted to occur in AD including neuronal and synaptic loss, and inflammatory processes such as those related to microglia and astrocytes (3, 72). The role of inflammation in AD is not fully elucidated, and there are data to support both helpful and harmful roles that may change based on temporal aspects of disease as well as based on the abundance and type of inflammatory proteins/cells (72). Additional history of AD, especially the early stages related to defining its etiology has been reviewed previously (73).

### **CONCOMITANT PATHOLOGIES WITHIN AD**

Although AD is the most common cause of dementia worldwide (74), "pure" AD (i.e. a clinical diagnosis of dementia and upon postmortem analysis the brain contains only AD pathologies, not meeting any other criteria for another neuroclinicopathological diagnosis) is not as frequent (75). Cases often have other neurodegenerative comorbidities within the setting of AD (75–81). The most common concomitant pathological diagnoses found in the setting of AD are LBD, deposits of TAR DNA binding protein at 43 kDa (TDP-43), and vascular dementia (VaD) (76–78, 80, 81); these pathologies can exist in multiple combinations and severities (82, 83). Some examples of these pathologies are shown in Figure 2. Figure 3 graphs the number of articles published each year since 1977 using the terms "Lewy body dementia" and "Alzheimer disease" or "vascular dementia" and "Alzheimer disease" or "TDP-43" and "Alzheimer disease" in a PubMed query on August 4, 2021.

It is unknown whether these concomitant pathologies are caused by each other and/or are the results of a common underlying pathophysiological change (84). It does seem, however, these pathologies may have some synergistic effects

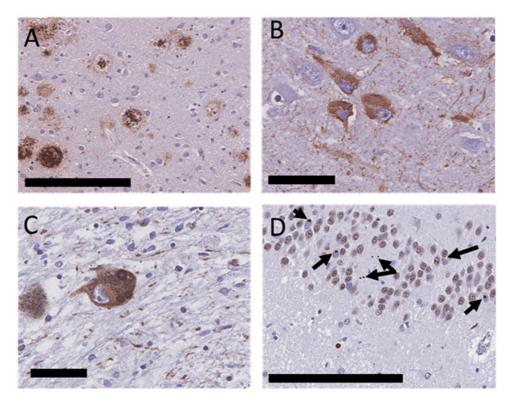

FIGURE 2. Types of pathologies seen in the setting of Alzheimer disease (AD); AD is defined by the deposition of (A) Aβ plaques and (B) neurofibrillary tangles, furthermore Lewy type synucleinopathy, such as Lewy bodies and Lewy neurites (C) and TAR DNA binding protein at 43 kDa (TDP-43) deposits (black arrows, using an unphosphorylated antibody to TDP-43) (D) can also be located within the setting of AD. Scale bars: B,  $C = 50 \mu m$ ; A,  $D = 200 \mu m$ .

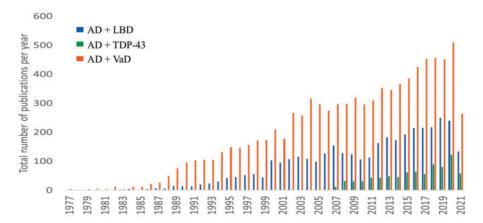

**FIGURE 3.** Number of articles published each year looking at "Lewy body dementia" and "Alzheimer disease" or "vascular dementia" and "Alzheimer disease" or "TDP-43" and "Alzheimer disease" (query done on August 4, 2021) Query was done using Medical Subject Headings (MeSH) headings and Used for Terms through the Ovid database. To compare the history, discovery, and prevalence of Alzheimer disease heterogeneity. LBD, Lewy body dementia; VaD, vascular dementia.

on each other, as seen in the case of some vascular pathologies and AD, as well as TDP-43/LBD-AD (85–87). The coexistence of these pathologies is very common, with the first reported copathology of AD and LBD dating back to 1938 (30). Interestingly, Henrich Lewy and Alois Alzheimer

worked in the same laboratory making disease overlap even more intriguing. Synergistic effects can be clinically significant as some studies have shown that concomitant pathologies can alter the threshold of dementia diagnoses (87). In a clinical setting, these diverse underlying pathophysiologies make diagnosis a challenge. Furthermore, it is not just a "who" or "what" (i.e. what pathologies) but a "when" and "where," as the temporal and neuroanatomical aspects of these processes may also alter clinical presentations. Multiple studies have shown the clinical diagnostic accuracy of AD alone is not at 100% when compared with the neuropathological diagnosis, with some studies reporting full accordance of AD clinical and pathological diagnoses in 49% of their cohort (88). This study reported a sensitivity of 46% and a specificity of 88% when it came to diagnosing AD with at least one other neurodegenerative comorbidity (88). Beach et al (89), examining 900 individuals National Alzheimer's Coordinating Center database, revealed sensitivity ranged from 70.9% to 87.3%, whereas specificity ranged from 44.3% to 70.8% for probable/ possible AD levels of clinical confidence compared with AD neuropathological diagnoses. Kovacs et al (78) encourage diagnostic procedures should not be terminated after finding the most obvious neuropathological change in the demented brain due to the common existence of multiple neurodegenerative disorders. Furthermore, much of the work on diagnostic accuracy has been done on cohorts consisting of predominately upper-middle-class White Caucasians, and may not capture the diversity of our world. This is important as many persons from backgrounds other than non-Hispanic white can have increases in mixed pathologies (90, 91). Specifically, a recent study examining Latino decedents revealed the clinical diagnosis of AD to have 97.1% sensitivity and 57.9% specificity for autopsy-verified AD (92). There is an increasing need for more diverse cohorts in neuropathology studies to understand the variety of neuropathologic landscapes to assure adequate treatment, diagnosis, and prognosis for all individuals who suffer from AD and related dementias.

### **AD AND LBD**

LBD is a neurodegenerative disorder characterized by accumulation of aggregated α-synuclein in the brain, leading to the development of Lewy bodies (found within neuronal cytoplasm), and Lewy neurites (found in neuronal processes) (3, 93). Clinically, LBD can present as DLB, Parkinson disease dementia, or Parkinson disease (94). In 1997, α-synuclein, a presynaptic protein, was revealed to be the main component of Lewy pathologies (95). Similar to AD, LBD has a predictable neuroanatomic distribution of  $\alpha$ -synuclein deposits, and there have been an evolution of staging systems to assess the pattern of the distribution. The first reported staging scheme by Kosaka et al (96) was in 1984 that included 3 categories of brainstem, transitional, and diffuse LBD. Nearly a decade later in 2003, Braak et al (97) provided a finer-grained 6-stage system and used a semiquantitative approach, and although stated, the staging procedure proposed did not require evaluation of lesional density. Then in 2009, Beach et al (98) refined things further to be more inclusive of the LBD spectrum, including subjects with more limbic-predominant Lewy pathologies, with the Unified Staging System using the semiquantitative scoring proposed by McKeith et al in the third DLB consortium. In 2021, the latest staging system was reported by Attems et al (99), termed the Lewy Pathology Consensus Criteria, and focused on a dichotomous scoring approach with a justification of minimizing interrater reliability. However, this dichotomous approach may result in inflated reporting of LBD diagnoses. The DLB Consortium has also put forth clinico-neuropathologic recommendations with a semi-quantitative approach for Lewy pathologies, with the first consensus report in 1996 (100) and the most recent fourth consensus report published in 2017 (24).

There have been studies that hypothesized the presence of subtypes within LBD, differing in certain clinical features and/or anatomic distributions (23). LBD commonly exists with other pathologies, including AD and other neurodegenerative diseases (23, 79, 101). Different subtypes of LBD, based on the anatomic location of Lewy bodies, tend to be more commonly present with AD pathology, with the most common being amygdala predominant (102–104). With amygdala predominant LBD, studies have shown Lewy bodies to positively correlate with NFTs but not A $\beta$  plaques (105). This has led researchers to hypothesize the presence of LBD pathologies in the amygdala in the setting of AD to be a distinct form of  $\alpha$ synucleinopathy (105, 106). These subtypes, as well as the presence of co-pathologies, have caused alteration in the most recent consensus criteria for LBD, reflecting the importance of the anatomic distribution of Lewy bodies and incorporating ADNC when assessing the likelihood of associations with clinical syndromes (24). This new incorporation is significant because the overlap between AD and LBD can be highly prevalent; depending on the cohort examined, up to 50% of brains with AD pathology also show LBD pathology (79, 104, 107). Some have even termed this common occurrence as "triplebrain amyloidosis" (consisting of α-synuclein, NFTs consisting of tau proteins, and A $\beta$  plaques of A $\beta$  aggregates) (108). The presence of LBD in addition to AD is clinically significant because the course of the AD-LBD disease tends to be more aggressive and with more pronounced cognitive dysfunction than pure AD (23, 109–111).

### **AD AND TDP-43**

TDP-43 is normally a nuclear protein involved in mRNA processing; it was not until 2006 that TDP-43 was implicated in the pathogenesis of some neurodegenerative diseases (112). TDP-43 is associated with a subset of frontotemporal lobe dementias, amyotrophic lateral sclerosis, and hippocampal sclerosis (112). Hippocampal sclerosis has been associated with AD since 1989, when Zweig et al (113) reported the presence of AD pathology in patients with hippocampal sclerosis; Dickson et al (52) later confirmed this finding with a larger study. Although TDP-43 can be a sine qua non for select diseases, it can also be present within the setting of other diseases, such as AD, but does not necessarily indicate the presence of hippocampal sclerosis plus AD (3, 114, 115). The first report of concomitant TDP-43 and AD was in 2007, and presence of TDP-43 proteinopathy in the setting of AD can be somewhat common, ranging from 20% to 37% (63, 80, 116). Studies examining the rate of TDP-43 deposits in individuals with AD or at risk of AD (i.e. people with Trisomy 21) found that brains with ADNC had higher rate of TDP-43 deposits than those not showing ADNC, suggesting a potential common association between the neuropathological origin of these diseases (117–120). Similar to LBD, the presence of TDP-43 in the setting of AD has been noted to enhance cognitive impairment, represented by reduced scores on cognitive function tests, as well as increased likelihood of developing AD-like symptoms before death (80, 86, 121). Certain areas of the brain tend to harbor ADNC and TDP-43 pathology concurrently, particularly the amygdala, entorhinal cortex, and dentate gyrus of the hippocampus (63, 122–125). There also have been TDP-43 staging schemes based on the deposition in these select anatomic areas (115, 126, 127), with limbic-predominant TDP-43 encephalopathy being the most recent terminology proposed; albeit there is still much to understand regarding the spectrum of TDP-43 deposition in human brain (115, 128).

### **AD AND VAD**

In contrast to the former proteinopathies, VaD is not defined by intracellular pathogenic protein accumulation, but rather is associated with cerebrovascular disease, which occurs on a spectrum of intracranial vessel injuries denoted by infarctions, hemorrhages (129, 130), and other vascular pathologies such as cerebral amyloid angiopathy (87, 131) and arteriolosclerosis (132). Although all forms of cerebrovascular pathology have the potential to increase risk of dementia, VaD seems to be most correlated with pathology involving the microvasculature of the brain, termed small vessel disease (133). Historically speaking, the association between brain vascular pathology and the distinct type of dementia it causes (e.g. different than "senile dementia," which was the term assigned to AD dementia) has been appreciated and noticed even before AD, by Alois Alzheimer himself (27).

The clinical presentation of AD-associated dementia is different than VaD-associated dementia. The former is insidious and slow in onset, whereas the latter is abrupt and predictable in onset and progression (134). However, it can be difficult to clinically ascertain the difference between VaD and mixed VaD-AD dementia (134). As with LBD and TDP-43, VaD is prevalent with AD, presenting in over 30% of cases (87, 133, 135), and is associated with greater cognitive impairment than pure AD (87, 133). Furthermore, concomitant AD and VaD have been noted to be more frequent in select ethnoracial groups, especially those of Hispanic descent (91). As for staging schemes and creating a consensus for diagnosing VaD, there have been multiple attempts (136–140); however, there is no universally used system in place.

# STAINING AND MICROSCOPY ADVANCEMENTS AND RELATIONS TO AD

When it comes to making a neuropathologic diagnosis of AD, ADNC must be observed on histological analysis of the brain (7). Hence, postmortem analysis of brain tissue remains the gold standard for a definitive diagnosis of the disease (141). Generally speaking, histological analysis of postmortem samples involves fixing and cutting the tissue, staining the tissue for visualization/detection of the different structures within, and finally analyzing the stained specimen for pathologic changes utilizing a microscope. Below we re-

view select advancements in these methods related to diagnoses as well as deeper phenotyping of the disease.

### **ADVANCES IN STAINING**

In terms of AD, the current standard method of evaluation is when formalin-fixed paraffin-embedded sections are subjected to immunohistochemistry (IHC) using antibodies for select proteins such as  $A\beta$  and tau. Although the main pillars of neuropathological findings in AD have been known for decades (see timeline for first discovery of  $A\beta$  plaques and NFTs components), the road to reaching a consensus on the diagnostic process has been complicated, as diagnostic techniques have evolved and changed dramatically since the disease was first reported, over a century ago.

In his initial report, Alois Alzheimer used a modified version of the silver stain developed by Bielschowsky to visualize plaques and NFTs (2, 142). Bielschowsky's silver method was one of the many iterations of the silver stain, which was originally developed by Camilo Golgi in 1873, who used silver to stain cellular components (25). A few years after that, Ramon y Cajal modified the stain to visualize deeper structures within a neuron (for review, see [143]). Cajal's stain was further developed to the mirror reaction silver stain, which was the basis for the Bielschowsky's method (for review see [144]). Bielschowsky's modification allowed for the amount and size of the silver precipitate to increase, thus allowing for better tissue visualization (144). Although this staining technique allowed Dr. Alzheimer to visualize the plaques and NFTs within the tissue, full appreciation of plaques and NFTs was still a challenge.

Another pivotal advancement in staining was in 1942, when florescent antibodies revealed pneumococcal antigen in tissues, this marked the first published report to our knowledge of using antibodies for diagnostic purposes (145). The use of antibodies in histology allowed one to "tag" a particular antigen of interest, to facilitate better localization and visualization of said antigen. In 1951, Coons (32) incorporated this new florescent antibody technique into histochemical analysis, marking the first reported use of IHC in medicine, to our knowledge. About 15 years after, IHC began to be incorporated into studying the nervous system, when Rauch et al (39) used the technique to attempt to isolate a protein in the spinal cord. Later on in 1986, this technique played a major role in determining the core component of NFTs, which reacted positively to antibodies that target tau protein (45, 49). Presently, there are a plethora of antibodies available to visualize select species of tau and A\beta to denote pathologies and their progression (for reviews, see [4, 146, 147]).

During IHC's infancy, there were further efforts focused on advancing the staining techniques to improve tissue visualization. This led to the discovery of the thioflavin stains (thioflavin T and S), which were discovered in 1959 and 1967, respectively (34, 40). These 2 stains were similar as they revealed aggregates that exhibit beta-pleated sheet structures or amyloid structures and differed in the light emission they exhibit under fluorescence microscopy (34, 40). In addition to the discovery of thioflavin stains, the silver stain was further optimized later on in 1971 by Gallyas (42). This stain, which

took his name, can selectively stain different parts of the cell, depending on the initial chemical preparations of the stain (144) as well as select tau species/isoforms. Bielschowsky's method can be used complementary to Gallyas, as the former reveals predominately senile plaques and 3-repeat tau deposits (Pick bodies), and the latter revealing 4-repeat tau deposits (144). The Gallyas stain was used by Braak and Braak (6) to develop the NFT staging scheme.

### ADVANCES IN MICROSCOPY

Besides advancements in staining, the evolution of microscopy has also played a pivotal role in AD phenotyping and understanding of the underlying pathophysiology. Back in 1906, Alois Alzheimer used an optical microscope to visualize the neuronal changes that occurred in his patient (1, 142). Since then, advancements in microscopy such as the use of electron microscopy (EM) and cryoelectron microscopy (cEM) as well as the development of light-sheet fluorescence microscopy (LSFM), laser capture microdissection (LCM), and virtual microscopy (with whole slide imaging [WSI] in 1997; see timeline) have expanded our ability to visualize tissue changes at a much greater detail. EM allows one to visualize structures at a much stronger magnification (up to 300 million times, compared with 1500 on a light microscope, allowing observations at an atomic level) than the ordinary optical microscope (148), and the first use of EM in AD dates back to 1963 when a study examined the cortex/white matter of 5 patients with a presentle dementia diagnosis (36), cEM allows the visualization of biomolecular structures at a very high resolution, and was recently used in 2017 and 2019 to visualize tau and Aß secondary protein structure after purification from brains of patients with AD (67, 68). Furthermore, a recent cEM paper provides evidence for a hierarchical classification of tauopathies that complements neuropathology and clinical diagnosis (149). cEM is an exciting area as it has the capabilities of providing a better understanding of the structure of pathological proteins shedding further light on disease pathophysiology (67, 68, 150, 151). LSFM was developed in 1993 and was termed orthogonal-plane fluorescence optical sectioning (152); later, it was optimized to the current LSFM in 2004 (153). This microscopy technique allows one to acquire images at a much faster rate than the typical microscope allows. LCM was first applied in 1996, 30 years after development of the first laser that could perform microsurgery (i.e. isolating parts of tissue without damaging the surroundings) (35). This advancement in microscopy allows one to isolate very small sections of tissue (as small as a single cell) under a microscope, allowing for a more precise and isolated observation of the tissue undergoing examination (56). Last, WSI was first developed in 1997 and gave one the ability to transform glass slide sections into digital images, improving quality, resolution, and ease to visualization (for review see [61]). The technology has been used broadly across many fields including (but not limited to): teleconsulting, archiving, research, pathology, and even education (154). For example, some medical students are starting to learn pathology using WSI in the United States (155). WSI was approved by the Food and Drug Administration (FDA) for use in surgical pathology in 2017, making it a potential key player in histopathological diagnostics (66). WSI has advantages over traditional microscopy such as the ability to partition digital images into pixels and sort them by hue/light/saturation and/or red/green/blue values for more quantitative approaches and percent areas affected by select staining. Following WSI, images can be viewed through a computer interface, eliminating the need for a microscope and enhancing the ability to share images for collaborative, consultation, and educational purposes. There are disadvantages as well, WSI can produce a variety of formats (SVS, bigtiff, CZI, etc.) due to the vastly different scanners on the market and a lack of universal format for image production (156-159), scanning systems can differ in the exposure and color contrast they can offer as well as associated metadata and compression rates; some allow changes in contrast/exposure at acquisition only, whereas others allow it later (154). Another issue associated with WSI is large file sizes, a single digitized slide may produce a file of 1 GB in size, and with numerous slides/cases across multiple studies, storage/ transferring of images become important items to consider when developing the infrastructure necessary to support the technology. Despite the disadvantages, WSIs are potential key player in contributing to the neuropathologic landscape providing deeper phenotyping of AD neuropathologic landscape (18, 23, 160-162).

### OTHER ADVANCEMENTS

Other scientific advancements such as the development of the field of proteomics (and other "omic" entities), the discovery of in-vivo PET imaging biomarkers for AD pathologies, as well as the emergence of technologies such as digital spatial profiling (DSP) and machine learning algorithms have aided with deeper phenotyping of AD. Proteomics is defined as the study of proteins and their processes, and this field has been crucial in AD research, as the pathology of the disease is mainly driven by a proteinopathy. Proteomics was first established in 1996, following the discoveries of genome sequencing in the 1970s, 2D gel electrophoresis to separate proteins in 1975, and antigen retrieval from paraffin-embedded tissues in 1992 (55). Another advancement was in biomarkers; Pittsburgh Compound-B was first discovered in 2004 (62) and was based on concepts of the thioflavin stains for detecting amyloid structures. It gave clinicians and researchers the ability to visualize Aβ *in-vivo* using PET imaging (62). An <sup>18</sup>F compound with a longer half-life, Florbetapir, was approved by the federal FDA for clinical use in 2012 (64). In 2013, an <sup>18</sup>F tau tracer, Flortaucipir, was developed for *in-vivo* examination of tau deposits on PET imaging (65) and was FDA approved in 2020 for use in a clinical setting (71). There have also been other PET ligands for tau and AB and are reviewed elsewhere (163, 164). Select PET biomarkers have been shown to be moderately sensitive/specific for diagnosing AD compared with the gold standard neuropathological diagnosis. Beach et al (165) found Florbetapir had between 69% and 95% sensitivity and between 83% and 89% specificity (depending on the reader of the scan) in diagnosing AD. The increasing accuracy of these in-vivo techniques has led researchers to an in-vivo biomarker classification system for AD, termed the "A/T/N

classification system" (166). This system proposes classifying AD *in-vivo* through a variety of imaging techniques (i.e. PET, MRI) and fluid biomarkers (i.e. CSF protein biomarkers of AD) that measure  $A\beta$  (A), tau (T), and degree of neurodegeneration (N) (166).

Finally, within the past decade, use of technologies such as DSP and machine learning for postmortem brain tissue analysis has emerged for deeper phenotyping of AD (69, 70, 167, 168). DSP aims to perform spatial profiling of highly multiplex proteins or RNAs during postmortem IHC analysis (169). In the medical literature, DSP has been mostly used to study RNA and protein spatial interactions in cancer (169, 170). Prior to this technology, the ability to spatially profile proteins was limited in their multiplexing and quantification (169). DSP is an important technology as it can aid in understanding how a protein spatially behaves in an environment with other proteins giving further insight into disease pathophysiology (169). As for machine learning, the next section will provide an overview of the technology, how it has been applied medically, with a specific focus on AD, and current cautions to consider.

# THE FUTURE OF AD DEEP PHENOTYPING USING MACHINE LEARNING TOOLS

Attempts at correlating a specific clinical phenotype of a patient with AD pathology have been ongoing since 1968 (29, 41), and the current neuropathologic diagnostic criteria for AD are still not robustly quantitative (5). A scalable quantitative method to characterize AD could aid immensely in deeper phenotyping of disease, and one immerging methodology that may provide a scalable, reproducible option is machine learning. To illustrate the rise of machine learning in the field, comparison to that of say IHC, Figure 4 depicts the number of articles published each year containing the search items

"immunohistochemistry" and "Alzheimer disease" or "machine learning" and "Alzheimer disease" on PubMed.

Machine learning, which can be broadly defined as the discipline of teaching computers how to learn patterns from a dataset, has recently been applied to the medical field, as experts are observing that some clinical data are appropriate for machine learning (171). The association between machine learning and neurology dates back to 1943, when a theoretical mathematical framework was developed to frame neuronal activity in terms of a calculus model (31). In terms of general practical application, machine learning was first put to use in 1958, when a model was developed to examine information storage and organization in the brain (33). In the past few years, the application of machine learning to disease etiology and presentation has gained traction, as it has reached a level equivalent to that of an expert pathologist when it comes to cancer diagnoses, particularly skin and breast cancer (172-174). Specifically, a class of machine learning named convolutional neural networks (CNNs) has been at the forefront of medical diagnosis, especially for tasks that rely heavily on visual inspection (e.g. examining digital slides) (69, 175). CNN models can learn to extract patterns from visual data (i.e. WSI) after adequate training without the need for an operator to manually define image parameters or working templates (175). For further details regarding machine learning and CNNs in the general context of pathology please see the recent review by Rashidi et al (175).

In 2019, machine learning was applied in the neuropathology realm, and analysis of WSI has shown promising results as algorithms were able to precisely identify tauopathies and reach expert level AD pathological quantification (70). With respect to A $\beta$  pathologies, a ground breaking study outlined a pipeline using WSI that produces machine learning derived scores comparable to the semiquantitative scores given by an expert pathologist (69); this pipeline has since

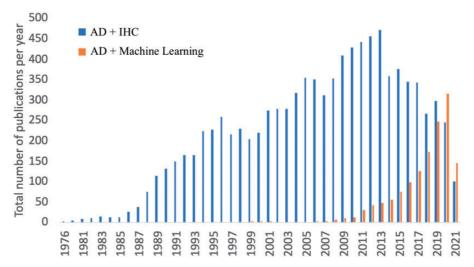

**FIGURE 4.** Number of articles published each year containing the search items "immunohistochemistry" and "Alzheimer disease" or "Machine learning" and "Alzheimer disease" (query done on August 4, 2021). Query was done using MeSH headings and used for terms through the Ovid database to compare the history and prevalence of immunohistochemistry relative to machine learning. AD, Alzheimer's disease; IHC, immunohistochemistry.

been validated in independent cohorts (167). These machine learning methods paired with WSI could help reduce the interrater variability seen with using the CERAD criteria for AD diagnosis (176), as well as provide a scalable means to increase our capability of deeper phenotyping of AD, further improving our understanding of the disease. CNN algorithms have also been developed to classify different topographical distribution of tau pathology in progressive supranuclear palsy and corticobasal degeneration (177, 178). Additionally, there have been works to determine whether CNNs can help classify AD *in-vivo* using neuroimaging data; 1 study revealed the use of CNN and traditional machine learning yielded an accuracy rate of 98.8% for classifying AD and 83.7% for predicting the transition from mild cognitive impairment to AD (179).

A specific class of CNN models named U-NET, is particularly effective at analyzing WSI in segments (i.e. image segmentation) (180), which can prove to be helpful in determining the regional differences of AD pathology deposition (181). U-NET is loosely defined as a fully functioning CNN, and it was first described in 2017 (182). The model has been primarily used to quantify and detect cancer morphology on WSI, showing a moderately high detection rate of 75% for urothelial cell carcinoma (183). It has also been compared with expert pathologist opinion in detecting and quantifying immune cells in certain cancers, and has shown a moderately high agreement score with the pathologist evaluation (184). In terms of AD, the model has been used to aid in gray matter and white matter segmentation (181); and Wurts et al (185) have recently hypothesized that a pretrained U-NET model may be successful at identifying and segmenting tau pathologies in AD.

Although machine learning will aid immensely with scalable deep phenotyping of AD, it has not yet reached a point where it can replace a neuropathologist. The technology should be used to augment the ability of the neuropathologist, especially as the number of pathologists in the field has been decreasing; machine learning is intended to be a part of this "clinical decision support system" (186). Machine learning does have certain cautions to consider before algorithms reach a point of mass application. Namely, the robustness of CNNs across larger diverse cohorts without making major adjustments to the pipeline remains one of the largest concerns in the field (167). So far, machine learning analysis of WSI has been conducted in select cohorts only (i.e. a health system or research study cohort), on select anatomic areas with select IHC stains so these pipelines may fail when utilizing other samples unless major adjustments are made (167). This is understandable as machine learning algorithms, such as CNNs, require training data that come from the cohort they are applied to, so when there is a change in the cohort, the CNNs "training" must be adjusted as well. Some groups have been successful in developing workflows applicable to different cohorts with minimal modifications, paving the way for more general and all-around robust pipelines to be developed (167). Another hurdle is the bias-variance tradeoff that is seen in supervised machine learning, which is the most common type used in pathology (175). The bias-variance tradeoff states that if the dataset the CNN is given is very specific, then the predictive value of the CNN will be high, but the application of the algorithm will be limited (175). On the other hand, if the dataset given is very general, the predictive value of the model will be low, but the algorithm will be applicable to a wider range of datasets (175). This also can add to the risk of overfitting, which is the idea that the training dataset may become too broad and start to fit nonpathological data into the model, giving erroneous results. To overcome this hurdle, a CNN model that effectively balances the variance with the bias is needed to establish an algorithm that is both highly predictive and applicable to multiple datasets. Furthermore, machine learning in the realm of pathology relies heavily on WSI, and WSIs have many limitations (discussed in advancements in microscopy); due to the nature of this dependence, all of the limitations of WSI become limitations in applying machine learning (187). These application limitations are still being discovered, for example, it was recently revealed that the format of the imaging (i.e. PNG vs JPEG) fed into the machine learning model did not impact the performance of the model (188). Although this may not be the case for all variables, further research is needed on how these pre-analytical variables can influence the performance of a model (188). Appropriate infrastructure also needs to be considered in order to encompass the entire workflow from slide scanning to implementing machine learning algorithms. This infrastructure should include not just equipment (slide scanner, data storage/servers, and graphic processing units-either cloud-based or on premises) and space but personnel with appropriate expertise, including pathologists, machine learning engineers, IT personnel, statisticians, and database managers to aid in proper development and maintenance of the workflow. Multidisciplinary dialogs are key in the future of this technology, and will become critical in its application.

The field of machine learning is, in many ways, still at its infancy. The use of the technology is expanding, and despite all the limitations mentioned, machine learning continues to gain popularity in the scientific and medical communities. A 2020 review identified 64 machine learning-based medical devices and algorithms that are FDA approved (189). Furthermore, the FDA has acknowledged the potential impact of the machine learning as future medical devices, and published a discussion paper with propositions on how to manage machine learning-related devices in terms of policy and safety (190). Additionally, some groups have already developed, clinically validated, and experimentally implemented a machine learning model for the diagnosis of prostate cancer in a routine clinical practice (191). To further promote these technologies and have more generalizability, in the field of cancer research, there have been recent efforts toward establishing an open-access digital database for histological slides to be shared and made public (192). This is an important step for machine learning, which is dependent on data sharing to develop valid and reliable algorithms. An open-access database means the ability to develop a pipeline algorithm that can learn from data that are broader and more diverse both on the levels of cohort demographics and disease spectrum.

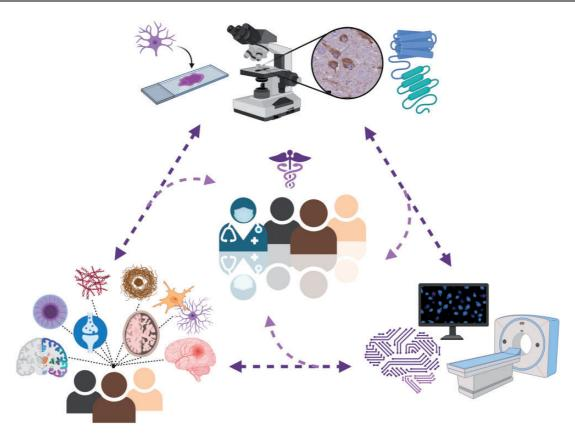

**FIGURE 5.** Visual representation of the concept of Alzheimer disease deep phenotyping to aid in precision medicine approaches. Heterogeneity of the disease (ie. the neuropathologic landscape) is illustrated by the diversity of the affected population and pathological phenotypes (bottom left). Microscopy, staining, and structural studies (top) as well as additional technologies (bottom right) including *in-vivo* positron emission tomography and machine learning algorithms are valuable tools for enhanced characterization. The arrows illustrate the synergetic interconnectedness of all aspects to create the deep phenotype leading to precision medicine. Figure created with BioRender.com.

## **CONCLUSION**

Over the past century, there have been significant advancements in AD neuropathology research that have improved our understanding of its pathophysiology. The advances bring into focus the heterogenous nature of the AD neuropathologic landscape. In addition, research is moving to more robustly quantitative methods, using techniques such as machine learning to provide deeper disease phenotyping to allow for viewing of the neuropathologic landscape in a scalable way. This progression is extremely important in the journey to develop effective therapies and improved prognosis and diagnosis for AD for all individuals. Specifically, having a better phenotyping and understanding of AD is a necessary step to adapting a precision medicine approach to treating the disease (193). Precision medicine is a treatment and prevention approach that takes into account the unique presentation of each patient and tailors therapies to match the patient's specific circumstances that lead to the diseased state (193). The concept of AD deep phenotyping to aid in precision medicine approaches should take into account phenotype heterogeneity examining data from persons of diverse backgrounds and incorporate scientific tools that enhance understanding of disease pathophysiology (overview in Fig. 5). Precision medicine is used for certain cancer therapies, and the approach is starting to make its way into the neurodegenerative realm of medicine. The concept of integrating machine learning with precision medicine is not new as both fields of radiology and oncology have integrated machine learning algorithms into their practice to personalize therapies for their patients (194, 195). When it comes to AD, similar to machine learning integration, the integration of precision medicine into the field is still at its beginning. In fact, less than 2 years ago, Alzheimer Precision Medicine Initiative was started (196). This is an international organization that aims to implement nascent AD therapies based on a patient's unique biomarkers, genetic makeup, and disease state (196). Machine learning and precision medicine have already begun to intersect in the field of AD, and with the appropriate effort and technology, these new advancements may bring us closer to curing and preventing AD.

# **ACKNOWLEDGEMENTS**

We thank Drs. Charles White and Gabor Kovacs for their helpful suggestions for this review. We also thank Dr. Jeffrey Elias for additional comments on the written document and Dr. Katherine Lucot for development of Figure 5.

# **REFERENCES**

- Strassnig M, Ganguli M. About a peculiar disease of the cerebral cortex: Alzheimer's original case revisited. Psychiatry (Edgmont) 2005;2:30–3
- Alzheimer A. Über einen eigenartigen schweren ErkrankungsprozeB der Hirnrinde. Neurologisches Centralblatt 1906;23:1129–36
- Dugger BN, Dickson DW. Pathology of neurodegenerative diseases. Cold Spring Harb Perspect Biol 2017;9:a028035
- Dickson DW. The pathogenesis of senile plaques. J Neuropathol Exp Neurol 1997;56:321–39
- Hyman BT, Phelps CH, Beach TG, et al. National Institute on Aging-Alzheimer's Association guidelines for the neuropathologic assessment of Alzheimer's disease. Alzheimers Dement 2012:8:1–13
- Braak H, Braak E. Neuropathological stageing of Alzheimer-related changes. Acta Neuropathol 1991;82:239–59
- Montine TJ, Phelps CH, Beach TG, et al.; Alzheimer's Association. National Institute on Aging-Alzheimer's Association guidelines for the neuropathologic assessment of Alzheimer's disease: A practical approach. Acta Neuropathol 2012;123:1–11.
- Thal DR, Rüb U, Orantes M, et al. Phases of A beta-deposition in the human brain and its relevance for the development of AD. Neurology 2002;58:1791–800
- Alafuzoff I, Thal DR, Arzberger T, et al. Assessment of beta-amyloid deposits in human brain: A study of the BrainNet Europe Consortium. Acta Neuropathol 2009;117:309–20
- Kovacs GG. Invited review: Neuropathology of tauopathies: Principles and practice. Neuropathol Appl Neurobiol 2015;41:3–23
- Mirra SS, Heyman A, McKeel D, et al. The Consortium to Establish a Registry for Alzheimer's Disease (CERAD). Part II. Standardization of the neuropathologic assessment of Alzheimer's disease. Neurology 1991;41:479–86
- Grudzien A, Shaw P, Weintraub S, et al. Locus coeruleus neurofibrillary degeneration in aging, mild cognitive impairment and early Alzheimer's disease. Neurobiol Aging 2007;28:327–35
- Theofilas P, Ehrenberg AJ, Dunlop S, et al. Locus coeruleus volume and cell population changes during Alzheimer's disease progression: A stereological study in human postmortem brains with potential implication for early-stage biomarker discovery. Alzheimers Dement 2017;13:236–46
- Kovács T, Cairns NJ, Lantos PL. Beta-amyloid deposition and neurofibrillary tangle formation in the olfactory bulb in ageing and Alzheimer's disease. Neuropathol Appl Neurobiol 1999;25:481–91
- Alafuzoff I, Arzberger T, A-Sarraj S, et al. Staging of neurofibrillary pathology in Alzheimer's disease: a study of the BrainNet Europe Consortium. Brain Pathol 2008;18:484–96
- Crystal H, Dickson D, Fuld P, et al. Clinico-pathologic studies in dementia: Nondemented subjects with pathologically confirmed Alzheimer's disease. Neurology 1988;38:1682–7
- Dubois B, Feldman HH, Jacova C, et al. Revising the definition of Alzheimer's disease: A new lexicon. Lancet Neurol 2010;9:1118–27
- Murray ME, Graff-Radford NR, Ross OA, et al. Neuropathologically defined subtypes of Alzheimer's disease with distinct clinical characteristics: A retrospective study. Lancet Neurol 2011;10:785–96
- Giannakopoulos P, Hof PR, Bouras C. Alzheimer's disease with asymmetric atrophy of the cerebral hemispheres: Morphometric analysis of four cases. Acta Neuropathol 1994;88:440–7
- Nelson PT, Abner EL, Schmitt FA, et al. Brains with medial temporal lobe neurofibrillary tangles but no neuritic amyloid plaques are a diagnostic dilemma but may have pathogenetic aspects distinct from Alzheimer disease. J Neuropathol Exp Neurol 2009;68:774

  –84
- Vogel JW, Young AL, Oxtoby NP, et al.; Alzheimer's Disease Neuroimaging Initiative. Four distinct trajectories of tau deposition identified in Alzheimer's disease. Nat Med 2021;27:871–81.
- Crary JF, Trojanowski JQ, Schneider JA, et al. Primary age-related tauopathy (PART): A common pathology associated with human aging. Acta Neuropathol 2014;128:755–66
- Dugger BN, Boeve BF, Murray ME, et al. Rapid eye movement sleep behavior disorder and subtypes in autopsy-confirmed dementia with Lewy bodies. Mov Disord 2012;27:72–8

- McKeith IG, Boeve BF, Dickson DW, et al. Diagnosis and management of dementia with Lewy bodies: Fourth consensus report of the DLB Consortium. Neurology 2017;89:88–100
- Golgi C. "Sulla Struttura della Sostanza Grigia del Cervello." [On the Structure of the Gray Matter of the Brain]. Gazzetta Medica Italiana Lombardia 1873;33:244–6
- Blocq PO, Marinesco G. Sur les lesions et la pathogenie de l'epilepsie dite essenrielle. Semin Mid 1892;12:445–6
- Alzheimer A. Die arteriosklertische atrophie des gehirns. Allg Z Psychiat 1895;51:809–11
- Bielschowsky M. Eine Modifikation meines Silverimprägnationsverfahrens zur Darstellung der Neurofibrillen. J Psychol Neurol 1908;12: 135–7
- Blessed G, Tomlinson BE, Roth M. The association between quantitative measures of dementia and of senile change in the cerebral grey matter of elderly subjects. Br J Psychiatry 1968;114:797–811
- Alexander LEO. Histologic changes in senile dementia and related conditions. Arch NeurPsych 1938;40:1075
- 31. McCulloch WS, Pitts W. A logical calculus of the ideas immanent in nervous activity. Bull Math Biol 1990;52:99–115; discussion 73
- Coons AH. Fluorescent antibodies as histochemical tools. Fed Proc 1951;10:558–9
- Rosenblatt F. The perceptron: A probabilistic model for information storage and organization in the brain. Psychol Rev 1958;65: 386–408
- Vassar PS, Culling CF. Fluorescent stains, with special reference to amyloid and connective tissues. Arch Pathol 1959;68:487–98
- Saks NM, Roth CA. Ruby laser as a microsurgical instrument. Science 1963;141:46–7
- Kidd M. Alzheimer's disease—An electron microscopical study. Brain 1964;87:307–20
- Terry RD, Gonatas NK, Weiss M. The ultrastructure of the cerebral cortex in Alzheimer's disease. Trans Am Neurol Assoc 1964;89:12
- Terry RD. The fine structure of neurofibrillary tangles in Alzheimer's disease. J Neuropathol Exp Neurol 1963;22:629–42
- Rauch HC, Raffel S. Immunofluorescent localization of encephalitogenic protein in myelin. J Immunol 1964;92:452–5
- Kelényi G. Thioflavin S fluorescent and Congo red anisotropic stainings in the histologic demonstration of amyloid. Acta Neuropathol 1967;7: 336–48
- Tomlinson BE, Blessed G, Roth M. Observations on the brains of demented old people. J Neurol Sci 1970;11:205–42
- Gallyas F. A principle for silver staining of tissue elements by physical development. Acta Morphol Acad Sci Hung 1971;19:57–71
- Davies P, Maloney AJ. Selective loss of central cholinergic neurons in Alzheimer's disease. Lancet 1976;2:1403
- 44. Perry EK, Perry RH, Blessed G, et al. Necropsy evidence of central cholinergic deficits in senile dementia. Lancet 1977;1:189
- 45. Glenner GG, Wong CW. Alzheimer's disease and Down's syndrome: Sharing of a unique cerebrovascular amyloid fibril protein. Biochem Biophys Res Commun 1984;122:1131–5
- Glenner GG, Wong CW. Alzheimer's disease: Initial report of the purification and characterization of a novel cerebrovascular amyloid protein. Biochem Biophys Res Commun 1984;120:885–90
- 47. McKhann G, Drachman D, Folstein M, et al. Clinical diagnosis of Alzheimer's disease: Report of the NINCDS-ADRDA Work Group under the auspices of Department of Health and Human Services Task Force on Alzheimer's disease. Neurology 1984;34:939–44
- Khachaturian ZS. Diagnosis of Alzheimer's disease. Arch Neurol 1985;
   42:1097–105
- Nukina N, Ihara Y. One of the antigenic determinants of paired helical filaments is related to tau protein. J Biochem 1986;99:1541–4
- Grundke-Iqbal I, Iqbal K, Quinlan M, et al. Microtubule-associated protein tau. A component of Alzheimer paired helical filaments. J Biol Chem 1986;261:6084–9
- Brion JP, Couck AM, Passareiro E, Flament-Durand J. Neurofibrillary tangles of Alzheimer's disease: An immunohistochemical study. J Submicrosc Cytol 1985;17:89–96
- 52. Dickson DW, Davies P, Bevona C, et al. Hippocampal sclerosis: A common pathological feature of dementia in very old (> or = 80 years of age) humans. Acta Neuropathol 1994;88:212–21

- Galasko D, Hansen LA, Katzman R, et al. Clinical-neuropathological correlations in Alzheimer's disease and related dementias. Arch Neurol 1994;51:888–95
- The Associated Press. Alzheimer's Drug Approved by F.D.A. The New York Times 1993 Sep 10
- 55. Wilkins MR, Sanchez JC, Gooley AA, et al. Progress with proteome projects: Why all proteins expressed by a genome should be identified and how to do it. Biotechnol Genet Eng Rev 1996;13:19–50
- Emmert-Buck MR, Bonner RF, Smith PD, et al. Laser capture microdissection. Science 1996;274:998–1001
- Nagy Z, Esiri MM, Jobst KA, et al. The effects of additional pathology on the cognitive deficit in Alzheimer disease. J Neuropathol Exp Neurol 1997;56:165–70
- Ferreira R, Moon B, Humphries J, et al. The Virtual Microscope. Proc AMIA Annu Fall Symp 1997;449–53
- 59. Consensus recommendations for the postmortem diagnosis of Alzheimer's disease. The National Institute on Aging, and Reagan Institute Working Group on Diagnostic Criteria for the Neuropathological Assessment of Alzheimer's Disease. Neurobiol Aging 1997;18:S1–2
- Silver DL, Hurwitz GA. The predictive and explanatory power of inductive decision trees: A comparison with artificial neural network learning as applied to the noninvasive diagnosis of coronary artery disease. J Investig Med 1997;45:99–108
- Pantanowitz L, Sharma A, Carter AB, et al. Twenty years of digital pathology: An overview of the road travelled, what is on the horizon, and the emergence of vendor-neutral archives. J Pathol Inform 2018;9:40
- Klunk WE, Engler H, Nordberg A, et al. Imaging brain amyloid in Alzheimer's disease with Pittsburgh Compound-B. Ann Neurol 2004;55: 306–19
- Amador-Ortiz C, Lin W-L, Ahmed Z, et al. TDP-43 immunoreactivity in hippocampal sclerosis and Alzheimer's disease. Ann Neurol 2007; 61:435–45
- Yang L, Rieves D, Ganley C. Brain amyloid imaging—FDA approval of florbetapir F18 injection. N Engl J Med 2012;367:885–7
- Chien DT, Bahri S, Szardenings AK, et al. Early clinical PET imaging results with the novel PHF-tau radioligand [F-18]-T807. J Alzheimers Dis 2013;34:457–68
- 66. Evans AJ, Bauer TW, Bui MM, et al. US food and drug administration approval of whole slide imaging for primary diagnosis: A key milestone is reached and new questions are raised. Arch Pathol Lab Med 2018; 143:1383, 7
- Fitzpatrick AWP, Falcon B, He S, et al. Cryo-EM structures of tau filaments from Alzheimer's disease. Nature 2017;547:185–90
- Kollmer M, Close W, Funk, L, et al. Cryo-EM structure and polymorphism of Aβ amyloid fibrils purified from Alzheimer's brain tissue. Nat Commun 2019;10:4760
- Tang Z, Chuang KV, DeCarli CJ, et al. Interpretable classification of Alzheimer's disease pathologies with a convolutional neural network pipeline. Nat Commun 2019;10:2173
- Signaevsky M, Prastawa M, Farrell K, et al. Artificial intelligence in neuropathology: Deep learning-based assessment of tauopathy. Lab Invest 2019;99:1019–29
- Jiang H, Jain MK, Cai H. Automated production of [18F]Flortaucipir for PET imaging of tauopathies. Am J Nucl Med Mol Imaging 2021;11: 167–77
- Wyss-Coray T, Rogers J. Inflammation in Alzheimer disease-a brief review of the basic science and clinical literature. Cold Spring Harb Perspect Med 2012;2:a006346
- Beach TG. The history of Alzheimer's disease: Three debates. J Hist Med Allied Sci 1987;42:327–49
- Lane CA, Hardy J, Schott JM. Alzheimer's disease. Eur J Neurol 2018; 25:59–70
- Schneider JA, Arvanitakis Z, Leurgans SE, et al. The neuropathology of probable Alzheimer disease and mild cognitive impairment. Ann Neurol 2009;66:200–8
- Kovacs GG, Milenkovic I, Wöhrer A, et al. Non-Alzheimer neurodegenerative pathologies and their combinations are more frequent than commonly believed in the elderly brain: A community-based autopsy series. Acta Neuropathol 2013;126:365–84
- Custodio N, Montesinos R, Lira D, et al. Mixed dementia: A review of the evidence. Dement Neuropsychol 2017;11:364–70

- Kovacs GG, Alafuzoff I, Al-Sarraj S, et al. Mixed brain pathologies in dementia: The BrainNet Europe consortium experience. Dement Geriatr Cogn Disord 2008;26:343–50
- Dugger BN, Adler CH, Shill HA, et al.; Arizona Parkinson's Disease Consortium. Concomitant pathologies among a spectrum of parkinsonian disorders. Parkinsonism Relat Disord 2014;20:525–9.
- James BD, Wilson RS, Boyle PA, et al. TDP-43 stage, mixed pathologies, and clinical Alzheimer's-type dementia. Brain 2016;139:2983–93
- Echávarri C, Caballero MC, Aramendía A, et al. Multiprotein deposits in neurodegenerative disorders: Our experience in the tissue brain bank of Navarra. Anat Rec (Hoboken) 2011;294:1191–7
- Higashi S, Iseki E, Yamamoto R, et al. Concurrence of TDP-43, tau and alpha-synuclein pathology in brains of Alzheimer's disease and dementia with Lewy bodies. Brain Res 2007;1184:284–94
- Karanth S, Nelson PT, Katsumata Y, et al. Prevalence and clinical phenotype of quadruple misfolded proteins in older adults. JAMA Neurol 2020;140:659–74
- Arai T, Mackenzie IRA, Hasegawa M, et al. Phosphorylated TDP-43 in Alzheimer's disease and dementia with Lewy bodies. Acta Neuropathol 2009;117:125–36
- Clinton LK, Blurton-Jones M, Myczek K, et al. Synergistic Interactions between Abeta, tau, and alpha-synuclein: Acceleration of neuropathology and cognitive decline. J Neurosci 2010;30:7281–9
- Josephs KA, Whitwell JL, Weigand SD, et al. TDP-43 is a key player in the clinical features associated with Alzheimer's disease. Acta Neuropathol 2014;127:811–24
- Kapasi A, DeCarli C, Schneider JA. Impact of multiple pathologies on the threshold for clinically overt dementia. Acta Neuropathol 2017;134: 171–86
- 88. Brunnström H, Englund E. Clinicopathological concordance in dementia diagnostics. Am J Geriatr Psychiatry 2009;17:664–70
- Beach TG, Monsell SE, Phillips LE, Kukull W. Accuracy of the clinical diagnosis of Alzheimer disease at National Institute on Aging Alzheimer Disease Centers, 2005-2010. J Neuropathol Exp Neurol 2012; 71:266–73
- Barnes LL, Leurgans S, Aggarwal NT, et al. Mixed pathology is more likely in black than white decedents with Alzheimer dementia. Neurology 2015;85:528–34
- Filshtein TJ, Dugger BN, Jin L-W, et al. Neuropathological diagnoses of demented Hispanic, Black, and Non-Hispanic White decedents seen at an Alzheimer's Disease Center. J Alzheimer Dis 2019;68:145

  –58
- Soria JA, Huisa BN, Edland SD, et al. Clinical-neuropathological correlations of Alzheimer's disease and related dementias in latino volunteers. J Alzheimers Dis 2018;66:1539

  –48
- Capouch SD, Farlow MR, Brosch JR. A review of dementia with lewy bodies' impact, diagnostic criteria and treatment. Neurol Ther 2018;7: 249–63
- Hansen D, Ling H, Lashley T, et al. Review: Clinical, neuropathological and genetic features of Lewy body dementias. Neuropathol Appl Neurobiol 2019;45:635–54
- Spillantini MG, Schmidt ML, Lee VM, et al. Alpha-synuclein in Lewy bodies. Nature 1997;388:839

  –40
- Kosaka K, Yoshimura M, Ikeda K, et al. Diffuse type of Lewy body disease: Progressive dementia with abundant cortical Lewy bodies and senile changes of varying degree—A new disease? Clin Neuropathol 1984;3:185–92
- 97. Braak H, Del Tredici K, Rüb U, et al. Staging of brain pathology related to sporadic Parkinson's disease. Neurobiol Aging 2003;24:197–211
- Beach TG, Adler CH, Lue L, et al.; Arizona Parkinson's Disease Consortium. Unified staging system for Lewy body disorders: Correlation with nigrostriatal degeneration, cognitive impairment and motor dysfunction. Acta Neuropathol 2009;117:613–34.
- Attems J, Toledo JB, Walker L, et al. Neuropathological consensus criteria for the evaluation of Lewy pathology in post-mortem brains: A multi-centre study. Acta Neuropathol 2021;141:159–72
- 100. McKeith IG, Galasko D, Kosaka K, et al. Consensus guidelines for the clinical and pathologic diagnosis of dementia with Lewy bodies (DLB): Report of the consortium on DLB international workshop. Neurology 1996;47:1113–24
- 101. Dugger BN, Serrano GE, Sue LI, et al.; The Arizona Parkinson's Disease Consortium. Presence of striatal amyloid plaques in Parkinson's

- disease dementia predicts concomitant Alzheimer's disease: Usefulness for amyloid imaging, J Parkinsons Dis 2012;2:57–65.
- 102. Arai Y, Yamazaki M, Mori O, et al. Alpha-synuclein-positive structures in cases with sporadic Alzheimer's disease: Morphology and its relationship to tau aggregation. Brain Res 2001;888:287–96
- Lippa CF, Schmidt ML, Lee VM, et al. Antibodies to alpha-synuclein detect Lewy bodies in many Down's syndrome brains with Alzheimer's disease. Ann Neurol 1999;45:353–7
- Hamilton RL. Lewy bodies in Alzheimer's disease: A neuropathological review of 145 cases using alpha-synuclein immunohistochemistry. Brain Pathol 2000;10:378–84
- 105. Fujishiro H, Tsuboi Y, Lin W-L, et al. Co-localization of tau and alphasynuclein in the olfactory bulb in Alzheimer's disease with amygdala Lewy bodies. Acta Neuropathol 2008;116:17–24
- Uchikado H, Lin W-L, DeLucia MW, et al. Alzheimer disease with amygdala Lewy bodies: A distinct form of alpha-synucleinopathy. J Neuropathol Exp Neurol 2006;65:685–97
- Armstrong RA, Lantos PL, Cairns NJ. Overlap between neurodegenerative disorders. Neuropathology 2005;25:111–24
- Trojanowski JQ. "Emerging Alzheimer's disease therapies: Focusing on the future". Neurobiol Aging 2002;23:985–90
- Langlais PJ, Thal L, Hansen L, et al. Neurotransmitters in basal ganglia and cortex of Alzheimer's disease with and without Lewy bodies. Neurology 1993;43:1927–34
- Olichney JM, Galasko D, Salmon DP, et al. Cognitive decline is faster in Lewy body variant than in Alzheimer's disease. Neurology 1998;51: 351–7
- Kraybill ML, Larson EB, Tsuang DW, et al. Cognitive differences in dementia patients with autopsy-verified AD, Lewy body pathology, or both. Neurology 2005;64:2069–73
- 112. Neumann M, Sampathu DM, Kwong LK, et al. Ubiquitinated TDP-43 in frontotemporal lobar degeneration and amyotrophic lateral sclerosis. Science 2006;314:130–3
- 113. Zweig RM, Schegg KM, Peacock JH, et al. A case of Alzheimer's disease and hippocampal sclerosis with normal cholinergic activity in basal forebrain, neocortex, and hippocampus. Neurology 1989;39:288–90
- Rademakers R, Neumann M, Mackenzie IR. Advances in understanding the molecular basis of frontotemporal dementia. Nat Rev Neurol 2012; 8:423–34
- Nelson PT, Dickson DW, Trojanowski JQ, et al. Limbic-predominant age-related TDP-43 encephalopathy (LATE): Consensus working group report. Brain 2019;142:1503–27
- 116. Wilson AC, Dugger BN, Dickson DW, et al. TDP-43 in aging and Alzheimer's disease—A review. Int J Clin Exp Pathol 2011;4:147–55
- Lippa CF, Rosso AL, Stutzbach LD, et al. Transactive response DNAbinding protein 43 burden in familial Alzheimer disease and Down syndrome. Arch Neurol 2009;66:1483–8
- 118. Davidson YS, Raby S, Foulds PG, et al. TDP-43 pathological changes in early onset familial and sporadic Alzheimer's disease, late onset Alzheimer's disease and Down's syndrome: Association with age, hippocampal sclerosis and clinical phenotype. Acta Neuropathol 2011;122: 703–13
- Ala TA, Beh GO, Frey WH. Pure hippocampal sclerosis: A rare cause of dementia mimicking Alzheimer's disease. Neurology 2000;54:843–8
- 120. Zarow C, Weiner MW, Ellis WG, Chui HC. Prevalence, laterality, and comorbidity of hippocampal sclerosis in an autopsy sample. Brain Behav 2012;2:435–42
- Josephs KA, Whitwell JL, Knopman DS, et al. Abnormal TDP-43 immunoreactivity in AD modifies clinicopathologic and radiologic phenotype. Neurology 2008;70:1850–7
- 122. Kadokura A, Yamazaki T, Lemere CA, et al. Regional distribution of TDP-43 inclusions in Alzheimer disease (AD) brains: Their relation to AD common pathology. Neuropathology 2009;29:566–73
- 123. Josephs KA, Murray ME, Tosakulwong N, et al. Pathological, imaging and genetic characteristics support the existence of distinct TDP-43 types in non-FTLD brains. Acta Neuropathol 2019;137:227–38
- Robinson JL, Lee EB, Xie SX, et al. Neurodegenerative disease concomitant proteinopathies are prevalent, age-related and APOE4-associated. Brain 2018;141:2181–93
- Smith VD, Bachstetter AD, Ighodaro E, et al. Overlapping but distinct TDP-43 and tau pathologic patterns in aged hippocampi. Brain Pathol 2018;28:264–73

- Nag S, Yu L, Boyle PA, et al. TDP-43 pathology in anterior temporal pole cortex in aging and Alzheimer's disease. Acta Neuropathol Commun 2018;6:33
- 127. Josephs KA, Murray ME, Whitwell JL, et al. Updated TDP-43 in Alzheimer's disease staging scheme. Acta Neuropathol 2016;131:571–85
- Josephs KA, Mackenzie I, Frosch MP, et al. LATE to the PART-y. Brain 2019;142:e47
- Vinters HV, Zarow C, Borys E, et al. Review: Vascular dementia: Clinicopathologic and genetic considerations. Neuropathol Appl Neurobiol 2018;44:247–66
- 130. Román GC. On the history of lacunes, etat criblé, and the white matter lesions of vascular dementia. Cerebrovasc Dis 2002;13:1–6
- 131. Love S, Chalmers K, Ince P, et al. Development, appraisal, validation and implementation of a consensus protocol for the assessment of cerebral amyloid angiopathy in post-mortem brain tissue. Am J Neurodegener Dis 2014;3:19–32
- Blevins BL, Vinters HV, Love S, et al. Brain arteriolosclerosis. Acta Neuropathol 2021;141:1–24
- 133. Kalaria RN. Neuropathological diagnosis of vascular cognitive impairment and vascular dementia with implications for Alzheimer's disease. Acta Neuropathol 2016;131:659–85
- Rosen WG, Terry RD, Fuld PA, et al. Pathological verification of ischemic score in differentiation of dementias. Ann Neurol 1980;7:486–8
- Schneider JA, Arvanitakis Z, Bang W, et al. Mixed brain pathologies account for most dementia cases in community-dwelling older persons. Neurology 2007;69:2197–204
- 136. Skrobot OA, Black SE, Chen C, et al.; VICCCS group. Progress toward standardized diagnosis of vascular cognitive impairment: Guidelines from the Vascular Impairment of Cognition Classification Consensus Study. Alzheimers Dement 2018;14:280–92.
- Deramecourt V, Slade JY, Oakley AE, et al. Staging and natural history of cerebrovascular pathology in dementia. Neurology 2012;78:1043–50
- Strozyk D, Dickson DW, Lipton RB, et al. Contribution of vascular pathology to the clinical expression of dementia. Neurobiol Aging 2010; 31:1710–20
- Kalaria RN, Kenny RA, Ballard CG, et al. Towards defining the neuropathological substrates of vascular dementia. J Neurol Sci 2004;226: 75–80
- Román GC, Tatemichi TK, Erkinjuntti T, et al. Vascular dementia: Diagnostic criteria for research studies. Report of the NINDS-AIREN International Workshop. Neurology 1993;43:250–60
- 141. King A, Bodi I, Troakes C. The neuropathological diagnosis of Alzheimer's disease-the challenges of pathological mimics and concomitant pathology. Brain Sci 2020;10:479
- 142. Alzheimer A, Stelzmann RA, Schnitzlein HN, et al. An English translation of Alzheimer's 1907 paper, "Uber eine eigenartige Erkankung der Hirnrinde". Clin Anat 1995;8:429–31
- 143. Swanson LW, Newman E, Araque A, et al. Beautiful brain: The drawings of Santiago Ramon y Cajal. Illustrated. New York: Harry N. Abrams, 2017
- Uchihara T. Silver diagnosis in neuropathology: Principles, practice and revised interpretation. Acta Neuropathol 2007;113:483–99
- Coons AH, Creech HJ, Jones RN, et al. The demonstration of pneumococcal antigen in tissues by the use of fluorescent antibody. J Immunol 1942;45:159–70
- 146. Moloney CM, Lowe VJ, Murray ME. Visualization of neurofibrillary tangle maturity in Alzheimer's disease: A clinicopathologic perspective for biomarker research. Alzheimers Dement 2021;17:1554–74
- Augustinack JC, Schneider A, Mandelkow E-M, et al. Specific tau phosphorylation sites correlate with severity of neuronal cytopathology in Alzheimer's disease. Acta Neuropathol 2002;103:26–35
- Chen X, Zheng B, Liu H. Optical and digital microscopic imaging techniques and applications in pathology. Anal Cell Pathol (Amst) 2011;34: 5–18
- Shi Y, Zhang W, Yang Y, et al. Structure-based classification of tauopathies. Nature 2021;598:359–63
- Creekmore BC, Chang Y-W, Lee EB. The Cryo-EM effect: Structural biology of neurodegenerative disease proteostasis factors. J Neuropathol Exp Neurol 2021;80:494–513
- 151. Creekmore BC, Chang Y-W, Lee EB. The Cryo-EM effect: Structural biology of neurodegenerative disease aggregates. J Neuropathol Exp Neurol 2021;80:514–29

- Voie AH, Burns DH, Spelman FA. Orthogonal-plane fluorescence optical sectioning: Three-dimensional imaging of macroscopic biological specimens. J Microsc 1993;170:229–36
- Huisken J, Swoger J, Del Bene F, et al. Optical sectioning deep inside live embryos by selective plane illumination microscopy. Science 2004;305:1007–9
- 154. Higgins C. Applications and challenges of digital pathology and whole slide imaging. Biotech Histochem 2015;90:341–7
- 155. Foster K. Medical education in the digital age: Digital whole slide imaging as an e-learning tool. J Pathol Inform 2010;1:14
- Pantanowitz L, Valenstein PN, Evans AJ, et al. Review of the current state of whole slide imaging in pathology. J Pathol Inform 2011:2:36
- Daniel C, Rojo MG, Klossa J, et al. Standardizing the use of whole slide images in digital pathology. Comput Med Imaging Graph 2011;35: 496–505
- Yagi Y, Gilbertson JR. Digital imaging in pathology: The case for standardization. J Telemed Telecare 2005;11:109–16
- Weinstein RS, Graham AR, Richter LC, et al. Overview of telepathology, virtual microscopy, and whole slide imaging: Prospects for the future. Hum Pathol 2009;40:1057–69
- Neltner JH, Abner EL, Schmitt FA, et al. Digital pathology and image analysis for robust high-throughput quantitative assessment of Alzheimer disease neuropathologic changes. J Neuropathol Exp Neurol 2012;71:1075–85
- 161. Dugger BN, Tu M, Murray ME, et al. Disease specificity and pathologic progression of tau pathology in brainstem nuclei of Alzheimer's disease and progressive supranuclear palsy. Neurosci Lett 2011;491:122-6
- 162. McAleese KE, Walker L, Graham S, et al. Parietal white matter lesions in Alzheimer's disease are associated with cortical neurodegenerative pathology, but not with small vessel disease. Acta Neuropathol 2017; 134:459–73
- Leuzy A, Chiotis K, Lemoine L, et al. Tau PET imaging in neurodegenerative tauopathies-still a challenge. Mol Psychiatry 2019;24:1112–34
- 164. Rowe CC, Villemagne VL. Brain amyloid imaging. J Nucl Med Technol 2013;41:11–8
- 165. Beach TG, Schneider JA, Sue LI, et al. Theoretical impact of Florbetapir (18F) amyloid imaging on diagnosis of Alzheimer dementia and detection of preclinical cortical amyloid. J Neuropathol Exp Neurol 2014; 73:948–53
- Jack CR, Bennett DA, Blennow K, et al. A/T/N: An unbiased descriptive classification scheme for Alzheimer disease biomarkers. Neurology 2016;87:539–47
- Vizcarra JC, Gearing M, Keiser MJ, et al. Validation of machine learning models to detect amyloid pathologies across institutions. Acta Neuropathol Commun 2020;8:59
- 168. Prokop S, Miller KR, Labra SR, et al. Impact of TREM2 risk variants on brain region-specific immune activation and plaque microenvironment in Alzheimer's disease patient brain samples. Acta Neuropathol 2019;138:613–30
- 169. Merritt CR, Ong GT, Church SE, et al. Multiplex digital spatial profiling of proteins and RNA in fixed tissue. Nat Biotechnol 2020;38: 586-99
- Gupta S, Zugazagoitia J, Martinez-Morilla S, et al. Digital quantitative assessment of PD-L1 using digital spatial profiling. Lab Invest 2020; 100:1311–7
- 171. Deo RC. Machine learning in medicine. Circulation 2015;132: 1920–30
- 172. Esteva A, Kuprel B, Novoa RA, et al. Dermatologist-level classification of skin cancer with deep neural networks. Nature 2017;542: 115–8
- 173. Khosravi P, Kazemi E, Imielinski M, et al. Deep convolutional neural networks enable discrimination of heterogeneous digital pathology images. EBioMedicine 2018;27:317–28
- 174. Ehteshami Bejnordi B, Veta M, Johannes van Diest P, et al.; the CAM-ELYON16 Consortium. Diagnostic assessment of deep learning algorithms for detection of lymph node metastases in women with breast cancer. JAMA 2017;318:2199–210.

- 175. Rashidi HH, Tran NK, Betts EV, et al. Artificial intelligence and machine learning in pathology: The present landscape of supervised methods. Acad Pathol 2019;6:2374289519873088
- 176. Mirra SS, Gearing M, McKeel DW, et al. Interlaboratory comparison of neuropathology assessments in Alzheimer's disease: A study of the Consortium to Establish a Registry for Alzheimer's Disease (CERAD). J Neuropathol Exp Neurol 1994;53:303–15
- 177. Koga S, Zhou X, Dickson DW. Machine learning-based decision tree classifier for the diagnosis of progressive supranuclear palsy and corticobasal degeneration. Neuropathol Appl Neurobiol 2021 [Epub online ahead of print]; doi: 10.1111/nan.12710
- 178. Koga S, Ghayal NB, Dickson DW. Deep learning-based image classification in differentiating tufted astrocytes, astrocytic plaques, and neuritic plaques. J Neuropathol Exp Neurol 2021;80:306–12
- 179. Jo T, Nho K, Saykin AJ. Deep learning in alzheimer's disease: Diagnostic classification and prognostic prediction using neuroimaging data. Front Aging Neurosci 2019;11:220
- Schelb P, Kohl S, Radtke JP, et al. Classification of cancer at prostate MRI: Deep learning versus clinical PI-RADS assessment. Radiology 2019;293:607–17
- 181. Lai Z, Guo R, Xu W, et al. Automated segmentation of amyloid-  $\beta$  stained whole slide images of brain tissue. BioRxiv 2020 Feb 23; Available from: 10.1101/2020.11.13.381871
- Shelhamer E, Long J, Darrell T. Fully convolutional networks for semantic segmentation. IEEE Trans Pattern Anal Mach Intell 2017;39: 640–51
- Jansen I, Lucas M, Bosschieter J, et al. Automated detection and grading of non-muscle-invasive urothelial cell carcinoma of the bladder. Am J Pathol 2020;190:1483–90
- 184. Swiderska-Chadaj Z, Pinckaers H, van Rijthoven M, et al. Learning to detect lymphocytes in immunohistochemistry with deep learning. Med Image Anal 2019;58:101547
- 185. Wurts A, Oakley DH, Hyman BT, et al. Segmentation of tau stained Alzheimers brain tissue using convolutional neural networks. Annu Int Conf IEEE Eng Med Biol Soc 2020;2020:1420–3
- Pallua JD, Brunner A, Zelger B, et al. The future of pathology is digital. Pathol Res Pract 2020;216:153040
- 187. Hamsafar Y, Dugger BN; On behalf of the Alzheimer's Disease Research Center Digital Pathology Working Group. A Guide to Digital Slide Scanners and Associated Infrastructure, Frequently Asked Questions. 2020 [cited 2021 Oct 2]; Available from: https://www.alz.washington.edu/BIO/slide-scanner-faq.pdf
- Jones AD, Graff JP, Darrow M, et al. Impact of pre-analytical variables on deep learning accuracy in histopathology. Histopathology 2019;75: 39–53
- Benjamens S, Dhunnoo P, Meskó B. The state of artificial intelligencebased FDA-approved medical devices and algorithms: An online database. NPJ Digit Med 2020;3:118
- 190. FDA. Proposed Regulatory Framework for Modifications to Artificial Intelligence/Machine Learning-Based Software as a Medical Device. 2019 [cited 2021 Oct 2]. Available at: https://www.fda.gov/media/ 122535/download
- 191. Pantanowitz L, Quiroga-Garza GM, Bien L, et al. An artificial intelligence algorithm for prostate cancer diagnosis in whole slide images of core needle biopsies: A blinded clinical validation and deployment study. Lancet Digit Health 2020;2:e407–16
- 192. Gutman DA, Khalilia M, Lee S, et al. The digital slide archive: A soft-ware platform for management, integration, and analysis of histology for cancer research. Cancer Res 2017;77:e75–8
- Reitz C. Toward precision medicine in Alzheimer's disease. Ann Transl Med 2016;4:107
- Parekh VS, Jacobs MA. Deep learning and radiomics in precision medicine. Expert Rev Precis Med Drug Dev 2019;4:59–72
- Bera K, Schalper KA, Rimm DL, et al. Artificial intelligence in digital pathology—New tools for diagnosis and precision oncology. Nat Rev Clin Oncol 2019;16:703–15
- Hampel H, Vergallo A, Perry G, et al.; Alzheimer Precision Medicine Initiative (APMI). The alzheimer precision medicine initiative. J Alzheimers Dis 2019;68:1–24.