

Case Report

Open Access

Pneumothorax, pneumomediastinum, tracheo-esophageal fistula presenting with endotracheal intubation in post-cesarean period: A case report

Hafize Oksuz*¹, Nimet Senoglu¹, Beyazýt Zencirci¹, Meral Ezberci¹ and Mehmet Fatih Yuzbasioglu²

Address: ¹Kahramanmaraş Sutcu Imam University Medical Faculty, Department of Anesthesiology and Reanimation, Kahramanmaraş, Turkey and ²Kahramanmaraş Sutcu Imam University Medical Faculty, Department of General Surgery, Kahramanmaraş, Turkey

Email: Hafize Oksuz* - drhoksuz@hotmail.com; Nimet Senoglu - nimetsenoglu@hotmail.com; Beyazýt Zencirci - beya@hotmail.com; Meral Ezberci - eznb@hotmail.com; Mehmet Fatih Yuzbasioglu - f_yuzbasioglu@hotmail.com

* Corresponding author

Published: 29 August 2008

Received: 6 May 2008

Cases Journal 2008, 1:134 doi:10.1186/1757-1626-1-134

Accepted: 29 August 2008

This article is available from: <http://www.casesjournal.com/content/1/1/134>

© 2008 Oksuz et al; licensee BioMed Central Ltd.

This is an Open Access article distributed under the terms of the Creative Commons Attribution License (<http://creativecommons.org/licenses/by/2.0>), which permits unrestricted use, distribution, and reproduction in any medium, provided the original work is properly cited.

Abstract

Background: The non-malignant, acquired tracheoesophageal fistulas (TEF), resulting from tracheal intubation are usually iatrogenic lesions. Tracheal lesions resulting from intubation may occur and pneumomediastinum, pneumothorax or subcutaneous emphysema may develop due to the stream of air.

Case Presentation: We present a 39-year old, Caucasian patient, developing severe hypoxia following cesarean section under general anesthesia. The findings of the patient were diffuse subcutaneous emphysema; together with pneumothorax and pneumomediastinum TEF was diagnosed in the patient by bronchoscopy and esophagoscopy performed due to cough and difficulty in swallowing developing after extubation.

Conclusion: It is important to the clinicians to be aware of the TEF can be accompanied to the traumatic intubation and urgent endoscopy or water-soluble contrast radiography may be prudent.

Background

Pneumothorax is a pulmonary complication that occurs rarely during pregnancy and a few cases of pneumothorax, pneumomediastinum and extensive subcutaneous emphysema have been reported [1].

Tracheo-esophageal fistula (TEF) formation is a rare complication of endotracheal intubation. This complication is generally thought to be iatrogenic and occurs in less than 1% of patients. High-volume, low-pressure cuffs have made TEF an infrequent occurrence; however, it still poses as a potential life-threatening condition. Acquired TEF

may cause pneumomediastinum, pneumothorax or subcutaneous emphysema due to the leakage of air from trachea to the neighboring structures [2].

Here, we present a case of pneumomediastinum, pneumothorax and subcutaneous emphysema developing post-cesarean due to TEF which has been thought to be the result of traumatic intubation.

Case presentation

A 39-year old, Caucasian, multigravida female was admitted for induction of labour at 42 weeks' gestation at

obstetric unit of a peripheral hospital. In her past history, she gave birth to her five children by vaginal delivery without any complications. She was a non-smoker and had no chest disease. Artificial rupture of membranes demonstrated heavily meconium-stained liquor, and cardiotocography showed repetitive late decelerations with diminished beat-to-beat variability and emergency caesarean section was planned. Preoperatively she was oriented. She had pulse 115 beats/min, respiratory rate 12/min and blood pressure 160/90 mmHg. Airway assessment identified class 3 Mallampati. Examination of the chest revealed normal vesicular breathing without any added pathological sounds. As we learned from her obstetrician, following a rapid sequence induction, intubation was performed in the second attempt by using stylet with number eight low volume-high pressure endotracheal tube by a very junior medical officer and was considered difficult. General anesthesia was maintained by isoflurane end-tidal concentration 0.8–1% in oxygen and N₂O. Although no complication was observed during the operation, she suddenly developed respiratory distress and persistent hypoxia soon after extubation. Within the next 3 min, the patient's saturation declined to 65% in spite of 100% O₂ support, and her blood pressure dropped to 65/40 mmHg with a pulse of 158 beats/min. She was reintubated and was referred to our hospital as intubated and ventilated with transport ventilation for further investigation and management.

On the first examination, she had Glasgow Coma Scale of E₂M₃V₃. Her blood pressure was 70/40 mmHg with a pulse of 145 beats/min, and her O₂ saturation was 65% with pulse oximeter. Breath sounds were not heard on auscultation on the left hemithorax while cardiovascular examination was normal except for tachycardia. Extensive subcutaneous emphysema was noted by palpation mainly on the left side of the thorax and neck. Immediately diagnostic pleural puncture was performed and air was aspirated from the left apical region of pleura.

The tube-thoracostomy was performed and 28 French size chest tube with an under water seal drain was inserted into the chest wall at the 5th intercostal space in the left mid axillary line. A portable chest X-ray revealed the left pneumothorax together with minimal right pneumothorax, pneumomediastinum and subcutaneous emphysema. The mediastinum was enlarged and thoracostomy tube was observed to reach the left hilar region (Figure 1). Computerized tomography (CT) of the thorax revealed the presence of excessive air around cervical soft tissue, in the thorax and mediastinum (Figure 2). In the second day, her oxygenation deteriorated suddenly and it was seen on chest radiography that pneumothorax involved the right hemithorax completely. A second chest-tube was also inserted into the right chest wall. The

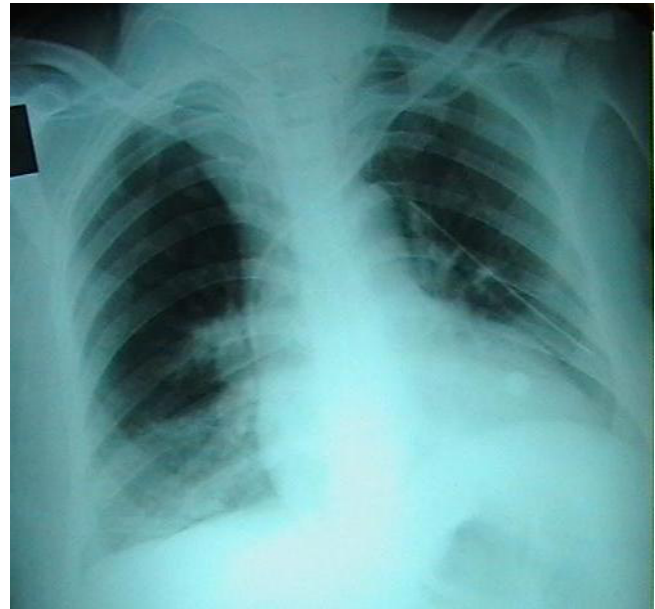

Figure 1
The first X-ray graphy in the emergency service after left tube thoracostomy. Mediastinum was enlarged in chest roentgenograms.

fiberoptic bronchoscopy was performed due to extensive atelectasia seen on chest X-ray. Bronchoscopic examination revealed diffuse hemorrhage in trachea and thrombotic plug obstructing the left bronchus almost completely. The plug was removed from the left main bronchus. Since clinical and radiological findings of pneumothorax improved, the right and left intercostals drains were removed on the fifth day. The patient was also

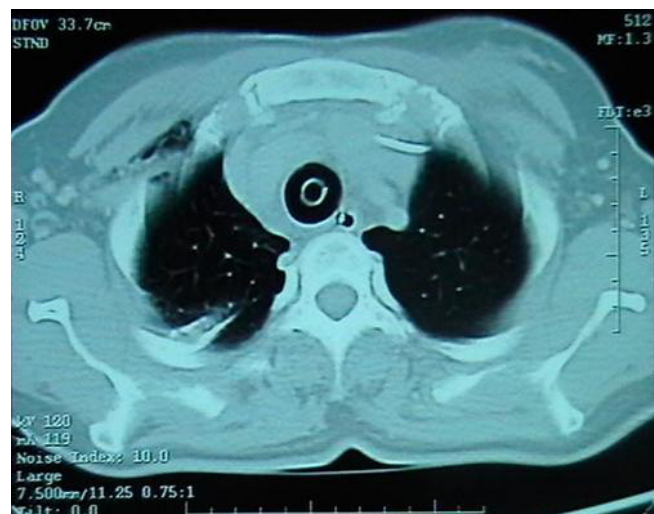

Figure 2
Pneumothorax regressed after tube thoracostomy.

extubated on the same day, as the oxygen saturation was persistently greater than 97% on room air. The nutrition was provided enterally with nasogastric tube until the 5th day, and then she was orally fed with water and clear liquids on the first extubation day. She complained of serious throat ache and coughing during intake of food, however throat and indirect larynx examination revealed no problem explaining this condition. So, bronchoscopy and endoscopy was repeated, and TEF was diagnosed. The fistulous tract was located approximately 3 cm inferior to vocal cords, 25 cm distant from the teeth and 5–6-cm over the carina level. Following the diagnosis of TEF, percutaneous endoscopic jejunostomy was performed. Two weeks later, TEF was repaired by cervical approach. Post-operatively, the patient received parenteral nutrition for 7 days and on postoperative 9th day, she had a gastrografin swallow study, which showed no evidence of TEF. The patient was discharged from the hospital on postoperative 14th day.

Discussion

The differential diagnosis of acute dyspnea in postpartum period should include pulmonary embolism caused by venous thrombosis, amniotic fluid or air embolism as well as pneumothorax and tension pneumothorax, though occurring less frequently [3]. Cases of spontaneous pneumothorax in pregnancy were rarely reported in the literature. Miguil and colleagues reported a case of spontaneous pneumothorax, pneumomediastinum and emphysema in a 19 year old primiparous patient during labour [1].

Tension pneumothorax is a life-threatening condition with severe cardiorespiratory compromise. It occurs when air enters the pleural cavity on inspiration but, because of a ball valve mechanism, does not exit on expiration. This progressively enlarges the pleural space and thereby increases intrathoracic pressure. Venous return to the heart is decreased leading to reduced cardiac output and subsequently decreased blood pressure. Hypoxia results from increased shunt caused by continued perfusion of unventilated lung areas. Chest radiography should be performed if the diagnosis is unclear [3].

Risk factors for pneumothorax are respiratory infection, asthma, previous pneumothorax history, the intake of cocaine and ecstasy, insertion of central venous catheter and performing endotracheal anaesthesia with intermittent positive-pressure ventilation (IPPV). General anaesthesia with IPPV for caesarean section may cause barotrauma, particularly during operation, since coughing is common when the patient is extubated fully awake [3]. Evron and colleagues [4] reported a case of bilateral pneumothorax, subcutaneous emphysema, pneumomediastinum, pneumoretroperitoneum and pneumoperitoneum detected in

a 28-year-old healthy pregnant after intubation. They pointed out that this rare complication was the result of positive-pressure ventilation performed under general anaesthesia [4]. Harris presented a case with tension pneumothorax after cesarean section [5]. Acquired TEF is a rare complication of tracheal intubation, and usually results from cuff-related tracheal injury. It is known that high cuff pressure has a detrimental affect. Normal capillary perfusion pressure for tracheal mucous tissue is 20–30 cmH₂O. If the cuff pressure is over 39 cmH₂O, capillary perfusion in mucous tissue may cease [6].

Problems during endotracheal intubation may cause iatrogenic trauma of the upper airways [5]. The direct causes of the rupture are difficult tracheal intubation, particularly with a stylet inside the tube and overdistension of the cuff of the tracheal tube [7].

In the presented case, the difficulty of intubation, use of inappropriate stylet, use of high pressure-low volume endotracheal tube, and being a pregnant woman were the risk factors for development of TEF.

In study of Kalaud and colleagues, use of stylet in intubation in 4 of the 12 cases have been mentioned. The size of endotracheal tube and swelling of cuff may contribute to trauma. Many researchers assert that prevalence of iatrogenic tracheal rupture is higher in females and this assertion leads to conclusion that the membranous trachea is less firm in women and children as compared with men [8].

The most common physical finding of TEF is subcutaneous emphysema in the neck or upper chest, especially during positive pressure mask ventilation, which can force gas between fascial planes into the mediastinum and subcutaneous tissue. Diagnostic methods include plain chest radiograph, which often shows subcutaneous emphysema, pneumothorax, pleural effusion, and pneumomediastinum [9]. In our patient, we detected extensive subcutaneous emphysema in the neck and left upper chest on admission. Subsequent chest X-ray revealed subcutaneous emphysema, left pneumothorax, and pneumomediastinum.

When diagnosed after extubation, the most frequent sign of TEF is coughing after swallowing. A high index of suspicion is required in patients at risk for developing a TEF. The diagnostic evaluation is by bronchoscopy and esophagoscopy [10]. Similarly, TEF was diagnosed by bronchoscopy and esophagoscopy performed due to coughing with swallowing which developed after extubation in our patient.

When the diagnosis has been made, the immediate goal should be to minimize tracheobronchial soilage by placing the cuff of a tracheostomy tube distal to the fistula. The basic aim of the treatment is to improve airway contamination and insufficient nutrition. Reflux of gastric contents is diminished by placement of a gastrostomy tube, and adequate nutrition is facilitated by inserting a jejunostomy tube. Surgical correction is required because spontaneous closure is rare, but surgery should be postponed until the patient is weaned from mechanical ventilation [10].

Conclusion

The presence of traumatic intubation attempts is known to constitute a risk to TEF or iatrogenic injuries to trachea. We believe that, TEF observed in our case is secondary to difficult and traumatic intubation which is known as one of the risk factors for TEF. During traumatic intubation, when the possibility of esophageal injury cannot be excluded, urgent endoscopy or water-soluble contrast radiography may be prudent. Our experience confirms that early diagnosis and management is associated with a more favorable outcome.

Abbreviations

Tracheo-esophageal fistula: TEF, Computerized tomography: CT, intermittent positive-pressure ventilation: IPPV

Authors' contributions

HO carried out the patient's diagnosis, drafted the manuscript. NS performed the case management, drafted the manuscript. BZ and ME participated in the patient's management. MFY participated in the writing of the case report. All authors read and approved the final manuscript.

Consent

Written informed consent was obtained from the patient for publication of this case report and accompanying images. A copy of the written consent is available for review by the Editor-in-Chief of this journal"

Acknowledgements

Thanks to Gulizar Sokmen, MD for English editing.

References

- Miguil M, Chekairi A: **Pneumomediastinum and pneumothorax associated with labour.** *Int J Obstet Anesth* 1984, **13**:117-9.
- Mooty RC, Rath P, self M, Dunn E, Mangram A: **Review of Tracheo-esophageal fistula associated with endotracheal intubation.** *J Surg Educ* 2007, **64**(4):237-40.
- Harten JM, Brown AG, Davidson IT: **Post partum pneumothorax: two case reports and discussion.** *Inter J of Obst Anesth* 2000, **9**:286-9.
- Evron S, Beyth Y, Samueloff A, Eimerl D, Schenker JG: **Pulmonary complications following endotracheal intubation for anesthesia in breech extraction.** *Intensive Care Med* 1985, **11**:223-5.
- Harris EA: **Tension pneumothorax in a parturient undergoing cesarean delivery.** *Anesth Analg* 2000, **90**:1173-4.
- Messahel BF: **Total tracheal obliteration with a low-pressure cuffed tracheal tube.** *Br J Anaesth* 1994, **73**:697-9.
- Moschini V, Losappio S, Dabrowska D, Iorno V: **Tracheal rupture after tracheal intubation: effectiveness of conservative treatment.** *Minerva Anestesiologica* 2006, **72**(12):1007-12.
- Kaloud H, Smolle-Juettner FM, Prause G, List WF: **Iatrogenic Ruptures of the Tracheobronchial Tree.** *Chest* 1997, **112**:774-8.
- Hilmi IA, Sulvian E, Quinlan J, Shekar S: **Esophageal tear: An unusual complication after difficult endotracheal intubation.** *Anesth Analg* 2003, **97**:911-4.
- Reed MF, Mathisen DJ: **Tracheoesophageal fistula.** *Chest Surg Clin N Am* 2003, **13**:271-89.

Publish with **BioMed Central** and every scientist can read your work free of charge

"BioMed Central will be the most significant development for disseminating the results of biomedical research in our lifetime."

Sir Paul Nurse, Cancer Research UK

Your research papers will be:

- available free of charge to the entire biomedical community
- peer reviewed and published immediately upon acceptance
- cited in PubMed and archived on PubMed Central
- yours — you keep the copyright

Submit your manuscript here:
http://www.biomedcentral.com/info/publishing_adv.asp

