

Since January 2020 Elsevier has created a COVID-19 resource centre with free information in English and Mandarin on the novel coronavirus COVID-19. The COVID-19 resource centre is hosted on Elsevier Connect, the company's public news and information website.

Elsevier hereby grants permission to make all its COVID-19-related research that is available on the COVID-19 resource centre - including this research content - immediately available in PubMed Central and other publicly funded repositories, such as the WHO COVID database with rights for unrestricted research re-use and analyses in any form or by any means with acknowledgement of the original source. These permissions are granted for free by Elsevier for as long as the COVID-19 resource centre remains active.

Cutaneous findings in hospitalized and critically ill patients with COVID-19: A case series of 15 patients



To the Editor: Worldwide reports describe cutaneous findings, including maculopapules, chilblain, vesicles, urticaria, livedo, and multisystem inflammatory syndrome, as manifestations of coronavirus disease 2019 (COVID-19). 1-5 Here, we report on the cutaneous findings observed in hospitalized COVID-19-positive patients at Columbia University Irving Medical Center by the adult dermatology consultation service between March 25, 2020, and May 1, 2020. Cases were included if COVID-19 was most likely associated with or contributed to skin findings observed after other potential causes were excluded. Although previous studies on the cutaneous manifestations of COVID-19 have focused primarily on outpatients and those with mild disease, 2,3 this study provides insights into the cutaneous manifestations of severe disease. This study was approved by the institutional review board at Columbia University Irving Medical Center.

Nine patients developed signs of acral ischemia, including duskiness, necrosis, and bulla (Fig 1, A). Eight of these patients with acral ischemia required

admission to the intensive care unit, and the location of ischemia included fingers, toes, ears, and genital skin (Supplemental Table I available via Mendeley at https://data.mendeley.com/datasets/nywrhw3d8y/1). Two patients with severe lesions had a confirmed deep vein thrombosis, highlighting the potential for thrombotic events (cases 7 and 9).

Three patients developed livedo racemosa, 1 of whom had livedo as a presenting sign of COVID-19 and 2 of whom developed livedo during their hospitalization. One patient developed vesicles in association with his livedoid eruption (case 10). All 3 patients required intensive care unit admission and had evidence of coagulopathy (cases 10 to 12) (Fig 1, *B*).

Two patients developed evidence of bleeding diatheses. One, a critically ill man in his 60s (case 14), developed petechiae, with perivascular lymphocytic infiltrate with prominent red blood cell extravasation on biopsy. He was mildly thrombocytopenic (114,000 per μ L) and had mild coagulopathy (prothrombin time/international normalized ratio 14.7 seconds/1.2, activated partial thromboplastin time 36.2 seconds, and D-dimer 3.95 μ g/mL). The other patient, a man in his 70s,

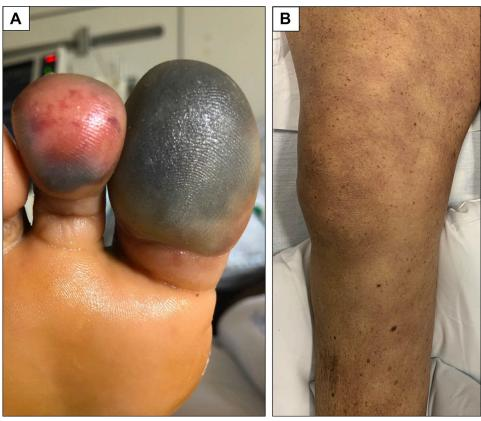

Fig 1. Acral ischemia in case 1 (A) and livedo reticularis in case 12 (B).

developed purpura fulminans with areas of necrosis and superficial desquamation on the chest and axilla (case 13). Laboratory data were consistent with disseminated intravascular coagulation, and ultimately, the patient died.

Erythema multiforme-like lesions were observed in a woman in her 80s 1 week following discharge treatment for COVID-19—associated pneumonia (case 15). She had no other risk factors for development of erythema multiforme-like lesions, including active herpes simplex virus infection, and received no new medications in the last 3 days of her hospitalization or on discharge.

No pseudo-chilblain (COVID toes) was observed in the hospitalized patients evaluated. Pseudochilblain may be more strongly associated with mild disease or present after acute illness has resolved.

In summary, cutaneous manifestations in hospitalized COVID-19 patients are varied and are an important part of this potentially life-threatening illness. Findings in critically ill patients may differ from those in outpatients with mild disease. Limitations of our study include that cases were limited to a single institution, there was a lack of histology on the majority of cases, and there was inability to establish the pathophysiologic role of severe acute respiratory syndrome coronavirus 2 in the reported skin diseases. Additionally, less severe skin findings may not have required dermatology consultation. Further large-scale cohort studies with classification of histology are necessary to better describe both the frequency and etiology of these findings.

Mark A. Strom, MD, Megan H. Trager, BA, Dmitriy Timerman, MD, Alexandra J. Coromilas, MD, Katy Burris, MD, Donald V. Belsito, MD, Ariel Eber, MD, Sophie Greenberg, MD, Sameera Husain, MD, Jesse M. Lewin, MD, Fludiona Naka, MD, Christina C. Patrone, MD, Aaron Coulon, MD, Chelsea Cooper, MD, Frederick B. Bartholomew, MD, Melissa Beck, MD, Margaret L. Dowd, MD, Courtney Ensslin, MD, Stephanie M. Gallitano, MD, Eric Loesch, MD, Dana M. Malajian, MD, Laura Melnick, MD, George W. Niedt, MD, Laura N. Uwakwe, MD, Ha Linh Vu, MD, Robert R. Walther, MD, Faramarz H. Samie, MD, PhD, and Larisa J. Geskin, MD

From the Department of Dermatology, Columbia University Irving Medical Center, New York, New

Dr Strom and Author Trager contributed equally to this article.

Drs Samie and Geskin are co-senior authors.

Funding sources: None.

Conflicts of interest: None disclosed.

IRB approval status: Approved by Columbia University Irving Medical Center IRB AAAT2471.

Reprints not available from the authors.

Correspondence to: Larisa J. Geskin, MD, 161 Fort Washington Ave, New York, NY 10032

E-mail: ljg2145@cumc.columbia.edu

REFERENCES

- 1. Recalcati S. Cutaneous manifestations in COVID-19: a first perspective. J Eur Acad Dermatol Venereol. 2020;34(5):
- 2. Galván Casas C, Català A, Carretero Hernández G, et al. Classification of the cutaneous manifestations of COVID-19: a rapid prospective nationwide consensus study in Spain with 375 cases. Br J Dermatol. 2020;183(1):71-77.
- 3. de Masson A, Bouaziz JD, Sulimovic L, et al. Chilblains are a common cutaneous finding during the COVID-19 pandemic: a retrospective nationwide study from France. J Am Acad Dermatol. 2020;83(2):667-670.
- 4. Jia JL, Kamceva M, Rao SA, et al. Cutaneous manifestations of COVID-19: a preliminary review. J Am Acad Dermatol. 2020; 83(2):687-690.
- 5. Shulman ST. Pediatric coronavirus disease-2019—associated multisystem inflammatory syndrome. J Pediatr Infect Dis Soc. 2020;9(3):285-286.

https://doi.org/10.1016/j.jaad.2020.10.014

COVID-19 and health care disparities: Innovative ways to meet the dermatologic needs of patients experiencing homelessness



To the Editor: The coronavirus disease 2019 (COVID-19) pandemic has affected every aspect of global society. The homeless population in the United States, which included 568,000 Americans on any given day in 2019, is disproportionately affected by this crisis and faces unique obstacles to combating the spread of disease.² People experiencing homelessness have limited access to resources necessary to prevent severe acute respiratory syndrome coronavirus 2. Guidelines to slow transmission, including social distancing and frequent handwashing, inherently present barriers to individuals who shelter in congregate settings and are often unable to procure face masks, soap, or hand sanitizer. Many people experiencing homelessness are also older adults from socially disadvantaged minority populations, who data suggest are at increased risk of COVID-19 mortality. 1,3

The medical community has taken multiple steps to increase access to care for this vulnerable