



## ORIGINAL ARTICLE

# Pituitary gland volumes in patients with obsessive-compulsive disorder before and after cognitive-behavioral therapy

Murad Atmaca,<sup>1</sup> Hanefi Yildirim,<sup>2</sup> Seda Yilmaz,<sup>1</sup> Neslihan Caglar,<sup>1</sup> Sema Baykara,<sup>3</sup> Yasemin Kekilli,<sup>4</sup> Filiz Koseoglu,<sup>5</sup> Hakan Turkcapar<sup>6</sup>

<sup>1</sup>Department of Psychiatry, Firat University, Faculty of Medicine, Elazig, Turkey. <sup>2</sup>Department of Radiology, Firat University, Faculty of Medicine, Elazig, Turkey. <sup>3</sup>Elazig Mental Health Hospital, Elazig, Turkey. <sup>4</sup>Yildirim Beyazit Dışkapı Training and Research Hospital, Ankara, Turkey. <sup>5</sup>Tokat State Hospital, Tokat, Turkey. <sup>6</sup>Department of Psychology, Hasan Kalyoncu University, Istanbul, Turkey.

**Objective:** The beneficial effects of psychopharmacological and cognitive behavioral therapy (CBT) on the brain are not well understood. In a previous study, we found smaller pituitary volumes in patients with obsessive-compulsive disorder (OCD). The purpose of this study was to examine the effect of CBT on pituitary gland volume.

**Methods:** A total of 81 patients with various anxiety disorders and the same number of healthy controls underwent magnetic resonance imaging, and their pituitary gland volumes were compared at baseline. Pituitary gland volumes were also measured before and after CBT in the patient group.

**Results:** OCD patients had smaller pituitary gland volumes at baseline than healthy controls ( $0.54 \pm 0.29 \text{ cm}^3$  for OCD patients vs.  $0.82 \pm 0.30 \text{ cm}^3$  for healthy controls;  $p < 0.001$ ). We found no significant changes in OCD patient pituitary gland volume after the 16-week treatment period, with mean pre- and post-treatment values of  $0.54 \pm 0.29 \text{ cm}^3$  and  $0.56 \pm 0.32 \text{ cm}^3$ , respectively ( $p > 0.05$ ).

**Conclusion:** Our results indicate an absence of post-CBT volumetric changes in the pituitary gland of OCD patients.

**Keywords:** Obsessive-compulsive disorder; cognitive behavioral therapy; pituitary gland; psychotherapy; neuroimaging

## Introduction

Although obsessive-compulsive disorder (OCD) was classified as an anxiety disorder in the DSM-IV-TR,<sup>1</sup> it has been changed to another category in the DSM-5, namely, that of obsessive-compulsive and related disorders. OCD, which has a worldwide lifetime prevalence of 2-3%, is characterized by intrusive unwanted thoughts, ideas, or images that are distressing and urge the sufferer to perform ritualistic behaviors or mental acts to reduce this distress.

OCD structural neuroimaging studies have reported changes in frontal region and basal ganglia, from increases to decreases to no difference.<sup>2-4</sup> In these studies, some areas have been described as key brain regions, including the orbitofrontal cortex (OFC), thalamus, anterior cingulate cortex and caudate nucleus.<sup>2-4</sup>

Limited research has been carried out on the effects of pharmacological agents and psychotherapeutic interventions on the brain's neurochemistry and structure. Similarly, the effect of cognitive behavioral therapy (CBT) on psychiatric disorders has been inadequately evaluated.

Premkumar et al. aimed to determine whether CBT would affect pituitary volume in schizophrenia, reporting that CBT might reduce pituitary volume in schizophrenia by reducing distress from psychotic symptoms.<sup>5</sup> The same

conditions may be valid in OCD. A limited number of studies have examined the effects of selective serotonin reuptake inhibitors and other therapeutic approaches on brain volume and functionality in OCD patients.<sup>6-9</sup> Other studies have reported that anti-obsessional drug treatment and CBT had an effect on key brain regions and the pituitary gland of OCD patients.<sup>10-12</sup> In our previous study, while pituitary gland volumes were significantly smaller in OCD patients than healthy controls at baseline, we found that pituitary volumes significantly increased after 12 weeks of treatment.<sup>11</sup> However, it is not well understood whether pharmacological and psychotherapeutic interventions affect the brain in different ways. For this reason, in the present study we planned to further investigate the effect of CBT on pituitary gland volume, which was found to be abnormal in OCD patients,<sup>11</sup> and hypothesized that it would change after CBT as it does with psychopharmacological treatment.

## Methods

### Subjects and clinical evaluation

Patients suffering from OCD according to the DSM-IV-TR,<sup>1</sup> within the age interval of 18 to 65 years, who were being treated at inpatient or outpatient clinics of the Department of Psychiatry of the Firat University School of Medicine or the Yildirim Bayazit Diskapi Training and Research Hospital were recruited for this investigation. All of them were in good physical health, determined by physical

examination and routine laboratory tests. The subjects of the present study participated in our previous studies on the OFC and thalamus<sup>10</sup> and on hippocampus magnetic resonance spectroscopy<sup>12</sup> in OCD patients. Twelve OCD patients who met the study's inclusion criteria were selected. As in our previous studies, OCD was diagnosed according to DSM-IV criteria<sup>13</sup> using the Turkish version of Structured Clinical Interview for DSM-IV (SCID).<sup>14</sup> All included patients were right-handed. Twelve healthy controls were selected by the hospital staff and invited to do magnetic resonance imaging (MRI) scans. All subjects gave written informed consent before enrolling in the study. All procedures were performed in accordance with Helsinki Declaration guidelines. Before initiating the study, approval was granted by the Firat University School of Medicine ethics committee. Exclusion criteria included the existence of any comorbid psychiatric disorder apart from depression, the presence of any other comorbidities or any contraindications for MRI (e.g., a cardiac stent), alcohol and/or substance abuse in the 6 months prior to the study, and the intake of any psychoactive medication in the four weeks prior to the study. Exclusion criteria for healthy controls were the same as those of our previous studies on the OFC and thalamus<sup>11</sup> and on hippocampus magnetic resonance spectroscopy<sup>12</sup>: alcohol and/or substance abuse in the 6 months prior to the study, any current psychiatric disorders or history of psychiatric disorders in either the candidate or among the candidate's first-degree relatives, the presence of severe current medical problems, and any contraindications for MRI.

#### Procedure

All OCD patients were informed about the study procedures at baseline. The CBT sessions were scheduled as sixteen weekly interviews. Short delays in attending therapy sessions were accepted, provided they were not longer than one week. Therapy sessions were performed individually. All sessions were performed by the first author (M.A.) at the Department of Psychiatry of the Firat University School of Medicine and by H.T. at the Department of Psychiatry of the Yildirim Bayezit Diskapi Training and Research Hospital. Both therapists are Academy of Cognitive Therapy-certified with several years' experience in cognitive and behavior therapy. As described in our previous studies on the OFC and thalamus<sup>11</sup> and on hippocampus magnetic resonance spectroscopy,<sup>12</sup> which involved the same patient group, the interview schedules were designed as follows: sessions 1-3 – psychoeducation on OCD; sessions 4-6 – arranging symptom hierarchies and preparing for exposure and response prevention; session 7-12 – studies on exposure and response prevention; sessions 12-16 – maintaining exposure and response prevention, talking about the recurrence of OCD symptoms. Patients who missed three sessions were considered to have dropped out. OCD severity was screened with the Yale-Brown Obsession Compulsion Scale (Y-BOCS) at baseline and end of the study period.<sup>15</sup>

#### MRI procedure

All subjects were informed about the MRI procedure prior to the study to reduce anxiety, and an anti-anxiety drug

was offered at the time of the procedure, although none accepted it. Scanning was performed with a 1.5 Tesla General Electric Signa Excite high-speed scanner (Milwaukee, USA). High-resolution imaging of the whole brain was performed with a sagittally acquired 3D spiral fast spin. The following parameters were used: repetition time (TR) = 2,000 ms, flip angle = 20°, field of view (FOV) = 240 mm, echo time (TE) = 15.6 ms, bandwidth = 20.8, slice thickness = 2.4 mm, echo spacing = 15.6 ms, 8 echoes, resolution = 0.9375 × 0.9375 × 1.328 mm). The landmarks of the pituitary gland were determined with standard brain anatomy atlases<sup>16-18</sup> and were adapted from Portas et al.<sup>19</sup> and Riffkin et al.<sup>20</sup> A manual tracing method was used that involved the landmarks from our previous studies.<sup>10,21-24</sup> The upper boundaries of the pituitary gland were defined as the optic chiasm and infundibular recess of the third ventricle, while the sphenoid sinus was considered the lower boundary. The data were stored on optical discs and loaded onto a computer. The measurements were performed on an advanced computer workstation with the GE Volume Viewer (Voxtool 4.2) program. A sample scan of the pituitary gland is presented in Figure 1. Table 1 presents the pituitary gland volumes of OCD patients and healthy controls in cubic millimeters. All measurements were performed by a neuroradiologist experienced with the pituitary gland (HY) who was blinded to the subjects. The intraclass correlation coefficient value was 0.90 ( $r = 0.90$ ).

#### Statistical analysis

All statistical analyses for volumetric and clinical measures were performed using SPSS version 16.0. For group comparisons, continuous data were computed using independent samples *t*-tests, while categorical data were compared with the chi-square test. The General Linear Model in SPSS was used for volumetric comparisons. Age and total brain volume were used as covariates in the General Linear Model when comparing the baseline pituitary gland volumes of OCD patients with those of



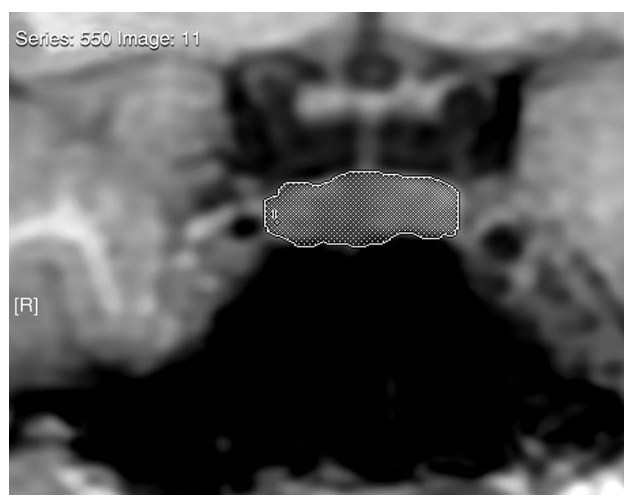

**Figure 1** Anatomical landmarks for tracing the pituitary gland.

**Table 1** OCD and control group characteristics, with volumetric changes in OCD patients

	OCD patients (n=12)	Controls (n=12)
Age	30.12±4.91	29.46±4.73
Gender (F/M)	7/5	6/6
Right-handedness	12	12
Y-BOCS score		
Baseline	22.7±4.3	6.4±3.2*
Post-treatment	14.4±5.3*	-
Pituitary volume (cm <sup>3</sup> )		
Baseline	0.54±0.29	0.82±0.30*
Post-treatment	0.56±0.32	-

F = female; M = male; OCD = obsessive-compulsive disorder; Y-BOCS = Yale-Brown Obsession Compulsion Scale.

No significant differences were found between groups for age, right-handedness, or gender.

\* $p < 0.001$ .

healthy controls. A paired *t*-test was also performed to compare the pituitary gland volumes of OCD patients before and after CBT. In addition, Spearman's correlation test was used to detect correlations between pituitary gland volumes and age and gender distribution, as well as Y-BOCS scores at baseline and the end of the study.

## Results

The sample's demographic and clinical variables are presented in Table 1.

As mentioned in our previous studies with identical sampling, OCD patients showed a significant decrease in obsession and compulsion severity scores on the Y-BOCS. The mean pre- and post-treatment values  $\pm$  SD were 22.7±4.3 vs. 14.4±5.3, a decrease of 36.6% according to a paired *t*-test ( $p < 0.001$ ).

Baseline pituitary gland volumes were compared using the General Linear Model, controlling for age and total brain volume. The volumes were found to be significantly smaller in OCD patients than healthy controls (0.54±0.29 cm<sup>3</sup> for OCD patients vs. 0.82±0.30 cm<sup>3</sup> for healthy controls;  $p < 0.001$ ).

A paired *t*-test was used to compare the baseline and post-CBT volumes of OCD patients. We observed that pituitary gland volumes did not change significantly after sixteen weeks of treatment ( $p > 0.05$ ), with mean values of 0.54±0.29 cm<sup>3</sup> vs. 0.56±0.32 cm<sup>3</sup> ( $p > 0.05$ ). Neither did we find any correlations between pituitary gland volume change and the other parameters ( $p > 0.05$ ).

## Discussion

This is the first study to have measured structural alterations in the pituitary gland of OCD patients who underwent CBT. In fact, to date, very few studies have been conducted about the effects of treatment modalities on structural alterations in OCD patient pituitary glands. Previously, we examined morphometric changes in the thalamus and OFC of OCD patients who underwent a CBT program.<sup>11</sup> In that study, we found that OCD patients had greater left and right thalamus volumes and smaller

left and right OFC volumes compared to those of healthy controls at baseline. When comparing patient baseline volumes with post-treatment volumes, we observed that the thalamus volumes significantly decreased on both sides by the end of the study period and that left side OFC volumes significantly increased, suggesting that CBT might volumetrically affect key brain regions involved in the neuroanatomy of OCD. However, in the present study, we found no morphometric changes in the pituitary gland after a structured CBT program. CBT seems to be an effective way to reduce stress and enhance quality of life, because it helps patients regulate stress.<sup>25</sup> This stress reduction could have affected pituitary volumes. The fact that after CBT, OCD patients experienced a volumetric change in the OFC and thalamus but not in the pituitary gland leads us to consider that the neuroplasticity achieved through psychotherapy does not work similarly for each part of the brain. Thus, we also performed a study to examine the effects of anti-obsessional drugs on pituitary gland volumes in OCD patients,<sup>10</sup> in which we found the pituitary volumes were significantly smaller in OCD patients than healthy controls at baseline and that the pituitary volume significantly increased after twelve weeks of treatment. However, we cannot attribute the pituitary volume change to the improving effects of the treatment modalities because similar improving effects of anti-obsessional treatment and CBT might result in different outcomes, as supported by the results of Hoexter et al.<sup>6</sup> who showed that the mean gray matter volume was significantly greater in a fluoxetine-treated group than a CBT-treated group. Based on this, we can speculate that psychopharmacological treatment may directly affect pituitary volumes. Likewise, our previous study<sup>11</sup> revealed that thalamus volumes reduced significantly over the treatment period with no change in OFC volumes. However, it has been proposed that CBT-related stress reduction lowered cortisol values, and lower levels of cortisol might be associated with smaller pituitary gland volumes.<sup>26,27</sup> Thus, we might expect to find no pituitary gland volume increase outside of drug treatment. Consequently, it seems that different treatment modalities affect the brain in different ways.

Our study has some limitations. First, morphometric analyses were performed with a manual edge-tracing method, for which we used a semi-automated program. This method can be biased, and can be accepted as a limitation. Second, the sample size could be considered another study limitation, although it should be taken into account that it is very difficult to maintain a regular CBT program for such a group of patients. Third, as mentioned in our previous studies on the same group of patients, we had no CBT control group to compare with the treatment group results. Fourth, we performed two scans for OCD patients, while healthy controls only underwent one scan at baseline. Finally, there were session compliance problems with certain patients. This might have affected the results, although with minimal effect.

Taken together, these results reveal initial evidence about the lack of pituitary gland volumetric change in OCD patients after a course of CBT. However, it is clear that future studies with a larger sample size are required.

## Acknowledgements

This study was supported by Firat Üniversitesi Bilimsel Araştırma Projeleri (FUBAP) and the Yildirim Beyazıt Dışkapı Training Hospital Research Unit.

## Disclosure

The authors report no conflicts of interest.

## References

- American Psychiatric Association. Diagnostic criteria from DSM-IV. Washington: American Psychiatric Publishing; 1994.
- Insel TR. Toward a neuroanatomy of obsessive-compulsive disorder. *Arch Gen Psychiatry*. 1992;49:739-44.
- Atmaca M, Yildirim H, Ozdemir H, Tezcan E, Poyraz AK. Volumetric MRI study of key brain regions implicated in obsessive-compulsive disorder. *Prog Neuropsychopharmacol Biol Psychiatry*. 2007;31:46-52.
- Saxena S, Bota RG, Brody AL. Brain-behavior relationships in obsessive-compulsive disorder. *Semin Clin Neuropsychiatry*. 2001;6:82-101.
- Premkumar P, Bream D, Sapara A, Fannon D, Anilkumar AP, Kuipers E, et al. Pituitary volume reduction in schizophrenia following cognitive behavioural therapy. *Schizophr Res*. 2018;192:416-22.
- Gilbert AR, Moore GJ, Keshavan MS, Paulson LA, Narula V, Mac Master FP, et al. Decrease in thalamic volumes of pediatric patients with obsessive-compulsive disorder who are taking paroxetine. *Arch Gen Psychiatry*. 2000;57:449-56.
- Hoexter MQ, de Souza Duran FL, D'Alcanta CC, Dougherty DD, Shavitt RG, Lopes AC, et al. Gray matter volumes in obsessive-compulsive disorder before and after fluoxetine or cognitive-behavior therapy: a randomized clinical trial. *Neuropsychopharmacology*. 2012;37:734-45.
- Huysen C, van den Heuvel OA, Wolters LH, de Haan E, Boer F, Veltman DJ. Increased orbital frontal gray matter volume after cognitive behavioural therapy in paediatric obsessive compulsive disorder. *World J Biol Psychiatry*. 2013;14:319-31.
- Ho Pian KL, van Megen HJ, Ramsey NF, Mandl R, van Rijk PP, Wynne HJ, et al. Decreased thalamic blood flow in obsessive-compulsive disorder patients responding to fluvoxamine. *Psychiatry Res*. 2005;138:89-97.
- Atmaca M, Mermi O, Yildirim H, Gurok MG. Orbito-frontal cortex and thalamus volumes in obsessive-compulsive disorder before and after pharmacotherapy. *Brain Imaging Behav*. 2016;10:669-74.
- Atmaca M, Yildirim H, Mermi O, Gurok MG. Effects of anti-obsessional treatment on pituitary volumes in obsessive-compulsive disorder. *Psychiatr Danub*. 2016;28:58-62.
- Atmaca M, Yildirim H, Yilmaz S, Caglar N, Mermi O, Korkmaz S, et al. Orbito-frontal cortex and thalamus volumes in the patients with obsessive-compulsive disorder before and after cognitive behavioral therapy. *Int J Psychiatry Med*. 2016 Jan 5. pii: 0091217415621038. [Epub ahead of print].
- Atmaca M, Yildirim H, Yilmaz S, Caglar N, Mermi O, Gurok MG, et al. 1HMRS results of hippocampus in the patients with obsessive-compulsive disorder before and after cognitive behavioral therapy. *Int J Psychiatry Clin Pract*. 2015;19:285-9.
- First M, Spitzer R, Gibbon M, Williams JB. Structured clinical interview for DSM-IV axis I disorders (SCID). New York: New York State Psychiatric Institute. Biometrics Research; 1995.
- Çorapçıoğlu A, Aydemir Ö, Yıldız M, Esen A, Köroğlu E. DSM-IV Eksen I Bozuklukları (SCID-I) için yapılandırılmış klinik görüşme, klinik versiyon. Ankara: Hekimler Yayın Birliği; 1999.
- Goodman WK, Price LH, Rasmussen SA, Mazure C, Fleischmann RL, Hill CL, et al. The Yale-Brown obsessive compulsive scale. I. Development, use, and reliability. *Arch Gen Psychiatry*. 1989;46:1006-11.
- Jackson GD, Duncan JS. MRI neuroanatomy: a new angle on the brain. New York: Churchill Livingstone; 1996.
- Patel VH, Friedman L. MRI of the brain. Normal anatomy and normal variants. Philadelphia: Saunders; 1997.
- Yuh WTC. MRI of head and neck anatomy. New York: Churchill Livingstone; 1994.
- Portas CM, Goldstein JM, Shenton ME, Hokama HH, Wible CG, Fischer I, et al. Volumetric evaluation of the thalamus in schizophrenic male patients using magnetic resonance imaging. *Biol Psychiatry*. 1998;43:649-59.
- Riffkin J, Yucel M, Maruff P, Wood SJ, Soulsby B, Olver J, et al. A manual and automated MRI study of anterior cingulate and orbito-frontal cortices, and caudate nucleus in obsessive-compulsive disorder: comparison with healthy controls and patients with schizophrenia. *Psychiatry Res*. 2005;138:99-113.
- Atmaca M, Yildirim H, Ozler S, Koc M, Kara B, Sec S. Smaller pituitary volume in adult patients with obsessive-compulsive disorder. *Psychiatry Clin Neurosci*. 2009;63:516-20.
- Atmaca M, Yildirim H, Sec S, Kayali A. Pituitary volumes in hypochondriac patients. *Prog Neuropsychopharmacol Biol Psychiatry*. 2010;34:344-7.
- Kartalci S, Dogan M, Unal S, Ozcan AC, Ozdemir S, Atmaca M. Pituitary volume in patients with panic disorder. *Prog Neuropsychopharmacol Biol Psychiatry*. 2011;35:203-7.
- Yildirim H, Atmaca M, Sirlir B, Kayali A. Pituitary volumes are reduced in patients with somatization disorder. *Psychiatry Investig*. 2012;9:278-82.
- Hadinia A, Meyer A, Bruegger V, Hatz F, Nowak K, Taub E, et al. Cognitive behavioral group therapy reduces stressband improves the quality of life in patients with Parkinson's disease. *Front Psychol*. 2017;7:1975.
- Axelsson DA, Doraiswamy PM, Boyko OB, Rodrigo Escalona P, McDonald WM, Ritchie JC, et al. In vivo assessment of pituitary volume with magnetic resonance imaging and systematic stereology: relationship to dexamethasone suppression test results in patients. *Psychiatry Res*. 1992;44:63-70.
- Rosnick CB, Wetherell JL, White KS, Andreescu C, Dixon D, Lenze EJ. Cognitive-behavioral therapy augmentation of SSRI reduces cortisol levels in older adults with generalized anxiety disorder: a randomized clinical trial. *J Consult Clin Psychol*. 2016;84:345-52.