



Kawasaki Disease Following Severe Sunburn Injury

Seigo Okada^{1,2*†}, Shintaro Hashimoto^{1†}, Akiko Miyake¹, Yusuke Okada¹, Reiji Hirano¹, Shinnosuke Fukunaga¹ and Yuichi Ishikawa¹

¹ Department of Pediatrics, Saiseikai Shimonoseki General Hospital, Yamaguchi, Japan, ² Department of Pediatrics, Yamaguchi University Graduate School of Medicine, Yamaguchi, Japan

Background: Although an etiology of Kawasaki disease (KD) is unknown, an aberrant innate immune system in predisposed individuals has been proposed to play a key role in the development of KD vasculitis. Various etiological pathogens have been proposed as the trigger of KD and a scaled injury preceding symptom onset has been reported as one of them. Here, we report a 17-month-old Japanese female who was hospitalized due to high fever lasting for 4 days with infection ruled out as a cause. On admission, she displayed severe sunburn all over her body following a prolonged period of outdoor play 5 days ago. On the 5 day of illness, she developed complete KD. Serum levels of high mobility group box 1, a representative for damage-associated molecular patterns (DAMPs), were elevated during acute phase and continued to decrease during subacute phase. This unique course suggested the inflammatory process of KD involving innate immunity via DAMPs.

OPEN ACCESS

Edited by:

Kyung-Yil Lee, The Catholic University of Korea, South Korea

Reviewed by:

Hiromichi Hamada, Tokyo Women's Medical University Yachiyo Medical Center, Japan Kei Takahashi, Toho University, Japan

> *Correspondence: Seigo Okada sokada0901@gmail.com

[†]These authors have contributed equally to this work

Specialty section:

This article was submitted to Pediatric Immunology, a section of the journal Frontiers in Pediatrics

Received: 21 August 2019 Accepted: 07 January 2020 Published: 28 January 2020

Citation:

Okada S, Hashimoto S, Miyake A, Okada Y, Hirano R, Fukunaga S and Ishikawa Y (2020) Kawasaki Disease Following Severe Sunburn Injury. Front. Pediatr. 8:6. doi: 10.3389/fped.2020.00006 Keywords: damage-associated molecular patterns, innate immunity, Kawasaki disease, pathogen-associated molecular patterns, scaled injury

INTRODUCTION

Kawasaki disease (KD) is an acute, febrile and systemic vasculitis that primarily occurs in infants and young children (1). Although its etiology is unknown, an aberrant innate immune system in predisposed individuals has been proposed to play a key role in the development of KD vasculitis (2, 3). Several studies suggest a possibility that KD-specific innate immune pathogen-associated molecular patterns (PAMPs)/microbe-associated molecular patterns (MAMPs) induce vascular inflammation, leading to the development of KD (2, 3). PAMPs/MAMPs also induce damageassociated molecular patterns (DAMPs) production, such as S100 proteins and high mobility group box 1 (HMGB1), by host cells (3). Previous studies reported that DAMPs were elevated in the sera of patients with KD during the acute phase (1, 4–8).

Various etiological pathogens have been proposed as the trigger of KD, but none have been decisively established (1). In previous reports, a scaled injury preceding symptom onset could potentially trigger KD (9–11). The thermal injury and the onset of KD could be explained by the entry of an infectious agent(s), toxin, or superantigen through a compromised skin barrier (1, 3, 9–11). DAMPs released after burn injury play a critical role in the activation of the innate immunity (12–14). Hence, released DAMPs due to burn injury might also be involved in inflammatory vasculitis and the clinical manifestations of KD (1, 3, 9, 10).

Here, we describe the case of a 17-month-old female who developed complete KD following scaled injury due to severe sunburn. Although the patient presented a severe ill condition

1

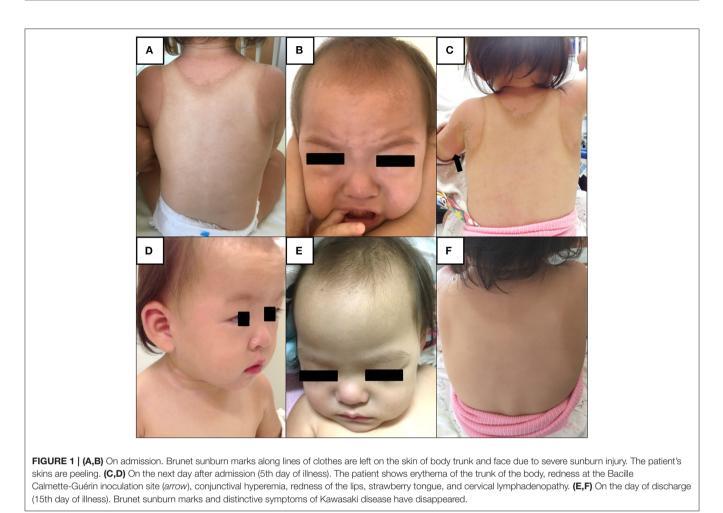

on admission, she achieved complete defervescence along with the improvement of clinical manifestations after a single course as a cau

CASE PRESENTATION

of intravenous immunoglobulin (IVIG).

A 17-month-old Japanese female was hospitalized due to high fever lasting for 4 days in August 2018. The present patient was born to non-consanguineous healthy parents as an extremely premature infant at 26 weeks of gestation with a birth weight of 956 g. She was well-developed after discharge from the neonatal intensive care unit. On admission, her height and weight were 75.0 cm (0.2 standard deviation [SD] for corrected age) and 9.3 kg (0.3 SD for corrected age), respectively. She was not on any medications. She had no contact with potential sources of infection in the 2 weeks prior to her admission. Her family members had been all well during the period. At the initial

visit, she showed high fever of 40.4°C with infection ruled out as a cause. She displayed severe sunburn on large area of her body; first- and second-degree thermal skin injuries accounted for 32 and 29% of her body, respectively (Figures 1A,B). Brunet sunburn marks along lines of clothes were left on the skin of body trunk and face. The patient's skins where small bullae had been existed were peeling. Her mother mentioned that she had the sunburn following a 3 h outdoor play on the bathing beach without sunscreen 5 days ago. Maximum ultraviolet index on the day was 9 (very high). She did not receive any treatment for the sunburn. Blood examination showed a white blood cell (WBC) count of 14.0×10^9 /L, with 68.0% segmented neutrophils and Creactive protein (CRP) concentration of 15.3 mg/dL. Urinalysis and abdominal ultrasonography results were normal and rapid diagnostic test for adenovirus was negative. She was hospitalized and received intravenous cefotaxime, but symptoms did not improve. On the next day of hospitalization (5th day of illness), conjunctival hyperemia, erythema of the trunk of the body, redness of the lips, strawberry tongue, cervical lymphadenopathy, and redness at the Bacille Calmette-Guérin inoculation site emerged (Figures 1C,D). Fulfillment of the diagnostic criteria of KD prompted us to start 2 g/kg of IVIG and oral aspirin.

Abbreviations: CALs, coronary artery lesions; CRP, C-reactive protein; DAMPs, damage-associated molecular patterns; HMGB1, high mobility group box 1; IVIG, intravenous immunoglobulin; KD, Kawasaki disease; MAMPs, microbe-associated molecular patterns; PAMPs, pathogen-associated molecular patterns; SD, standard deviation; WBC, white blood cell.

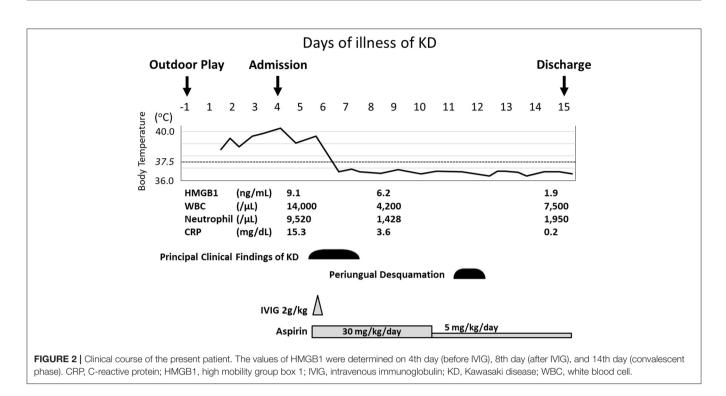

Single dose IVIG led to a prompt response with defervescence. She was discharged from the hospital on the 15th day of illness without coronary artery lesions (CALs) (**Figures 1E,F**). Nose, throat, blood, urine, and stool cultures identified no causative bacteria. After her discharge, we measured the HMGB1, as a representative for DAMPs, in the conserved sera using an ELISA kit (HMGB1 ELISA kit II; Shino-test Corporation, Tokyo, Japan). As shown in **Figure 2**, serum levels of HMGB1 were elevated during acute phase and continued to decrease during subacute phase; these results were consistent with the previous reports (7, 8).

DISCUSSION

We report the first case of children who developed complete KD after sunburn injury. Released DAMPs, such as HMGB1, due to the severe sunburn injury might be involved in inflammatory vasculitis and the clinical manifestations of KD.

KD is a self-limiting disease, even in patients with KD who have severe CALs (15). During the self-limiting clinical course of KD, the intensity of systemic inflammation in the acute febrile stage of KD gradually increases and reaches a peak (mean 6th day of fever onset) (16). After the acute febrile stage, inflammation gradually decreases and the disease progresses to the convalescent stage (16). Thus, it has been postulated that the host immune reactions preceding this peak of inflammation process mediates tissue cell injury, whereas the immune reactions following the peak mediate tissue cell repair.

The current immunological concept on infectious diseases or infection-associated immune-mediated diseases, including KD, may have limitations to explain the immunopathogenesis of

the diseases. However, same host immune cells and immune proteins are involved in all pathologic lesions of the diseases (1, 3). It was once believed that host cell injury in various infectious diseases and immune-mediated diseases is caused solely by pathogens themselves; however, it is now known that host immune reactions and the smaller substances from the infectious agents, including toxins and PAMPs/MAMPs, and/or from the injured host cells by infectious insults such as DAMPs are also involved (1, 3, 17). It is postulated that the main function of the host immune/repair systems is to control the levels of such toxic substances, based on their size and other characteristics. Adaptive immune cells, namely, B cells and T cells, control pathogenic proteins and peptides, respectively, and the innate immune system may control larger complexes such as viruses, bacteria, and apoptotic or necrotic debris and other smaller non-protein substances through phagocytosis and immune proteins, including natural antibodies. Briefly, host immune cells, including macrophage-linage cells, control not only PAMPs/MAMPs but also DAMPs that may be derived from host cells injured by infectious insults (the protein-homeostasissystem hypothesis) (18, 19). This control system of the host may be important for recovery from KD (1, 3, 17). Various pathogen infections and other conditions could be associated with KD inflammation partially via DAMPs (1, 3-8, 17). DAMPs, including HMGB1, could be caused by sun burn injury because excess exposure to ultraviolet radiation in sunlight can result in DNA damage followed by NLRP3 inflammasome activation of the skin (20); this mechanism might be involved in KD inflammation (4-8). However, they could not present direct evidence on the relationship between DAMPs following sun burn injury and KD, which is one of the limitations of our study.

In conclusion, this is a single case, but it is unique since it suggests the inflammatory process of KD, involving the DAMPs.

DATA AVAILABILITY STATEMENT

The datasets generated for this study are available on request to the corresponding author.

ETHICS STATEMENT

The studies involving human participants were reviewed and approved by Institutional Review Board of Saiseikai Shimonoseki General Hospital. Written informed consent to participate in this study was provided by the participants' legal guardian/next of kin. Written informed consent was obtained from the minor(s)' legal guardian/next of kin for the publication of any potentially identifiable images or data included in this article.

REFERENCES

- Nagata S. Causes of Kawasaki disease-from past to present. Front Pediatr. (2019) 7:18. doi: 10.3389/fped.2019.00018
- Nakamura A, Ikeda K, Hamaoka K. Aetiological significance of infectious stimuli in Kawasaki disease. *Front Pediatr.* (2019) 7:244. doi: 10.3389/fped.2019.00244
- Hara T, Nakashima Y, Sakai Y, Nishio H, Motomura Y, Yamasaki S. Kawasaki disease: a matter of innate immunity. *Clin Exp Immunol.* (2016) 186:134–43. doi: 10.1111/cei.12832
- Foell D, Ichida F, Vogl T, Yu X, Chen R, Miyawaki T, et al. S100A12 (EN-RAGE) in monitoring Kawasaki disease. *Lancet.* (2003) 361:1270–2. doi: 10.1016/S0140-6736(03)12986-8
- 5. Ye F, Foell D, Hirono KI, Vogl T, Rui C, Yu X, et al. Neutrophil-derived S100A12 is profoundly upregulated in the early stage of acute Kawasaki disease. *Am J Cardiol.* (2004) 94:840–4. doi: 10.1016/j.amjcard.2004.05.076
- Ebihara T, Endo R, Kikuta H, Ishiguro N, Ma X, Shimazu M, et al. Differential gene expression of S100 protein family in leukocytes from patients with Kawasaki disease. *Eur J Pediatr.* (2005) 164:427–31. doi: 10.1007/s00431-005-1664-5
- Hoshina T, Kusuhara K, Ikeda K, Mizuno Y, Saito M, Hara T. High mobility group box 1 (HMGB1) and macrophage migration inhibitory factor (MIF) in Kawasaki disease. *Scand J Rheumatol.* (2008) 37:445–9. doi: 10.1080/03009740802144143
- Eguchi T, Nomura Y, Hashiguchi T, Masuda K, Arata M, Hazeki D, et al. An elevated value of high mobility group box 1 is a potential marker for poor response to high-dose of intravenous immunoglobulin treatment in patients with Kawasaki syndrome. *Pediatr Infect Dis J.* (2009) 28:339–41. doi: 10.1097/INF.0b013e31818ffe60
- 9. Wong D, Nutting A, Yeung RS, McCrindle BW. Kawasaki disease and scald injuries: a possible association. *Can J Cardiol*. (2004) 20:1147–9.
- Ito S, Anze M, Ishikawa A, Aihara Y, Yokota S. Kawasaki disease after burns. *Eur J Pediatr*. (2006) 165:340–1. doi: 10.1007/s00431-005-0073-0
- Feng J, Li WR, Wang W. Diagnosis and treatment of Kawasaki disease in burn children. *Zhonghua Shao Shang Za Zhi*. (2011) 27:299–301. doi: 10.3760/cma.j.issn.1009-2587.2011.04.019
- Carter DW, Prudovsky I, Kacer D, Soul T, Kumpel C, Pyburn K, et al. Tranexamic acid suppresses the release of mitochondrial DAMPs and reduces lung inflammation in a murine burn model. *J Trauma Acute Care Surg.* (2019) 86:617–24. doi: 10.1097/TA.00000000002177

AUTHOR CONTRIBUTIONS

SO and SH led conceptualization and design of the analysis, analyzed and interpreted data, and drafted the initial manuscript. AM, YO, RH, SF, and YI contributed to data collection and critically reviewed the manuscript. Each author listed on the manuscript has seen and approved the submission of this version of the manuscript and takes full responsibility for the manuscript. This manuscript has not been published or presented elsewhere in part or in entirety, and is not under consideration by another journal.

ACKNOWLEDGMENTS

We thank Dr. Takashi Furuta (Department of Pediatrics, Yamaguchi University Graduate School of Medicine) for the data collection of this study.

- Coleman LG Jr, Maile R, Jones SW, Cairns BA, Crews FT. HMGB1/IL-1β complexes in plasma microvesicles modulate immune responses to burn injury. *PLoS ONE*. (2018) 13:e0195335. doi: 10.1371/journal.pone.0195335
- Rani M, Nicholson SE, Zhang Q, Schwacha MG. Damage-associated molecular patterns (DAMPs) released after burn are associated with inflammation and monocyte activation. *Burns.* (2017) 43:297–303. doi: 10.1016/j.burns.2016.10.001
- Lee KY, Rhim JW, Kang JH. Kawasaki disease: laboratory findings and an immunopathogenesis on the premise of a "protein homeostasis system". *Yonsei Med J.* (2012) 53:262–75. doi: 10.3349/ymj.2012.53.2.262
- Seo YM, Kang HM, Lee SC, Yu JW, Kil HR, Rhim JW, et al. Clinical implications in laboratory parameter values in acute Kawasaki disease for early diagnosis and proper treatment. *Korean J Pediatr.* (2018) 61:160–6. doi: 10.3345/kjp.2018.61.5.160
- Rhim JW, Kang HM, Han JW, Lee KY. A presumed etiology of Kawasaki disease based on epidemiological comparison with infectious or immunemediated diseases. *Front Pediatr.* (2019) 7:202. doi: 10.3389/fped.2019. 00202
- Lee KY. A common immunopathogenesis mechanism for infectious diseases: the protein-homeostasis-system hypothesis. *Infect Chemother*. (2015) 47:12– 26. doi: 10.3947/ic.2015.47.1.12
- Lee KY. A unified pathogenesis for kidney diseases, including genetic diseases and cancers, by the protein-homeostasis-system hypothesis. *Kidney Res Clin Pract.* (2017) 36:132–44. doi: 10.23876/j.krcp.2017.36.2.132
- Hasegawa T, Nakashima M, Suzuki Y. Nuclear DNA damage-triggered NLRP3 inflammasome activation promotes UVB-induced inflammatory responses in human keratinocytes. *Biochem Biophys Res Commun.* (2016) 477:329–35. doi: 10.1016/j.bbrc.2016.06.106

Conflict of Interest: The authors declare that the research was conducted in the absence of any commercial or financial relationships that could be construed as a potential conflict of interest.

Copyright © 2020 Okada, Hashimoto, Miyake, Okada, Hirano, Fukunaga and Ishikawa. This is an open-access article distributed under the terms of the Creative Commons Attribution License (CC BY). The use, distribution or reproduction in other forums is permitted, provided the original author(s) and the copyright owner(s) are credited and that the original publication in this journal is cited, in accordance with accepted academic practice. No use, distribution or reproduction is permitted which does not comply with these terms.