Current Medical Mycology

Cerebral phaeohyphomycosis due to *Cladophialophora bantiana* in an immunocompetent individual: A case report and brief review of literature

Prachala G. Rathod^{*}, Bibhabati Mishra, Archana Thakur, Poonam S. Loomba, Abha Sharma, Ashish Bajaj, Madhusmita Das, Ashna Bhasin

Department of Microbiology, Govind Ballabh Pant Institute of Postgraduate Medical Education and Research, New Delhi, India

Article Info	A B S T R A C T					
<i>Article type:</i> Case report	Background and Purpose: Fungal infections of the central nervous system (CNS) ar life-threatening conditions that are frequently misdiagnosed with bacterial and viral CN infections. Cerebral phaeohyphomycosis is a cerebral infection caused by dematiaceou fungi, especially <i>Cladophialophora bantiana</i> . Very few cases of fungal CNS infectio have been reported across the world. High clinical suspicion should be cast for the participation of the partnerse data requesting a straight of the partnerse data requestion for the partnerse that the partnerse data requesting a straight of the partnerse data requestion for the partnerse data requestion for the partnerse data for the partnerse					
Article History: Received: 11 October 2019 Revised: 22 December 2019 Accepted: 10 February 2020	 patients with brain abscess that do not respond to conventional antibiotic therapy. Case report: We report a case of a 21-year-old male presenting with headache, seizures and weakness in the limbs. Radiological examination revealed multiple brain abscesses. After surgical excision and laboratory evaluation, it was found to be caused by <i>C. bantiana</i>. The patient's outcome was good with surgical excision and voriconazole therapy. Conclusion: Brain abscess caused by <i>C. bantiana</i> is on rise, especially in 					
* Corresponding author : Prachala Rathod	immunocompromised groups. Thus, high clinical suspicion, accurate diagnosis and management are the fundamentals for good prognosis.					
Department of Microbiology, Govind Ballabh Pant Institute of Postgraduate Medical Education and Research, New Delhi, India. Email: prachala.rathod@gmail.com	Keywords: Brain abscess, Phaeoid fungi, Voriconazole					

> How to cite this paper

Rathod PG, Mishra B, Thakur A, Loomba PS, Sharma A, Bajaj A, Das M, Bhasin A. Cerebral phaeohyphomycosis due to *Cladophialophora bantiana* in an immunocompetent individual: A case report and brief review of literature. Curr Med Mycol. 2020; 6(2): 52-57. DOI: 10.18502/CMM.6.2.2693

Introduction

ungal infections of the central nervous system (CNS) are rare clinical entities that are associated with significant morbidity and mortality. Clinically, CNS fungal infections present most commonly as intraparenchymal abscess and meningitis (10%) [1]. (87%) Cerebral phaeohyphomycosis, also referred to as black molds and phaeoid fungi, is a cerebral infection caused by dematiaceous or melanized fungi and their relatives [2]. The black yeast-like fungi causing cerebral phaeohyphomycosis are Cladophialophora bantiana, Rhinocladiella mackenziei, Verruconis gallopavum, **Bipolaris** spicifera, Fonsecaea pedrosoi, Chaetomium strumarium, Exophiala dermatitidis, and Acrophialophora fusispora. Among this group, C. bantiana is the most common (48%) cause of cerebral phaeohyphomycosis [1, 3-9]

Cladophialophora bantiana is ubiquitously a soil pathogen that is found worldwide, most prevalently in Asian countries like India. It is a highly neurotropic

fungus. The clinical presentation of CNS infection mimics space-occupying lesions like malignancy or tuberculoma [10]. These nonspecific symptoms make the diagnosis difficult, especially in immunocompetent hosts where the lack of predisposing factors obscures the diagnosis. In such a scenario, laboratory-based investigations play a vital role in the diagnosis and management of such dreadful infections.

Case report

A 21-year-old male metal company worker referred to the neurosurgery department with the complaints of chronic headache and generalized tonic-clonic seizures for 3 years, as well as weakness in the left upper and lower limbs, diplopia, and projectile vomiting for 1 month. There was no history of chronic fever, trauma, surgery, and any other major illnesses (e.g., diabetes or hypertension). The patient was prescribed with antituberculosis drugs by a private medical practitioner a year earlier although no reports were suggestive of

Copyright© 2020, Published by Mazandaran University of Medical Sciences on behalf of Iranian Society of Medical Mycology and Invasive Fungi Research Center. This is an open-access article distributed under the terms of the Creative Commons Attribution 4.0 International (CC BY) License (http://creativecommons.org/) which permits unrestricted use, distribution and reproduction in any medium, provided appropriate credit to the original author(s) and the source, provide a link to the Creative Commons license, and indicate if changes were made.

diagnosing tuberculosis.

On physical examination, the patient was afebrile, conscious, and well oriented. His vitals were normal with a pulse rate of 90/min, blood pressure of 110/80 mmHg, and respiratory rate of 18/min. The power was reduced in the left upper and lower limbs (grade 4/5). The pupils of both sides were of normal size and normally reacted to light. Other parameters in the physical examination were unremarkable. All hematological investigations were within the normal limits, except for white blood cell count (16,400 cells/µl) and polymorphonuclear leukocytosis (showing toxic granulations).

With regard to the complaints and physical examination, the patient was subjected to contrastenhanced computer tomography scan (CECT) and magnetic resonance imaging (MRI). The CECT showed multiple ring-enhancing lesions in the left frontal lobe. The MRI demonstrated multiple heterogeneous focal lesions in the frontal cortex with marked perilesional edema causing mass effect and compression of the left lateral ventricle with a rightward midline shift (Figure 1). Imaging modalities and clinical presentation were both suggestive of left frontal cerebral abscess.

Therefore, the patient underwent left frontal craniotomy. Intraoperatively, three well-encapsulated abscesses were observed in the left frontal cerebral lobe just anterior to the coronal suture. Around 60 to 70-ml thick green colored exudate was aspirated from

the abscess cavity, followed by complete excision and evacuation of the abscesses. The aspirated exudate was sent to the laboratory for examination. The patient was started on ceftriaxone (2 gm) and metronidazole (100 μ l) intravenous injection, as well as an anticonvulsant (i.e., levetiracetam), till the culture reports were available.

The brain abscess exudate was received in the Department of Microbiology for microscopy and culture. On Gram stain, Ziehl Neelsen stain (20%, 1% H_2SO_4), and KOH mount, few pus cells and septate hyphae bearing chains of conidia were seen with no evidence of any bacteria (Figures 2 and 3). The laboratory personnel alerted the surgeons about the findings with the advice of starting antifungal therapy.

The specimen was inoculated onto culture media for both bacterial and fungal isolation. For bacterial culture, blood agar and Mackonkey's agar (HiMedia, Mumbai, India) were inoculated and incubated at 37°C for 48 h. Sabouraud's dextrose agar (SDA) plain and SDA (HiMedia, Mumbai, India) with gentamicin and actidione were incubated for 14 days at 37°C and 25°C for fungal culture.

The blood agar and Mackonkey's agar were sterile for bacterial growth after 48 h of inoculation. However, the media were further incubated at 37°C for a week. On days 5 and 10, a 5-mm, olivaceous grey, suede, or velvety fungal colony was observed on blood agar and SDA, respectively (Figure 4). A lactophenol cotton blue mount showed pale brown, septate hyphae with

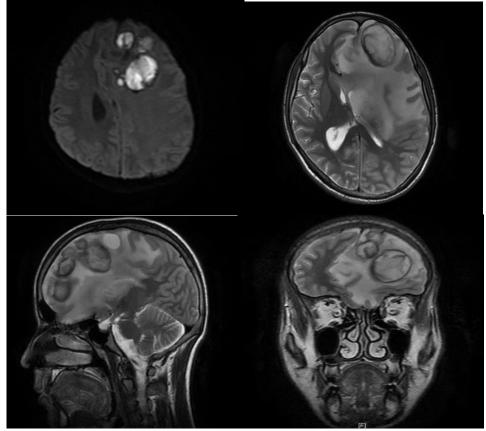

Figure 1. Magnetic resonance imaging in different planes showing multiple cerebral abscesses

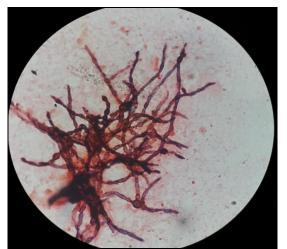

Figure 2. Gram's Stain

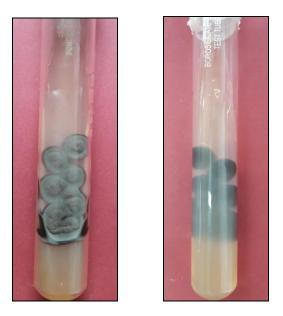

a. Obverse side b. Reverse side **Figure 4.** Culture on SDA (a,b) and Blood agar (c)

many broken chains of single-celled, oval conidia. Presumptive identification of *Cladophialophora* was made based on this macroscopic and microscopic morphology. In addition, slide culture and few physiological tests were employed to confirm the isolate. For urea hydrolysis, Christensen's urea agar (HiMedia, Mumbai, India) was incubated at 30°C for 10 days. Similarly, thermotolerance was assessed by incubating the fungal isolate at 40-42°C for 3 weeks.

The slide culture lactophenol cotton blue mount poorly revealed hyphae with differentiated conidiophores-bearing long, sparsely branched chains of single-celled, oval conidia with acropetal arrangement (Figure 5). The urea hydrolysis was positive, and the strain was thermotolerant and cycloheximide resistant. On the basis of the above features, the strain was identified as C. bantiana. The strain was also confirmed based on the morphological characteristics in the Department of Microbiology, All

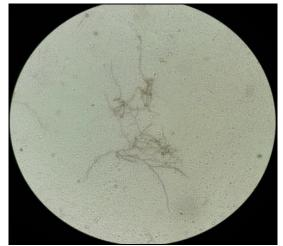

Figure 3. Potassium hydroxide mount

India Institute of Medical Sciences, New Delhi.

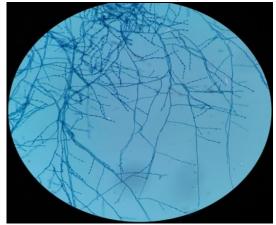

Figure 5. Lactophenol Cotton Blue Microscopy

The focus of fungal infection in this patient could not be determined as blood, urine, tracheal secretions, and CSF cultures were negative. In addition, there was no evidence of any type of immunosuppression in the patient. Based on the laboratory reports, the patient was started on oral voriconazole (200 mg). His headache and seizures showed improvement; therefore, he was discharged with the continuation of antifungal and anticonvulsant agents. The patient has been on regular follow-up to date. His recovery has been uneventful, except for a few episodes of seizures. After 6 months, his MRI did not show any evidence of brain lesions.

Ethical considerations

The current study was approved by the Ethics Committee of Govind Ballabh Pant Institute of Postgraduate Medical Education and Research (Ethics Committee code: 2019/09/05-03)

Discussion

Brain abscess with a fungal etiology is a very rare condition, accounting for just 2% of the brain abscesses [11]. Phaeohyphomycosis represents an infection with melanized fungus and their relatives.

Melanin, a pigment formed during the oxidative polymerization of phenolic compounds, allows the fungus to evade the host's immune response, thereby protecting the fungal cell from antifungal agents [12]. In phaeohyphomycetes, *C. bantiana* is the most common fungus causing brain abscess.

The high affinity of this fungus towards the glial tissue is accountable for its exclusive neurotropism [13]. Besides melanin production as a potential virulence marker, thermotolerance at higher temperatures (>40°C) is also considered to be its pathogenicity and survival marker [14]. The hot humid climate of tropical regions, like India, sets the ground for this fungus to thrive.

Since C. bantiana is a ubiquitous soil and plant pathogen, its modes of transmission include the inhalation of conidia, direct extension from paranasal sinuses, and accidental trauma to the brain [11]. Though the nature of occupation affects the infection mode of transmission, it could not be ruled out in our case. Since our patient was a metal factory worker, we assumed that he must have either received some inconspicuous trivial injuries or inhaled fungal spores causing the haematogenous spread of the fungus, leading to cerebral abscess.

Brain abscess due to *C. bantiana* occurs in both immunocompetent and immunocompromised groups though the prevalence is slightly higher in the former group due to unknown reasons [15]. Our case was also an immunocompetent host. A few case reports and case series from India have also reported similar findings [1, 16]. The clinical presentation of fungal brain abscess is nonspecific; however, its symptoms mimic those of other space-occupying lesions like tumors and tuberculoma, as well as those caused by microbial infections [13].

The most common symptoms of this condition include headache, fever, hemiparesis, altered sensorium, aphasia, visual disturbances, and vomiting [15]. Our case also presented with insidious headache, hemiparesis, and vomiting as major complaints. A few case studies have also reported similar symptoms [1, 10, 17]. However, most of the time, the uncertainty of this clinical scenario causes a delay in diagnosis, especially in immunocompetent individuals in whom fungi as the etiology of brain lesions is rarely considered.

The number of cases with *Cladophialophora* species has risen exponentially in the past few decades, especially in Asian countries like India [15]. This species has been also declared as an emerging pathogen in animals [18]. The cerebral phaeohyphomycosis infections have a poor prognosis and are mostly associated with fatal outcomes. Therefore, it is required to cast a timely suspicion on the fungal etiology of brain abscess and implement appropriate laboratory investigations with special consideration of fungal culture.

Recent re-evaluation of *Cladophialophora* genus has been performed by multilocus sequencing giving

seven different species. Within *Cladophialophora* genus, in addition to *C. bantiana*, *C. modesta* is also a neurotropic fungus [12]. However, its inability to grow at higher temperatures can differentiate it from the former species. In our case, the identification of the causative fungus was based on its typical morphology, attributes of thermotolerance and source of the clinical specimen.

Though culture is the gold standard method for the diagnosis of fungal CNS infection, it is time consuming and laborious and has safety issues of laboratory personnel. Many new diagnostic methods, such as polymerase chain reaction [19], rolling circle amplification [11], matrix-assisted laser desorption/ ionization-time of flight [20], and amplified fragment length polymorphism analysis, have evolved in recent years [21]. In our case, the diagnosis was based on culture only due to the unavailability of other diagnostic methods. A few case reports have also identified *C. bantiana* based on the culture morphology [22, 23].

There are not any established traditional guidelines for the management of this infection by introducing the proper type of surgery, antifungal agent, and treatment duration. When surgical management is concerned, a complete resection of brain abscess is considered to be associated with better outcomes than partial excision and simple aspiration [11]. The recommended medical therapy is either monotherapy or combination of antifungal therapy. Earlier amphotericin B was considered the drug of choice. However, few cases have reported resistance and treatment failure with amphotericin monotherapy [1]. Voriconazole demonstrates a good in-vitro activity against C. bantiana and has good cerebrospinal fluid penetration. This agent is used in many cases of cerebral phaeohyphomycosis with a survival rate of 50% for 2 years. Pasoconazole and itraconazole also exhibit good in-vitro activity against C. bantiana [14].

In the present case, voriconazole was administered for 6 months. Due to the unavailability of the facility required for antifungal susceptibility testing (containment level 3), the choice of antifungals was based on previous successfully treated cases published in the literature. Our case survived with complete surgical resection and voriconazole therapy for 6 months. Many studies report similar successful outcomes [19, 24, 25]. In the present study, the patient was postoperatively followed up for a one-year period and showed no casualty, except for a few episodes of seizures.

Chakrabarti et al. [15] performed a systematic review on 124 cases of brain abscess caused by *C*. *bantiana* in India and other countries taking into account the clinical characteristics, management, and outcome. Similarly, Suri et al. [23] conducted a review on 28 cases of *C. bantiana* brain abscess in India from 1962 to 2009. Table 1 presents a few studies on brain abscess caused by *C. bantiana* carried out in India and other countries highlighting the major clinical features,

associated	risk	factors,	diagnostic	method,	and	therapeutic techniques.				
Table 1. Case	Table 1. Case reports of brain abscess due to Cladophialophora bantiana									

Reference number	Age/gender	Clinical features	Risk factor	Diagnostic modality	Therapy	Outcome
			Indian scenario			
Suri P. et al., [23], 2010	65/M	Left hemiparesis, slurring of speech, altered sensorium	None	Culture	Total excision, Amphotericin B, Voriconazole	Expired
Aher A. and Rastogi V. [25], 2012	55/M	Slurred speech, weakness	Diabetes mellitus	Culture	Craniotomy, Amp-B	Expired
Agrawal A. et al., [10], 2014	45/F	Headache, weakness, vomiting, slurred speech	None	Histopathology	Craniotomy, antifungal	Expired
Kumar D. et al., [26], 2016	57/M	Headache, vomiting, behavioral changes	Diabetes mellitus	Histopathology	Excision, Fluconazole	Survived
Jangla S. M. and Vishwanathan I [27], (2017)	55/M	Slurred speech, diplopia, memory loss	Diabetes mellitus, hypertension	Culture, Histopathology	Craniotomy, Voriconazole	Survived
Gopalkrishnan R. et al., [24], 2017	69/M	Lower limb weakness	Hypertension	Culture, Histopathology, DNA sequencing	Craniotomy with partial excision, Voriconazole	Survived
Gopalkrishnan R. et al., [24], 2017	65/M	Seizures, altered sensorium	Chronic renal failure	Culture	Stereotactic aspiration, Voriconazole	Survived
			World Scenario			
Revankar S. G., [1], 2011	79/F	Weakness	Hypertension deep venous thrombosis, pulmonary embolus	Culture	Excision, Flucytosine, Voriconazole, Amp-B	Expired
Huang Wen M. et al., [28], 2011	38/M	Seizures, hemiparesis	NIDDM, myelodysplasia	Culture, DNA sequencing	Burr hole aspiration, Amp-B	Expired
Na-Young Jung et al., [8], 2014	75/M	Poor cognition, memory loss	None	Culture, histopathology	Excision, Voriconazole	Survived
Liutkus D. et al., [29], 2016	62/F	Headache, unconsciousness, hemiparesis	None	Histopathology	Excision, Fluconazole	Survived
Kuan C. S. et al., [30],2016	49/M	Seizures, fever, headache, weakness	None	Culture, multilocus phylogenetic analysis	Excision, Amp- B, Itraconazole	Survived
Khaliq M. F. et al., [11], 2019	64/M	Confusion, staggering gait	Chronic smoker, pulmonary nocardiosis	Culture	Craniotomy with partial excision, Amp-B, Voriconazole	Unknown
Present study	21/M	Headache, seizures, diplopia, weakness, vomiting	None	Culture	Excision, Voriconazole	Survived

Conclusion

The occurrence of brain abscess caused by *Cladophialophora* is increasingly reported worldwide both in immunocompetent and immunocompromised hosts. Based on the findings of the current study, it can be concluded that the timely diagnosis and aggressive surgical and medical management of this condition can alter the prognosis of this disease.

Acknowledgments

We are grateful to the Department of Neurosurgery for sending the specimens. Thanks also go to Dr. Immaculata Xess, Department of Microbiology, All India Institute of Medical Sciences, for the identification of the fungus.

Author's contribution

A. T., P. L., and A. S. helped in the identification of

the fungus. A. B. and M. D. collected the data and helped in literature review. P. G. R. and B. M. wrote the paper. All authors read and approved the final manuscript. All authors also revised the manuscript and contributed to its improvement.

Conflicts of interest

There is no conflict of interest.

Financial disclosure

The authors of this paper received no financial support for reporting this case.

References

- 1. Revankar SG. *Cladophialophora bantiana* brain abscess in an immunocompetent patient. Can J Infect Dis Med Microbiol. 2011; 22(4):149-50.
- Revankar SG, Sutton DA. Melanized fungi in human disease. Clin Microbiol Rev. 2010; 23(4):884-928.
- 3. Ajantha GS, Kulkarni RD. Cladophialophora bantiana, the

neurotropic fungus-a mini review. J Clin Diagn Res. 2011; 5:1301-6.

- Richard J. Hamill. In: Dismukes WE, Pappas PG, Sobel JD, editors. Clinical mycology. 2nd ed. Oxford: Oxford University Press; 2009. P. 591-607.
- Jennings Z, Kathy K, Halliday CL, Nankivell BJ, Kok J, Wong G, et al. *Verruconis gallopava* cardiac and endovascular infection with dissemination after renal transplantation: case report and lessons learned. Med Myco Case Rep. 2017; 15:5-8.
- Nóbrega JP, Rosemberg S, Adami AM, Heins-Vaccari EM, Lacaz CD, Brito TD. *Fonsecaea pedrosoi* cerebral phaeohyphomycosis (" chromoblastomycosis"): first human culture-proven case reported in Brazil. Rev Instit Med Trop Sao Paulo. 2003; 45(4):217-20.
- Aribandi M, Iii CB, Rinaldi MG. Magnetic resonance imaging findings in fatal primary cerebral infection due to *Chaetomium strumarium*. Australas Radiol. 2005; 49(2):166-9.
- Jung NY, Kim E. Cerebral phaeohyphomycosis: a rare cause of brain abscess. J Korean Neurosurg Soc. 2014; 56(5):444-7.
- Al-Mohsen IZ, Sutton DA, Sigler L, Almodovar E, Mahgoub N, Frayha H, et al. *Acrophialophora fusispora* brain abscess in a child with acute lymphoblastic leukemia: review of cases and taxonomy. J Clin Microbiol. 2000; 38(12):4569-76.
- Agrawal A, Shanthi V, Mohan KV, Hegde KV, Reddy UV. *Cladophialophora bantiana* brain abscess masquerading cerebral tuberculoma in an immunocompetent host. Roman Neurosurg. 2014; 21:(1):73-7.
- Khaliq MF, Ihle RE, Schirtzinger CP. *Cladophialophora* bantiana cerebral phaeohyphomycosis complicated by pulmonary nocardiosis: a tale of two infections. Case Rep Infect Dis. 2019; 2019:4352040.
- Badali H, Gueidan C, Najafzadeh MJ, Bonifaz A, van den Ende AH, de Hoog GS. Biodiversity of the genus *Cladophialophora*. Stud Mycol. 2008; 61:175-91.
- 13. Borkar SA, Sharma MS, Rajpal G, Jain M, Xess I, Sharma BS. Brain abscess caused by *cladophialophora bantiana* in an immunocompetent host: need for a novel cost-effective antifungal agent. Ind J Med Microbiol. 2018; 26(3):271-4.
- Gandham P. Cladophialophora bantiana. Int J Res Med Sci. 2014; 2(1):38-41.
- Chakrabarti A, Kaur H, Rudramurthy SM, Appannanavar SB, Patel A, Mukherjee KK, et al. Brain abscess due to *Cladophialophora bantiana*: a review of 124 cases. Med Mycol. 2016; 54(2):111-9.
- Garg N, Devi IB, Vajramani GV, Nagarathna S, Sampath S, Chandramouli BA, et al. Central nervous system cladosporiosis: An account of ten culture-proven cases. Neurol India. 2007; 55(3):282-8.

- Sood P, Dogra V, Thakur A, Mishra B, Mandal A, Sinha S. Brain abscess due to *Xylohypha bantiana*. Scand J Infect Dis. 2000; 32(6):708-9.
- Rantala M, Attia S, Koukila-Kähkölä P, de Hoog S, Anttila M, Katila T. *Cladophialophora bantiana* as an Emerging Pathogen in Animals: case report of equine endometritis and review of the literature. J Clin Microbiol. 2015; 53(9):3047-53.
- Schweizer LA, Bärlocher L, Graber A, Boggian K. Brain abscess caused by *Cladophialophora bantiana*: total remission after full resection and short-course Voriconazole treatment. Med Mycol Case Rep. 2018; 23:43-5.
- Singh A, Singh PK, Kumar A, Chander J, Khanna G, Roy P, et al. Molecular and matrix-assisted laser desorption ionizationtime of flight mass spectrometry-based characterization of clinically significant melanized fungi in India. J Clin Microbiol. 2017; 55(4):1090-103.
- Velasco J, Revankar S. CNS infections caused by brown-black fungi. J Fungi (Basel). 2019; 5(3):E60.
- Jayakeerthi SR, Dias M, Nagarathna S, Anandh B, Mahadevan A, Chandramuki A. Brain abscess due to *cladophialophora bantiana*. Indian J Med Microbiol. 2004; 22(3):193-5.
- Suri P, Chhina DK, Kaushal V, Kaushal RK, Singh J. Cerebral phaeohyphomycosis due to *Cladophialophora bantiana* - a case report and review of literature from India. J Clin Diagn Res. 2014; 8(4):DD01-5.
- Gopalakrishnan R, Sethuraman N, Madhumitha R, Sukhwani K, Bansal N, Poojaray I, et al. *Cadophialophora bantiana* brain abscess: a report of two cases treated with Voriconazole. Indian J Med Microbiol. 2017; 35(4):620-2.
- Aher A, Rastogi V. A case of cerebral abscess due to *Cladophialophora bantiana*. J Microbiol Infect Dis. 2012; 2(4):171-3.
- Kumar D, Thaha F, Gilvaz P. A rare case of brain abscess. J Evolution Med Dent Sci. 2016; 5(63):4491-3.
- Jangla SM, Vishwanathan I. Brain abscess caused by cladophialophora species. J Krishna Instit Med Sci. 2017; 6(4):120-2.
- Huang WM, Fan YM, Wen Li, Yang WW. Brain abscess caused by Cladophialophora bantiana in China. J Med Microbiol. 2011; 60:1872-4.
- Liutkus D, Silkūnas D, Staskevicius A. Fungal brain abscess mimicking high grade glioma. Clinical case. Health Sci East Eur. 2016; 26(5):97-100.
- 30. Kuan CS, Cham CY, Singh G, Yew SM, Tan YC, Chong PS, et al. Genomic analyses of *Cladophialophora bantiana*, a major cause of cerebral phaeohyphomycosis provides insight into its lifestyle, virulence and adaption in host. PLoS One. 11(8):e0161008.