

# Cardiomyopathy as the first manifestation of Friedreich's ataxia

Rafael Tuzino Leite Neves Maffei<sup>1</sup> <sup>(D)</sup>, Giulio de los Santos Fortuna<sup>1</sup> <sup>(D)</sup>, Luca Campolino Rosso<sup>1</sup> <sup>(D)</sup>, Pedro Dragone Pires<sup>1</sup> <sup>(D)</sup>, Ivan Rondelli<sup>1</sup> <sup>(D)</sup>

How to cite: Maffei RTLN, Fortuna GS, Rosso LC, Pires PD, Rondelli I. Cardiomyopathy as the first manifestation of friedreich's ataxia. Autops Case Rep [Internet]. 2020;10(3):e2020204. https://doi.org/10.4322/acr.2020.204

# ABSTRACT

We present the case of a female patient diagnosed in childhood with Friedreich Ataxia (FA). At the age of 6, she developed left congestive heart failure with cardiomyopathy, as evident on echocardiogram. Neurologic signs only appeared at age 7, including marked loss of muscle mass, gait instability, muscle clonus, and Babinski's signal. At age 27, she had a stroke and was hospitalized; a few days later, she had a cardiorespiratory arrest with asystole, leading to death. The autopsy disclosed severe cardiomyopathy and significant myocardial replacement with fibrosis; therefore, the cause of death was assumed to be heart failure. Compared to the literature, our case has some unique features, such as cardiac disease as the presenting manifestation instead of gait instability, which is the major initial sign in most FA cases. Since our patient was submitted to an autopsy, it was an opportunity to retrieve important data to confirm the diagnosis and to evaluate the pathophysiology of this entity, such as myocardium fibrosis and cerebellar degeneration. In summary, our case demonstrates that cardiac disease can be the first manifestation of FA, with eventual diagnostic and prognostic implications. In addition, the autopsy provided findings of severe cardiomyopathy associated with FA.

#### **Keywords:**

Friedreich Ataxia; Cerebellar Ataxia; Cardiomyopathies; Autopsy.

## **INTRODUCTION**

In 1863, Nikolaus Friedreich (1825-1882) was the first to describe early-onset hereditary ataxia associated with kyphoscoliosis and degeneration of the heart.<sup>1</sup> The disease is due to an autosomal recessive mutation of the *FRDA* gene on chromosome 9q13, which is responsible for frataxin expression. This protein's insufficiency is suggested to be associated with a variety of molecular disruptions and cell death, with mitochondrial iron accumulation and elevated levels of reactive oxygen species. These events result in gradual cell damage and, eventually, cell death. This cell injury occurs mainly in the neurons, resulting in neuronal depletion, and heart cells, leading to fibrosis.<sup>2-6</sup>

Friedreich ataxia (FA) is the most common inherited ataxia, with an estimated incidence of 1:29,000 in Caucasians. The clinical features are progressive and multisystemic, with the first signs and symptoms appearing in adolescence. Gait instability is usually the first manifestation, followed by peripheral sensory neuropathy, vestibular changes, hyporeflexia, myoclonus, and dysarthria. Systemic presentations are scoliosis, cardiomyopathy, diabetes mellitus, and foot deformities such as cavus foot.<sup>7,8</sup> When affected by

<sup>&</sup>lt;sup>1</sup> Irmandade da Santa Casa de Misericórdia de São Paulo, Faculdade de Ciências Médicas da Santa Casa de São Paulo, Departamento de Anatomia Patológica, São Paulo, SP, Brasil



Copyright: © 2020 The Authors. This is an Open Access article distributed under the terms of the Creative Commons Attribution License, which permits unrestricted use, distribution, and reproduction in any medium, provided the original work is properly cited.

the disease, the myocardium is hypertrophic with thick ventricular walls; it generally maintains adequate systolic functions, but may progress to heart failure and death.<sup>9</sup>

## **CASE REPORT**

Our patient is a female who was diagnosed with FA in childhood using the diagnostic criteria from the Quebec Cooperative Study on Friedreich's Ataxia: onset at  $\leq$  20 years, progressive ataxia, lower limb areflexia, decreased vibration sense, weakness, and dysarthria. These diagnostic criteria, when present, provide 63% sensitivity and 98% positive predictive value.<sup>10,11</sup> Genetic testing was not available at the time. At age 3, she was diagnosed with a heart murmur, and exertional dyspnea ensued. Three years later, she developed the clinical features of congestive heart failure, and cardiomyopathy was diagnosed on echocardiogram. The exam showed hypertrophy and dilation of the left ventricle with diffuse hypokinesia. Neurologic signs started to show at age 7, including marked loss of muscle mass, gait instability, muscle clonus, and Babinski's signal. She also rapidly developed progressive scoliosis (above 60 degrees), which was surgically treated at the age of 13. Her neurologic disease deteriorated rapidly, and, at age 10, she was already experiencing frequent falls and dysarthria, and lost the lower limb deep reflexes.

There was no family history of neurological or heart diseases. At age 27, she had a stroke and was hospitalized. At this time, her left ventricle had severe diffuse hypokinesia and an ejection fraction of 32% on echocardiogram. Mild eccentric biventricular dilation was found, but there were no signs of pulmonary hypertension. The exam identified laminar pericardial effusion but did not detect significant valve changes. Five days later, she had a cardiorespiratory arrest with asystole, which lead to death.

## **AUTOPSY FINDINGS**

An autopsy was performed less than 24 hours post-mortem and disclosed heart failure as the cause of death. The heart weighed 350 grams (reference range [RR] in women;  $312 \pm 78$  g.),<sup>12</sup> with a smooth and translucent pericardium. Once the cavities were open, the most relevant finding was dilation of the right

ventricle, with thin walls, of 0.2 cm (RR: 0.4-0.6 cm). The wall thickness of the left ventricle and the septum was 1.2 cm (RR: 1.1–1.5 cm).<sup>13</sup> The myocardium was firm, with small yellowish areas in the region of the right ventricular outflow tract (Figure 1A). Examination of the valves and coronaries showed no changes. Microscopic examination showed significant myocardial replacement with fibrosis (Figures 1B and 1C) and a mural thrombus at the tip of the left ventricle. In addition, multiple foci of iron deposition were detected in cardiomyocytes (Figure 1D). The iron deposits were not found in other organs, such as the central nervous system (CNS), spleen, and liver. Examination of the lungs showed edema and hemorrhagic areas, which were compatible with acute heart failure, and a focal area of pneumonia. No signs of chronic pulmonary hypertension were found.

CNS examination demonstrated marked spinal cord atrophy—mainly in the dorsal spinal column-and cerebellar degeneration, with scant cellularity in the deep cerebellar nuclei and reactive gliosis (Figure 2A). A focal area of ischemia was also detected in the temporal lobe represented by a softened area on the medial temporal lobe projecting to the lentiform nucleus on gross pathology. Recent infarction was confirmed on histopathology (Figure 2B). This finding was compatible with the clinical stroke and may be related to the left ventricle thrombus.

No changes were found in the anatomopathological examination of the pancreas, liver, spleen, and gastrointestinal tract. Histological examination of the kidneys showed mild acute tubular necrosis and anemic infarction, attributed to the patient's critical hemodynamic state during hospitalization.

## DISCUSSION

Our case has some unique features compared to the literature. First, cardiac disease was the presenting manifestation, as opposed to gait instability, which was the most common initial sign in 78% of patients in the cohort of the European FA Consortium for Translational Studies. In this group, cardiac manifestations were detected in only 5% of patients when first evaluated.

Second, our patient had progressive and severe cardiac disease compared with most patients with FA, who usually develop neurologic symptoms only at age 9–19 years and develop cardiac manifestations

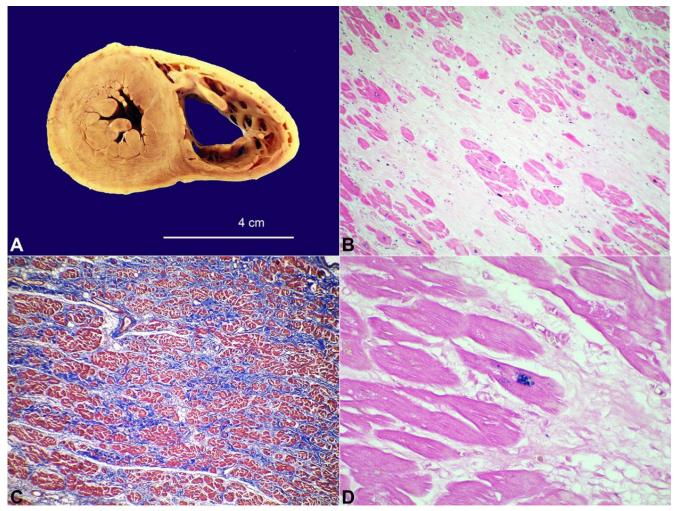

**Figure 1. A** – Gross view of the heart, showing the pale appearance of the left heart and dilation of the right ventricle. (B, C, and D, photomicrographs of the heart.). **B** – Myocardial replacement by fibrosis (H&E, 100X optical magnification OM). **C** – Remaining myocardiocytes showed in red and fibrosis replacing myocardium in blue (Masson's Trichrome Stain 40X OM). **D** – The blue spots indicate iron storage in the cardiac fibers (Perls Prussian Blue Stain, 400X OM).

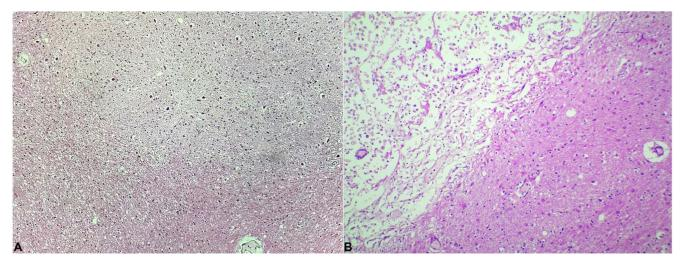

**Figure 2.** Photomicrographs of the central nervous system. **A** – Cerebellum with neuronal depletion and discrete gliosis of the dentate nucleus (H&E, 100X OM). **B** – Medial temporal lobe showing infarction with xanthomized macrophages (upper left) (H&E, 100X OM).

later in life.<sup>14-19</sup> Early cardiac manifestations may be related to a worse outcome of the disease and are usually the leading cause of death.<sup>20,21</sup>

Finally, the autopsy performed in our case provided important data to confirm the diagnosis and to establish anatomoclinical correlation, as demonstrated by myocardium fibrosis and cerebellar degeneration. The FA-mutated *FRDA* gene is involved in the transcription of frataxin, a mitochondrial protein with homeostasis function in iron metabolism. Although the exact role of frataxin in the development of FA is not known, it is hypothesized that deficiency of this enzyme causes cellular oxidative stress and iron storage.<sup>22-25</sup>

The iron accumulation in tissues of FA patients is described. It is more associated with the heart, which is commonly reported as multifocal (as in our case) and, in some cases, the liver and spleen. Although frataxin deficiency is reported in several different tissues, its surplus in the heart is not yet well understood, but it may be related to greater mitochondrial function and generation of oxidative stress in cardiomyocytes.<sup>26-29</sup> Although genetic testing may demonstrate the mutation in the frataxin gene, this was not done, in our case, because we were unable to extract adequate material from the paraffin block. Nonetheless, this was not deemed necessary for the diagnosis of FA, due to the typical clinical and anatomopathological findings.<sup>30,31</sup>

# CONCLUSION

Our case demonstrates that cardiac disease may be the first manifestation of FA, perhaps with diagnostic and prognostic implications. It also provides autopsy findings of severe cardiomyopathy in this disease.

# ACKNOWLEDGMENTS

We thank Dr. Geanete Pozzan and Dr. Marcelo Cidade Batista for the insightful comments offered.

# REFERENCES

 Friedreich N. Über degenerative Atrophie der spinalen Hinterstränge (On degenerative atrophy of the spinal dorsal columns). Virchows Arch Pathol Anat Physiol Klin Med. 1863;26:391-419. http://dx.doi.org/10.1007/ BF01930976.

- Foury F, Cazzalini O. Deletion of the yeast homologue of the human gene associated with Friedreich's ataxia elicits iron accumulation in mitochondria. FEBS Lett. 1997;411(2-3):373-7. http://dx.doi.org/10.1016/S0014-5793(97)00734-5. PMid:9271239.
- Koutnikova H, Campuzano V, Foury F, Dollé P, Cazzalini O, Koenig M. Studies of human, mouse and yeast homologues indicate a mitochondrial function for frataxin. Nat Genet. 1997;16(4):345-51. http://dx.doi. org/10.1038/ng0897-345. PMid:9241270.
- 4. Delatycki MB, Williamson R, Forrest SM. Friedreich ataxia: An overview. J Med Genet. 2000;37(1):1-8. http://dx.doi. org/10.1136/jmg.37.1.1. PMid:10633128.
- 5. Emond M, Lepage G, Vanasse M, Pandolfo M. Increased levels of plasma malondialdehyde in Friedreich ataxia. Neurology. 2000;55(11):1752-3. http://dx.doi. org/10.1212/WNL.55.11.1752. PMid:11113241.
- Schulz TJ, Thierbach R, Voigt A, et al. Induction of oxidative metabolism by mitochondrial frataxin inhibits cancer growth: Otto Warburg revisited. J Biol Chem. 2006;281(2):977-81. http://dx.doi.org/10.1074/jbc. M511064200. PMid:16263703.
- 7. Corben LA, Lynch D, Pandolfo M, Schulz JB, Delatycki MB. Consensus clinical management guidelines for Friedreich ataxia. Orphanet J Rare Dis. 2014;9(1):184. http://dx.doi. org/10.1186/s13023-014-0184-7. PMid:25928624.
- Dürr A, Cossee M, Agid Y, et al. Clinical and genetic abnormalities in patients with Friedreich's ataxia. N Engl J Med. 1996;335(16):1169-75. http://dx.doi.org/10.1056/ NEJM199610173351601. PMid:8815938.
- 9. Payne RM, Wagner GR. Cardiomyopathy in Friedreich ataxia: clinical findings and research. J Child Neurol. 2012;27(9):1179-86. http://dx.doi. org/10.1177/0883073812448535. PMid:22764179.
- Geoffroy G, Barbeau A, Breton G, et al. Clinical description and roentgenologic evaluation of patients with Friedreich's ataxia. Can J Neurol Sci. 1976;3(4):279-86. http://dx.doi.org/10.1017/S0317167100025464. PMid:1087179.
- Filla A, De Michele G, Coppola G, et al. Accuracy of clinical diagnostic criteria for Friedreich's ataxia. Mov Disord. 2000;15(6):1255-8. http://dx.doi.org/10.1002/1531-8257(200011)15:6<1255::AID-MDS1031>3.0.CO;2-C. PMid:11104216.
- de la Grandmaison GL, Clairand I, Durigon M. Organ weights in 684 adult autopsies: new tables for a Caucasoid population. Forensic Sci Int. 2001;119(2):149-54. http://dx.doi.org/10.1016/S0379-0738(00)00401-1. PMid:11376980.
- Bogliolo L, Brasileiro FG. Bogliolo Patologia. 7<sup>a</sup> ed Rio de Janeiro: Guanabara Koogan; 2006.

- 14. Delatycki MB, Corben LA. Clinical features of Friedreich ataxia. J Child Neurol. 2012;27(9):1133-7. http://dx.doi. org/10.1177/0883073812448230. PMid:22752493.
- 15. Pandolfo M. Friedreich ataxia: the clinical picture. J Neurol. 2009;256(S1, Suppl 1):3-8. http://dx.doi.org/10.1007/ s00415-009-1002-3. PMid:19283344.
- Santos R, Lefevre S, Sliwa D, Seguin A, Camadro JM, Lesuisse E. Friedreich ataxia: Molecular mechanisms, redox considerations, and therapeutic opportunities. Antioxid Redox Signal. 2010;13(5):651-90. http://dx.doi. org/10.1089/ars.2009.3015. PMid:20156111.
- 17. Reetz K, Dogan I, Costa AS, et al. Biological and clinical characteristics of the European Friedreich's Ataxia Consortium for Translational Studies (EFACTS) cohort: A cross-sectional analysis of baseline data. Lancet Neurol. 2015;14(2):174-82. http://dx.doi.org/10.1016/S1474-4422(14)70321-7. PMid:25566998.
- Parkinson MH, Boesch S, Nachbauer W, Mariotti C, Giunti P. Clinical features of Friedreich's ataxia: classical and atypical phenotypes. J Neurochem. 2013;126(Suppl 1):103-17. http://dx.doi.org/10.1111/ jnc.12317. PMid:23859346.
- Tsou AY, Paulsen EK, Lagedrost SJ, et al. Mortality in Friedreich ataxia. J Neurol Sci. 2011;307(1-2):46-9. http:// dx.doi.org/10.1016/j.jns.2011.05.023. PMid:21652007.
- De Michele G, Perrone F, Filla A, et al. Age of onset, sex, and cardiomyopathy as predictors of disability and survival in Friedreich's disease: A retrospective study on 119 patients. Neurology. 1996;47(5):1260-4. http:// dx.doi.org/10.1212/WNL.47.5.1260. PMid:8909440.
- 21. Weidemann F, Rummey C, Bijnens B, et al. The heart in Friedreich ataxia: definition of cardiomyopathy, disease severity, and correlation with neurological symptoms. Circulation. 2012;125(13):1626-34. http://dx.doi. org/11.1161/CIRCULATIONAHA.111.059477.
- 22. Koeppen AH. Friedreich's ataxia: pathology, pathogenesis, and molecular genetics. J Neurol Sci. 2011;303(1–2):1-12. http://dx.doi.org/10.1016/j.jns.2011.01.010. PMid:21315377.

- 23. Weidemann F, Störk S, Liu D, et al. Cardiomyopathy of Friedreich ataxia. J Neurochem. 2013;126(Suppl 1):88-93. http://dx.doi.org/10.1111/jnc.12217. PMid:23859344.
- 24. Gonzalez-Cabo P, Palau F. Mitochondrial pathophysiology in Friedreich's ataxia. J Neurochem. 2013;1(Suppl 1):53-64. http://dx.doi.org/10.1111/jnc.12303. PMid:23859341.
- 25. Puccio H, Koenig M. Recent advances in the molecular pathogenesis of Friedreich ataxia. Hum Mol Genet. 2000;9(6):887-92. http://dx.doi.org/10.1093/ hmg/9.6.887. PMid:10767311.
- Llorens JV, Soriano S, Calap-Quintana P, Gonzalez-Cabo P, Moltó MD. The role of iron in Friedreich's ataxia: Insights from studies in human tissues and cellular and animal models. Front Neurosci. 2019;13:75. http://dx.doi. org/10.3389/fnins.2019.00075. PMid:30833885.
- 27. Bradley JL, Blake JC, Chamberlain S, Thomas PK, Cooper JM, Schapira AH. Clinical, biochemical and molecular genetic correlations in Friedreich's ataxia. Hum Mol Genet. 2000;9(2):275-82. http://dx.doi.org/10.1093/ hmg/9.2.275. PMid:10607838.
- Pandolfo M, Pastore A. The pathogenesis of Friedreich ataxia and the structure and function of frataxin. J Neurol. 2009;256(S1, Suppl.):9-17. http://dx.doi.org/10.1007/ s00415-009-1003-2. PMid:19283345.
- 29. Babcock M, de Silva D, Oaks R, et al. Regulation of mitochondrial iron accumulation by Yfh1p, a putative homolog of frataxin. Science. 1997;276(5319):1709-12. http://dx.doi.org/10.1126/science.276.5319.1709. PMid:9180083.
- Koeppen AH, Mazurkiewicz JE. Friedreich ataxia: neuropathology revised. J Neuropathol Exp Neurol. 2013;72(2):78-90. http://dx.doi.org/10.1097/ NEN.0b013e31827e5762. PMid:23334592.
- 31. Schulz JB, Boesch S, Burk K, et al. Diagnosis and treatment of Friedreich ataxia: a European perspective. Nat Rev Neurol. 2009;5(4):222-34. http://dx.doi.org/10.1038/ nrneurol.2009.26. PMid:19347027.

This study carried out at Irmandade da Santa Casa de Misericórdia de São Paulo, São Paulo, SP, Brazil.

**Author contributions:** The manuscript was collectively produced, reviewed, and approved by all authors. Rafael Tuzino Leite Neves Maffei, Giulio de los Santos Fortuna, Luca Campolino Rosso and Pedro Dragone Pires designed and wrote the manuscript. Ivan Rondelli coordinated and supervised the study and was responsible for the anatomic pathological diagnosis

**Ethics statement:** The manuscript was approved by the Institutional Ethics Committee, under the number CAAE: 95623118.0.0000.5479

**Conflict of interest:** The authors have no conflict of interest to declare.

Financial support: The authors declare that no financial support was received.

**Submitted on:** January 12<sup>th</sup>, 2020 **Accepted on:** June 28<sup>th</sup>, 2020

#### Correspondence

Rafael Tuzino Leite Neves Maffei Faculdade de Ciências Médicas da Santa Casa de São Paulo, Department of Pathology Rua Dr. Cesário Mota Júnior, 112 - Vila Buarque, 01221-020, São Paulo, SP, Brasil Phone: +55 (11) 9 9360-6672 rafamaffei97@hotmail.com