ORIGINAL PAPER



Hemophagocytic lymphohistiocytosis diagnosed by bone marrow trephine biopsy in living post-COVID-19 patients: case report and mini-review

Maria Ioannou¹ · Konstantina Zacharouli¹ · Sotirios G. Doukas^{2,3} · Michael D. Diamantidis⁴ · Vaya Tsangari¹ · Konstantinos Karakousis⁵ · George K. Koukoulis¹ · Dimitra P. Vageli¹

Received: 1 March 2022 / Accepted: 31 May 2022 / Published online: 14 June 2022 © The Author(s), under exclusive licence to Springer Nature B.V. 2022

Abstract

Hemophagocytic lymphohistiocytosis (HLH) constitutes a life-threatening inflammatory syndrome. Postmortem histological findings of bone marrow (BM) from COVID-19 patients showed histiocytosis and hemophagocytosis and supported the hypothesis that secondary HLH (sHLH) may be triggered by SARS-CoV-2 infection. However, there are a limited number of sHLH cases in which trephine has been performed in living post-COVID-19 patients. Here we present a recent case and a mini-review of sHLH diagnosed by trephine biopsy in living patients after COVID-19. An 81-year-old man with a past medical history of hypertension, diabetes, ischemic stroke, was referred to the hospital to evaluate leukocytosis, pyuria, and elevation of inflammatory markers four weeks after recovering from COVID-19. Computed tomography of the abdomen did not reveal focal signs of infection or hepatosplenomegaly. The patient received intravenous meropenem and two packed red blood cell units. Leukocytes and C-reactive protein were gradually decreased. A BM biopsy was performed and the patient was discharged on cefixime. BM smear revealed severe anemia, lymphopenia, and dysplastic morphologic findings of erythroblasts, neutrophils, and megakaryocytes. Trephine biopsy revealed hypercellular marrow dyserythropoiesis, plasmacytosis, lymphocytosis, histiocytosis, hemophagocytosis, and the absence of granulomas or carcinoma. Immunohistochemistry documented a mixed population of T lymphocytes (CD3+) and B lymphocytes (CD20+). Strong positivity for CD68 confirmed histiocytosis. CD138 κ , λ staining proved polyclonal plasmacytosis. Perl's staining showed excess hemosiderin deposits. Based on our findings, we document sHLH in trephine BM biopsy of a living post-COVID-19 patient and persistent leukocytosis, underscoring the diagnostic value of trephine biopsy in preventing life-threatening conditions such as COVID-19.

Keywords Hemophagocytic lymphohistiocytosis · Post COVID-19 · Bone marrow biopsy · Trephine biopsy · Living patient · SARS-CoV-2

Dimitra P. Vageli dimitra.vangeli@gmail.com; vagelidim@uth.gr

¹ Department of Pathology, Faculty of Medicine, Medical School, School of Health Sciences, University of Thessaly, Biopolis, 41500 Larissa, Greece

- ² Department of Toxicology Department of Forensic Sciences and Laboratory of Toxicology, Medical School, University of Crete, 71003 Heraklion, Greece
- ³ Department of Medicine, Rutgers/Saint Peter's University Hospital, 08901 New Brunswick, NJ, USA
- ⁴ Thalassemia and Sickle Cell Disease Unit, Department of Hematology, General Hospital of Larissa, Larissa, Greece
- ⁵ First Department of Internal Medicine, General Hospital of Larissa, Larissa, Greece

Introduction

Hemophagocytic lymphohistiocytosis (HLH) is a potentially life-threatening syndrome characterized by the dysregulated activity of cytotoxic T lymphocytes and natural killer (NK) cells (Al-Samkari and Berliner 2018). HLH was first reported in 1939 by Scott & Robb-Smith (Scott and Robb-Smith 1939), who described a child as having a neoplastic histiocytic disorder. The disorder was first recognized as familial by Farquhar & Claireaux (Farquhar and Claireaux 1952).

HLH includes two types that can be difficult to distinguish one from the other: A primary type that occurs due to genetic disorders and a secondary type (sHLH) triggered by various infections, autoimmune diseases, or malignancy (Scott and Robb-Smith 1939; Ramos-Casals et al. 2014). In primary HLH, several different genetic defects, such as mutations in PRF1 or UNC13D, can lead to an impaired NK/ T cytotoxicity (Usmani et al. 2013; Janka 2012). A number of external factors can lead to NK/T cell defection and excessive inflammation, causing sHLH, such as infections, malignancies, rheumatological diseases, or autoimmune/immunodeficiency conditions (Usmani et al. 2013; Dropulic and Cohen 2011; Han et al. 2017).

Malignancies are considered to be the most common factor in the development of sHLH in adults (approximately 45% of cases) and a secondary cause of sHLH in children (about 8% of cases) (Allen and McClain 2015). These patients may develop sHLH due to immune activation by tumor cells or due to loss of inhibitory immune function due to disease or bone marrow (BM) dysfunction caused by treatment (Campo and Berliner 2015). Viral agents are another cause of sHLH. The most common causes of sHLH-related infection include Epstein-Barr virus (EBV) and herpes simplex virus (HSV). In particular, Epstein-Bar Virus (EBV) is the most common infectious agent leading to disease through the proliferation and hyperactivity of EBV-infected T lymphocytes (Smith et al. 2014). However, other viruses, such as influenza, cytomegalovirus, adenovirus, hepatitis A, parvovirus B19, rotavirus, syncytial virus, and pathogens, such as bacteria and fungi and parasites, can cause sHLH (Ramos-Casals et al. 2014; Dropulic and Cohen 2011; Apodaca et al. 2018; Barba et al. 2015; Otrock and Eby 2015; Zhao et al. 2019; Lerolle et al. 2016; Henter et al. 2006; Esteban et al. 2017).

sHLH is characterized by activation of lymphocytes and macrophages with consequent immoderate immune response, cytokine storm, and hemophagocytosis, leading to multiorgan failure, overlapping with cytokine release syndrome and macrophage activation syndrome (MAS), the latter has clinical and laboratory features similar to primary genetic HLH (Usmani et al. 2013; Karakike and Giamarellos-Bourboulis 2019; Kumar et al. 2017; Lee et al. 2014; Schram and Berliner 2015). Patients with sHLH are often severely ill and may progress rapidly to a clinical picture resembling septic shock, with approximately 50% of cases presenting with respiratory symptoms (Lerolle et al. 2016).

Although the diagnosis of sHLH is based on clinical and laboratory criteria derived from primary HLH (HLH 2004 criteria) (Henter et al. 2007), in 2014, Fardet et al., presented a new rating for sHLH called HScore (Fardet et al. 2014). This score is based on nine parameters, including the presence of immunosuppression, fever, hepatosplenomegaly, high levels of triglycerides, ferritin, liver enzymes, and fibrinogen, as well as the development of cytopenia and hemophagocytosis in BM aspiration. The creators of the score found an optimal threshold (HScore of 169), which corresponds to a sensitivity of 93% and a specificity of 86% (Fardet et al. 2014).

Recent studies show that the cytokine storm induced by severe acute respiratory syndrome coronavirus 2 (SARS-CoV-2) infection has significant similarities to clinical and laboratory findings of sHLH (Kim et al. 2021; Meng et al. 2021; Mehta et al. 2020; Tsatsakis et al. 2020; Stancioiu et al. 2020; Kostoff et al. 2022). SARS-CoV-2 belongs to the family of Coronaviridae and causes COVID-19 disease, which is a respiratory illness (Tsatsakis et al. 2020; Wang et al. 2020; Wu and McGoogan 2020). SARS-CoV-2 attaches to the angiotensin-converting enzyme 2 (ACE2) receptor that is highly expressed in lung epithelial cells, as well as in other tissues, and thus enters the cells (Zou et al. 2020; Stancioiu et al. 2020). Specifically, spike protein S is responsible for the attachment to the ACE2 receptor (Hoffmann et al. 2020). Protein S employs host cell transmembrane protease serine 2 (TMPRSS2) that cleavage ACE2, promoting SARS-CoV-2 fusion with the epithelial cell (Hoffmann et al. 2020). SARS-CoV-2 infection triggers an excessive immune response known as a cytokine storm in cases of severe COVID-19 Feng et al. 2020; Tsatsakis et al. 2020;. Hu et al. 2020). The cytokine storm, which is characterized by high expression of IL-6 and TNF- α , is considered to be the main cause of disease severity and death in COVID-19 (Mehta et al. 2020) and is related to high levels of circulating cytokines, severe lymphopenia, thrombosis, and massive mononuclear cell infiltration in multiple organs (Merad et al. 2020). Hirano and Murakami 2020, proposed a potential mechanism of the cytokine storm caused by the angiotensin 2 (AngII) / NF-kB pathway, which can lead to pleiotropic effects on acquired and innate immune cells, resulting in cytokine storms (Moore and June 2020). It is considered that the impaired acquired immune responses and uncontrolled inflammatory innate responses to SARS-CoV-2 may cause cytokine storms.

Although COVID-19-related cytokine storm has been associated with the development of sHLH since the onset of the pandemic (England et al. 2021), little is known about the clinical manifestations of sHLH that develop after a patient recovers from SARS-CoV-2 infection England et al. 2021; Naous et al. 2021; Naqvi and Bhutta 2021; Sangha et al. 2021; Kayaaslant al. e 2021; Kalita et al. 2021; Michaelis et al. 2021; Núñez-Torrón et al. 2021; Wiseman et al. 2021). The majority of studies on histological findings of BM in patients with COVID-19 are postmortem (Núñez-Torrón et al. 2021; Prilutskiy et al. 2020; Swoboda et al. 2021; Prieto-Pérez et al. 2020; Bryce et al. 2021). However, there are a limited number of cases in the English literature in which sHLH was documented by trephine BM biopsy in living patients with COVID-19 (Prieto-Pérez et al. 2020; Harris et al. 2021) and especially after COVID-19 (Dandu 2021). Here, we present a case of HLH based on histological and immunohistochemical findings from trephine BM biopsy in a living patient after COVID-19, with persistent leukocytosis. We also include a mini-review of BM sHLH observations in post-COVID-19 living patients.

Case report

An 81-year-old man with a medical history included hypertension, diabetes, ischemic stroke (Table 1) who was recently admitted and treated for COVID-19, was referred to a hospital physician (General Hospital of Larissa) four weeks following his recovery, due to persistent leukocytosis, pyuria, and elevation of inflammatory markers such as C-reactive protein (CRP) (Table 1). The patient had a fever (temperature > 38.4 °C). Ferritin was within normal range. Peripheral blood cell counts revealed mild anemia (hemoglobin 7.2 g/dl), increased white cell count $(44 \times 10^3/\mu l)$, and elevated CRP levels (193 mg/L) (Table 1). The liver function tests were: aspartate aminotransferase (AST) 14 IU/l, alanine aminotransferase (ALT) 13 IU/l, gamma-glutamyl transpeptidase (yGT) 18 IU/l and lactate dehydrogenase (LDH) 397 mg/dl (Table 1). The fibrinogen was 661 mg/dl (Table 1). Urinalysis showed bacteriuria. Peripheral blood smear showed hypochromic anisocytosis, dimorphic blood cell population, dysplastic neutrophils nuclei with partial lack granulation, and some neutrophils with increased toxic granulation (Table 1). The imaging investigation, which included abdominal ultrasound and chest computed tomography (CT) scan, showed a fracture of the left sciatic branch and a fracture of the fifth lumbar vertebra (Table 1), but no source of infection or hepatosplenomegaly (Table 1).

The differential diagnosis included both a severe infection and a hematologic malignancy. Intravenous administration of meropenem and colistin was initiated due to suspected disease, and two units of packed red blood cells were given for severe anemia. Leukocytes and CRP were gradually decreased and the patient was discharged after five days. Before discharge, the leukocytes count was 9.5×10^{-3} /µl, while CRP was 66 mg/l, still not within the normal range. The patient was prescribed cefixime. Prior to discharge, BM aspiration and trephine biopsy samples were sent for evaluation.

Flow cytometry immunophenotyping was performed in BM and showed hypercellular marrow with myeloid hyperplasia, left-shifted myeloid lineage, and immature myeloid cells (Table 2). Microscopic examination of the BM smear revealed severe anemia, lymphopenia, and dysplastic

 Table 1
 Patient's comorbidities, laboratory, imaging, and peripheral blood smear findings

Comorbidities	Laboratory findings		Imagin	Peripheral blood smear	
Hypertension	НЪ	7.2 gr/dl	Upper and lower abdo- men CT	No hepa- tospleno- megaly Fracture of left sciatic branch Fracture of the fifth lumbar vertebra	Hypochro- mic aniso- cytosis
Diabetes	WBC	44×10^{3} /µl	Chest CT	No signs of infection	Dimorphic blood cell population
Ischemic stroke	PLT	437 K/ μl			Dysplastic neutrophils nuclei with partial lack of granulation
	Tri- glyc- erides	109 mg/ dl			Neutro- phils with increased to toxic granula- tion.
	AST	14 IU/l			
	ALT	13 IU/l			
	γ-GT	18 IU/l			
	LDH	397 mg/ dl			
	CRP FIB	193 mg/l 661 mg/			

phy; PLT, platelets; AST, aspartate aminotransferase; ALT, Alanine aminotransferase; γ -GT, gamma-glutamyl transpeptidase; LDH, lactate dehydrogenase; CRP, C-reactive protein; FIB, Fibrinogen.

morphologic findings of erythroblasts, neutrophils, and megakaryocytes (Table 2).

The BM biopsy was sent to the University Hospital of Larissa in the Department of Pathology. Histological examination showed hypercellular marrow with the adipocytes occupying 40% of marrow spaces and thin trabeculae indicating osteoporosis (Table 2). Hematoxylin and eosin

Table 2 Bone marrow (BM) findings

BM	Anemia	Lymphopenia	Dysplastic m	orphologic
smear			findings of erythro-	
			blasts, neutro megakaryoc	1 /
BM	Polyclonal	Lymphocytosis	Histiocy-	Dysplastic
trephine	plasmatocytosis	(mixed popula-	tosis with	changes in
		tion of T- and	phagocytosis	all three
		B-lymphocytes)	of red blood	hemopoietic
			cells	lineages

(H&E) staining also revealed dyserythropoiesiss, plasmacytosis, lymphocytosis, histiocytosis, and absence of granulomas or carcinoma (Fig. 1, a). Another significant finding was the phagocytosis of red blood cells (Fig. 1, b). Immunohistochemistry revealed a mixed population of T lymphocytes (CD3+) (polyclonal, 1:300 DAKO, Dako Autostainer Link 48 +) (Fig. 1, c) and B lymphocytes (CD20+) (clone L26, 1:200, DAKO, Dako Autostainer Link 48 +) (Fig. 1, d). At the same time, histiocytosis was confirmed by strong positivity for CD68 (clone PG-M1, 1:100, DAKO, Dako Autostainer Link 48 +) (Fig. 1, e). CD138 (clone MI15, 1:100, DAKO, Dako Autostainer Link 48+), κ (polyclonal, 1:30000, DAKO, Dako Autostainer Link 48+), and λ (polyclonal, 1:30000, DAKO, Dako Autostainer Link 48+) stains showed that plasmacytosis was polyclonal (Fig. 1, f). In

Fig. 1 Histological and immunohistochemical (IHC) findings in BM trephine biopsy from a living post-COVID-19 patient. (a) Histology shows trilineage haemopoiesis with dyserythropoiesis (in circle) and dysgranulopoiesis (arrow). A few histiocytes with cytoplasmic debris are also observed; X40; (H&E: hematoxylin and eosin staining). (b) Phagocytosis of red blood cells is shown (arrow) X40 and 80X; (H&E staining). (c) CD20 positive B lymphocytes are demonstrated (immunohistochemical staining; X20); (d) CD3 positive T lymphocytes are displayed (immunohistochemical staining; X20). (e) CD68 positive histiocytes are displayed (immunohistochemical staining; X40). (f) CD138 positive plasma cells are shown (immunohistochemical staining; X20). (g) Perl's histochemical staining shows the excess of iron in the background (blue reaction; X20)

addition, Perl's histochemical stain also showed excess hemosiderin deposits (Fig. 1, g). The histopathological diagnosis was dyshematopoiesis with excessive lymphohistiocytosis. Based on the above data, sHLH was diagnosed on trephine BM biopsy.

Discussion

HLH can lead to a cytokine storm that may lead to multiple organ failure and mortality, ranging from 20.4 to 88% depending on the condition and the underlying disease, including malignancies, infections, and autoimmune disorders (Hayden et al. 2016). According to Meng et al., (Meng et al. 2021) and Yang et al., (Yang et al. 2021),

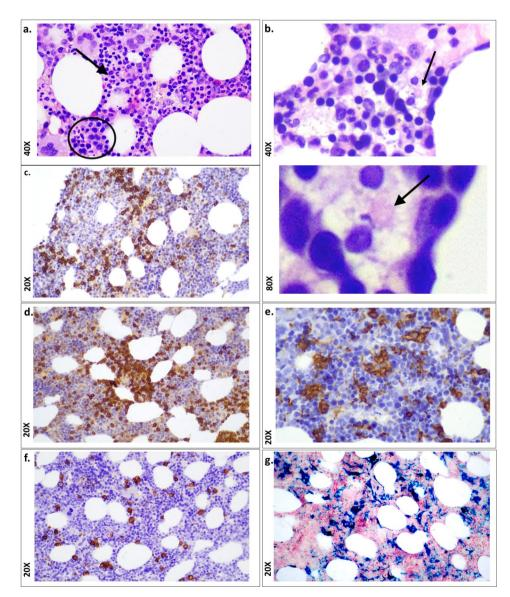

COVID-19-associated sHLH is responsible for increased mortality. Thus, accurate diagnosis of sHLH can be vital for the early treatment of life-threatening conditions such as COVID-19. Here, we present a case of sHLH diagnosed by trephine BM biopsy in a living patient with resolved COVID-19.

The diagnosis of sHLH has been previously described in COVID-19 (Núñez-Torrón et al. 2021; Harris et al. 2021; Swoboda et al. 2021; Meazza Prina et al. 2021; Bryce et al. 2021; Prilutskiy et al. 2020; Debliquis et al. 2020; Prieto-Pérez et al. 2020; Tholin et al. 2020; Labro et al. 2020; Lima et al. 2020) and especially in patients after COVID-19 (Michaelis et al. 2021; Naqvi and Bhutta 2021; Sangha et al. 2021; Dandu 2021; Naous et al. 2021; Kalita et al. 2021; Kayaaslan et al. 2021; Wiseman et al. 2021) (Table 3). Nalbandian et al., defined post-acute COVID-19 syndrome as persistent symptoms and/or delayed or longterm complications of SARS-CoV-2 infection beyond four weeks after the onset of symptoms (Nalbandian et al. 2021). Post-COVID-19 syndrome has been attributed to excessive cytokine release, such as IL-6 (Tanaka et al. 2018). However, clinical, laboratory, and morphological findings appear controversial in patients recovering from COVID-19 (Bhattacharjee et al. 2020). Table 3 shows current and previous cases of sHLH described after recovery from COVID-19, based on BM findings in living patients (Naous et al. 2021; Naqvi and Bhutta 2021; Sangha et al. 2021; Kayaaslan et al. 2021; Kalita et al. 2021; Michaelis et al. 2021; Núñez-Torrón et al. 2021; Wiseman et al. 2021; Swoboda et al. 2021; Debliquis et al. 2020; Prieto-Pérez et al. 2020; Dandu 2021; Harris et al. 2021). Kayaaslan et al., showed that some patients may develop hemophagocytosis in the late COVID-19 period, even when recovering (Kayaaslan et al. 2021). Kayaaslan et al., suggested that post-COVID-19-associated sHLH was associated with significant mortality and that BM aspiration/biopsy should be performed in patients with suspected HLH, especially in patients on the margins of diagnosis (Kayaaslan et al. 2021). Wiseman et al., also described a case of sHLH developed in post-acute COVID-19 syndrome, based on the findings of hemophagocytosis from BM aspirates (Wiseman et al. 2021). In particular, Wiseman D et al., showed a delayed immune response against SARS-CoV-2. They suggested that BM aspiration and/or biopsy should be carried out promptly to confirm the diagnosis and start appropriate treatment for HLH in patients who have recovered from COVID-19. Kalita et al., described two cases of an adult and a toddler after COVID-19 (Kalita et al. 2021). Notably, they showed that the toddler had a high HScore and hemophagocytosis in BM aspiration, similar to the adult patient.

Although, several studies have linked high HScore levels to increased mortality in patients with COVID-19 (Mehta et al. 2020; Bordbar et al. 2021), in most cases there is a lack of COVID-19-associated sHLH criteria, such as high fever, cytopenia, and signs of abnormalities through CT scan imaging analysis. However, morphological findings such as BM aspirate may support the diagnosis of sHLH (Tholin et al. 2020). It is worth mentioning that, Michaelis et al., showed hemophagocytosis in BM aspirations of a post-COVID-19 female patient, five weeks after her initial diagnosis of SARS-CoV-2 infection, although no clinical or laboratory findings were found for sHLH (Michaelis et al. 2021) (Table 3). Although our clinical and laboratory data resulted in low HScore, BM smear and biopsy supported sHLH in a living patient after COVID-19.

There are a limited number of cases in the English literature in which trephine biopsy was performed in living patients with COVID-19 (Harris et al. 2021; Prieto-Pérez et al. 2020), and especially after COVID-19 (Dandu et al. 2021) (Table 3). Dandu et al., reported the cases of thirteen COVID-19 patients with severe respiratory distress even after the infection had resolved (Dandu et al. 2021). Only five of them had HScore over 169, but all had hemophagocytosis in BM biopsies. Prieto-Pérez et al., examined bone marrow biopsies from three living post-COVID-19 patients who met the criteria for sHLH diagnosis. Bone marrow examination in these living patients confirmed sHLH with severe erythrophagocytosis (Prieto-Pérez et al. 2020) (Table 3). In a recent study by Harris CK et al., BM was examined in 20 autopsies and in two living patients with COVID-19, with HScore ranging from 35 to 269 (Harris et al. 2021) (Table 3). The BM of the two living patients showed maturation of trilineage hematopoiesis, including a few hemophagocytic histiocytes. In our study, BM biopsy histology showed dyshematopoiesis with excessive lymphohistiocytosis, and hemophagocytosis (Fig. 1). Also, immunohistochemistry revealed T-lymphocytes and B lymphocytes, indicated by the presence of CD3+and CD20+cells, respectively, polyclonal plasmacytes, as suggested by the presence of CD138+cells and polytypic for kappa and lambda light chains, and histiocytes, as confirmed by the presence of CD68+cells (Fig. 1). All these findings suggest persistent BM inflammation one month after the resolution of COVID-19 and are suggestive of a sHLH.

The clinical features of COVID-19 can vary from asymptomatic or mild symptoms to severe pneumonia (Mizumoto et al. 2020; Yang et al. 2020). Laboratory findings, such as highly elevated CRP and hyperferritinemia, are critical parameters for the diagnosis of sHLH and are often elevated even after COVID-19 resolution (Colafrancesco et al. 2014; Rosário et al. 2013; Sharif et al. 2018). However, the laboratory findings in our case did not show signs of hyperferritinemia with documented high CRP levels (193 mg/L), which remained at non-normal levels after the patient

t VID- ents	of	nber eased ents	Number of alive patients	HScore / *HScore range	BM aspirate	BM biopsy	BM autopsy	
	Current case	0	1	92	Hemophagocytosis	Dyshematopoiesis, histiocytosis hemophagocytosis	N/A	
	Michaelis S, et al.	0	1	N/A	Hemophagocytosis, megakaryocytic hypocellularity	N/A	N/A	
	Naqvi WA, et al.	0	1	N/A	Hemophagocytosis	N/A	N/A	
	Sangha G, et al.	0	1	191	Hemophagocytosis, hypocellular marrow	N/A	N/A	
	Dandu H, et al.	0	13	*138–198	Hemophagocy- tosis, histiocytic hyperplasia	Hemophagocy- tosis, histiocytic hyperplasia	N/A	
	Naous E, et al.	0	^a 1	205	Hemophagocytosis	N/A	N/A	
	Kalita P, et al.	0	2	*213–239	Hemophagocytosis	N/A	N/A	
	Kayaaslan BU, et al.	0	1	209	Hemophagocytosis	N/A	N/A	
	Wiseman D, et al.	0	1	197	Hemophagocytosis	N/A	N/A	
	Dewaele K, et al.	0	1	N/A	Hemophagocyto- sis and erythroid hyperplasia	N/A	N/A	
VID-	Harris CK, et al.	^a 20	0	*35–269	N/A	N/A	Hemophagocytic histiocytosis	
tients		0	2	^b 19	N/A	^c Left-shifted myelopoi- esis but no apparent hemophagocytosis; ^d Few hemophago- cytic histiocytes	N/A	
	Swoboda J, et al.	15	0	19–191	N/A	N/A	Hemophagocytosis	
	Meazza Prina M, et al.	0	1	269	No aspects of hemophagocytosis	No aspects of hemophagocytosis	N/A	
	Núñez-Tor- rón C, et al.	16	0	*54–304	N/A	N/A	Hemophagocytosis	
	Bryce C, et al.	^e 100	0	N/A	N/A	N/A	Hemophagocytosis (8/11) Left shift granulopoiesis (4/11) Decreased erythroid precursors (1/11) Decreased megakaryocytes (1/11)	
	Prieto-Pérez L, et al.	^f 33	0	N/A	N/A	N/A	Hypercellular marrow, ^g hemophagocytosis	
		0	3	N/A	N/A	Hypercel- lular marrow, hemophagocytosis	N/A	
	Debliquis A, et al.	0	3	35, 84, 207	Hemophagocytosis	N/A	N/A	
	Tholin B, et al.	0	1	*221–230	Hemophagocytosis	N/A	N/A	
	Labro G, et al.	0	^h 6	*35–207	Hemophagocytosis	N/A	N/A	
	Prilutskiy A, et al.	ⁱ 4	0	*96–217	N/A	N/A	Left-shifted myeloid hyperplasia, hist cytic hyperplasia, NO hemophagocyte	

Table 3 Bone marrow (BM) findings and HScore in post-COVID-19/COVID-19 patients, mini literature review

Post COVID- 19 patients	Author Number of deceased patients Current case 0 Michaelis S, 0 et al.		of alive *HScor red patients range		1	BM biopsy	BM autopsy		
) 1	92	Hemophagocytosis	Dyshematopoiesis, histiocytosis hemophagocytosis	N/A	
				1	N/A	Hemophagocytosis, megakaryocytic hypocellularity	N/A	N/A	
	Naqvi WA et al.	۹,	0	1	N/A	Hemophagocytosis	N/A	N/A	
	Sangha G,0et al.0Dandu H,0et al.0Naous E,0et al.0Kalita P,0et al.0			*138–198	Hemophagocytosis, hypocellular marrow Hemophagocy- tosis, histiocytic hyperplasia	N/A Hemophagocy- tosis, histiocytic hyperplasia	N/A N/A		
								0	^a 1
				0	2	*213–239	Hemophagocytosis	N/A	N/A
			Kayaaslaı BU, et al.		0	1	209	Hemophagocytosis	N/A
	Wiseman D, et al. Dewaele K, et al.		0	1	197	Hemophagocytosis	N/A	N/A	
			0	1	N/A	Hemophagocyto- sis and erythroid hyperplasia	N/A	N/A	
	Lima R, e	et al.	0	^j 1	N/A	Increased number of activated macrophage with prominent hemo phagocytosis of hema topoietic elements	-	N/A	

Table 3 (continued)

^aBM sample in 19 out of 20 patients; ^bHScore evaluated in 1 out of 2 alive patients; ^cThe patient with Hscore 19; ^dThe patient with no Hscore; ^eBM autopsy on 11 out of 100 patients; ^fBM autopsy on 17 out of 33 patients; ^gHemophagocytosis in 16/17 BM autopsies; ^hNumber of patients were alive at the time of BM examination (4 of them died during hospitalization); ⁱBM autopsy on 2 out of 4 patients; ^jThe patient was alive at the time of BM examination but died during hospitalization; N/A: not applicable

recovered from COVID-19 (66 mg/L), supporting the diagnosis of post-COVID-19 sHLH. In addition, coagulopathy has been described in up to 60% of cases with sHLH (Valade et al. 2015). When coagulopathy and abnormal liver are evident in SaRS-CoV-2 infected patients, it may indicate that a subgroup of them has sHLH (Wu et al. 2020). Elevated fibrinogen levels (FIB) are often reported in coagulopathies and are therefore an additional diagnostic criterion for HLH (Yin et al. 2020; Jordan et al. 2019). The laboratory findings of our patient showed elevated levels of fibrinogen (661 mg/dl) that can reflect sHLH. In general, the presence of comorbidities, such as hypertension or diabetes, may result in severe complications in COVID-19 patients (Du et al. 2020). Our patient's comorbidities included hypertension and diabetes (Table 2), further supporting the development of sHLH due to SARS-CoV-2 infection.

Here, we present a rare case of sHLH, documented in a trephine BM biopsy in a living patient after SARS-CoV-2 infection, consistent with previous postmortem diagnosis of

sHLH in patients with COVID-19. Although limitations in this study may include non-evidence of hepatosplenomegaly or ferritin measurements resulting in low HScore, our histological and immunohistochemical findings from trephine BM biopsy strongly supported the diagnosis of post-COVID-19 sHLH. Based on our findings, we document sHLH in a trephine BM biopsy from a living patient with resolved COVID-19 and persistent leukocytosis, underscoring the diagnostic value of trephine biopsy in preventing life-threatening conditions such as COVID-19.

Acknowledgements Not applicable.

Authors' contributions MI, KZ, and DPV, were involved in conceiving and designing the study. KZ, VT, MDD, GK, KK, GK, and MI contributed to patient data collection. MI, KZ, VT and DPV confirmed the authenticity of all the raw data. DPV, SGD, KZ, VT, and MI contributed to the interpretation of data. KZ, DPV, VT, SGD and MI are involved in the preparation of the original draft. DPV, SGD, and MI, critically revised the manuscript. All authors have read and approved the final version of the manuscript. Funding No funding was received.

Data Availability The datasets used and/or analyzed during the current study are available from the corresponding author on reasonable request.

Declarations

Ethics approval and consent to participate The hospital to which the patient was admitted is a teaching hospital, and all patients signed a written consent for participation and publication of their associated data.

Patient consent for publication The patient provided oral and written approval for participation and publication of the information presented in the current study. All identifying information was removed.

Competing interests The authors declare that they have no competing interests.

References

- Al-Samkari H, Berliner N (2018) Hemophagocytic Lymphohistiocytosis (Review). Annu Rev Pathol 13:27–49. https://www.annualreviews.org/doi/10.1146/annurev-pathol-020117-043625
- Allen CE, McClain KL (2015) Pathophysiology and epidemiology of hemophagocytic lymphohistiocytosis (Review). Hematol Am Soc Hematol Educ Program 2015:177 – 82. https://doi.org/10.1016/j. hoc.2015.06.009
- Dropulic LK, Cohen JI (2011) Severe viral infections and primary immunodeficiencies (Review). Clin Infect Dis 73(9):e2705– e2712. https://doi.org/10.1093/cid/cir610
- Apodaca E et al (2018) Prognostic factors and outcomes in adults with secondary hemophagocytic lymphohistiocytosis: a single-center experience. Clin Lymphoma Myeloma Leuk 18(10):e373–e380. https://doi.org/10.1016/j.clml.2018.06.014
- Barba T et al (2015) Hemophagocytic lymphohistiocytosis in Intensive Care Unit: a 71-case strobe-compliant retrospective study. Med (Baltim) 94(51):e2318. doi: https://doi.org/10.1097/ MD.00000000002318
- Campo M, Berliner N (2015) Hemophagocytic lymphohistiocytosis in adults (Review). Hematol Oncol Clin North Am 29(5):915–925. https://doi.org/10.1016/j.hoc.2015.06.009
- Bhattacharjee S, Banerjee M, Pal R (2020) COVID-19 Associated Hemophagocytic Lymphohistiocytosis and Coagulopathy: Targeting the Duumvirate (Review). Indian Pediatr 57(9):827–833. https://doi.org/10.1007/s13312-020-1962-z
- Bordbar M et al (2021) Assessment of the HScore as a predictor of disease outcome in patients with COVID-19. BMC Pulm Med 21(1):338. https://doi.org/10.1186/s12890-021-01706-0
- Bryce C et al (2021) Pathophysiology of SARS-CoV-2: the Mount Sinai COVID-19 autopsy experience. Mod Pathol 34(8):1456– 1467. https://doi.org/10.1038/s41379-021-00793-y
- Colafrancesco S et al (2014) sCD163 in AOSD: a biomarker for macrophage activation related to hyperferritinemia. Immunol Res 60(2–3):177–183. https://doi.org/10.1007/s12026-014-8563-7
- Dandu H et al (2021) Hemophagocytic histiocytosis in severe SARS-CoV-2 infection: A bone marrow study. Int J Lab Hematol 43(6):1291–1301. https://doi.org/10.1111/ijlh.13619
- Debliquis A et al (2020) Haemophagocytosis in bone marrow aspirates in patients with COVID-19. Br J Haematol 190(2):e70–e73. https://doi.org/10.1111/bjh.16860

- Du Y et al (2020) Clinical features of 85 fatal cases of COVID-19 from Wuhan. A retrospective observational study. Am J Respir Crit Care Med 201(11):1372–1379. https://doi.org/10.1164/ rccm.202003-0543oc
- England JT et al (2021) Weathering the COVID-19 storm: lessons from hematologic cytokine syndromes (Review). Blood Rev 45:100707. https://doi.org/10.1016/j.blre.2020.100707
- Esteban YM et al (2017) An overview of hemophagocytic lymphohistiocytosis (Review). Pediatr Ann 46(8):e309–e313. https://doi. org/10.3928/19382359-20170717-01
- Fardet L et al (2014) Development and validation of the HScore, a score for the diagnosis of reactive hemophagocytic syndrome. Arthritis Rheumatol 66(9):2613–2620. https://doi.org/10.1002/art.38690
- Farquhar JW, Claireaux AE (1952) Familial haemophagocytic reticulosis. Arch Dis Child 27(136):519–525. https://doi.org/10.1136/ adc.27.136.519
- Feng Y et al (2020) COVID-19 with Different Severity: A Multi-center Study of Clinical Features. Am J Respir Crit Care Med 201(11):1380–1388. https://doi.org/10.1164/ rccm.202002-0445oc
- Han XC et al (2017) Cytokine profiles as novel diagnostic markers of Epstein-Barr virus–associated hemophagocytic lymphohistiocytosis in children. J Crit Care 39:72–77. https://doi.org/10.1016/j. jcrc.2017.02.018
- Harris CK et al (2021) Bone Marrow and Peripheral Blood Findings in Patients Infected by SARS-CoV-2. Am J Clin Pathol 155(5):627– 637. https://doi.org/10.1093/ajcp/aqaa274
- Hayden A et al (2016) Hemophagocytic syndromes (HPSs) including hemophagocytic lymphohistiocytosis (HLH) in adults: a systematic scoping review. (Review) Blood Rev 30(6):411–420. https:// doi.org/10.1016/j.blre.2016.05.001
- Henter JI et al (2006) Cytotoxic therapy for severe avian influenza A (H5N1) infection (Review). Lancet 367(9513):870–873. https:// doi.org/10.1016/S0140-6736(06)68232-9
- Henter JI et al (2007) HLH-2004: diagnostic and therapeutic guidelines for hemophagocytic lymphohistiocytosis. Pediatr Blood Cancer 48(2):124–131. https://doi.org/10.1002/pbc.21039
- Janka GE (2012) Familial and acquired hemophagocytic lymphohistiocytosis. (Review). Annu Rev Med 63:233–246. https://doi. org/10.1146/annurev-med-041610-134208
- Hirano T, Murakami M (2020) COVID-19: A New Virus, but a Familiar Receptor and Cytokine Release Syndrome. Immunity 52(5):731–733. https://doi.org/10.1016/j.immuni.2020.04.003
- Hoffmann M, Kleine-Weber H, Schroeder S et al (2020) SARS-CoV-2 Cell Entry Depends on ACE2 and TMPRSS2 and Is Blocked by a Clinically Proven Protease Inhibitor. Cell 181(2):271–280e8. https://doi.org/10.1016/j.cell.2020.02.052
- Hu B et al (2021) The cytokine storm and COVID-19. J Med Virol 93(1):250–256. https://doi.org/10.1002/jmv.26232
- Jordan MB et al (2019) Challenges in the diagnosis of hemophagocytic lymphohistiocytosis: recommendations from the North American Consortium for Histiocytosis (NACHO) (Review). Pediatr Blood Cancer 66(11):e27929. https://doi.org/10.1002/pbc.27929
- Kalita P et al (2021) Secondary Hemophagocytic Lymphohistiocytosis in Post-COVID-19 Patients: A Report of Two Cases. Cureus 13(8):e17328. https://doi.org/10.7759/cureus.17328
- Karakike E, Giamarellos-Bourboulis EJ (2019) Macrophage Activation-Like Syndrome: A Distinct Entity Leading to Early Death in Sepsis (Review). Front Immunol 10:55. https://doi.org/10.3389/ fimmu.2019.00055
- Kayaaslan BU et al (2021) A case of Hemophagocytic lymphohistiocytosis induced by COVID-19, and review of all cases reported in the literature. (Review). J Infect Dev Ctries 15(11):1607–1614. https://doi.org/10.3855/jidc.14829

- Kim JS et al (2021) Immunopathogenesis and treatment of cytokine storm in Covid-19 (Review). 11(1):316–329. Theranostics https:// doi.org/10.7150/thno.49713
- Kostoff RN et al (2022) Contributing factors common to COVID19 and gastrointestinal cancer. Oncol Rep 47(1):16. https://doi. org/10.3892/or.2021.8227
- Kumar B et al (2017) A personalized diagnostic and treatment approach for macrophage activation syndrome and secondary hemophagocytic lymphohistiocytosis in adults. J Clin Immunol 37(7):638–643. https://doi.org/10.1007/s10875-017-0439-x
- Labro G et al (2020) Macrophage Activation in COVID-19 Patients in Intensive Care Unit. Med Cases 11(7):211–214. https://doi. org/10.14740/jmc3520
- Lee DW et al (2014) Current concepts in the diagnosis and management of cytokine release syndrome. Blood 124(2):188–195. https://doi.org/10.1182/blood-2014-05-552729
- Lerolle N et al (2016) Diversity and combinations of infectious agents in 38 adults with an infection-triggered reactive haemophagocytic syndrome: a multicenter study. Clin Microbiol Infect 22(3):268. https://doi.org/10.1016/j.cmi.2015.11.018. .e1-8
- Lima R et al (2020) Hemophagocytic syndrome and COVID-19. Respir Med Case Rep 31:101162. https://doi.org/10.1016/j. rmcr.2020.101162
- Meazza Prina M et al (2021) Hemophagocytic syndrome secondary to SARS-Cov-2 infection: a case report. BMC Infect Dis 21(1):811. https://doi.org/10.1186/s12879-021-06532-7
- Meng M et al (2021) Risk factors for secondary hemophagocytic lymphohistiocytosis in severe coronavirus disease 2019 adult patients. BMC Infect Dis 21(1):398. https://doi.org/10.1186% 2Fs12879-021-06094-8
- Mehta P et al (2020) COVID-19: consider cytokine storm syndromes and immunosuppression. Lancet 395(10229):1033–1034. https:// doi.org/10.1016/S0140-6736(20)30628-0
- Merad M, Martin JC (2020) Pathological inflammation in patients with COVID-19: a key role for monocytes and macrophages. Nat Rev Immunol 20(6):355–362. https://doi.org/10.1038/ s41577-020-0331-4
- Michaelis S et al (2021) Concomitant immune thrombocytopenia and bone marrow hemophagocytosis in a patient with SARS-CoV-2. Clin Chem Lab Med 59(9):e358–e361. https://doi.org/10.1515/ cclm-2021-0169
- Mizumoto K et al (2020) Estimating the asymptomatic proportion of coronavirus disease 2019 (COVID-19) cases on board the diamond Princess cruise SHIP, Yokohama, Japan, 2020. Euro Surveill 25(10):2000180. https://doi.org/10.2807/1560-7917. es.2020.25.10.2000180
- Moore JB, June CH (2020) Cytokine release syndrome in severe COVID-19. Science 368(6490):473–474. https://doi.org/10.1126/ science.abb8925
- Nalbandian A et al (2021) Post-acute COVID-19 syndrome (Review). Nat Med 27(4): 601–615, 2021. 27(4):601–615. https://doi. org/10.1038/s41591-021-01283-z
- Naous E et al (2021) Hemophagocytic lymphohistiocytosis, a new cause of death during 'post-acute COVID-19 syndrome?' A case report. J Hematop 14(3):229–233. https://doi.org/10.1007/s12308-021-00452-w
- Naqvi WA, Bhutta MJ, Cureus (2021) https://doi.org/10.7759/ cureus.19292
- Núñez-Torrón C et al (2021) Secondary haemophagocytic lymphohistiocytosis in COVID-19: correlation of the autopsy findings of bone marrow haemophagocytosis with HScore. https://doi.org/10.1136/jclinpath-2020-207337. J Clin Pathol jclinpath-2020-207337
- Otrock ZK, Eby CS (2015) Clinical characteristics, prognostic factors, and outcomes of adult patients with hemophagocytic

lymphohistiocytosis. Am J Hematol 90(3):220–224. https://doi. org/10.1002/ajh.23911

- Prieto-Pérez L et al (2020) Histiocytic hyperplasia with hemophagocytosis and acute alveolar damage in COVID-19 infection. Mod Pathol 33(11):2139–2146. https://doi.org/10.1038/ s41379-020-0613-1
- Prilutskiy A et al (2020) SARS-CoV-2 Infection-Associated Hemophagocytic Lymphohistiocytosis. Am J Clin Pathol 154(4):466– 474. https://doi.org/10.1093/ajcp/aqaa124
- Ramos-Casals M et al (2014) Adult haemophagocytic syndrome (Review). Lancet 383(9927):1503–1516. https://doi.org/10.1016/ S0140-6736(13)61048-X
- Rosário C et al (2013) The hyperferritinemic syndrome: macrophage activation syndrome, Still's disease, septic shock and catastrophic antiphospholipid syndrome (Review). BMC Med 11:185. https:// doi.org/10.1186/1741-7015-11-185
- Sangha G et al (2021) Limited utility of the HScore in detecting secondary haemophagocytic lymphohistiocytosis in COVID-19. Br J Haematol 194(4):686–688. https://doi.org/10.1111/bjh.17533
- Schram AM, Berliner N (2015) How I treat hemophagocytic lymphohistiocytosis in the adult patient (Review). Blood 125(19):2908– 2914. https://doi.org/10.1182/blood-2015-01-551622
- Scott RB, Robb-Smith AHT (1939) Histiocytic medullary reticulosis. Lancet 234:P194–198. https://doi.org/10.1016/ S0140-6736(00)61951-7
- Sharif K et al (2018) Eppur Si Muove: ferritin is essential in modulating inflammation. Clin Exp Immunol 191(2):149–150. https:// doi.org/10.1111/cei.13069
- Smith MC et al (2014) The ambiguous boundary between EBV-related hemophagocytic lymphohistiocytosis and systemic EBV-driven T cell lymphoproliferative disorder (Review). Int J Clin Exp Pathol 7(9):5738–5749. https://www.ncbi.nlm.nih.gov/pmc/articles/ PMC4203186/?report=reader
- Stancioiu F et al (2020) A dissection of SARSCoV2 with clinical implications (Review). Int J Mol Med 46(2):489–508. https://doi. org/10.3892/ijmm.2020.4636
- Swoboda J et al (2021) Bone marrow haemophagocytosis indicates severe infection with severe acute respiratory syndrome coronavirus 2. Histopathology 78(5):727–737. https://doi.org/10.1111/ his.14281
- Tanaka T et al (2018) Interleukin (IL-6) immunotherapy (Review). Cold Spring Harb Perspect Biol 10(8):a028456. https://doi. org/10.1101/cshperspect.a028456
- Tsatsakis A et al (2020) SARS-CoV-2 pathophysiology and its clinical implications: An integrative overview of the pharmacotherapeutic management of COVID-19. Food Chem Toxicol 146:111769. https://doi.org/10.1016/j.fct.2020.111769
- Tholin B et al (2020) Hemophagocytic lymphohistiocytosis in a patient with COVID-19 treated with tocilizumab: a case report. J Med Case Reports 14(1):187. https://doi.org/10.1186/ s13256-020-02503-9
- Usmani GN et al (2013) Advances in understanding the pathogenesis of HLH. Br J Haematol 161(5):609–622. https://doi.org/10.1111/ bjh.12293
- Valade S et al (2015) Coagulation disorders and bleedings in critically ill patients with hemophagocytic lymphohistiocytosis. Med (Baltim) 94(40):e1692. https://doi.org/10.1097/md.000000000001692
- Wang MY et al (2020) SARS-CoV-2: Structure, Biology, and Structure-Based Therapeutics Development. Front Cell Infect Microbiol 10:587269. https://doi.org/10.3389/fcimb.2020.587269
- Wiseman D (2021) Haemophagocytic lymphohistiocytosis in an adult with postacute COVID-19 syndrome. BMJ Case Rep 14(9):e245031. https://doi.org/10.1136/bcr-2021-245031
- Wu Z, McGoogan JM (2020) Characteristics of and Important Lessons From the Coronavirus Disease 2019 (COVID-19) Outbreak in China: Summary of a Report of 72 314 Cases From the Chinese

Center for Disease Control and Prevention. JAMA 323(13):1239–1242. https://doi.org/10.1001/jama.2020.2648

- Wu C et al (2020) Risk Factors Associated With Acute Respiratory Distress Syndrome and Death in Patients With Coronavirus Disease 2019 Pneumonia in Wuhan, China. JAMA Intern Med 180(7):934– 943. https://doi.org/10.1001/jamainternmed.2020.0994
- Yang X et al (2020) Clinical course and outcomes of critically ill patients with SARS-CoV-2 pneumonia in Wuhan, China: a singlecentered, retrospective, observational study. Lancet Respir Med 8(5):475–481. https://doi.org/10.1016/s2213-2600(20)30079-5
- Yang K et al (2021) Infection-associated Hemophagocytic Syndrome in Critically III Patients with COVID-19. Curr Med Sci 41(1):39– 45. https://doi.org/10.1007/s11596-021-2315-4
- Yin G et al (2020) The prognostic role of plasma fibrinogen in adult secondary hemophagocytic lymphohistiocytosis. Orphanet J Rare Dis 15(1):332. https://doi.org/10.1186/s13023-020-01622-2
- Zhao Y et al (2019) Risk factors of early death in adult patients with secondary hemophagocytic lymphohistiocytosis: a single-institution study of 171 Chinese patients. Hematology 24(1):606–612. https://doi.org/10.1080/16078454.2019.1660458
- Zou X et al (2020) Single-cell RNA-seq data analysis on the receptor ACE2 expression reveals the potential risk of different human organs vulnerable to 2019-nCoV infection. Front Med 14(2):185– 192. https://doi.org/10.1007/s11684-020-0754-0

Publisher's Note Springer Nature remains neutral with regard to jurisdictional claims in published maps and institutional affiliations.