



# C-Reactive Protein Is an Indicator of the Immunosuppressive Microenvironment Fostered by Myeloid Cells in Hepatocellular Carcinoma

Yongchun Wang<sup>1</sup>, Zhixiong Li<sup>1</sup>, Zhijie Huang<sup>1</sup>, Xingjuan Yu<sup>1</sup>, Limin Zheng<sup>1,2</sup> and Jing Xu<sup>1\*</sup>

<sup>1</sup> Collaborative Innovation Center for Cancer Medicine, State Key Laboratory of Oncology in South China, Sun Yat-sen University Cancer Center, Guangzhou, China, <sup>2</sup> Ministry Of Education (MOE) Key Laboratory of Gene Function and Regulation, School of Life Science, Sun Yat-sen University, Guangzhou, China

## OPEN ACCESS

### Edited by:

Rongxin Zhang,  
Guangdong Pharmaceutical  
University, China

### Reviewed by:

Kun Guo,  
Fudan University, China  
Haiou Liu,  
Fudan University, China

### \*Correspondence:

Jing Xu  
xujing@sysucc.org.cn

### Specialty section:

This article was submitted to  
Gastrointestinal Cancers: Hepato  
Pancreatic Biliary Cancers,  
a section of the journal  
Frontiers in Oncology

**Received:** 08 November 2021

**Accepted:** 16 December 2021

**Published:** 06 January 2022

### Citation:

Wang Y, Li Z, Huang Z, Yu X, Zheng L  
and Xu J (2022) C-Reactive Protein Is  
an Indicator of the Immunosuppressive  
Microenvironment Fostered by Myeloid  
Cells in Hepatocellular Carcinoma.  
Front. Oncol. 11:774823.  
doi: 10.3389/fonc.2021.774823

**Background:** C-reactive protein (CRP) is a widely used marker of systemic inflammation and predicts poor clinical outcomes in patients with hepatocellular carcinoma (HCC); however, its significance in the local immune response at the tumor site is not clear.

**Methods:** Serum CRP levels of 329 HCC patients were detected before resection. Paired paraffin-embedded tumor samples were used to quantify immune cell populations, such as CD11b<sup>+</sup> myeloid cells, CD68<sup>+</sup> macrophages (Mφs), CD15<sup>+</sup> neutrophils, CD8<sup>+</sup> T cells, and CD206<sup>+</sup>, CD204<sup>+</sup>, CD163<sup>+</sup> and CD169<sup>+</sup> Mφs, by immunohistochemistry. Enrichment scores for 34 types of immune cells based on transcriptome data from 24 HCC samples were calculated by xCell. Overall survival of patients was analyzed using the Kaplan-Meier method.

**Results:** Serum CRP levels were correlated with liver functions and tumor stages in patients with HCC. The densities of CD68<sup>+</sup> tumor-associated macrophages (TAMs) and CD15<sup>+</sup> tumor-associated neutrophils (TANs) were significantly higher in patients with elevated serum CRP levels than in those with low CRP levels (both  $p < 0.0001$ ). Further analysis of TAM subtypes revealed that serum CRP levels were associated with CD204<sup>+</sup> and CD163<sup>+</sup> Mφ densities ( $p < 0.0001$  and  $p = 0.0003$ , respectively). Moreover, transcriptome data showed that CRP expression was associated with the expression of myeloid cell infiltration-related genes in HCC tumors. The combination of serum CRP with TAMs or TANs in both the nontumor and intratumor regions could represent a powerful criterion for predicting patient prognoses.

**Conclusion:** Serum CRP could serve as an indicator of an immunosuppressive TME in HCC, which could be of potential clinical application for treatment strategies targeting the TME.

**Keywords:** CRP, HCC, immune microenvironment, tumor associated macrophage, tumor associated neutrophil

## INTRODUCTION

Hepatocellular carcinoma (HCC) is one of the most common neoplasms worldwide and is associated with an increased incidence and extremely poor prognosis (1). HCC is usually found in inflamed fibrotic and/or cirrhotic livers with extensive immune infiltration due to chronic viral infection. The immune status at a tumor site can largely influence the biologic behavior of tumors. However, there is still a lack of easy-to-use clinical markers to reflect the local immune response of HCC.

C-reactive protein (CRP) is a highly sensitive marker of systemic inflammation that is mainly released by hepatocytes in response to tissue injury, infection or inflammation. The circulating concentration of CRP is typically < 2 mg/L in healthy individuals and often increases to a high level in the presence of inflammation (2). Elevated levels of serum CRP have been associated with an increased risk of several chronic conditions, such as cardiovascular disease, atherosclerosis, and cancer (3). In patients with HCC, increased levels of CRP are correlated with reduced survival (4, 5). While the association between CRP and systemic inflammation in cancer patients is generally accepted (3–7), little is known about the significance of serum CRP levels and the local immune status of the tumor.

Leukocyte infiltration constitutes a major component of the tumor stroma, forming a highly complex, dynamic, and interactive immune contexture, which contributes to tumor development and progression (8, 9). Many of these infiltrating cells, including T cells, myeloid-derived suppressor cells (MDSCs), tumor-associated macrophages (TAMs) and tumor-associated neutrophils (TANs), are educated by tumor environmental signals and often acquire special phenotypic characteristics during tumor progression (8–10). Our previous studies showed that myeloid cells secrete various cytokines, such as IL-1 $\beta$  and TNF- $\alpha$ , to promote tumor cell autophagy and angiogenesis and correlate with poor clinical outcome in HCC patients (11–14). It has been reported that tumor and stromal cells, including TAMs and TANs, secreting inflammatory IL-1 and IL-6 could be responsible for the elevated synthesis and secretion of CRP by hepatocytes (4, 5). This evidence prompted us to hypothesize that the level of serum CRP might correlate with the immune context at the tumor site of HCC patients.

To explore the relationship between CRP and the local immune response of HCC, we examined the association between serum CRP and various immune cell infiltrates in the nontumor and intratumor regions of HCC tissues. Our results showed that patients with elevated serum CRP levels tended to have more immunosuppressive TAM and TAN infiltrates, which are important contributors to the tumor-promoting milieu and facilitate tumor progression. These results suggested that the serum CRP level might be a potential indicator of an immunosuppressive microenvironment in HCC tumors.

## PATIENTS AND METHODS

### Patients

A total of 329 HCC patients with complete follow-up data who underwent curative resection from 2010 to 2016 at Sun Yat-sen

University Cancer Center were randomly enrolled in this study. None of the patients had received anticancer therapies before sampling. Individuals with a concurrent autoimmune disease, HIV, or syphilis were excluded. The preoperative blood examinations including serum CRP were done within 2 days prior surgery. Tumor samples from 24 patients who received therapy were used for isolation of RNA and microarray assay analysis. Clinical stages were classified according to the guidelines of the International Union against Cancer. Macroscopic vascular invasion was determined using imaging or histology. Overall survival (OS) was defined as the interval between the dates of surgery and death. All samples were coded anonymously in accordance with local ethical guidelines, as stipulated by the Declaration of Helsinki with written informed consent and a protocol approved by the Review Board of Sun Yat-sen University Cancer Center.

### Immunohistochemistry

Paraffin-embedded and formalin-fixed HCC samples were cut into 5- $\mu$ m sections, which were then processed for immunohistochemistry as previously described. Briefly, the sections were incubated with Abs against the following human antigens: CD8 (rabbit monoclonal, clone EP334, ZSBio, China), CD11b (rabbit monoclonal, clone EPR1344, Abcam, UK), CD68 (mouse monoclonal; clone PG-M1; Dako Cytomation, USA), CD15 (mouse monoclonal; clone LeuM1; ZSBio), CD206 (mouse monoclonal, clone 685645, R&D Systems, USA), CD204 (mouse monoclonal, clone SRA-C6, Transgenic, Japan), CD163 (mouse monoclonal, clone 10D6, ZSBio) and CD169 (sheep polyclonal, clone NS0, R&D Systems). Then, the sections were stained in an EnVision System (Dako Cytomation, USA). Positive cells were detected by microscopy and quantified using the Vectra-Inform image analysis system (Perkin-Elmer Applied Biosystems, Foster City, CA, USA).

### Statistics

Statistical analyses were performed using SPSS 24.0 software (IBM, Chicago, IL, USA) and GraphPad Prism 7 software (GraphPad Software, Inc, San Diego, CA). The *ggplot2* package of R and the *Pheatmap* package of R were used for heatmap display. Gene expression data of 366 HCC patients were downloaded from TCGA. Categorical variables are presented as percentages and compared using the chi-square ( $\chi^2$ ) test or Fisher's exact test. Continuous variables are presented as the mean  $\pm$  standard error of the mean (SEM) and compared using Student's *t*-tests. The Kaplan-Meier method was used to estimate the survival rates for the different groups, and differences in survival were compared using the log-rank test. Cumulative survival time was estimated using the Kaplan-Meier method, and *p* < 0.05 was considered statistically significant for all tests.

## RESULTS

### Correlation of Serum CRP Level and Patient Characteristics

The patients' clinical characteristics were summarized in **Table 1**. Considering that serum CRP is mainly synthesized by hepatocytes,

**TABLE 1** | Characteristics of patients.

Characteristics	No. (%)
Age, yr	
median	50
range	22-78
Gender	
male	288 (87.5)
female	41 (12.5)
HBV infection	
no	46 (14.0)
yes	239 (72.6)*
HCV infection	
no	312 (96.0)
yes	3 (0.9)*
Alpha-fetoprotein	
≤25 ng/ml	122 (37.1)
>25 ng/ml	196 (59.6)*
Child-Pugh score	
A	305 (92.7)
B	12 (3.6)
C	1 (0.3)*
Tumor number	
single	243 (75.0)
multiple	79 (24.4)*
Tumor size	
≤5 cm	93 (28.3)
>5 cm	231 (70.2)*
TNM stage	
I-II	213 (64.7)
III-IV	105 (31.9)*

\*Information of the indicated characteristics is not available for some patients.

we analyzed the correlation between serum CRP levels and liver function. The patients were divided into two groups according to the median CRP level (**Figure 1A**) and the results showed that CRP level significantly correlated with the circulating level of glutamic-oxaloacetic transaminase (AST,  $p = 0.005$ ; **Figure 1B** and **Supplementary Table 1**). However, no significant difference was found between CRP levels and Child-Pugh score (**Figure 1C**), which might be due to the limited cases of Child-Pugh B (12/329) and C (1/329) in the study cohort. Moreover, the serum level of CRP was positively correlated with TNM stage ( $p < 0.001$ ; **Figure 1D**), suggesting that an elevated level of serum CRP was associated with disease progression.

## Circulating CRP Level and Immune Infiltration in HCC

To investigate the correlation between serum CRP and *in situ* immune infiltration in HCC, we performed immunohistochemistry to assess the distribution of CD11b<sup>+</sup> myeloid cells, CD68<sup>+</sup> TAMs, CD15<sup>+</sup> TANs and CD8<sup>+</sup> T cells in the nontumor (NT) and intratumor (IT) regions of HCC tissues. Clear and distinguishable staining was observed for all of the immune cell markers (**Figure 2A**). Statistics showed that the numbers of TAMs and TANs in the NT region, but not IT region, of HCC tissues were significantly higher in patients with an elevated serum CRP level than in those with a low CRP level (both  $p < 0.0001$ ; **Figure 2B**), whereas no difference in the infiltration of CD8<sup>+</sup> T cells or CD11b<sup>+</sup> cells was observed in

either NT or IT regions (**Figure 2B**). Subgroup analyses of AST concentration further supported the association of serum CRP levels with TAM and TAN densities in the NT region of HCC tissues (**Table 2**). Taken together, these results indicate that elevated serum CRP level correlated with increased TAM and TAN infiltration in the NT region of HCC independent of liver function.

## Circulating CRP Level and Mφ Subtypes in HCC

Mφs are versatile plastic cells that have multiple functions and phenotypes in response to environmental signals (15–17). To assess different subtypes of Mφ and their correlations with serum CRP level, we examined 4 common markers that are mainly expressed on Mφs (**Figure 3A**). Of these, CD206<sup>+</sup>, CD204<sup>+</sup> and CD163<sup>+</sup> Mφs are suggested to represent immunosuppressive Mφs that promote tumor progression, whereas CD169<sup>+</sup> Mφs display antitumor properties in HCC (18–20). The results showed that the densities of CD204<sup>+</sup> and CD163<sup>+</sup> Mφs in the NT region of HCC tissues were significantly higher in patients with an elevated serum CRP level than in those with a lower level ( $p < 0.0001$  and  $p = 0.0003$  for CD204<sup>+</sup> and CD163<sup>+</sup> Mφs, respectively; **Figure 3B**). No significant correlation was found between CD206<sup>+</sup> or CD169<sup>+</sup> Mφ densities and serum CRP levels in either NT or IT regions. Collectively, these results suggest that serum CRP levels might be an indicator of an increased density of immunosuppressive Mφs in HCC tissues.

## CRP Expression and Immune Status in HCC

To further characterize the association of serum CRP level and the immune status of the tumor microenvironment (TME) in HCC tissues, we analyzed gene expression microarray data of 24 HCC samples from our previous study (21). Serum CRP data were available for 17 samples, and the samples were divided into two groups with the same cutoff value (**Figure 1A**, red dots). The overall type-specific enrichment scores for 34 types of immune cells based on transcriptome data were calculated by xCell, a gene signature-based method. Statistics showed that tumor tissues from patients with higher levels of serum CRP had higher infiltration of myeloid cells, such as alternatively activated Mφs (M2,  $p = 0.04$ ; **Figure 4A**) and basophils ( $p = 0.02$ ; **Figure 4B**), while no significant difference in the enrichment score of other major immune cell types was found (**Figures 4C–I** and **Supplementary Table 2**).

We also analyzed gene expression differences between groups divided by the CRP expression level in 24 HCC tumor tissues (**Figure 5A**). Overall, the CRP high-expressing group had 967 upregulated and 779 downregulated genes compared to the CRP low-expressing group (**Figure 5B**). Gene Ontology (GO) analysis of the differentially expressed genes showed that these genes were enriched in immune regulation processes, such as T cell signaling, leukocyte aggregation and Mφ chemotaxis (**Figure 5C**). Furthermore, analysis of 366 HCC tumor samples from TCGA demonstrated positive associations of tissue CRP



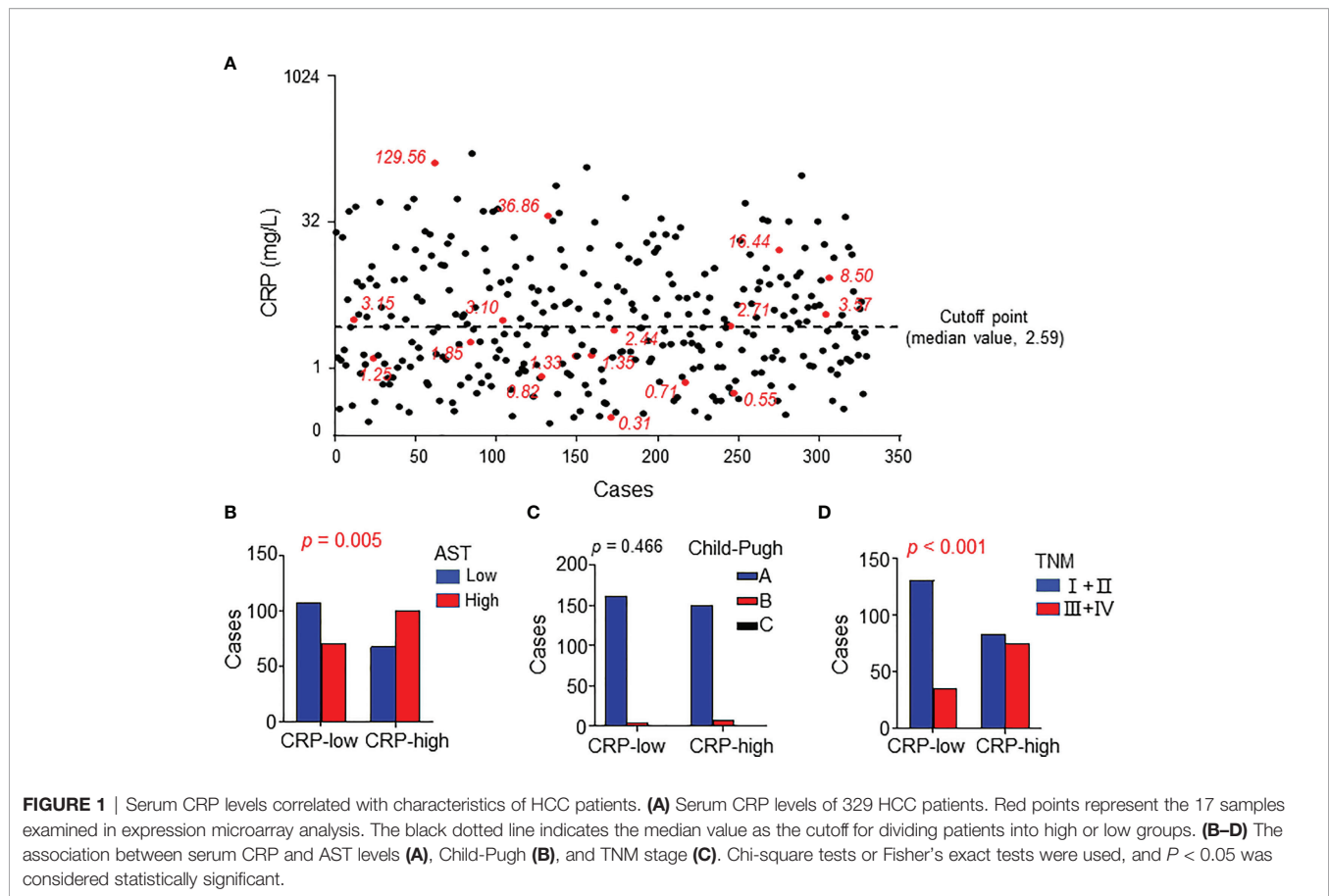

level and genes related to myeloid cells, including CD68 and CD14, as well as chemokines and receptors for the chemotaxis of monocytes or neutrophils, such as CCL2, CCR2, and CXCL1 (**Figure 5D**). Collectively, these results suggest that CRP level positively correlate with myeloid cell infiltration in HCC tissues.

### Combined Prognostic Power of CRP Levels and TAM/TAN Density

The above results suggest a relationship between serum CRP level and myeloid cell infiltration in HCC tissues. Next, we analyzed their clinical value in predicting patient prognoses in the cohort of 329 HCC patients. Consistent with previous reports from other groups, serum CRP levels alone were correlated with poor OS in HCC patients (**Figure 6A**).

A fitting model was presented with a nomogram to predict the prognosis of HCC patients using serum CRP level, tumor-infiltrating TAMs and TANs (**Figure 6B**). The total points of nomogram for each patient were calculated, and patients were divided into two groups according to the median value of total points. The Kaplan-Meier curves showed that the total points of nomogram could notably predict OS of HCC patients (**Figure 6C**). Multivariate analysis revealed that the total points of nomogram was an independent prognostic factor for OS (**Table 3**). In addition, the associations between the total

points of nomogram and clinicopathological variables were analyzed, and the results showed that the total points of nomogram was significantly correlated with AST level, tumor number, tumor size and TNM stage (**Supplementary Tables 3**). Taken together, these results indicate that the combination of serum CRP levels with myeloid infiltrations is closely associated with disease progression and could represent a powerful criterion for predicting prognoses in HCC patients.

## DISCUSSION

Serum CRP has been widely used as a highly sensitive biomarker of systemic inflammation in clinical settings. In the present study, we applied *in situ* immunostaining and gene expression analysis and found that patients with elevated serum CRP levels often have high densities of CD68<sup>+</sup> TAMs and CD15<sup>+</sup> TANs in HCC tissues. These myeloid cells displayed immunosuppressive properties, and the combination of serum CRP with TAMs or TANs could represent a powerful criterion for predicting prognoses in HCC patients. These findings reveal a novel biological value of serum CRP and suggest that the evaluated level of serum CRP might serve as a potential indicator of immunosuppressive myeloid cell infiltration in HCC tissue.



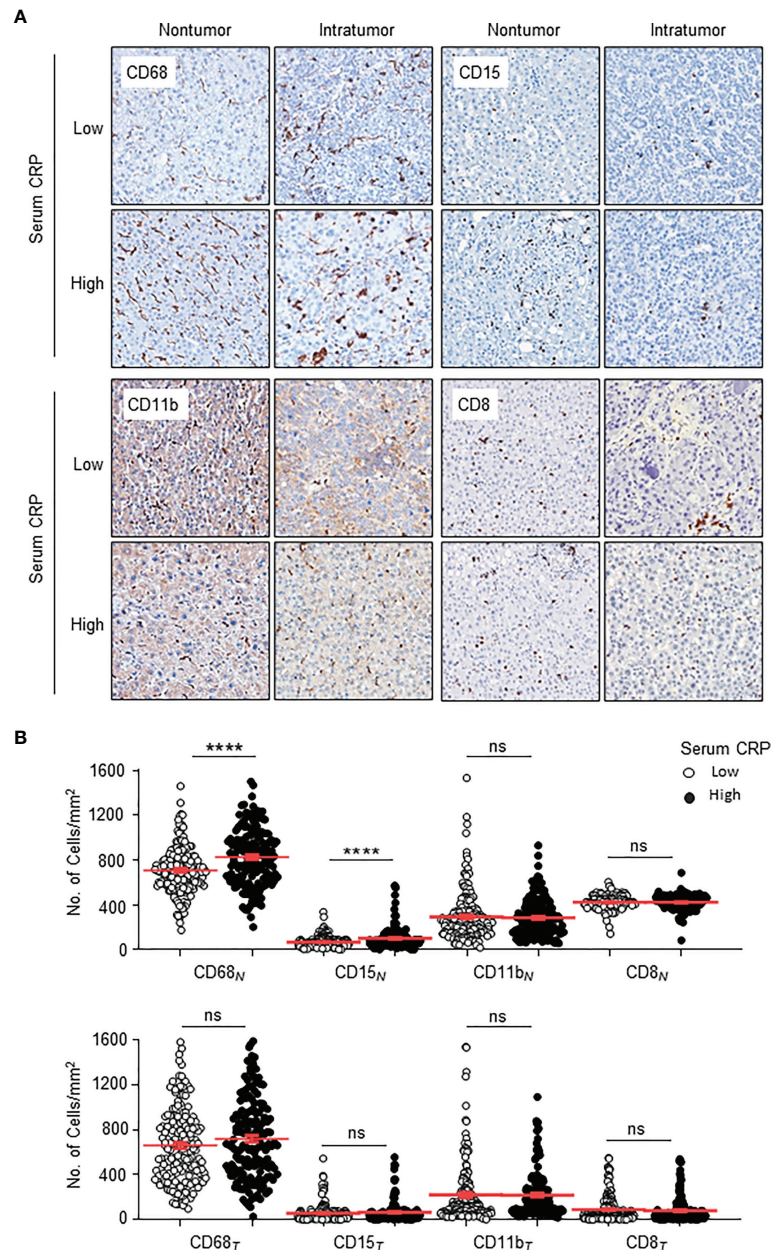

**FIGURE 2** | Distributions of CD68<sup>+</sup> Mφs, CD15<sup>+</sup> neutrophils, CD11b<sup>+</sup> myeloid cells and CD8<sup>+</sup> T cells in the nontumor (NT) and intratumor (IT) regions of hepatocellular carcinoma (HCC). **(A)** Representative immunohistochemistry images of CD68<sup>+</sup> Mφs, CD15<sup>+</sup> neutrophils, CD11b<sup>+</sup> myeloid cells and CD8<sup>+</sup> T cells in human HCC. **(B)** The numbers of CD68<sup>+</sup> Mφs, CD15<sup>+</sup> neutrophils, CD11b<sup>+</sup> myeloid cells and CD8<sup>+</sup> T cells in the NT (upper) and IT regions (bottom) of human HCC. Cell numbers were calculated as the cell count per ×400 field. Data are expressed as the mean ± SEM. Student's *t* tests were applied, and \*\*\*\**P* < 0.0001. ns, not significant.

CRP is an acute phase inflammatory marker of systemic inflammation that is mainly produced by hepatocytes in response to infection, liver injury or inflammatory cytokine release. Over the past few decades, emerging evidence has shown that serum CRP is associated with the risk of several chronic conditions, such as cardiovascular disease, atherosclerosis and cancer (3, 22, 23). The clinical value of serum CRP has also been explored in tumor

settings, such as ovarian cancer, breast cancer, colorectal cancer, lung cancer, prostate cancer, renal cell carcinoma, and pancreatic cancer (24–31). In patients with HCC, several studies have reported that high serum CRP levels predict poor clinical outcomes in the case of both resectable and unresectable tumors (4, 5, 32, 33). Although the predictive power of CRP has been intensely investigated, its biological significance and underlying

**TABLE 2** | The relationship between serum CRP and immune cell densities of HCC patients.

		Low AST			High AST			Total		
		CRP		$p$	CRP		$p$	CRP		$p$
		Low	High		Low	High		Low	High	
CD68 <sub>N</sub>	Low	69	31	<b>0.005</b>	38	38	<b>0.04</b>	107	72	<b>&lt;0.001</b>
	High	34	37		27	53		60	90	
CD68 <sub>T</sub>	Low	42	19	<b>0.04</b>	18	20	0.412	60	39	0.029
	High	58	52		47	71		107	123	
CD15 <sub>N</sub>	Low	59	39	<b>0.002</b>	39	37	<b>0.014</b>	97	58	<b>&lt;0.001</b>
	High	39	44		24	52		64	95	
CD15 <sub>T</sub>	Low	55	30	0.128	29	36	0.053	84	65	0.096
	High	43	38		34	52		77	87	

AST, Aspartate aminotransferase; N, nontumor; T, intratumor.

Chi-square test or Fisher's exact test was used, and  $p < 0.05$  was considered statistically significant and is shown in bold.



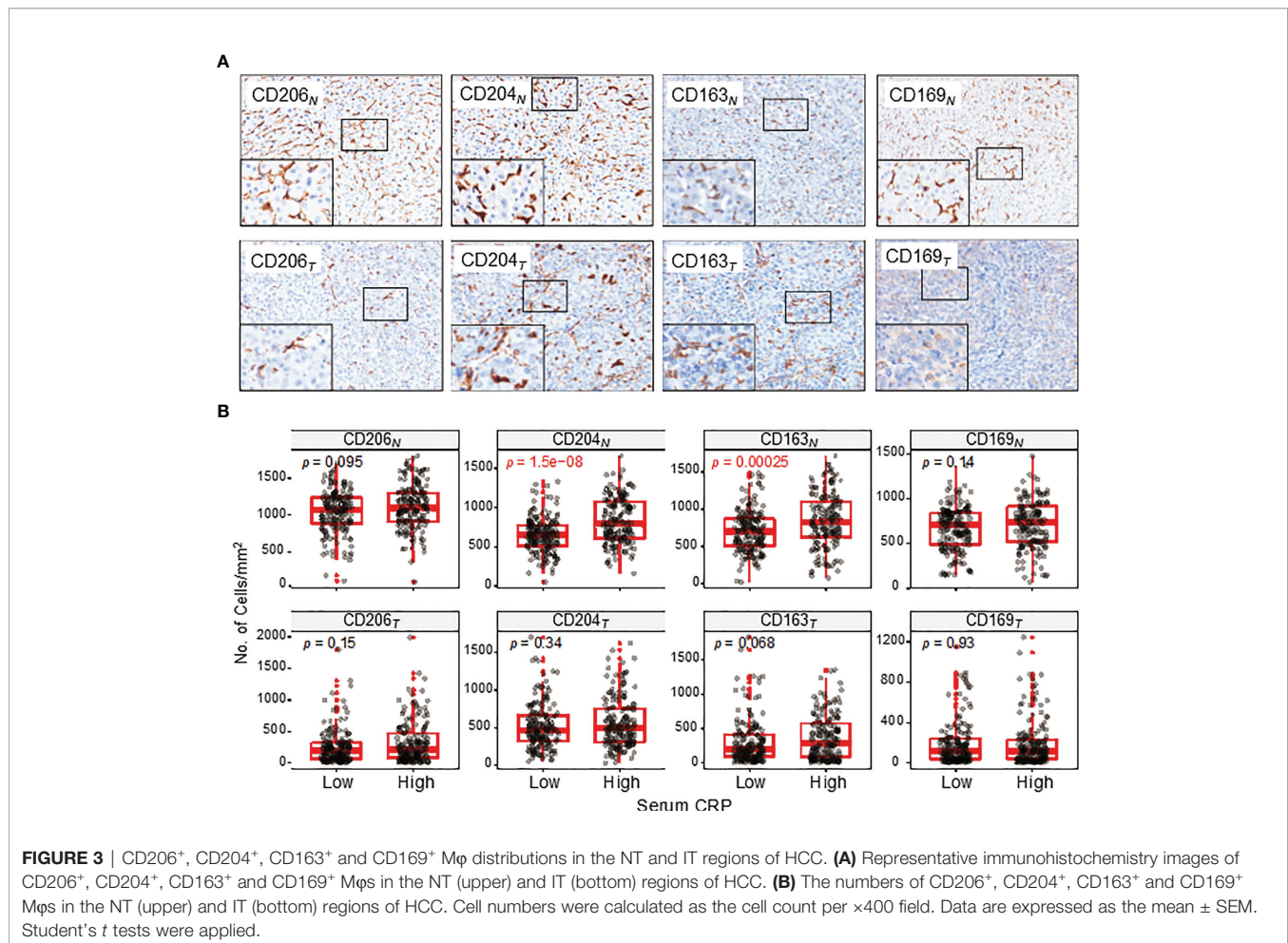

mechanisms are not fully understood. In the present study, we confirmed the negative prognostic role of CRP in HCC. Furthermore, we found that serum CRP was closely associated with the immune status of the TME. Specifically, patients with higher serum CRP levels often had more TAMs and TANs infiltrating the TME. Due to the tumor-promoting roles of TAMs

and TANs, these results might partially explain why serum CRP is an indicator of a progressive tumor.

Tumor-associated myeloid cells, including TAMs and TANs, are major immunosuppressive components of the TME and contribute to tumor progression by promoting genetic instability, nurturing cancer stem cells, supporting metastasis,



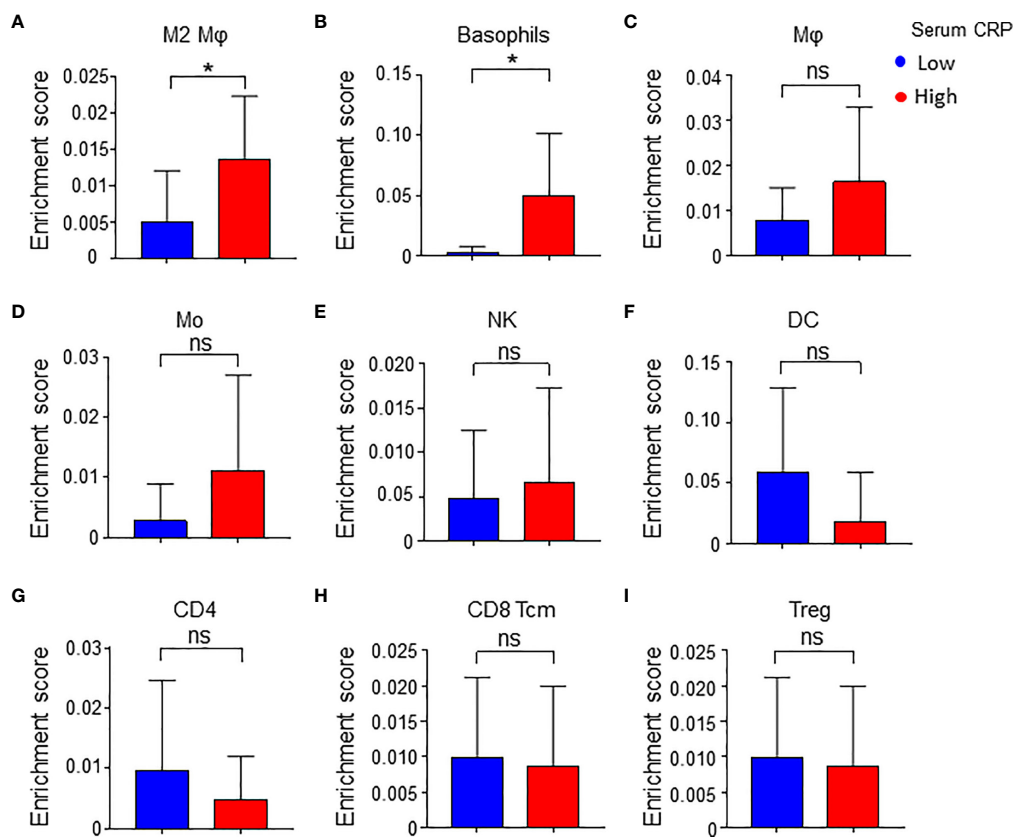

**FIGURE 4** | Enrichment score of 34 immune cell subtypes calculated by xCell. **(A–I)** Immune cell enrichment score of M2 Mφs **(A)**, basophils **(B)**, Mφs **(C)**, monocytes (Mo) **(D)**, NK cells **(E)**, DCs **(F)**, CD4<sup>+</sup> T cells **(G)**, CD8<sup>+</sup> central memory T cells (Tcm) **(H)**, Tregs **(I)**, and between low and high serum CRP level groups. Student's *t* tests were applied, and \**P* < 0.05. ns, not significant.

and suppressing protective adaptive immunity (34). We and other groups have demonstrated that the number of CD68<sup>+</sup> TAMs in HCC is negatively correlated with patient prognosis (11, 35), and TAN density is also associated with poor prognosis (36–38). The present study revealed the tight association of serum CRP with TAMs and TANs infiltrating the tissues, especially TAMs expressing CD204 and CD163 with immunosuppressive properties. This conclusion is supported by the following observations: 1) patients with elevated serum CRP levels were likely to have more CD204<sup>+</sup> and CD163<sup>+</sup> tissue-infiltrating Mφs; 2) serum CRP selectively correlated with enrichment scores of M2 Mφs and basophils from the gene expression microarray; and 3) CRP expression also positively correlated with chemokines and chemokine receptors associated with myeloid cell mobilization. It has been reported that CRP was mainly expressed by hepatocytes in response to inflammatory factors, and could promote the formation of immunosuppressive immune cells (6, 39, 40). Together with our findings, it is possible that the secreted inflammatory cytokines in HCC tissues could upregulate the synthesis and secretion of CRP by hepatocytes, which further promote the accumulation of myeloid cells. The regulating mechanisms of CRP secretion and myeloid cell infiltration deserve further investigations.

We noted that serum CRP correlated with TAMs and TANs in the NT but not the IT regions of HCC tissues, suggesting that the tumor phenotype is not only dictated by genetic and epigenetic alterations in the tumor cells *per se* but is also influenced by molecular crosstalk between tumor cells and the surrounding microenvironment, especially the infiltrating immune cells. This is particularly relevant for liver cancer, where the majority of HCCs (up to 90%) develop in the background of chronic liver inflammation caused by hepatitis B or C virus, alcoholic steatohepatitis, or nonalcoholic steatohepatitis (41). Accordingly, it has been reported that a predominant Th2-like cytokine profile occurs in the liver milieu and that a shift toward anti-inflammatory/immunosuppressive responses plays a vital role in promoting tumor progression and venous metastases of HCC (42). Our previous studies have also revealed that monocytes/Mφs in the peritumoral region of HCC could effectively suppress tumor-specific T cell immunity *via* PD-L1-PD1 and induce cancer cell autophagy in the invading edge region by secreting TNF- $\alpha$  and IL-1 $\beta$ , which resulted in epithelial-mesenchymal transition of cancer cells and tumor metastasis (11, 13). These results suggest the importance of the liver microenvironment in the aggressive malignancy of HCC. However, the context of immune reactions in the TME is tissue



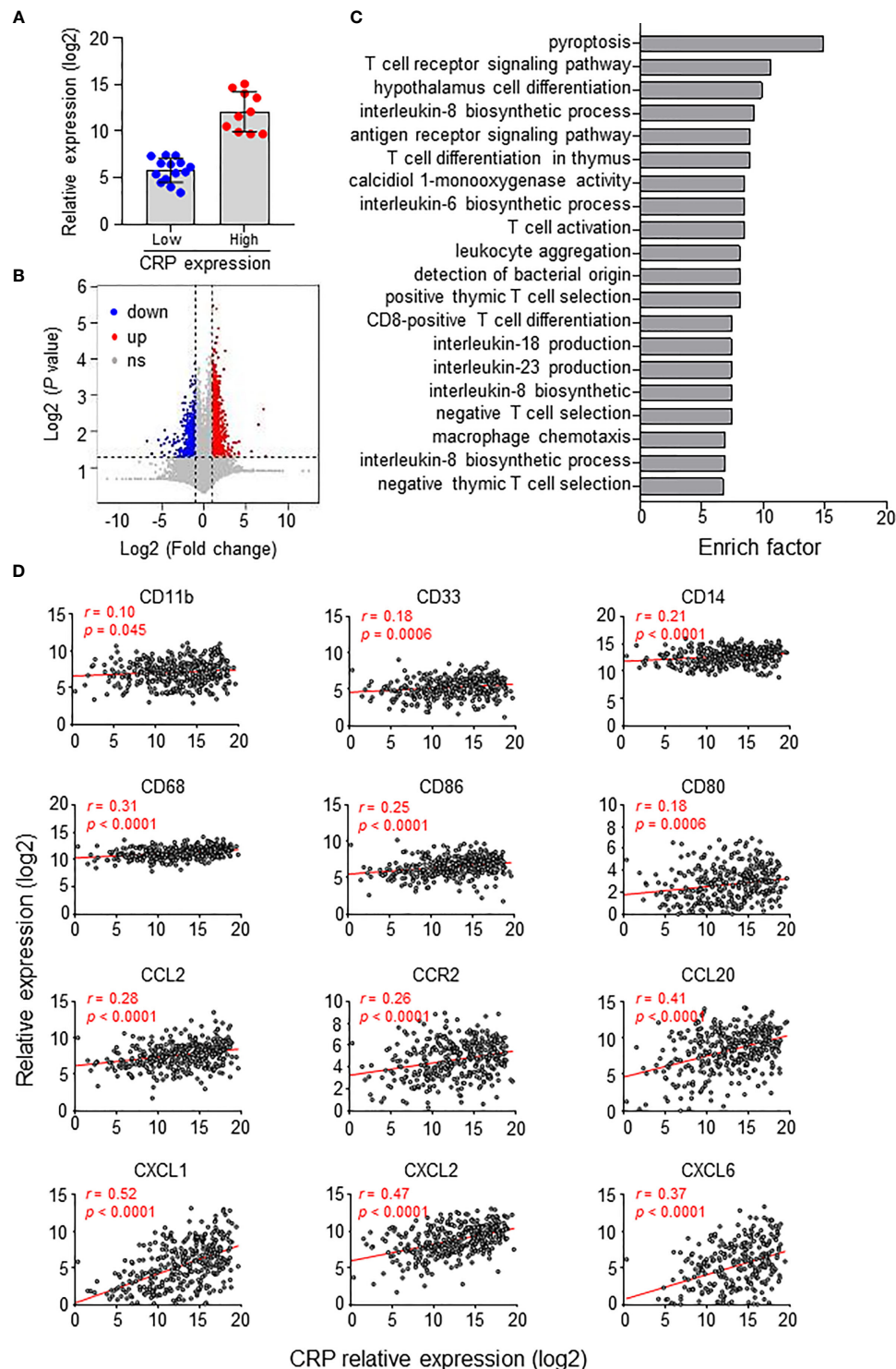

**FIGURE 5** | CRP expression *in situ* and immune status of HCC patients. **(A)** Twenty-four patients were divided into two groups based on *in situ* CRP expression, with 10 high-expressing and 14 low-expressing patients. **(B)** Volcano plot of gene expression. Upregulated genes (fold change  $> 2$ ,  $P < 0.01$ , highlighted in red) and downregulated genes (fold change  $< 0.5$ ,  $P < 0.01$ , highlighted in blue) were identified in the high CRP group compared to the low CRP group. **(C)** Top twenty GO terms from the GO enrichment analysis using the differentially expressed genes between the low CRP versus high CRP groups. **(D)** TCGA data showing the associations between the expression levels of CRP and myeloid-related genes in HCC tissues. Correlations were determined by Pearson correlation and linear regression analysis.





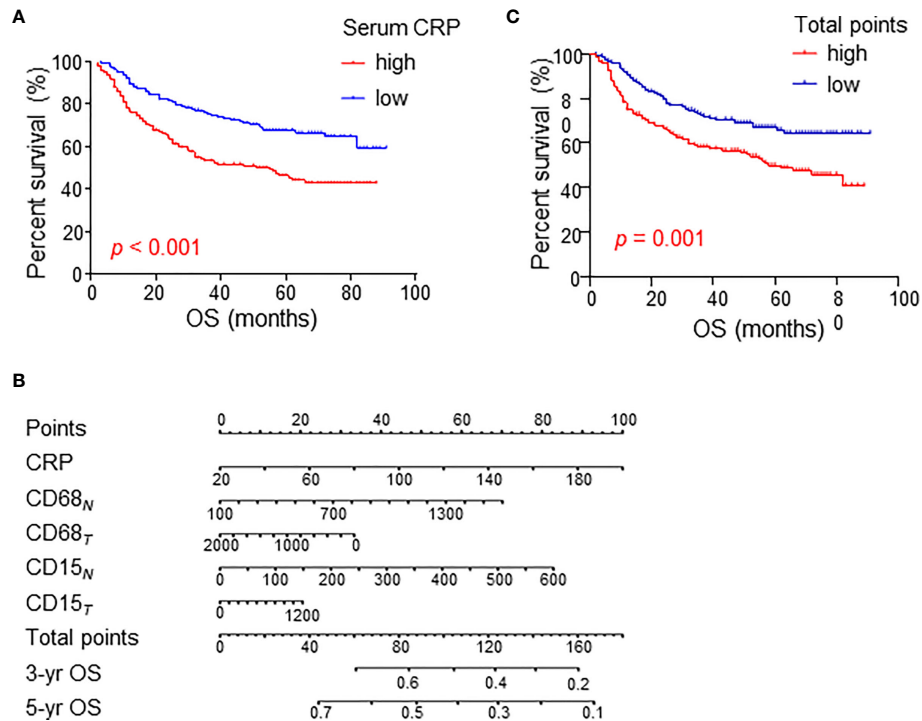

**FIGURE 6** | Cumulative overall survival curves of HCC patients grouped based on CRP levels and TAM/TAN densities in the NT or IT region. **(A)** Overall survival (OS) of HCC patients divided by serum CRP levels. **(B)** A nomogram to predict prognosis of HCC patients. **(C)** OS of HCC patients divided by total points of nomogram. OS was estimated using the Kaplan–Meier method and compared using the log-rank test. .

**TABLE 3** | Univariate and multivariate analyses of factors associated with patients' overall survival.

Variables	Univariate			Multivariate		
	HR	95% CI	P value	HR	95% CI	P value
Age (> 50 vs. ≤ 50, years)	0.877	0.613-1.254	0.472			
TNM (II+III vs. I)	3.544	2.522-4.981	<b>&lt;0.0001</b>	4.447	2.648-7.469	<b>&lt;0.0001</b>
AST (> 40 vs. ≤ 40, U/L)	2.199	1.557-3.105	<b>&lt;0.0001</b>	2.051	1.397-3.012	<b>&lt;0.0001</b>
AFP (> 25 vs. ≤ 25, ng/mL)	2.506	1.691-3.715	<b>&lt;0.0001</b>	2.536	1.655-3.887	<b>&lt;0.0001</b>
ALT (> 37 vs. ≤ 37, U/L)	1.361	0.971-1.909	0.074			
TBIL (> 17.1 vs. ≤ 17.1, μmol/L)	0.849	0.573-1.257	0.414			
Tumor number (multiple vs. single)	2.555	1.802-3.622	<b>&lt;0.0001</b>	0.529	0.308-0.907	<b>0.021</b>
Tumor size (> 4 vs. ≤ 4, cm)	1.618	1.226-2.135	<b>0.001</b>			
Total points (high vs. low)	1.777	1.242-2.543	<b>0.002</b>	1.519	1.046-2.205	<b>0.028</b>

AFP, alpha-fetoprotein; AST, aspartate aminotransferase; ALT, alanine aminotransferase; TBIL, total bilirubin.

Cox proportional hazards regression model; variables that were associated with overall survival in the univariate analysis were adopted as covariates in the multivariate analysis and were entered into the equation using the forward likelihood ratio method.  $P < 0.05$  was considered statistically significant and is shown in bold.

specific and depends on multiple factors. How to manipulate local inflammation, thus lead to the reactivation of immune status in HCC tissue deserves further study.

In conclusion, our results provide insights into the association between serum CRP and myeloid cell infiltration in HCC. Given the increasing appreciation of the TME as a critical regulator of tumor immunity and immunotherapy (43, 44), the serum CRP level might serve as a simple indicator of the immune status in the tumor site and thus has a potential application for treatment strategies targeting the immunosuppressive TME for patients with HCC.

## DATA AVAILABILITY STATEMENT

The raw data supporting the conclusions of this article will be made available by the authors, without undue reservation.

## ETHICS STATEMENT

The studies involving human participants were reviewed and approved by Institutional Review Board of Sun Yat-sen University Cancer Center. The patients/participants provided

their written informed consent to participate in this study. Written informed consent was obtained from the individual(s) for the publication of any potentially identifiable images or data included in this article.

## AUTHOR CONTRIBUTIONS

YW designed research. YW, ZL, and ZH performed research. YW analyzed data. XY and ZH collected human samples. YW, LZ, and JX wrote the paper. All authors contributed to the article and approved the submitted version.

## REFERENCES

- Bray F, Ferlay J, Soerjomataram I, Siegel RL, Torre LA, Jemal A. Global Cancer Statistics 2018: GLOBOCAN Estimates of Incidence and Mortality Worldwide for 36 Cancers in 185 Countries. *CA: A Cancer J Clin* (2018) 68:394–424. doi: 10.3322/caac.21492
- Gabay C, Kushner I. Acute-Phase Proteins and Other Systemic Responses to Inflammation. *N Engl J Med* (1999) 340:448–54. doi: 10.1056/NEJM199902113400607
- Pepys MB, Hirschfield, G.M. C-Reactive Protein: A Critical Update. *J Clin Invest* (2003) 111:1805–12. doi: 10.1172/JCI18921
- Hashimoto K, Ikeda Y, Korenaga D, Tanoue K, Hamatake M, Kawasaki K, et al. The Impact of Preoperative Serum C-Reactive Protein on the Prognosis of Patients With Hepatocellular Carcinoma. *Cancer* (2005) 103:1856–64. doi: 10.1002/cncr.20976
- Sieghart W, Pinter M, Hucce F, Graziadei I, Schöniger-Hekele M, Müller C, et al. Single Determination of C-Reactive Protein at the Time of Diagnosis Predicts Long-Term Outcome of Patients With Hepatocellular Carcinoma. *Hepatology* (2013) 57:2224–34. doi: 10.1002/hep.26057
- Mold C, Clos TWD. C-Reactive Protein Inhibits Plasmacytoid Dendritic Cell Interferon Responses to Autoantibody Immune Complexes: CRP Inhibits Interferon Response to Autoantibody ICs. *Arthritis Rheumatism* (2013) 65:1891–901. doi: 10.1002/art.37968
- Wulaningsih W, Holmberg L, Abeler-Doner L, Ng T, Rohrmann S, Van Hemelrijck M. Associations of C-Reactive Protein, Granulocytes and Granulocyte-To-Lymphocyte Ratio With Mortality From Breast Cancer in Non-Institutionalized American Women. *PLoS One* (2016) 11:e0157482. doi: 10.1371/journal.pone.0157482
- Ringelhan M, Pfister D, O'Connor T, Pikarsky E, Heikenwalder M. The Immunology of Hepatocellular Carcinoma. *Nat Immunol* (2018) 19:222–32. doi: 10.1038/s41590-018-0044-z
- Prieto J, Melero I, Sangro B. Immunological Landscape and Immunotherapy of Hepatocellular Carcinoma. *Nat Rev Gastroenterol Hepatol* (2015) 12:681–700. doi: 10.1038/nrgastro.2015.173
- Sia D, Jiao Y, Martinez-Quetglas I, Kuchuk O, Villacorta-Martin C, Castro de Moura M, et al. Identification of an Immune-Specific Class of Hepatocellular Carcinoma, Based on Molecular Features. *Gastroenterology* (2017) 153:812–26. doi: 10.1053/j.gastro.2017.06.007
- Kuang D-M, Zhao Q, Peng C, Xu J, Zhang J-P, Wu C, et al. Activated Monocytes in Peritumoral Stroma of Hepatocellular Carcinoma Foster Immune Privilege and Disease Progression Through PD-L1. *J Exp Med* (2009) 206:1327–37. doi: 10.1084/jem.20082173
- Kuang D-M, Wu Y, Chen N, Cheng J, Zhuang S-M, Zheng L. Tumor-Derived Hyaluronan Induces Formation of Immunosuppressive Macrophages Through Transient Early Activation of Monocytes. *Blood* (2007) 110:587–95. doi: 10.1182/blood-2007-01-068031
- Chen D-P, Ning W-R, Li X-F, Wei Y, Lao X-M, Wang J-C, et al. Peritumoral Monocytes Induce Cancer Cell Autophagy to Facilitate the Progression of Human Hepatocellular Carcinoma. *Autophagy* (2018) 14:1335–46. doi: 10.1080/15548627.2018.1474994

## FUNDING

This work was supported by project grants from the National Key R&D Program of China (2017YFA0505803, 2021YFC2300601), and the National Natural Science Foundation of China (81772536).

## SUPPLEMENTARY MATERIAL

The Supplementary Material for this article can be found online at: <https://www.frontiersin.org/articles/10.3389/fonc.2021.774823/full#supplementary-material>

- Xu J, Liang J, Meng Y-M, Yan J, Yu X-J, Liu C-Q, et al. Vascular CXCR4 Expression Promotes Vessel Sprouting and Sensitivity to Sorafenib Treatment in Hepatocellular Carcinoma. *Clin Cancer Res* (2017) 23:4482–92. doi: 10.1158/1078-0432.CCR-16-2131
- Qian B-Z, Pollard JW. Macrophage Diversity Enhances Tumor Progression and Metastasis. *Cell* (2010) 141:39–51. doi: 10.1016/j.cell.2010.03.014
- Chittezhath M, Dhillion MK, Lim JY, Laoui D, Shalova IN, Teo YL, et al. Molecular Profiling Reveals a Tumor-Promoting Phenotype of Monocytes and Macrophages in Human Cancer Progression. *Immunity* (2014) 41:815–29. doi: 10.1016/j.immuni.2014.09.014
- Wan S, Kuo N, Kryczek I, Zou W, Welling TH. Myeloid Cells in Hepatocellular Carcinoma: Hepatology, Vol. XX, No. X, 2015 Wan Et Al. *Hepatology* (2015) 62:1304–12. doi: 10.1002/hep.27867
- Zhang Y, Li J-Q, Jiang Z-Z, Li L, Wu Y, Zheng L. CD169 Identifies an Anti-Tumour Macrophage Subpopulation in Human Hepatocellular Carcinoma: CD169 Expression on Tumour-Infiltrating Macrophages From HCC. *J Pathol* (2016) 239:231–41. doi: 10.1002/path.4720
- Li J-Q, Yu X-J, Wang Y-C, Huang L-Y, Liu C-Q, Zheng L, et al. Distinct Patterns and Prognostic Values of Tumor-Infiltrating Macrophages in Hepatocellular Carcinoma and Gastric Cancer. *J Transl Med* (2017) 15:37. doi: 10.1186/s12967-017-1139-2
- Keigo K, Masafumi M, Sachiko F, Haque ASMR, Yasuyuki M, Teppei J, et al. CD163+CD204+ Tumor-Associated Macrophages Contribute to T Cell Regulation via Interleukin-10 and PD-L1 Production in Oral Squamous Cell Carcinoma. *Sci Rep* (2017) 11:1755. doi: 10.1038/s41598-017-01661-z
- Liu C-Q, Xu J, Zhou Z-G, Jin L-L, Yu X-J, Xiao G, et al. Expression Patterns of Programmed Death Ligand 1 Correlate With Different Microenvironments and Patient Prognosis in Hepatocellular Carcinoma. *Brit J Cancer* (2018) 119:80–8. doi: 10.1038/s41416-018-0144-4
- Li Y, Zhong X, Cheng G, Zhao C, Zhang L, Hong Y, et al. Hs-CRP and All-Cause, Cardiovascular, and Cancer Mortality Risk: A Meta-Analysis. *Atherosclerosis* (2017) 259:75–82. doi: 10.1016/j.atherosclerosis.2017.02.003
- Sproston NR, Ashworth JJ. Role of C-Reactive Protein at Sites of Inflammation and Infection. *Front Immunol* (2018) 9:754. doi: 10.3389/fimmu.2018.00754
- Peres LC, Mallen AR, Townsend MK, Poole EM, Trabert B, Allen NE, et al. High Levels of C-Reactive Protein Are Associated With an Increased Risk of Ovarian Cancer: Results From the Ovarian Cancer Cohort Consortium. *Cancer Res* (2019) 79:5442–51. doi: 10.1158/0008-5472.CAN-19-1554
- Pierce BL, Ballard-Barbash R, Bernstein L, Baumgartner RN, Neuhaus ML, Wener MH, et al. Elevated Biomarkers of Inflammation Are Associated With Reduced Survival Among Breast Cancer Patients. *J Clin Oncol* (2009) 27:3437–44. doi: 10.1200/JCO.2008.18.9068
- Fukuchi M, Kuwabara K, Tsuji Y, Baba H, Ishibashi K, Chika N, et al. C-Reactive Protein Is a Negative Independent Factor in Patients With Stage IV Colorectal Cancer Undergoing Oxaliplatin-Based Chemotherapy. *Anticancer Res* (2013) 33:5051–5.
- Jin Y, Sun Y, Shi X, Zhao J, Shi L, Yu X. Prognostic Value of Circulating C-Reactive Protein Levels in Patients With Non-Small Cell Lung Cancer: A Systematic Review With Meta-Analysis. *J Cancer Res Ther* (2014) 10 Suppl: C160–166. doi: 10.4103/0973-1482.145854

28. Stark JR, Li H, Kraft P, Kurth T, Giovannucci EL, Stampfer MJ, et al. Circulating Prediagnostic Interleukin-6 and C-Reactive Protein and Prostate Cancer Incidence and Mortality. *Int J Cancer* (2009) 124:2683–9. doi: 10.1002/ijc.24241
29. Thurner E-M, Krenn-Pilko S, Langsenlehner U, Stojakovic T, Pichler M, Gerger A, et al. The Elevated C-Reactive Protein Level Is Associated With Poor Prognosis in Prostate Cancer Patients Treated With Radiotherapy. *Eur J Cancer* (2015) 51:610–9. doi: 10.1016/j.ejca.2015.01.002
30. Karakiewicz PI, Hutterer GC, Trinh Q-D, Jeldres C, Perrotte P, Gallina A, et al. C-Reactive Protein Is an Informative Predictor of Renal Cell Carcinoma-Specific Mortality: A European Study of 313 Patients. *Cancer* (2007) 110:1241–7. doi: 10.1002/ncr.22896
31. Haas M, Heinemann V, Kullmann F, Laubender RP, Klose C, Bruns CJ, et al. Prognostic Value of CA 19-9, CEA, CRP, LDH and Bilirubin Levels in Locally Advanced and Metastatic Pancreatic Cancer: Results From a Multicenter, Pooled Analysis of Patients Receiving Palliative Chemotherapy. *J Cancer Res Clin Oncol* (2013) 139:681–9. doi: 10.1007/s00432-012-1371-3
32. Chun JM, Kwon HJ, Sohn J, Kim SG, Park J-Y, Bae HI, et al. Prognostic Factors After Early Recurrence in Patients Who Underwent Curative Resection for Hepatocellular Carcinoma: Prognostic Factor of Early Recurred HCC. *J Surg Oncol* (2011) 103:148–51. doi: 10.1002/jso.21786
33. Nagaoka S, Yoshida T, Akiyoshi J, Akiba J, Torimura T, Adachi H, et al. Serum C-Reactive Protein Levels Predict Survival in Hepatocellular Carcinoma. *Liver Int* (2007) 27:1091–7. doi: 10.1111/j.1478-3231.2007.01550.x
34. Mantovani A, Marchesi F, Malesci A, Laghi L, Allavena P. Tumour-Associated Macrophages as Treatment Targets in Oncology. *Nat Rev Clin Oncol* (2017) 14:399–416. doi: 10.1038/nrclinonc.2016.217
35. Chen D-P, Ning W-R, Jiang Z-Z, Peng Z-P, Zhu L-Y, Zhuang S-M, et al. Glycolytic Activation of Peritumoral Monocytes Fosters Immune Privilege via the PFKFB3-PD-L1 Axis in Human Hepatocellular Carcinoma. *J Hepatol* (2019) 71:333–43. doi: 10.1016/j.jhep.2019.04.007
36. Trine OJ, Henrik S, Holger JM, Frede D, Morten H, Pia S, et al. Intratumoral Neutrophils and Plasmacytoid Dendritic Cells Indicate Poor Prognosis and Are Associated With PSTAT3 Expression in AJCC Stage I/II Melanoma. *Cancer* (2012) 118:2476–85. doi: 10.1002/ncr.26511
37. Li Y-W, Qiu S-J, Fan J, Zhou J, Gao Q, Xiao Y-S, et al. Intratumoral Neutrophils: A Poor Prognostic Factor for Hepatocellular Carcinoma Following Resection. *J Hepatol* (2011) 54:497–505. doi: 10.1016/j.jhep.2010.07.044
38. Sokratis T, Kirsten B, Claudia AD, Hossein G, Xiang G, Agnes B, et al. Polymorphonuclear Granulocytes in Human Head and Neck Cancer: Enhanced Inflammatory Activity, Modulation by Cancer Cells and Expansion in Advanced Disease. *Int J Cancer* (2011) 129:2183–93. doi: 10.1002/ijc.25892
39. Marjon KD, Marnell LL, Mold C, Du Clos TW. Macrophages Activated by C-Reactive Protein Through FcγRI Transfer Suppression of Immune Thrombocytopenia. *J Immunol* (2009) 182:1397–403. doi: 10.4049/jimmunol.182.3.1397
40. Inatsu A, Kinoshita M, Nakashima H, Shimizu J, Saitoh D, Tamai S, et al. Novel Mechanism of C-Reactive Protein for Enhancing Mouse Liver Innate Immunity. *Hepatology* (2009) 49:2044–54. doi: 10.1002/hep.22888
41. Matter MS, Marquardt JU, Andersen JB, Quintavalle C, Korokhov N, Stauffer JK, et al. Oncogenic Driver Genes and the Inflammatory Microenvironment Dictate Liver Tumor Phenotype. *Hepatology* (2016) 63:1888–99. doi: 10.1002/hep.28487
42. Budhu A, Forgues M, Ye Q-H, Jia H-L, He P, Zanetti KA, et al. Prediction of Venous Metastases, Recurrence, and Prognosis in Hepatocellular Carcinoma Based on a Unique Immune Response Signature of the Liver Microenvironment. *Cancer Cell* (2006) 10:99–111. doi: 10.1016/j.ccr.2006.06.016
43. Binnewies M, Roberts EW, Kersten K, Chan V, Fearon DF, Merad M, et al. Understanding the Tumor Immune Microenvironment (TIME) for Effective Therapy. *Nat Med* (2018) 24:541–50. doi: 10.1038/s41591-018-0014-x
44. DeNardo DG, Ruffell B. Macrophages as Regulators of Tumour Immunity and Immunotherapy. *Nat Rev Immunol* (2019) 19:369–82. doi: 10.1038/s41577-019-0127-6@

**Conflict of Interest:** The authors declare that the research was conducted in the absence of any commercial or financial relationships that could be construed as a potential conflict of interest.

**Publisher's Note:** All claims expressed in this article are solely those of the authors and do not necessarily represent those of their affiliated organizations, or those of the publisher, the editors and the reviewers. Any product that may be evaluated in this article, or claim that may be made by its manufacturer, is not guaranteed or endorsed by the publisher.

Copyright © 2022 Wang, Li, Huang, Yu, Zheng and Xu. This is an open-access article distributed under the terms of the Creative Commons Attribution License (CC BY). The use, distribution or reproduction in other forums is permitted, provided the original author(s) and the copyright owner(s) are credited and that the original publication in this journal is cited, in accordance with accepted academic practice. No use, distribution or reproduction is permitted which does not comply with these terms.