

Case Report

Unsuccessful Intubation and Stabilization by Laryngeal Mask Airway in the Delivery Room: A Case of Tracheal Atresia

Mark Cody Smith ¹, Autumn Kiefer ¹ and C. Eric Bailey ²

¹Department of Pediatrics, West Virginia University, Morgantown, WV, USA

²Department of Otolaryngology, West Virginia University, Morgantown, WV, USA

Correspondence should be addressed to Mark Cody Smith; mcsmith@hsc.wvu.edu

Received 28 March 2021; Accepted 18 August 2021; Published 27 August 2021

Academic Editor: Mohammad M. A. Faridi

Copyright © 2021 Mark Cody Smith et al. This is an open access article distributed under the Creative Commons Attribution License, which permits unrestricted use, distribution, and reproduction in any medium, provided the original work is properly cited.

A term male newborn infant was apneic at birth, and endotracheal intubation was unsuccessful. He was stabilized for transport with a laryngeal mask airway. Laryngoscopy revealed tracheal atresia with intrathoracic distal tracheoesophageal fistula. A laryngeal mask airway may provide ventilation in tracheal atresia patients with a fistula.

1. Introduction

Over 50% of congenital anomalies are detected by prenatal ultrasound, with improved rates in those with multiple anomalies or high-risk mothers [1, 2]. The sensitivity for lethal anomalies is up to 89% [3], and prenatal detection can allow for life-saving delivery room interventions. For example, tracheal compression by a neck mass historically carried a very high mortality, but a scheduled extrauterine intrapartum treatment (EXIT) procedure with emergent tracheostomy can greatly alter prognosis [4]. However, some airway anomalies are not evident until birth, or in severe cases, until autopsy [5]. Despite appropriate prenatal care, major airway anomalies can impede routine airway management in the delivery room [6]. One of the most severe anomalies is tracheal atresia.

Tracheal atresia (TA) is a rare congenital airway defect with an estimated incidence of less than 1 per 50,000 with a 2:1 male predominance [7]. This lethal anomaly, originally described in 1900, is characterized by the complete absence or interruption of the trachea and is rarely reported in the literature [8]. Faro's classification system is the most comprehensive and categorizes TA into 7 types, A through G, with type B being the most common (46%), followed by types B (31%) and then E (15%) [9]. Other concomitant malformations are often present, most commonly involving

the gastrointestinal system. TA has been associated with VACTERL syndrome, TACRD, Fraser syndrome, CHAOS syndrome, and Turner syndrome [10]. Most of these infants are not diagnosed prenatally and therefore present in the delivery room with severe respiratory distress, cyanosis, no audible cry, and inability to pass the endotracheal tube. Airway management during resuscitation has been accomplished either with mask ventilation as well as unintentional or intentional esophageal intubation. There are only two cases in the literature that were managed via the EXIT procedure in which the infants were diagnosed with CHAOS syndrome prenatally, so TA was known [10]. In this case presentation, we describe the first successful use of laryngeal mask airway (LMA) in the delivery room in management of an infant with TA.

2. Case Presentation

A 3.46 kg, 38 weeks gestation male infant was born at an outside hospital via spontaneous vaginal delivery following an uncomplicated pregnancy with normal amniotic fluid index. He had no spontaneous cry and heart rate was <60 bpm. Despite tactile stimulation, he remained apneic and cyanotic. With bag-mask ventilation, his heart rate increased to 100 bpm, but he remained apneic. Endotracheal intubation was attempted multiple times without success.

Our tertiary care center was contacted for transfer at one hour of life due to persistent apnea with SpO₂ between 70 and 80%. It was initially unclear if provider experience was a factor in the intubation's difficulty.

Our pediatric transport team arrived and found the patient to be mottled, cyanotic, and without spontaneous movement or respiration. He was receiving bag-mask ventilation and frequent gastric decompression due to significant abdominal distension. The transport team attempted intubation with 3.5 mm and 2.5 mm endotracheal tubes (ETT). Neither ETT would pass beyond about 1 cm through the vocal cords. A size 1 laryngeal LMA was placed, and the patient's SpO₂ increased to 80–90%. Pulses remained >100 bpm, and bilateral breath sounds were present. Arterial blood gas (ABG) showed a pH < 6.8, PCO₂ > 140 mmHg, and an incalculable base deficit. Saline boluses and sodium bicarbonate were given for hypoperfusion and marked acidosis. The patient was transported to our institution with a LMA without further decompensation.

On arrival to our institution, diminished musical breath sounds were heard bilaterally, with high pitched stridor and wheezing. The patient's heart rate was 160 bpm, and SpO₂ was 76% with 100% oxygen via LMA. We considered tracheal stenosis, tracheal web, or compression of the airway by a mass, and thus emergently consulted otolaryngologist and anesthesia. Admission radiograph showed the lungs to be well aerated bilaterally via LMA with hazy opacities, hemivertebra at T12, and 11 rib pairs on right (Figure 1). A 3/6 harsh systolic murmur was present. No dysmorphic features were seen on cursory exam, but he was bleeding from the nares. The abdomen was very distended, so gastric suction was resumed which caused immediate bradycardia. Endotracheal intubation was attempted by both the neonatologist and anesthesiologist without success. A thick, pink tissue plane was noted about 1 cm past the patient's normal appearing vocal cords. The tissue did not rupture with gentle pressure of the ETT. There was no cough, gag response, or bleeding from the airway. LMA was placed again, and his heart rate and SpO₂ once again stabilized. Repeat ABG revealed pH 6.8, CO₂ 140 mmHg, O₂ 62 mmHg, an incalculable base deficit, and lactate 8.9 mmol/L. Extremities were held in extension without spontaneous movement. Otolaryngology took the patient for rigid laryngoscopy and tracheostomy. Fresh frozen plasma was infused due to bleeding with an INR of 2.09. Our team prepared to initiate therapeutic hypothermia for severe hypoxic ischemic encephalopathy (HIE) if an airway could be surgically established.

Rigid laryngoscopy showed a blind tracheal pouch just beyond the vocal cords (Figure 2; Supplementary Video (available here)). As air did enter the lungs, esophagoscopy was performed and located a "pinhole" distal tracheoesophageal fistula (TEF). Stomach decompression reduced airflow through the TEF. A tracheostomy could not be performed as the distal trachea could not be accessed suprasternally.

Risks and benefits of transfer for cardiothoracic surgery intervention were discussed with the closest referral center

and his parents. A repeat ABG at four hours of life showed pH 6.81, PCO₂ 104 mmHg, PO₂ 62 mmHg, base deficit 20 mmol/L, and lactate 8.1 mmol/L. Amplitude EEG showed burst suppression, and the patient had clinical seizures. Hypoxic ischemic injury to the liver and heart was evidenced by coagulopathy, elevated troponin-I (167), and elevated creatine kinase (1 093 units/L). Intentional esophageal intubation was performed with a 4.5 mm tube, and the depth was adjusted to optimize SpO₂ and ventilation through the TEF. SpO₂ reached 100%, but he still had periodic cardiorespiratory decompensations. Given the exceeding high mortality of TA and the ongoing evidence of severe HIE, we transitioned to comfort care and the baby died at about 7 hours of life. Postmortem exam revealed bilateral 2, 3 syndactylies of the toes and a deep sacral dimple. Parents declined autopsy, but genetic testing including karyotype (46, XY), comparative genomic hybridization, and Smith–Lemli–Opitz screen were all normal. Given his major and minor anomalies, VACTERL was suspected.

3. Discussion

TA with distal TEF is a rare and almost uniform lethal congenital anomaly. The incidence is estimated at 0.002% of children's hospital admissions [11], with a 2:1 male predominance [12]. The most common type of TA involves fistula formation between the esophagus and carina, with a blind laryngeal pouch. Prenatal diagnosis of TA is unusual but has been described in cases of complete atresia with fetal hydrops and increased lung echogenicity [13, 14]. When a fistula is present, the infant may still develop polyhydramnios, but our patient did not have any prenatal indicators.

In the delivery room, tracheal atresia should be considered in neonates with apnea, absence of crying, and inability to intubate, particularly by skilled providers [15]. A respiratory decompensation triggered by gastric decompression should also raise the suspicion that ventilation may be occurring by an atypical route. Removing excess air from the stomach typically improves ventilation by decreasing pressure on the diaphragm; however, in patients with TA with TEF, gastric decompression can decrease esophageal pressure which decreases flow through a high resistance TEF. Gastric decompression may have triggered periods of bradycardia in our patient. Reflux of gastric secretions or saliva can block airflow through a tiny TEF and predispose to pneumonia, suggesting some long-term benefits of decompression [5].

We also describe the first successful use of a LMA in a patient with TA with TEF. Since prenatal diagnosis is rare, these patients are not necessarily born at tertiary care centers. Stabilization with a LMA may be preferable to intentional esophageal intubation when the diagnosis is still in question since many types of difficult airways can benefit from LMA placement. Bercker described failure of a LMA in a 32 weeks' gestation, a 1500 g neonate with TA with high TEF [6]. Our patient may have responded better due to his larger size or lower position of the TEF. Esophageal intubation still offers the possibility of prolonged ventilation.

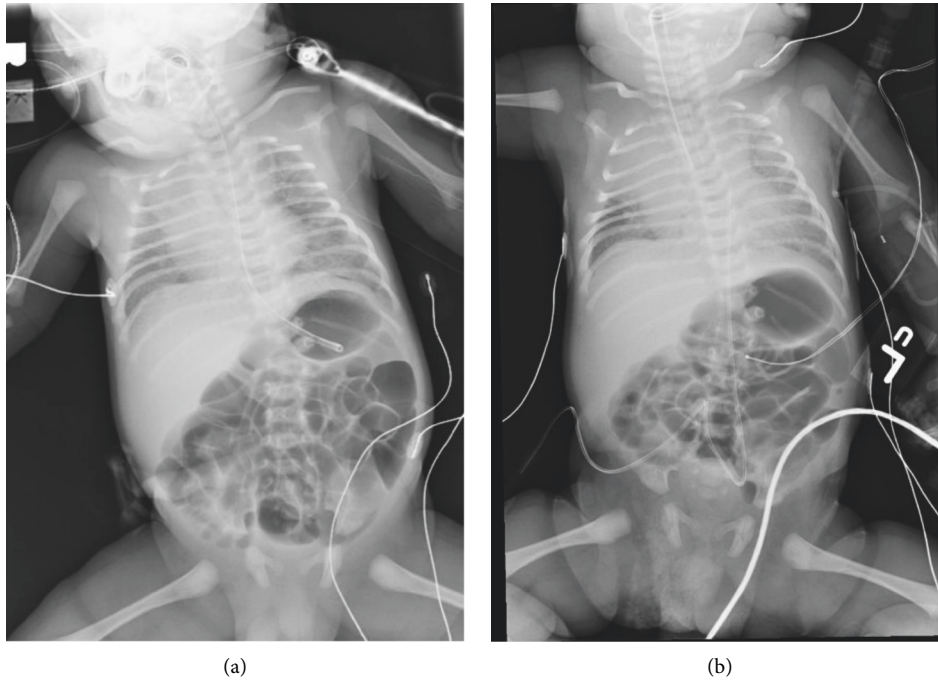

FIGURE 1: Radiograph of the chest and abdomen on admission. (a) The lungs are aerated bilaterally with LMA in place and show hazy parenchymal opacities bilaterally. There is a hemivertebra at T12 and 11 rib pairs on the right. (b) Similar radiograph with the esophageal tube in place in addition to removal of the nasogastric tube and placement of umbilical catheters.

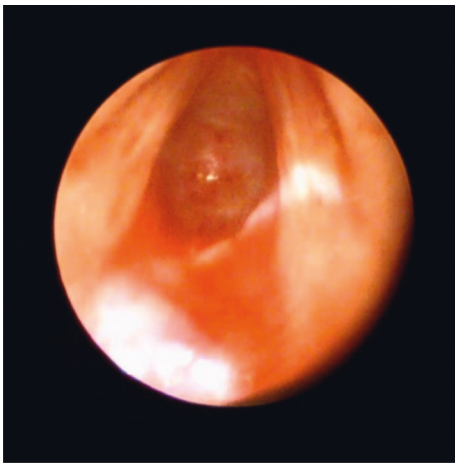

FIGURE 2: Rigid laryngoscopy of vocal cords and subglottis. The petechiae present on the distal wall of the blind-ended laryngeal pouch from previous intubation attempts are noted. No tracheal rings are present.

One child survived 6 weeks with esophageal intubation before dying of pneumonia [16], and another lived 6 years before dying of esophageal hemorrhage [17].

Since tracheostomies are usually unsuccessful in TA, this anomaly will likely remain fatal until a feasible method of long-segment reconstruction is devised [5]. Artificial materials do not grow with the child, and cadaveric grafts are often only temporizing [18]. Current research efforts are focused on neotrachea creation via tissue engineering [19]. However, establishing a patent

airway may only be the first step in changing the poor prognosis for TA patients. Normal lung size is reported at autopsy [20], but the use of tracheal occlusion in congenital diaphragmatic hernia has demonstrated that the normal lung size is still accompanied by surfactant deficiency [21], increased thickness of the adventitia, and pulmonary hypertension [22]. Like congenital diaphragmatic hernia, the lung function may be problematic even when the primary defect is repaired.

4. Conclusion

TA with distal TEF is rare and difficult to diagnose prenatally. TA should be considered in neonates with apnea, absence of crying, inability to intubate, and acute decompensation triggered by gastric decompression. LMA may be successfully used to stabilize and transport the patient until a definitive diagnosis can be made.

Data Availability

No data were used to support this study.

Conflicts of Interest

The authors declare that there are no conflicts of interest.

Acknowledgments

The authors would like to thank Dr. Hope Bueller, Dr. Jason McChesney, and Dr. Ahmed Attaallah for their help in the management of this patient.

Supplementary Materials

Supplementary Video: rigid laryngoscopy of vocal cords and subglottis: the petechiae present on the distal wall of the blind-ended laryngeal pouch from previous intubation attempts are noted. No tracheal rings are present. (*Supplementary Materials*)

References

- [1] P. Boyd, C. Rounding, P. Chamberlain, D. Wellesley, and J. Kurinczuk, "The evolution of prenatal screening and diagnosis and its impact on an unselected population over an 18-year period," *BJOG: An International Journal of Obstetrics and Gynaecology*, vol. 119, no. 9, pp. 1131–1140, 2012.
- [2] A. C. Rossi and F. Prefumo, "Accuracy of ultrasonography at 11–14 Weeks of gestation for detection of fetal structural anomalies," *Obstetrics & Gynecology*, vol. 122, no. 6, pp. 1160–1167, 2013.
- [3] L. F. Gonçalves, P. Jeanty, and J. M. Piper, "The accuracy of prenatal ultrasonography in detecting congenital anomalies," *American Journal of Obstetrics and Gynecology*, vol. 171, no. 6, pp. 1606–1612, 1994.
- [4] R. Rahbar, A. Vogel, L. B. Myers et al., "Fetal surgery in otolaryngology," *Archives of Otolaryngology - Head and Neck Surgery*, vol. 131, no. 5, pp. 393–398, 2005.
- [5] A. Pratap, G. S. Saha, B. K. Bhattacharai et al., "Tracheal agenesis type B: further evidence to a lethal congenital tracheal malformation," *Journal of Pediatric Surgery*, vol. 42, no. 7, pp. 1284–1287, 2007.
- [6] S. Bercker, U. Kornak, C. Bührer, W. Henrich, and T. Kerner, "Tracheal atresia as part of an exceptional combination of malformations," *International Journal of Pediatric Otorhinolaryngology*, vol. 70, no. 6, pp. 1137–1139, 2006.
- [7] S. Ergun, T. Tewfik, and S. Daniel, "Tracheal agenesis: a rare but fatal congenital anomaly," *McGill Journal of Medicine: MJM: an international forum for the advancement of medical sciences by students*, vol. 13, pp. 10–12, 2011.
- [8] H. Hirakawa, S. Ueno, S. Yokoyama et al., "Tracheal agenesis: a case report," *Tokai Journal of Experimental & Clinical Medicine*, vol. 27, pp. 1–7, 2002.
- [9] R. S. Faro, C. D. Goodwin, C. H. Organ et al., "Tracheal agenesis," *The Annals of Thoracic Surgery*, vol. 28, no. 3, pp. 295–299, 1979.
- [10] M. M. Smith, A. Huang, M. Labbé, J. Lubov, and L. H. P. Nguyen, "Clinical presentation and airway management of tracheal atresia: a systematic review," *International Journal of Pediatric Otorhinolaryngology*, vol. 101, pp. 57–64, 2017.
- [11] H. J. Manschot, J. N. Van Den Anker, and D. Tibboel, "Tracheal agenesis," *Anaesthesia*, vol. 49, pp. 788–790, 1994.
- [12] M. B. Van Veenendaal, K. D. Liem, and H. A. M. Marres, "Congenital absence of the trachea," *European Journal of Pediatrics*, vol. 159, no. 1-2, pp. 8–13, 2000.
- [13] P. Chaemsaitong, T. Chansoon, B. Chanrachakul, S. Worawichawong, S. Wongwaisayawan, and P. Promsonthi, "Prenatal diagnosis and pathology of laryngeal atresia in congenital high airway obstruction syndrome," *Case Reports in Radiology*, vol. 2012, Article ID 616905, 2012.
- [14] B. Artunc Ulkumen, H. G. Pala, N. Nese, S. Tarhan, and Y. Baytur, "Prenatal diagnosis of congenital high airway obstruction syndrome: report of two cases and brief review of the literature," *Case Reports in Obstetrics and Gynecology*, vol. 2013, Article ID 728974, 2013.
- [15] J. L. Wei, D. Rodeberg, and D. M. Thompson, "Tracheal agenesis with anomalies found in both VACTERL and TACRD associations," *International Journal of Pediatric Otorhinolaryngology*, vol. 67, no. 9, pp. 1013–1017, 2003.
- [16] E. W. Fonkalsrud, R. R. Martelle, and J. V. Maloney, "Surgical treatment of tracheal agenesis," *The Journal of Thoracic and Cardiovascular Surgery*, vol. 45, no. 4, pp. 520–525, 1963.
- [17] H. Soh, H. Kawahawa, K. Imura et al., "Tracheal agenesis in a child who survived for 6 years," *Journal of Pediatric Surgery*, vol. 34, no. 10, pp. 1541–1543, 1999.
- [18] E. J. Propst, J. D. Prager, J. Meinzen-Derr, S. L. Clark, R. T. Cotton, and M. J. Rutter, "Pediatric tracheal reconstruction using cadaveric homograft," *Archives of Otolaryngology - Head and Neck Surgery*, vol. 137, no. 6, pp. 583–590, 2011.
- [19] M. Weidenbecher, H. M. Tucker, D. A. Gilpin, and J. E. Dennis, "Tissue-engineered trachea for airway reconstruction," *The Laryngoscope*, vol. 119, no. 11, pp. 2118–2123, 2009.
- [20] C. M. Haben, J. M. Rappaport, and K. D. Clarke, "Tracheal agenesis 1 no competing interests declared," *Journal of the American College of Surgeons*, vol. 194, no. 2, pp. 217–222, 2002.
- [21] A. Benachi, B. Chailley-Heu, A.-L. Delezoide et al., "Lung growth and maturation after tracheal occlusion in diaphragmatic hernia," *American Journal of Respiratory and Critical Care Medicine*, vol. 157, no. 3, pp. 921–927, 1998.
- [22] R. Elattal, B. S. Rich, C. M. Harmon, and O. J. Muensterer, "Pulmonary alveolar and vascular morphometry after gel plug occlusion of the trachea in a fetal rabbit model of CDH," *International Journal of Surgery*, vol. 11, no. 7, pp. 558–561, 2013.