Cancer Imaging (2009) **9,** S30–S37
DOI: 10.1102/1470-7330.2009.9008

CI

e-med
www.e-med.org.uk

Imaging and management of the incidentally discovered renal mass

Jonathon Willatt and Isaac R. Francis

University of Michigan Hospitals, Ann Arbor, MI, USA

Corresponding address: Isaac R. Francis, Department of Radiology, 1500 E. Medical Center Drive, Ann Arbor, MI 48109-0030, USA.
Email: ifrancis@umich.edu

Abstract

Improvements in imaging technology and the expanding use of imaging have led to a rapid increase in the discovery of incidental renal lesions. These can present both the radiologist and the referring clinician with diagnostic dilemmas. This article addresses the most frequently encountered lesions and provides a framework for the diagnostic and management pathways for both solid and cystic lesions.

Keywords: *Incidental renal masses; simple cysts; solid renal masses; malignant causes; oncocytomas; angiomyolipomas.*

Introduction

Incidental renal masses are very common. Cross-sectional imaging identifies renal masses in more than half of patients over the age of 50 years[1,2]. Most of these masses are benign[3,4]. However, some incidental masses cannot be accurately characterized as to their nature as they are too small or do not demonstrate typical features.

Imaging modalities and techniques

Computed tomography (CT) and magnetic resonance imaging (MRI) are the two techniques most often used to evaluate renal masses; focused renal ultrasonography is used in some select instances. For the evaluation of small masses and to optimize their characterization, it is important to use thin-section multiphase CT or MR scanning techniques (3–5 mm) both before and after the administration of intravenous contrast material. [4–7]. MRI should be considered in young patients, in women of child-bearing age, and in those requiring multiple follow-up examinations, such as those with genetic syndromes like von Hippel–Lindau disease, in order to limit radiation exposure. In addition, one should consider using MRI instead of CT for renal masses measuring less than 2 cm.

Incidental solid renal masses

Incidentally discovered solid renal masses can be of benign and malignant etiologies. Benign entities include oncocytomas, angiomyolipomas, and rarely metanephric adenomas and leiomyomas[8,9]. If there is a history of a known extrarenal primary malignancy, both solid benign renal masses and renal cell carcinomas should still be considered as possibilities in addition to metastatic disease[10]. This is because only between 50 and 85% of solid renal masses in patients with a history of extrarenal primary malignancy will prove to be metastases[11,12].

In a study of 2770 resected renal masses, 12.8% were benign. The majority of these masses were oncocyotmas and angiomyolipomas. When stratified according to size, the proportion of benign masses increased from 25% for masses <3 cm to 40% for masses <1 cm[13].

The recent increase in the incidence of detection of incidental renal carcinomas is related to an increase in the use of cross-sectional imaging modalities for a variety of clinical indications[14]. Most incidentally discovered renal cell carcinomas are small low stage tumors[14–16]. In addition, it seems that the smaller cancers (<1 cm in size) exhibit less aggressive clinical behaviors[13,17–19], although this remains controversial. Some studies show that some small cancers can be aggressive[20–22]. Despite the increase in detection of small renal cancers and their

1470-7330/09/000030 + 08

early resection, the mortality rate from renal carcinomas has not declined. This is explained in part by the fact that although smaller incidental cancers are being detected and treated, the rate of discovery of large aggressive cancers has not declined and it is these which contribute to the high mortality rates[23].

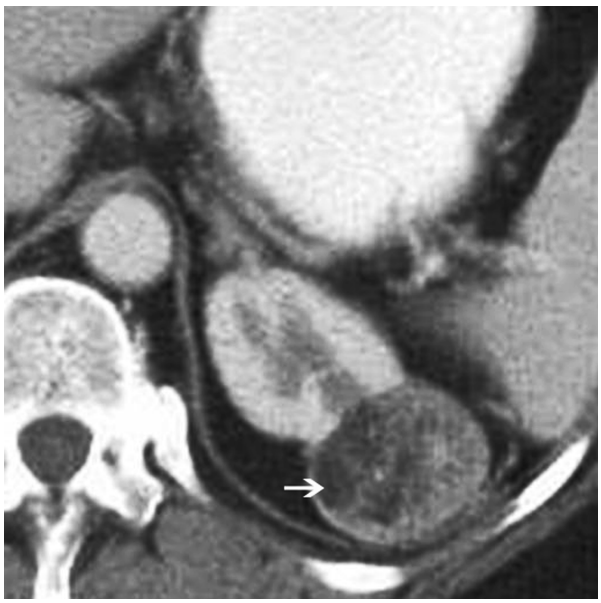

Figure 1 **Angiomyolipoma. Contrast-enhanced axial image shows fat-containing mass consistent with an angiomyolipoma (arrow).**

Angiomyolipomas

Almost all renal masses containing macroscopic fat are angiomyolipomas. These can be diagnosed with CT (Fig. 1) or MRI[24]. When MRI is used the India ink artifact at the interface of the fatty components of the angiomyolipoma and the non-fatty components of the renal parenchyma on T1-weighted chemical shift imaging indicates the presence of macroscopic fat[25] (Fig. 2). A diagnosis of angiomyolipoma should be not be made only on the basis of loss of signal intensity of the internal components on out-of-phase imaging as clear cell renal carcinomas can also lose signal intensity by virtue of their intracellular lipid content[26] (Fig. 3). Very rarely renal cell carcinomas contain macrosopic fat, thereby mimicking an angiomyolipoma. These prove to be a diagnostic problem but most fat-containing renal cell carcinomas also contain calcium[27–30], a feature that is rare in angiomyolipomas.

Approximately 5% of angiomyolipomas contain little or no fat and these also pose a diagnostic challenge as they mimic other solid renal masses including renal cell carcinoma[31,32]. MRI may be useful in this circumstance. Angiomyolipomas contain smooth muscle which is typically hypointense on T2-weighted images[31,33], in contrast to clear cell carcinoma which is usually hyperintense on T2-weighted images[34–36]. However, papillary renal carcinomas are also typically hypointense on T2-weighted images and therefore can be similar in appearance to atypical angiomyolipomas containing little or no fat[35,37–38]. In these cases a biopsy is required to

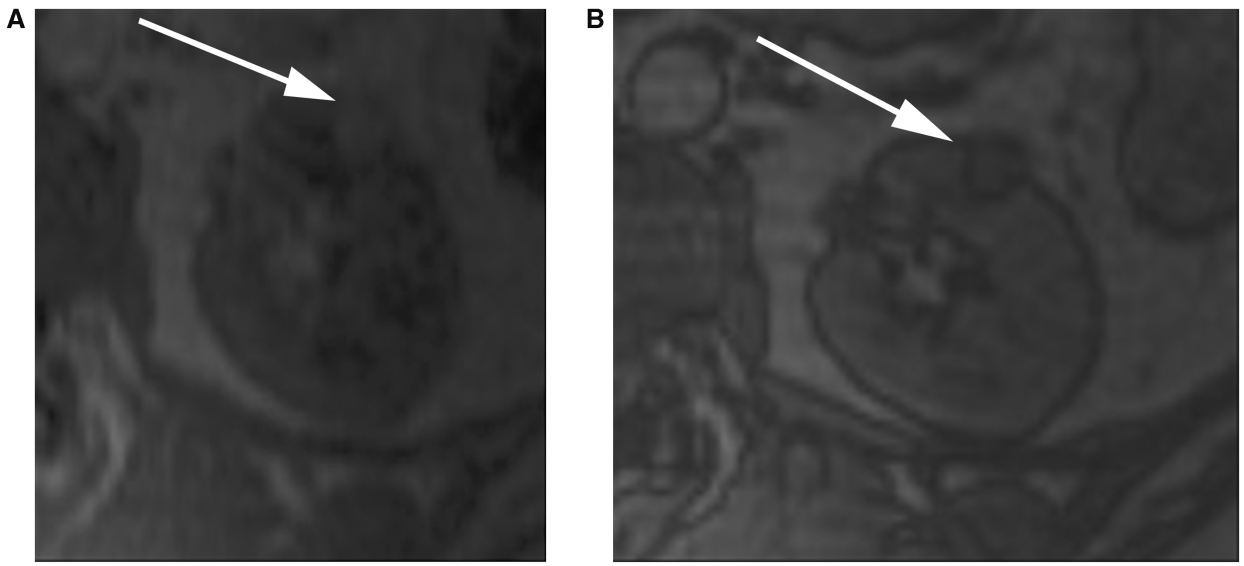

Figure 2 **Angiomyolipoma. In-phase (A) and out-of-phase (B) axial images demonstrate loss of signal intensity within the mass indicating the presence of intracellular lipid. In addition, at the interface of the angiomyolipoma and the renal parenchyma there is an India Ink artifact (arrow) indicating that the lesion contains macroscopic fat, diagnostic of an angiomyolipoma.**

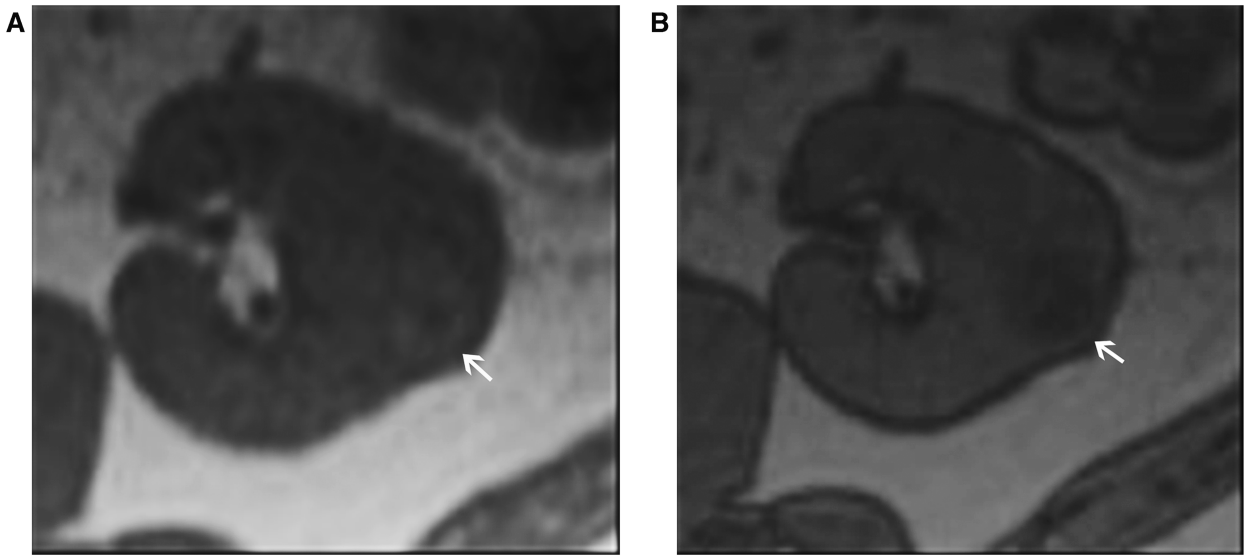

Figure 3 **Clear cell renal carcinoma. In-phase (A) and out-of-phase (B) axial MR images show a mass in the left kidney (arrows) with loss of signal intensity on out-of-phase images. There is no India Ink artifact at the interface of the mass and the renal parenchyma.**

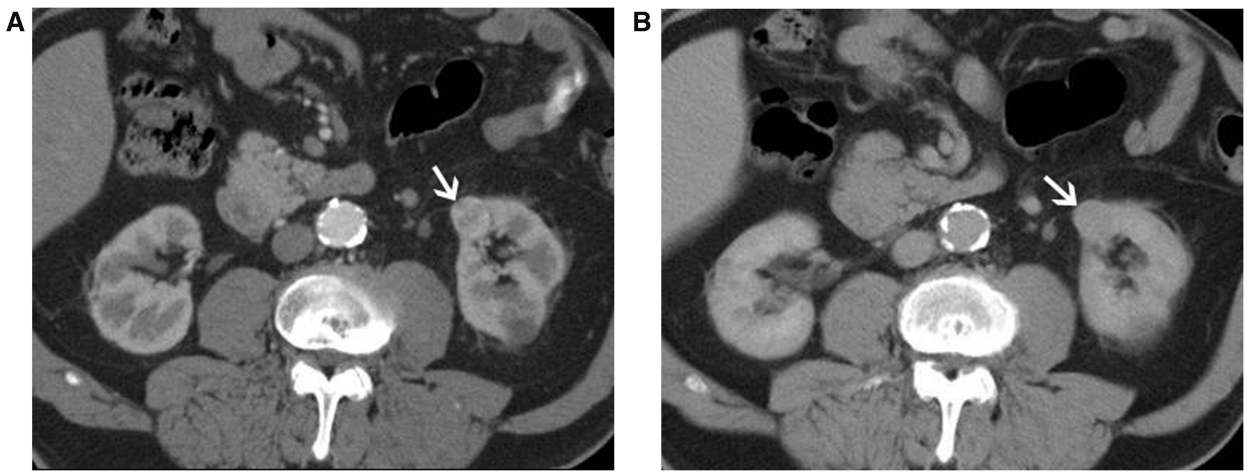

Figure 4 **Oncocytoma. Axial contrast-enhanced CT images demonstrate an enhancing mass (arrow) in the corticomedullary phase (a) and nephrographic phase (b) which cannot be distinguished from renal cell carcinoma.**

distinguish the two. The development of stains specific for smooth muscle and melanosyme-associated protein HMB-45 has led to improved accuracy in the diagnosis of angiomyolipomas[39]. Cytokeratin is also absent in angiomyolipomas but seen often in renal cancers.

Oncocytomas

These benign tumors may demonstrate some features, such as the presence of a central scar and homogeneous brisk enhancement following intravenous contrast administration (Figs. 4 and 5) that can be used to suggest the diagnosis[40–42]. However, none of these signs are diagnostic, and therefore historically these tumors have undergone surgical resection for definitive diagnosis and treatment. Oncocytomas and some renal cancers contain oncocytes and tissue aspiration biopsy has in the past been unreliable in differentiating between these two entities[43–48]. However, recent advances in histopathology and immunohistochemistry have led to improvements and the use of a combination of Hale's colloidal iron stain and cytokeratin 7 stains leads to confident diagnosis in most cases[39,43].

Incidental cystic renal masses

The Bosniak classification has been used as a clinical guide in the diagnosis and management of renal cystic

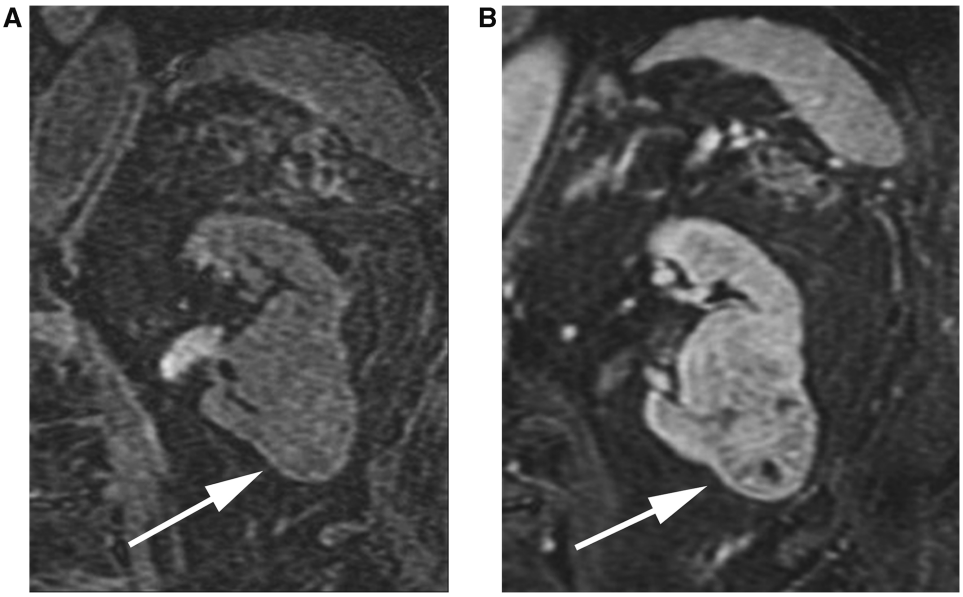

Figure 5 **Oncocytoma. Coronal pre- (a) and post-contrast (b) enhanced T1-weighted images shows an enhancing mass (arrows) which has a non-specific appearance.**

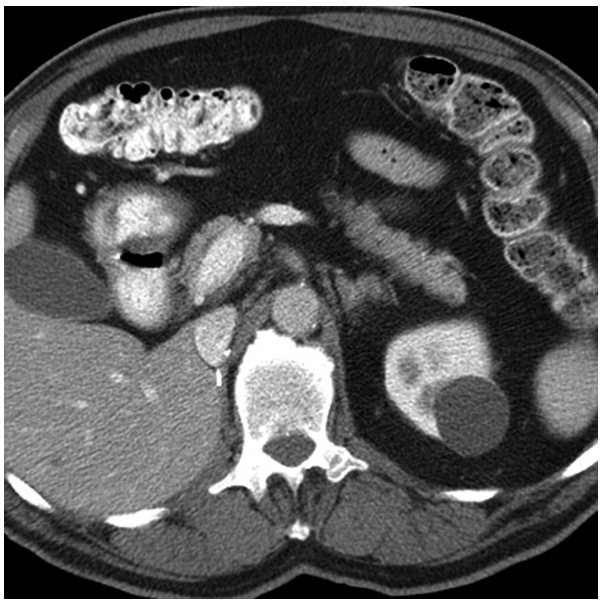

Figure 6 **Simple renal cyst, Bosniak category I. Axial contrast-enhanced CT shows a smooth homogeneous simple cyst in the left kidney with no septations and an imperceptible wall.**

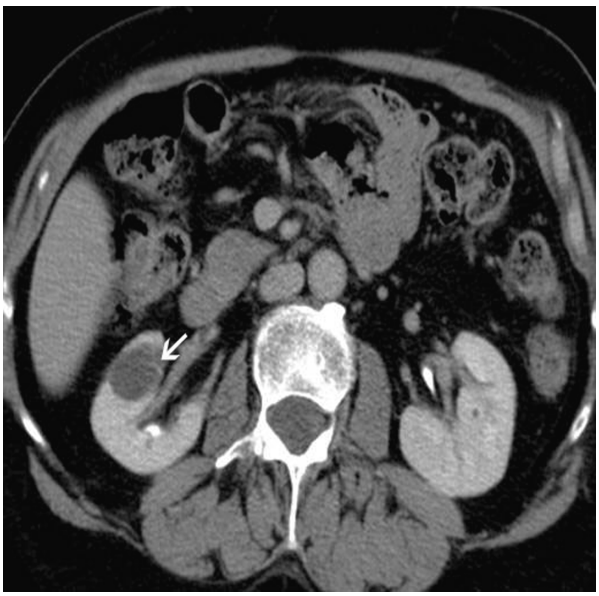

Figure 7 **Minimally complicated cyst Bosniak category II. Axial contrast-enhanced CT shows a right renal cyst with a thin septation (arrow).**

lesions[4]. If a lesion measures less than 20 HU on CT, does not contain septations, mural nodules or calcification and has an imperceptible wall, it fulfills the criteria of a simple cyst and is designated as a category I lesion (Fig. 6). Category II lesions are also benign lesions and appear as minimally complicated cysts that contain a few hairline-thin septa in which perceived enhancement may be seen (Fig. 7). Fine calcifications or a short segment of thickened calcification may be present in either the wall or septa. Hyperdense cysts are also included as category II lesions. These usually measure greater than 20 HU on unenhanced images, are homogeneous and show no enhancement following intravenous contrast administration (Fig. 8). Hyperdense cysts measuring ≤ 3 cm in size and fulfilling these criteria can be considered as benign and do not require follow-up. Category II F[49,50] lesions require a period of follow-up before making a decision as

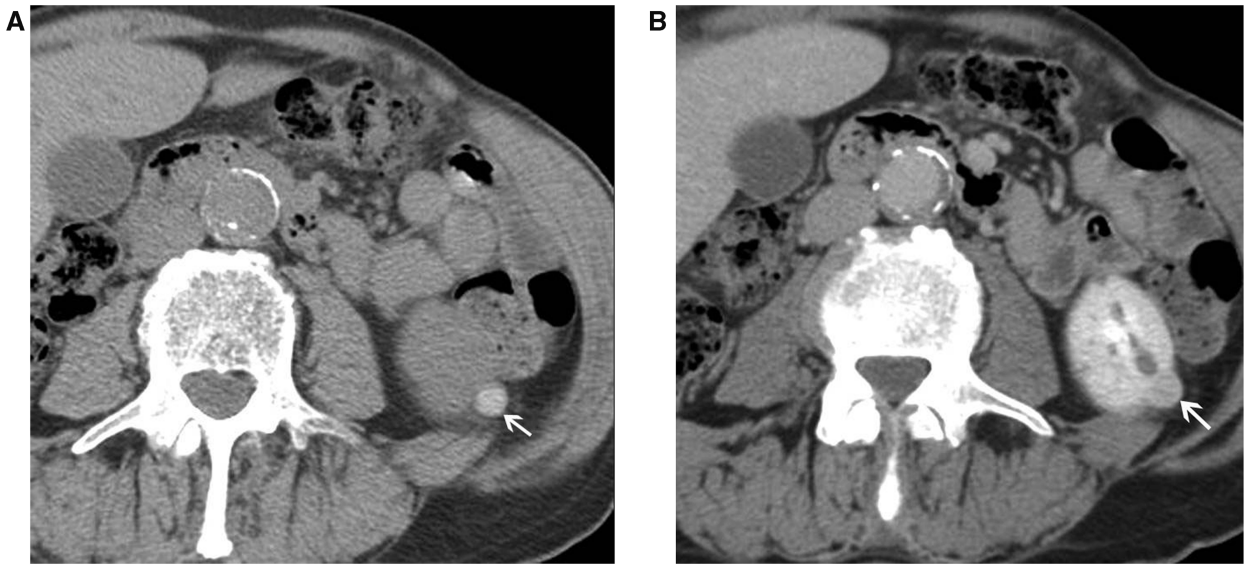

Figure 8 **Hyperdense cyst. Axial unenhanced (A) and enhanced (B) CT images show a small left lower pole mass (arrows) which is hyperdense on unenhanced imaging (a) and which shows no significant post-contrast enhancement.**

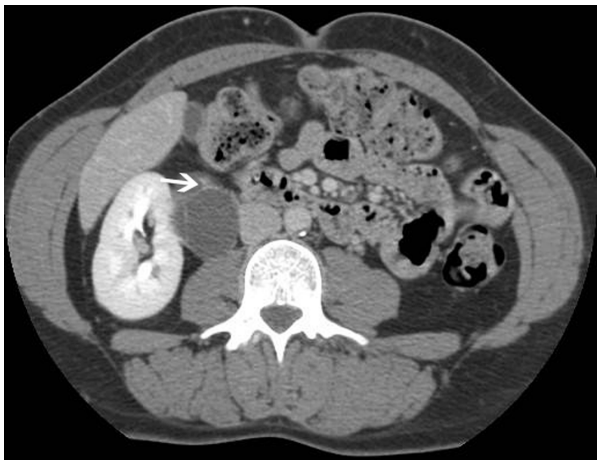

Figure 9 **Cystic RCC, Bosniak category III. Axial contrast-enhanced CT shows a right renal cystic lesion with septations and a mural nodule (arrow).**

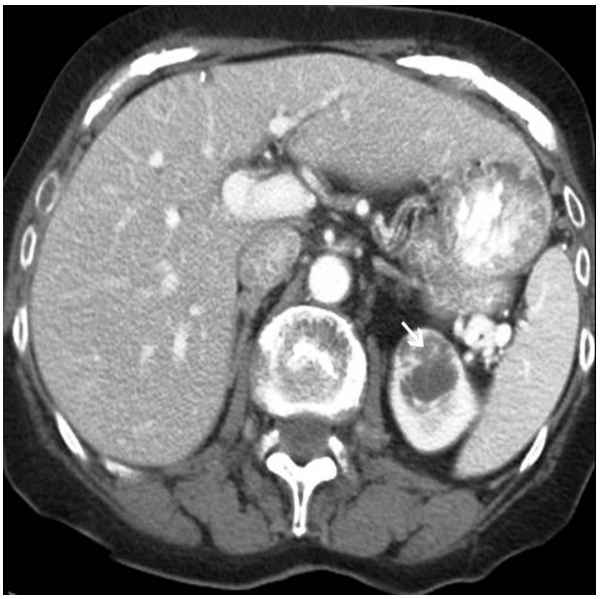

Figure 10 **Renal cell carcinoma with cystic degeneration, Bosniak category IV. Axial contrast-enhanced CT shows a cystic left upper pole lesion with thickened and nodular enhancing septa (arrow).**

to whether they are benign or not, as they may have multiple hairline septa, may contain thick irregular or nodular calcifications and may have smooth thickened walls or septa. Hyperdense homogeneous masses greater than 3 cm in size which are completely surrounded by renal parenchyma also fall into this category. The recommended intervals for follow-up are 6 and 12 months, followed by yearly studies for 5 years. Category III lesions are indeterminate. Imaging cannot reliably distinguish between benign and malignant lesions in this category. Some cases of hemorrhagic or infected cysts, multilocular cystic nephroma and cystic renal cell carcinoma fall into this category. These lesions contain thick walls or septa that demonstrate enhancement (Fig. 9). Category IV lesions contain all or some of the features of category III lesions, but in addition have enhancing soft tissue components (Fig. 10).

Although size alone cannot be used to characterize whether a cystic lesion is benign or malignant, Bosniak recommends that lesions under 1 cm in size that have the imaging features of simple cysts in otherwise healthy subjects can be presumed to be benign[51]. A cystic lesion in the 1–2 cm size range is most likely to be benign

except in a patient with a genetic predisposition to developing renal cancer.

Management of incidental renal masses

Options for the management of incidentally discovered renal masses include the use of other imaging modalities to enable further characterization, observation using follow-up imaging, biopsy, ablative therapy and minimally invasive nephron-sparing or radical surgery[52]. Clinical history and patient demographics have to be taken into consideration when making a decision on the management of the renal mass. Factors such as age, life expectancy, other co-existing morbidities and patient preference all play a major role in management decisions[52].

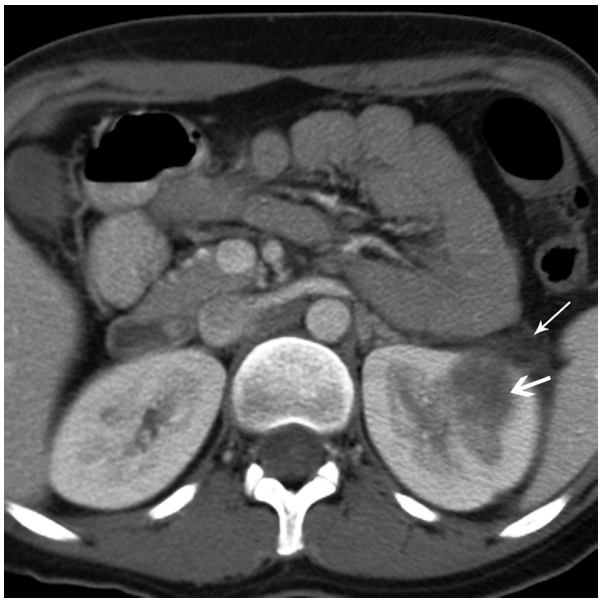

Figure 11 **Renal abscess. Contrast-enhanced axial CT shows an ill-defined left upper pole mass (thick arrow) with perinephric stranding (thin arrow).**

Management strategy for cystic renal lesions

Category I and II lesions can be ignored. Category IIF lesions can be observed with imaging at 6 and 12 months and yearly follow-up for 5 years. Category III and IV lesions are surgical lesions[4], except in patients who have limited life expectancy or comorbidities that would preclude surgery. In these patients observation may be appropriate[52]. Percutaneous ablative therapies may also be considered for category IV lesions in elderly patients or those with comorbidities that preclude surgery[53–56]. In patients who have life-threatening conditions or limited life expectancy, cystic lesions that cannot be characterized and measure under 1.5 cm need not undergo observation with follow-up imaging[51,52].

Management strategy for solid renal lesions

Inflammatory masses (Fig. 11), vascular "mass-like" lesions (Fig. 12) and angiomyolipomas should be excluded by appropriate clinical history and follow-up, by imaging or biopsy[53]. Most small solid masses under 1 cm in size are too difficult to biopsy but are probably benign. These can be observed by follow-up imaging studies at between 3 and 6 months initially and then annually until they reach an adequate size suitable for biopsy[52]. Solid masses larger than 3 cm can be removed with nephron-sparing surgery if they have been proven to represent renal cell carcinoma or if the imaging

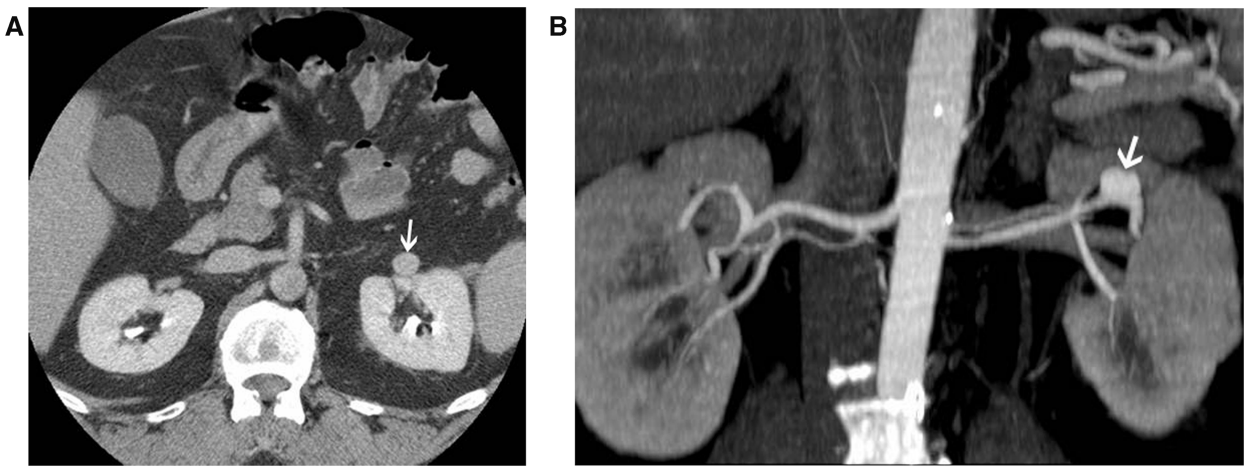

Figure 12 **Contrast-enhanced axial CT during the nephrographic phase (A) showing a homogeneous enhancing mass (arrow) in the left renal hilum. A dedicated CT with arterial phase imaging with reformatted images (B) shows that the lesion is a pseudoaneurysm (arrow).**

features are suggestive of renal carcinoma. Masses measuring 1–3 cm should also be removed surgically unless they have imaging features of atypical angiomyolipomas and oncocytomas, in which case a percutaneous biopsy and immunohistochemical staining should be used to exclude these diagnoses[39,43–48,52]. However, there is a growing trend in the use of ablative techniques for the treatment of solid renal tumors in patients who are poor surgical candidates because of co-existing comorbidities. Recently reported long-term data regarding the effectiveness of these techniques is promising for their use in this subset of patients[53–57].

Role of image-guided biopsy for renal masses

Established indications for renal mass biopsy are: (a) renal mass and known extrarenal malignancy, (b) renal mass with imaging features suggestive of unresectable renal cancer, (c) renal mass that may be due to an infection, (d) renal mass suspicious for malignancy and surgical comorbidity[39]. Expanded indications for biopsy have emerged more recently including: (a) small enhancing masses, (b) masses undergoing thermal ablation[39,58]. Although controversial, some advocate biopsy of indeterminate cystic renal masses (Bosniak category III).

Newer cytological and immunohistochemistry techniques have enhanced the ability to diagnose atypical angiomyolipomas and oncocytomas. The melanosyme-associated protein, HMB-45, is expressed in angiomyolipomas[59,60] but not in renal cell carcinomas. Angiomyolipomas also stain with smooth muscle actin, which is not present in most renal cancers. In the past, oncocytomas could not be distinguished from oncocytic renal carcinomas such as granular cell carcinoma, chromophobe renal carcinoma and the eosinophilic variant of papillary renal carcinoma, as these tumors all contain oncocytes. However, new immunocytochemical techniques now help distinguish oncocytomas from these renal cancers. Oncocytomas and chromophobe renal carcinomas do not stain with vimentin; granular cell carcinomas and the eosinophilic variant of papillary renal carcinomas are positive. Oncocytomas and chromophobe renal carcinomas can be distinguished as the latter stain with Hale colloidal iron stain and oncocytomas do not[39,42–48,58].

References

[1] Kissane JM. Congenital malformations. In: Hepinstall JM, editor. Pathology of the kidney. Boston, MA: Little: Brown; 1974, p. 69–119.

[2] Tada S, Yamagishi J, Kobayashi H, Hata Y, Kobari T. The incidence of simple renal cyst by computed tomography. Clin Radiol 1983; 34: 437–39.

[3] Bosniak MA. The small (less than or equal to 3.0 cm) renal parenchymal tumor: detection, diagnosis, and controversies. Radiology 1991; 179: 307–17.

[4] Bosniak MA. The current radiological approach to renal cysts. Radiology 1986; 158: 1–10.

[5] Nascimento AB, Mitchell DG, Zhang XM, Kamishima T, Parker L, Holland GA. Rapid MR imaging detection of renal cysts: age-based standards. Radiology 2001; 221: 628–32. doi:10.1148/radiol.2213010178. PMid:11719656.

[6] Israel GM, Hindman N, Bosniak MA. Evaluation of cystic renal masses: comparison of CT and MR imaging by using the Bosniak classification system. Radiology 2004; 231: 365–71. doi:10.1148/radiol.2312031025. PMid:15128983.

[7] Rofsky NM, Weinreb JC, Bosniak MA, Libes RB, Birnbaum BA. Renal lesion characterization with gadolinium-enhanced MR imaging: efficacy and safety in patients with renal insufficiency. Radiology 1991; 180: 85–9.

[8] Fielding JR, Visweswaran A, Silverman SG, Granter SR, Renshaw AA. CT and ultrasound features of metanephric adenoma in adults with pathologic correlation. J Comput Assist Tomogr 1999; 23: 441–4. doi:10.1097/00004728-199905000-00020. PMid:10348452.

[9] Jinzaki M, Tanimoto A, Mukai M, *et al.* Double-phase helical CT of small renal parenchymal neoplasms: correlation with pathologic findings and tumor angiogenesis. J Comput Assist Tomogr 2000; 24: 835–42. doi:10.1097/00004728-200011000-00002. PMid:11105696.

[10] Mitnick JS, Bosniak MA, Rothberg M, Megibow AJ, Raghavendra BN, Subramanyam BR. Metastatic neoplasm to the kidney studied by computed tomography and sonography. J Comput Assist Tomogr 1985; 9: 43–9.

[11] Bracken RB, Chica G, Johnson DE, Luna M. Secondary renal neoplasms: an autopsy study. South Med J 1979; 72: 806–7.

[12] Rybicki FJ, Shu KM, Cibas ES, Fielding JR, vanSonnenberg E, Silverman SG. Percutaneous biopsy of renal masses: sensitivity and negative predictive value stratified by clinical setting and size of masses. Am J Roentgenol 2003; 180: 1281–7.

[13] Frank I, Blute ML, Cheville JC, Lohse CM, Weaver AL, Zincke H. Solid renal tumors: an analysis of pathological features related to tumor size. J Urol 2003; 170: 2217–20. doi:10.1097/01.ju.0000095475.12515.5e. PMid:14634382.

[14] Chow WH, Devesa SS, Warren JL, Fraumeni Jr JF. Rising incidence of renal cell cancer in the United States. JAMA 1999; 281: 1628–31. doi:10.1001/jama.281.17.1628. PMid:10235157.

[15] Homma Y, Kawabe K, Kitamura T, *et al.* Increased incidental detection and reduced mortality in renal cancer: recent retrospective analysis at eight institutions. Int J Urol 1995; 2: 77–80. doi:10.1111/j.1442-2042.1995.tb00428.x. PMid:7553292.

[16] Luciani LG, Cestari R, Tallarigo C. Incidental renal cell carcinoma-age and stage characterization and clinical implications: study of 1092 patients (1982–1997). Urology 2000; 56: 58–62. doi:10.1016/S0090-4295(00)00534-3. PMid:10869624.

[17] Bosniak MA, Birnbaum BA, Krinsky GA, Waisman J. Small renal parenchymal neoplasms: further observations on growth. Radiology 1995; 197: 589–97.

[18] Kassouf W, Aprikian AG, Laplante M, Tanguay S. Natural history of renal masses followed expectantly. J Urol 2004; 171: 111–13. doi:10.1097/01.ju.0000102409.69570.f5. PMid:14665856.

[19] Rendon RA, Stanietzky N, Panzarella T, *et al.* The natural history of small renal masses. J Urol 2000; 164: 1143–7. doi:10.1016/S0022-5347(05)67129-7. PMid:10992354.

[20] Chawla SN, Crispen PL, Hanlon AL, Greenberg RE, Chen DY, Uzzo RG. The natural history of observed enhancing renal masses: meta-analysis and review of the world literature. J Urol 2006; 175: 425–31. doi:10.1016/S0022-5347(05)00148-5. PMid:16406965.

[21] Hsu RM, Chan DY, Siegelman SS. Small renal cell carcinomas: correlation of size with tumor stage, nuclear grade, and histologic subtype. AJR Am J Roentgenol 2004; 182: 551–7.

[22] Oda T, Miyao N, Takahashi A, *et al.* Growth rates of primary and metastatic lesions of renal cell carcinoma. Int J Urol 2001; 8: 473–7. doi:10.1046/j.1442-2042.2001.00353.x. PMid:11683965.
[23] Hollingsworth JM, Miller DC, Daignault S, Hollenbeck BK. Rising incidence of small renal masses: a need to reassess treatment effect. J Natl Cancer Inst 2006; 98: 1331–4.
[24] Bosniak MA, Megibow AJ, Hulnick DH, Horii S, Raghavendra BN. CT diagnosis of renal angiomyolipoma: the importance of detecting small amounts of fat. AJR Am J Roentgenol 1988; 151: 497–501.
[25] Israel GM, Hindman N, Hecht E, Krinsky G. The use of opposed-phase chemical shift MRI in the diagnosis of renal angiomyolipomas. AJR Am J Roentgenol 2005; 184: 1868–72.
[26] Outwater EK, Bhatia M, Siegelman ES, Burke MA, Mitchell DG. Lipid in renal clear cell carcinoma: detection on opposed phase gradient-echo MR images. Radiology 1997; 205: 103–7.
[27] Castoldi MC, Dellafiore L, Renne G, Schiaffino E, Casolo F. CT demonstration of liquid intratumoral fat layering in a necrotic renal cell carcinoma. Abdom Imaging 1995; 20: 483–5. doi:10.1007/BF01213279. PMid:7580792.
[28] Helenon O, Chretien Y, Paraf F, Melki P, Denys A, Moreau JF. Renal cell carcinoma containing fat: demonstration with CT. Radiology 1993; 188: 429–30.
[29] Lesavre A, Correas JM, Merran S, Grenier N, Vieillefond A, Helenon O. CT of papillary renal cell carcinomas with cholesterol necrosis mimicking angiomyolipomas. AJR Am J Roentgenol 2003; 181: 143–5.
[30] Strotzer M, Lehner KB, Becker K. Detection of fat in a renal cell carcinoma mimicking angiomyolipoma. Radiology 1993; 188: 427–8.
[31] Jinzaki M, Tanimoto A, Narimatsu Y, *et al.* Angiomyolipoma: imaging findings in lesions with minimal fat. Radiology 1997; 205: 497–502.
[32] Kim JK, Park SY, Shon JH, Cho KS. Angiomyolipoma with minimal fat: differentiation from renal cell carcinoma at biphasic helical CT. Radiology 2004; 230: 677–84. doi:10.1148/radiol.2303030003. PMid:14990834.
[33] Hosokawa Y, Kinouchi T, Sawai Y, *et al.* Renal angiomyolipoma with minimal fat. Int J Clin Oncol 2002; 7: 120–123.
[34] Amendola MA, Bree RL, Pollack HM, *et al.* Small renal cell carcinomas: resolving a diagnostic dilemma. Radiology 1988; 166: 637–41.
[35] Shinmoto H, Yuasa Y, Tanimoto A, *et al.* Small renal cell carcinoma: MRI with pathologic correlation. J Magn Reson Imaging 1998; 8: 690–4. doi:10.1002/jmri.1880080327. PMid:9626888.
[36] Yamashita Y, Honda S, Nishiharu T, Urata J, Takahashi M. Detection of pseudocapsule of renal cell carcinoma with MR imaging and CT. AJR Am J Roentgenol 1996; 166: 1151–5.
[37] Yoshimitsu K, Kakihara D, Irie H, *et al.* Papillary renal carcinoma: diagnostic approach by chemical shift gradient-echo and echo-planar MR imaging. J Magn Reson Imaging 2006; 23: 339–44. doi:10.1002/jmri.20509. PMid:16456822.
[38] Sussman SK, Glickstein MF, Krzymowski GA. Hypointense renal cell carcinoma: MR imaging with pathologic correlation. Radiology 1990; 177: 495–7.
[39] Silverman SG, Gan YU, Mortele KJ, Tuncali K, Cibas ES. Renal masses in the adult patient: the role of percutaneous biopsy. Radiology 2006; 240: 6–22. doi:10.1148/radiol.2401050061. PMid:16709793.
[40] Davidson AJ, Hayes WS, Hartman DS, McCarthy WF, Davis Jr CJ. Renal oncocytoma and carcinoma: failure of differentiation with CT. Radiology 1993; 186: 693–6.
[41] Harmon WJ, King BF, Lieber MM. Renal oncocytoma: magnetic resonance imaging characteristics. J Urol 1996; 155: 863–7. doi:10.1016/S0022-5347(01)66329-8. PMid:8583594.
[42] Quinn MJ, Hartman DS, Friedman AC, *et al.* Renal oncocytoma: new observations. Radiology 1984; 153(1): 49–53.
[43] Liu J, Fanning CV. Can renal oncocytomas be distinguished from renal cell carcinoma on fine-needle aspiration specimens? A study of conventional smears in conjunction with ancillary studies. Cancer 2001; 93: 390–7. doi:10.1002/cncr.10141. PMid:11748579.
[44] Wiatrowska BA, Zakowski MF. Fine-needle aspiration biopsy of chromophobe renal cell carcinoma and oncocytoma: comparison of cytomorphologic features. Cancer 1999; 87: 161–7. doi:10.1002/(SICI)1097-0142(19990625)87:3<161::AID-CNCR10>3.0.CO;2-I. PMid:10385448.
[45] Chao DH, Zisman A, Pantuck AJ, Freedland SJ, Said JW, Belldegrun AS. Changing concepts in the management of renal oncocytoma. Urology 2002; 59: 635–42. doi:10.1016/S0090-4295(01)01630-2. PMid:11992832.
[46] Akhtar M, Ali MA. Aspiration cytology of chromophobe cell carcinoma of the kidney. Diagn Cytopathol 1995; 13: 287–94. doi:10.1002/dc.2840130403. PMid:8599910.
[47] Alanen KA, Tyrkko JE, Nurmi MJ. Aspiration biopsy cytology of renal oncocytoma. Acta Cytol 1985; 29: 859–62.
[48] Granter SR, Renshaw AA. Fine-needle aspiration of chromophobe renal cell carcinoma: analysis of six cases. Cancer 1997; 81: 122–8. doi:10.1002/(SICI)1097-0142(19970425)81:2<122::AID-CNCR6>3.0.CO;2-U. PMid:9126140.
[49] Israel GM, Bosniak MA. Follow-up CT of moderately complex cystic lesions of the kidney (Bosniak category IIF). AJR Am J Roentgenol 2003; 181: 627–33.
[50] Israel GM, Bosniak MA. Calcification in cystic renal masses: is it important in diagnosis? Radiology 2003; 226: 47–52. doi:10.1148/radiol.2261011704. PMid:12511667.
[51] Bosniak MA, Rofsky NM. Problems in the detection and characterization of small renal masses. Radiology 1996; 198: 638–41.
[52] Silverman SG, Israel GM, Herts BR, Ritchie JP. Management of the incidental renal mass. Radiology 2008; 149: 16–31.
[53] Gervais DA, McGovern FJ, Arellano RS, McDougal WD, Mueller PR. Renal cell carcinoma: clinical experience and technical success with radiofrequency ablation of 42 tumors. Radiology 2003; 226: 417–24. doi:10.1148/radiol.2262012062. PMid:12563135.
[54] Mayo-Smith WW, Dupuy DE, Parikh PM, Pezzullo JA, Cronan JJ. Imaging-guided percutaneous radiofrequency ablation of solid renal masses: techniques and outcome of 38 treatment sessions in 32 consecutive patients. Am J Roentgenol 2003; 280: 1503–8.
[55] Silverman SG, Tuncali K, vanSonnenberg E, *et al.* Renal tumors: MR imaging-guided percutaneous cryotherapy – initial experience in 24 patients. Radiology 2005; 236: 716–24. doi:10.1148/radiol.2362041107. PMid:16040927.
[56] Goel RK, Kaouk JH. Probe ablative treatment of small renal masses: cryoablation vs radiofrequency ablation. Curr Opin Urol 2008; 18: 467–73.
[57] Kunkle DA, Uzzo RG. Cryoablation or radiofrequency ablation of the small renal mass: a meta-analysis. Cancer 2008; 113: 2623–6.
[58] Maturen KE, Nghiem HV, Caoili EM, Higgins EG, Wolf Jr JS, Wood JR DP. Renal mass core biopsy: accuracy and impact on clinical management. Am J Roentgenol 2007; 188: 563–70. doi:10.2214/AJR.06.0220. PMid:17242269.
[59] Stone CH, Lee MW, Amin YB, *et al.* Renal angiomyolipoma: further immunophenotypic characterization of an expanding morphologic spectrum. Arch Pathol Lab Med 2001; 125: 751–8.
[60] Pea M, Bonetti F, Zamboni G, *et al.* Melanocyte-marker HMB-45 expressed in angiomyolipoma of the kidney. Pathology 1991; 23: 185–8. doi:10.3109/00313029109063563. PMid:1664078.