

CASE REPORT

Open Access



Elevated APOBEC mutational signatures implicate chronic injury in etiology of an aggressive head-and-neck squamous cell carcinoma: a case report

Jena Patel^{1*} , Nicoline Y. den Breems², Madalina Tuluc³, Jennifer Johnson⁴, Joseph M Curry¹, Andrew P. South⁵ and Raymond J. Cho⁶

Abstract

Background: Aggressive squamous cell carcinomas (SCCs) present frequently in the context of chronic skin injury occurring in patients with the congenital blistering disease recessive dystrophic epidermolysis bullosa. Recently, these cancers were shown to harbor mutation signatures associated with endogenous deaminases of the active polynucleotide cytosine deaminase family, collectively termed APOBEC, and clock-like COSMIC [Catalogue of Somatic Mutations in Cancer] signatures, which are associated with normal aging and might result from cumulative DNA replication errors. We present a case of a nasal septal SCC arising in the context of recurrent injury, but also modest past tobacco use. Our genetic analysis of this tumor reveals unusually high APOBEC and clock-like but low tobacco-related COSMIC signatures, suggesting that chronic injury may have played a primary role in somatic mutation. This case report demonstrates how signature-based analyses may implicate key roles for certain mutagenic forces in individual malignancies such as head-and-neck SCC, with multiple etiological origins.

Case presentation: We report the case of a 43-year-old male former smoker who presented with congestion and swelling following a traumatic nasal fracture. During surgery, the mucosa surrounding the right nasal valve appeared abnormal, and biopsies revealed invasive keratinizing SCC. Frozen section biopsies revealed multiple areas to be positive for SCC. Gene sequencing showed loss of *PTEN* (exons 2–8), *CDKN2A/B* and *TP53* (exons 8–9), *MYC* amplification, and *BLM S338**. Exome sequencing data also revealed that 36% of mutations matched an APOBEC mutational signature (COSMIC signatures 2 and 13) and 53% of mutations matched the clock-like mutation signature (COSMIC signature 5). These proportions place this tumor in the 90th percentile bearing each signature, independently, in a reference data set combining cutaneous and The Cancer Genome Atlas (TCGA) head and neck SCC data. In contrast, few mutations harbored a tobacco-related COSMIC signature 4, representing about the 10th percentile in our reference SCC data set. The patient was treated with partial rhinectomy with local flap reconstruction, bilateral neck dissection, and adjuvant radiation therapy; the patient remains disease-free to date.

Conclusion: Based on comparative mutational signature analysis, we propose that the history of tobacco use and traumatic injury may have collaborated in activating APOBEC enzymes and the clock-like mutational process,

*Correspondence: jena.patel@jefferson.edu

¹ Department of Otolaryngology–Head and Neck Surgery, Thomas Jefferson University, 925 Chestnut St, Philadelphia, PA 19801, USA
Full list of author information is available at the end of the article



© The Author(s) 2021. **Open Access** This article is licensed under a Creative Commons Attribution 4.0 International License, which permits use, sharing, adaptation, distribution and reproduction in any medium or format, as long as you give appropriate credit to the original author(s) and the source, provide a link to the Creative Commons licence, and indicate if changes were made. The images or other third party material in this article are included in the article's Creative Commons licence, unless indicated otherwise in a credit line to the material. If material is not included in the article's Creative Commons licence and your intended use is not permitted by statutory regulation or exceeds the permitted use, you will need to obtain permission directly from the copyright holder. To view a copy of this licence, visit <http://creativecommons.org/licenses/by/4.0/>. The Creative Commons Public Domain Dedication waiver (<http://creativecommons.org/publicdomain/zero/1.0/>) applies to the data made available in this article, unless otherwise stated in a credit line to the data.

ultimately leading to cancer formation. Clinical awareness of the relationship between epithelial injury and tumorigenesis should enhance earlier detection of this particularly aggressive type of cancer.

Keywords: APOBEC, Squamous cell carcinoma, RDEB, Epithelial injury

Background

Cutaneous squamous cell carcinomas (SCCs) sometimes arise with chronic epithelial injury, such as in patients with recessive dystrophic epidermolysis bullosa (RDEB). These skin cancers behave more aggressively than ultraviolet light (UV)-derived skin cancers [1]. Recently, cutaneous SCCs from chronically injured epithelium of RDEB patients were shown to harbor somatic mutation patterns associated with enhanced activity of the apolipoprotein B mRNA-editing enzyme catalytic polypeptide-like (APOBEC) cytosine deaminases (determined by their DNA context rather than the genes in which they arise), also known in aggregate as “mutation signatures” [1, 2]. These findings suggest that chronically injured cells undergo a predictable form of mutagenesis, and that epithelial cancers bearing this signature deserve close monitoring. We genetically characterized a metastatic head-and-neck SCC of the nasal septum with clinical symptoms of long-term injury. Exome sequencing revealed a sharply enhanced APOBEC mutation signature, supporting a model in which these mechanisms cause aggressive skin cancers originating in chronic wounds. To our knowledge, this is the first case report linking specific mutational signatures with

head-and-neck SCC arising at a site of chronic injury. Such cancers should be monitored more closely, and potentially clinically evaluated for early dissemination.

Case presentation

A 43-year-old Caucasian man presented with a traumatic nasal fracture. He noted difficulty breathing and soreness at the right side of the nose, and a 5-year history of mild tenderness at the same site. On physical exam, his nose was deviated to the right, and nasal endoscopy revealed normal-appearing mucosa with some anterior crusting. The patient had a 7.5-pack-year smoking history, with cessation 13 years earlier. The patient did not have any significant medical history otherwise and did not have a family history of cancer.

During repair of the fracture, the right external nasal valve mucosa appeared ulcerated. Biopsy revealed invasive keratinizing SCC with perineural involvement. Subsequent computed tomography (CT) and positron emission tomography (PET)/CT imaging showed local disease only (Fig. 1). The patient underwent partial rhinectomy with a paramedian forehead flap reconstruction; negative histopathologic margins were established. The lesion spanned 2.4 cm and involved the right lateral

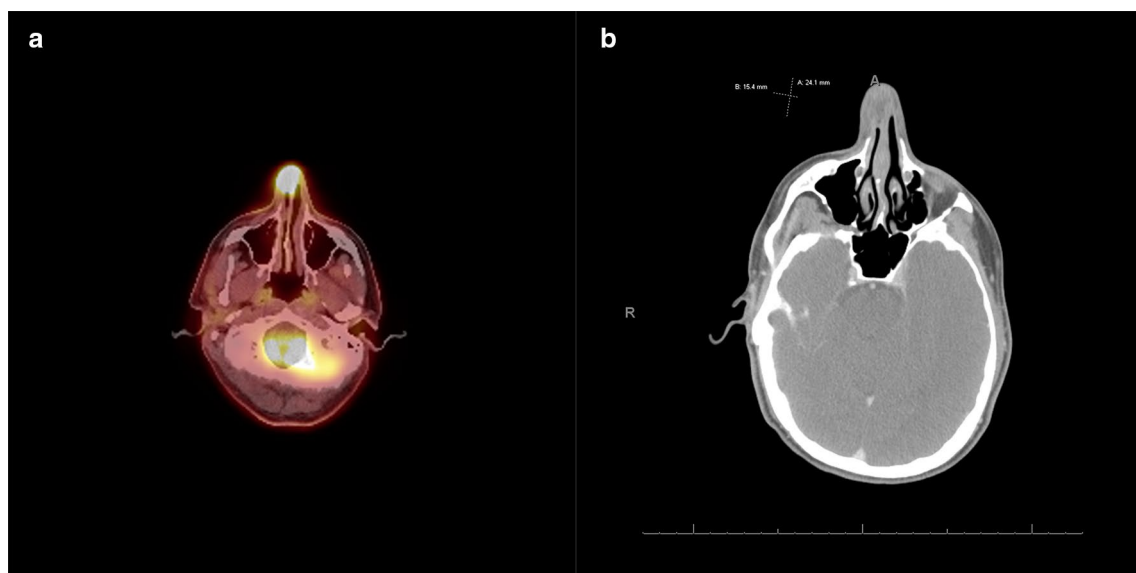

Fig. 1 Patient imaging findings including head and neck **a** positron emission tomography–computed tomography (PET-CT) and **b** CT with contrast showing 15.4 mm × 24.1 mm right nasal mass and local disease only

nasal wall with extension to the septum and invasion through the cartilage into the subcutaneous tissues of the right ala. On 2-month follow-up, the patient reported a new, palpable submandibular lymph node on the right side. Fine needle aspiration showed regionally metastatic disease. Bilateral neck dissection revealed disease in one of 56 excised lymph nodes at level 1B; the lymph node was 3 cm in size. After surgery, the patient had a final pathologic stage of T2N1M0. He underwent adjuvant radiation therapy using volumetric-modulated arc therapy (VMAT) to the nasal cavity and bilateral neck; he received a total of 60 Gy in 30 fractions. The patient tolerated therapy well, with no interruptions or major toxicity. The 5-year overall survival for early-stage T1–T2 disease was estimated at 58–85%; however, due to limited comparison data it was difficult to determine the patient's exact prognosis. To date, the patient has no evidence of disease recurrence.

Immunohistochemistry of the tumor was positive for cytokeratin and negative for p16 (Fig. 2). Human papilloma virus type 16 (HPV16) and HPV18 were negative. FoundationOne® analysis showed loss of *PTEN* (exons 2–8), *CDKN2A/B* and *TP53* (exons 8–9), *MYC* amplification, and a *BLM S338** truncating mutation. Exome sequencing on the Illumina HiSEQ platform with >110× nucleotide coverage [1] revealed 435 somatic single-nucleotide variants. Thirty-six percent of mutations matched an apolipoprotein B mRNA-editing enzyme catalytic polypeptide-like (APOBEC) mutational signature (2 and 13), characterized by the presence of C>T substitutions (signature 2) and C>G substitutions (signature 13) (Fig. 3). One-way analysis of variance (ANOVA) showed a significant overrepresentation of the APOBEC signature ($p = 0.000$) and underrepresentation of the

tobacco-related signature ($p = 0.001$) in the nasal septal squamous cell carcinoma (SCC), compared to the reference SCC data set. There was no ultraviolet (UV)-associated COSMIC signature 7 (associated with large numbers of CC>TT dinucleotide mutations) or tobacco-associated Catalogue of Somatic Mutations in Cancer (COSMIC) signature 4 (characterized by CC>AA dinucleotide substitutions); however, there was a substantial COSMIC signature 5 (characterized by transcriptional strand bias for C>T substitutions at ApTpN context) contribution (53%).

Notably, these data place mutations from our patient's tumor matching an APOBEC mutational signature 2 and those matching a clock-like mutation COSMIC signature 5 each in the 90th percentile of a reference data set consisting of The Cancer Genome Atlas (TCGA) head-and-neck SCCs and a separate data set of cutaneous SCCs (Fig. 4). The top 90th percentile of APOBEC signature 2-containing TCGA head-and-neck SCCs (shown in brown) are highly represented in the 90th percentile of APOBEC COSMIC signature 13-containing tumors, confirming their expected concordance (Fig. 3). In contrast, few of the reference APOBEC COSMIC signature 2-elevated group appear in the top 90th percentile of clock-like COSMIC signature 5 mutations, as do our patient's tumor and like those injury-derived SCCs recently reported to arise in an RDEB background [1]. Notably, the patient's tumor also did not harbor any tobacco-related COSMIC signature 4 mutations, placing it in about the 10th percentile in the reference data set.

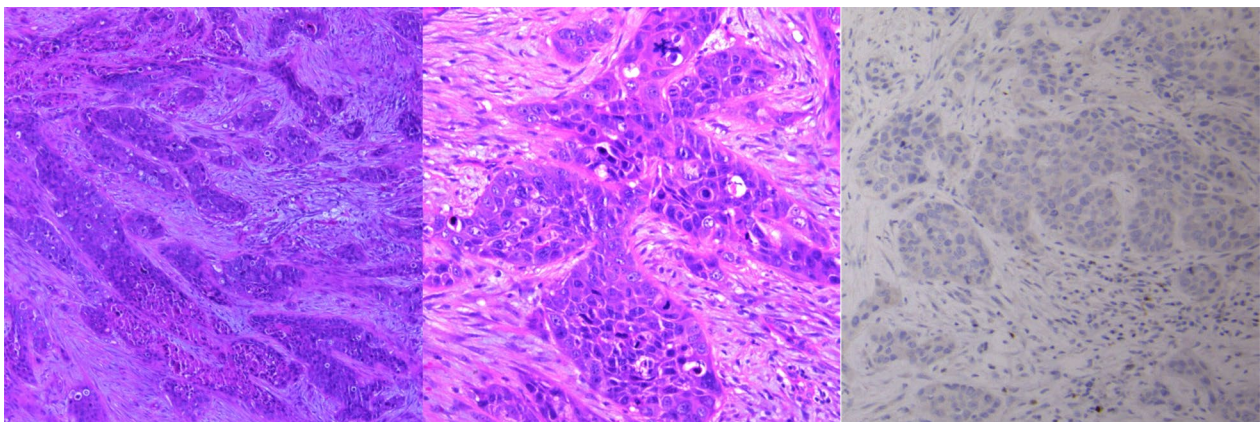

Fig. 2 Invasive, p16-negative squamous cell cancer (SCC) of the nasal septum arising in the context of chronic injury. **a** Hematoxylin and eosin staining of SCC ($\times 4$ magnification), **b** $\times 10$ magnification, **c** p16 staining demonstrating loss of p16 in tumor (black arrow), with preservation of signal in stroma (red arrow)

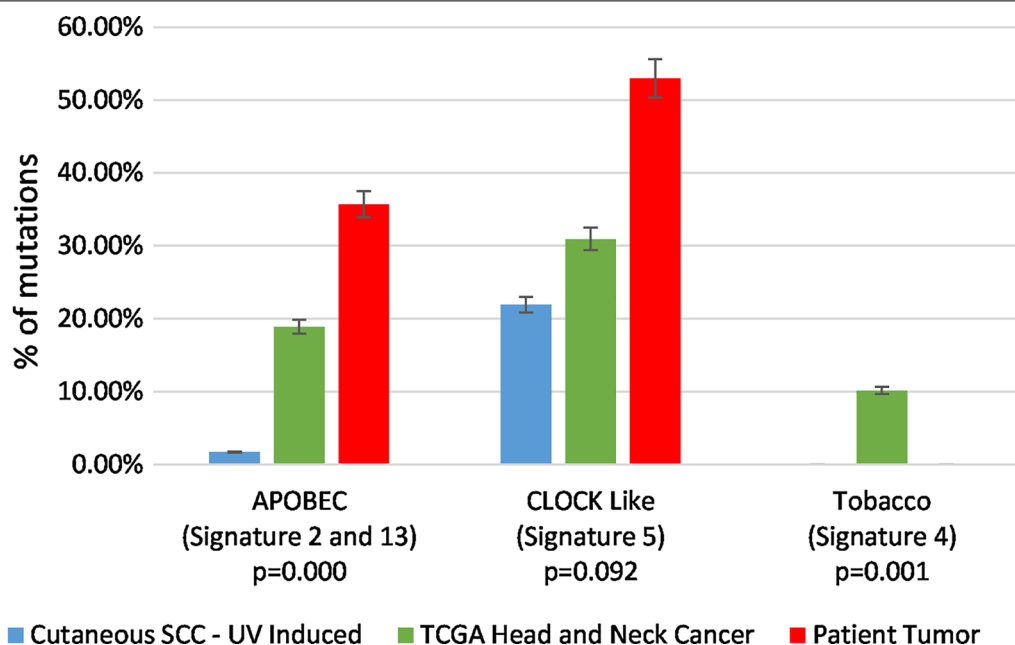

Fig. 3 Apolipoprotein B mRNA-editing enzyme catalytic polypeptide-like (APOBEC) mutation signatures are sharply enhanced in a squamous cell carcinoma (SCC) arising in a clinical context of nasal septal injury. Column graph shows percentage of mutations matching each of three stereotyped patterns (“signatures”) [3, 4] of nucleotide mutation and context. Catalogue of Somatic Mutations in Cancer (COSMIC) signatures 2 and 13 (36%) are associated with APOBEC mutagenesis and are detected on average at levels <5% in spontaneous, ultraviolet (UV)-derived cutaneous SCCs. COSMIC signature 4 is associated with UV light exposure and mutagenesis. COSMIC signature 5 represents a less specific mutagenesis pattern found in many cancer types (clock-like) and associated with normal aging, as well as chronic tissue injury [3]. *p* values show results of a one-way analysis of variance assessing whether the prevalence of a mutation signature is significantly different in the patient’s tumor (red) compared to a cohort of 38 UV-induced SCCs (blue) and 279 The Cancer Genome Atlas (TCGA) head-and-neck SCCs (green). This analysis demonstrated a significant overrepresentation of the APOBEC signature ($p = 0.000$) and underrepresentation of the tobacco signature ($p = 0.001$) in our patient’s tumor, compared to the reference data set. Mutational signature assignment from exome sequencing data was performed using the deconstructSigs method [5]

Discussion

SCC can arise from chronic injury, initiated by processes ranging from bullous disease to burn injury, a process recently linked to the APOBEC nucleic acid editing system. Physiologically, APOBEC enzymes possess cytosine deaminase activity for RNA and single-stranded DNA (ssDNA), facilitating antibody diversification and lipid metabolism, and protecting the host from viral infection [2]. However, whole genome sequencing has demonstrated that these deaminases can be a major source of clustered nonrandom genomic mutations in multiple types of cancers including prostate and colorectal cancer [1, 2, 6].

Our patient’s tumor harbored approximately seven mutations per megabase (mB), similar to RDEB cSCCs and below the >100 mutations/mB observed in UV-driven cSCCs. Relative to most head-and-neck SCC and cutaneous SCC, this cancer harbors an elevated percentage of APOBEC COSMIC signatures 2 and 13 and clock-like COSMIC signature 5 mutations. Although the patient was a former smoker, there were no COSMIC

signature 4 mutations, suggesting that this mechanism was not as active in this tumor. Therefore, we speculate that tumors like our patient’s, which harbor larger proportions of APOBEC and clock-like mutations relative to tobacco-associated mutations, arise from a source of chronic injury or inflammation other than tobacco. The patient’s extended clinical history of soreness at this site suggests a possible source of injury preceding tumor development. This hypothetical link between relative mutation signatures and causative etiology is testable and deserves further evaluation.

While the relative mutation signature interpretations we present here are largely qualitative, in Fig. 3, we develop and present a percentile-based comparative analysis in which our patient’s tumor is assessed in the context of a large reference data set of signatures from similar cancers. This analysis illustrates the rarity of a head-and-neck tumor harboring both elevated APOBEC and clock-like mutations, as seen in the patient profiled here, and lays groundwork for future comparative quantitative analysis of mutation signatures in individual

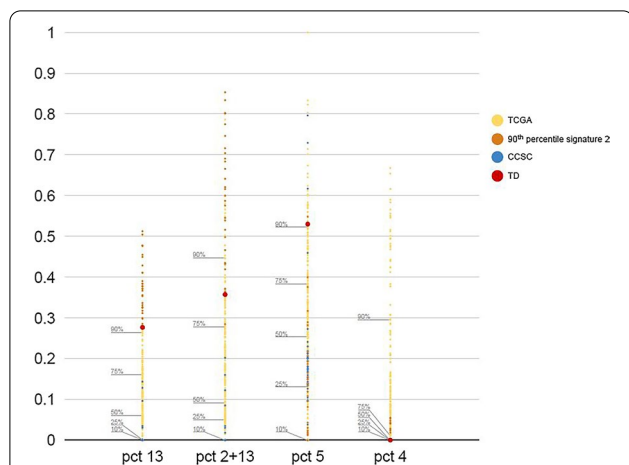

Fig. 4 Unusually elevated proportions of apolipoprotein B mRNA-editing enzyme catalytic polypeptide-like (APOBEC) and clock-like mutagenesis in a nasal septal squamous cell carcinoma (SCC). The y-axis represents the percentage of mutations in a given cancer attributable to COSMIC signature 2 (APOBEC), signatures 2 and 13 (APOBEC subset), signature 5 (clock-like), and signature 4 (tobacco), which are shown on the x-axis. The dots represent 279 The Cancer Genome Atlas (TCGA) head-and-neck SCCs (yellow, except for 27 tumors in the 90th percentile for signature 2 proportion, represented in brown), 38 cutaneous SCCs (blue), and our nasal septal SCC (red). Our patient’s nasal septal SCC is in the 90th percentile for both COSMIC signatures 2 and 5 independently, and in the 80th percentile for signatures 2 and 13. The SCCs in the 90th percentile for signature 2 (brown, first column) show good concordance with elevated COSMIC signature 2 and 13 proportions (overall APOBEC, second column), but not with COSMIC signature 5 (clock-like, third column). Therefore, the fact that our tumor scores highly in both APOBEC and clock-like signatures is unusual, and more closely resembles the tissue damage SCCs reported in recessive dystrophic epidermolysis bullosa [1].

cancers. Future development of APOBEC-inhibitors could offer options where chronic injury is clinically apparent but difficult to treat [7].

A limitation of this case report and our method assessing mutation signatures in individual patients is that we cannot determine whether the initial septal injury was due to trauma or an endogenous inflammatory process; it is also possible that tobacco exposure contributed to re-injury at this site. However, awareness of this relationship between epithelial injury and a specific form of mutagenesis should alter clinical management of SCCs.

Conclusion

An overrepresented APOBEC mutational signature may predict aggressive cutaneous SCCs, possibly because of parallel, injury-mediated disruption of the microenvironment, warranting thorough surgical extirpation and long-term monitoring. Development of APOBEC inhibitors

could serve as a potential therapy in cases involving chronic injury.

Abbreviations

SCC: Squamous cell carcinoma; RDEB: Recessive dystrophic epidermolysis bullosa; APOBEC: Apolipoprotein B mRNA-editing enzyme catalytic polypeptide-like.

Acknowledgements

Not applicable.

Authors’ contributions

JP compiled the case report and did the necessary chart review. MT performed the histological examination of the tumor tissue. APS and NYB performed the exome sequencing and genomic analysis of the tumor tissue. JJ and JMC were the attending physicians on this case and provided important clinical information regarding the pathology. RJC contributed his in-depth knowledge and recent work regarding APOBEC mutation signatures. All authors read and approved the final manuscript.

Funding

The author(s) received no financial support for the research, authorship, and/or publication of this article.

Availability of data and materials

The data sets used and/or analyzed during the current study are available from the corresponding author on reasonable request.

Ethics approval and consent to participate

Patient consent was obtained for the study of their tissue and use of their health data for the purposes of this manuscript. Consent form is available upon request.

Consent for publication

Written informed consent was obtained from the patient for publication of this case report and any accompanying images. A copy of the written consent is available for review by the Editor-in-Chief of this journal.

Competing interests

The authors declare that they have no competing interests.

Author details

¹Department of Otolaryngology–Head and Neck Surgery, Thomas Jefferson University, 925 Chestnut St, Philadelphia, PA 19801, USA. ²Centre for Advanced Computational Solutions (C-fACS), Faculty of Agriculture and Life Sciences, Lincoln University, Lincoln 7647, Canterbury, New Zealand. ³Department of Pathology, Anatomy and Cell Biology, Thomas Jefferson University, Philadelphia, PA 19107, USA. ⁴Department of Oncology, Thomas Jefferson University, Philadelphia, PA 19107, USA. ⁵Department of Dermatology and Cutaneous Biology, Thomas Jefferson University, Philadelphia, PA 19107, USA. ⁶Department of Dermatology, University of California, San Francisco, CA 94115, USA.

Received: 24 March 2020 Accepted: 18 January 2021

Published online: 30 April 2021

References

1. Cho RJ, Alexandrov LB, Breems NYD, Atanasova VS, Farshchian M, Purdom E, et al. APOBEC mutation drives early-onset squamous cell carcinomas in recessive dystrophic epidermolysis bullosa. *Sci Transl Med*. 2018;10:455.
2. Yang B, Li X, Lei L, Chen J. APOBEC: From mutator to editor. *J Genet Genomics*. 2017;44(9):423–37.
3. Alexandrov LB, Ju YS, Haase K, Loo PV, Martincorena I, Nik-Zainal S, et al. Mutational signatures associated with tobacco smoking in human cancer. *Sci Mag*. 2016.
4. Alexandrov LB, Jones PH, Wedge DC, Sale JE, Campbell PJ, Nik-Zainal S, et al. Clock-like mutational processes in human somatic cells. *Nat Genet*. 2015;47(12):1402–7.

5. Rosenthal R, Mcgranahan N, Herrero J, Taylor BS, Swanton C. Deconstruct-Sigs: delineating mutational processes in single tumors distinguishes DNA repair deficiencies and patterns of carcinoma evolution. *Genome Biol.* 2016;17:1.
6. Roberts SA, Lawrence MS, Klimczak LJ, Grimm SA, Fargo D, Stojanov P, et al. An APOBEC cytidine deaminase mutagenesis pattern is widespread in human cancers. *Nat Genet.* 2013;45(9):970–6.
7. Kvach MV, Barzak FM, Harjes S, Schares HAM, Jameson GB, Ayoub AM, et al. Inhibiting APOBEC3 Activity with Single-Stranded DNA Containing 2'-Deoxyzebularine Analogues. *Biochemistry.* 2018;58(5):391–400.

Publisher's Note

Springer Nature remains neutral with regard to jurisdictional claims in published maps and institutional affiliations.

Ready to submit your research? Choose BMC and benefit from:

- fast, convenient online submission
- thorough peer review by experienced researchers in your field
- rapid publication on acceptance
- support for research data, including large and complex data types
- gold Open Access which fosters wider collaboration and increased citations
- maximum visibility for your research: over 100M website views per year

At BMC, research is always in progress.

Learn more biomedcentral.com/submissions

