Hindawi Publishing Corporation Case Reports in Hematology Volume 2015, Article ID 537187, 3 pages http://dx.doi.org/10.1155/2015/537187

Case Report

Aspergillus Thyroiditis after Allogeneic Hematopoietic Stem Cell Transplantation

Pinar Ataca,¹ Erden Atilla,¹ Pelin Saracoglu,² Gulden Yilmaz,³ Sinem Civriz Bozdag,¹ Selami Kocak Toprak,¹ Meltem Kurt Yuksel,¹ Koray Ceyhan,⁴ and Pervin Topcuoglu¹

Correspondence should be addressed to Pinar Ataca; pinar@ataca.tk

Received 28 May 2015; Accepted 26 October 2015

Academic Editor: Kazunori Nakase

Copyright © 2015 Pinar Ataca et al. This is an open access article distributed under the Creative Commons Attribution License, which permits unrestricted use, distribution, and reproduction in any medium, provided the original work is properly cited.

Aspergillus thyroiditis is a rare disorder detected in immunocompromised patients during disseminated infections. Early management is essential to prevent high mortality. A 61-year-old allogeneic stem cell male recipient presented with painful thyroid nodular enlargement. He had low TSH and low free T4 levels. The thyroid ultrasound showed a hypoechoic nodule; biopsy indicated suppurative Aspergillus thyroiditis. He was successfully treated by amphotericin B.

1. Introduction

The thyroid is generally resistant to infections due to its encapsulated location, high iodine concentration, hydrogen peroxide production, and high levels of blood and lymphoid circulation [1]. Predisposing factors for thyroid infection are previous thyroid disease, local trauma, prior infections, and immunocompromising conditions. Infectious acute thyroiditis is a life-threatening disorder, and urgent recognition and treatment should be considered [2].

Fungal thyroid infection, specifically *Aspergillus* thyroiditis, is a rare entity in immunocompromised patients. *Candida, Cryptococcus neoformans, Coccidioides immitis,* and *Histoplasma capsulatum* are other agents that have caused fungal thyroiditis in previous case reports. Most patients with fungal thyroiditis have disseminated fungal infection, primarily originating in the lungs [3].

Here, we present a patient with *Aspergillus* thyroiditis after allogeneic hematopoietic stem cell transplantation (allo-HSCT) under immunosuppressive treatment.

2. Case Report

A 61-year-old male patient was diagnosed with stage 1 mycosis fungoides in January 2010 and was treated with photochemotherapy, interferon, extracorporeal photopheresis (ECP), and Bexarotene. After 44 months of diagnosis, the patient presented with inguinal lymph node enlargement. The biopsy results revealed large cell transformation. The patient underwent allogeneic stem cell transplantation of peripheral blood from 9/10 HLA-matched unrelated donors with a reduced intensity (fludarabine, cyclophosphamide, ATG, and TBI) conditioning regimen. Posttransplant graft versus host disease (GVHD) prophylaxis was administered in the form of methotrexate (10 mg/m²; days 1, 3, 6, and 11) and cyclosporine (3 mg/kg/day). Thirty-two days after transplantation, the patient was admitted to the hospital with acute gastrointestinal (grade 1) and skin GVHD (grade 2). As a result, methylprednisolone 2 mg/kg/day was initiated with a tapering program in addition to cyclosporine and mycophenolate mofetil. Steroid induced diabetes mellitus

¹Ankara University School of Medicine, Department of Hematology, Ankara, Turkey

²Ankara University School of Medicine, Department of Internal Medicine, Ankara, Turkey

³Ankara University School of Medicine, Department of Infectious Diseases and Clinical Microbiology, Ankara, Turkey

⁴Ankara University School of Medicine, Department of Pathology, Ankara, Turkey

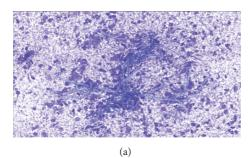

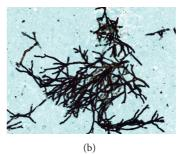

FIGURE 1: (a) 45-degree angle branching fungal hyphaes within a necroinflammatory background (May Grünwald Giemsa Stain, ×400). (b) Septated and branching fungal hyphaes consistent with aspergillosis (Grocott Methenamine Silver stain, ×400).

occurred during follow-up. At 20 months of follow-up, the patient developed chronic extensive GVHD, and, under immunosuppressive therapy and ECP, he presented with fatigue, cough, and fever. Aspergillus fumigatus was isolated in sputum culture concomitant with high serum galactomannan antigen levels (1.99 S/CO). CT scan of the thorax revealed $25 \times$ 20 mm nodules in the left medial lower lobe. We replaced the voriconazole treatment with liposomal amphotericin B (5 mg/kg) due to severe hallucinations. However, after one week of treatment, painful thyroid nodular enlargement was detected. The following thyroid function tests were performed: TSH: 0.29 mU/L (0.3-5 mU/L), free T4: 0.3 ng/dL (0.7-2.1 ng/dL), and free T3: 0.2 ng/dL (0.2-6.5 ng/dL) showing sick euthyroid syndrome. The thyroid ultrasound showed a $5.5 \times 4 \times 3$ cm hypoechoic nodule. Fine needle aspiration (FNA) indicated suppurative Aspergillus thyroiditis (Figures 1(a) and 1(b)). With amphotericin B (5 mg/kg) treatment, the patient's serum galactomannan antigen levels were decreased to 1.74, 0.45, 0.31, and 0.1. The pulmonary nodules disappeared and the thoracic nodules regressed and the patient was stable after 6 weeks of treatment with normal thyroid function tests.

3. Discussion

Fungal thyroiditis is a rare entity among cases of suppurative thyroiditis. *Aspergillus* is the most common cause, followed by *Candida* [4]. Fungal thyroiditis is detected in immunocompromised patients during disseminated *Aspergillus* infections. Disseminated aspergillosis presents with involvement of various organs, such as the brain, skin, thyroid, bone, kidney, liver, eye, or heart. Hematogenous dispersion mechanisms include neutrophil recruitment, activation of cellular immunity, inhibition of host defense, and suppressed T-cell response [5].

The diagnosis of fungal thyroiditis is challenging, and over 50% of patients present with clinical and laboratory symptoms of thyroid dysfunction [4]. Fever, neck pain, thyroid enlargement, dyspnea, and dysphonia are the most common symptoms. Moreover, the thyroid function test can show variability, such as euthyroidism, hypothyroidism, or hyperthyroidism [4]. The sick euthyroid syndrome is characterized by decreased serum free T3 and T4, low serum TSH indicating profoundly altered negative feedback

in the pituitary and hypothalamus [6]. Thyroid FNA, biopsy, cytology, and culture are some of the mandatory diagnostic tests. High serum galactomannan antigen levels support the diagnosis of invasive aspergillosis [7]. With a negative predictive value of 95%, *Aspergillus* galactomannan screening by ELISA excludes disseminated aspergillosis [8]. Our patient presented with painful thyroid enlargement, and his laboratory results indicated euthyroid syndrome. Halazun et al. described normalization of thyroid function within 2 weeks following the initiation of antifungal therapy, similar to our patient [9].

According to the literature, Aspergillus thyroiditis is predominantly diagnosed in immunocompromised patients diagnosed with, for example, non-Hodgkin's lymphoma, lupus erythematosus, or chronic granulomatous disease [9-11]. The first case report of Aspergillus infection involving thyroid gland was described in 1950 by Grekin et al. in autopsy [12]. Hori et al. conducted a postmortem study of 107 invasive aspergillosis patients (55 with extrapulmonary aspergillosis), and only 13 had (12%) fungal thyroiditis [13]. A review by Denning and Stevens suggested that 9-15% of disseminated Aspergillus patients have thyroid involvement at autopsy [14]. Solak et al. presented a case of thyrotoxicosis with hypoactive nodules after renal transplantation with fever, cough, and neck pain. The thoracic CT revealed invasive aspergillosis, while thyroid biopsy indicated a diagnosis of Aspergillus thyroiditis. The patient was successfully treated with voriconazole [15]. Aspergillus thyroiditis was also detected in total thyroidectomy material in immunocompetent patients with no comorbidities and admitted with dyspnea, fatigue, and nodular palpable thyroiditis [16]. Our patient was a high risk patient as a survivor of allogeneic stem cell transplantation followed by multiple immunosuppressive treatments in addition to occurrence of diabetes mellitus.

Delay in diagnosis and treatment may contribute to high mortality rates. *Aspergillus* thyroiditis treatment is not distinct from that for invasive aspergillosis. Typically, the first line of treatment is voriconazole, followed by amphotericin B, caspofungin, posaconazole, or micafungin. There are no definitive data regarding combination therapy. In severely ill patients with poor prognostic features, the recommended combination is voriconazole and caspofungin or micafungin [17].

To our knowledge, our case is the first case of successfully treated *Aspergillus* thyroiditis reported after unrelated allogeneic stem cell transplantation. In conclusion, fungal thyroiditis is detected in immunocompromised patients with fever and thyroid enlargement, and prompt management should be considered.

Conflict of Interests

The authors declare no conflict of interests.

Authors' Contribution

Pinar Ataca, Erden Atilla, Pelin Saracoglu, Sinem Civriz Bozdag, Meltem Kurt Yuksel, Selami Kocak Toprak, and Pervin Topcuoglu had equally contributed to work in data analysis, drafting case report, and critical revision of the paper. Gulden Yilmaz had contributed in treatment of the patient. Koray Ceyhan had diagnosed pathologically *Aspergillus* thyroiditis.

References

- [1] E. N. Pearce, A. P. Farwell, and L. E. Braverman, "Thyroiditis," *The New England Journal of Medicine*, vol. 348, no. 26, pp. 2646–2655, 2003.
- [2] J. E. Paes, K. D. Burman, J. Cohen et al., "Acute bacterial suppurative thyroiditis: a clinical review and expert opinion," *Thyroid*, vol. 20, no. 3, pp. 247–255, 2010.
- [3] L. Z. Goldani, A. P. Zavascki, and A. L. Maia, "Fungal thyroiditis: an overview," *Mycopathologia*, vol. 161, no. 3, pp. 129–139, 2006.
- [4] J. Nguyen, R. Manera, and C. Minutti, "Aspergillus thyroiditis: a review of the literature to highlight clinical challenges," European Journal of Clinical Microbiology & Infectious Diseases, vol. 31, no. 12, pp. 3259–3264, 2012.
- [5] B. H. Segal, "Aspergillosis," The New England Journal of Medicine, vol. 360, no. 18, pp. 1870–1884, 2009.
- [6] E. M. de Vries, E. Fliers, and A. Boelen, "The molecular basis of the non-thyroidal illness syndrome," *Journal of Endocrinology*, vol. 225, no. 3, pp. R67–R81, 2015.
- [7] M. A. Mennink-Kersten, J. P. Donnelly, and P. E. Verweij, "Detection of circulating galactomannan for the diagnosis and management of invasive aspergillosis," *The Lancet Infectious Diseases*, vol. 4, no. 6, pp. 349–357, 2004.
- [8] A. Sulahian, F. Boutboul, P. Ribaud, T. Leblanc, C. Lacroix, and F. Derouin, "Value of antigen detection using an enzyme immunoassay in the diagnosis and prediction of invasive aspergillosis in two adult and pediatric hematology units during a 4-year prospective study," *Cancer*, vol. 91, no. 2, pp. 311–318, 2001.
- [9] J. F. Halazun, C. S. Anast, and J. N. Lukens, "Thyrotoxicosis associated with Aspergillus thyroiditis in chronic granulomatous disease," *Journal of Pediatrics*, vol. 80, no. 1, pp. 106–108, 1972.
- [10] Y. Kishi, M. Negishi, M. Kami et al., "Fatal airway obstruction caused by invasive aspergillosis of the thyroid gland," *Leukemia and Lymphoma*, vol. 43, no. 3, pp. 669–671, 2002.
- [11] A. M. Torres, S. Agrawal, S. Peters et al., "Invasive aspergillosis diagnosed by fine-needle aspiration of the thyroid gland," *Thyroid*, vol. 9, no. 11, pp. 1119–1122, 1999.

- [12] R. H. Grekin, E. P. Cawley, and B. Zheutlin, "Generalized aspergillosis. Report of a case," A. M. A. Archives of Pathology, vol. 49, pp. 387–392, 1950.
- [13] A. Hori, M. Kami, Y. Kishi, U. Machida, T. Matsumura, and T. Kashima, "Clinical significance of extra-pulmonary involvement of invasive aspergillosis: a retrospective autopsy-based study of 107 patients," *The Journal of Hospital Infection*, vol. 50, no. 3, pp. 175–182, 2002.
- [14] D. W. Denning and D. A. Stevens, "Antifungal and surgical treatment of invasive aspergillosis: review of 2,121 published cases," *Reviews of Infectious Diseases*, vol. 12, no. 6, pp. 1147–1201, 1990.
- [15] Y. Solak, H. Atalay, A. Nar et al., "Aspergillus thyroiditis in a renal transplant recipient mimicking subacute thyroiditis," *Transplant Infectious Disease*, vol. 13, no. 2, pp. 178–181, 2011.
- [16] H. Erdem, A. K. Uzunlar, Ü. Yildirim, M. Yildirim, and M. Faruk Geyik, "Diffuse infiltration of Aspergillus hyphae in the thyroid gland with multinodular goiter," *Indian Journal of Pathology and Microbiology*, vol. 54, no. 4, pp. 814–816, 2011.
- [17] M. M. Alvi, D. S. Meyer, N. J. Hardin, J. G. deKay, A. M. Marney, and M. P. Gilbert, "Aspergillus thyroiditis: a complication of respiratory tract infection in an immunocompromised patient," Case Reports in Endocrinology, vol. 2013, Article ID 741041, 4 pages, 2013.