TYPE Case Report PUBLISHED 31 October 2022 DOI 10.3389/fonc.2022.995624

Check for updates

### **OPEN ACCESS**

EDITED BY Alessia Ligresti, Department of Chemical Sciences and Materials Technologies, (CNR), Italy

#### REVIEWED BY

Jing Cai, Second Affiliated Hospital of Nanchang University, China Sheng-Kai Liang, National Taiwan University Cancer Center, Taiwan Hanxiao Chen, Beijing Cancer Hospital, China

\*CORRESPONDENCE Jindong Li 13598820589@163.com

<sup>†</sup>These authors have contributed equally to this work

## SPECIALTY SECTION

This article was submitted to Molecular and Cellular Oncology, a section of the journal Frontiers in Oncology

RECEIVED 16 July 2022 ACCEPTED 13 October 2022 PUBLISHED 31 October 2022

#### CITATION

Zhang G, Yan B, Guo Y, Yang H, Li X and Li J (2022) Case Report: A patient with the rare third-generation TKIresistant mutation *EGFR* L718Q who responded to afatinib plus cetuximab combination therapy. *Front. Oncol.* 12:995624. doi: 10.3389/fonc.2022.995624

#### COPYRIGHT

© 2022 Zhang, Yan, Guo, Yang, Li and Li. This is an open-access article distributed under the terms of the Creative Commons Attribution License (CC BY). The use, distribution or reproduction in other forums is permitted, provided the original author(s) and the copyright owner(s) are credited and that the original publication in this journal is cited, in accordance with accepted academic practice. No use, distribution or

reproduction is permitted which does not comply with these terms.

# Case Report: A patient with the rare third-generation TKIresistant mutation *EGFR* L718Q who responded to afatinib plus cetuximab combination therapy

Guoqing Zhang<sup>†</sup>, Beibei Yan<sup>†</sup>, Yanan Guo<sup>†</sup>, Hang Yang, Xiangnan Li and Jindong Li<sup>\*</sup>

Department of Thoracic Surgery and Lung Transplantation, First Affiliated Hospital of Zhengzhou University, Zhengzhou, Henan, China

Third-generation tyrosine kinase inhibitors (TKIs), such as osimertinib, almonertinib and furmonertinib, overcome the mechanisms of resistance to first-generation inhibitors (such as gefitinib, erlotinib and icotinib) by incorporating an acrylamide group that alkylates the Cys797 of *EGFR* T790M. However, drug resistance is inevitable, even for third-generation TKIs. Screening for drug-resistant mutations by repeat biopsy and repeat gene sequencing is necessary after TKI treatment. Among various third-generation TKI-resistant mutations, secondary mutation of the L718 residue of *EGFR* exon 18 was found in approximately 8% of patients and is responsible for drug resistance *in vitro* and *in vivo*. Furthermore, there is limited clinical experience of targeted therapy for this mutation. Herein, we report for the first time that afatinib and cetuximab combination therapy can overcome such drug resistance.

#### KEYWORDS

lung adenocarcinoma, EGFR, drug resistance, L718Q, afatinib, cetuximab

**Abbreviations:** AE, adverse event; EGFR, epidermal growth factor receptor; mAb, monoclonal antibody; MDT, multidisciplinary team; NGS, next-generation sequencing; OS, overall survival; PD, progression of disease; PFS, progression free survival; TKI, tyrosine kinase inhibitor.

# Highlights

1. The *EGFR* L718Q mutation is responsible for resistance to third-generation TKIs *in vitro* and *in vivo*, and few targeted regimens can effectively overcome this resistance.

2. We demonstrated the first use of combination therapy with afatinib and cetuximab to achieve response in a patient with almonertinib-resistant lung adenocarcinoma bearing the L858R/L718Q mutation.

# Patient history

A 72-year-old man with a smoking history of approximately 20-pack-years complained of abdominal distension and was admitted to our hospital on August 22, 2020. Thoracoabdominal computed tomography (CT) (Figure 1A) and a radionuclide bone scan showed a 2.8-cm right upper lung mass, hydrothorax, ascites and multiple bone metastases (skull, right clavicle, multiple vertebrae, and pelvis). Left cervical lymph node metastasis was diagnosed based on color Doppler ultrasonography. CT-guided

biopsy showed that the mass was lung adenocarcinoma, and the patient was diagnosed with adenocarcinoma of the right upper lung with multiple metastases (cT1bN3M1c, stage IVB). Tissue from the biopsy was analyzed via next-generation sequencing (NGS) of a panel of 8 cancer-related genes (Geneseeq, Nanjing, China) on September 8, 2020. Mutations were detected in EGFR exon 21 (L858R) (abundance: 14.5%) and PIK3CA exon 8 (E474D) (abundance: 36.6%), as shown in Figure 2A. The patient received first-line therapy with the third-generation TKI almonertinib (110 mg/d) and bisphosphonates (zoledronic acid, 4 mg, q4w). Stable disease was achieved initially, but the patient ultimately experienced progressive disease (appearance of hydrothorax and ascites), with a progression-free survival (PFS) time of 12 months (Figures 1B, C). After disease progression, the patient was admitted to the local hospital and received 2 cycles of chemotherapy with cisplatinum (75 mg/m<sup>2</sup>, d1) and pemetrexed (500 mg/m<sup>2</sup>, d1). However, the hydrothorax and ascites were not controlled. Then, the patient was admitted to our hospital, and metastatic lung adenocarcinoma was diagnosed in the ascites sediment. A repeat examination for gene mutations was performed on the ascites sediment (Geneseeq, Nanjing, China), and mutations in EGFR exon 21 (L858R) (abundance: 1.7%), EGFR exon 18 (L718Q)

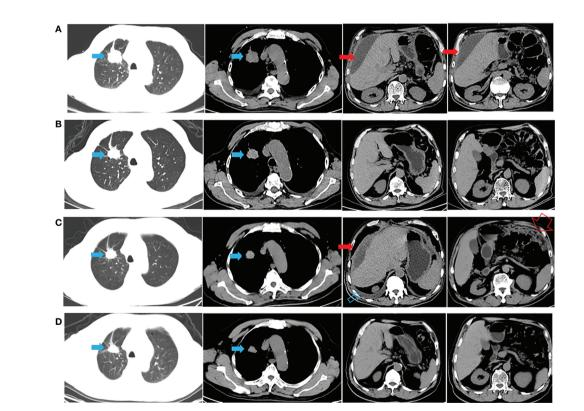

#### FIGURE 1

CT appearance across the therapeutic process. (A) Thoracoabdominal CT at diagnosis (after thoracoabdominal drainage); (B) 1 month after almonertinib treatment; (C) hydrothorax and ascites appeared after almonertinib resistance (after thoracoabdominal drainage); (D) hydrothorax and ascites disappeared 1 month after afatinib plus cetuximab treatment. The solid blue arrow indicates the primary lesion; the open blue arrow indicates the hydrothorax; the solid red arrow indicates the malignant ascites; the open red arrow indicates the greater omentum metastasis.



(abundance: 0.8%) and *TP53* (V157F) (abundance: 1.6%) were found (Figure 2B).

The patient's case was discussed with a multidisciplinary team (MDT). Importantly, the patient was fully informed of the benefits and risks of the proposed therapy and signed an informed consent form. Studies have shown that afatinib combined with a lower dose of cetuximab (250 mg/m<sup>2</sup>) may have improved tolerability compared to a higher dose of cetuximab (500 mg/m<sup>2</sup>) (1, 2). Thus, combination therapy with a fatinib (40 mg daily) and cetuximab (250 mg/m<sup>2</sup>, q2w) was started on November 16, 2021. CT performed after 1 month showed stable lung and metastatic lesions, and the hydrothorax and ascites were well controlled (Figure 1D). Then, follow-up was performed every 2-3 months, with the most recent follow-up on June 08, 2022 (Supplementary Image 1). A mild gastrointestinal reaction was the only adverse event (AE) observed. The patient is still receiving the combination regimen and has a satisfactory quality of life, with a PFS of nearly 7 months. The overall survival (OS) exceeded 21 months

from the initial pathological diagnosis (Figure 1 and Supplementary Image 1).

# Discussion

The six broad resistance mechanisms against third-generation EGFR TKIs among patients harboring *EGFR* mutant non-small cell lung carcinoma (NSCLC) are as follows: loss of T790M, maintenance of T790M, *EGFR* mutations (C797S, G724S, L718Q), bypassing of pathway activation, SCLC transformation and enhancement of autophagy (3, 4). Targeted treatment is currently being developed for each resistance mechanism (5). For NSCLC with the C797S(+)/T790M(+) mutation, cetuximab combined with brigatinib or EAI045 is effective for the cis-C797S/T790M mutation, whereas a first-generation TKI combined with a third-generation TKI is effective for the trans-C797S/T790M mutation. For NSCLC with the C797S(+)/T790M(-) mutation, first- and second-generation EGFR TKIs are effective. For the

other resistance mechanisms, promising targeted therapy combinations are emerging (third-generation EGFR TKIs combined with MEK inhibitors, MET inhibitors and HER2 inhibitors); other fourth-generation EGFR TKIs (BLU-945, TQB3804, etc.) are also being explored.

The *EGFR* T790M mutation is responsible for the reduction in or even lack of inhibitory potency of first-generation inhibitors (6). *In silico* protein structure modeling suggests that this effect may result from changes in the steric and lipophilic properties of the gatekeeper residue (7). Similarly, targeted therapy using thirdgeneration inhibitors is rendered nonfunctional by the L718Q mutation due to a remarkable increase in spatial conflict and a decrease in local hydrophobicity (8).

Preclinical studies have shown that irreversible EGFR TKIs demonstrated activity against T790M (9, 10), but these findings failed to translate into clinically significant results (11). Similar to the case for the L718Q mutation, there are also inconsistencies between studies. A preclinical study showed that cells containing Del19/L718Q or L858R/L718Q retain sensitivity to first- and second-generation inhibitors, such as gefitinib and afatinib. However, strong resistance to osimertinib was observed (8, 12). The *EGFR* tertiary mutations Del19/L718Q/T790M and L858R/L718Q/T790M were resistant to first-, second- and third-generation TKIs (8, 12) (Table 1). Interestingly, Yang (8) demonstrated that cells with the Del19/L718Q/T790M mutations showed slightly less resistance than those with the L858R/L718Q/T790M mutations (8). However, another study failed to replicate this result (12).

In terms of clinical studies, most of the mutations studied to date are *EGFR* L858R/L718Q (13–17) mutations, with only two *EGFR* tertiary mutations, Del19/L718Q/T790M (18) and L858R/L718Q/T790M (19), reported (Table 2). Studies suggest that patients with complex secondary L718Q mutations [*EGFR* L858R/L718Q (13–15, 17) or *EGFR* Del19/L718Q/T790M (18)] experience poor therapeutic response to targeted therapy,

with PFS of 1 month for first-generation treatment and 4-6 months for second-generation treatment. Interestingly, Shen reported that a patient with an EGFR Del19/L718Q/T790M mutation who acquired resistance to osimertinib was sensitive to treatment with almonertinib (18). This was surprising because the third-generation TKIs almonertinib and osimertinib share a similar mechanism for EGFR inhibition and drug resistance. Upon careful reading of the study, we found that osimertinib was discontinued due to AEs, not drug resistance, as described in the title. In this study (18), almonertinib inhibited the growth of a lesion with an EGFR Del19/L718Q/T790M mutation, with a PFS of 4 months, which was not consistent with the results of preclinical studies (8, 12). The sensitivity of the EGFR Del19/ L718Q/T790M mutation to almonertinib may reflect the complex responses of complex mutations; it is also possible that the L718Q mutation does not always confer resistance to almonertinib.

Second-generation inhibitors, such as afatinib, may play an important role in the treatment of disease that is resistant to first/third-generation inhibitors, which implies that second-generation inhibitors have some unique properties. For example, afatinib is theoretically a multitarget inhibitor that can irreversibly bind to Cys797 of EGFR, Cys805 of HER2 and Cys803 of HER4 (20). Furthermore, the acrylamide warhead of afatinib alkylates Cys797, thus circumventing ATP competition and overcoming drug resistance caused by T790M or L718Q mutations (21). According to preclinical studies, Del19/L718Q and L858R/L718Q mutations exhibited good sensitivity to second-generation TKIs such as afatinib; this was further confirmed in clinical cases, as patients with *EGFR* L858R/L718Q mutations achieved 4- to 6-month PFS under these treatments.

EGFR TKIs and EGFR monoclonal antibodies (mAbs) have been combined to increase the intensity of EGFR inhibition because they can exert synergistic antitumor effects and because

TABLE 1 Preclinical data evaluating the sensitivity of EGFR TKIs in cell models harboring the L718Q mutation.

Author and year	Study object	Mutation type	IC <sub>50</sub> value (nmol/L)				
			First-generation <sup>&amp;</sup>	Second-generation <sup>\$</sup>	Third-generation <sup>#</sup>		
Ercan 2015 (12)	Ba/F3 cell lines	L718Q	513	2.76	3080		
		ΔE746_A750/L718Q	61	2	1178		
		L858R/L718Q	1117	7.94	2299		
		ΔE746_A750/T790M/L718Q	>3300	2115	2547		
		L858R/T790M/L718Q	>3300	1209	1977		
Yang 2018 (8)	Ba/F3 cell lines	cis-Ex19del/L718Q*	NA		NA		
		cis-L858R/L718Q	≈500		>1000		
		cis-Ex19del/T790M/L718Q	>1000		>500		
		cis-L858R/T790M/L718Q	>1000		>1000		

\*cells with this type of mutation could not grow upon IL3 withdrawal.

<sup>\$</sup>afatinib.

<sup>#</sup>including WZ4002 and osimertinib.

<sup>&</sup>lt;sup>&</sup>gefitinib.

NA, not applicable.

Year and author	Pathology	Sex	age	Smoking status	Primitive mutation	Previous targeted therapy	Acquired mutations	Treatment	Treatment response	PFS	OS
2016 Bersanelli (19)	LAC	Female	71 y	NR	L858R	Gefitinib, osimertinib	EGFR L718Q EGFR T790M	NR	NR	NR	NR
2019 Liu (13)	LAC	Female	65 y	Nonsmoker	L858R	Icotinib, osimertinib	EGFR L718Q EGFR Amp BRAF G466R	Afatinib	PR	4 m	23 m
2019 Ma (15)	LAC	Male	55 y	NR	L858R	Gefitinib, osimertinib	EGFR L718Q TP53	Icotinib	SD	1 m	NR
2020 Song (16)	LAC	Male	44 y	Nonsmoker	L858R	Icotinib, osimertinib	EGFR L718Q EGFR Amp	Cisplatin/ gemcitabine	PR	5 m	30 m
2020 Yang (17)	LAC	Female	69 y	Nonsmoker	L858R	Gefitinib, osimertinib	EGFR L718Q	Afatinib	PR	4 m	NR
2021 Shen (18)	LAC	Female	45 y	NR	Del 19	Icotinib	EGFR L718Q PLEKHH2-ALK fusions EGFR T790M	Almonertinib	PR	4 m	38 m
2021 Shen (14)	LAC	Female	64 y	Nonsmoker	L858R	Gefitinib, osimertinib	EGFR L718Q	Dacomitinib	PR	6 m	NR
2022 Zhang (our case)	LAC	Male	73 y	Smoker	L858R	Almonertinib	EGFR L718Q TP53	Afatinib +cetuximab	PR	≈7 m	>21 m

TABLE 2 Reported cases of lung adenocarcinoma with the L718Q mutation.

LAC, lung adenocarcinoma; NR, not reported; y, year; PR, partial response; SD, stable disease.

their combination permits a reduced dose of each drug to be used, allowing AEs to be controlled without impairing the therapeutic effect. In our previous study, we reviewed in detail the potential mechanisms (such as direct inhibition, receptor internalization, and immunological effects) by which cetuximab could increase the efficacy of EGFR TKIs (22). This combination regimen may be particularly effective for EGFR exon 20 ins mutations (1), C797S/T790M/sensitive mutations (23), and EGFR-intergenic region (IGR) (SEC61G) fusion/EGFR amplification mutations (24). We searched databases including PubMed, Embase, OvidSP, and Web of Science up to July 2022 and found no investigation focused on clinical combination therapy for the L718Q mutation; therefore, there is no clearly preferred therapeutic option. We predicted that the patient might benefit from a second-generation EGFR TKI and EGFR mAb combination because of the L858R/L718Q mutation.

A major feature of this case was that the primary lesion remained stable throughout the treatment. Chest discomfort and abdominal distension were the chief complaints after the progression of disease. Correspondingly, hydrothorax and ascites were the major manifestations of almonertinib resistance, and the control of hydrothorax and ascites was evidence that this combination therapy works. In addition to the underlying theory presented above, the occurrence of *TP53* mutation might have conferred almonertinib resistance in this specimen, and the loss of *PIK3CA* would be a potential mechanism for sensitization to afatinib plus cetuximab. On the other hand, the NGS results were obtained from ascites sediment; thus, it is possible that the primary lung tumor and hydrothorax/ascites had mixed responses to treatment due to tumor heterogeneity. Gene mutation examination for primary lung tumors, when necessary, may provide more information. Finally, other modes of combination therapy (such as TKI combined with antiangiogenic therapy and/or chemotherapy) and other drug delivery routes (such as intraluminal cetuximab perfusion combined with oral afatinib) after ascites and pleural effusion progression may also be interesting and worthy of further exploration.

# Conclusion

Herein, we demonstrated the first use of combination therapy with afatinib and cetuximab for a patient with an L858R/L718Q mutation who achieved a response after almonertinib resistance. However, a limitation of our study is that our patient could have responded by chance because of limited data, even though a series of theoretical foundations for the response exists. In the future, we intend to pursue fundamental research on such rare mutations and explore their impacts on the response to combination therapy.

## Data availability statement

The datasets presented in this article are not readily available because further studies are in progress about this case. Requests to access the datasets should be directed to the corresponding author.

## **Ethics statement**

The studies involving human participants were reviewed and approved by Zhengzhou University Institutional Review Board. The patients/participants provided their written informed consent to participate in this study.

## Author contributions

GZ, BY, and YG contributed to conception and design of the study. GZ wrote the first draft of the manuscript. All authors contributed to manuscript revision, read, and approved the submitted version.

## Funding

This study was supported by the Key Scientific Research Projects of Institutions of Higher Learning in Henan Province (No. 21A320032).

# **Conflict of interest**

The authors declare that the research was conducted in the absence of any commercial or financial relationships that could be construed as a potential conflict of interest.

## Publisher's note

All claims expressed in this article are solely those of the authors and do not necessarily represent those of their affiliated organizations, or those of the publisher, the editors and the reviewers. Any product that may be evaluated in this article, or claim that may be made by its manufacturer, is not guaranteed or endorsed by the publisher.

## Supplementary material

The Supplementary Material for this article can be found online at: https://www.frontiersin.org/articles/10.3389/ fonc.2022.995624/full#supplementary-material

#### SUPPLEMENTARY IMAGE 1

Timeline of patient events from admission until this report. AC, adenocarcinoma; OS, overall survival; PD, progression of disease; PFS, progression-free survival.

# References

1. van Veggel B, de Langen AJ, Hashemi SMS, Monkhorst K, Heideman DAM, Thunnissen E, et al. Afatinib and cetuximab in four patients with EGFR exon 20 insertion-positive advanced NSCLC. *J Thorac Oncol Aug* (2018) 13(8):1222–6. doi: 10.1016/j.jtho.2018.04.012

2. Goldberg SB, Redman MW, Lilenbaum R, Politi K, Stinchcombe TE, Horn L, et al. Randomized trial of afatinib plus cetuximab versus afatinib alone for first-line treatment of EGFR-mutant non-Small-Cell lung cancer: Final results from SWOG S1403. *J Clin Oncol* (2020) 38(34):4076–85. doi: 10.1200/JCO.20.01149

3. Kwon Y, Kim M, Jung H, Kim Y, Jeoung D. Targeting autophagy for overcoming resistance to anti-EGFR treatments. *Cancers* (2019) 11(9): 1374. doi: 10.3390/cancers11091374

4. Lazzari C, Gregorc V, Karachaliou N, Rosell R, Santarpia M. Mechanisms of resistance to osimertinib. J Thorac Dis (2020) 12(5):2851-8. doi: 10.21037/jtd.2019.08.30

5. He J, Huang Z, Han L, Gong Y, Xie C. Mechanisms and management of 3rd -generation EGFR-TKI resistance in advanced non-small cell lung cancer (Review). Int J Oncol (2021) 59(5): 90. doi: 10.3892/ijo.2021.5270

6. Skoulidis F, Papadimitrakopoulou VA. Targeting the gatekeeper: Osimertinib in EGFR T790M mutation-positive non-small cell lung cancer. *Clin Cancer Res* (2017) 23(3):618–22. doi: 10.1158/1078-0432.CCR-15-2815

7. Kannan S, Fox SJ, Verma CS. Exploring gatekeeper mutations in EGFR through computer simulations. *J Chem Inf Modeling* (2019) 59(6):2850–8. doi: 10.1021/acs.jcim.9b00361

8. Yang Z, Yang N, Ou Q, Xiang Y, Jiang T, Wu X, et al. Investigating novel resistance mechanisms to third-generation EGFR tyrosine kinase inhibitor osimertinib in non-small cell lung cancer patients. *Clin Cancer Res* (2018) 24 (13):3097–107. doi: 10.1158/1078-0432.CCR-17-2310

9. Engelman JA, Zejnullahu K, Gale CM, Lifshits E, Gonzales AJ, Shimamura T, et al. PF00299804, an irreversible pan-ERBB inhibitor, is effective in lung cancer

models with EGFR and ERBB2 mutations that are resistant to gefitinib. *Cancer Res* (2007) 67(24):11924–32. doi: 10.1158/0008-5472.CAN-07-1885

10. Kwak EL, Sordella R, Bell DW, Godin-Heymann N, Okimoto RA, Brannigan BW, et al. Irreversible inhibitors of the EGF receptor may circumvent acquired resistance to gefitinib. *Proc Natl Acad Sci U.S.A.* (2005) 102(21):7665–70. doi: 10.1073/pnas.0502860102

11. Gainor JF, Shaw AT. Emerging paradigms in the development of resistance to tyrosine kinase inhibitors in lung cancer. *J Clin Oncol* (2013) 31(31):3987–96. doi: 10.1200/JCO.2012.45.2029

12. Ercan D, Choi HG, Yun CH, Capelletti M, Xie T, Eck MJ, et al. EGFR mutations and resistance to irreversible pyrimidine-based EGFR inhibitors. *Clin Cancer Res* (2015) 21(17):3913–23. doi: 10.1158/1078-0432.CCR-14-2789

13. Liu J, Jin B, Su H, Qu X, Liu Y. Afatinib helped overcome subsequent resistance to osimertinib in a patient with NSCLC having leptomeningeal metastasis baring acquired EGFR L718Q mutation: A case report. *BMC Cancer* (2019) 19(1):702. doi: 10.1186/s12885-019-5915-7

14. Shen Q, Qu J, Chen Z, Zhou J. Case report: Dacomitinib overcomes osimertinib resistance in NSCLC patient harboring L718Q mutation: A case report. *Front Oncol* (2021) 11:760097. doi: 10.3389/fonc.2021.760097

15. Ma L, Chen R, Wang F, Ma LL, Yuan MM, Chen RR, et al. EGFR L718Q mutation occurs without T790M mutation in a lung adenocarcinoma patient with acquired resistance to osimertinib. *Ann Trans Med* (2019) 7(9):207. doi: 10.21037/ atm.2019.04.37

16. Song Y, Jia Z, Wang Y, Wang Y, Liu P, Zhang S, et al. Potential treatment strategy for the rare osimertinib resistant mutation EGFR L718Q. *J Thorac Dis* (2020) 12(5):2771–80. doi: 10.21037/jtd.2020.03.29

17. Yang X, Huang C, Chen R, Zhao J. Resolving resistance to osimertinib therapy with a fatinib in an NSCLC patient with EGFR L718Q  $\,$  mutation. Clin Lung Cancer (2020) 21(4):e258-60. doi: 10.1016/ j.cllc.2019.12.002

18. Shen G, Shi L, Tian X, Huang D, Chen H, Gao C, et al. Case report: Response to almonertinib in a patient with metastatic NSCLC resistant to osimertinib due to acquired EGFR L718Q mutation. *Front Pharmacol* (2021) 12:731895. doi: 10.3389/fphar.2021.731895

19. Bersanelli M, Minari R, Bordi P, Gnetti L, Bozzetti C, Squadrilli A, et al. L718Q mutation as new mechanism of acquired resistance to AZD9291 in EGFRmutated NSCLC. *J Thorac Oncol* (2016) 11(10):e121-123. doi: 10.1016/ j.jtho.2016.05.019

20. Wecker H, Waller CF. Afatinib. Recent results in cancer research. (2018) 211:199-215. doi: 10.1007/978-3-319-91442-8\_14.

21. de Antonellis P. Afatinib, a lung cancer inhibitor of ErbB family. Naunyn-Schmiedeberg's Arch Pharmacol (2014) 387(6):503-4. doi: 10.1007/s00210-014-0980-6

22. Zhang G, Yan B, Guo Y, Yang H, Li J. "Sandwich" strategy to intensify EGFR blockade by concurrent tyrosine kinase inhibitor and monoclonal antibody treatment in highly selected patients. *Front Oncol* (2022) 12. doi: 10.3389/fonc.2022.952939

23. Wang X, Zhou L, Yin JC, Wu X, Shao YW, Gao B. Lung adenocarcinoma harboring EGFR 19del/C797S/T790M triple mutations responds to brigatinib and anti-EGFR antibody combination therapy. *J Thorac Oncol* (2019) 14(5):e85–8. doi: 10.1016/j.jtho.2019.01.015

24. Zhang G, Xia P, Zhao S, Yuan L, Wang X, Li X, et al. Gefitinib combined with cetuximab for the treatment of lung adenocarcinoma harboring the EGFR-intergenic region (SEC61G) fusion and EGFR amplification. *Oncologist* (2021) 26 (11):e1898–902. doi: 10.1002/onco.13921