# Improvement of Lead Acetate-Induced Testicular Injury and Sperm Quality Deterioration by Solanum Anomalum Thonn. Ex. Schumach Fruit Extracts in Albino Rats

# Samuel James Offor; Ph.D.<sup>1</sup>, Herbert Orji Mbagwu; Ph.D.<sup>1</sup>, Orish Ebere Orisakwe; Ph.D.<sup>2,3</sup>

1 Department of Pharmacology and Toxicology, Faculty of Pharmacy, University of Uyo, UyoAkwa Ibom State, Nigeria

2 Department of Experimental Pharmacology and Toxicology, Faculty of Pharmacy, University of Port-Harcourt, Rivers State, Nigeria

3 World Bank Africa Centre of Excellence in Public Health and Toxicological Research (PUTOR), University of Port Harcourt, PMB,5323 Port Harcourt, Rivers State, Nigeria

Received February 2019; Revised and accepted June 2019

# Abstract

**Objective:** This study has investigated the protective role of a natural alternative, Solanum anomalum fruit extract in lead induced testicular toxicity in male albino rats.

**Materials and methods:** Twenty-four mature male albino rats were used, divided into four groups of six rats per group. Group 1 (control rats) were given distilled water (10ml/kg), group 2 received lead acetate solution 60mg/kg, group 3 received lead acetate (60mg/kg) followed by Solanum anomalum (452mg/kg) and group 4 rats were given lead acetate (60mg/kg) followed by Solanum anomalum (678mg/kg) by oral gavage daily for 28 days.

**Results:** Lead treated group showed significant increase in Malondialdehyde MDA (1.58  $\pm$  0.09 to 1.90  $\pm$  0.17 µmol/L of plasma) and decreases in Superoxide dismutase SOD, glutathione peroxidase (482.85  $\pm$  53.43 to 247.18  $\pm$  70.40 U/L of blood), total glutathione (1.11  $\pm$  0.03 to 0.56  $\pm$  0.31 ng/µL) (144.80  $\pm$  7.00 and 122.39  $\pm$  4.63 U/ml of blood), epididymal sperm reserve, testicular sperm count, % sperm motility and % sperm viability.

**Conclusion:** Co-administration of Solanum anomalum significantly reversed the effect of lead with restoration of histoarchitecture of the testes. Solanum anomalum may be a protective modulator of lead -induced testicular injury.

Keywords: Testicular Toxicity; Lead Acetate; Solanum Anomalum; Oxidative Stress; Public Health

# Introduction

Lead has been implicated in various diseases (1). Exposure to lead may be through sources like leaded gasoline, lead smelting and coal combustion, leadbased paints, lead containing pipes or lead-based

**Correspondence:** Dr. Orish Ebere Orisakwe Email: orishebere@gmail.com solder in water supply systems, battery recycling, grids and bearings, *etc.* (2). Other sources of lead include: ceramic glazes, toys, ammunition and jewelry and in some cosmetics and traditional medicines. In occupationally exposed, lead is known to reduce the seminal parameters including density, total sperm number and viability with increase in the number of pathological spermatozoa, decreased

libido, altered spermatogenesis, chromosomal damage, infertility and changes in serum testosterone (3-5).

Male infertility accounts to about 50% of infertility cases in 10-15% of couples (6). One of the major factors associated with male infertility is the quantity and quality of sperm produced (7). Failure of spermatogenesis is the result of several causes such systemic diseases. endocrine disorders. as malnutrition, genetic factors and environmental hazards (8). Heavy metals may compromise male reproduction, as demonstrated by epidemiological and animal studies (9). Lead poisoning causes inhibition of testicular functions along with those of the secondary sexual glands like the prostrate, epididymis and seminal vesicle, resulting in the alteration of their biochemical composition and affecting both steroidogenesis as well as gametogenesis (10). Accumulation of lead in the testis is known to have anti-spermatogenic effect (11). According to Anjum et al. (12), the testis of lead treated rats revealed remarkable degeneration and atrophied seminiferous tubules with absence of regular differentiated stages of germ cells to mature spermatozoa.

Chelation with meso-2,3-dimercaptosuccinic acid (Succimer or DMSA) and D,L-2,3-dimercapto-1propanesulfonic acid (Dimaval or DMPS); the 2,3dimercaptopropanol (British Anti Lewisite, BAL or Dimercaprol), Ethylenediamine-tetracetic acid (EDTA), and D-penicillamine remain the mainstay of management of lead poisoning (13-15).

The chelation drug binds the molecules of lead aiding their excretion and subsequently reduction in the body burden of the lead (16). However, chelation drugs have some side effects. Succimer causes nausea, vomiting, diarrhea and skin rash: Penicillamine (abdominal pain, skin lesions, alopecia, stomatitis, glossitis, luecopenia, thrombocytopenia, enuresis); BAL (nausea, vomiting, sweating, high fever, hypertension, and tachycardia) (17-18, 14); DMPS causes transient increases in hepatic transaminase activity which however, resolves with discontinuation of drug(19); EDTA (Renal toxicity, cardiac problems due to hypocalcemia). Report exists of deaths due to treatment with EDTA. In addition to the adverse effects of these chelators, the prohibitive cost and scarcity of these agents pose serious management challenge in resource poor countries in the developing nations.

Fruits of the plant, *Solanum anomalum:* Thonn. Ex. Schumach is a plant, up to 2 meters in height with prickles up to 5mm long on stem, branches and

midrib of the leaves (20). The fruit is a ball-shaped berry of 5-9 mm in diameter, shiny red when matureand green when young. The seeds are also globose 2-3 mm in diameter and ball-shaped (20). The mature red fruits of Solanum anomalumare harvested from the wild and made into soups and sauces, or can be eaten fresh. The exudate from the leaves and fruits is drunk or taken by enema 1-2 times daily as a treatment for leprosy in West Africa. In Nigeria, the fruit is used as a laxative and appetizer In a particularly village called Ikot Nta in Itumbonuso, Ini Local Government Area of Akwa Ibom State, a young Child with obvious symptoms of splenomegaly, known locally as Ikpakupwas reported to have recovered fully by the mother after repeatedly eating the raw fruit every morning (21). The locals also lay claim to the fact that eating the raw fruits help to treat malaria. Also, the leaf exudate in treatment of gonorrhea and crushed fruits extracts are used as anti-inflammatory and analgesic (22). Apart from the above ethno-botanical and anecdotal uses, literature search revealed that very few scientific work has been done on the plant. This minor vegetable contains saponins, cardiac glycosides, anthraquinones, terpenes, flavonoids, tannins and alkaloids (21). The extract of Solanum anomalum show no acute or sub subacute toxicity up to 1000mg/kg in Wistar rats (Abubakar and Bisalla (23). Offor and Ubengama (21) determined the  $LD_{50}$  to be  $2260 \pm 131.78$  mg/kg and reported the antidiabetic effect of the ethanolic extract and fractions of the fruits.

Reactive oxygen species (ROS) are usually generated when deleterious free radicals exceeds the body's antioxidant defense machinery, a phenomenon referred to as oxidative stress. Oxidative damage cause direct cellular injury by inducing lipid and protein peroxidation and damaging of nucleic acids (24, 25). Organisms combat ROS accumulation through glutathione, glutathione peroxidase, superoxide dismutase and catalase (26-28). The balance between ROS production and antioxidant capacity plays a crucial role in the pathophysiology of diseases (29).

Infection is believed to be the main cause of infertility in Nigeria. There have been reported cases of infertility after treatment of infection in Nigeria (30). There are higher rates of irreversible oligo- or azoospermia than most other causes of infertility in Nigeria (30). With lean resources, the management of infertility can be very challenging with huge societal implication. It is feared that exposure to environmental pollutants including heavy metals like lead may be responsible for more than 12 million infertile persons in Nigeria (30). Given the high cost, scarcity and wide range of adverse effects of chelators the classical antidotes of lead poisoning, continuous search for widely available "natural antidotes" that will ameliorate or reverse the deleterious effects of lead in developing nations has been research focus in our laboratory.

The present study seeks to examine the efficacy *Solanum anomalum* fruit extracts in mitigating Leadinduced oxidative stress and injury in the male reproductive system of male albino Wistar rats.

# Materials and methods

*Chemicals:* Lead acetate trihydrate (May & Baker, England) was dissolved in deionized water. Thiobarbituric acid, eosin, formalin and hematoxylin (Merck, Germany); Superoxide Dismutase kit (Fortress Diagnostics Limited, UK); Glutathione peroxidase kit (Fortress Diagnostics Limited, UK); GlutathioneColorimetric Detection Kit for Plasma Total Glutathione (RayBiotech, Inc. USA); Rat ELISA (Enzyme-linked immunosorbent assay) kits (RayBiotech, Inc. USA and Assaypro LLC, USA) were used in this study.

Animal husbandry: Twenty-four male albino Wistar rats, weighing 145 - 170 g (aged 11-15 weeks) obtained from the University of Uyo Animal house, were acclimatized for two weeks, maintained under controlled conditions of temperature (23  $\pm$  2 °C) and humidity (50  $\pm$  5 %) and a 12-h light–dark cycle, were used for the experiment (31). The animals were housed in sanitized polypropylene cages containing sterile paddy husk as bedding. The bedding of the cages was changed weekly, and the cages were cleaned as well. They had free access to standard rat pellet diet and water ad libitum (31). The procedures were performed according to the guidelines on the use of animals and approved by the Institutional Animal Ethical Committee of the University of Uyo, Nigeria (Ethical Approval No: UNIUYO/PHARM/2015/0153) (31).

**Plant collection:** Solanum anomalum with the fruits was obtained from a farmland in ObotNdomItumbonuso village, Ini Local Government Area of Akwa Ibom State, Nigeria. It was identified and authenticated by Dr. M.E.Bassey, a plant taxonomist in the Department of Botany and Ecological Studies, University of Uyo. The plant specimen (voucher number UUH: No 75(a)) was deposited in the Herbarium of the Department of

Pharmacognosy and Natural Medicine, Faculty of Pharmacy, University of Uyo, Nigeria (31).

Preparation and Extraction: The fruits were separated from the stalk and air dried under room temperature for 3 weeks. The dried fruits were powdered using pestle and mortar. The extract was prepared by maceration (cold extraction) of 350.05g of the air-dried, powdered fruits of S. anomalum using 60% ethanol in distilled water (v/v) in an extracting jar. This set up was allowed to stand for 72 hours with The occasional shaking. extract was filtered. concentrated until constant weights were achieved and stored in a refrigerator at 2-8°C for use in subsequent experiments. This procedure was repeated 3 times for maximal extraction (yield 69.8%). The LD<sub>50</sub> of Solanum anomalum was determined by Offor & Ubengama (21) as  $2260 \pm 131.78$  mg/kg. The chosen doses were the middle dose (20% of the LD<sub>50</sub>) which is 452mg/kg and the high dose (30% of the LD<sub>50</sub>) which is 678 mg/kg.

*Experimental design:* The rats were divided into four groups of six rats per group as follows (31):

Group 1: Control rats: They were given distilled water (10ml/kg) by oral gavage daily for 28 days.

Group 2: Contained lead acetate solution 60mg/kg by oral gavage daily for 28 days addition to standard feed and water (32).

Group 3: Lead acetate (60 mg/kg) (32), plus *Solanum anomalum* fruit extracts (452 mg/kg) by oral gavage daily for 28 days (31).

Group 4: Lead acetate (60 mg/kg) (31), plus *Solanum anomalum* fruit extracts (678 mg/kg) by oral gavage daily for 28 days. In all animals received *Solanum anomalum* fruit extracts 90 mins after administration of lead (31).

At the end of the experiment and 24 hours after the last dose, animals were weighed and blood samples collected.

**Blood** sample collection: Blood sample was collected using the Orbital technique (33). Blood was collected from the retro-bulbar plexus of the medial canthus of the eye of the rat (34). The blood (without anticoagulant) was kept at room temperature for 30 minutes to clot. Afterwards, the test tube containing the clotted blood sample was centrifuged at 3,000 revolutions per minutes for 10 minutes. The clear serum supernatant was then carefully aspirated with syringe and needle and stored in a clean sample bottle at  $-20^{\circ}$ c until use for biochemical assay.

**Determination of antioxidant levels in rat namely** (31): Superoxide dismutase (SOD) in whole blood using Superoxide Dismutase kit in accordance with manufacturer's recommended protocols (Fortress Diagnostics Limited, UK).

(i) Glutathione peroxidase (GSH-PX) in whole blood using Glutathione peroxidase kit in accordance with manufacturer's recommended protocols (Fortress Diagnostics Limited, UK).

(ii)Plasma Total Glutathione using RayBio<sup>®</sup> GlutathioneColorimetric Detection Kit in accordance with manufacturer's recommended protocols (RayBiotech, Inc. USA)

(iii) Measurement of Malondialdehyde, MDA, a prototype of the thiobarbituric reactive substances (TBARS) as a biomarker of lipid peroxidation and oxidative stress using the modified thiobarbituric acid method (35). All assays were done in triplicates and the coefficient of variation was less than 3%.

**Determination of sperm characteristics:** Epididymal sperm reserves, testicular sperm count, sperm motility and viability were determined according to the methods of Amann and Almquist (36); Carrel and Aston (37); Lasley *et al.*, (38).

Histopathology: The male rats were sacrificed under ether anaesthesia (39). The testes were excised, weighed, rinsed clean in saline, and preserved in 10% formalin for histopathological study (26). They were dehydrated serially through progressive concentrations of alcohol and cleared using xylene. After clearing, the tissues were embedded in paraffin wax and thin sections of about 5µm were made using the microtome. Each section was mounted on a clean glass slide and stained with Haematoxylin and Eosin. Later, a mounting medium (Canada balsam) was dropped on each tissue section and a cover slip placed on it and allowed to dry (40). They were examined with a light microscope. Photomicrographs were captured using a Moticam Images plus 2.0 (Motic China Group Ltd.) digital Camera attached to the microscope.

*Statistical Analysis:* Results were expressed as mean  $\pm$  standard deviation, SD. Statistical analysis was carried out with one way analysis of variance (ANOVA) followed by Dunnette test. Values of p < 0.05 were considered to be significant.

#### Results

The effect of *Solanum anomalum* (SA) on body weight, Relative weight of testis and sperm parameters on lead acetate-treated male albino Wistar rats is shown on Table 1. Lead acetate administration led to significant decrease in body weight (190.77  $\pm$  10.95 to 164.37  $\pm$  17.28g), relative weight of testis (0.69  $\pm$  0.04 to 0.62  $\pm$  0.05), epididymal Sperm reserve (39.57  $\pm$  3.02 to 5.19  $\pm$  2.25 x 10<sup>6</sup>), testicular sperm count (418.00  $\pm$  24.58 to 250.77  $\pm$  31.44 x 10<sup>6</sup>), percentage Sperm motility (85.00  $\pm$  8.22 to 36.50  $\pm$  8.07) and Viability (94.33  $\pm$  2.50 to 87.33  $\pm$  4.59) when compared with control group that received only distilled water.

Co-administration of *Solanum anomalum* (452 and 678 mg/kg) and lead acetate resulted in the significant reversal of the effect of the lead acetate. *Solanum anomalum* at these doses 452 and 678 mg/kg brought about the following dose dependent changes: the body weight (172.98  $\pm$  18.01 and 194.53  $\pm$  27.24g), relative weight of testis (0.68  $\pm$  0.03 and 0.63  $\pm$  0.03), epididymal Sperm reserve (14.45  $\pm$  5.20 to 21.90  $\pm$  8.28 x 10<sup>6</sup>), testicular sperm count (301.50  $\pm$  59.28 and 323.74  $\pm$  22.56x 10<sup>6</sup>), percentage Sperm motility (80.50  $\pm$  2.95 and 83.17  $\pm$  8.73) and Viability (89.00  $\pm$  2.68 and 90.50  $\pm$  2.51) respectively.

acetate-treated male albino wistar rats
Treatment
Body weight
(g)
Testis weight
(g/100g body
Sperm reserve
(10<sup>6</sup>)
Distilled action
(10<sup>6</sup>)
Distil

Table 1: Effect of Solanum anomalum (SA) on Body weight, Relative Testis weight and sperm parameters in Lead

	(g)	weight)	(10 <sup>6</sup> )		motility (%)	
Distilled water (10ml/kg)	$190.77 \pm 10.95$	$0.69 \pm 0.04$	$39.57\pm3.02$	$418.00 \pm 24.58$	85.00 ± 8.22	$94.33 \pm 2.50$
Lead Acetate (60mg/kg)	$164.37 \pm 17.28^{a}$	$0.62\pm0.05$	$5.19 \pm 2.25^{a}$	$250.77 \pm 31.44^{a}$	$36.50\pm8.07^{\mathbf{a}}$	$87.33 \pm 4.59^{\mathbf{a}}$
Lead acetate (60mg/kg) + SA (452mg/kg)	$172.98 \pm 18.01$	0.68 ± 0.03	$14.45 \pm 5.20^{a,b}$	$301.50 \pm 59.28^{ab}$	$80.50 \pm 2.95^{b}$	89.00 ± 2.68
Lead acetate (60mg/kg) + SA (678mg/kg)	194.53 ± 27.24	0.63 ± 0.03	$21.90 \pm 8.28^{a,b}$	$323.74 \pm 22.56^{a,b}$	83.17 ± 8.73 <sup>b</sup>	90.50 ± 2.51

Data were expressed as mean  $\pm$  SD.

**a**: significantly different when compared to the control group (p < 0.05); **b**: significantly different when compared to the lead acetate-treated group (p < 0.05) (n = 6)

#### Offor et al.

Table 2: Effect of Solanum anomalum (SA) on some Antioxidant and Lipid peroxidation parameters of Lead acetate-
treated male albino wistar rats

Treatment	Malondialdehyde (µmol/L of plasma)	Glutathione peroxidase (U/L of blood)	Superoxide Dismutase (U/ml of blood)	Total Glutathione (ng/µL)
Distilled water (10ml/kg)	$1.58 \pm 0.09$	$482.85 \pm 53.43$	$144.80\pm7.00$	$1.11\pm0.03$
Lead Acetate (60mg/kg)	$1.90\pm0.17^{a}$	$247.18 \pm 70.40^{a}$	$122.39 \pm 4.63^{a}$	$0.56\pm0.31^{a}$
Lead acetate (60mg/kg) + SA (452mg/kg)	$1.77 \pm 0.10$	$436.86 \pm 56.32^{b}$	$130.51\pm4.57^{a}$	$1.01\pm0.09^{\text{b}}$
Lead acetate (60mg/kg) + SA (678mg/kg)	$1.62\pm0.21^{\text{b}}$	$454.11 \pm 151.39^{b}$	$134.36 \pm 3.11^{a,b}$	$1.22\pm0.09^{\text{b}}$

Data were expressed as mean  $\pm$  SD.

**a**: significantly different when compared to the control group (p < 0.05); **b**: significantly different when compared to the lead acetate-treated group (p < 0.05) (n = 6).

Table 2 shows the effect of Solanum anomalum (SA) on Malondialdehyde, Glutathione peroxidase, total Glutathione and Superoxide Dismutase on Lead acetate-treated male albino Wistar rats. Lead acetate caused significant increase in the Malondialdehyde (1.58  $\pm$  0.09 to 1.90  $\pm$  0.17  $\mu mol/L$  of plasma), and significant decrease in Glutathione peroxidase  $(482.85 \pm 53.43 \text{ to } 247.18 \pm 70.40 \text{ U/L of blood}),$ Total Glutathione(1.11  $\pm$  0.03 to 0.56  $\pm$  0.31 ng/µL) and Superoxide Dismutase(144.80 ± 7.00 and 122.39 ± 4.63 U/ml of blood).Co-administration of Solanum anomalum (452 and 678 mg/kg) and lead acetate resulted in the significant reversal of the effect of the lead acetate on these antioxidant parameters. Solanum anomalum at these doses 452 and 678mg/kg brought about the following dose dependent changes on these parameters: Malondialdehyde  $(1.77 \pm 0.10 \text{ and } 1.62 \pm 0.21 \mu \text{mol/L})$ of plasma), Glutathione peroxidase (436.86  $\pm$  56.32 and  $454.11 \pm 151.39$  U/L of blood), Total Glutathione  $(1.01 \pm 0.09 \text{ and } 1.22 \pm 0.09 \text{ ng/}\mu\text{L})$  and Superoxide Dismutase  $(130.51 \pm 4.57 \text{ and } 134.36 \pm 3.11 \text{ U/ml of}$ blood) respectively.

*Histopathology of the testis:* There was normal histoarchitecture of the testis in the control group (Figure 1 A & 1 B). Figs. 1 C & 1 D show the effect of lead acetate only on the testis. In the lead-acetate treated group, there was marked Leydig cell damage. There was also depletion of spermatogonia, spermatocytes and spermatids in the seminiferous tubules. The histomorphology of testis of lead acetate plus 425 mg/kg *Solanum anomalum* treated group is shown on Figures 1 E & 1 F. There was still depletion of Leydig cells-interstitial tissue cells and

there was presence of seminiferous tubules with little or no spermatids lining side by side with those with spermatids, though all of them had spermatogonia. In the lead acetate plus 678mg/kg *Solanum anomalum* treated group, the small pockets of Leydig cellsinterstitial tissue cells and the seminiferous tubules had an abundant population of spermatogonia, spermatocytes and spermatids Figures 1 G & H.

# Discussion

Testicular oxidative stress is the main feature in male infertility (41). Lead binds to human protamines during spermiogenesis, altering sperm chromatin stability and potentially affecting normal chromatin condensation (41, 42). Toxicant induced oxidative stress cause major damage to sperm quality by disrupting the anti-oxidant and reactive oxygen species (ROS) balance and thus resulting in abnormalities of spermatogenesis and male infertility (43, 44). Lead like most divalent metals is bound in tissues by ionic (in skeletal minerals) or coordination bonds and usually bound to albumin, enzymes, small peptides, cysteine, methionine, and selenomethionine (45). Lead binds to glutathione (GSH) and like other divalent metals can leave the cell to circulate in serum or lymph. The subsequent precipitous deposition of lead give rise to tissue or organ damage (46). It is believed that ROS have a detrimental effect on critical events on the steroidogenic pathway (47). Elevated levels of ROS elicit lipid peroxidation and membrane damage which lead to loss of sperm motility (48), inactivation of glycolytic enzymes and damage to the acrosomal membranes (49) which incapacitate the sperm cell (50).

#### Schumach Fruite and Sperm Quality

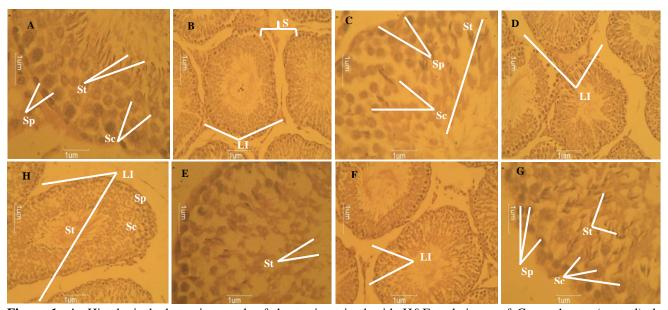

Figure 1: A. Histological photomicrograph of the testis stained with H&E techniques of Group 1 rats (control) that received distilled water 10ml/kg by oral gavage daily for 28 days showing seminiferous tubules with an abundant population of spermatogonia, spermatocJytes and spermatids (Mag. X400); B. Histological photomicrograph of the testis stained with H&E techniques of Group 1 rats (control) that received distilled water 10ml/kg by oral gavage daily for 28 days showing an abundance of Leydig cells-interstitial tissue cells (Mag. X 160); C. Histological photomicrograph of the testis stained with H&E techniques of Group 2 rats that received only Lead acetate 60mg/kg daily for 28 days showing low number of spermatogonia, spermatocytes and spermatids in the seminiferous tubules (Mag. X 400); D. Histological photomicrograph of the testis stained with H&E techniques of Group 2 rats that received only Lead acetate 60mg/kg daily for 28 days showing a depletion of Leydig cells-interstitial tissue cells in the testis. (Mag X 160). E. Histological photomicrograph of the testis stained with H&E techniques of Group 3 rats that received Lead acetate 60 mg/kg followed by Solanum anomalum (452 mg/kg) daily for 28 days showing seminiferous tubules with repopulated spermatids (Mag. X 400); F. Histological photomicrograph of the testis stained with H&E techniques of Group 3 rats that received Lead acetate 60 mg/kg followed by Solanum anomalum (452 mg/kg) daily for 28 days showing depletion of Leydig cells-interstitial tissue cells (Mag. X 160); G. Histological photomicrograph of the testis stained with H&E techniques of Group 4 rats that received Lead acetate 60mg/kg followed by Solanum anomalum (678 mg/kg) daily for 28 days showing seminiferous tubules with an abundant population of spermatogonia, spermatocytes and spermatids (Mag. X 400); H. Histological photomicrograph of the testis stained with H&E techniques of Group 4 rats that received Lead acetate 60 mg/kg followed by Solanum anomalum (678 mg/kg) daily for 28 days showing presence of only small pockets of Leydig cells-interstitial tissue cells (Mag. X 160).

S: Seminiferous tubule; Sc: Spermatocytes, Sp: Spermatogonia, LI: Leydig cells-Interstitial tissue cells; St: Spermatids

There has been continuous search for cheap and readily available phytochelators or natural antidotes with antioxidant properties that will ameliorate the deleterious effects of toxicants in man and animals. (51). Plant extracts have been reported to protect against lead induced toxicity in experimental animals. Some of these include: Sesame oil (52), the leaves of oleifera (53), Grape Moringa seed extract. Vitisvinifera (54), aqueous garlic extract (55), latex of methanolic Ficuscarica (56),extract of Pongamiapinnata flower (57) and many others.

Tissue MDA level is a vital diagnostic parameter

for the determination of oxidative stress as it is one of the products of peroxidized polyunsaturated fatty acids PUFA (58). The increased level of MDA suggests an increase in lipid peroxidation (58, 59). Heavy metals are known to increase MDA levels in rat tissues (58, 60-61). In the present study, MDA level increased in the lead acetate treated group suggesting a lipid peroxidation effect of lead. The increased level of MDA suggests the generation of lipid peroxides, loss of membrane structure and function. The observations in this study are in harmony with the increase in testicular MDA levels in lead-treated rats relative to the control group (58, 59). In this study *Solanum anomalum*significantly decreased the MDA level in lead acetate treated rats. In another study blood antioxidant parameters SOD, GSH, CAT showed parallel relationship with seminal parameters (62). A positive correlation was also seen between blood MDA with percentage abnormal morphology and dead sperms (62). These reports are similar to our observations on the effects of SA on blood antioxidant and seminal parameters in lead acetate treated rats.

Glutathione is metal chelator involved in cellular response, transport, and excretion of cations and is a biomarker for toxic metal overload (63). Chelators mobilize metals from tissues and maintain the chelate moiety during circulation to the kidneys for excretion in the urine, and to the liver for excretion in the bile (19). Cells possess some protective mechanisms against the damaging effects of reactive oxygen species ROS. The superoxide dismutase, SOD mops up superoxide radical converting it into H<sub>2</sub>O<sub>2</sub> and eventual rapid conversion to water by catalase CAT or glutathione peroxidase GPx (64). Furthermore, glutathione peroxidase reduces lipid hydroperoxides to alcohols. Inhibition of any these antioxidant enzymes may lead to deleterious effects due to accumulation of superoxide radicals and hydrogen peroxide (64). Our study shows that the activities of antioxidant enzymes, superoxide dismutase and glutathione peroxidase in testis were restored to normal level by Solanum anomalumadminstration to lead acetate treated rats (65, 66). This observation in addition to the reduction in Malondialdehyde, MDA level in the Solanum anomalum treated groups, suggests a reactive oxygen species ROS-scavenging activity of Solanum anomalum.

The spermatozoa membranes are predominantly polyunsaturated fatty acids hence are susceptible to ROS attack and lipid peroxidation (67, 68) following exposure to lead. Oxidative stress represents an imbalance between the production of free radicals and the biological system's ability to readily detoxify the reactive intermediates or to repair the resulting damage (31, 69). It has been reported as a major mechanism of lead induced toxicity (31, 70). Under the influence of lead, onset of oxidative stress occurs on account of two different pathways occurring simultaneously. Firstly, the generation of reactive oxygen species, ROS and secondly, the antioxidant reserves become depleted (71). In addition to targeting the sulfhydryl SH groups, lead Pb<sup>2+</sup> by molecular mimicry can replace the zinc ions  $Zn^{2+}$  an important co-factor of these antioxidant enzymes and inactivate them (72). Lipid peroxidation may also bring about membrane damage leading to decreased in sperm motility by a rapid loss of intracellular ATP, an increase in sperm morphology defects and acrosomal damage (41). Some active components in *Solanum anomalum* tend to mop up reactive oxygen radicals from lead acetate exposure, decrease lipid peroxidation and increase the activity of antioxidant enzymes (64). These properties of *Solanum anomalum* may play a positive role in the defense against oxidative stress induced by lead acetate.

Lead acetate-mediated toxicity resulted in a significant decrease in epididymal sperm reserve, testicular sperm count, percent sperm motility and percent sperm viability (73). Similar observation was reported by Shan et al., (74); Falana and Oyeyipo (75). Most of these parameters were increased as a result of the protective effects of Solanum anomalum, especially with the higher dose of 678mg/kg. Lead accumulates preferentially in the epididymis and other accessory glands and Leydig cells appear to be its primary target (76). There was a depletion of Leydig cells (that secrete testosterone)-interstitial tissue cells in the testis of rats treated with lead acetate as well as depleted population of spermatogonia, spermatocytes and spermatids. Testis of rats treated with 678 mg/kg Solanum anomalum also had small pockets of Leydig cells-interstitial tissue cells but was higher than what was observed in the testes of rats treated with lead acetate only, in addition to an abundant population of spermatogonia, spermatocytes and spermatids. This protective effect of Solanum anomalumon the testis may be attributed to some of the active ingredients contained in the fruits of Solanum anomalumsuch as flavonoids. saponins, terpenes, tannins and alkaloids. Lead had been reported to cause hypospermia, lowered testosterone levels and testicular atrophy in male lead battery workers (77). The histopathological changes of lead on the testis include necrosis in seminiferous tubules, degenerative changes and edema in interstitial tissue (58). Lead acetate induced severe testicular toxicity as shown in the histopathology. These histopathological changes of lead on the testis namely separating of cells from basal region, edema in interstitial tissue, degenerative changes in seminiferous tubules and decreasing number of spermatogenic cells were associated with marked changes of biochemical parameters. Administration

of *Solanum anomalum* in the lead acetate treated rats resulted in the restoration of the normal histoarchitecture of the testis.

## Conclusion

Taken together, the dose dependent reversal effect of *Solanum anomalum* extract on MDA, antioxidant biomarkers and histopathological alterations in the rat testis following lead acetate administration suggest a beneficial effect which may be extrapolated to man. Hence, it might be postulated that the ameliorative effect of *Solanum anomalum* in this study could be attributed to its rich antioxidants principles and ROS scavenging effect.

## **Conflict of Interests**

Authors have no conflict of interests.

#### Acknowledgments

The procedures were performed according to the guidelines on the use of animals and approved by the Institutional Animal Ethical Committee of the University of Uyo, Nigeria (Ethical Approval No: UNIUYO/PHARM/2015/0153).

Ethical approval: UNIUYO/PHARM/2015/0153

Ethical approval: All applicable international, national, and/or institutional guidelines for the care and use of animals were followed if applicable (where such a committee exists).

Ethical approval: All procedures performed in studies involving animals were in accordance with the ethical standards of the Institutional Animal Ethical Committee of the University of Uyo, Nigeria (Ethical Approval No: UNIUYO/PHARM/2015/0153).

#### References

- 1. Kalia K, Flora SJ. Strategies for safe and effective therapeutic measures for chronic arsenic and lead poisoning. J Occup Health2005; 47:1–21.
- 2. Flora G, Gupta D, Tiwari A. Toxicity of lead: A review with recent updates. Interdiscip Toxicol 2012; 5:47-58.
- Goyer RA. Lead toxicity: current concerns. Environ Health Perspect 1993; 100:177–87.
- Wu HM, Lin-Tan DT, Wang ML, Huang HY, Lee CL, Wang HS, et al. Lead level in seminal plasma may affect semen quality for men without occupational exposure to lead. Reprod Biol Endocrinol 2012; 10:91–95.
- Carocci A, Catalano A, Lauria G, Sinicropi MS, Genchi G. Lead toxicity, antioxidant defense and environment. Rev Environ Contam Toxicol 2016; 238:45-67.

- Jungwirth A, Giwercman A, Tournaye H, Diemer T, Kopa Z, Dohle G, et al. European Association of Urology guidelines on Male Infertility: the 2012 update. Eur Urol 2012; 62:324-32.
- Rani DS, Vanniarajan A, Gupta NJ, Chakravarty B, Singh L, Thangaraj K. A novel missense mutation C11994T in the mitochondrial ND4 gene as a cause of low sperm motility in the Indian subcontinent. Fertil steril 2006; 86:1783-5.
- Hassani HH, Mohamed WM, Hasan HR, Majeed BJ, Khalf ZS. Heavy Metal Pollution and Men Infertility in Al-Falluja City. Baghdad Sci J 2016; 13:819-28.
- Mendiola J, Moreno JM, Roca M, Vergara-Juárez N, Martínez-García MJ, García-Sánchez A, et al. Relationships between heavy metal concentrations in three different body fluids and male reproductive parameters: a pilot study. Environ Health 2011; 10:6.
- 10. Corpas I, Castillo M, Marquina D, Benito MJ. Lead intoxication in gestational and lactation periods alters the development of male reproductive organs. Ecotoxicol Environ Saf 2002;53:259-66.
- 11. Fahim MA, Tariq S, Adeghate E. Vitamin E modifies the ultrastructure of testis and epididymis in mice exposed to lead intoxication. Ann Anat 2013; 195: 272-77.
- 12. Anjum MR, Madhu P, Reddy KP, Reddy PS. The protective effects of zinc in lead-induced testicular and epididymal toxicity in Wistar rats. Toxicol Ind Health 2017; 33:265-76.
- 13. Cao Y, Skaug MA, Andersen O, Aaseth J. Chelation therapy in intoxications with mercury, lead and copper. J Trace Elem Med Biol 2015; 31:188-92.
- Thuppil V, Tannir S. Treating Lead Toxicity: Possibilities beyond synthetic chelation. Journal of Krishna Institute of Medical Sciences University 2013; 89:67-74.
- 15. Chisolm JJ Jr. Evaluation of the potential role of Chelation therapy in treatment of low to moderate lead exposures. Environ Health Perspect 1990; 89:67-74.
- 16.Kessel I, O'Connor JT. Getting the lead out, the complete resource for preventing and coping with lead poisoning. Da Capo press; 2001.
- 17. Mann KV, Travers JD. Succimer, an oral lead chelator. Clin Pharm 1991; 10:914-22.
- Anderson O, Aaseth J. Molecular mechanisms of in vivo metal chelation: implications for clinical treatment of metal intoxications. Environ Health Perspect 2002; 110:887-90.
- Sears ME. Chelation: Harnessing and Enhancing Heavy Metal Detoxification-A Review. Scientific World Journal 2013; 2013:219840.

- 20. Irvine FRJ. Woody plants of Ghana, with special references to their uses. Oxford University Press, London, United Kingdom 1961; 868-69.
- 21. Offor S, Ubengama E. Phytochemical and Antidiabetic studies of ethanolic extracts and fractions of the fruits of Solanum anomalum. International Journal of Scientific Research and Education 2015; 3:4343-50.
- 22. Bukenya ZR, Hall JB. Solanum (Solanaceae) in Ghana. Bothalia 1988; 18:79-88.
- 23. Adeyemo-Salami OA, Makinde JM. Acute and subacute toxicity studies of them ethanol extract of the leaves of Paulliniapinnata (Linn.) in Wistar albino mice and rats. Afr J Med Med Sci 2013; 42:81-90.
- 24. Pryor WA, Houk KN, Foote CS, Fukuto JM, Ignarro LJ, Squadrito GL, et al. Free radical biology and medicine: it's a gas, man! Am J Physiol Regul Integr Comp Physiol 2006; 291: R491-511.
- 25. Valko M, Izakovic M, Rhodes CJ, Telser J. Role of oxygen radicals in DNA damage and cancer incidence. Mol Cell Biochem 2004; 266: 37-56.
- 26. Rahim SM, Taha EM, Mubark ZM, Aziz SS, Simon KD, Mazlan AG. Protective effect of *Cymbopogoncitratus* on hydrogen peroxide-induced oxidative stress in the reproductive system of male rats. Syst Biol Reprod Med 2013; 59:329-36.
- 27. Mohanty S, Sahu PK, Mandal MK, MohapatraPC, Panda A. Evaluation of oxidative stress in pregnancyinduced hypertension. Indian J Clin Biochem 2006; 21:101-5.
- 28. Krizanovic D, Susic V, Bozic P, Stokovic I, Kabalin AK. Changes of bovine blood lipid peroxides and some antioxidants in the course of growth. Veterinarski Arhiv 2008; 78:269-78.
- 29. Aitken RJ, Baker MA, De Iuliis GN, Nixon B. New insights into sperm physiology and pathology. Handb Exp Pharmacol 2010; (198):99-115.
- 30. Nriagu Jo: Environmental Health Concerns. Encyclopedia of Environmental Health 2011; 114-24.
- 31.Offor SJ, Mbagwu HO, Orisakwe OE. Lead-induced Hepato-renal Damage in Male Albino Rats and Effects of Activated Charcoal. Front Pharmacol 2017; 8:107.
- 32. Cheong MJ, RohYB. The Protective Effects of Activated Charcoal on the acute damages of kidney of mouse by lead. Korean J Electron Microscopy 2006; 36:57-72.
- 33. Stone SH. Method for obtaining venous blood from the orbital sinus of a rat or mouse. Science 1954; 119: 100–02.
- 34. Odo RI, Mbegbu EC, Nwosu KC, Aba PE, Aka LO, Obidike IR. Effect of cement dust on reproductive performance and some physiological parameters in

albino rats. Comparative ClinicalPathology2015; 24:521-26.

- 35. Todorova I, Simeonova G, Kyuchukova D, Dinev D, Gadjeva V. Reference values of oxidative stress parameters (MDA, SOD, CAT) in dogs and cats. Comparative Clinical Pathology 2005; 13: 190 – 94.
- 36. Amann RP, Almquist JO. Reproductive capacity of dairy bulls. Technique for direct measurement of gonadal and extra-gonadal sperm reserves. J Dairy Sci 1961; 44: 1537 – 45.
- 37. Carrel D, Aston KI. Spermatogenesis: Methods and Protocols. Humana Press 2013; Springer Verlag, Heidelberg, Germany.
- 38. Lasley JF, Easley GT, McKenzie FF. A staining method for differentiation of live and dead spermatozoa. Applicability for staining of ram spermatozoa. The Anatomical Record 1942; 82: 167 – 74.
- 39.39.Okolo KO, Siminialayi IM, Orisakwe OE. Protective effects of Pleurotus tuber-regium on Carbontetrachloride induced testicular injuryin Sprague Dawley Rats. Front Pharmacol 2016; 7:480.
- 40. Nowacek JM.Fixation and tissue processing In: Kumar GL, Kierman JA (Eds.), Pathology Education Guide: Special Stains and H & E, 2<sup>nd</sup> ed. Dako North America, California 2010; 141–52.
- 41. Neto FTL, Bach PV, Najari BB, Li PS, Goldstein M. Spermatogenesis in humans and its affecting factors. Semin Cell Dev Biol 2016; 59: 10-26.
- 42. Quintanilla-Vega B, Hoover DJ, Bal W, Silbergeld EK, Waalkes MP, Anderson LD. Lead interaction with human protamine (HP2) as a mechanism of male reproductive toxicity. Chem Res Toxicol 2000; 13:594-600.
- 43.La Maestra S, De Flora S, Micale RT. Effect of cigarette smoke on DNA damage, oxidative stress, and morphological alterations in mouse testis and spermatozoa. International Journal of Hygiene and Environmental Health2015; 218:117–22.
- 44. Othman MS, Nada A, Zaki HS, Moneim AEA. Effect of Physalisperuviana L. on cadmium-induced testicular toxicity in rats. Biol Trace Elem Res 2014; 159: 278–87.
- 45. Apostoli P, Cornelis R, Duffus J,Hoet P, Lison D, Aitio A, et al. Elemental speciation in human health risk assessment. Environ Health Criteria 234, World Health Organization 2006.
- 46. Lorschieder FL, Vimy MJ, Summers AO. Mercury exposure from "silver" tooth filling: emerging evidence questions a traditional dental paradigm. FASEB J 1995; 9:504–08.
- 47. Diemer T, Allen JA, Hales KH, Hales DB. Reactive oxygen disrupts mitochondria in MA-10 tumor Leydig cells and inhibits steroidogenic acute regulatory (StAR)

protein and steroidogenesis. Endocrinology 2003;144: 2882-91.

- 48. Vachhrajani K, Makhija S, Chinoy N, Chowdhury A. Structural and functional alterations in testis of rats after mercuric chloride treatment. J Reprod Bio Compara Endocrinol 1988; 8:97–104.
- 49. Popescu HI. Poisoning with alkyl mercuric compounds. Br Med J 1978; 1:1347.
- 50. Keck C, Bergman M, Ernst E, Muller C, Kliensch S, Nieschlag E. Autometallographic detection of mercury in testicular tissue of infertile men exposed to mercury vapour. Reprod Toxicol 1993; 7: 469–75.
- 51. Marzook EA, Abd El Moneim AE, Elhadary AA. Protective role of Sesame oil against mobile base stationinduced oxidative. J Rad Res ApplSci2014; 7:1-6.
- 52. AzabEA. Hepatoprotective Effect of Sesame oil against Lead Induced Liver Damage in Albino Mice: Histological and Biochemical studies. American Journal of Bio Science 2014; 2:1-11.
- 53. Mahdy TM, Giorgi T, AdewoleF, ErnestI, IdokoM, MateyN, et al. Effect of Moringaolifera, Activated carbon and Wood charcoal on biochemical and haematological parameters of Wistar rats exposed to lead acetate. Med Wet2012; 68:96-101-6.
- 54. Waggas AM. Grape seed extract (Vitisfinera) alleviate neurotoxicity and hepatotoxicity induced by lead acetate in male albino rats. Journal of Behavioral and Brain Science 2012; 2:176-84.
- 55. Sharma V, Sharma A, Kansal L. The effect of oral administration of Allium sativum extracts on lead nitrate induced toxicity in male mice. Food Chem Toxicol 2010; 48: 928–36.
- 56.FalahMA. Protective effects of latex of Ficuscarica L. against lead acetate-induced hepatotoxicity in rats. Jordan Journal of Biological Sciences2012; 5:175-82.
- 57. Anuradha R, Krishnamoorthy P. Impact of Pogamiapinnata extract on lead acetate mediated toxicity in rat liver. Int J Pharm Tech 2012; 4:878-82.
- 58.Bas H,Kalender S. Antioxidant Status, Lipid Peroxidation and Testis-histoarchitecture induced by Lead Nitrate and Mercury Chloride in Male Rats. Braz Arch Biol Technol 2016; 59: e16160151.
- 59.Xia D, Yu X, Liao S, Shao Q, Mou H, Ma W. Protective effect of Smilax glabra extract against lead-induced oxidative stress in rats. J Ethnopharmacol 2010; 130: 414-20.
- 60. Sainath SB, Meena R, Supriya CH, Reddy KP, Reddy PS. Protective role of Centellaasiaticaon leadinduced oxidative stress and suppressed reproductive health in male rats. Environ Toxicol Pharmacol 2011; 32:146-54.

- 61. Apaydın FG, Kalender S, Demir F, Bas H. Effects of sodium selenite supplementation on leadnitrateinduced oxidative stress in lung tissue of diabetic and non-diabetic rats. GU J Sci 2014; 27:847-53.
- 62. Shamsi MB, Venkatesh S, Kumar R, Gupta NP, Malhotra N, Singh N, et al. Antioxidant levels in blood and seminal plasma and their impact on sperm parameters in infertile men. Indian J Biochem Biophys 2010; 47:38-43.
- 63. Wang G, Fowler BA. Roles of biomarkers in evaluating interactions among mixtures of lead, cadmium and arsenic. Toxicol Appl Pharmacol 2008; 233:92-9.
- 64. El-Desoky GE, Bashandy SA, Alhazza IM, Al-Othman ZA, Aboul-Soud MA, Yusuf K. Improvement of mercuric chloride-induced testis injuries and sperm quality deteriorations by Spirulina platensis in rats. PLoS One 2013; 8: e59177.
- 65. Hanan AA, Riham MR. Effect of Lead toxicity on cytogenisity, biochemical constituents and tissue residue with protective role of activated charcoal and casein in male rats. Aust J Basic Appl Sci 2012; 6:497-509.
- 66. Sujatha KT, Srilatha CH, Anjaneyulu Y, Amaravathi P. Lead acetate induced nephrotoxicity in wistar albino rats. A pathological immunohistochemical and ultrasructural studies. Int J Pharma Bio Sci 2011; 2:459-69.
- Rao MV, Gangadharan B. Antioxidative potential of melatonin against mercury induced intoxication in spermatozoa in vitro. Toxicol In Vitro 2008; 22: 935– 42.
- 68. Martinez CS, Escobar AG, Torres JG, Brum DS, Santos FW, Alonso MJ, et al. Chronic exposure to low doses of mercury impairs sperm quality and induces oxidative stress in rats. J Toxicol Environ Health A 2014; 77(1-3):143-54.
- 69. Flora SJ. Arsenic induced oxidative stress and its reversibility. Free Radic Biol Med 2011; 51:257–81.
- 70. Flora G, Gupta D, Tiwari A. Toxicity of lead: A review with recent updates. Interdiscip Toxicol 2012; 5:47-58.
- 71.Flora SJS. Nutritional components modify metal absorption, toxic response and chelation therapy. J Nutri Environ Med 2002;12:53–67.
- 72. Flora SJ, Flora G, Saxena G, Mishra M. Arsenic and lead induced free radical generation and their reversibility following chelation. Cell Mol Biol 2007; 53:26–47.
- 73. Adedara IA, Awogbindin IO, Adesina AA, Oyebiyi OO, Lawal TA, Farombi EO. Municipal landfill leachate-induced testicular oxidative damage is associated with biometal accumulation and endocrine
- Journal of Family and Reproductive Health

disruption in rats. Arch Environ Contam Toxicol 2015; 68:74-82.

- 74. Shan G, Tang T, Zhang X. The protective effect of ascorbic acid and thiamine supplementation against damage caused by lead in the testes of mice. J Huazhong Univ Sci Technolog Med Sci 2009; 29:68– 72.
- 75. Falana BA, Oyeyipo IP. Selenium and zinc attenuated lead- induced reproductive toxicity in male Sprague dawley rats. Res J Med Sci 2012; 6:66-70.
- 76. Wirth JJ, Mijal RS. Adverse effects of low level heavy metal exposure on male reproductive function. Syst Biol Reprod Med 2010; 56:147-67.
- 77. Queiroz EK, WaissmannW. Occupational exposure and effects on the male reproductive system. Cad Saude

Publica 2006; 22:485–93.

**Citation:** Offor SJ, Mbagwu HOC, Orisakwe OE. **Improvement of Lead Acetate-Induced Testicular Injury and Sperm Quality Deterioration by** *Solanum anomalum* **Thonn. Ex. Schumach Fruit Extracts in Albino Rats.** J Fam Reprod Health 2019; 13(2): 98-108.