# **REVIEW ARTICLE**



# Primary intracranial dural-based Ewing sarcoma/ peripheral primitive neuroectodermal tumor mimicking a meningioma: A rare tumor with review of literature

### Vikul Kumar, Anshu Singh<sup>I</sup>, Vivek Sharma, Mohan Kumar<sup>I</sup>

Departments of Neurosurgery and <sup>1</sup>Pathology, Institute of Medical Sciences, Banaras Hindu University, Varanasi, Uttar Pradesh, India

# ABSTRACT

Ewing sarcoma/peripheral primitive neuroectodermal tumor (ES/pPNET) is a malignant small, round cell tumor arising from bone and soft tissue in children and young adults. It can occur at osseous and extraosseous sites. Its usual locations are diaphysis of long bones followed by pelvis, ribs, vertebrae, and rarely skull. We reviewed the literature and PubMed advanced search on ES/pPNET occurring at extraosseous sites, mainly involving the central nervous system (CNS). We reported a case of a 22-year-old male presenting with seizure finally diagnosed as a case of ES/pPNET. The challenges in management of this rare CNS tumor and its differential diagnosis are highlighted. We found that most cases of ES involving CNS represent secondary metastases from extracranial sites of ES/pPNET and there are rare case reports of primary intracranial ES-pPNET. Furthermore, among these intracranial tumors, most common tumors occupy an intraaxial location and only a handful of cases of dural-based or extraaxial tumors mimicking meningioma are reported. Differentiation of pPNET from central PNET (cPNET) is important as it has definitive therapeutic and prognostic implications. Awareness of this entity of ES/pPNET, its rare dural presentation, and differentiation from the more common cPNET is needed for appropriate patient management. Meningeal ES/pPNET has to be kept in mind in the differential diagnosis of meningeal tumors eroding bone.

Key words: Central nervous system Ewing sarcoma/peripheral primitive neuroectodermal tumor, dural tumor, Ewing's sarcoma, intracranial primitive neuroectodermal tumor, meningioma, peripheral primitive neuroectodermal tumor, primary

# **Introduction**

Ewing sarcoma/peripheral primitive neuroectodermal tumor (ES/pPNET) is a malignant small, round cell tumor arising from bone and soft tissue in children and young adults. It can occur at osseous and extraosseous sites.<sup>[1]</sup> Its usual locations are diaphysis of long bones followed by pelvis, ribs,

Access this article online				
Quick Response Code:	Website: www.asianjns.org			
	DOI: 10.4103/1793-5482.185060			

#### Address for correspondence:

Dr. Vikul Kumar, Department of Neurosurgery, Institute of Medical Sciences, Banaras Hindu University, Varanasi, Uttar Pradesh, India. E-mail: vikul44@gmail.com

vertebrae, and rarely skull. Intracranial ES/pPNET is usually metastases from extracranial sites of ES/pPNET. When primary ES/pPNET affects central nervous system (CNS), which is rare, it is usually intraparenchymal located supratentorially or in the spinal cord.<sup>[2]</sup> An extraaxial/dural presentation of ES/pPNET mimicking meningioma is extremely rare. These tumors pose a diagnostic challenge to neurosurgeons. Intraparenchymal cerebral tumors may be misdiagnosed as central PNET (cPNET) or other primary CNS tumors and the dural tumors very closely mimic meningioma, clinically and radiologically.<sup>[1.3]</sup> An

This is an open access article distributed under the terms of the Creative Commons Attribution-NonCommercial-ShareAlike 3.0 License, which allows others to remix, tweak, and build upon the work non-commercially, as long as the author is credited and the new creations are licensed under the identical terms.

For reprints contact: reprints@medknow.com

How to cite this article: Kumar V, Singh A, Sharma V, Kumar M. Primary intracranial dural-based Ewing sarcoma/peripheral primitive neuroectodermal tumor mimicking a meningioma: A rare tumor with review of literature. Asian J Neurosurg 2017;12:351-7.

early and accurate diagnosis of ES/pPNET is required so that multimodality treatment approach can be adopted as early as possible to prevent distant metastases which occurs quite early in this tumor. As the tumor presents in young age, long-term survival remains a challenge in management of ES/pPNET patients. We report a case of intracranial ES/pPNET presenting as meningioma in a 22-year-old male with complains of seizure and unconsciousness, an unusual presentation.

#### **Case Report**

A 22-year-old male presented with a single episode of generalized tonic-clonic seizure followed by unconsciousness. On examination, Glasgow coma score was E1 V1 M5. Papilledema was present with right-sided hemiparesis. Patient had no previous history of headache, vomiting, unconsciousness, and focal neurological deficit. There was no significant drug history or family history. Contrast-enhanced computed tomography( CECT) showed an extraaxial relatively defined hyperdense mass lesion measuring about 7 cm  $\times$  4.8 cm  $\times$  8.8 cm in size in left frontal region with internal foci of coarse calcifications which showed heterogeneous contrast enhancement. Significant mass effect in the form of contralateral shift of lateral ventricle and subfalcine and uncal herniation was noted [Figure 1]. Features suggested possibility of meningioma. Immediate fronto-parietal craniectomy was done. Intraoperatively, the tumor was seen as a soft reddish highly vascularized mass attached to the dura eroding the overlying bone in few areas. Gross total resection of the tumor with the attached dura was done. Histopathological examination of the resected bone and attached soft tissue pieces showed a richly vascular tumor with small round cells arranged in lobules, sheets, and cords [Figure 2]. The tumor was composed of monotonous small, round to oval cells with regular nuclear outline, vesicular chromatin, and scant amount of clear to pale eosinophilic cytoplasm [Figure 3] Cytoplasmic vacuolation was also noted. Some tumor cells were larger with prominent nucleoli and irregular nuclear contour. Homer wright rosettes were not seen. The cytoplasm of the tumor cells was stained positive with periodic acid-Schiff's staining. Necrosis was seen in few areas. There was involvement of dura and bony erosion [Figure 4]. Tumor did not invade the brain parenchyma. Immunohistochemistry showed positivity for CD99 and nonspecific enolase (NSE) [Figure 5]. It was negative for CD31, CD20, CD3, and glial fibrillary acidic protein. It was diagnosed as ES/pPNET. Postoperatively, patient was observed in surgical intensive unit. He showed recovery from hemiparesis and remained free from any neurologic deficits. Extensive workup was done including CECT scans of the thorax, abdomen, and pelvis and a bone scan with technetium Tc-99 m, to search for extracranial primary sites or metastatic deposits, which were all negative. Final diagnosis was primary ES/pPNET of dura. Chemotherapy (CT) and radiotherapy (RT) were given. Patient has no complaints and he is under routine follow-up for past 7 months.

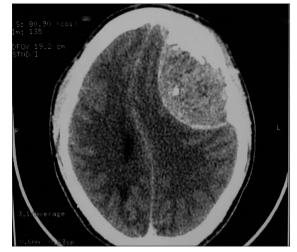

Figure 1: Axial CECT showing a relatively well-defined dural-based tumor showing contrast enhancement

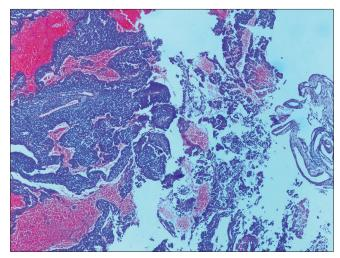

Figure 2: Photomicrograph showing a richly vascular small round cell tumor adjacent the dura (H and E, ×100)

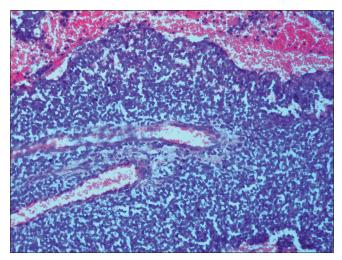

Figure 3: Photomicrograph showing tumor composed of sheets of uniform small round cells with scant cytoplasm an area of necrosis and several mitotic figures (H and E,  $\times$ 200)

## **Discussion and Review of Literature**

Primary intracranial ES/pPNET is a recently recognized entity of CNS PNET. There are <15 case reports of this entity in the literature.<sup>[4]</sup> A study conducted by Paulus et al. showed that out of total 2500 cases of brain tumors, only 9 were sarcomas. Of these, only one case was reported as ES.<sup>[5]</sup> A recent study by Krishnamani et al. showed that of 332 cases of ES diagnosed over an 11 years period, seven cases were of primary ES skull.<sup>[6]</sup> These tumors clinically present with signs of increased intracranial pressure, headache, vomiting, or with seizures and disturbances of consciousness. Motor deficit or uncommonly visual disturbances and endocrine abnormalities can occur depending on location. Ever since the first description of this tumor by Ewing as "diffuse endothelioma" controversy has persisted about the histogenesis of ES. The present case is discussed to clarify and stress upon two different aspects: First, the confusing terminology of ES, pPNEt, and cPNET and second is the unusual presentation of this tumor as a meningioma. ES and PNET are defined as round cell sarcomas showing varying degrees of neuroectodermal differentiation. The term "ES" is used for tumors with absent or limited neuroectodermal differentiation whereas "PNET" is employed for tumors demonstrating definite neuroectodermal features. "ES/pPNET"

best describes this overlapping entity. The cPNET is defined as an embryonal tumor composed of undifferentiated or poorly differentiated neuroepithelial cells displaying divergent differentiation along neuronal, astrocytic, muscular, or melanocytic lines occurring within any region of the CNS other than cerebellum.<sup>[7]</sup> This group includes CNS-PNET not otherwise specified (NOS), neuroblastoma, ganglioneuroblastoma, medulloepithelioma, ependymoblastoma, and embryonal tumor with abundant neutrophils and true rosette.

Both cPNETs and pPNETs are aggressive tumors, but they differ in their cell of origin. The cPNETs arise from a precursor cell of the subependymal matrix of the CNS or external granular layer of the cerebellum, pinealocytes, and subependymal cells of the ventricles whereas pPNETs derive from the neural crest located outside the CNS. Cases of pPNET in meninges of cranial vault and epidural space of the spinal canal have been reported.<sup>[8]</sup> It is clinically important to differentiate the two as their clinical presentation, treatment, and prognosis differ variably.

Table 1 shows the important differences of the two entities. Compared to cPNET, ES/pPNET is relatively well-circumscribed tumors with broad implantation on the dura which allows gross total resection of the lesion.<sup>[9]</sup> pPNETs remain largely

tumor				
Features	pPNET	CPNET		
Definition	Round cell sarcomas that show varying Degrees of neuroectodermal differentiation	Embryonal tumor composed of undifferentiated or poorly differentiated neuroepithelial cells with capacity for divergent differentiation along neuronal, astrocytic, muscularor melanocytic lines		
Cell of origin	Neural crest cells located outside CNS	Controversial, arise from primitive neuroepithelial cells, precursor cell of subependymal matix of CNS		
Age	About 80% patients are younger than 20 years, peak in second decade of life	4 weeks to 20 years, with a mean of 5.5 years		
Presentation	Spreading along meninges without a primary meningeal or parenchymal tumor, well-circumscribed dural mas	Largely localized to the CNS with rare metastases elsewhere. Usually not well-circumscribed		
Imaging	Iso- to hyper-intense lesions, contrast enhancing, osteolytic lesion with soft tissue component, Permeative or moth-eaten bone destruction	Iso-to hyper-dense lesion appears as solid masses or with cystic/ necrotic areas 50 and 70% of cPNET contain calcium		
Histomorphology	Variable morphology, uniform, small, round cells with round nuclei containing fine chromatin, scanty clear/eosinophilic cytoplasm, and indistinct cytoplasmic membranes, or larger tumor cells with prominent nucleoli, and PAS-positive cytoplasm. Homer Wright rosettes are sometimes present. Necrosis common	Poorly differentiated tumors are composed of cells with round regular nuclei while Well-differentiated show more clear neuronal features, with oval to elongated Nuclei, vesicular chromatin and nucleoli. Homer Wright rosettes are often found		
Immunohistochemistry	(+) CD99, synaptophysin, NSE, vimentin, S100, neurofilament	(+) synaptophysin, neurofilament, NeuN, GFAP, INI-1. Cerebral cases also show S100, NSE, Leu-7 expression		
Genetic abnormalities	90% cases show chromosomal translocation: t(11,22) (q24;q12) while about 10% show t(21;22) (q22;q12)	), Polysomies of chromosomes 2, 8 Isochromosome 17q Losses of chromosomes 6q, 9p, 10q, 16q; trisomy-1q		
Treatment	Systemic CT with doxorubicin, vincristine, and cyclophosphamide, alternating with ifosfamide and etoposide followed by RT	Intrathecal methotrexate followed by systemic CT with platinum agents, etoposide, lomustine, and vincristine followed by RT		
Long-term prognosis	More favorable prognosis Overall survival: 45-60%	Long-term survival uncommon Overall survival: 33%		

Table 1: Differences between peripheral primitive neuroectodermal tumor and central primitive neuroectodermal tumor

RT – Radiotherapy; CT – Chemotherapy; pPNET – Peripheral primitive neuroectodermal tumor; cPNET – Central primitive neuroectodermal tumor; NSE – Nonspecific enolase; CNS – Central nervous system; GFAP – Glial fibrillary acidic protein; PAS – Periodic acid-Schiff

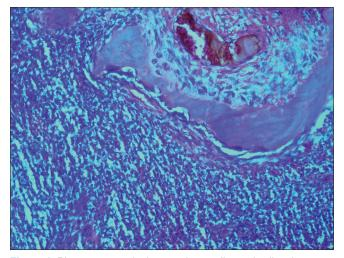

Figure 4: Photomicrograph showing the small round cells adjacent to the overlying bone (H and E, ×200)

localized to the CNS and rarely metastases elsewhere while cPNETs involve the cerebrospinal fluid in 10-30% of cases at the time of diagnosis. The present case also showed a localized tumor attached to dura and bone with no distant metastasis or CSF involvement. All these factors together with sensitivity to CT probably contribute for the relatively better prognosis of pPNET. The long-term disease-free survival is reported in ES/pPNET cases which is uncommon among patients with intracranial cPNET patient.<sup>[10]</sup> Recent advances have made the distinction between cPNET and pPNET more clear. Immunohistochemistry for CD99 (MIC-2 gene product) shows strong membranous positivity in 97% of ES/pPNET cases while cPNETs are reported to be negative for CD99. CD99 is also detected in other small, blue, round cell tumors such as neuroblastoma, lymphoma, and rhabdomyosarcomas where cells show cytoplasmic positivity. Neuroectodermal differentiation is seen by immunopositivity for NSE, synaptophysin, and electron microscopy showing the presence of neurosecretory granules and microtubules. The immunopositivity for CD99 confirmed the diagnosis in the present case. Ewing family of tumors is characterized by a recurrent t(11;22) (q24;q12) chromosomal translocation, detectable in approximately 85% cases and t(21;22) (q22;q12) translocation in the remaining 10–15% of cases.<sup>[7,11]</sup>

ES/pPNET is rarely arising as a primary dural-based neoplasm radiologically mimicking meningioma. The clinical features of these mimickers are further misleading, supporting a preoperative diagnosis of meningiomas as also seen in the present case. In general, patients with dural-based tumors do not present with a neurosurgical emergency. Neurological signs and symptoms usually arise when the tumor is large, compressing or invading the brain parenchyma.<sup>[12]</sup> Meningiomas are the most common dural-based tumor accounting for approximately 20–30% of all primary intracranial tumor. They are mostly benign

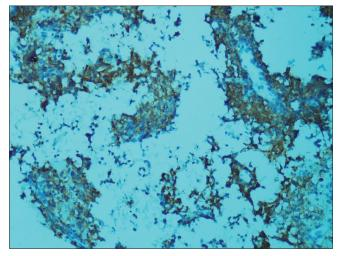

Figure 5: Tumor cells showing membranous expression of CD99 immunohistochemistry (×200)

cured by surgical resection alone. Only atypical meningioma or anaplastic meningioma with or without bony erosion may need further treatment. On the other hand, pPNET is a rare intracranial aggressive tumor which needs multimodality treatment combining surgery, CT, and RT. Distinction of both carries great prognostic and therapeutic significance and an incorrect diagnosis leads to undue delay in appropriate therapy under the mistaken impression of meningioma, causing deleterious effects on patient survival. Awareness of unusual presentations of ES/pPNET is important for early diagnosis of the tumor and having a high clinical suspicion for this infrequent tumor.<sup>[7,13]</sup> Even radiology may not help in such cases as both the tumors may present as well-defined dural masses showing contrast enhancement and can even show bony erosion.

Table 2 shows various cases of ES/pPNET presenting as extraaxial/dural-based masses reported in literature.

It is clearly seen that the tumor presents in a wide age range from 5 to 56 years. These are contrast enhancing masses. In most cases, gross total resection is possible and only in one tabulated case subtotal resection was done. Most cases of intracranial pPNET show a favorable prognosis without any extracranial metastates after complete surgical resection and CT. One case however showed an aggressive course with local recurrence and metastases. Review of literature reveals that pPNET shows two different patterns of meningeal involvement. First is a diffuse involvement of the cranial and spinal leptomeninges without any primary intraparenchymal or meningeal tumor. The second is as a localized dural-based mass, mimicking meningioma, as encountered in the present case. A number of other dural and leptomeningeal nonmeningothelial neoplasm may radiologically and clinically simulate meningioma besides pPNET. These include hemangiopericytoma, solitary fibrous tumor,

Reported by (year)	Age (years) /sex	Imaging: Site, nature	Treatment	Prognosis
Present case	22/male	Left frontal mass, contrast enhancing, well-circumscribed, dural-based mimicking meningioma	Surgical excision and CT	Disease free
Katayama <i>et al.</i> (1999) <sup>[14]</sup>	5/male	Large, enhancing. tentorial mass occupying middle and posterior foss	Surgical resection, CT with intrathecal amethotrexate	Disease-free at 7 years
Antunes <i>et al.</i> (2001) <sup>[15]</sup>	6/male	Mass in left frontal region showing cystic change, enhancing	Surgical resection and CT, RT recommended	Unknown
Pekala <i>et al.</i> (2006) <sup>[16]</sup>	8/female	Solid, enhancing, mass with broad tentorial attachment	Surgery	Unknown
Choudhury et al. (2011) <sup>[1]</sup>	11/female	Left temporo-parietal solid, enhancing mass Temporal bone destruction present	Surgical resection CT with vincristine, doxorubicin and cyclophosphamide, alternating with etoposide and ifosfamide and RT (56 Gy)	Disease-free at 36 weeks
Gupta <i>et al.</i> (2012) <sup>[17]</sup>	11/male	Well-defined lytic lesion in fronto-parietlal bone with a subgaleal and epidural component	Excision of left frontal tumor with reconstruction of skull	Followed up for 3 months, no symptoms
Dedeurwaerdere <i>et al</i> . (2002) <sup>[2]</sup>	17/male	Right frontal mass; dural-based, enhancing	Surgical resection CT with intrathecal methotrexate, carboplatin and VP16 and RT	Disease-free 8 years
Mobley <i>et al.</i> (2006) <sup>[18]</sup>	21/male	Meningioma-like dural-based mass in right occipital lobe, parafalcine region	Partial resection and "adjuvant therapy" unspecified Complete regression of disease not achieved	Recurrence treated with CT with cyclophosphamide and topotecan and RT
Tanboon <i>et al</i> . (2012) <sup>[19]</sup>	22/female	Mass arising from the dura over the right frontal convexity	Craniotomy with gross total excision of the tumor	Multiple extracranial metastases at 2 months. Died 6 months after surgery
Stechschulte <i>et al</i> . (1994) <sup>[20]</sup>	25/male	Temporal fossa, associated with a subdural hematoma secondary to trauma	Surgical resection, RT and CT with ifosfamide, adriamycin, cyclophosphamide, vincristine and dactinomycin	Disease-free at 19 months
Papotti <i>et al.</i> (1998) <sup>[21]</sup>	30/female	Right frontal dural-based masses presenting as a meningioma	Total surgical resection CT with adriamycin, vincristine, and cyclophosphamide	One local and one distant recurrence. Recurrence treated with RT (50 Gy). Died of disease after 10 years
D'Antonio <i>et al.</i> (2004) <sup>[22]</sup>	50/male	Dural-based mass over right temporal convexity	Surgical resection	Alive after 1 year
Mellai <i>et al.</i> (2010) <sup>[23]</sup>	56/female	Large cystic lesion adhered to the dura in right temporal region	Surgical resection no further adjuvant treatment	Disease-free after 18 months

# Table 2: Present and previous reported cases of Intracranial extraaxial Ewing sarcoma/peripheral primitive neuroectodermal tumor tumors

RT – Radiotherapy; CT – Chemotherapy

smooth muscle tumors (leiomyoma and leiomyosarcoma), epithelioid hemangioendothelioma, intradural chordoma, leptomeningeal medulloblastoma, melanocytic tumors, and hemangioblastoma.<sup>[24,25]</sup> Dural metastases from systemic cancer such as breast, prostate, and lung cancers can also mimic meningioma. Brain parenchyma is the most common site involved by tumor metastases, but dural compartment may also be affected in about 9–10% of all patients with systemic cancer.<sup>[26,27]</sup> Being aware can lead to early treatment. Immunohistochemistry for cytokeratins, vimentin, epithelial membrane antigen, CD45, endothelial markers CD31, CD34, and other specific markers for different metastatic tumor may help in differentiating these tumors.

There is no certain therapeutic protocol for management of patients with ES/pPNET affecting the CNS. However, studies show that a multimodality treatment approach is necessary and CT forms the backbone of treatment of localized ES. Surgical treatment is necessary to achieve diagnosis and decompression, which is usually followed by improvement of symptoms.[13,28,29] Our case involved a tumor presenting as a dural mass. This may have implications for survival as a well-circumscribed dural mass is more amenable to surgical resection than a tumor with extensive spread. Irrespective of the location, the primary surgical goal is to achieve total excision as this is an important factor for long-term survival. Removal of the involved bone is to be done.<sup>[8,30]</sup> The primary treatment consists of neoadjuvant systemic CT, with a combination of vincristine, doxorubicin, and cyclophosphamide, alternating with ifosfamide and etoposide, given for 12-24 weeks. This is followed by definitive local treatment of surgery or radiation, or surgery and postoperative radiation directed at the primary site. The treatment is completed with administering CT with a similar combination for a total of 36–49 weeks.<sup>[31,32]</sup> The multi-agent CT may also include adriamycin and actinomycin-D. Although

35

#### Kumar, et al.: Primary Ewing sarcoma/pPNET mimicking meningioma

these are commonly used for localized ES/pPNET, there is no standard regime for recurrent and metastatic disease, especially for intracranial ES/pPNET. Making the distinction between cPNETs and pPNETs is essential as already discussed. cPNETs are treated with intrathecal methotrexate as well as systemic CT, including platinum agents, etoposide, lomustine, and vincristine. The tumor, ES/pPNET is also radiosensitive and dose of 1.5–2 gy/days for 5 days/weeks is recommended followed by four drug CT regime. In contrast to pPNET, entire neuraxis radiation is used in children with cPNET. Isolated RT is indicated in inoperable cases.<sup>[12,33,34]</sup>

Because of the small number of patients, the prognosis of Es/pPNET is not clearly known. The largest series of primary cranial ES was reported by Desai *et al.* in 2000.<sup>[35]</sup> In this series, the 5 years survival was found to be more than 57%. Long-term survival (7.5 years) of 45–60% was noted for pPNET patients while cPNET patient survival was much shorter, with a 3 years survival of only 33% in one review which included 33 cases. Other studies showed 5 years survival of 77% in pPNET, compared with 44% in cPNET. However, a similar 5 years survival of 50–70% in pPNETs and cPNETs is seen in case of localized disease with similar treatment of adequate surgical resection followed by aggressive CT. Primary ES is reported to have a better prognosis as compared to ES elsewhere.<sup>[36-38]</sup>

#### **Conclusion**

This case comes as a reminder to neurosurgeons as well as radiologists and pathologists for careful consideration of rare tumors in the differential diagnosis of common tumors like meningioma. Awareness of this entity of ES/pPNET, its rare dural presentation, and differentiation from the more common cPNET is needed for appropriate patient management. Meningeal ES/pPNET has to be kept in mind in the differential diagnosis of meningeal tumors eroding bone.

#### **Financial support and sponsorship** Nil.

#### **Conflicts of interest**

There are no conflicts of interest.

### **References**

- 1. Choudhury KB, Sharma S, Kothari R, Majumder A. Primary extraosseous intracranial Ewing's sarcoma: Case report and literature review. Indian J Med Paediatr Oncol 2011;32:118-21.
- Dedeurwaerdere F, Giannini C, Sciot R, Rubin BP, Perilongo G, Borghi L, *et al.* Primary peripheral PNET/Ewing's sarcoma of the Dura: A clinicopathologic entity distinct from central PNET. Mod Pathol 2002;15:673-8.
- Choi HY, Kim YH, Kim JH, Kim IA, Choe G, Kim CY. Ewing's sarcoma/Peripheral primitive neuroectodermal tumor in the cerebellopontine angle: Diagnosis and treatment. J Korean Neurosurg Soc 2011;49:359-62.
- 4. Amita R, Sandhyamani S, Nair S, Kapilamoorthy TR. Intracranial Ewings sarcoma/peripheral primitive neuroectodermal tumor. Neurol

India 2014;62:432-3.

- Paulus W, Slowik F, Jellinger K. Primary intracranial sarcomas: Histopathological features of 19 cases. Histopathology 1991;18:395-402.
- Krishnamani K, Kumar TN, Gandhi LV, Raghunadharao D, Sadashivudu G, Megha U. Primary Ewing's sarcoma of the cranium: Case series and review of literature. J Cancer Res Ther 2014;10:377-80.
- Louis DN, Ohgaki H, Wiestler OD, Cavenee WK. WHO Classification of Tumours of the Central Nervous System. 4<sup>th</sup> ed. Lyon: IARC; 2007. p. 141-6.
- 8. Cole M, Parajuli S, Laske D, Goldstein L, Morrison T, Mukherjee A, *et al.* Peripheral primitive neuroectodermal tumor of the dura in a 51-year-old woman following intensive treatment for breast cancer. Am J Case Rep 2014;15:294-9.
- Schmidt D, Herrmann C, Jürgens H, Harms D. Malignant peripheral neuroectodermal tumor and its necessary distinction from Ewing's sarcoma. A report from the kiel pediatric tumor registry. Cancer 1991;68:2251-9.
- Antonelli M, Caltabiano R, Chiappetta C, Oliva MA, Giangaspero F, Lanzafame S. Primary peripheral PNET/Ewing's sarcoma arising in the meninges, confirmed by the presence of the rare translocation t(21;22) (q22;q12). Neuropathology 2011;31:549-55.
- 11. Sandberg AA, Bridge JA. Updates on cytogenetics and molecular genetics of bone and soft tissue tumors: Ewing sarcoma and peripheral primitive neuroectodermal tumors. Cancer Genet Cytogenet 2000;123:1-26.
- Gadani S, Mody RP, Solanki RN, Mahajan A. Primary Ewing sarcoma of skull vault in a child. Indian J Radiol Imaging 2003;13:303-5.
- Barresi V, Caffo M, Branca G, Caltabiano R, Tuccari G. Meningeal tumors histologically mimicking meningioma. Pathol Res Pract 2012;208:567-77.
- Katayama Y, Kimura S, Watanabe T, Yoshino A, Koshinaga M. Peripheral-type primitive neuroectodermal tumor arising in the tentorium. Case report. J Neurosurg 1999;90:141-4.
- Antunes NL, Lellouch-Tubiana A, Kalifa C, Delattre O, Pierre-Kahn A, Rosenblum MK. Intracranial Ewing sarcoma/'peripheral' primitive neuroectodermal tumor of dural origin with molecular genetic confirmation. J Neurooncol 2001;51:51-6.
- Pekala JS, Gururangan S, Provenzale JM, Mukundan S Jr. Central nervous system extraosseous Ewing sarcoma: Radiologic manifestations of this newly defined pathologic entity. AJNR Am J Neuroradiol 2006;27:580-3.
- Gupta A, Bansal S, Chaturvedi S. Primary Ewing's sarcoma of frontoparietal bone with major soft tissue extension: An unusual presentation and review of the literature. Case Rep Pathol 2012;2012:713836.
- Mobley BC, Roulston D, Shah GV, Bijwaard KE, McKeever PE. Peripheral primitive neuroectodermal tumor/Ewing's sarcoma of the craniospinal vault: Case reports and review. Hum Pathol 2006;37:845-53.
- Tanboon J, Sitthinamsuwan B, Paruang T, Marrano P, Thorner PS. Primary intracranial Ewing sarcoma with an unusually aggressive course: A case report and review of the literature. Neuropathology 2012;32:293-300.
- Stechschulte SU, Kepes JJ, Holladay FP, McKittrick RJ. Primary meningeal extraosseous Ewing's sarcoma: Case report. Neurosurgery 1994;35:143-7.
- Papotti M, Abbona G, Pagani A, Monga G, Bussolati G. Primitive neuroectodermal tumor of the meninges: An histological, immuno-histochemical, ultrastructural, and cytogenetic study. Endocr Pathol 1998;9:275-80.
- 22. D'Antonio A, Caleo A, Garcia JF, Marsilia GM, De Dominicis G, Boscaino A. Primary peripheral PNET/Ewing's sarcoma of the Dura with FISH analysis. Histopathology 2004;45:651-4.
- Mellai M, Caldera V, Comino A, Fortunato M, Bernucci C, Schiffer D. PNET/ESFT of the cranial vault: A case report. Clin Neuropathol 2010;29:372-7.
- 24. Kleinschmidt-DeMasters BK, Mierau GW, Sze CI, Breeze RE, Greffe B, Lillehei KO, *et al.* Unusual dural and skull-based mesenchymal neoplasms: A report of four cases. Hum Pathol 1998;29:240-5.

356

- Ali AE, Fazl M, Bilbao JM. Primary intracranial leiomyoma: A case report and literature review. Virchows Arch 2006;449:382-4.
- Nayak L, Abrey LE, Iwamoto FM. Intracranial dural metastases. Cancer 2009;115:1947-53.
- 27. Savage NM, Alleyne CH, Vender JR, Figueroa R, Zhang H, Samuel TA, et al. Dural-based metastatic carcinomas mimicking primary CNS neoplasia: Report of 7 cases emphasizing the role of timely surgery and accurate pathologic evaluation. Int J Clin Exp Pathol 2011;4:530-40.
- Furuno Y, Nishimura S, Kamiyama H, Numagami Y, Saito A, Kaimori M, et al. Intracranial peripheral-type primitive neuroectodermal tumor. Neurol Med Chir (Tokyo) 2008;48:72-6.
- Ludwig JA. Ewing sarcoma: Historical perspectives, current state-of-the-art, and opportunities for targeted therapy in the future. Curr Opin Oncol 2008;20:412-8.
- Bricha M, Jroundi L, Boujida N, El Hassani MR, Chakir N, Jiddane M. Primary Ewing sarcoma of the skull vault. J Radiol 2007;88:1899-901.
- Grier HE, Krailo MD, Tarbell NJ, Link MP, Fryer CJ, Pritchard DJ, et al. Addition of ifosfamide and etoposide to standard chemotherapy for Ewing's sarcoma and primitive neuroectodermal tumor of bone. N Engl J Med 2003;348:694-701.

- Hadfield MG, Quezado MM, Williams RL, Luo VY. Ewing's family of tumors involving structures related to the central nervous system: A review. Pediatr Dev Pathol 2000;3:203-10.
- Saeedinia S, Nouri M, Alimohammadi M, Moradi H, Amirjamshidi A. Primary spinal extradural Ewing's sarcoma (primitive neuroectodermal tumor): Report of a case and meta-analysis of the reported cases in the literature. Surg Neurol Int 2012;3:55.
- Thacker MM, Temple HT, Scully SP. Current treatment for Ewing's sarcoma. Expert Rev Anticancer Ther 2005;5:319-31.
- Desai KI, Nadkarni TD, Goel A, Muzumdar DP, Naresh KN, Nair CN. Primary Ewing's sarcoma of the cranium. Neurosurgery 2000;46:62-8.
- Cugati G, Singh M, Pande A, Symss NP, Chakravarthy VM, Ramamurthi R. Isolated skull base primary Ewing's sarcoma: An extremely rare location. J Cancer Res Ther 2013;9:741-2.
- Agrawal A, Dulani R, Mahadevan A, Vagaha SJ, Vagha J, Shankar SK. Primary Ewing's sarcoma of the frontal bone with intracranial extension. J Cancer Res Ther 2009;5:208-9.
- Bano S, Yadav SN, Garga UC. Case Report: Intracranial peripheral primitive neuroectodermal tumor – Ewing's sarcoma of Dura with transcalvarial-subgaleal extension: An unusual radiological presentation. Indian J Radiol Imaging 2009;19:305-7.