Check for updates

OPEN ACCESS

EDITED BY Holger Andreas Volk, University of Veterinary Medicine Hannover, Germany

REVIEWED BY Clare Rusbridge, University of Surrey, United Kingdom Sam Long, Veterinary Referral Hospital, Australia

*CORRESPONDENCE Jaclyn P. Holdsworth jholdsworth@livs.org

SPECIALTY SECTION

This article was submitted to Veterinary Neurology and Neurosurgery, a section of the journal Frontiers in Veterinary Science

RECEIVED 26 May 2022 ACCEPTED 08 August 2022 PUBLISHED 07 September 2022

CITATION

Holdsworth JP, Marino DJ, Loughin CA, Miller AD, Sackman JJ, Lesser ML and O'Donnell M (2022) Biopsy and histologic findings of the dura mater at the level of the foramen magnum in 121 CKCS with Chiari-like malformation. *Front. Vet. Sci.* 9:954092. doi: 10.3389/fvets.2022.954092

COPYRIGHT

© 2022 Holdsworth, Marino, Loughin, Miller, Sackman, Lesser and O'Donnell. This is an open-access article distributed under the terms of the Creative Commons Attribution License (CC BY). The use, distribution or

reproduction in other forums is permitted, provided the original author(s) and the copyright owner(s) are credited and that the original publication in this journal is cited, in accordance with accepted academic practice. No use, distribution or reproduction is permitted which does not comply with these terms.

Biopsy and histologic findings of the dura mater at the level of the foramen magnum in 121 CKCS with Chiari-like malformation

Jaclyn P. Holdsworth^{1*}, Dominic J. Marino¹, Catherine A. Loughin¹, Andrew D. Miller², Joseph J. Sackman¹, Martin L. Lesser³ and Marissa O'Donnell¹

¹Department of Surgery and the Canine Chiari Institute, Long Island Veterinary Specialists, Plainview, NY, United States, ²Biomedical Sciences, Section of Anatomic Pathology, College of Veterinary Medicine, Cornell University, Ithaca, NY, United States, ³Biostatistics Unit, Feinstein Institute for Medical Research, Northwell Health, New York, NY, United States

To describe histopathologic features found in dural biopsies of Cavalier King Charles Spaniels (CKCS) with Chiari-like malformation (CM) and identify any associations between age, duration of clinical signs, syrinx location or syringomyelia (SM, and quality of life (QOL). The medical records of 121 consecutive client owned CKCS with CM and SM, confirmed by whole body magnetic resonance imaging (MRI), that underwent foramen magnum decompression (FMD) with cranioplasty and durectomy with biopsy from 2006 to 2016 were retrospectively reviewed. Dural biopsies were submitted to a board-certified veterinary pathologist for histopathologic interpretation. The chi-square test was used to analyze associations between histologic findings and categorical variables. For continuous measures, the Kruskal-Wallis non-parametric test was used to compare distributions across pathology categories. A result was considered statistically significant at the p < 0.05level of significance. The mean age, duration of pre-surgical clinical signs, and pre-operative QOL (1-5 scale) were 44.27 months, 44.78 weeks, and 2.72, respectively. Syringomyelia was found in the cervical region only in 39 of 121 (32.23%) of dogs, in the cervical and thoracic region only in 17 of 121 (14.05%) of dogs, and in the cervical, thoracic, and lumbar region combined in 65 of 121 (53.72%) of dogs. Sixty-six of one hundred twenty-one (54.55%) dural biopsy specimens had histopathology changes; fifty-five (45.45%) did not. Forty-three of one hundred twenty-one (35.54%) dural biopsy specimens had osseous metaplasia, 16 of 121 (13.22%) had evidence of fibrosis, 4 of 121 (3.31%) had arachnoid hyperplasia, and 3 of 121 (2.48%) had evidence of mineralization. Most dogs with CM were found to have histopathologic changes in the dura at the time of FMD cranioplasty was performed. These dural changes can be observed in dogs experiencing clinical signs for a time period as short as 4 weeks prior to presentation. The histopathologic changes were not associated with age, breed, duration of clinical signs, the location of syringomyelia or QOL. The influence of histopathologic changes on long-term prognosis in dogs without dural decompression is unknown since all dogs in this study had dural resection.

KEYWORDS

dural biopsy, dura histopathology, Chiari-like malformation, syringomyelia, foramen magnum decompression

Introduction

Chiari-like malformation (CM) has been described in small breed dogs and is especially common among Cavalier King Charles Spaniels (CKCS) (1–7). Most dogs with CM have syringomyelia (SM) present on imaging at the time of diagnosis (8–19). Syringomyelia is viewed as a secondary condition, thought to evolve from alteration in cerebrospinal fluid (CSF) flow secondary to chronic malformation at the foramen magnum (10–12) and brachycephaly. Presenting clinical signs of CM with or without SM, include excessive scratching of the head and neck, air scratching, cervical guarding and pain, and sometimes vestibulocerebellar dysfunction (1, 15, 18, 20–24).

In addition to osseous compression, thickening of the dura mater at the craniocervical region has been reported in human Chiari I malformation (CM-I) (25-29) and in both CKCS and non-CKCS breeds (1, 30). Removal of the outer layer of the dura mater (also termed the "dural band") or duraplasty has been reported as an adjunctive decompression technique for human patients with CM-I. Additionally, there have been several studies describing boney decompression alone vs. boney decompression with duraplasty (26, 31-38). Boney decompression with duraplasty has been associated with a significant reduction in the volume of syrinxes with subsequent improvement of neurologic clinical signs in the human patient (36). FMD with concurrent cranioplasty and full-thickness removal of the dura called "durectomy" has been reported as a method of decompression in dogs with CM; with most dogs improving clinically with an overall improvement in QOL score (1).

Although thickening of the dura mater in humans with CM-I has been described, there are only three papers in the human literature discussing the histopathologic changes seen in the dura mater (27, 39, 40). Gross dural thickening has been described in dogs with CM (15, 20, 30), but no reports of histopathologic findings have been described in the veterinary literature.

The purpose of this study is to describe the histopathologic changes of surgically resected dura in dogs with CM and to report any association between age, the location of syringomyelia, the duration of clinical signs prior to surgical intervention, and the quality of life (QOL) pre-operatively. We hypothesized that dogs with increased age, increased duration of clinical signs, and the presence of a syrinx in the cervical, thoracic, and lumbar regions combined will be associated with more severe histopathologic changes.

Materials and methods

Patient population

One hundred twenty-one consecutive client-owned CKCS from 2006 to 2016 with CM and SM confirmed by whole body MRI that underwent FMD with cranioplasty and durectomy (41) were included in the study. Dogs were diagnosed with CM if both of the following criteria were evident on midsagittal MRI: the caudal aspect of the cerebellum was compressed by the occipital bone and there was elimination of the dorsal subarachnoid space at the craniocervical junction (42). Informed written consent was obtained from all owners of the animals in this study. Dogs with other known craniocervical junction abnormalities were excluded from the current study.

The medical records were retrospectively reviewed. Age, sex, duration of pre-surgical clinical signs, pre-operative QOL, the location of a syrinx, and dura mater histopathology were recorded for all patients.

Preoperative quality of life

Prior to surgery owners were asked to complete a QOL questionnaire. This questionnaire and its components were used in a prior study published in 2007 (1). Questions related to the pet's quality of life before surgery using a scoring system from 1 to 5. The scoring system was as follows; 1 = extremely poor, considering euthanasia; 2 = poor, somewhat manageable with medical therapy; 3 = fair - does well overall; 4 = good-minor signs of disease [e.g., occasional scratching, occasionally appears painful]; 5 = excellent-minimal signs of disease [e.g., rarely scratches or appears painful]). The questionnaire also had owners report the level of disease progression prior to pursuing surgical intervention. Progression was categorized as follows: rapidly progressing (i.e., worsening

weekly); progressing moderately (i.e., worsening monthly); slowly progressing (i.e., worsening about every 6 months); static/non-progressive (pursued surgery to prevent progression); or improved with medical therapy (pursued surgery to prevent progression) (1).

Anesthetic protocol

Anesthesia entailed premedication with hydromorphone (0.1 mg/kg subcutaneously) and with atropine (0.02–0.04 mg/kg subcutaneously). Induction was performed with propofol (3–6 mg/kg intravenously), and maintenance with isoflurane in oxygen. Methyl-Prednisolone sodium succinate (30 mg/kg intravenously) and Mannitol (0.5 g/kg intravenously over 10–15 min) were also administered at the time of induction of general anesthesia. Cefazolin (22 mg/kg intravenously) was

administered at the onset of surgery, and every 2 h during the surgical procedure until its completion (1).

Surgery-FMD with cranioplasty

As previously described (42), a dorsal midline approach to the caudal occipital region was performed. A FMD with C1 dorsal laminectomy was performed using a combination of high-speed pneumatic drill and rongeurs. The rostral extent of the boney decompression was midway between the occipital protuberance and the dorsal aspect of the foramen magnum. The caudal aspect of the boney decompression includes a portion of the dorsal arch of C1 between each of the lateral vertebral foramen from the most cranial and caudal extent including the insertion of the dorsal atlanto-axial ligament. No cervical instability was noted; therefore, no additional stabilization was

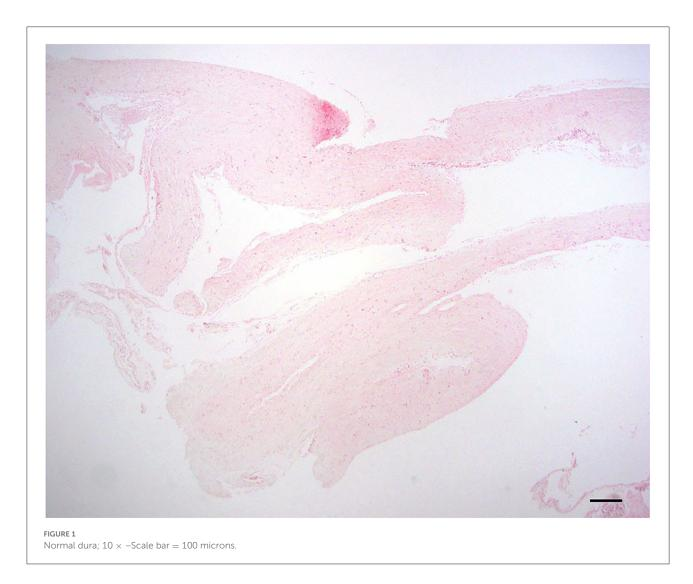

03

necessary. The lateral limits of the boney decompression were the lateral foramina of the C1 and each atlanto-occipital joint (42, 43). A full thickness durectomy was performed along the aforementioned borders of the boney decompression using a blunt hook nerve root retractor and number 11 blade. The full thickness dural sample were submitted for histopathologic review. Any arachnoid veils or adhesions present between the caudal part of the cerebellar vermis and the dorsal part of the brainstem were broken down via a small blunt-tipped nerve root retractor. A cranioplasty was performed utilizing a titanium mesh covered by a thin layer of polymethylmethacrylate, anchored on 5 titanium screws placed around the widened foramen magnum. A fat graft was placed over the caudal part of C1 (between the caudal part of the cranioplasty/mesh and the cranial part of C2) (42). The incision was closed routinely in three layers. Samples of dura were placed in 10% neutral buffered formalin and submitted for histopathologic interpretation by a board-certified veterinary pathologist. Samples were trimmed and paraffin embedded. Five micrometer sections cut with a microtome were transferred to slides and stained with hematoxylin and eosin (H and E). All dogs included in this study had surgery performed at Long Island Veterinary Specialists by a neurosurgical team led by one of the authors (DM).

Histopathologic classifications

All surgically resected dural samples were evaluated and interpreted by the same board-certified veterinary pathologist (ADM). Five classification groups were established based on the major histologic change noted in the surgically resected dural samples (no evidence of inflammation or neoplasia, arachnothelial hyperplasia, dural fibrosis, dural mineralization, and dural osseous metaplasia). Distinct descriptions of each dural classification are as follows:

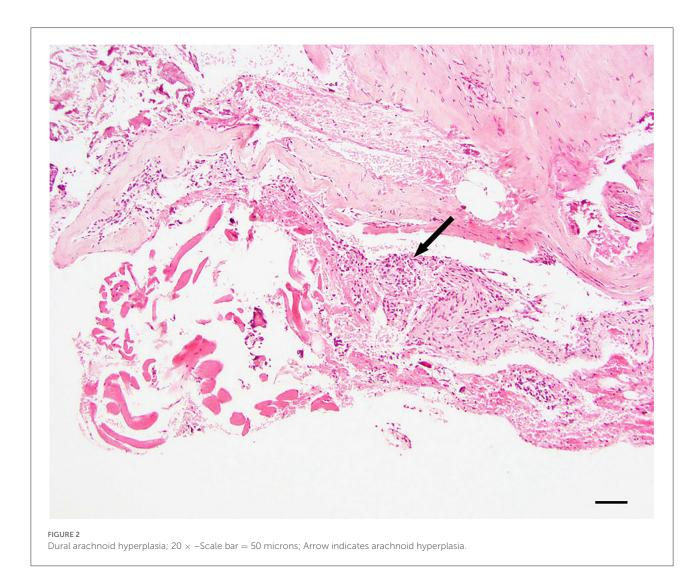

04

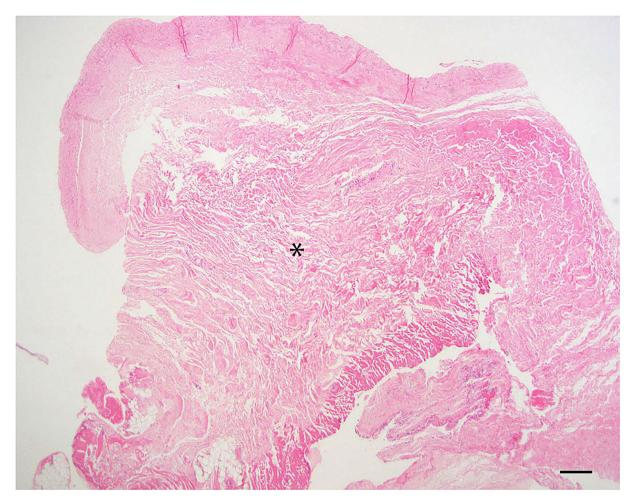

FIGURE 3

Dural fibrosis; $20 \times -$ Scale bar = 50 microns; Asterisk indicates area of fibrosis.

No evidence of inflammation or neoplasia

Examined sections of dura mater showed no evidence of inflammation or neoplasia. The samples consisted of normal dense, parallel streams of cellular collagen with small amounts of fibrofatty connective tissue (Figure 1).

Arachnothelial hyperplasia

Dura samples examined showed multiple foci of hyperplastic arachnoid cells lining the inner surface of the dura (Figure 2).

Dural fibrosis

Dura samples examined showed thickened by hyalinized collagenous tissue of low cellularity within the specimen. The normal thickness of the dura has been distorted due to a moderate expansion of fibrous connective tissue (Figure 3).

Dural mineralization

Dural mineralization is defined as mild to moderate, multifocal mineralized, and basophilic material within the dura mater. Collagen fibers are usually degenerative and still have some level of inflammation present (Figure 4).

Dural osseous metaplasia

Dural ossification is defined as foci of osseous metaplasia embedded within the normal connective tissue of the dura mater (Figure 5).

Control specimens

Twelve necropsy samples of dogs who died of causes unrelated to CM were obtained from the Cornell Diagnostic Laboratory from August of 2021 through May of 2022. Of

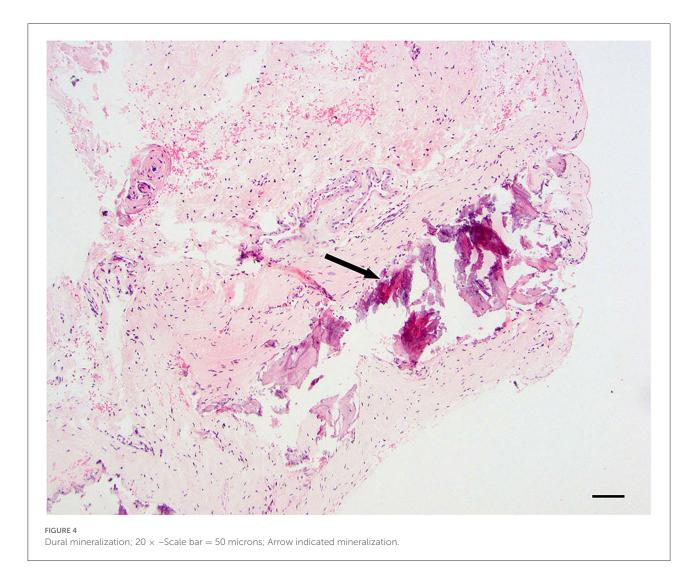

those twelve samples, ten were used to keep the mean age of the control group comparable to that of the group with CM. The average age of the control specimens were 42 months old with a range from 10 to 132 months. All dural samples collected from unaffected dogs were evaluated and interpreted by the same board-certified veterinary pathologist as the previous surgically resected dural samples (ADM). All samples were characterized by a uniform thickness of dural collagen that blended with adjacent, extradural skeletal muscle, adipose, and other soft tissue. Foci of osseous or chondroid metaplasia were not recognized in control samples (Figure 6). Comparably to the samples classified as "no evidence of inflammation or neoplasia," evidence of haphazard collagen deposition in the dura or excess fibrosis was not observed. In addition to control samples, routine histopathology of the normal canine dura has also been previously described in veterinary literature and texts (44-46). See Table 1 for signalment and cause of death for the ten control dural samples.

Statistical analysis

The chi-square test was used to analyze associations between histologic diagnosis and categorical variables. For continuous measures, the Kruskal–Wallis non-parametric test was used to compare distributions across pathology categories. Since only four dogs had arachnothelial hyperplasia and three dogs had mineralization, the former category was combined with fibrosis and the latter with osseous metaplasia to form a "collapsed" diagnosis. Based on the unbiased selection of control samples, a Fisher's exact test was performed to compare the prevalence of significant pathology in dogs with CM vs. control dogs. A

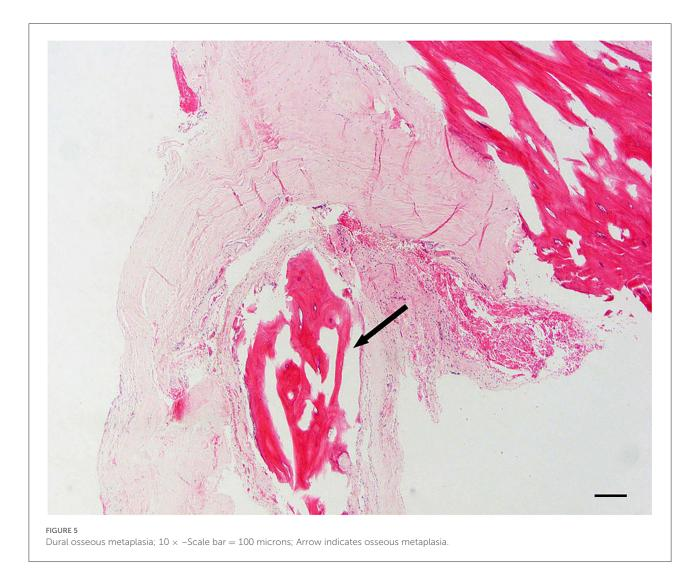

result was considered statistically significant at the p < 0.05 level of significance.

Results

Overall prevalence

There were sixty-nine (57.02%) women and fifty-two (42.98%) men. The mean age, duration of pre-surgical clinical signs, and pre-operative QOL were 44.27 months (range 6–132 months), 44.78 weeks, and 2.72 (1–5 scale), respectively. Syringomyelia was found in the cervical region only in 39 of 121 (32.23%) of dogs, in the cervical and thoracic region only in 17 of 121 (14.05%) of dogs, and in the cervical, thoracic, and lumbar region combined in 65 of 121 (53.72%) of dogs. Sixty-six of one hundred twenty-one (54.55%) dural biopsy specimens had histopathology changes; 55 (45.45%) did not. Forty-three of one hundred twenty-one (35.54%) dural biopsy specimens had

osseous metaplasia, 16 of 121 (13.22%) had evidence of fibrosis, 4 of 121 (3.31%) had arachnoid hyperplasia, and 3 of 121 (2.48%) had evidence of mineralization.

See Table 2 for a summary of each dural change.

Histopathologic classifications

No evidence of inflammation or neoplasia

There were 55 of 121 (45.45%) specimens that had no significant findings on dura histopathology. There were 30 of 55 (54.55%) women and 25 of 55 (45.45%) men. The mean age, duration of pre-surgical clinical signs, pre-operative QOL and were 42.45 months, 42.30 weeks, and 2.71 (1–5 scale), respectively. Fifty-five dogs with syringomyelia had normal dura on histology in the following distribution: [cervical region = 15/55 (27.27%), cervical and thoracic region = 10/55 (18.18%), cervical, thoracic & lumbar region = 30/55

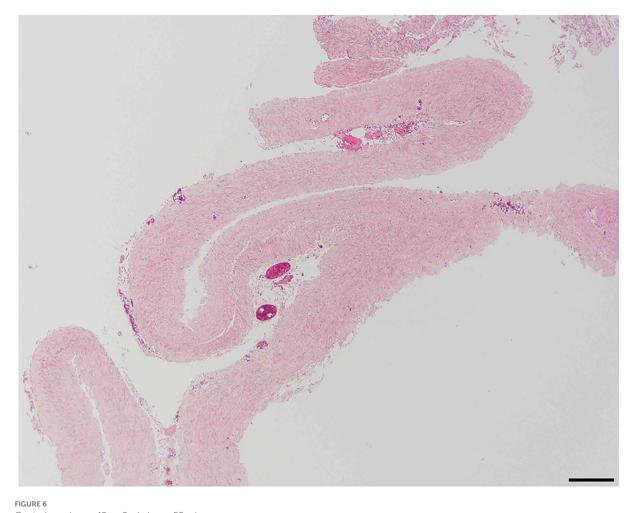

Control specimen; $40 \times$ -Scale bar = 50 microns.

| TABLE 1 Ten control dural biopsy specimens of dogs that died of causes unrelated to Chiari-lik | like malformation (CM). |
|--|-------------------------|
|--|-------------------------|

| Patient | Age | Weight (kg) | Breed | Sex | Cause of death |
|---------|--------------|-------------|----------------------|----------------|---|
| 1 | 2-year-old | 14.3 kg | Pembroke Welsh Corgi | Castrated male | Multicentric peripheral neuroblastoma |
| 2 | 1.5-year-old | 10.3 kg | Beagle | Male Intact | Acute hemorrhagic gastroenteritis |
| 3 | 1-year-old | 9.3 kg | Goldendoodle | Spayed Female | Systemic inflammatory response syndrome |
| 4 | 5-year-old | 8.1 kg | French Bulldog | Spayed Female | Brachycephalic airway syndrome |
| 5 | 11-year-old | 15.7 kg | Beagle | Castrated male | Open (no neurologic disease) |
| 6 | 10-month-old | 22.1 kg | English Bulldog | Intact Male | Open (no neurologic disease) |
| 7 | 7-year-old | 7.4 kg | Mixed breed | Castrated male | Left ventricular cardiomegaly and heart failure |
| 8 | 11-month-old | 31.8 kg | Pitbull terrier | Intact male | Parvovirus |
| 9 | 10-month-old | 33 kg | Labrador Retriever | Intact male | Open (no neurologic disease) |
| 10 | 5-year-old | 25 kg | Basset Hound | Castrated male | Hemopericardium secondary to chemodectoma |

(54.55%)]. Normal dural findings were not associated with age, sex, duration of pre-surgical clinical signs, or pre-operative QOL score.

Arachnothelial hyperplasia

There were four of one hundred twenty-one specimens (3.30%) that had evidence of arachnothelial hyperplasia on dura

| Diagnosis | n (%) | Age at surgery (months) mean ± SD | Duration of pre-surgery clinical signs (weeks) median (range) | Pre-op QOL (1-5 scale) median (range) |
|------------------------------|----------|---|---|---|
| No inflammation or neoplasia | 55 | 42.5 ± 24.9 | 13 (1-312) | 3 (1-4) |
| | (45.45%) | | | |
| Osseous metaplasia | 43 | 42.2 ± 30.7 | 26 (1-339) | 3 (1-4) |
| | (35.54%) | | | |
| Fibrosis | 16 | 57.1 ± 25.2 | 20 (1-312) | 3 (1-4) |
| | (13.22%) | | | |
| Arachnoid hyperplasia | 4 | 66.0 ± 34.4 | 21 (2–104) | 3 (2-3) |
| | (3.31%) | | | |
| Mineralization | 3 | 9.0 ± 6.1 | 7 (3–9) | 3 (2-3) |
| | (2.48%) | | | |

TABLE 2 Histological diagnosis of dura in 121 dogs with surgically corrected CM.

histopathology. There were two (50%) women and two (50%) men. The mean age, duration of pre-surgical clinical signs, pre-operative QOL and were 66.00 months, 36.84 weeks, and 2.75 (1–5 scale), respectively. Four dogs who had arachnothelial hyperplasia on histology were also noted to have syringomyelia in the following distribution: [cervical region = 1/4 (25%), cervical and thoracic region = 1/4(25%), cervical, thoracic & lumbar region = 2/4 (50%)].

Dural fibrosis

There were 16 of 121 (13.22%) specimens that had evidence of fibrosis on dura histopathology. There were nine (56.25%) women and seven (43.75%) men. The mean age, duration of pre-surgical clinical signs, pre-operative QOL and were 57.13 months, 50.00 weeks, and 2.64 (1–5 scale), respectively. Sixteen dogs with dural fibrosis on histology were also noted to have syringomyelia in the following distribution: [cervical region = 4/16 (25.00%), cervical and thoracic region = 3/16 (18.75%), cervical, thoracic & lumbar region = 9/16 (56.25%)]. Fibrosis was not associated age, sex, duration of pre-surgical clinical signs, or pre-operative QOL score.

Dural mineralization

There were 3 of 121 (2.48%) specimens that had evidence of mineralization on dura histopathology. There were two (66.67%) females and one (33.33%) male. The mean age, duration of pre-surgical clinical signs, pre-operative quality of life and were 9.00 months, 6.15 weeks, and 2.67 (1–5 scale) respectively. Three dogs who had dural mineralization on histology were also noted to have syringomyelia in the following distribution: [cervical region = 1/3 (33.33%), cervical and thoracic region = 1/3 (33.33%), cervical, thoracic & lumbar region = 1/3 (33.33%)].

Dural osseous metaplasia

There were 43 of 121 (35.53%) specimens that had evidence of osseous metaplasia on dura histopathology. There were 26 (60.47%) females and 17 (39.53%) males. The mean age, duration of pre-surgical clinical signs, pre-operative quality of life and were 42.24 months, 49.45 weeks, and 2.77 (1-5 scale), respectively. Forty-three dogs that had dural osseous metaplasia on histology were also noted to have syringomyelia in the following distribution: [cervical region = 18/43 (41.86%), cervical and thoracic region = 2/43 (4.65%), cervical, thoracic & lumbar region = 23/43 (53.48%)]. Osseous metaplasia with was not associated with age, sex, duration of pre-surgical clinical signs, or pre-operative QOL.

Control specimens

Sixty-six of one hundred twenty-one (54.55%) dural biopsy specimens had histopathology changes in dogs with CM; 55 (45.45%) did not. Zero of 10 dogs in the control samples (0%) had histopathology changes. The *p*-value for this result is <0.0006.

Location of syrinx

Syrinx location relative to histopathologic classifications is summarized in Table 3.

Discussion

To the authors' knowledge, this is the first study to describe dural histopathologic changes at the craniocervical junction in CKCS with CM. In this study, we found that dural histopathology could be classified into five categories based on the predominant histopathological feature (i.e., normal dura,

| Syrnix location | Histopathologic diagnosis | | | | | |
|--------------------|--|--------------------------|----------|----------------|-----------------------|-------|
| | No evidence of inflammation or neoplasia | Arachnoid hyperplasia | Fibrosis | Mineralization | Osseous metaplasia | Total |
| Cervical | 15 | 1 | 4 | 1 | 18 | 39 |
| Cervical and | 10 | 1 | 3 | 1 | 2 | 17 |
| thoracic | | | | | | |
| Cervical and | 30 | 2 | 9 | 1 | 23 | 65 |
| thoracic and | | | | | | |
| lumbar | | | | | | |
| Total | 55 | 4 | 16 | 3 | 43 | 121 |

 TABLE 3 Histological diagnosis of dura in 121 dogs and associated syrinx location.

Bold number indicates total number of study dogs.

arachnothelial hyperplasia, fibrosis, mineralization, and osseous metaplasia). We found pathology in dura in slightly more than half of dogs that underwent a FMD with cranioplasty and durectomy for CM. Of particular interest, dural changes were observed in dogs with only 4 weeks of pre-surgical clinical signs as noted by the owners at presentation.

According to some, disturbances in normal CSF flow, including the formation of high velocity jets, at the craniocervical junction have been reported in human and veterinary patients may be the cause of the dural changes observed due to physical insult to the surrounding tissues (47-50). The phenomenon called the Venturi effect has been proposed to be involved in syrinx formation. The Venturi effect is based on the phenomenon of a jet of cerebrospinal fluid flowing from higher to lower velocity leading to the spinal cord substance being pulled in an outward direction, facilitating the accumulation of fluid in the syrinx cavity. The Venturi effect has been theorized to be responsible for the formation of syringomyelia in veterinary patients (12, 51). Others note that the pathophysiology may be related to nervous system pistoning into the foramen magnum causing secondary changes in pressure and overall dural compliance (18, 23, 52). The consequence of histologic changes as it relates to CSF flow is unknown at this time, but changes in tissue pliability may impact the movement of CSF. Future biomechanical studies evaluating dural compliance should be considered.

Age at the time of decompression was not found to be associated with the various changes observed on histopathology. Although age matching of the control samples was not performed due to the retrospective nature of this study, the average age of the control specimen group was comparable to those of dogs with CM in the current study (mean = 42 months for controls; mean = 44.27 for dogs with CM). The presumption that older dogs may have more chronic changes was not supported in the study. This may depend on the age of manifestation of coning, decompensation of herniation, vascular compromise, and/or syrinx formation, however, the small sample size in some of the classifications may have had an impact on statistical analysis.

The syrinx location is consistent with the author's observations in over 350 dogs with CM. Others have reported similar findings (12, 22, 53–57). The presumption that dogs with more distant syringomyelia (involving cervical, thoracic, and lumbar regions) may have more chronic histopathological changes was not supported in the study; however, the small sample size in some of the classifications may have had an impact on statistical analysis.

Pre-operative QOL score was not found to be associated with any of the previously mentioned histopathologic changes. The severity of clinical signs, namely pain and phantom scratching, has been attributed to asymmetrical dorsal horn involvement and brachycephaly (22, 23, 58–60), while neck pain may be directly related to the constriction at the craniocervical junction (61, 62). The presumption that dogs with more pain and, therefore, a lower QOL score may have more constriction at the cervicomedullary junction due to more significant changes in the dura in the cervicomedullary junction was not supported in the study; however, the small sample size in some of the classifications may have had an impact on statistical analysis.

The authors found no reports of histopathologic findings of full-thickness dura mater in human patients with Chiari malformation having FMD. One study evaluated histopathology of the outer layer of the dura (inner layer and subdural space remain intact) in CM-I patients with SM and compared them to control autopsy specimens (39). The thickness of the resected dural bands varied from 3–5 mm, which was noted to be three to five times thicker than that of an autopsy specimen. The histopathologic examination focused on the regularity of the collagen arrangements within the dura. Sections of dura examined from CM-I patients with SM showed an irregular collagen pattern and showed degenerative changes such as hyalinosis, calcification, and/or ossification. All eight specimens were noted to have irregular collagen arrangements and hyalinosis. One specimen had evidence of calcification only, three showed ossification only, and four showed both calcification and ossification. There were no calcification or ossification noted in any of the control autopsy specimens (39). Because of the nature of how the dura samples in the current study were harvested and processed, fiber orientation examination in transverse and longitudinal sections was not possible, making this a limitation of the current data. Nakamura et al. concluded that the thickened dura observed on histopathologic examination seemed to be due to a chronic state and presumed this to be a sequela of dissociation in CSF pressure between the cranial cavity and spinal cord with increased pressure at the craniocervical junction.

The previous studies in dogs with CM have proposed that the concurrent diagnosis of syringomyelia occurs from altered CSF flow at the level of the foramen magnum (8, 12, 30). The objective of surgery in both human and veterinary medicine is the restoration of normal CSF flow, by decompression which includes the removal of bone and in the opinion of some, the dura. There remains significant debate regarding the merits of osseous decompression alone (leaving the dura intact) vs. osseous and soft tissue decompression (removing the outer layer of the dura and performing a duraplasty) vs. osseous decompression and soft tissue decompression (full thickness durotomy and addressing arachnoid pathology) (26, 31-34). Meningeal pathology has been suspected to play a role in the pathophysiology of CM-I and subsequent syrinx formation in humans (63-65). Tubbs et al. were the first to report arachnoid pathology, also termed arachnoid veils and/or adhesions, at the foramen Magendie in humans. The finding of arachnoid pathology was significantly more common in CM-1 patients with SM than in those without.

Although we note the majority of dogs had dural pathology present at the time of decompression, we do not yet know the significance of this pathology as it relates to the development of SM. Since dogs do not have a foramen Magendie, and this area is normally "sealed" by the velum, it is uncertain whether the aforementioned findings are relevant. All dogs with CM at our practice undergo a full thickness durectomy at the time of surgery, making it difficult to assess the effectiveness of leaving the dura intact (control group of dogs with osseous decompression only, without durectomy). We do not know the implications of leaving the dura intact or what the previously described histopathologic changes have on clinical outcomes.

Limitations of the study

Attributable to the nature of how samples were harvested and processed, fiber orientation examination in transverse and longitudinal sections was not possible and considered a limitation of the samples evaluated in this study. Future and more advanced prospective studies should include marking the rostral and caudal boundaries of the durectomy for orientation purposes, developing specialized stains for collagen subtypes, elastic fibers and reticulin, and to consider the use of polarized light microscopy for further sample evaluation. Our QOL scores are subjective and pre-operative owner assessments of the patient are considered a limitation of the current retrospective study. Future studies could use a more detailed and specific pain scoring system (66).

Conclusions

Varying classifications of dural and histopathology were observed in a majority of CKCS with CM having FMD with cranioplasty. These dural changes can be observed in dogs with only 4 weeks of pre-surgical clinical signs. No association was found between the different histopathologic classifications and age, duration of clinical signs, syrinx location, and the QOL before surgery. Dural changes at craniocervical junction have been insufficiently investigated in CM-affected dogs despite the high prevalence in CKCS and a plethora of published studies that suggest meningeal structural abnormalities based on imaging findings. Future studies evaluating CSF flow before and after decompression, as well as biomechanical testing of abnormal resected dura could be performed in order to assess structural compliance of the dura and if the dura plays a role in altering CSF flow at the level of the foramen magnum. Evaluation of the degree and severity of pre- and post-operative neurological clinical signs and MRI changes in comparison to dura histopathologic changes should also be considered.

Data availability statement

The original contributions presented in the study are included in the article/supplementary material, further inquiries can be directed to the corresponding author.

Ethics statement

The animal study was reviewed and approved by Long Island Veterinary Specialists Ethics Committee. Written informed consent was obtained from the owners for the participation of their animals in this study.

Author contributions

JH, DM, and CL were the major contributors to the writing of the manuscript. JS, MO'D, and ML contributed the statistical

analysis of all histopathologic data in the manuscript. AM reviewed all the histopathologic specimens. All authors read and approved the final manuscript.

Acknowledgments

The authors would like to acknowledge Dorothy J. Poppe for her contribution of numerous reference articles.

Conflict of interest

The authors declare that the research was conducted in the absence of any commercial or financial relationships that could be construed as a potential conflict of interest.

Publisher's note

All claims expressed in this article are solely those of the authors and do not necessarily represent those of their affiliated organizations, or those of the publisher, the editors and the reviewers. Any product that may be evaluated in this article, or claim that may be made by its manufacturer, is not guaranteed or endorsed by the publisher.

References

1. Dewey CW, Marino DJ, Bailey KS, Loughin CA, Barone G, Bolognese P, et al. Foramen magnum decompression with cranioplasty for treatment of caudal occipital malformation syndrome in dogs. *Vet Surg.* (2007) 36:406–15. doi: 10.1111/j.1532-950X.2007.00286.x

2. Dewey CW, Marino DJ, Loughin CA. Craniocervical junction abnormalities in dogs. NZ Vet J. (2013) 61:202–11. doi: 10.1080/00480169.2013.773851

3. Cerda-Gonzalez S, Dewey CW. Congenital diseases of the craniocervical junction in the dog. *Vet Clin North Am Small Anim Pract.* (2010) 40:121-41. doi: 10.1016/j.cvsm.2009.10.001

4. Rusbridge C. Neurological diseases of the Cavalier King Charles spaniel. J Small Anim Pract. (2005) 46:265–72. doi: 10.1111/j.1748-5827.2005.tb00319.x

5. Lu D, Lamb CR, Pfeiffer DU, Targett MP. Neurological signs and results of magnetic resonance imaging in 40 cavalier King Charles spaniels with Chiari type 1-like malformations. *Vet Rec.* (2003) 153:260–3. doi: 10.1136/vr.153.9.260

6. Dewey CW, Berg JM, Stefanacci JD, Barone G, Marino DJ. Caudal occipital malformation syndrome in dogs. *Compendium on Continuing Education for the Practising Veterinarian-North American Edition*. (2004) 26:886–96.

7. Rusbridge C. New considerations about Chiari-like malformation, syringomyelia and their management. *In Pract.* (2020) 42:252-67. doi: 10.1136/inp.m1869

8. Marino D, Loughin C, Dewey C, Marino L. Morphometric features of the craniocervical junction region in dogs with suspected Chiari-like malformation determined by combined use of magnetic resonance imaging and computed tomography. *AJVR*. (2012) 73:105–11. doi: 10.2460/ajvr.73.1.105

9. Rusbridge C, MacSweeny JE, Davies JV, Chandler K, Fitzmaurice SN, Dennis R, et al. Syringohydromyelia in Cavalier King Charles spaniels. J Am Anim Hosp Assoc. (2000) 36:34–41. doi: 10.5326/15473317-36-1-34

10. Bagley RS, Gavin PR, Silver GM, Moore MP, Kippenes H, Connors R. Syringomyelia and hydromyelia in dogs and cats. *Compend Contin Educ Pract Vet.* (2000) 22:471–9.

11. Churcher RK, Child G. Chiari 1/syringomyelia complex in a King Charles Spaniel. *Aust Vet J.* (2000) 78:92–5. doi: 10.1111/j.1751-0813.2000.tb10530.x

12. Rusbridge C, Greitz D, Iskandar BJ. Syringomyelia: current concepts in pathogenesis, diagnosis, and treatment. *J Vet Intern Med.* (2006) 20:469–79. doi: 10.1111/j.1939-1676.2006.tb02884.x

13. Rusbridge C. Canine syringomyelia: a painful problem in man's best friend. *Br J Neurosurg.* (2007) 21:468–9.

14. Cappello R, Rusbridge C. Report from the Chiari-Like Malformation and Syringomyelia Working Group round table. *Vet Surg.* (2007) 36:509–12. doi: 10.1111/j.1532-950X.2007.00298.x

15. Rusbridge C. Chiari-like malformation with syringomyelia in the Cavalier King Charles spaniel: long-term outcome after surgical management. *Vet Surg.* (2007) 36:396–405. doi: 10.1111/j.1532-950X.2007.00285.x

16. Driver CJ, Rusbridge C, Cross HR, McGonnell I, Volk HA. Relationship of brain parenchyma within the caudal cranial fossa and ventricle size to syringomyelia in cavalier King Charles spaniels. *J Small Anim Pract.* (2010) 51:382–6. doi: 10.1111/j.1748-5827.2010.00952.x

17. Lewis T, Rusbridge C, Knowler P, Blott S, Woolliams JA. Heritability of syringomyelia in Cavalier King Charles spaniels. *Vet J.* (2010) 183:345-7. doi: 10.1016/j.tvjl.2009.10.022

18. Knowler SP, Galea GL, Rusbridge C. Morphogenesis of canine chiari malformation and secondary syringomyelia: disorders of cerebrospinal fluid circulation. *Front Vet Sci.* (2018) 5:171. doi: 10.3389/fvets.2018.00171

19. Shaw TA, McGonnell IM, Driver CJ, Rusbridge C, Volk HA. Increase in cerebellar volume in Cavalier King Charles Spaniels with Chiari-like malformation and its role in the development of syringomyelia. *PLoS ONE*. (2012) 7:e33660. doi: 10.1371/journal.pone.0033660

20. Vermeersch K, Van Ham L, Caemaert J, Tshamala M, Taeymans O, Bhatti S, et al. Suboccipital craniectomy, dorsal laminectomy of C1, durotomy and dural graft placement as a treatment for syringohydromyelia with cerebellar tonsil herniation in Cavalier King Charles spaniels. *Vet Surg.* (2004) 33:355–60. doi: 10.1111/j.1532-950X.2004.04051.x

21. Cerda-Gonzalez S, Olby NJ, Griffith EH. Longitudinal study of the relationship among craniocervical morphology, clinical progression, and syringomyelia in a cohort of Cavalier King Charles Spaniels. J Vet Intern Med. (2016) 30:1090–8. doi: 10.1111/jvim.14362

22. Rusbridge C, Carruthers H, Dubé MP, Holmes M, Jeffery ND. Syringomyelia in cavalier King Charles spaniels: the relationship between syrinx dimensions and pain. *J Small Anim Pract.* (2007) 48:432–6. doi: 10.1111/j.1748-5827.2007.00 344.x

23. Rusbridge C, Stringer F, Knowler SP. Clinical application of diagnostic imaging of chiari-like malformation and syringomyelia. *Front Vet Sci.* (2018) 5:280. doi: 10.3389/fvets.2018.00280

24. Tirrito F, Cozzi F, Bonaldi M, Corazzo S, Contiero B, Lombardo R. Ventriculomegaly in Cavalier King Charles Spaniels with Chiari-like malformation: relationship with clinical and imaging findings. *J Vet Med Sci.* (2022). doi: 10.1292/jvms.22-0134

25. Isu T, Sasaki H, Takamura H, Kobayashi N. Foramen magnum decompression with removal of the outer layer of the dura as treatment for syringomyelia occurring with Chiari I malformation. *Neurosurgery*. (1993) 33:844–9; discussion 9-50. doi: 10.1227/00006123-199311000-00009

26. Munshi I, Frim D, Stine-Reyes R, Weir BK, Hekmatpanah J, Brown F. Effects of posterior fossa decompression with and without duraplasty on Chiari malformation-associated hydromyelia. *Neurosurgery*. (2000) 46:1384–9; discussion 9-90. doi: 10.1097/00006123-200006000-00018

27. Nakamura N, Iwasaki Y, Hida K, Abe H, Fujioka Y, Nagashima K. Dural band pathology in syringomyelia with Chiari type I malformation. *Neuropathology*. (2000) 20:38–43. doi: 10.1046/j.1440-1789.2000.00281.x

28. Chen Y, Guo Y, Chen D, Lu X, Wang X, Tian H, et al. Diagnosis and surgery of ossification of posterior longitudinal ligament associated with dural ossification in the cervical spine. *Eur Spine J.* (2009) 18:1541–7. doi: 10.1007/s00586-009-1029-2

29. Muthukumar N. Dural ossification in ossification of the ligamentum flavum: a preliminary report. *Spine (Phila Pa 1976).* (2009) 34:2654–61. doi: 10.1097/BRS.0b013e3181b541c9

30. Cerda-Gonzalez S, Olby NJ, Griffith EH. Dorsal compressive atlantoaxial bands and the craniocervical junction syndrome: association with clinical signs and syringomyelia in mature cavalier King Charles spaniels. *J Vet Intern Med.* (2015) 29:887–92. doi: 10.1111/jvim.12604

31. Sindou M, Chavez-Machuca J, Hashish H. Cranio-cervical decompression for Chiari type I-malformation, adding extreme lateral foramen magnum opening and expansile duroplasty with arachnoid preservation. Technique and long-term functional results in 44 consecutive adult cases – comparison with literature data. *Acta Neurochir (Wien).* (2002) 144:1005–19. doi: 10.1007/s701-002-8289-9

32. Mutchnick IS, Janjua RM, Moeller K, Moriarty TM. Decompression of Chiari malformation with and without duraplasty: morbidity versus recurrence. *J Neurosurg Pediatr.* (2010) 5:474–8. doi: 10.3171/2010.1.PEDS09218

33. Hankinson T, Tubbs RS, Wellons JC. Duraplasty or not? An evidencebased review of the pediatric Chiari I malformation Childs. *Nerv Syst.* (2011) 27:35-40. doi: 10.1007/s00381-010-1295-7

34. Chotai S, Medhkour A. Surgical outcomes after posterior fossa decompression with and without duraplasty in Chiari malformation-I. *Clin Neurol Neurosurg.* (2014) 125:182–8. doi: 10.1016/j.clineuro.2014.07.027

35. Rehman L, Akbar H, Bokhari I, Babar AK, M Hashim AS, Arain SH. Posterior fossa decompression with duraplasty in Chiari-1 malformations. *J Coll Physicians Surg Pak.* (2015) 25:254–8.

36. Lu VM, Phan K, Crowley SP, Daniels DJ. The addition of duraplasty to posterior fossa decompression in the surgical treatment of pediatric Chiari malformation Type I: a systematic review and meta-analysis of surgical and performance outcomes. *J Neurosurg Pediatr.* (2017) 20:439–49. doi: 10.3171/2017.6.PEDS16367

37. Attenello FJ, McGirt MJ, Garcés-Ambrossi GL, Chaichana KL, Carson B, Jallo GI. Suboccipital decompression for Chiari I malformation: outcome comparison of duraplasty with expanded polytetrafluoroethylene dural substitute versus pericranial autograft. *Childs Nerv Syst.* (2009) 25:183–90. doi: 10.1007/s00381-008-0700-y

38. Zuev AA, Pedyash NV, Epifanov DS, Kostenko GV. Results of surgical treatment of syringomyelia associated with Chiari 1 malformation. An analysis of 125 cases. *Zh Vopr Neirokhir Im N N Burdenko*. (2016) 80:27–34. doi: 10.17116/neiro201680127-34

39. Chauvet D, Carpentier A, Allain JM, Polivka M, Crépin J, George B. Histological and biomechanical study of dura mater applied to the technique of dura splitting decompression in Chiari type I malformation. *Neurosurg Rev.* (2010) 33:287–94; discussion 95. doi: 10.1007/s10143-010-0261-x

40. Ito K, Yamada M, Horiuchi T, Hongo K. Microanatomy of the dura mater at the craniovertebral junction and spinal region for safe and effective surgical treatment. *J Neurosurg.* (2020) 33:165–71. doi: 10.3171/2020.1.SPINE 191424

41. Marino DD. Chiari-like Malformation in Dogs. In: *The Chiari Malformations*. 2nd. (2020). p. 529-47. Available online at: https://yale.idm.oclc.org/login?URL=

42. Dewey CW, Berg JM, Barone G, Marino DJ, Stefanacci JD. Foramen magnum decompression for treatment of caudal occipital malformation syndrome in dogs. *J Am Vet Med Assoc.* (2005) 227:1270–5, 50–1. doi: 10.2460/javma.2005. 227.1270

43. Colverde AS, Nicetto T, Falzone C. Occipital cranioplasty using customized titanium prosthesis yields successful outcome in association with foramen magnum decompression in dogs suffering by Chiari-like malformation. *Am J Vet Res.* (2021) 83:275–82. doi: 10.2460/ajvr.21.11.0178

44. Eurell JAC. Chapter 6 Nervous Tissue. In: *Dellmann's Textbook of Veterinary Histology*. Ames, Iowa: Blackwell Pub. (2006). p. 113-4.

45. de Lahunta A, Glass E. CHAPTER 2 - Neuroanatomy by Dissection. In: de Lahunta A, Glass E, editors. *Veterinary Neuroanatomy and Clinical Neurology, (3rd ed)*. Saint Louis: W.B. Saunders. (2009). p. 6–22.

46. de Lahunta A, Glass E. CHAPTER 4 - Cerebrospinal Fluid and Hydrocephalus. In: de Lahunta A, Glass E, editors. *Veterinary Neuroanatomy and Clinical Neurology (3rd ed)*. Saint Louis: W.B. Saunders (2009). p. 79–80.

47. Pinna G, Alessandrini F, Alfieri A, Rossi M, Bricolo A. Cerebrospinal fluid flow dynamics study in Chiari I malformation: implications for syrinx formation. *Neurosurg Focus*. (2000) 8:E3. doi: 10.3171/foc.2000.8.3.3

48. Flanagan MF. The role of the craniocervical junction in craniospinal hydrodynamics and neurodegenerative conditions. *Neurol Res Int.* (2015) 2015:794829. doi: 10.1155/2015/794829

49. Mohammad SA, Osman NM, Ahmed KA. The value of CSF flow studies in the management of CSF disorders in children: a pictorial review. *Insights Imaging*. (2019) 10:3. doi: 10.1186/s13244-019-0686-x

50. Ventureyra EC, Aziz HA, Vassilyadi M. The role of cine flow MRI in children with Chiari I malformation. *Childs Nerv Syst.* (2003) 19:109-13. doi: 10.1007/s00381-002-0701-1

51. Rusbridge C, Flint G. Nomenclature. Syringomyelia. Berlin, Heidelberg: Springer. (2014). p. 301–9. doi: 10.1007/978-3-642-13706-8_20

52. Shah A, Dhar A, Elsanafiry M, Goel A. Chiari malformation: has the dilemma ended? *J Craniovertebr Junction Spine.* (2017) 8:297–304. doi: 10.4103/jcvjs.JCVJS_138_17

53. Marino D. Syringomyelia in Dogs. American College of Veterinary Surgeons Symposium Proceedings. Washington, D.C. (2009).

54. Marino D. Chiari like malformation and syringomyelia in dogs. American College of Veterinary Surgeons Symposium Proceedings. Washington, D.C. (2008).

55. Marino D. Chiari-like malformation and syringomyelia in dogs. *Current Concepts, North American Veterinary Conference Proceedings*. Orlando (2011).

56. Marino DJ, editor Chiari-like malformation in dogs. American College of Veterinary Surgeons Symposium. Washington, D.C. (2009).

57. Loderstedt S, Benigni L, Chandler K, Cardwell JM, Rusbridge C, Lamb CR, et al. Distribution of syringomyelia along the entire spinal cord in clinically affected Cavalier King Charles Spaniels. *Vet J.* (2011) 190:359-63. doi: 10.1016/j.tvjl.2010.12.002

58. Rusbridge C, McFadyen AK, Knower SP. Behavioral and clinical signs of Chiari-like malformation-associated pain and syringomyelia in Cavalier King Charles spaniels. *J Vet Intern Med.* (2019) 33:2138–50. doi: 10.1111/jvim.15552

59. Knowler SP, Dumas E, Spiteri M, McFadyen AK, Stringer F, Wells K, et al. Facial changes related to brachycephaly in Cavalier King Charles Spaniels with Chiari-like malformation associated pain and secondary syringomyelia. *J Vet Intern Med.* (2020) 34:237–46. doi: 10.1111/jvim.15632

60. Nalborczyk ZR, McFadyen AK, Jovanovik J, Tauro A, Driver CJ, Fitzpatrick N, et al. MRI characteristics for "phantom" scratching in canine syringomyelia. *BMC Vet Res.* (2017) 13:340. doi: 10.1186/s12917-017-1258-2

61. Marino DJ LC, Dewey CW, Marino LJ, Sackman J. Morphometric features of the cranioceervical junction region in dogs with suspected chiari-like malformation based on combined MR and CT Imaging: 274 cases (2007-2010). *AJVR*. (2011).

62. Smith PM. Pathogenesis and pain in Chiari-like malformation. Vet J. (2013) 198:545–6. doi: 10.1016/j.tvjl.2013.09.072

63. Dlouhy BJ, Dawson JD, Menezes AH. Intradural pathology and pathophysiology associated with Chiari I malformation in children and adults with and without syringomyelia. *J Neurosurg Pediatr.* (2017) 20:526–41. doi: 10.3171/2017.7.PEDS17224

64. Tubbs RS, Smyth MD, Wellons JC 3rd, Oakes WJ. Arachnoid veils and the Chiari I malformation. *J Neurosurg.* (2004) 100(5 Suppl Pediatrics):465–7. doi: 10.3171/ped.2004.100.5.0465

65. Tubbs RS, Beckman J, Naftel RP, Chern JJ, Wellons JC 3rd, Rozzelle CJ, et al. Institutional experience with 500 cases of surgically treated pediatric Chiari malformation Type I. *J Neurosurg Pediatr.* (2011) 7:248–56. doi: 10.3171/2010.12.PEDS10379

66. Sparks CR, Cerda-Gonzalez S, Griffith EH, Lascelles BDX, Olby NJ. Questionnaire-based Analysis of Owner-reported Scratching and Pain Signs in Cavalier King Charles Spaniels Screened for Chiari-like Malformation and Syringomyelia. J Vet Intern Med. (2018) 32:331–9. doi: 10.1111/jvim.14856