## Current Journal of Neurology

### **Neurological Images**

Curr J Neurol 2023; 22(3): 203

# Stealthily growing large sinonasal lymphoma with intracranial extension

Received: o6 Mar. 2023 Accepted: 10 May 2023

Shyma Markose<sup>1</sup>, Shriram Varadharajan<sup>2</sup>, Haritha Vasudevan<sup>1</sup>, Virna M. Shah<sup>1</sup>

- <sup>1</sup> Department of Neuro-Ophthalmology, Aravind Eye Hospital, Post Graduate Institute of Ophthalmology, Coimbatore, Tamil Nadu, India
- <sup>2</sup> Department of Radiology, Kovai Medical Centre and Hospital, Coimbatore, Tamil Nadu, India

#### Keywords

Lymphoma; Vision Loss; Sinonasal Tumor; Multiple Cranial Nerves; Intracranial Neoplasms

This is a brief report on a case of lymphoma in a 63-year-old man with no systemic illnesses, who presented with sudden onset painful defective vision of the right eye associated with drooping of the upper lid of one-week duration.

Multiple cranial nerves (II, pupil involving III, IV, and VI) were affected. Coronal and axial T2-weighted magnetic resonance imaging (MRI) showed a large sinonasal mass lesion with bony destruction and orbital and intracranial extension suggesting lymphoma that was confirmed on histopathological examination (Figure 1).

#### **Conflict of Interests**

The authors declare no conflict of interest in this study.

#### Acknowledgments

None.

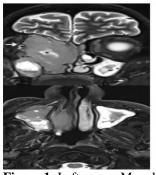

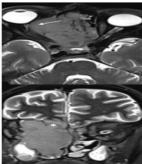

Figure 1. Left upper: Mass has its epicenter in the right side of the nasal cavity with intra-orbital extension into the extraconal space of the right orbit through the lamina papyracea causing mass effect on the infraorbital portion of the optic nerve (white arrow). The component of the lesion in the nasal cavity shows central necrosis (black asterisk). Right upper: Extension of the lesion into the extraconal space of the right orbit through the lamina papyracea with mass effect on the globe and infraorbital portion of the optic nerve (long white arrow). Left lower: Extension of the lesion through the anterior wall of right maxillary sinus (white asterisk). Right lower: Intracranial extension of the sinonasal mass into the basi-frontal regions (white asterisk)

How to cite this article: Markose S, Varadharajan S, Vasudevan H, Shah VM. Stealthily growing large sinonasal lymphoma with intracranial extension. Curr J Neurol 2023; 22(3): 203.

Copyright © 2023 Iranian Neurological Association, and Tehran University of Medical Sciences Published by Tehran University of Medical Sciences

Corresponding Author: Haritha Vasudevan Email: harithavasudev29@gmail.com

This work is licensed under a Creative Commons Attribution-NonCommercial 4.0 international license (http://creativecommons.org/licenses/by-nc/4.0/). Non-commercial purposes uses of the work are permitted, provided the original work is properly cited.