

Contents lists available at ScienceDirect

# Turkish Journal of Emergency Medicine

journal homepage: http://www.elsevier.com/locate/TJEM



# Case Report

# Kounis syndrome due to hirudotherapy (leech therapy) in emergency department; a case report



Tolga Çakmak <sup>a</sup>, İbrahim Çaltekin <sup>b, \*</sup>, Emre Gökçen <sup>c</sup>, Atakan Savrun <sup>d</sup>, Erdoğan Yaşar <sup>a</sup>

- <sup>a</sup> Department of Cardiology, Malatya Training and Research Hospital, Malatya, Turkey
- <sup>b</sup> Department of Emergency Medicine, Bozok University Faculty of Medicine, Yozgat, Turkey
- <sup>c</sup> Department of Emergency Medicine, Malatya Training and Research Hospital, Malatya, Turkey
- <sup>d</sup> Department of Emergency Medicine, Ordu University Faculty of Medicine, Ordu, Turkey

#### ARTICLE INFO

### Article history: Received 5 November 2017 Received in revised form 25 December 2017 Accepted 26 December 2017 Available online 3 January 2018

Keywords: Acute coronary syndrome Emergency medicine Leech therapy

#### ABSTRACT

Kounis Syndrome is the development of acute coronary syndrome (ACS) because of allergic reactions; allergens, such as foods, insect venom, iodine contrast agent or drugs can cause this syndrome. Hirudotherapy (leech therapy) is increasingly used as a useful therapeutic option in a variety of medical and surgical procedures, and potential complications related to this therapy include Aeromonas species infections, bleeding, anemia and allergic reactions. Here, we present a patient diagnosed as Type 1 Kounis Syndrome after using hirudotherapy for her knee aches. 41-year-old woman admitted to emergency department with sudden onset of face edema, shortness of breath and chest pain complaints and diagnosed as an allergic reaction and anaphylaxis due to leech therapy. Kounis Syndrome should be considered in acute coronary syndrome patients who were admitted to emergency department with anaphylaxis clinic.

Copyright © 2018 The Emergency Medicine Association of Turkey. Production and hosting by Elsevier B.V. on behalf of the Owner. This is an open access article under the CC BY-NC-ND license (http://creativecommons.org/licenses/by-nc-nd/4.0/).

# 1. Introduction

Kounis syndrome (KS) is the development of acute coronary syndrome (ACS) associated with an allergy, hypersensitivity, anaphylactic or anaphylactoid reactions with activation of mast cells as defined first in 1991. Hirudotherapy (leech therapy) is increasingly used as a useful therapeutic option in a variety of medical and surgical procedures, and potential complications related to this therapy include Aeromonas species infections, bleeding, anemia and allergic reactions. <sup>3</sup>

In this article, we aimed to present a very rare case of a Kounis Syndrome (Type 1) after hirudotherapy (leech therapy) implementation which was diagnosed in emergency department.

# 2. Case presentation

41-year-old woman admitted to emergency department with sudden onset of face edema, shortness of breath and chest pain complaints. These complaints were suddenly developed after implementation of leech therapy for the left knee aches. We learned that the leech therapy was used for knee aches earlier, allergic reaction wasn't seen before and there was no additional disease or history of allergy for any food or drug in her past medical history. Also the patient had no history of drug use. It was determined that the patient was agitated, tachycardic and tachypneic. Blood pressure was 80/40 mmHg, pulse rate was 130 beats/min, oxygen saturation was 84% and respiration rate was 26 breaths/min in vital signs. Widespread redness on the body, edema on the lips and eyelids, and a little edema of uvula were detected on physical examination. The patient was diagnosed as an allergic reaction and anaphylaxis due to leech therapy, and 100% O2 inhalation theraphy, intravenous antihistamine and prednisolone treatment were administered. Electrocardiography (ECG) was taken from the patient and ECG revealed ST elevation in inferior derivations and ST depression in anterior and lateral derivations (Fig. 1). Bedside Echocardiogram was considered normal. Serum CK-MB, troponin I

<sup>\*</sup> Corresponding author. Department of Emergency Medicine, Bozok University Faculty of Medicine, Yozgat, Turkey.

E-mail addresses: tolgacakmak85@gmail.com (T. Çakmak), drcaltekin@gmail.com (İ. Çaltekin), emregokcenacl@gmail.com (E. Gökçen), atakan4601@hotmail.com (A. Savrun), erdi004@gmail.com (E. Yaşar).

Peer review under responsibility of The Emergency Medicine Association of Turkev.

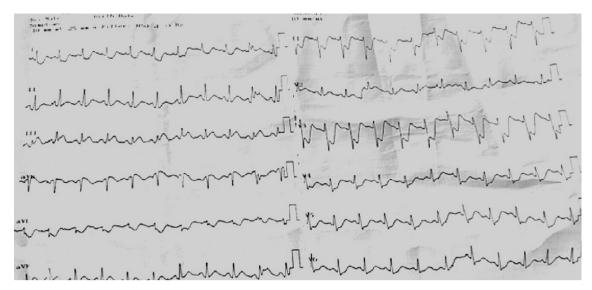

Fig. 1. ECG revealed ST elevation in inferior derivations and ST depression in anterior and lateral derivations.

and LDH levels were normal in laboratory. After O2 inhalation theraphy, intravenous antihistamine and prednisolone administrations, the patient was hemodynamically stabilized and serial ECG recordings showed regression of ST-elevations. Coronary angiography was performed and normal Left and Right Coronary in Coronary Angiography (Fig. 2) was detected. By this way the patient diagnosed as Type 1 Kounis Syndrome. The patient was followed in coronary intensive care unit and oral antihistaminic treatment continued. Patient whose follow-up and treatments were successfully completed was discharged.

# 3. Discussion

Hirudotherapy is used in traditional folk medicine for venous disorders, bloodletting, all types of headache, migraine, arthritis, glaucoma, abscesses, hypertension, impotence, acne, rheumatism, epilepsy, diabetic wounds, surgery scars and pain relief.<sup>4</sup>

A systemic allergic reaction is a clinical condition that varies from mild skin lesions to anaphylactic shock that may develop within minutes-hours after exposure to allergens. Anaphylaxis is a form of life-threatening reaction of an acute urticaria or allergic reaction and is usually accompanied by severe skin, respiratory and cardiovascular system findings, as well as the only finding to diagnose an anaphylaxis is the hypotension that develops after

exposure to allergen in clinical findings.<sup>5,6</sup> Allergic reactions following Hirudotherapy have already been reported.<sup>7</sup> A severe type-IV hypersensitivity reaction following pruritus, erythema, facial edema and nasal obstruction following hirudotherapy has been reported in literature.<sup>8</sup> We reported allergic reactions and severe anaphylaxis accompanied with hypotension and tachycardia which were the most obvious findings of anaphylaxis following Hirudotherapy in our case.

Even though hirudin is the best known substance produced by leeches, proteomic analysis has revealed that their saliva contains more than 100 proteins with molecular weight ranging from 10–97 kD, as well as the proteins found in the saliva show seasonal changes, but even the amount of the outbreak varies depending on the duration of blood absorption. This explains why our patient has not developed allergy and anaphylaxis despite repeatedly implementing hyrudotherapy.

Allergens, such as foods, insect venom, iodine contrast agent or drugs can cause Kounis syndrome. <sup>10</sup> Kounis syndrome is a potentially life-threatening medical emergency with both acute coronary syndrome and a severe allergic reaction which can occur even in patients with angiographically normal coronary arteries. Three subtypes of KS have been defined in nowadays. Type 1 occurs in patients without coronary atherosclerosis, type 2 occurs in patients with previous atherosclerosis, and type 3, which has been defined

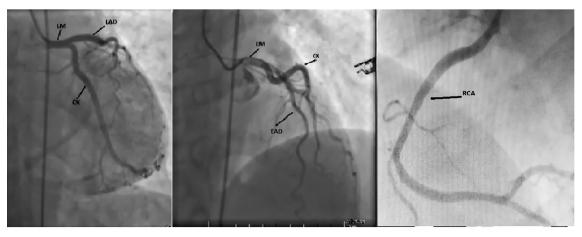

Fig. 2. Normal Left and Right Coronary in Coronary Angiography.

in recent years, occurs after drug eluting stent implantation. <sup>11</sup> Our patient diagnosed as Type 1 Kounis Syndrome because normal left and right coronary in coronary angiography (Fig. 2) was detected.

Airway management, supplemental oxygen, intravenous fluid, glucocorticoids, H1 antihistamines, and H2 antihistamines are recommended by national guidelines for treatment of anaphylaxis; and they emphasize that prompt intramuscular injection of adrenaline (epinephrine) is the initial treatment.<sup>12</sup> The main treatment of Kounis syndrome is the management of ACS and the suppression of the allergic reaction. Suppression of allergens by steroids and antihistamines may eliminate coronary vasospasm alone in these patients. <sup>13</sup> Dramatic response to antihistamine and prednisolone treatment was obtained in our case similarly to this mechanism.

There are many medical treatments that cause Kounis Syndrome in literature, but we have not found such a case after hirudotherapy implementation. Kounis Syndrome which is one of the life-threatening cause of ACS, should be considered when vital signs, symptoms, and ECG evaluation are performed, especially in patients who were admitted with anaphylaxis clinic.

#### **Funding**

None declared.

## **Conflict of interest**

None declared.

#### References

- Biteker M. Current understanding of Kounis syndrome. Expert Rev Clin Immunol. 2010:6:777–788
- Kounis NG, Zavras GM. Histamine-induced coronary artery spasm: the concept of allergic angina. Br J Clin Pract. 1991;45:121–128.
- Singh AP. Medicinal leech therapy (hirudotherapy): a brief overview. Compl. Ther. Clin. Pract. 2010;16:213—215.
- Zengin S, Yarbil P, Kilic H, Al B. Prolonged bleeding due to a medicinal leech bite: another treatment method, primary suture. BMJ Case Rep. 2012;13:1–4.
- Tok D, Özcan F, Şentürk B, Gölbaşı Z. A case of acute coronary syndrome following the use of parenteral penicillin: Kounis syndrome. Arch Turk Soc Cardiol. 2012:40:615

  –619.
- Berk Y, Eray O, Yiğit Ö, Sayraç N, Alpsoy E. Urticaria-angio edema: profile of patients in the emergency department and factors affecting revisits. *Tr J Emerg Med.* 2012;12(4):175–181.
- Pietrzak A, Kanitakis J, Tomasiewicz K, et al. Cutaneous complications of improper leech application. Ann Agric Environ Med. 2012;19:790–792.
- 8. Kukova G, Gerber PA, Antal AS, Homey B. Allergy 'sucks': leeches may also be harmful. *Contact Dermatitis*. 2010;62:124–125.
- Baskova IP, Kostrjukova ES, Vlasova MA, et al. Proteins and peptides of the salivary gland secretion of medicinal leeches Hirudo verbana, H.medicinalis, and H. orientalis. *Biochemistry Mosc.* 2008;73:315–320.
- Vivas D, Rubira JC, Ortiz AF, Macaya C. Coronary spasm and hypersensitivity to amoxicilin: Kounis or not Kounis syndrome? Int J Cardiol. 2008;128:279–281.
- Fassio F, Almerigogna F. Kounis syndrome (allergic acute coronary syndrome): different views in allergologic and cardiologic literature. *Intern Emerg Med*. 2012;7(6):489–495.
- 12. Simons FER. Emergency treatment of anaphylaxis. BMJ. 2008;336:1141.
- Lieberman P, Nicklas RA, Oppenheimer J, et al. The diagnosis and management of anaphylaxis practice parameter: 2010 update. J Allergy Clin Immunol. 2010:126:477–480.