



# Stimulator of Interferon Genes-Associated Vasculopathy With Onset in Infancy: A Systematic Review of Case Reports

### YunFan Dai, XiuYun Liu\*, ZhiPeng Zhao, JianXin He and QingQin Yin

Department of Respiratory, National Children's Medical Center, China National Clinical Research Center for Respiratory Diseases, Beijing Children's Hospital, Capital Medical University, Beijing, China

**Objective:** To summarize and analyze the manifestations of stimulator of interferon genes (STING)-associated vasculopathy with onset in infancy (SAVI).

### OPEN ACCESS

### Edited by:

Marzia Duse, Sapienza University of Rome, Italy

### Reviewed by:

Adriana Almeida De Jesus, National Institutes of Health (NIH), United States Donato Rigante, Catholic University of the Sacred Heart, Italy Neslihan Edeer Karaca, Ege University, Turkey

> \*Correspondence: XiuYun Liu liuxiu\_yun@126.com

#### Specialty section:

This article was submitted to Pediatric Immunology, a section of the journal Frontiers in Pediatrics

Received: 30 June 2020 Accepted: 18 November 2020 Published: 17 December 2020

### Citation:

Dai YF, Liu XY, Zhao ZP, He JX and Yin QQ (2020) Stimulator of Interferon Genes-Associated Vasculopathy With Onset in Infancy: A Systematic Review of Case Reports. Front. Pediatr. 8:577918. doi: 10.3389/fped.2020.577918 **Methods:** A systematic literature review was performed including cases from January 1, 2014, to February 1, 2020, using PubMed, OVID, CNKI, and WanFang. This included all the literature containing comparatively complete clinical data. Statistical analysis was performed using SPSS 20.0 to analyze the difference in age of onset, severity of skin lesions, and respiratory symptoms between SAVI patients with p.N154S and p.V155M mutations.

**Results:** A total of 25 papers were included reporting on 51 individuals, of whom 17 had familiar inheritance of their mutation. Patients included 27 males and 24 females, and 8 fatal cases were observed. A total of 10 mutation sites have been reported in the STING gene, with p.V155M being the most prevalent. We identified SAVI as an early-onset disease with a median age of onset of 3 months after birth. Skin lesions were the most common symptoms of SAVI, found in 94.1% (48/51) of patients, while 76% (19/25) who had undergone a skin biopsy showed vasculopathy. Involvement of the lungs was identified in 68.6% (35/51) of patients, while only 22.2% (4/18) who had undergone a lung biopsy showed vasculopathy. Of 20 patients, 19 had increased immunoglobulin, mainly IgG. Furthermore, 45.1% (23/51) of patients had a positive low titer or were transiently positive for antinuclear antibodies. Of the 18 patients treated with JAK inhibitors, 6 relapsed and 2 died of acute respiratory failure caused by viral infection. Patients with p.N154S mutation had an earlier disease onset (p = 0.002) and more severe skin lesions (p < 0.001) than those patients with p.V155M mutation.

**Conclusion:** SAVI is an early-onset disease accompanied by skin and lung lesions whose clinical presentation varies among patients with different genotypes. Therapeutic effects of JAK inhibitors are unsatisfactory.

Keywords: STING-associated vasculopathy with onset in infancy, interstitial lung disease, interferon genes, systematic review, children

1

# INTRODUCTION

Stimulator of interferon genes (STING)-associated vasculopathy with onset in infancy (SAVI), first reported in 2014 (1), is an interferonopathy caused by gain-of-function mutations in *STING1* gene. It usually involves skin and pulmonary lesions, accompanied by systematic inflammatory symptoms such as a recurrent fever (1). However, the initial manifestations and therapeutic effectiveness differ across reported cases. Here, we conducted a systematic review of all reported SAVI cases, summarizing the characteristics of disease presentation and provide clinical support for early diagnosis and prognosis.

## MATERIALS AND METHODS

Methods are summarized in Figure 1.

### Search Strategy

*Via* PubMed, OVID, CNKI, and WanFang, the English terms searched were "sting-associated vasculopathy with onset in infancy" and "stimulator of interferon genes associated vasculopathy with onset in infancy," "STING," "TMEM173," and "mutation." We searched for literature published from January 1, 2014, to February 1, 2020 (**Figure 1**). The specific search queries utilized are listed below.

### PubMed

Formula 1: [(STING-associated vasculopathy with onset in infancy) OR stimulator of interferon genes associated vasculopathy with onset in infancy] AND 2014/01/01:2020/02/01[dp]

Formula 2: {[(stimulator of interferon genes) OR TMEM173] AND mutation} AND 2014/01/01:2020/02/01[dp]

### OVID

Formula 1: (STING-associated vasculopathy with onset in infancy) OR (stimulator of interferon genes associated vasculopathy with onset in infancy)

Formula 2: [(stimulator of interferon genes OR TMEM173) AND mutation]

We also searched CNKI and WanFang Database for literature published in Chinese using a similar search strategy.

**Inclusion criteria:** (1) including case reports, (2) complete clinical data, (3) articles written in English and Chinese.

## RESULTS

# Summary of Patients in the Included Literature

We included 25 articles (1–25) that met the search criteria, 23 in English and 2 in Chinese. These articles comprised 43 non-fatal and 8 fatal cases, with a sex ratio of 1.25:1 (27 males to 24 females). Moreover, there were 17 familial cases with autosomal dominant inheritance. A total of 10 mutation sites have been reported, with p.V155M being the most prevalent (**Table 1**).

## **Manifestations of SAVI Patients**

Our systematic review of the literature found that the age of onset of SAVI ranged from neonatal to adulthood, while the median age of presentation was 3 months after birth (Table 2). The initial symptoms of 35.3% (18/51) of patients were respiratory symptoms, such as tachypnea, dyspnea, cough, and milk-choking, while 56.86% (29/51) initially suffered from skin lesions, accompanied by growth retardation (Table 3). As the most typical skin lesions, chilblain lesions were usually coldrelated, including telangiectatic, pustular, erythema, blistering rashes, and ulcers, predominantly on the cheek, auricle, and extremities. Aggravation of the skin lesions resulted in tissue loss, such as nasal septum perforation (12 patients), nail loss (11 patients), and gangrene of the extremities or amputation (13 patients). A total of 35 patients had lung involvements. Among them, 30 cases suffered from respiratory symptoms and 34 cases had signs of interstitial lung disease (ILD) on chest image. Five patients without respiratory symptoms had ILD signs on chest image, while one patient without ILD image change had respiratory symptoms. Other accompanying symptoms included a recurrent fever (30 patients), growth retardation (33 patients), myositis/myalgia (5 patients), arthritis/arthralgia (15 patients), renal impairment (3 patients), and brain impairment (3 patients).

## Analysis of Patient Test Data

The inflammatory markers, C-reactive protein, and erythrocyte sedimentation rate were elevated in 62.7% (32/51) of patients. Of the 20 patients who underwent immune function testing, 19 had hyperimmunoglobulinemia, mainly IgG (18/19 patients) (Table 2). The lymphocyte profile was abnormal in 12/18 of patients, with 8 showing decreased CD4+ T lymphocytes and 3 showing elevated CD19+ B lymphocytes. Twenty-three patients presented with a low titer or transiently positive antinuclear antibodies (with the maximum titer of 1:640), and 12 had positive or transient positive anti-neutrophil cytoplasmic antibodies. A total of 10 patients were positive for rheumatoid factor (RF); because 60% (6/10) of patients suffered with arthralgia, we suspected that RF presence and arthralgia symptoms were interconnected. Other related autoantibodies in the patient data included anti-double-stranded DNA antibody (two patients), antiphospholipid antibodies (six patients), anticyclic citrullinated peptide antibody (two patients), and lupus anticoagulant (one patient). Over half of the patients (34/51) had signs of ILD on chest high-resolution computed tomography (HRCT), presenting as ground glass opacity, cysts, reticulations, interlobular septal thickening, or pleural thickening. Additional symptoms may also appear in SAVI patients, including consolidations, bronchiectasis, emphysema, lymphadenopathy, and pulmonary hypertension. Only one patient with the p.S102P+F279L mutation presented with indicated obliterans bronchitis. Meanwhile, the familial p.G166E and p.G207E cases had neither respiratory symptoms nor pulmonary lesions on HRCT. Skin biopsies were performed on 25 patients, revealing that 76.0% (19/25) of them had vasculopathy, including vasculitis (13 patients) and perivascular inflammation (6 patients). Another two patients presented with nodular granulomatous dermatitis. All the eight patients who did skin biopsies, with p.N154S

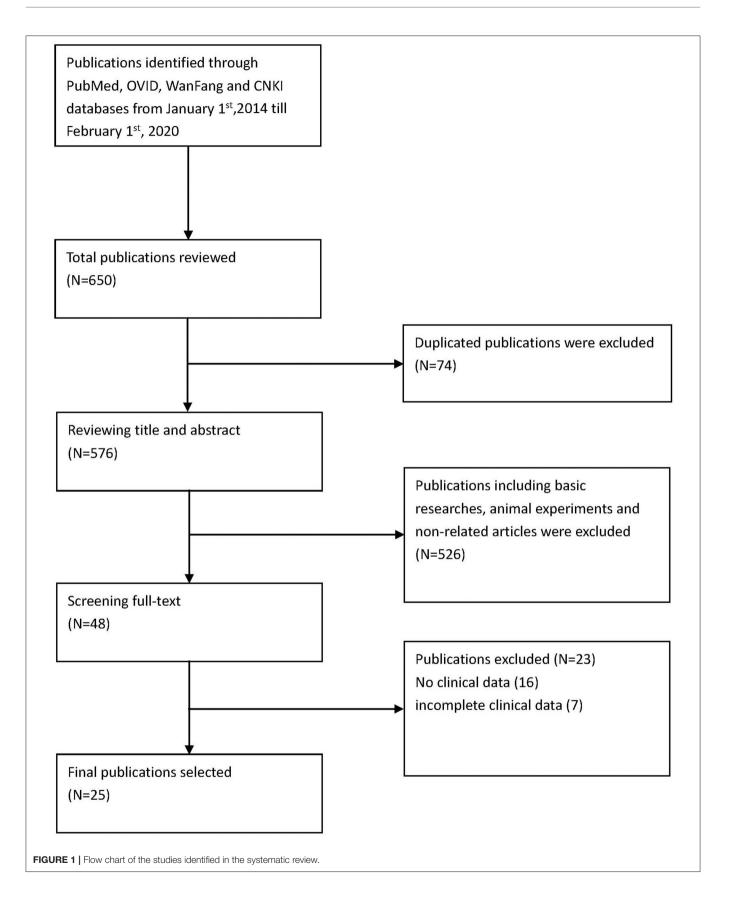

### TABLE 1 | Summary of the literature regarding STING1 mutations.

| TABLE 2 | Clinical characteristics of the 51 SAVI patients. |
|---------|---|
|---------|---|

| Authors, Year                        | Cases | Mutation sites       | Familial<br>(F)/sporadic<br>(S) | Immunosuppressants                                 | Characteristics<br>Sex                       | Cases                    | Percentage           |
|--------------------------------------|-------|----------------------|---------------------------------|--|--|--------------------------|----------------------|
|                                      |       |                      |                                 |  | Male   | 27                       | 52.9%                |
| Liu et al. (1)                       | 6     | N154S (4)            | S                               | Hydroxychloroquine,                                | Female                                       | 24                       | 47.1%                |
|                                      |       | V155M(1)             |                                 | azathioprine,<br>leflunomide,                      | Age of onset                                 |                          |                      |
|                                      |       | V147L(1)             |                                 | methotrexate,                                      | Under 1 month                                | 17                       | 33.3%                |
|                                      |       |                      |                                 | cyclosporine,                                      | 1 month to 1 year                            | 21                       | 41.2%                |
|                                      |       |                      |                                 | cyclophosphamide,                                  | Over 1 year                                  | 12                       | 23.5%                |
|                                      |       |                      |                                 | colchicine, thalidomide,                           | Not mentioned                                | 1                        | 2%                   |
|                                      |       |                      |                                 | rituximab, tocilizumab,<br>infliximab, etanercept, | Skin involvement                             | 35                       | 68.6%                |
|                                      |       |                      |                                 | and mycophenolate                                  |  |                          | 68.6%                |
|                                      |       |                      |                                 | mofetil  | Recurrent skin lesions                       | 35                       |                      |
| Jeremiah et al. (2)                  | 4     | V155M(4)             | F                               | Methotrexate,                                      | Nasal septum perforation                     | 12                       | 23.5%                |
|                                      |       |                      |                                 | mycophenolate mofetil,                             | Extremities gangrene/amputation              | 13                       | 25.5%                |
|                                      |       |                      |                                 | anti-TNF monoclonal                                | Lung involvement                             | 35                       | 68.6%                |
|                                      |       |                      |                                 | antibody, and anti-CD20                            | Cough  | 30                       | 58.8%                |
| Caorsi et al. (3)                    | 1     | V155M                | S                               | monoclonal antibody<br>Azathioprine and            | Tachypnea/Dyspnea                            | 25                       | 49.0%                |
| Jaoi Si et al. (0)                   | 1     | 100101               | 0                               | etanercept   | Hypoxia                                      | 12                       | 23.5%                |
| Munoz et al. (4)                     | 1     | V147M                | S                               | Mycophenolate mofetil,                             | Interstitial lung disease                    | 34                       | 66.7%                |
|                                      |       |                      |                                 | colchicine,  | Abnormal lung function                       | 17/21                    | 80.9%                |
|                                      |       |                      |                                 | hydroxychloroquine and                             | Systematic inflammation                      |                          |                      |
|                                      |       |                      |                                 | methotrexate, rituximab                            | Increased CRP/ESR                            | 32                       | 62.7%                |
| Chia et al. (5)                      | 1     | N154S                | S                               | Azathioprine                                       | Recurrent fever                              | 30                       | 58.8%                |
| Clarke et al. (6)                    | 1     | V155M                | S                               | Not mentioned                                      | Myositis/myalgia                             | 5                        | 9.8%                 |
| Fremond et al. (7)*                  | 1     | V155M                | S                               | Not mentioned                                      | Arthritis/arthralgia                         | 15                       | 29.4%                |
| Picard et al. (8)                    | 3     | V155M                | F(2)<br>S(1)                    | Hydroxychloroquine                                 | Antibodies                                   |                          |                      |
| König et al. (9)                     | 5     | G166E                | 6(1)<br>F                       | Not mentioned                                      | ANA  | 23                       | 45.1%                |
| Vanoussakis et al.                   | 1     | C206Y                | S                               | Not mentioned                                      | ANCA   | 12                       | 23.5%                |
| 10)                                  |       |                      |                                 |  | Clubbed fingers                              | 11                       | 21.6%                |
| Vlelki et al. (11)                   | 3     | R281Q(1)             | S                               | Methotrexate and                                   | Growth retardation                           | 33                       | 64.7%                |
|                                      |       | R284G(1)             |                                 | anti-TNF- $\alpha$ monoclonal                      | Histological*                                |                          |                      |
|                                      |       | C206Y(1)             |                                 | antibody   | Vasculopathy on lung biopsy                  | 4/18                     | 22.2%                |
| Dagher et al. (12)                   | 1     | V155M                | S                               | Azathioprine                                       | Vasculopathy on skin biopsy                  | 19/25                    | 76.0%                |
| Seo et al. (13)                      | 1     | S102P+               | S                               | Not mentioned                                      | Treatment                                    | 10/20                    | 10.070               |
|                                      |       | F279L                | 0                               |  | Corticosteroid                               | 30                       | 58.8%                |
| Gallagher et al.<br>14)              | 1     | C206Y                | S                               | Methotrexate and mycophenolate mofetil             | Immunosuppressant                            | 23                       | 45.1%                |
| Saldanha et al.                      | 1     | R284S                | S                               | Not mentioned                                      |  |                          |                      |
| 15)                                  |       | 112010               | 0                               | Not montioned                                      | JAK inhibitors                               | 18                       | 35.3%                |
| ru et al. (16)                       | 1     | V155M                | S                               | Not mentioned                                      | *Of all 51 patients, 18 underwent lung biops | sy (including one who un | derwent autopsy) and |
| Cao and Jiang (17)                   | 2     | V155M(1)<br>N154S(1) | S                               | Not mentioned                                      | 25 underwent skin biopsy.                    |                          |                      |
| Keskitalo et al. (18)                | 6     | G207E                | F                               | Methotrexate,<br>azathioprine, and                 | mutation, presented vasculopa                | thy, whereas only        | 4 of 18 patient      |
|                                      |       |                      | 0                               | cyclosporine                                       | showed vasculopathy upon pu                  |                          |                      |
| Shoman et al. (19)                   | 1     | N154S                | S                               | Methotrexate                                       | p.V155M mutation.                            |                          | ranento witi         |
| /olpi et al. (20)                    | 3     | V155M(1)<br>R281Q(1) | S                               | Azathioprine,<br>methotrexate, infliximab          | -  |                          |                      |
| Zhong et al. (04)                    | 4     | N154S(1)             | 0                               | and etanercept                                     | Treatment and Progn                          |                          |                      |
| hang et al. (21)                     | 1     | V155M                | S                               | Not mentioned                                      | Previous studies indicated th                | nat corticosteroio       | d and multiple       |
| Abid et al. (22)                     | 1     | V147L                | S                               | Not mentioned                                      | immunosuppressive therapies                  |                          |                      |
| Balci et al. (23)                    | 1     | N154S                | S                               | Not mentioned                                      | Among the 51 patients, 30 v                  |                          |                      |
| Carmela Gerarda<br>Luana et al. (24) | 1     | V155M                | S                               | Methotrexate and rituximab                         | and 23 were treated with                     | immunosuppress           | ants, including      |

\*Fremond et al. (7) included clinical data of three patients; two of these had been previously reported and supplemented the therapeutic effect of JAK inhibitors, so only one new case was included in this study.

S

| 0  |
|--|
| Previous studies indicated that corticosteroid and multiple    |
| immunosuppressive therapies were not effective (1, 21).        |
| Among the 51 patients, 30 were treated with corticosteroids    |
| and 23 were treated with immunosuppressants, including         |
| hydroxychloroquine, mycophenolate mofetil, azathioprine,       |
| leflunomide, methotrexate, cyclosporine, cyclophosphamide,     |
| colchicine, thalidomide, rituximab, tocilizumab, infliximab,   |
| and etanercept. Only 10 patients showed a partial or transient |
|  |

3 V155M

Tang et al. (25)

Cyclophosphamide

### TABLE 3 | Initial symptoms of the different genotypes.

|                |               | Initial symptoms |               |                     |               |    |  |
|----------------|---------------|------------------|---------------|---------------------|---------------|----|--|
|                |               | Skin symptoms    | Lung symptoms | Growth retardation* | Not mentioned |    |  |
| Mutation sites | p.N154S       | 6                | 3             | 0                   | 0             | 9  |  |
|                | p.V155M       | 5                | 11            | 2                   | 2             | 20 |  |
|                | p.C206Y       | 3                | 0             | 0                   | 0             | 3  |  |
|                | p.G207E       | 6                | 0             | 0                   | 0             | 6  |  |
|                | p.G166E       | 5                | 0             | 0                   | 0             | 5  |  |
|                | p.R281Q       | 0                | 2             | 0                   | 0             | 2  |  |
| •              | p.V147L       | 2                | 0             | 0                   | 0             | 2  |  |
|                | p.R284G       | 1                | 0             | 0                   | 0             | 1  |  |
|                | p.R284S       | 0                | 1             | 0                   | 0             | 1  |  |
|                | p.S102P+F279L | 0                | 1             | 0                   | 0             | 1  |  |
|                | p.V147M       | 1                | 0             | 0                   | 0             | 1  |  |
| Total          |               | 29               | 18            | 2                   | 2             | 51 |  |

\*Only two patients presenting without skin or lung symptom are included, and the remaining five patients are grouped into the relevant categories referring to when the skin or lung symptoms were noticed with growth retardation simultaneously.

#### TABLE 4 | Severity grades of p.N154S and p.V155M.

| Lung involvement                                    | Grades | Number of cases |       | Skin involvement   | Grades | Number of cases |       |
|---|--------|-----------------|-------|--|--------|-----------------|-------|
|   |        | N154S           | V155M |  |        | N154S           | V155M |
| No respiratory<br>symptoms                          | 0      | 2               | 4     | No skin symptoms   | 0      | 0               | 4     |
| Cough, milk-choking,<br>but no<br>tachypnea/dyspnea | 1      | 1               | 1     | Recurrent rashes,<br>telangiectasia,<br>pustules, blister rash,<br>but no necrotic ulcer | 1      | 1               | 12    |
| Tachypnea/dyspnea                                   | 2      | 3               | 7     | Necrotic ulcers  | 2      | 2               | 3     |
| Нурохіа   | 3      | 1               | 4     | Gangrene amputation<br>or nasal-septum<br>perforation                                    | 3      | 6               | 1     |
| Die of pulmonary<br>complications                   | 4      | 2               | 4     |  |        |                 |       |

improvement with these therapies; however, in 3 patients, treatment with steroids combined with immunosuppressants (azathioprine, cyclosporine, and methotrexate) stabilized their condition. Since IFN- $\beta$  stimulates downstream inflammation mainly through the JAK-STAT pathway, JAK inhibitors (tofacitinib, ruxolitinib, and baricitinib) were prescribed to 18 patients. Although 11 patients showed improvement in both skin and respiratory symptoms and 7 patients benefited from partially symptom relief, 6 patients relapsed and 2 patients died of acute respiratory failure caused by viral infection.

# Disease Manifestations Differ Based on Genotype

When summarizing the manifestations of SAVI, the different clinical phenotypes were noticeable. Therefore, the features

of patients with p.N154S and p.V155M mutations were compared, including the age of onset and respiratory and skin symptoms. A classification of each patient was made to evaluate the severity of their symptoms (**Table 4**). A two-samples rank sum tests was used in SPSS20.0 to determine any statistical significance between the genotypes. The results were as follows: patients with p.N154S mutation had an earlier disease onset (p = 0.002) and more severe skin lesions (p < 0.001) than those patients with p.V155M mutation, whereas there was no difference in respiratory symptom presentation (**Table 5**).

### DISCUSSION

Several mutations have been identified in the *STING1* gene, which encodes a transmembrane protein localizing to the

| TABLE 5   Clinical comparison between p.N154S and p.V | 155M mutations. |
|---|-----------------|
|---|-----------------|

|              | Rank  | mean  | Ζ      | Р      |  |
|--------------|-------|-------|--------|--------|--|
|              | N154S | V155M |        |        |  |
| Onset age*   | 7.39  | 17.87 | -3.159 | 0.002  |  |
| Skin lesions | 23.00 | 11.40 | -3.599 | <0.001 |  |
| Lung lesions | 14.33 | 15.30 | -0.292 | 0.799  |  |

\*The age of onset in one patient with p.V155M mutation did not have a definite value, so it was removed.

endoplasmic reticulum that is composed of 379 amino acids. STING is a significant signal transduction molecule in innate immunity with important antiviral roles and has functions in cancer (26). It stimulates type I IFN-mediated pro-inflammatory cytokines through the interferon regulatory factor 3 or nuclear Factor kappa B pathways after identifying exogenous ds-DNA or RNA in the cytoplasm (26-33). Various cell types express STING, including endothelial cells, skin cells, hematopoietic cells, T cells, macrophages, dendritic cells, type 2 bronchial epithelial cells, and alveolar cells (1). Therefore, multiple tissues, such as the skin vasculature and pulmonary system, are likely affected by the various mutations, thus resulting in several phenotypes and disease manifestations. The literature describes SAVI as an early-onset disease, with chilblain lesions, ILD, and recurrent fever as its features (1). Our systematic review of the literature showed that the median age of onset in our study was 3 months after birth, with 64.7% (33/51) of patients suffering from both skin and respiratory lesions. However, the spectrum of disease manifestations continues to grow as more genotypes related to SAVI are discovered, including arthritis, myositis, kidney damage, brain damage, photosensitivity, hair loss, and thyroid damage (2, 3, 8, 9, 11, 18, 20, 22, 25). In support of this, 3 cases without skin lesion (21, 25) and 16 cases without pulmonary impairment (1, 2, 11, 18) have been reported, suggesting the clinical phenotypes of SAVI are more diverse than was previously thought.

As hotspot mutations, clinical manifestations of p.N154S and p.V155M were compared, including age of onset, skin, and respiratory symptoms. Compared to patients with p.V155M mutation, p.N154S mutations had an earlier onset and more severe skin lesions. Similar heterogeneity on phenotypes was observed in mouse models. Motwani et al. (34) confirmed that only the V154M mice developed lung fibrosis and the V154M mutant was more active than the N153S mutant inducing four-fold greater levels of IFN-B reporter gene in transfected 293T cells. Meanwhile, lung impairment was not involved in all members of the p.G166E and p.G207E family cases (9, 18). Besides, p.G207E families' patients presented with livedo reticularis and suppurative necrosis of the skin rather than typical chilblain lesions. These families also presented with peculiar features, including light sensitivity, hair loss, abnormal thyroid function, and recurrent sinusitis (9, 18). Above all, we conclude that the clinical phenotypes vary in relation to the different genotypes of SAVI.

Previous research has indicated that SAVI is refractory to corticosteroid and multiple immunosuppressants, while JAK inhibitors may have a curative effect via decreasing the expression of IFN and downstream pro-inflammatory factors. However, when summarizing the 18 patients who had been treated with JAK inhibitors, we found the treatment to be unsatisfactory. Although most JAK inhibitor-treated patients had achieved total or partial transient relief of symptoms, there were six patients who relapsed and two patients who died due to pulmonary complications. The poor therapeutic effect may be explained by the fact found in mouse models that the STING-associated disease depended on T cells but not type I interferon or IRF3 (Interferon Regulating Factor 3) (34-37). Besides, the risk of viral infection might increase in patients treated with JAK inhibitors (5, 7), as infection has been shown to aggravate pulmonary fibrosis in rats (38). Moreover, Saldanha et al. (15) reported on a patient who did not suffer any serious pulmonary infection for 2 years while on immunoglobulin therapy and sulfamethoxazole to prevent infection. Therefore, it can be speculated that preventing infection may delay the aggravation of pulmonary fibrosis and reduce the occurrence of JAK inhibitor side effects. In addition, nitro fatty acids and nitrofuran are direct inhibitors of the STING pathway and could be used to treat STING-related autoimmune diseases in the future (39, 40).

## CONCLUSION

The clinical phenotypes of SAVI are diverse and related to the genotypes. Compared to the patients with p.V155M mutation, the onset of p.N154S mutation was earlier, with skin lesions of greater severity. The efficacy of JAK inhibitors leaves something to be desired based on previous reports, and our data presented here. Using antibiotics plus immunotherapy to prevent infection may improve patient prognosis.

## DATA AVAILABILITY STATEMENT

The original contributions presented in the study are included in the article/supplementary materials, further inquiries can be directed to the corresponding author/s.

## **AUTHOR CONTRIBUTIONS**

YD acquired and analyzed the data and wrote the manuscript draft. XL contributed to design the search criteria and summarized the conclusion. ZZ, JH, and QY made critical revisions to the manuscript. All authors reviewed the manuscript and completed a final approval.

## REFERENCES

- Liu Y, Jesus AA, Marrero B, Yang D, Ramsey SE, Montealegre Sanchez GA, et al. Activated STING in a vascular and pulmonary syndrome. *N Engl J Med.* (2014) 371:507–518. doi: 10.1056/NEJMoa1312625
- Jeremiah N, Neven B, Gentili M, Callebaut I, Maschalidi S, Stolzenberg MC, et al. Inherited STING-activating mutation underlies a familial inflammatory syndrome with lupus-like manifestations. *J Clin Invest.* (2014) 124:5516–20. doi: 10.1172/JCI79100
- Caorsi R, Rice G, Cardinale F, Volpi S, Buoncompagni A, Crow Y, et al. AB1014 enlarging the clinical spectrum of sting-associated vasculopathy with onset in infancy (SAVI). Ann Rheum Dis. (2015) 74(Suppl 2):1237–3. doi: 10.1136/annrheumdis-2015-eular.6115
- Munoz J, Rodiere M, Jeremiah N, Rieux-Laucat F, Oojageer A, Rice GI, et al. Stimulator of interferon genes-associated vasculopathy with onset in infancy: a mimic of childhood granulomatosis with polyangiitis. *JAMA Dermatol.* (2015) 151:872–77. doi: 10.1001/jamadermatol.2015.0251
- Chia J, Eroglu FK, Ozen S, Orhan D, Montealegre-Sanchez G, de Jesus AA, et al. Failure to thrive, interstitial lung disease, and progressive digital necrosis with onset in infancy. J Am Acad Dermatol. (2016) 74:186–9. doi: 10.1016/j.jaad.2015.10.007
- Clarke SL, Pellowe EJ, de Jesus AA, Goldbach-Mansky R, Hilliard TN, Ramanan AV. Interstitial lung disease caused by STING-associated vasculopathy with onset in infancy. *Am J Respir Crit Care Med.* (2016) 194:639–42. doi: 10.1164/rccm.201510-2102LE
- Fremond ML, Rodero MP, Jeremiah N, Belot A, Jeziorski E, Duffy D, et al. Efficacy of the Janus kinase 1/2 inhibitor ruxolitinib in the treatment of vasculopathy associated with TMEM173-activating mutations in 3 children. J Allergy Clin Immunol. (2016) 138:1752–5. doi: 10.1016/j.jaci.2016. 07.015
- Picard C, Thouvenin G, Kannengiesser C, Dubus J-C, Jeremiah N, Rieux-Laucat F, et al. Severe pulmonary fibrosis as the first manifestation of interferonopathy (TMEM173 Mutation). *Chest.* (2016) 150:e65–71. doi: 10.1016/j.chest.2016.02.682
- König N, Fiehn C, Wolf C, Schuster M, Cura Costa E, Tüngler V, et al. Familial chilblain lupus due to a gain-of-function mutation in STING. Ann Rheum Dis. (2017) 76:468–72. doi: 10.1136/annrheumdis-2016-209841
- Manoussakis MN, Mavragani CP, Nezos A, Zampeli E, Germenis A, Moutsopoulos HM. Type I interferonopathy in a young adult. *Rheumatology*. (2017) 56:2241–3. doi: 10.1093/rheumatology/kex316
- Melki I, Rose Y, Uggenti C, Van Eyck L, Fremond ML, Kitabayashi N, et al. Disease-associated mutations identify a novel region in human STING necessary for the control of type I interferon signaling. *J Allergy Clin Immunol.* (2017) 140:543–52 e545. doi: 10.1016/j.jaci.2016.10.031
- 12. Dagher R, Ghiye R, Nicolas G, Feghali H, Fadous KM, Seabra L, et al. Stingassociated vasculopathy with onset in infancy (SAVI): a differential diagnosis of inflammatory interstitial lung disease. *Ann Rheum Dis.* (2017) 76(Suppl 2):406. doi: 10.1136/annrheumdis-2017-eular.4489
- Seo J, Kang J-A, Suh DI, Park E-B, Lee C-R, Choi SA, et al. Tofacitinib relieves symptoms of stimulator of interferon genes (STING)-associated vasculopathy with onset in infancy caused by 2 de novo variants in TMEM173. *J Allergy Clin Immunol.* (2017) 139:1396–9. doi: 10.1016/j.jaci.2016. 10.030
- Gallagher K, Brogan P, Burrows N, Gass J, Bale P, Armon K. STING: associated vasculopathy with onset in infancy (SAVI). *Rheumatology*. (2018) 57:key273.006. doi: 10.1093/rheumatology/key273.006
- Saldanha RG, Balka KR, Davidson S, Wainstein BK, Wong M, Macintosh R, et al. A Mutation outside the dimerization domain causing atypical STINGassociated vasculopathy with onset in infancy. *Front Immunol.* (2018) 9:1535. doi: 10.3389/fimmu.2018.01535
- 16. Yu ZX, Zhong LQ, Song HM, Wang CY, Wang W, Li J, et al. Stimulator of interferon genes-associated vasculopathy with onset in infancy: first case report in China. *Zhonghua Er Ke Za Zhi.* (2018) 56:179–85. doi: 10.3760/cma.j.issn.0578-1310.2018.03.005
- Cao Y, Jiang LP. The challenge of diagnosing SAVI: case studies. *Pediatr* Allergy Immunol Pulmonol. (2019) 32:167–72. doi: 10.1089/ped.2019.1054

- Keskitalo S, Haapaniemi E, Einarsdottir E, Rajamaki K, Heikkila H, Ilander M, et al. Novel TMEM173 mutation and the role of disease modifying alleles. *Front Immunol.* (2019) 10:2770. doi: 10.3389/fimmu.2019.02770
- Shoman W, El Chazli Y, ElSawy I, Arostegui JI. First Egyptian patient with STING-associated vasculopathy with onset in infancy. *Scand J Rheumatol.* (2019) 48:338–9. doi: 10.1080/03009742.2018.1550212
- Volpi S, Insalaco A, Caorsi R, Santori E, Messia V, Sacco O, et al. Efficacy and adverse events during janus kinase inhibitor treatment of SAVI syndrome. J Clin Immunol. (2019) 39:476–85. doi: 10.1007/s10875-019-00645-0
- Zhang Y, Yan XL, Meng C, Song GH, Wang LL. Stimulator of interferon genes-associated vasculopathy with onset in infancy: one case report and literature review. *Chin J Evid Based Pediatr.* (2019) 14:196–200. doi: 10.3969/j.issn.1673-5501.2019. 03.007
- 22. Abid Q, Best Rocha A, Larsen CP, Schulert G, Marsh R, Yasin S, et al. APOL1-Associated collapsing focal segmental glomerulosclerosis in a patient with stimulator of interferon genes (STING)-associated vasculopathy with onset in infancy (SAVI). *Am J Kidney Dis.* (2020) 75:287–90. doi: 10.1053/j.ajkd.2019.07.010
- Balci S, Ekinci RMK, de Jesus AA, Goldbach-Mansky R, Yilmaz M. Baricitinib experience on STING-associated vasculopathy with onset in infancy: a representative case from Turkey. *Clin Immunol.* (2020) 212:108273. doi: 10.1016/j.clim.2019.108273
- Carmela Gerarda Luana R, Virginia M, Gianmarco M, Ivan C, Silvia F, Manuela P, et al. A patient with stimulator of interferon genes-associated vasculopathy with onset in infancy without skin vasculopathy. *Rheumatology*. (2020) 59:905–7. doi: 10.1093/rheumatology/kez444
- Tang X, Xu H, Zhou C, Peng Y, Liu H, Liu J, et al. STING-Associated vasculopathy with onset in infancy in three children with new clinical aspect and unsatisfactory therapeutic responses to tofacitinib. *J Clin Immunol.* (2020) 40:114–22. doi: 10.1007/s10875-019-00690-9
- Barber GN. STING: infection, inflammation and cancer. Nat Rev Immunol. (2015) 15:760–70. doi: 10.1038/nri3921
- Jiaxi W, Lijun S, Xiang C, Fenghe D, Heping S, Chuo C, et al. Cyclic GMP-AMP is an endogenous second messenger in innate immune signaling by cytosolic DNA. *Science*. (2013) 339:826–30. doi: 10.1126/science.1229963
- Osamu T, Shizuo A. Innate immunity to virus infection. *Immunol Rev.* (2009) 227:75–86. doi: 10.1111/j.1600-065X.2008.00737.x
- Palm Noah W, Medzhitov R. Pattern recognition receptors and control of adaptive immunity. *Immunol Rev.* (2009) 227:221–33. doi: 10.1111/j.1600-065X.2008.00731.x
- Hiroki I, N BG. STING is an endoplasmic reticulum adaptor that facilitates innate immune signalling. *Nature*. (2008) 455:674–8. doi: 10.1038/nature07317
- Seng-Ryong W, Leticia C, F GT. The STING pathway and the T cellinflamed tumor microenvironment. *Trends Immunol.* (2015) 36:250–6. doi: 10.1016/j.it.2015.02.003
- Hiroki I, Zhe M, N BG. STING regulates intracellular DNA-mediated, type I interferon-dependent innate immunity. *Nature*. (2009) 461:788–92. doi: 10.1038/nature08476
- Bruce AB. TLRs and innate immunity. Blood. (2009) 113:1399–407. doi: 10.1182/blood-2008-07-019307
- Motwani M, Pawaria S, Bernier J, Moses S, Henry K, Fang T, et al. Hierarchy of clinical manifestations in SAVI N153S and V154M mouse models. *Proc Natl Acad Sci USA*. (2019) 116:7941–50. doi: 10.1073/pnas.18182 81116
- Delphine B, Peggy K, Florent A, Delphine L, Virginia D, Sophie J, et al. Severe combined immunodeficiency in stimulator of interferon genes (STING) V154M/wild-type mice. J Allergy Clin Immunol. (2019) 143:712–25.e5. doi: 10.1016/j.jaci.2018.04.034
- Hella L, Stinson WA, Derek JP, Wei Q, Gowri K, Cathrine AM, et al. STINGassociated lung disease in mice relies on T cells but not type I interferon. *J Allergy Clin Immunol.* (2019) 144:254–66.e8. doi: 10.1016/j.jaci.2019. 01.044
- James DW, Ricardo AI-C, Brock GB, Teresa LA, Amber MS, Cathrine AM, et al. STING-associated vasculopathy develops independently of IRF3 in mice. *J Exp Med.* (2017) 214:3279–92. doi: 10.1084/jem.20171351

- Bennion Brock G, Ingle H, Ai Teresa L, Miner Cathrine A, Platt Derek J, Smith Amber M, et al. A human gain-of-function STING mutation causes immunodeficiency and gammaherpesvirus-induced pulmonary fibrosis in mice. J Virol. (2019) 93:e01806–18. doi: 10.1128/JVI.01806-18
- Louise HA, J BG, Michael R, Kojiro M, R SS, Emari O, et al. Nitro-fatty acids are formed in response to virus infection and are potent inhibitors of STING palmitoylation and signaling. *Proc Natl Acad Sci USA*. (2018) 115:E7768–75. doi: 10.1073/pnas.1806239115
- Haag Simone M, Gulen Muhammet F, Reymond L, Gibelin A, Abrami L, Decout A, et al. Targeting STING with covalent small-molecule inhibitors. *Nature*. (2018) 559:269–73.doi: 10.1038/s41586-018-0287-8

**Conflict of Interest:** The authors declare that the research was conducted in the absence of any commercial or financial relationships that could be construed as a potential conflict of interest.

Copyright © 2020 Dai, Liu, Zhao, He and Yin. This is an open-access article distributed under the terms of the Creative Commons Attribution License (CC BY). The use, distribution or reproduction in other forums is permitted, provided the original author(s) and the copyright owner(s) are credited and that the original publication in this journal is cited, in accordance with accepted academic practice. No use, distribution or reproduction is permitted which does not comply with these terms.