



# **Involving Animal Models in Uterine Transplantation**

Angeline Favre-Inhofer 1.2\*, Marie Carbonnel 1.2, Johanna Domert 3, Nathalie Cornet 1.2, Sylvie Chastant 3, Raphaël Coscas 4.5, François Vialard 2.6,7, Valérie Gelin 2.6, Laurent Galio 2.6, Christophe Richard 2.6, Héla Trabelsi 2.6, Olivier Sandra 2.6, Dominique de Ziegler 1.2, Pascale Chavatte-Palmer 2.6 and Jean-Marc Ayoubi 1.2

<sup>1</sup> Department of Gynaecology and Obstetrics, Foch Hospital, Suresnes, France, <sup>2</sup> Université Paris-Saclay, UVSQ, INRAE, BREED, Jouy-en-Josas, France, <sup>3</sup> NeoCare, ENVT, Université de Toulouse, Toulouse, France, <sup>4</sup> Department of Vascular Surgery, Ambroise Paré University Hospital, AP-HP, Boulogne-Billancourt, France, <sup>5</sup> UMR 1018, Inserm-Paris11 - CESP, Versailles Saint-Quentin-en-Yvelines University, Paris-Saclay University, Boulogne-Billancourt, France, <sup>6</sup> École Nationale Vétérinaire d'Alfort, BREED, Maisons-Alfort, France, <sup>7</sup> Département de Génétique, Laboratoire de Biologie Médicale, CHI de Poissy-St Germain en Laye, Poissy, France

#### **OPEN ACCESS**

#### Edited by:

Vijay S. Gorantla, Wake Forest Baptist Medical Center, United States

#### Reviewed by:

Diego Raimondo, University of Bologna, Italy Fatih Zor, Wake Forest School of Medicine, United States Yalcin Kulahci, Wake Forest School of Medicine, United States

# \*Correspondence:

Angeline Favre-Inhofer favreangeline@yahoo.fr

#### Specialty section:

This article was submitted to Obstetrics and Gynecology, a section of the journal Frontiers in Surgery

Received: 07 December 2021 Accepted: 24 January 2022 Published: 23 February 2022

#### Citation:

Favre-Inhofer A, Carbonnel M, Domert J, Cornet N, Chastant S, Coscas R, Vialard F, Gelin V, Galio L, Richard C, Trabelsi H, Sandra O, de Ziegler D, Chavatte-Palmer P and Ayoubi J-M (2022) Involving Animal Models in Uterine Transplantation. Front. Surg. 9:830826. doi: 10.3389/fsurg.2022.830826 **Background:** Absolute uterine factor infertility affects 0. 2% women of childbearing age around the world. Uterine transplantation (UTx) is a promising solution for many of them since the first birth from UTx was described by the Swedish team in 2014. The success of Utx in humans has become possible after a systematic and meticulous approach involving years of research on animal models. To date, more than 80 UTx procedures have been performed worldwide and 30 children were born.

**Material and Method:** This review summarizes the research preparation conducted in animals before beginning UTx in humans. It focuses on the advantages and limits of each animal model, their place in surgical training, and current contribution in research to improve UTx successes in humans. The different steps in the process of UTx have been analyzed, such as imaging, surgery, ischemia-reperfusion effects, rejection markers, immunosuppressive treatment, and pregnancy.

**Conclusion:** Animal models have played an essential role in the implementation of UTx, which is a highly complex procedure. While respecting the 3R requirements (replacement, refinement, and reduction), the surgical training using large animal models, such as notably ewes remain irreplaceable for teams wishing to initiate a UTx program. Furthermore, animal models are still mandatory in current research to improve the success rates of UTx in humans as well as to reduce the morbidity associated with this experimental infertility treatment.

Keywords: uterus, transplantation, surgery, sheep, animal, animal models

#### INTRODUCTION: THE SWEDISH MODEL

1

Absolute Uterine factor infertility affects one in 500 women of childbearing age (1). These women's options for bearing a child are adoption, surrogate motherhood, or uterine transplantation (UTx). The first livebirth after UTx in women occurred in 2014 in Sweden (2), as part of the first world UTx series. Among nine UTx performed, seven were successful and eight healthy children were born (3). This high rate of success resulted from a long and meticulous preparation.

Using an animal model is a preliminary and mandatory step to any surgical innovation as mentioned in Moore's criteria and the idea, development, exploration, assessment, long-term study (IDEAL) concept (4, 5). In 2009, the International Federation of Gynecology and Obstetrics (FIGO) recommended preliminary studies in several animal models, such as non-human primate prior to undertaking UTx (6).

The Swedish team, led by Mats Brännström, studied all aspects of UTx in numerous animal models during more than a decade before performing their first trial in humans. They worked initially on mice and rats and reported the first livebirth after UTx in syngeneic mice in 2003 (7) and after allotransplantation in 2010 (8). They subsequently worked on larger animal models, such as sows since 2004 (9) and ewes since 2005 leading to the first livebirth after auto-transplantation reported in 2010 (10). Ultimately, this team worked on baboons in 2008. Based on the experience gained using animal models, Brännström's designed a human protocol. Despite accomplishments achieved in humans, they still train regularly on sheep for practicing surgery because it is the model closest to humans.

The challenge is to stay ahead in this high-level set fertility performances while respecting the ethical aspects of animal research, represented among others by the 3R system, such as replacement, refinement, and reduction (11).

We searched articles in English in PubMed using the Keywords: "uterus," "uterine," "transplant," "transplantation," and subsequently AND mice, AND rat, AND pig, AND sheep, AND ewe, AND macaque, and AND baboon. We excluded all reviews, articles on other topics, articles not in English, articles published before 2000. We excluded some animal models because they had limited impact (rabbits, dogs, and cats).

In this review, we describe the strengths and weaknesses of the different animal models. In addition, we explain their respective contribution in different aspects of UTx notably, in terms of surgical training and research (imaging, surgery, ischemia-reperfusion, rejection, immunosuppressive treatment, and gestations). Finally, we look at some possible future research projects based on animal models.

# STRENGTHS AND WEAKNESSES OF THE VARIOUS ANIMAL MODELS

Advantages and disadvantages of different animal models for UTx are described in **Table 1**.

The first successful UTx using an animal model was conducted in rodents. This species is easily available and has perfectly known physiology, immunology, reproduction, and genetics. Moreover, practicing UTx with a syngeneic model permits to avoid immune reaction (12, 13). Gestation period is short allowing an easy and repeated study. The cost of the procedure is relatively low, and studies can be made on numerous animals. The main drawback is its anatomical size. Indeed, for the surgical training, small animals are unfortunately inappropriate because of the size difference with humans. This is especially the case when vessel dissection and anastomosis are performed. It is therefore essential to practice surgery on large animals.

However, choosing the right large-animal model, however, is difficult. Studies were led on pigs (9, 14), which have similar vascular anatomy. Unfortunately, the pelvic anatomy is very different from that of humans. The uterus of the pig is composed of two long horns of 1 m each, making hysterectomy and anastomoses difficult and different from humans. In spite of these differences, some research was conducted: a heterotopic allogeneic model in mini-pigs (15) usable for basic research and an auto-transplantation model using the ovarian vein (16). Gestation is about one-third of the humans (110 days) with a large litter size. For most teams, the pig model can be used for research, but is not the right animal model for practicing transplantation surgery in preparation for the human UTx.

Ewes represent a better model than pigs because of their similarity with humans in terms of body size, pelvic anatomy, and uterine vessel size (17). It is the best animal model for surgical training in UTX (18). Uterine arterial vascularization is very similar to that of humans, but the venous drainage is quite different. There are two utero-ovarian veins in the ewe while there are two uterine veins and two ovarian veins in women (19). Furthermore, the uterus is bicornuate in ewes (**Figure 1**). The difficulty lies in the risk of ileus blockage and difficulty of recovering the rumination process. Sheep are phylogenetically relatively far from humans in terms of immunosuppression processes, making research in this field difficult. The gestation time is nearly half of that observed in human (145 days), with 1–2 fetuses of human size. This facilitates studying pregnancies and the development of lambs.

Non-human primates appear as a very good model for UTx notably, because anatomy and more specifically, vascular anatomy is very similar to that of humans. Cynomolgus and rhesus macaques (20) were used as UTx model but surgery is difficult because of the small size of macaques and their vessels. Another limitation is the reduced fertility with monthly ovulation, single and long pregnancy. Moreover, the cervix is angled, which makes cervical biopsies and embryo transfers problematic. For these reasons, trials were performed in baboons (21), that are bigger but still half the size of human beings. Their cervices are also linear. Nevertheless, even if non-human primates offer a model of choice because of their anatomical and phylogenetic similarities to humans, their use is ethically very difficult, and their cost remains high. The availability of these species for transplantation research is therefore very limited. Thus, although these were necessary before initiating the world first UTx cases, the primate model is not appropriate any more for current research or training in view of UTx.

#### **SURGICAL TRAINING**

Starting a new UTx program is a complex multidisciplinary process. UTx is more complex than other major live donor transplantation procedures.

Live donor surgery is a far more extensive procedure than a simple hysterectomy. The uterine vessels must be preserved, which enhances the difficulty and can lead to major complications. The dissection of uterine veins is complex due to

**TABLE 1** Advantages and disadvantages of different animal models for UTx.

Species		Advantages	Disadvantages	
V.2 Contraction of the contracti		Availability Syngeneic model Ethical acceptability Cost Fertility Short pregnancy (19–20 days)	Size Phylogenetic difference	
		Size Similar uterine and pelvic vascular anatomy Availability Fertility Longer pregnancy (1/3 of human pregnancy)	Pelvic and uterine anatomy Small size of vessels Phylogenetic distance Cost Limited ethical acceptability Phylocotous	
		Size Pelvic anatomy Vessel size Availability Longer pregnancy (1/2 of human pregnancy)	Venous uterine drainage Postoperative recovery Phylogenetic distance Cost Limited ethical acceptability Only one or two offspring in general	
	Macaque	Pelvic anatomy Uterine anatomy	Size Small size of vessels Angled cervix Limited availability Cost Very limited ethical acceptability Limited fertility Longer pregnancy (around 180 days) Only one or two offspring in general	
	Baboon	Size Pelvic anatomy Uterine anatomy Linear cervix Phylogenetically close to human	Availability Cost Ethics limitations Very limited ethical acceptability Longer pregnancy (around 180 days)	

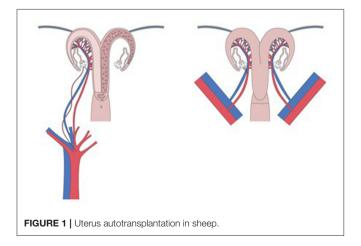

their proximity to the ureters and the number of small venous branches. A complete ureterolysis and removal of a patch of the internal iliac vessels is also necessary. Moreover, substantial portions of the uterine ligaments, an extensive sheet of bladder peritoneum, and part of the vagina are also needed for the anastomosis with the recipient. The duration of the live donor surgery—removal of the uterus—in the hands of the high-skilled Swedish team was 10–13 h (22). The introduction of robotic surgery was shown to improve the dissection and postoperative recovery, though the surgery duration was not reduced (23).

The recipient's surgical operation is performed by laparotomy. The first step is the dissection of the vaginal vault from the bladder and rectum. The external iliac vessels are then exposed, and the uterine graft is placed in the orthotopic position with end–to-side anastomoses between uterine vessels and iliac extern vessels. The average duration of surgery for the recipient lasts close to 5 h (22). Microsurgery skills using 7.0 sutures are needed for vascular anastomoses. Transplantectomy is necessary in 20% of cases mainly due to thrombosis (3). The different steps are represented in **Figure 2**.

A meticulous preparation and optimal settings are necessary components for the responsible introduction of UTx. Moreover, prior surgical training on animal models is seminal for success. Building a UTx-dedicated team through training on a large-animal model is mandatory before performing the UTx in humans (24). Kisu et al. noticed an 82% success rate when having gained UTx expertise in an animal model and 55.6% without expertise (25). The surgical team should involve both gynecologic surgeons with oncologic skills and transplant surgeons mastering microsurgery and robotics procedures. The ewe autotransplantation training protocol used by the authors is available in the attached video and in **Figure 3**. The different steps of the surgery, performed after laparotomy, are close to human dissection of uterine arteries and utero-ovarian veins, freeing and retrieval of the uterus, flushing vessels on Back table, and replacing it in an orthotopic position using end-to-side vascular

anastomosis with external iliac vessels. One ewe is used as donor and recipient in accordance with the 3R. We found out that in ewes, achieving uterine dissection is possible after five cases and arterial and venous anastomoses are reproducible after seven and nine cases, respectively (17).

### **BASIC RESEARCH**

The contribution of different animal models to UTx is summarized in Table 2.

Different questions at each step of the UTx process were provided by research in different animal models as illustrated in **Figure 4**. The selection of the candidates (compatible donors

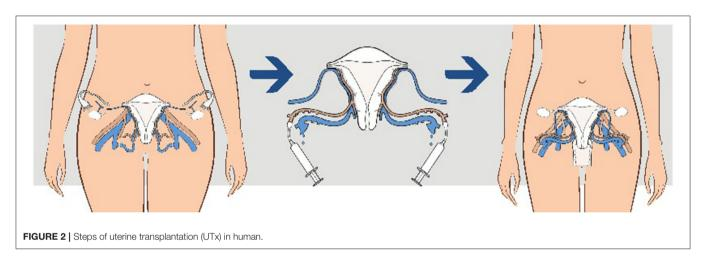

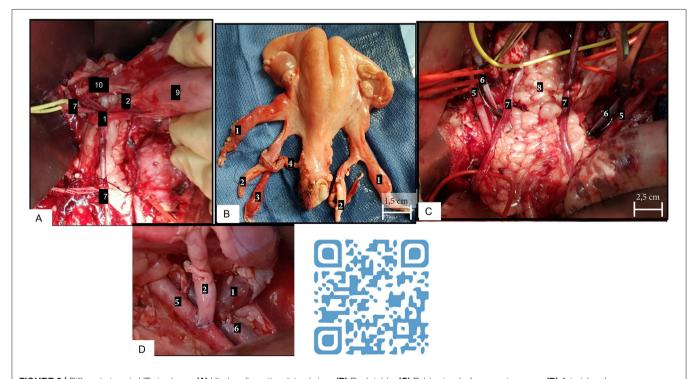

FIGURE 3 | Different steps in UTx in sheep. (A) Uterine dissection, lateral view. (B) Back table. (C) Pelvic view before anastomoses. (D) Arterial and venous latero-terminal anastomoses. (1) Utero-ovarian vein; (2) uterine artery; (3) umbilical artery; (4) cervico-uterine arterial branch; (5) external iliac artery; (6) external iliac vein; (7) ureter; (8) rectum; (9) uterine horn; and (10) cervix.

Animal Models in Uterine Transplantation

TABLE 2 | Uterine transplantation (UTx) studies in animal models.

	Selection	Transplantation techniques	Pregnancy	Ischemia studies	Rejection studies	Bioengineering
20~		Syngeneic heterotopic transplantation (7, 15, 26) Allogeneic heterotopic transplantation (27–29)	Achieved (7, 30) In utero exposure of cyclosporine A (8)	24–48 h cold ischaemic preservation (26)	Rejection patterns (27) Immunosuppression with cyclosporine A (28) Leukocyte subtypes in rejection (31)	
		Inbred heterotopic transplantation (32, 33) Allogeneic heterotopic transplantation (34, 35) Syngeneic orthotopic transplantation (13, 36, 37) Allogeneic orthotopic transplantation (38–40)	Achieved in syngeneic (13) and in allogeneic (34) Effect on tacrolimus on offspring (38)	4 h warm ischemia study (37) Remifentanil (41), Melatonin and Glycine (42) or cannabinoid agonist JWH-133 (43) decrease ischemia-reperfusion injury Using Histidine-Tryptophan-Ketoglutarate with acetyl L-carnitine (44) or Custodioi-N (45) for uterus preservation	Immunosuppression (34) Effects of cyclosporine A (39) Effects of tacrolimus (40)	Uterus decellularization (46–48) and recellularizing (49, 50) Bioengineered patches in decellularized uterus permits pregnancy (51) Immune response in transplanted decellularized uterus (36)
3		Auto-transplantation (9) Heterotopic (15) and orthotopic (52, 53) allogeneic transplantation		Early reperfusion events (9)	Immunosuppression with tacrolimus and cyclosporine (15)	
	MRI study (54) Multispectral imaging laparoscopy (55) Indocyanine green angiography (56) Angiography (57)	One horn auto-transplantation (58) Orthotopic auto-transplantation (10, 17–19, 55, 59–63) and allotransplantation (64, 83) Laparoscopic auto-transplantation (57)	Achieved in auto-transplantation (64) and allo- transplantation (10)	Early reperfusion events (19, 58, 65) Long cold ischemia evaluation (18, 63) Normothermic ex vivo reperfusion model (66)	Immunosuppression with cyclosporine (64)	Uterus decellularization (67 Recellularization in bioactiv uterus scaffolds (68)
aboon						
		Autotransplantation (69) Autotransplantation with end-to-side or end-to-end anastomoses (21) Autotransplantation with utero-ovarian anastomoses only (30) Autotransplantation using uterine and ovarian pedicles (70) Allogeneic orthotopic transplantation (68, 71)	Achieved in autotransplantation (30)	Long-term reperfusion (69)	Immunosuppression protocol (71) Long-term graft survival (72)	
acaque						
	Indocyanine green angiography (73, 74)	Autotransplantation (73, 75) Orthotopic allotransplantation (20, 76)	Achieved in autotransplantation (20) and allotransplantation (77)	Evaluation of warm ischemia (78)	Immunosuppression protocol (79, 80)	

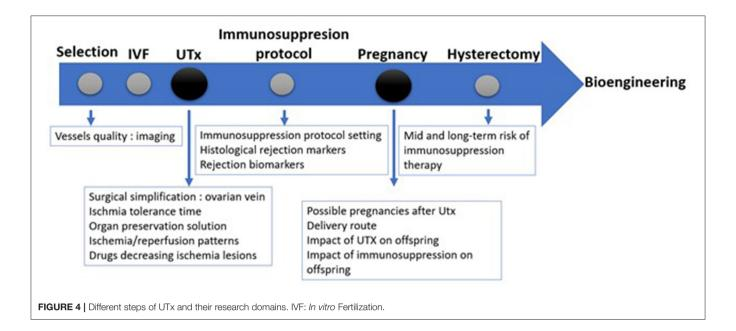

and recipients) is the first step. The use of appropriate imaging is mandatory to assess the vessel quality. Before surgery, *in vitro* fertilization (IVF) is performed to obtain enough embryos as fallopian tubes are removed during surgery due to devascularization. Afterward, UTx is realized. Immunosuppression is introduced right away and after assuring that there is no rejection, the embryo can be transferred. Delivery is achieved *via* caesarean section and the uterus is removed after one or two pregnancies.

# Selection: Imaging

Selection of the donor is essential and requires imaging to assess the quality of the graft and its vascularization preoperatively as postoperatively. There are no studies using animal research that looked at CT angiography (CTA), digital subtraction angiography (DSA), and magnetic resonance angiography (MRA) to preoperatively evaluate the "quality" of uterine arteries. Imaging was, however, used in animals to ascertain the quality of the vascularization of the graft after surgery.

A Doppler examination is often used pre- or postoperatively to visualize the blood flow in the transplanted uterus (17). An implantable Doppler Cook-Swartz has been used in ewes (56) to monitor the blood flow postoperatively. This invasive technique used a small ultrasound sensor fixed near the anastomosis to ascertain its permeability.

In addition, MRI was used in ewes, first to define the surgery's feasibility (54) and second (81) to postoperatively analyze the graft. Coupled with ultrasonography, the measurement of uterine size as well as assessment of the presence or absence of graft edema or of an eventual thrombosis of the anastomoses were enabled.

Indocyanine green (ICG) is injected intravenously and identified with a special camera obtaining images of very small vessels intraoperatively. The value of the technique has been proved in the ewe (56) and macaque (73). It can reveal the

vascularization of the donor and so show possible anatomical variations. ICG angiography proved that a unique uterine artery on one side in macaque vascularizes both sides of the uterus, cervix, and oviducts (74), while one ovarian artery do not vascularize the cervix and contralateral oviduct. In the ewe (56), ICG angiography enabled evaluation of the permeability of anastomoses and could be repeated when a stenosis is noticed.

Additionally, the multispectral imaging laparoscopy has been used in an autotransplantation ewe model to visualize the organ oxygen saturation during the procedure (82).

In human research, arteriography is the best imaging approach to assess vessels before performing UTx (83). Further studies in animals should be conducted to test other less invasive imaging techniques than arteriography before UTx for evaluating uterine arteries and try to find an appropriate way for imaging veins, as nothing is available to date.

## Surgery

Several surgical techniques were developed to simplify the UTx procedure. The aim of these simplifications was to either reduce the surgical time or test new surgical techniques before implementing them in humans.

In rodents (15, 32), due to the small vessel size, aorta and vena cava or common iliac vessels are collected to perform UTx forcing the sacrifice of the donor. The vessels are anastomosed to the aorta and caudal vena cava of the recipient. This surgical technique enabled much needed basic research. In larger animals, end-to-end anastomoses are performed in a few cases in pigs (9) and in sheep (84). A deceased donor model in sheep was also developed (81), using end-to-side anastomosis of aorta and cava inferior patch to the external iliac vessels.

To use a deceased donor, a technique of perfusion *via* the femoral and/or external iliac artery in the macaques has shown good perfusion of the uterus. This suggests that it is possible to use this perfusion technique in UTx for brain-dead donor

**TABLE 3** | Classification of acute uterine rejection in endocervical biopsy samples in baboon (71).

Grade	Rejection	Biopsy findings
0	No	Normal morphology
1	Mild	Mild diffuse mixed inflammatory cell infiltrate (mainly lymphocytes). Occasional epithelial apoptotic bodies, focal distribution. Surface epithelium intact. No necrosis
2	Moderate	Moderate, diffuse mixed inflammatory cell infiltrate (mainly lymphocytes). Increased amount of epithelial apoptotic bodies: Reduced thickness surface epithelium possible focal erosion. No necrosis
3	Severe	Significant, diffuse and aggregate, mixed inflammatory cell infiltrate (mainly lymphocytes; neutrophils and eosinophils may be present). Frequent apoptotic bodies. Epithelial erosions, focal to total. Focal necrosis
4	Total necrosis	Necrotic tissue only

instead of classical aorta canulation incompatible with the uterine preservation (85), as successfully demonstrated in humans (86). In sheep (17, 19, 55), macaque (74, 85), and baboon (69), mostly end-to-side anastomoses between uterine vessels and external iliac vessels were performed, which is the surgical technique used in humans. To simplify UTx, some teams used only one-sided anastomoses. Although the graft viability was obtained with this technique, organ perfusion was significantly reduced. A bilateral revascularization of the graft was therefore necessary to allow gestation on a transplanted uterus (20, 87).

In ewes, ovarian veins (17, 19, 55) were used and short-term drainage of the uterus was feasible through a single venous anastomosis (65). A model in macaque showed that using only the ovarian vein compared with the deep uterine vein was less invasive (88). The outcomes in both groups in terms of vascular injuries and uterine function were similar.

This model was translated in humans and showed favorable issues with functional uterus and live birth (89). A uterine autotransplantation in baboons showed good results when using ovarian veins (70). Furthermore, a description of live births in baboons with an angiosome using microsurgically anastomosed utero-ovarian vessels and lacking uterine arteries and veins is a promising research for reducing morbidity of the surgery for donors in humans (30).

# **Ischemia-Reperfusion**

Ischemic injuries occur when the grafts stopped being longer perfused. There are two different types of ischemia: warm and cold. Both are responsible for uterine injuries on all levels: molecular, cellular, and tissue. The ischemia-reperfusion syndrome can lead to acute graft rejection (90). In ovine model, several markers for ischemia-reperfusion were searched using the histological, immunohistochemistry, and molecular biology approaches (17, 19, 65). The increase in some ischemia markers was due to oxidative stress and inflammation induced by ischemia-reperfusion (65).

Warm ischemia can rapidly induce uterine damages. Histopathological changes due to warmth ischemia were studied in cynomolgus monkeys (78). Warm ischemia can cause

permanent damage if it lasts more than 4 h. Within 3 h, there were no histological or functional injuries, and these results that are transposable to the humans. In rats, the injection of Melatonin and Glycine (42), Remifentanil (41), or cannabinoid agonist JWH-133 (43) reduced warm ischemia-reperfusion injuries.

The uterus can tolerate up to 24 h of cold ischemia in mice (26). Grafts were preserved 24 h in a heparinized isotonic saline solution and transplanted successfully. The results showed a good uterine resilience after a long time of cold ischemia. A reperfusion model in ovine (66) was developed to evaluate the tolerance of the uterus for increased cold ischemia times. Uteri were placed for 4–48 h in cold ischemia and reperfused for 48 h in normothermic conditions with a sterile solution which composition was close to blood whereas the temperature and oxygen level can be modified. This showed favorable outcomes with normothermic *ex vivo* reperfusion and allowed to study ischemia-reperfusion markers *ex vivo*.

Several preservation solutions were used in animal models to improve the quality of the grafts. Custodiol-N (45) was better than Custodiol for uterine preservation in rats. Adding acetyl L-carnitine to a Histidine-Tryptophan-Ketoglutarate solution prevented the formation of free radicals (44). Perfadex® (10) containing colloid and dextran 40 was better than saline solution for UTx in sheep. By preventing the interaction of activated neutrophils with the vascular endothelium, it protects microvascularization from inflammatory lesions and prevents edema formation during the graft preservation.

Uterine function is dependent upon ischemia-reperfusion injuries. Further basic research on intra- or postoperative therapies leading to a reduction of these lesions will improve the chances of success of this difficult surgery. The challenge for reducing ischemia is mandatory and, there are two ways to do so: improve surgery and find treatments.

# **Graft Rejection**

Similar to other kinds of transplantation, the uterus can present acute or chronic rejection. Diagnosis of rejection in transplanted organs is made when its functionality decreases leading to several symptoms and blood markers. Uterus rejection is difficult to diagnose because there are no symptoms or blood test expressing uterine functionality. The classification for acute forms uterine rejection in baboons is illustrated in **Table 3** (71), which led to establish the classification that is now used in human UTx.

Non-invasive rejection markers need to be found to facilitate the follow-up of transplanted patients.

# Immunosuppressive Protocol

Immunosuppressive drugs are mandatory to avoid organ rejection in every allotransplantation. After achieving syngeneic UTx, allotransplantation comes with immunological challenges.

The first allogeneic transplantations (27) were achieved in mice and showed the need for immunosuppressive therapy. Without treatment, the inflammation was visible 2 days after transplantation. After 10–15 days, inflammation was maximal, leading to necrotic changes in the graft 28 days after transplantation. Thereafter, cyclosporine A was used in the same model as immunosuppressive therapy. This drug (28) delayed but

did not stop uterine graft rejection in the mid and long course. Moreover, high doses of cyclosporine A (13) reduced the embryo implantation rates and increased the fetal mortality rates. One live birth in an ovine model was obtained with cyclosporine A treatment (91).

Fujimycin was used in a rat model and several full-term gestations were obtained with this treatment. There was, however, a significant failure rate requiring further research (34). A triple immunosuppressive therapy (fujimycin, cyclosporine, and methylprednisolone) enabled a 50% long-term survival rate in a mini-pig model (15). The phylogenetic distance of these models from the human species, however, did not allow the extrapolation of the obtained results.

The first immunosuppressive protocol used in a non-human primate allogeneic UTx was published in 2013 (71). Fujimycin, mycophenolate, and corticoids were combined after proving that a monotherapy of fujimycin was insufficient. In macaques, a protocol using antithymocyte globulin, cyclosporine, tacrolimus, mycophenolate mofetil, and methylprednisolone was used but found to be not enough effective (79). When rituximab was added to this protocol, it enabled a good immunological control (77).

These studies need to be considered with precaution because the human immune response can differ from non-human primates. Research in organ transplantation demonstrated the efficiency of some immunosuppressive protocols in humans whereas they were only partially effective in monkeys (92). More research on immunosuppressive protocols is thus needed to bring the right balance between immunosuppression and complications.

# **Pregnancy**

Uterine transplantation makes sense if the transplanted organ can support the development of the embryo and allow its development to term. From the transplanted uterus, this implies the resumption of endometrial receptivity and a vascularization compatible with placental development and adequate vascularization to allow placentation and proper exchanges with the fetus.

In mice (7), gestation was obtained after embryo transfer in a syngenetic heterotopic model. The offspring of transplanted dams had the same development, growth or fertility as compared with control. A syngenetic orthotopic UTx model in rats (13) has also enabled gestation. There was more miscarriage in the transplanted animals: out of eight gestations, only one led to a successful vaginal birth, with numerous dystocia. This suggested the need of caesarean section for delivery after UTx. In rats, two male rats were born after UTx and their development was normal. Gestation was achieved in an orthotopic allotransplantation in rats (34, 38) with a higher miscarriage rate in transplanted animals. There were discordant data about the number of offspring at birth. In the first study (34), the number of raccoons was lower in the transplanted group, but in the second (38), the opposite was seen. Delivery occurred by caesarean section. The male raccoons from the transplanted uteri were larger than controls but there was no difference in female raccoons.

The first gestation in a UTx sheep model (13) occurred after autotransplantation. The gestation rate was similar in the transplanted group compared with controls. Three gestations resulted in the birth of two lambs, born by C-section, in good health. Uterine torsion was diagnosed in the third gestation, demonstrating the necessity of a good uterine ligament fixation.

There were gestations using an ovine model of allotransplantation in 2011 (91). Twelve ewes underwent transplantation and five could be selected for gestation. Frozen embryos were transferred in two ewes, one of which failed to be pregnant and the other had an extrauterine pregnancy. Fresh embryos were transferred to three other ewes, of which one did not get pregnant, one had a miscarriage, and one went to term. The lamb was born by the caesarean section 10 days before term. The analysis of its vital parameters showed no difference with those published in other studies on preterm lambs.

Gestation was first achieved in 2012 in an auto-transplantation model (20) in the macaque. An emergency caesarean section was performed because of placental abruption. The baby macaque showed signs of fetal distress and was not reanimated for ethical reasons. Normal fetal development was observed at post-mortem examination. Pregnancy was achieved lately in the macaque uterus allotransplantation (77). Gestation was attempted for three macaques in allotransplantation but only one could give birth after 3 miscarriages. A caesarean section was performed, and the offspring showed good development.

Normal pregnancies are possible in all animal models, but transplanted uterus bring more miscarriages. There are cases of fetal distress, uterine torsion, extrauterine pregnancy, and the need to practice a caesarian section to give birth.

More research is needed nowadays to identify the factors in UTx that are associated with uncomplicated pregnancies and livebirths. Among these factors, the impact of immunosuppressive treatments and UTx itself on long-term development in offspring is still poorly investigated and further studies are needed. Small models, such as rodents can be the prefect model because gestation time is very short and so long-term follow-up is possible.

#### **DISCUSSION AND PERSPECTIVES**

Lately bioengineering has been given new perspectives for uterine replacement (93). Indeed, it should be possible to create an artificial organ using a three-dimensional scaffold that would be cellularized with stem cells. This would make immunosuppressive therapy unnecessary.

Experiments on uterus decellularization were performed in rats (36). A patch of collagen and bone marrow-derived mesenchymal stem cells was inserted in a severely injured uterus. This patch has allowed an increased ability of endometrium, uterine muscle, and microvasculature regeneration (94). A matrix has been partially decellularized and has been transplanted (51). This transplanted uterus gave birth, but placentation occurred only on the cellularized patches.

Lately (95), a pregnancy was carried out using a rabbit model with an autologous cell-seeded engineered uterus. These uteri allowed fetal development and livebirth.

# CONCLUSION

The use of animal models has played an essential role in the implementation of UTx in humans. Surgical training using large animal models is mandatory for any team wishing to initiate an UTx project. Research using animal models aiming at simplifying this complex new procedure is still necessary using animals even if 3R must be respected as much as possible. Hopefully, bioengineering will come up with an artificial uterus model, which will 1 day bring us the perfect mean for freeing us from animal models.

# **REFERENCES**

- Johannesson L, Järvholm S. Uterus transplantation: current progress and future prospects. *Int J Womens Health.* (2016) 8:43. doi: 10.2147/IJWH.S75635
- Brännström M, Johannesson L, Bokström H, Kvarnström N, Mölne J, Dahm-Kähler P, et al. Livebirth after uterus transplantation. *Lancet*. (2015) 385:607– 16. doi: 10.1016/S0140-6736(14)61728-1
- Brännström M, Belfort MA, Ayoubi JM. Uterus transplantation worldwide: clinical activities and outcomes. Curr Opin Organ Transplant. (2021) 26:616– 26. doi: 10.1097/MOT.000000000000936
- 4. Moore FD. Ethical problems special to surgery. *Arch Surg.* (2000) 135:14. doi: 10.1001/archsurg.135.1.14
- McCulloch P, Altman DG, Campbell WB, Flum DaR, Glasziou P, Marshall JC, et al. No surgical innovation without evaluation: the IDEAL recommendations. Lancet. (2009) 374:1105–12. doi: 10.1016/S0140-6736(09)61116-8
- Milliez J. Uterine transplantation. Int J Gynecol Obstet. (2009) 106:270. doi: 10.1016/j.ijgo.2009.03.045
- Racho El-Akouri R, Kurlberg G, Brännström M. Successful uterine transplantation in the mouse: pregnancy and post-natal development of offspring. Hum Reprod. (2003) 18:2018–23. doi: 10.1093/humrep/deg396
- Groth K, Brännström M, Mölne J, Wranning CA. Cyclosporine A exposure during pregnancy in mice: effects on reproductive performance in mothers and offspring. *Hum Reprod.* (2010) 25:697–704. doi: 10.1093/humrep/dep470
- 9. Wranning CA, El-Akouri RR, Lundmark C, Dahm-Kahler P, Molne J, Enskog A, et al. Auto-transplantation of the uterus in the domestic pig (Sus scrofa): Surgical technique and early reperfusion events. *J Obstet Gynaecol Res.* (2006) 32:358–67. doi: 10.1111/j.1447-0756.2006.00426.x
- Wranning CA, Marcickiewicz J, Enskog A, Dahm-Kahler P, Hanafy A, Brannstrom M. Fertility after autologous ovine uterine-tubal-ovarian transplantation by vascular anastomosis to the external iliac vessels. *Hum Reprod.* (2010) 25:1973–9. doi: 10.1093/humrep/deq130
- MacArthur Clark J. The 3Rs in research: a contemporary approach to replacement, reduction and refinement. Br J Nutr. (2018) 120:S1–7. doi: 10.1017/S0007114517002227
- Racho El-Akouri R, Kurlberg G, Dindelegan G, Mölne J, Wallin A, Brännström M. Heterotopic uterine transplantation by vascular anastomosis in the mouse. *J Endocrinol.* (2002) 174:157–66. doi: 10.1677/joe.0.1740157
- Wranning CA, Akhi SN, Diaz-Garcia C, Brannstrom M. Pregnancy after syngeneic uterus transplantation and spontaneous mating in the rat. *Hum Reprod.* (2011) 26:553–8. doi: 10.1093/humrep/deq358
- Sieunarine K, Zakaria FBP, Boyle DCM, Corless DJ, Noakes DE, Lindsay I, et al. Possibilities for fertility restoration: a new surgical technique. *Int Surg.* (2005) 90:249–56. doi: 10.1016/j.fertnstert.2005.07.1229
- Avison DL, Defaria W, Tryphonopoulos P, Tekin A, Attia GR, Takahashi H, et al. Heterotopic uterus transplantation in a swine model. *Transplantation*. (2009) 88:465–9. doi: 10.1097/TP.0b013e3181b07666
- Dion L, Le Lous M, Nyangoh Timoh K, Levêque J, Arnaud A, Henri-Malbert C, et al. Single bilateral ovarian venous return in uterine transplant: validation in an orthotopic auto-transplant model in the Yucatan minipig. *J Gynecol Obstet Hum Reprod.* (2021) 50:102059. doi: 10.1016/j.jogoh.2021.102059

# **AUTHOR CONTRIBUTIONS**

AF-I, MC, and JD wrote the manuscript. AF-I and JD collected the data. NC, SC, RC, FV, VG, LG, CR, HT, OS, DdZ, PC-P, and J-MA read and edited the manuscript. All authors approved the submitted version.

# **ACKNOWLEDGMENTS**

Surgery platform facility CIMA, DOI: MIMA2, INRAE, 2018. Microscopy and Imaging Facility for Microbes, Animals and Foods, https://doi.org/10.15454/1.5572348210007727E12.

- Favre-Inhofer A, Carbonnel M, Revaux A, Sandra O, Mougenot V, Bosc R, et al. Critical steps for initiating an animal uterine transplantation model in sheep: experience from a case series. *Int J Surg.* (2018) 60:245–51. doi: 10.1016/j.ijsu.2018.11.017
- Andraus W, Ejzenberg D, Santos R, Mendes L, Arantes R, Baracat E, et al. Sheep model for uterine transplantation: the best option before starting a human program. Clinics. (2017) 72:178–82. doi: 10.6061/clinics/2017(03)08
- Dahm-Kähler P, Wranning C, Lundmark C, Enskog A, Mölne J, Marcickiewicz J, et al. Transplantation of the uterus in sheep: methodology and early reperfusion events. J Obstet Gynaecol Res. (2008) 34:784–93. doi: 10.1111/j.1447-0756.2008.00854.x
- Mihara M, Kisu I, Hara H, Iida T, Araki J, Shim T, et al. Uterine autotransplantation in cynomolgus macaques: the first case of pregnancy and delivery. *Hum Reprod.* (2012) 27:2332–40. doi: 10.1093/humrep/des169
- Johannesson L, Enskog A, Dahm-Kähler P, Hanafy A, Chai D, Mwenda JM, et al. Uterus transplantation in a non-human primate: long-term follow-up after autologous transplantation. *Hum Reprod.* (2012) 27:1640– 8. doi: 10.1093/humrep/des093
- Brännström M, Johannesson L, Dahm-Kähler P, Enskog A, Mölne J, Kvarnström N, et al. First clinical uterus transplantation trial: a six-month report. Fertil Steril. (2014) 101:1228–36. doi: 10.1016/j.fertnstert.2014.02.024
- Brännström M, Dahm-Kähler P, Kvarnström N. Robotic-assisted surgery in live-donor uterus transplantation. Fertil Steril. (2018) 109:256–7. doi: 10.1016/j.fertnstert.2017.12.007
- Brännström M, Diaz-Garcia C, Hanafy A, Olausson M, Tzakis A. Uterus transplantation: animal research and human possibilities. Fertil Steril. (2012) 97:1269–76. doi: 10.1016/j.fertnstert.2012.04.001
- Kisu I, Kato Y, Obara H, Matsubara K, Matoba Y, Banno K, et al. Emerging problems in uterus transplantation. BJOG. (2018) 125:1352–6. doi: 10.1111/1471-0528.15230
- Racho El-Akouri R, Wranning CA, Mölne J, Kurlberg G, Brännström M. Pregnancy in transplanted mouse uterus after long-term cold ischaemic preservation. *Hum Reprod.* (2003) 18:2024–30. doi: 10.1093/humrep/ deg395
- El-Akouri RR, Mölne J, Groth K, Kurlberg G, Brännström M. Rejection patterns in allogeneic uterus transplantation in the mouse. *Hum Reprod.* (2005) 21:436–42. doi: 10.1093/humrep/dei349
- Wranning CA, El-Akouri RR, Groth K, Mölne J, Parra A, Brännström M. Rejection of the transplanted uterus is suppressed by cyclosporine A in a semi-allogeneic mouse model. *Hum Reprod.* (2007) 22:372–9. doi: 10.1093/humrep/del410
- Yu S, Xie B, Zhang L, Song Y, Yang Y, An K, et al. Live birth after cervical ectopic uterus transplantation in mice. Am J Transplant. (2020) 20:2226– 33. doi: 10.1111/ajt.15831
- Beran B, Arnolds K, Shockley M, Rivas K, Medina M, Escobar PF, et al. Livebirth and utero-placental insufficiency in Papio hamadryas baboons with uterus angiosome perfused by bilateral utero-ovarian microsurgical anastomoses alone. *Hum Reprod.* (2017) 32:1819–26. doi: 10.1093/humrep/dex242
- 31. Groth K, Akouri R, Wranning CA, Molne J, Brannstrom M. Rejection of allogenic uterus transplant in the mouse: time-dependent and

- site-specific infiltration of leukocyte subtypes. Hum Reprod. (2009) 24:2746-54. doi: 10.1093/humrep/dep248
- Wranning CA, Akhi SN, Kurlberg G, Brännström M. Uterus transplantation in the rat: Model development, surgical learning and morphological evaluation of healing. *Acta Obstet Gynecol Scand.* (2008) 87:1239– 47. doi: 10.1080/00016340802484966
- Jiga LP, Lupu CM, Zoica BS, Ionac M. Experimental model of heterotopic uterus transplantation in the laboratory rat. Microsurgery. 10.1002/micr.10134. (2003);23:246–50. doi: 10.1002/micr.10134
- Díaz-García C, Akhi SN, Wallin A, Pellicer A, Brännström M. First report on fertility after allogeneic uterus transplantation. *Acta Obstet Gynecol Scand*. (2010) 89:1491–4. doi: 10.3109/00016349.2010.520688
- Padma AM, Alsheikh AB, Song MJ, Akouri R, Akyürek LM, Oltean M, et al. Immune response after allogeneic transplantation of decellularized uterine scaffolds in the rat. *Biomed Mater.* (2021) 16. doi: 10.1088/1748-605X/abfdfe
- 36. Padma AM, Alshaikh AB, Song MJ, Akouri R, Oltean M, Brännström M, et al. Decellularization protocol-dependent damage-associated molecular patterns in rat uterus scaffolds differentially affect the immune response after transplantation. J Tissue Eng Regen Med. (2021) 15:674–85. doi: 10.1002/term.3217
- Díaz-García C, Akhi SN, Martínez-Varea A, Brännström M. The effect of warm ischemia at uterus transplantation in a rat model. Acta Obstet Gynecol Scand. (2013) 92:152–9. doi: 10.1111/aogs.12027
- Díaz-García C, Johannesson L, Shao R, Bilig H, Brännström M. Pregnancy after allogeneic uterus transplantation in the rat: perinatal outcome and growth trajectory. Fertil Steril. (2014) 102:1545–52.e1. doi: 10.1016/j.fertnstert.2014.09.010
- Groth K, Akhi SN, Mölne J, Wranning CA, Brännström M. Effects of immunosuppression by cyclosporine A on allogenic uterine transplant in the rat. Eur J Obstet Gynecol Reprod Biol. (2012) 163:97–103. doi: 10.1016/j.ejogrb.2012.03.026
- Akhi SN, Diaz-Garcia C, El-Akouri RR, Wranning CA, Mölne J, Brännström M. Uterine rejection after allogeneic uterus transplantation in the rat is effectively suppressed by tacrolimus. Fertil Steril. (2013) 99:862–70. doi: 10.1016/j.fertnstert.2012.11.002
- Atalay YO, Aktas S, Sahin S, Kucukodaci Z, Ozakpinar OB. Remifentanil protects uterus against ischemia-reperfusion injury in rats. *Acta Cir Bras.* (2015) 30:756–61. doi: 10.1590/S0102-865020150110000006
- Zitkute V, Kvietkauskas M, Maskoliunaite V, Leber B, Ramasauskaite D, Strupas K, et al. Melatonin and glycine reduce uterus ischemia/reperfusion injury in a rat model of warm ischemia. *Int J Mol Sci.* (2021) 22:8373. doi: 10.3390/ijms22168373
- Aydogan Kirmizi D, Baser E, Doganyigit Z. The activation of cannabinoid type-2 receptor with JWH-133 protects uterine ischemia/reperfusion-induced damage. *Pharmacology*. (2021) 106:106–13. doi: 10.1159/000511457
- Ugurlu T, Ozogul C, Saribas GS, Gurgen SG, Akyol SN, Kartal B. The effect of antioxidants on angiogenesis in uterine transplantation. *J Obstet Gynaecol*. (2018) 38:382–7. doi: 10.1080/01443615.2017.1316250
- Zitkute V, Kvietkauskas M, Maskoliunaite V, Leber B, Ramasauskaite D, Strupas K, et al. Custodiol-N is superior to custodiol ® solution in experimental rat uterus preservation. *Int J Mol Sci.* (2020) 21:1–10. doi: 10.3390/ijms21218015
- Hellström M, El-Akouri RR, Sihlbom C, Olsson B, Lengqvist J, Bäckdahl H, et al. Towards the development of a bioengineered uterus: comparison of different protocols for rat uterus decellularization. *Acta Biomater.* (2014) 10:5034–42. doi: 10.1016/j.actbio.2014.08.018
- 47. Santoso EG, Yoshida K, Hirota Y, Aizawa M, Yoshino O, Kishida A, et al. Application of detergents or high hydrostatic pressure as decellularization processes in uterine tissues and their subsequent effects on *in vivo* uterine regeneration in murine models. *PLoS ONE*. (2014) 9:e103201. doi: 10.1371/journal.pone.0103201
- Miyazaki K, Maruyama T. Partial regeneration and reconstruction of the rat uterus through recellularization of a decellularized uterine matrix. *Biomaterials*. (2014) 35:8791–800. doi: 10.1016/j.biomaterials.2014.06.052
- Li X, Wang Y, Ma R, Liu X, Song B, Duan Y, et al. Reconstruction of functional uterine tissues through recellularizing the decellularized rat uterine scaffolds by MSCs in vivo and in vitro. Biomed Mater. (2021) 16 035023. doi: 10.1088/1748-605X/abd116

- Padma AM, Tiemann TT, Alshaikh AB, Akouri R, Song MJ, Hellström M. Protocols for rat uterus isolation and decellularization: applications for uterus tissue engineering and 3D cell culturing. *Methods Mol Biol.* (2018) 1577:161–75. doi: 10.1007/7651 2017 60
- 51. Hellström M, Moreno-Moya JM, Bandstein S, Bom E, Akouri RR, Miyazaki K, et al. Bioengineered uterine tissue supports pregnancy in a rat model. *Fertil Steril.* (2016) 106:487–96.e1. doi: 10.1016/j.fertnstert.2016.03.048
- Oliveira E de, Tavares KA da S, Gomes MTV, Salzedas-Netto AA, Sartori MGF, Castro RA, et al. Description and evaluation of experimental models for uterine transplantation in pigs. *Einstein*. (2017) 15:481–5. doi: 10.1590/s1679-45082017ao4066
- Zhang X, Liu J, Wu Q, Liu Z, Yan Z. Uterus Allo-Transplantation in a Swine Model: Long-Term Graft Survival and Reproductive Function. *Med Sci Monit*. (2018) 24:8422–9. doi: 10.12659/MSM.913051
- Gauthier T, Marquet P, Kanoun D, Maubon A, Piver P, Couquet C, et al. Pelvic magnetic resonance imaging in the ewe: a model for experimental gynecologic research. J Obstet Gynaecol Res. (2014) 40:133–8. doi: 10.1111/jog.12141
- 55. Saso S, Petts G, Thum M-Y, Corless D, Boyd M, Noakes D, et al. Achieving uterine auto-transplantation in a sheep model using iliac vessel anastomosis: a short-term viability study. *Acta Obstet Gynecol Scand.* (2015) 94:245–52. doi: 10.1111/aogs.12550
- Kengelbach-Weigand A, Lotz L, Schmid R, Lang W, Beckmann MW, Hoffmann I, et al. Intra- and postoperative blood flow monitoring in a sheep model of uterus transplantation. *In vivo*. (2019) 33:325– 36. doi: 10.21873/invivo.11478
- Sánchez-Margallo FM, Moreno-Naranjo B, Pérez-López M del M, Abellán E, Domínguez-Arroyo JA, Mijares J, et al. Laparoscopic uterine graft procurement and surgical autotransplantation in ovine model. Sci Rep. (2019) 9:8095. doi: 10.1038/s41598-019-44528-1
- Wranning CA, Dahm-KP, Nilsson UA, Enskog A, Br M. Transplantation of the uterus in the sheep: oxidative stress and reperfusion injury after short-time cold storage. *J Obstet Gynaecol Res.* (2008) 34:784–93. doi: 10.1111/.1447-0756.2008.00854.x
- Tricard J, Ponsonnard S, Tholance Y, Mesturoux L, Lachatre D, Couquet C, et al. Uterus tolerance to extended cold ischemic storage after autotransplantation in ewes. Eur J Obstet Gynecol Reprod Biol. (2017) 214:162– 7. doi: 10.1016/j.ejogrb.2017.05.013
- Solomonov E, Marcus Braun N, Siman-Tov Y, Ben-Shachar I. Team preparation for human uterus transplantation: Autologous transplantation in sheep model. Clin Transplant. (2017) 31:e13137. doi: 10.1111/ctr.13137
- Maraschio MA, Larcher JMS, Alcaraz A, Giordano E, Reimondez S, Luján O, et al. Uterus transplantation in a sheep model: novel surgical technique with long-term survival and uterus vitality. First case series in Argentina. *JBRA* Assist Reprod. (2021) 25 557–62. doi: 10.5935/1518-0557.20210035
- Arantes RM, Nacif LS, Pinheiro RS, Rocha-Santos V, de Martino RB, Waisberg DR, et al. Novel technique in a sheep model of uterine transplantation.
   Transplant Proc. (2020) 52:1399–401. doi: 10.1016/j.transproceed.2020.
- Tardieu A, Chazelas P, Faye PA, Favreau F, Nadal-Desbarats L, Sallée C, et al. Changes in the metabolic composition of storage solution with prolonged cold ischemia of the uterus. J Assist Reprod Genet. (2019) 36:1169

  78. doi: 10.1007/s10815-019-01477-y
- Ramirez ER, Ramirez DK, Pillari VT, Vasquez H, Ramirez HA. Modified uterine transplant procedure in the sheep model. *J Minim Invasive Gynecol*. (2008) 15:311–4. doi: 10.1016/j.jmig.2008.01.014
- Carbonnel M, Cornet N, Revaux A, Favre-Inhofer A, Galio L, Raliou M, et al. Analysis of blood parameters and molecular endometrial markers during early reperfusion in two ovine models of uterus transplantation. *PLoS ONE*. (2021) 16:e0251474. doi: 10.1371/journal.pone.0251474
- 66. Padma AM, Truong M, Jar-Allah T, Song MJ, Oltean M, Brännström M, et al. The development of an extended normothermic ex vivo reperfusion model of the sheep uterus to evaluate organ quality after cold ischemia in relation to uterus transplantation. Acta Obstet Gynecol Scand. (2019) 98:1127–38. doi: 10.1111/aogs.13617
- 67. Tiemann TT, Padma AM, Sehic E, Bäckdahl H, Oltean M, Song MJ, et al. Towards uterus tissue engineering: a comparative study of sheep uterus decellularisation. *Mol Hum Reprod.* (2020) 26:167–78. doi: 10.1093/molehr/gaaa009

- Padma AM, Carrière L, Krokström Karlsson F, Sehic E, Bandstein S, Tiemann TT, et al. Towards a bioengineered uterus: bioactive sheep uterus scaffolds are effectively recellularized by enzymatic preconditioning. NPJ Regen Med. (2021) 6:26. doi: 10.1038/s41536-021-00136-0
- Enskog A, Johannesson L, Chai DC, Dahm-Kahler P, Marcickiewicz J, Nyachieo A, et al. Uterus transplantation in the baboon: methodology and long-term function after auto-transplantation. *Hum Reprod.* (2010) 25:1980–7. doi: 10.1093/humrep/deq109
- Han MN, Ramirez H, Ruvalcaba L, Contreras JL, Nyachieo A, Ramirez E. Uterine autotransplantation in the nonhuman primate with preservation of the uterine and ovarian vascular pedicles. *Reprod Sci.* (2018) 26:1329– 35. doi: 10.1177/1933719118765976
- Johannesson L, Enskog A, Molne J, Diaz-Garcia C, Hanafy A, Dahm-Kahler P, et al. Preclinical report on allogeneic uterus transplantation in non-human primates. *Hum Reprod.* (2013) 28:189–98. doi: 10.1093/humrep/des381
- Tryphonopoulos P, Tzakis AG, Tekin A, Johannesson L, Rivas K, Morales PR, et al. Allogeneic uterus transplantation in baboons: surgical technique and challenges to long-term graft survival. *Transplantation*. (2014) 98:e51–6. doi: 10.1097/TP.0000000000000322
- Mihara M, Kisu I, Hara H, Iida T, Yamamoto T, Araki J, et al. Uterus autotransplantation in cynomolgus macaques: intraoperative evaluation of uterine blood flow using indocyanine green. *Hum Reprod.* (2011) 26:3019– 27. doi: 10.1093/humrep/der276
- Kisu I, Banno K, Mihara M, Lin LY, Tsuji K, Yanokura M, et al. Indocyanine green fluorescence imaging for evaluation of uterine blood flow in cynomolgus macaque. PLoS ONE. (2012) 7:e35124. doi: 10.1371/journal.pone.0035124
- Kisu I, Mihara M, Banno K, Hara H, Yamamoto T, Araki J, et al. A new surgical technique of uterine auto-transplantation in cynomolgus monkey: preliminary report about two cases. Arch Gynecol Obstet. (2012) 285:129– 37. doi: 10.1007/s00404-011-1901-2
- Obara H, Kisu I, Kato Y, Yamada Y, Matsubara K, Emoto K, et al. Surgical technique for allogeneic uterus transplantation in macaques. Sci Rep. (2016) 6:35989. doi: 10.1038/srep35989
- Kisu I, Kato Y, Masugi Y, Ishigaki H, Yamada Y, Matsubara K, et al. First successful delivery after uterus transplantation in mhc-defined cynomolgus macaques. J Clin Med. (2020) 9:1–23. doi: 10.3390/jcm9113694
- Adachi M, Kisu I, Nagai T, Emoto K, Banno K, Umene K, et al. Evaluation of allowable time and histopathological changes in warm ischemia of the uterus in cynomolgus monkey as a model for uterus transplantation. *Acta Obstet Gynecol Scand.* (2016) 95:991–8. doi: 10.1111/aogs.12943
- Kisu I, Ishigaki H, Emoto K, Kato Y, Yamada Y, Matsubara K, et al. Long-term outcome and rejection after allogeneic uterus transplantation in cynomolgus macaques. J Clin Med. (2019) 8:1572. doi: 10.3390/jcm8101572
- 80. Kisu I, Mihara M, Banno K, Hara H, Masugi Y, Araki J, et al. Uterus allotransplantation in cynomolgus macaque: a preliminary experience with non-human primate models. *J Obstet Gynaecol Res.* (2014) 40:907–18. doi: 10.1111/jog.12302
- 81. Gauthier T, Bertin F, Fourcade L, Maubon A, Saint Marcoux F, Piver P, et al. Uterine allotransplantation in ewes using an aortocava patch. *Hum Reprod.* (2011) 26:3028–36. doi: 10.1093/humrep/der288
- 82. Clancy NT, Saso S, Stoyanov D, Sauvage V, Corless DJ, Boyd M, et al. Multispectral imaging of organ viability during uterine transplantation surgery in rabbits and sheep. *J Biomed Opt.* (2016) 21:106006. doi: 10.1117/1.JBO.21.10.106006
- Leonhardt H, Thilander-Klang A, Båth J, Johannesson M, Kvarnström N, Dahm-Kähler P, et al. Imaging evaluation of uterine arteries in potential living donors for uterus transplantation: a comparative study of MRA, CTA, and DSA. Eur Radiol. (2021). doi: 10.1007/s00330-021-08350-6
- Wei L, Xue T, Yang H, Zhao GY, Zhang G, Lu ZH, et al. Modified uterine allotransplantation and immunosuppression procedure in the sheep model. PLoS ONE. (2013) 8:e81300. doi: 10.1371/journal.pone.0081300

- Kisu I, Kato Y, Yamada Y, Matsubara K, Obara H, Emoto K, et al. Organ perfusion for uterus transplantation in non-human primates with assumed procurement of a uterus from a brain-dead donor. Transplant Proc. (2016) 48:1266-9. doi: 10.1016/j.transproceed.2015. 12.105
- Chmel R, Pastor Z, Novackova M, Matecha J, Cekal M, Fronek J. Clinical pregnancy after deceased donor uterus transplantation: Lessons learned and future perspectives. *J Obstet Gynaecol Res.* (2019) 45:1458– 65. doi: 10.1111/jog.13992
- Arvin J, Ashrafi M, Lotfi S, Dadvand Meshgin Shahr A, Schomann E, Scheerer K, et al. Experimental uterus transplant in various models: review of surgical techniques. Exp Clin Transplant. (2018) 16:119–26
- 88. Kisu I, Banno K, Mihara M, Hara H, Umene K, Adachi M, et al. A surgical technique using the ovarian vein in non-human primate models of potential living-donor surgery of uterus transplantation. *Acta Obstet Gynecol Scand.* (2015) 94:942–8. doi: 10.1111/aogs.12701
- 89. Testa G, McKenna GJ, Gunby RT, Anthony T, Koon EC, Warren AM, et al. First live birth after uterus transplantation in the United States. *Am J Transplant.* (2018) 18:1270-4. doi: 10.1111/ajt. 14737
- 90. Desrois M, Caus T, Dalmasso C, Lan C, Cozzone P, Bernard M. Expression of the three nitric oxide synthase isoforms and nitric oxide level in the rat heart during cold storage and blood reperfusion. *Cell Mol Biol.* (2009) 55(Supp. 1):1208–14.
- Ramirez ER, Ramirez Nessetti DK, Nessetti MBR, Khatamee M, Wolfson MR, Shaffer TH, et al. Pregnancy and outcome of uterine allotransplantation and assisted reproduction in sheep. *J Minim Invasive Gynecol.* (2011) 18:238– 45. doi: 10.1016/j.jmig.2010.11.006
- 92. Brännström M, Wranning CA, Altchek A. Experimental uterus transplantation. *Hum Reprod Update.* (2010) 16:329–45. doi: 10.1093/humupd/dmp049
- 93. Johannesson L, Dahm-Kähler P, Eklind S, Brännström M. The future of human uterus transplantation. *Womens Health.* (2014) 10:455–67. doi: 10.2217/WHE.14.22
- 94. Ding L, Li X, Sun H, Su J, Lin N, Péault B, et al. Transplantation of bone marrow mesenchymal stem cells on collagen scaffolds for the functional regeneration of injured rat uterus. *Biomaterials*. (2014) 35:4888– 900. doi: 10.1016/j.biomaterials.2014.02.046
- Magalhaes RS, Williams JK, Yoo JJ, Atala A. A tissue-engineered uterus supports live births in rabbits. Nat Biotechnol. (2020) 38:1280– 7. doi: 10.1038/s41587-020-0547-7

**Conflict of Interest:** The authors declare that the research was conducted in the absence of any commercial or financial relationships that could be construed as a potential conflict of interest.

**Publisher's Note:** All claims expressed in this article are solely those of the authors and do not necessarily represent those of their affiliated organizations, or those of the publisher, the editors and the reviewers. Any product that may be evaluated in this article, or claim that may be made by its manufacturer, is not guaranteed or endorsed by the publisher.

Copyright © 2022 Favre-Inhofer, Carbonnel, Domert, Cornet, Chastant, Coscas, Vialard, Gelin, Galio, Richard, Trabelsi, Sandra, de Ziegler, Chavatte-Palmer and Ayoubi. This is an open-access article distributed under the terms of the Creative Commons Attribution License (CC BY). The use, distribution or reproduction in other forums is permitted, provided the original author(s) and the copyright owner(s) are credited and that the original publication in this journal is cited, in accordance with accepted academic practice. No use, distribution or reproduction is permitted which does not comply with these terms.