# ARTICLE OPEN Actinic cheilitis: proposition and reproducibility of a clinical criterion

Nádia Antunes Poitevin<sup>1</sup>, Mariana Sudati Rodrigues<sup>1</sup>, Karen Loureiro Weigert<sup>2</sup>, Carmen Lúcia Rodrigues Macedo<sup>3</sup> and Rubem Beraldo dos Santos<sup>3</sup>

**OBJECTIVES/AIMS:** The actinic cheilitis (AC) is a precancerous lip lesion seen as a consequence of chronic sun exposure. Clinically, the border between the lip's skin and the semimucosa could be blurred; in the more aggressive cases, leucoplakia and ulcers also represent its clinical feature. It seems that no clinical criterion is universally accepted for this disease yet. Therefore, this study was carried out to make a proposition of a clinical score to actinic cheilitis (Grade I starting from dryness of vermilion to endured ulcers representing Grade IV) and to assess its reproducibility.

**MATERIALS AND METHODS:** Fifty subjects were assessed, most of whom were male, Caucasian farmers, with an average age of 46.12 (18–74) years. The obtained data were analysed by means of descriptive statistics and by Kappa test to assess the interexaminers and the clinical Golden-Pattern concordance (95% Cl).

**RESULTS:** During calibration, 15 patients were examined three times a week by each examiner (4) until Kappa test observed k = 0.8 or more. In the main experiment, the inter-examiner concordance was classified between good (k = 0.779; P < 0.05) and very good (k = 0.925; P < 0.05) from the 35 examined subjects. With the Golden-Pattern, it was considered very good (k = 0.812; P < 0.05 to k = 0.925; P < 0.05).

**DISCUSSION:** Four examiners with different experiences could strongly suggest that after adequate calibration, it could be well applied by examiners with as much experience as a dental student.

CONCLUSIONS: The authors concluded that the proposed classification was easily applied and had a very good reproducibility.

BDJOpen (2017) 3, 17016; doi:10.1038/bdjopen.2017.16; published online 4 August 2017

# INTRODUCTION

The actinic cheilitis (AC) is seen on the semimucosa or vermillion of the lips, mainly on the lower lip. It is related to long or intense sunlight exposure. Sometimes, AC could be defined as a ceratotic cheilitis, and it could be thought of as an early manifestation of a precancerous process. With time and without treatment, AC could become a lip's squamous cell carcinoma (SCC).<sup>1,2</sup>

The biopsy demonstrated that when areas with AC are compared with normal areas of the lip, there is an altered expression of proteins such as p53 and an intensity of mast cells.<sup>3,4</sup> In agreement with the histological finds, it was demonstrated that the expression of epithelial syndecan-1 was reduced when samples of normal lips were compared with the samples of AC and SCC lips.<sup>5</sup> In addition, a study suggested that the expression of DNA methyltransferases plays a role in the process of carcinogenesis for AC.<sup>6</sup> These facts support the thesis of AC's malignant potential.

Although alterations in the connective tissue, such as perivascular inflammation process, elastosis and dysplasia, that can be accompanied by acanthosis, hyperplasia and hyperkeratosis or atrophy, and dysplasia in the epithelium can be seen, these histological finds are, normally, not related to the clinical features of AC.<sup>7,8</sup> Atrophy, blurred demarcation between the lip's vermilion border and the skin, and dry, scaly, swelling of the lip area are some of the several clinical possible features of AC.<sup>2,8</sup>

The AC prevalence can reach at least 20% based on the studies of the population of Southern Brazil.<sup>9,10</sup> In addition, the potential tax of its malignant transformation is still not completely clear.<sup>11</sup>

As AC has a very variable clinical feature that cannot be easily related to histological finds, the present study aims to make a proposition of a clinical criterion to classify AC and to assess its reproducibility.

## MATERIALS AND METHODS

This observational study was approved by the Ethics Committee of Lutheran University of Brazil (2007-391H). Each participant was informed about the objectives of the research and they gave their written consent to participate. Fifty patients with median age of 46.12 (18–74) years participated in the study; 42 of them were diagnosed with AC.

## The AC's clinical score

The present AC's clinical score was built starting from the descriptions made by classical and contemporaneous authors: Neville *et al.*,<sup>2</sup> Silva *et al.*,<sup>10</sup> Shaffer *et al.*,<sup>12</sup> Regezi and Sciubba<sup>13</sup> and Tommasi.<sup>14</sup>

The four grades are illustrated in Figure 1 and are presented as follows:

AC Grade I. Dryness and desquamation on the vermilion of lips.

AC Grade II. Atrophy on the vermilion's border, presenting soft superficies and pallid areas with eruptions. Blurred limit between the lip's vermilion border and the skin, or a dark line demarking that limit can be seen. This melanotic line should be different from ephelides or other pigmented lesions.

AC Grade III. Rough and squamous areas on the drier parts of the vermilion and hyperkeratotic areas, especially when they spread to the wet lip's mucosa (border between mucosa and semimucosa).

Correspondence: RB dos Santos (rubemberaldorotary@gmail.com) Received 21 March 2017; accepted 13 June 2017

<sup>&</sup>lt;sup>1</sup>Dentist Private Practice, Santa Maria, Rio Grande do Sul, Brazil; <sup>2</sup>School of Dentristy, Pontifical Catholic University of Rio Grande do Sul, Cachoeira do Sul, Rio Grande do Sul, Brazil and <sup>3</sup>School of Dentistry, Lutheran University of Brazil, Cachoeira do Sul, Rio Grande do Sul, Brazil.

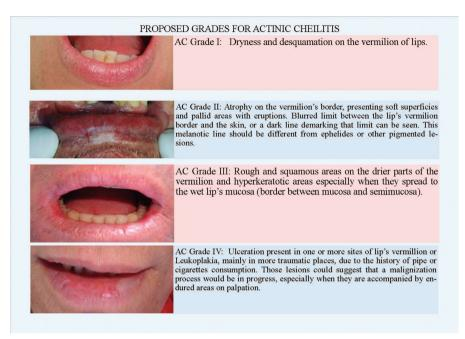

Figure 1. Illustration showing the four proposed grades to the AC.

AC Grade IV. Ulceration present in one or more sites of the lip's vermillion or Leukoplakia, mainly in more traumatic places, due to the history of pipe or cigarettes consumption. These lesions could suggest that a malignization process would be in progress, especially when they are accompanied by endured areas on palpation.

## Statistical analysis

The obtained data were analysed by descriptive statistics and by Kappa test to evaluate the concordance between the intra-examiner, inter-examiner and the Golden-Pattern; the confidence interval was of 95%.

## Calibration of examiners applying AC's criteria

After establishing the criteria described above, the four examiners studied and discussed it before its application. The examiners were composed of two professors of oral medicine, one student finishing dental School and one dentist with 2 years of general practice in dentistry. The team, who took note of the results, was composed of four dental students from the Scientific Initiation Program.

In this training phase, 15 (10 with and 5 without AC) patients who received treatment in the Service of Stomatology and Prevention of Oral Cancer of School of Dentistry, Lutheran University of Brazil-Campus Cachoeira do Sul were assessed. The evaluation was made 3 times once a week until the Kappa test performed by the intra- and inter-examiner reached the value of at least k = 0.8 for all examiners.<sup>15</sup>

# The main experiment

In this part of the study, all exams were performed in the Gaucha's Traditions Center from Vila Rosa, Restinga Sêca-RS, Brazil. The patient was seated on a common chair, under artificial illumination and was asked to keep his/her mouth closed, with a gentle touch between upper and lower lips. At that moment, the lip's border between the skin and semimucosa were visually inspected. Afterwards, the whole extension of the lips vermillion was inspected as well. As the second step, the patient was asked to open his/her mouth, their lips were palpated and the Auxiliar recorded in the chart of AC's grade attributed for that patient, without any access to the grade matched by the others examiners. It was made in an organised circuit to avoid wasting of time, and to guarantee that no examiner could know the grade attributed by the others. Therefore, each patient was assessed 4 times. At the end of all exams, the four examiners compared their results, and in 7 cases, among the 35 patients, in which there was at least one difference attributed to one or more examiners, the patients were asked to return on the following week while the examiners together decided the correct grade by assessing the first and the second examinations, this is now considered as the clinical Golden-Pattern of AC's score.

# RESULTS

In the present study, 35 subjects were assessed: 20 men and 15 women, 32 Caucasians, 2 mixed ethnicity and 1 Black. Among these subjects, 28 were farmers, 2 were business people, 2 were homemakers and 3 were students.

In Table 1 and in Table 2, it is possible to see the marks of each examiner as well as those of the Golden-Pattern according to the classification given to each patient.

The inter-examiner concordance test was very good<sup>15</sup> when the examiners were compared with the Golden-Pattern (k = 0.81–0.925; P < 0.05). The weaker concordance was considered good<sup>15</sup> when the results of examiner 1 were compared with those of examiner 4 (k = 0.779; P = 0.0001) and even with those 7 patients who needed to return for another examination, k = 0.8 yielded weaker result as well (Table 1 and Figure 2).

# DISCUSSION

The main justification for this study was to attempt to contribute scientifically to diminish the scarce data about evaluation of the AC clinical progress. Moreover, the search for a useful tool to confidently deal with the disease in the long-term was also considered. It seems that there is not enough numbers of longitudinal studies about this theme, and the AC could sometimes be misdiagnosed as an ageing characteristic.<sup>11</sup>

Despite the availability of detailed descriptions in the literature,<sup>2,8</sup> it seems that there is no clinically and easily accepted criterion for AC that is described widespread. Consequently, there is a background gap to support the prevention and the decision about the adequate opportunity to use or not to use a more invasive therapeutic approach to AC.

In the present study, the main sample was chosen among the members of a community of Germanic descendants from the center of the state of Rio Grande do Sul, Brazil. This specific region was chosen because most of its 800 inhabitants are Caucasians with bluish or greenish eyes. Another important factor is that most of them had their main economic activity based on tobacco and rice farming, which is commonly called outdoor labour activities. Therefore, they are within a classical group with ethnic and occupational traits that present a high risk factor for the said disease.<sup>5,9,11</sup> In fact, a significant number of people had AC (46.4% of them), which made it easier to perform the study due to the abundant sample. Nevertheless, the most important aspect was to help that population to avoid lip and skin cancer with preventive

<b>Table 1.</b> Pattern	Results matched by	/ each exa	miner and	of the Go	olden-
Patient	Golden-Pattern	Examiner	Examiner	Examiner	Examine
		1	2	3	4
1	II	П	Ш	Ш	Ш
2	II	II	11	II	1
3	0	0	0	0	0
4	II	11	II	II	
5	II	111	11		II
6	II	II	11	II	II
7	III	III			IV
8	0	0	0	0	0
9		III	111	111	111
10	I	1	I	I	I
11	III	III	ll	III	111
12		I		1	
13	IV	IV	IV	IV	IV
14	III	III			
15	1	l			1
16	III	IV	111	IV	111
17	III		111		
18	III	11	111	111	
19 20	1	1	I	1	1
20 21			1	1	
22	II	11	111	11	11
22	1	1	1	1	1
23	II	1	1	, 11	"
24	0	0	0	0	0
26	U I	U I	I	I	I I
20	, III		, III	, III	
28	IV	IV	IV	IV	IV
29	iii	iii	ili	ili	ili
30					
31	III	III	III	III	III
32	IV	IV	IV	IV	IV
33	1	II	1	III	III
34	Ĩ	Ĩ	Ĩ	1	I
35	IV	IV	IV	IV	IV
	Concordance with Golden-Pattern (95% CI)	Kappa ( <i>k</i> ) 0.888	Kappa ( <i>k</i> ) 0.925	Kappa ( <i>k</i> ) 0.887	Kappa ( <i>k</i> 0.812

2

**BDJOpen** 

and earlier diagnosis actions. This kind of cancer is a concern in Southern Brazil.<sup>16</sup> It is true as beyond ethnical and occupational factors, the Middle area of the State of Rio Grande do Sul is right in the Pampa Biome, a Brazilian ecosystem where the ultraviolet rays are more aggressive and considered with extremely high radiation level throughout the year, due to the depleting Ozone layer.<sup>17–19</sup>

In the present study, people with ages ranging from 18 to 74 were included, so the enclosed age group would have a higher prevalence to AC, near to 40 years old, even though AC has been reported in earlier ages such as in a 16-year-old fisherman.<sup>5,10,20</sup>

As the clinical criterion, it seems that in the 80's, the description of AC used to be less detailed and it was sometimes called as sealer's or fishermen's lip with a very strong occupational vinculation.<sup>12</sup> On the other hand, contemporary authors, benefited<sup>2,9</sup> by the evolution of science, gave a more detailed description that could support the foundation of our classification.

Grade I, as proposed here, is described by Silva *et al.*<sup>10</sup> in a study of a community of 111 fishermen from the Island of Santa Catarina, Brazil wherein they observed that 14 of them had drier and desquamated lip vermilion, which they described as the initial feature of the disease.

Neville *et al.*,<sup>2</sup> on the other hand, described the atrophy on the border of the vermillion, accompanied by soft and pale superficies with eruptions as the initial feature. This aspect was considered Grade II in our proposition. According to the same authors, with the progression of AC, a focal chronic ulceration could be seen in one or more areas of the lip, which was considered Grade IV in the present criterion.

As depicted in Figure 2, it is easy to realize that all examiners had more concordance for Grades I and IV than for Grades II and III; of course with less variation among them, the examiner's decision becomes harder.

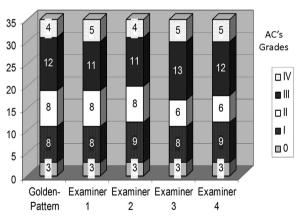

Figure 2. Expression of the overall results of examiners and the Golden-Pattern.

Criterion	Golden-Pattern	Examiner 1	Examiner 2	Examiner 3	Examiner 4
0	3	3	3	3	3
1	8	8	9	8	9
11	8	8	8	6	6
111	12	11	11	13	12
IV	4	5	4	5	5
Patients'	35	35	35	35	35
Concordance		with 3 <i>k</i> = 0.925	<i>k</i> > 0.8	k> 0.8	k > 0.8 with examiners
Inter-examiners (95% CI)		with 4 <i>k</i> = 0.779	with all others examiners	with all others examiners	2 and 3

4

Considering that, four examiners with different experiences could increase the value of the proposed instrument and strongly suggest that after adequate calibration, it could be well applied by examiners with as much experience as a dental student.

In the future, with a bigger sample and longitudinal analysis, the proposed classification should be assessed better and maybe improved, given its contribution to get a better prognosis analysis to AC since the first clinical examination.

# CONCLUSION

The proposed criterion of AC showed itself to be of easy consumption by dental students and specialists. Furthermore, this method presented an adequate intra- and inter-examiner reproducibility.

## ACKNOWLEDGEMENTS

We thank the Lutheran University of Brazil by general conditions to perform the present research.

## **COMPETING INTERESTS**

The authors declare no conflict of interest.

## REFERENCES

- 1 Hubner MA, Terezhalmy GT. Patient with actinic cheilitis. *Gen Dent* 2006; 54: 274–282.
- 2 Neville BW, Damm DD, Allen CM, Chi AC. Oral and Maxillofacial Pathology 4th edn. Elsevier: Rio de Janeiro, 2015, pp 104–107.
- 3 Rojas IG, Martinez A, Pineda A, Spencer ML, Jiménez M, Rudolph MI. Increased mast cell density and protease content in actinic cheilitis. J Oral Pathol Med 2004; 9: 567–573.
- 4 Martinez A. Expression of apoptotic and cell proliferation regulatory proteins in actinic cheilitis. J Oral Pathol Med 2005; 34: 257–262.
- 5 Martínez A, Spencer ML, Brethauer U, Grez P, Marchesani FJ, Rojas IG. Reduction of syndecan-1 expression during lip carcinogenesis. J Oral Pathol Med 2009; 38: 580–583.
- 6 Daniel FI, Alves SR, Vieira DS, Biz MT, Daniel IW, Modolo F. Immunohistochemical expression of DNA methyltransferases 1, 3a, and 3b in actinic cheilitis and lip squamous cell carcinomas. *J Oral Pathol Med* 2016; **45**: 774–779.

- 7 Kaugars GE, Pillion T, Svirsky JA, Page DG, Burns JC, Abbey LM. Actinic cheilitis: a review of 152 cases. Oral Surg Oral Med Oral Pathol Oral Radiol Endod 1999; 88: 181–186.
- 8 Cavalcante A, Anbinder A, Carvalho Y. Actinic Cheilitis: Clinical and Histological Features. J Oral Maxillofac Surg 2008; **66**: 498–503.
- 9 Johann AN, Caurio C. The prevalence and risk factors to Actinic Cheilitis in elderly people institutionalized in home geriatric. ULBRA: Cachoeira do Sul, 2006.
- 10 Silva FD, Daniel FI, Grando LJ, Calvo MC, Rath IBS, Fabro SML. Prevalence of lips pathologies in fishermen of Santa Catarina island. *Rev Odonto Ciência* 2006; 21: 37–42.
- 11 Pires FR, Alves FA, Almeida OP, Bueno RH. Actinic Cheilitis: clinic and preventive features. *Rev APCD* 2001; **55**: 200–203.
- 12 Shafer WG, Hine MK, Levy BM, Tomich CE. *Tratado de patologia bucal* 4 edn. Guanabara Koogan: Rio de Janeiro, 1987, pp 215.
- 13 Regezi JA, Sciubba JJ. *Patologia bucal correlações clinicopatológicas* 3 edn. Guanabara Koogan: Rio de Janeiro, 2000, pp 76–109.
- 14 Tommasi AF. Lesões e condições cancerizáveis In: Diagnóstico em patologia bucal 3 edn. Pancast: São Paulo, 2002, pp 377–389.
- 15 Peres MA, Traebert J, Marcenes W. Calibration of examiners for dental caries epidemiology studies. *Cad Saude Publica* 2001; **17**: 153–159.
- 16 National Cancer Institute of Brazil (INCA). Estimative of cancer Prevalence to 2016. Available at: http://www.inca.gov.br/Estimativa/2016/. Accessed on 18 December 2016.
- 17 Kirchhoff VWJH, Schuch NJ, Hilsenrath E. 'The Ozone Hole: News in the South'-*Ciência Hoje*, 1994; **17**: 6–7.
- 18 Otto SE. Cutaneous Cancer. In: Otto SE ed. *Oncology*. Reichmann & Affonso Editores: Rio de Janeiro, 2002, pp 258–271.
- 19 Pontifical Catholic University of Rio Grande do Sul (PUCRS). *Laboratory of Physical Radiation*. Available on http://www.pucrs.br/portal/?p = noticias&n = 1385989981. html. Accessed on 26th September 2015.
- 20 Ochsenius G, Ormeno A, Godoy L, Rojas RA. Retrospective study of 232 cases of lip cancer and pré cancer in Chilean patients. Clinical-histological correlation. *Rev Med Chile* 2003; **131**: 60–66.

This work is licensed under a Creative Commons Attribution 4.0 International License. The images or other third party material in this article are included in the article's Creative Commons license, unless indicated otherwise in the credit line; if the material is not included under the Creative Commons license, users will need to obtain permission from the license holder to reproduce the material. To view a copy of this license, visit http://creativecommons.org/licenses/ by/4.0/

© The Author(s) 2017