Images of Hemoslogy

DOI: 10.5045/kjh.2010.45.3.150

The Korean Journal of Hematology Volume 45 · Number 3 · September 2010

Endothelial cells in peripheral blood smear: an artifact?

Choong-Hwan Cha, Jeong Uk Kim

Department of Laboratory Medicine, Gangneung Asan Hospital, University of Ulsan College of Medicine, Gangneung, Korea

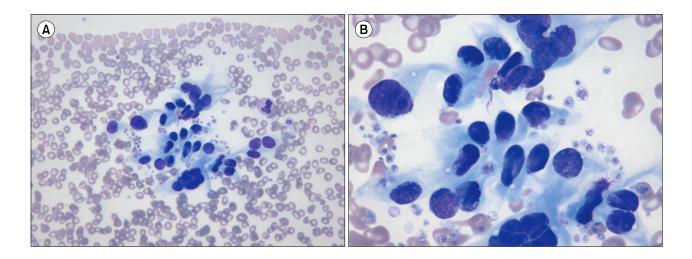

A blood sample from a 36-year-old woman was tested for anemia. The peripheral blood film shows microcytic, hypochromic erythrocytes; mild anisocytosis; marked poikilocytosis, comprising elliptocytes, teardrop cells, and target cells; and a cluster of endothelial cells (Wright stain; A, ×400 B, ×1,000). The endothelial cells are medium- to largesized cells and contain oval-grooved nucleus; distinct or indistinct nucleolus; and a moderate amount of cytoplasm, which appears pale blue in color and frayed at the tapered ends of the cells. The probability of detecting endothelial cells is high, if the blood films are made using the first drop of blood from a needle. This characteristic is particularly prominent when the needles are reused or barbed. Increased numbers of endothelial cells are present in a variety of conditions that are characterized by vascular injury or vessel formation (e.g., coronary angioplasty, unstable angina, acute myocardial infarction, stable coronary disease, peripheral atherosclerosis, antineutrophil cytoplasmic antibody-associated vasculitis, systemic lupus erythematosus, Behçet's disease, rickettsial infection, cytomegalovirus infection, sickle cell anemia, allogeneic stem cell transplantation, cancer, and thrombotic thrombocytopenic purpura), but even in such conditions, they are very sparse. Gynecologic ultrasonography performed 4 months later revealed a huge uterine myoma. The myomatous uterus has high numbers of arterioles and venules.

150

This is an Open Access article distributed under the terms of the Creative Commons Attribution Non-Commercial License (http://creativecommons.org/licenses/by-nc/3.0) which permits unrestricted non-commercial use, distribution, and reproduction in any medium, provided the original work is properly cited.