# Intraperitoneal hemorrhage following primary cytoreductive surgery for ovarian cancer: successful treatment with superior epigastric artery embolization

Vito Andrea Capozzi<sup>1</sup>, Diana Butera<sup>1</sup>, Giulia Armano<sup>1</sup>, Michela Gaiano<sup>1</sup>, Luciano Monfardini<sup>1</sup>, Giulia Gambino<sup>1</sup>, Alessandra Cianciolo<sup>1</sup>, Ilaria Paladini<sup>2</sup>, Enrico Epifani<sup>2</sup>, Roberto Berretta<sup>1</sup>.

<sup>1</sup>Department of Gynecology and Obstetrics, University of Parma, via Gramsci n14, 43125, Parma, Italy; <sup>2</sup>Department of Radiology, Department of Surgical Sciences, University of Parma, Parma, Italy

Abstract: Hemoperitoneum often occurs due to abdominal trauma, abdominal tumors, gastro-intestinal perforation and more rarely it's spontaneous due to coagulopathies. Superior epigastric artery (SEA) iatrogenic damage is rarer than the Inferior epigastric artery injury, it may occur during laparotomy and, in most cases, it causes a rectus muscle hematoma. We present the case of a caucasian 44 years-old-woman with hemoperitoneum after cytoreductive surgery for ovarian cancer. Active bleeding from the distal branch of the SEA was diagnosed at computed tomography and coil embolization followed by surgical laparotomic drainage of the hemoperitoneum was performed. After initial resolution, active bleeding from the same vessel was observed. Further embolization of the same vessel was necessary to stop bleeding. Ultrasound follow-up showed a complete resolution of the hemoperitoneum. (www.actabiomedica.it)

Key words: Hemoperitoneum, Superior epigastric artery bleeding, Embolization, Laparotomic complication.

#### Introduction

Hemoperitoneum often occurs due to abdominal trauma, abdominal surgeries, gastrointestinal perforation, and more rarely it's spontaneous due to anticoagulant therapy or coagulopathies(1). Its clinical manifestations can be non-specific such as severe anemia, abdominal pain, abdominal compartment syndrome, or acute heart failure(2)A clinically relevant hemoperitoneum could be due to iatrogenic or spontaneous rupture of major vessels with high flow rates(3). Hemoperitoneum due to the rupture of small blood vessels generally follows minor procedures such as paracentesis and it resolves spontaneously in most cases(4). The Superior and Inferior epigastric arteries vascularize the anterior abdominal wall, and their injury is unusual and rarely requiring re-operations or lifesaving procedures(5). The inferior epigastric artery is the most injured abdominal vessel during laparoscopic surgery, it often causes a consequence-less selfresolving hematoma(6). Superior epigastric artery (SEA) iatrogenic injury is more rare, it often occurs after midline laparotomy and in most cases causes a rectus muscle hematoma(7).

SEA bleeding rarely causes hemoperitoneum and in most cases no treatment is needed(8). Here we present a rare case of hemoperitoneum due to SEA bleeding after cytoreductive surgery for advanced ovarian cancer that required embolization, reoperation, and repeat embolization.

# Case report

A 44 years-old-woman referred to our Department of Gynecology and Obstetrics, in October 2019. After the diagnosis of high grade serous ovarian cancer with a Fagotti's score(9)of 8 and the drainage of 7 liters of ascites obtained by diagnostic laparoscopy, the patient underwent primary debulking surgery. Primary surgery included total hysterectomy, bilateral salpingooophorectomy, radical omentectomy, splenectomy, rectosigmoid colon resection with colorectal anastomosis, resection of pelvic enlarged lymph nodes, and diaphragmatic right upper quadrant peritonectomy.

Six days after surgery, the serum hemoglobin dropped from 9.3 to 6.8 g/dL (normal range 12-16 g/dL), and computed tomography revealed hemoperitoneum. A blood transfusion was performed and hemoperitoneum on the anterior liver surface was revealed at the computer tomography (Fig. 1a,b).

Using a transfemoral approach, selective catheterization of the left internal mammary artery was performed and the left SEA active bleeding was found (Fig. 2). Therefore, super-selective coil embolization of the left SEA was carried out using 2 mm multiple coil placement, and complete hemostasis was obtained placing the coils across the site of the focal bleed (Fig. 3).

Two days after selective embolization, laparoscopic drainage of the perihepatic hemoperitoneum was performed to reduce the infectious disease risk and 1200 ml of blood was drained.

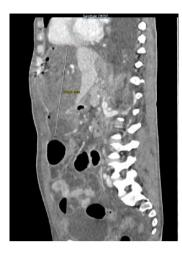

**Figure 1b:** Hemoperitoneum on the anterior liver surface at the computed tomography (sagittal plane).

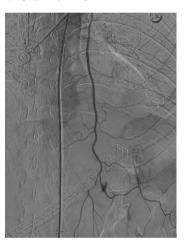

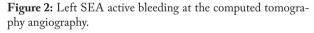

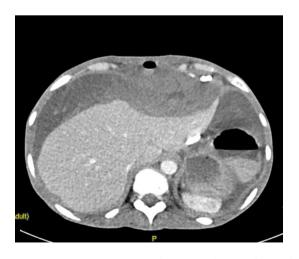

**Figure 1a:** Hemoperitoneum on the anterior liver surface at the computed tomography (transverse plane).

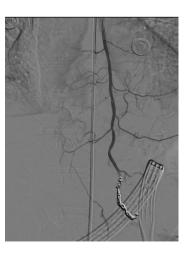

**Figure 3:** Selective coil embolization of the left superior Epigastric artery using 2 mm multiple coil placement.

Following the evacuation of hemoperitoneum, there was evidence of SEA active rebleeding by blood test analysis and confirmed by computed tomography angiography (CTA). The CTA confirmed the rebleeding of the same terminal branch of the SEA, also the bleeding site was not supplied by the inferior epigastric artery. The left SEA re-embolization procedure was carried out with gelatin sponge particles (Spongostan, Johnson & Johnson) and with two 1 mm coils placement. After the procedure, the patient was transferred to the post-operatory intensive care unit to monitor her clinical conditions. Clinical parameters of the patient improved and she was discharged 21 days after the main surgery.

Ultrasound follow-up showed gradual and complete reabsorption of hemoperitoneum within 3 months. The patient started chemotherapy 45 days after the main surgery, and no other complications were diagnosed. Five months after surgery, the patient performs regular follow-up and no recurrence has been reported.

The patient has consented to the submission of the case report for submission to the journal.

#### **Discussion and Conclusion**

Hemoperitoneum due to SEA bleeding is an extremely rare event and standardized treatment remains to be identified(6).

The SEA is a small size blood vessel (mean size: 2–3 mm) with an average blood flow of 60 mL/min, which under different conditions can increase until 150 mL/min, resulting in a potentially 1-L blood loss in a few minutes if injured(10)

Literature review of iatrogenic SEA injury reveals that most cases resolve spontaneously, with a much smaller percentage of cases resulting in hemoperitoneum and requiring intervention or embolization(7).

In this case, a coil embolization, a reintervention, and a further embolization of the same vessel were needed to stop the left SEA bleeding. The reason why the first embolization coil was not sufficient is uncertain. A possible explanation could be linked to vasoconstriction during embolization. During embolization vasospasm through intravascular manipulations of catheters can occur(11). This temporary vasospasm can cause a temporary stop of the bleeding that could resume once the vasospasm has ended. Furthermore, temporary vasoconstriction via the local injection of diluted epinephrine has been reported in some cases(12). Surely, patients who have recently undergone multiple transfusions of blood products show an altered coagulation profile. Besides, the massive ascites present at the time of diagnosis may have congested the Vena Cava and Aorta circulation, resulting in a portal-like hypertensive disease. As in cases of portal hypertension, portosystemic congestion may have developed vascular anastomoses of the superficial anterior abdominal wall between the lower and upper Epigastric arteries and veins. In this way, hemoperitoneum could be supplied not only by the SEA but also by the IEA. Finally, the portosystemic vascular congestion could have enlarged the SEA making first transcatheter coil embolization ineffective. However, these remain only hypotheses, and a specific cause of the rebleeding remained idiopathic.

When the bleeding recurred, after multidisciplinary analysis, the interventional radiologists decided to perform a further embolization, using gelatin sponge particles to control distal bleeding and two transcatheter coil embolizations to occlude the dilated SEA. The choice to perform a further embolization, together with not performing further surgical gestures, led to a complete resolution of the vascular complication.

This case reported an extremely rare surgical complication reported after primary debulking surgery for ovarian cancer. Attention should be paid in case of superior epigastric artery injuries during laparotomy.

Level of evidence: None.

Compliance with Ethical Standards

Funding: None.

**Conflict of interest:** Each author declares that he or she has no commercial associations (e.g. consultancies, stock ownership, equity interest, patent/licensing arrangement, etc.) that might pose a conflict of interest in connection with the submitted article.

**Ethical Approval:** The authors are accountable for all aspects of the work in ensuring that questions related to the accuracy or integrity of any part of the work are appropriately investigated and resolved. The local ethics committee of the University of Parma does not request approval for the publication of case reports.

**Informed Consent:** Written informed consent was obtained from the patient for publication of this manuscript and any accompanying images.

**Consent for Publication:** The patient gave her consent for the publication of the case report.

Authors' contributions: All authors contributed to the study conception and design. Material preparation, data collection, and analysis were performed by Armano Giulia, Butera Diana, Paladini Ilaria, and Epifani Enrico. The first draft of the manuscript was written by Capozzi Vito Andrea, Gaiano Michela, Monfardini Luciano, Gambino Giulia, Cianciolo Alessandra, and Berretta Roberto. All authors commented on previous versions of the manuscript. All authors read and approved the final manuscript.

## References

- Park SW, Ko SY, Yoon SY, et al Transcatheter arterial embolization for hemoperitoneum: Unusual manifestation of iatrogenic injury to abdominal muscular arteries. Abdom Imaging 2011 Feb;36(1)74-8. https://doi.org/10.1007/ s00261-010-9603-y
- Kumar S, Khanna S, Roy A, Gupta SK. An unusual cause of hemoperitoneum: case report with review of literature. Int J Surg Case Rep 2015; 12 120–122. https://doi.org/10.1016/j. ijscr.2015.05.039
- Tajima S, Yonezawa I, Waki M, Hoshi S. Massive hemoperitoneum following spontaneousrupture of an arterial aneurysm overlyinga uterine myoma. Int J Clin Exp Med 2015; 8(2) 3002–3005
- Sharzehi K, Jain V, Naveed A, Schreibman I. Hemorrhagic Complications of Paracentesis: A Systematic Review of the Literature. Gastroenterol Res Pr 2014; 2014 985141. https://doi.org/10.1155/2014/985141

- O'Dey DM, Heimburg D V., Prescher A, Pallua N. The arterial vascularisation of the abdominal wall with special regard to the umbilicus. Br J Plast Surg 2004 Jul;57(5)392-7. https://doi.org/10.1016/j.bjps.2004.02.008
- De Rosnay P, Chandiramani M, Usman S, Owen E. Injury of epigastric vessels at laparoscopy: diagnosis and management. Gynecol Surg 8353–356. https://doi.org/10.1007/ s10397-010-0653-5
- Funaki B. Embolization iatrogenic hemorrhage after paracentesis. Semin Interv Radiol 2008 Sep; 25(3) 329–333. https://doi.org/10.1055/s-0028-1085934
- Saber AA, Meslemani AM, Davis R, Pimentel R. Safety Zones for Anterior Abdominal Wall Entry during Laparoscopy: A CT Scan Mapping of Epigastric Vessels. Ann Surg 2004 Feb; 239(2) 182–185. https://doi. org/10.1097/01.sla.0000109151.53296.07
- Fagotti A, Ferrandina G, Fanfani F, et al. A Laparoscopy-Based Score To Predict Surgical Outcome in Patients With Advanced Ovarian Carcinoma: A Pilot Study. Ann Surg Oncol 13:1156–1161. https://doi.org/10.1245/ ASO.2006.08.021
- Corvino F, Giurazza F, Cangiano G, et al. Safety and effectiveness of transcatheter embolization in the treatment of internal mammary artery injuries. Radiol Medica 123:369–377. https://doi.org/10.1007/s11547-017-0844-5
- Bilbao JI, Martínez-Cuesta A, Urtasun F, et al. Complications of Embolization. Semin Interv Radiol 2006 Jun; 23(2) 126–142 doi 101055/s-2006-941443
- 12. Takeuchi Y, Morishita H, Sato Y, et al. Guidelines for the use of NBCA in vascular embolization devised by the Committee of Practice Guidelines of the Japanese Society of Interventional Radiology (CGJSIR), 2012 edition. Jpn J Radiol 32, 500–517 (2014) https//doi.org/101007/s11604-014-0328-7

## Correspondence:

Arrived: 11 May 2020 Accepted: 18 May 2020 Capozzi Vito Andrea, MD, Department of Gynecology and Obstetrics, University of Parma, via Gramsci n14, 43125, Parma, Italy. Phone: +39 0521702430 Email: vitoandrea.capozzi@studenti.unipr.it