Coronary Artery Disease in Patients with Aortic Stenosis and Transcatheter Aortic Valve Implantation: Implications for Management

Antonio FB de Azevedo Filho ©,¹ Tarso AD Accorsi ©^{1,2} and Henrique B Ribeiro ©^{2,3}

1. Department of Valvular Heart Disease, Heart Institute (InCor), University of São Paulo, São Paulo, Brazil; 2. Samaritano Paulista Hospital, São Paulo, Brazil; 3. Interventional Cardiology Department, Heart Institute (InCor), University of São Paulo, São Paulo, Brazil

Abstract

Aortic valve stenosis (AS) is the most common valvular heart disease among elderly patients. Since the pathophysiology of degenerative AS shares common pathways with atherosclerotic disease, the severity of AS in the elderly population is often concurrent to the presence of coronary artery disease (CAD). Although surgical aortic valve replacement has been the standard treatment for severe AS, the high operative morbidity and mortality in complex and fragile patients was the trigger to develop less invasive techniques. Transcatheter aortic valve implantation (TAVI) has been posed as the standard of care for elderly patients with severe AS with various risk profiles, which has meant that the concomitant management of CAD has become a crucial issue in such patients. Given the lack of randomised controlled trials evaluating the management of CAD in TAVI patients, most of the recommendations are based on retrospective cohort studies so that the Heart Team approach – together with an assessment of multiple parameters including symptoms and clinical characteristics, invasive and non-invasive ischaemic burden and anatomy – are crucial for the proper management of these patients. This article provides a review of current knowledge about assessment and therapeutic approaches for CAD and severe AS in patients undergoing TAVI.

Keywords

Coronary artery disease, transcatheter aortic valve implantation, percutaneous coronary intervention

Disclosure: The authors have no conflicts of interest to declare.

Received: 11 June 2021 Accepted: 16 August 2021 Citation: European Cardiology Review 2021;16:e49. DOI: https://doi.org/10.15420/ecr.2021.27 Correspondence: Henrique Barbosa Ribeiro, Heart Institute of São Paulo (InCor), University of São Paulo Brazil, Av Dr Enéas de Carvalho Aguiar 44, 05403-900 São Paulo, Brazil. E: henrique.ribeiro@hc.fm.usp.br

Open Access: This work is open access under the CC-BY-NC 4.0 License which allows users to copy, redistribute and make derivative works for non-commercial purposes, provided the original work is cited correctly.

Coronary Artery Disease in Patients with Aortic Stenosis

Aortic stenosis (AS) is the most prevalent valve disease in the elderly population, and it is frequently associated with concomitant coronary artery disease (CAD).^{1,2} The prevalence of CAD in patients with severe AS varies between 15–80% and it is found in about 30% of patients undergoing surgical aortic valve replacement (SAVR).^{3,4} The degenerative form of heart valve disease and the progression of atherosclerotic disease are similar and share common pathways.⁵ Epidemiological and histopathological data suggest that degenerative calcific valve heart disease is an active disease process linked to atherosclerosis and elastocalcinosis pathophysiology.^{1,5}

Among patients undergoing transcatheter aortic valve implantation (TAVI), CAD prevalence occurs in 44–81% of patients (*Figure 1*), many of whom exhibit multivessel disease.^{6,7} In a recent meta-analysis including 4,000 patients undergoing TAVI with CAD, the mean syntax score (SS) was 14, with the involvement of the left main and left anterior descending artery was 11% and 50% of patients, respectively.⁸

Observational studies have suggested that there is a reduction of CAD prevalence in low- and intermediate-risk patients when compared to high-risk and inoperable patients.^{9–15} However, among the whole

spectrum of TAVI patients, including those at lower risk, the future development of symptomatic CAD may pose challenges related to coronary access.

Coronary Artery Disease in TAVI Patients

There are many contradictory results reported by observational studies evaluating the clinical outcomes of CAD in patients undergoing TAVI. A systematic review of 15 studies including 8,013 patients undergoing TAVI suggested no significant differences in overall 30-day mortality rates comparing patients with or without CAD. Nonetheless, at 1-year follow-up there was a significant increase in mortality among CAD patients (95% CI [1.07–1.36]; p=0.002).¹⁶ D'Ascenzo et al. suggested the risk of death after TAVI may closely convey the complexity of CAD.⁸ The 1-year mortality rate seems to be higher in patients with an SS >22 and lower in those with an SS <8.

Discrepancies across studies might be explained by the heterogeneity of the definitions used and inclusion criteria. For example, there are different definitions of significant CAD, which may induce positive or negative clinical outcomes depending on severity of coronary lesions, including a lack of objective haemodynamic assessment with fractional flow reserve (FFR) or instantaneous wave-free ratio (iFR), which are rarely used.¹⁷ These aspects may also underestimate the completeness of revascularisation

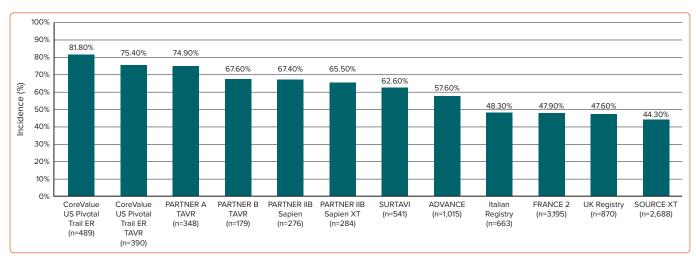

Figure 1: Incidence of Coronary Artery Disease in Patients Undergoing Transcatheter Aortic Valve Implantation from the Main Studies in the Field

Figure 2: Proposed Algorithm for a Hybrid iFR-FFR Strategy for the Management of Coronary Artery Disease in Patients Undergoing TAVI

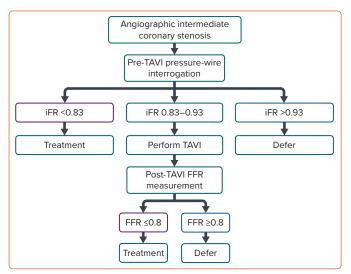

FFR = fractional flow reserve; iFR = instantaneous wave-free ratio; TAVI = transcatheter aortic valve implantation. Source: Scarsini et al. 2018.²² Reproduced with permission from Elsevier.

and therefore affect clinical outcomes. Likewise, differences among composite clinical endpoints and limited follow-up must also be considered. $^{17}\,$

Coronary Artery Disease Assessment Invasive Coronary Assessment

Invasive coronary angiography (ICA) remains the standard method to determine the presence and severity of CAD. However, haemodynamic functional assessment of coronary lesions in TAVI candidates using FFR or iFR may be useful in the presence of a coronary lesion without evidence of ischaemia in the corresponding myocardial territory, once a discrepancy exists between ICA and functional evaluation.^{18,19} Therefore, the use of FFR is safe and well tolerated in those with severe AS, even using IV adenosine or intracoronary adenosine (*Table 1*).^{20–23} A recent study has shown that FFR-guided percutaneous coronary intervention (PCI) in patients with CAD undergoing TAVI yielded lower major adverse cardiac and cerebrovascular event-free survival compared with angiography-guided PCI (92.6% versus 82.0%, respectively; HR 0.4; 95% CI [0.2–1.0]; p=0.035).²⁴ Also, deferred lesions based on FFR presented better outcomes compared with patients

who underwent angio-guided PCI (91.4% versus 68.1%, respectively; HR 0.3; 95% CI [0.1–0.6]; p=0.001).²⁴

The limitation of FFR use may be the modified coronary flow reserve as a consequence of the left ventricular hypertrophy that is common in AS, resulting in an underestimate of coronary stenosis severity.²⁰ Yet, coronary flow during the wave-free period of diastole has been shown not to change post-TAVI, suggesting that iFR would be less influenced by the effect of the stenotic aortic valve, and would also not need the administration of a vasodilator. It is important to remember that the common threshold of 0.89 for determining lesion severity may not be valid in this population.²⁵ Scarsini et al. proposed a hybrid strategy using FFR only when iFR values were between 0.83 and 0.93, suggesting that 63% of the patients could be assessed without adenosine while maintaining 97% agreement with FFR lesion severity classification (*Figure 2*).²²

Non-invasive Coronary Assessment

Several studies have compared the performance of CT angiography (CTA) with ICA for the detection of significant coronary stenosis during the pre-TAVI work-up. These studies confirmed a good CTA performance in terms of negative predictive value (NPV), but with a relatively poor specificity (*Table 2*).^{26–33}

Chieffo et al. showed the feasibility of CTA as a gatekeeper for ICA, with ICA performed in only 24% of TAVI candidates.³⁴ Van Boogert et al. suggested CTA sensitivity, specificity, positive predictive value (PPV) and NPVs of 95, 65, 71 and 94% respectively, for detecting significant stenosis.^{35,36} Likewise, a recent study including 127 patients compared CTA with ICA images, and an excellent NPV for significant CAD as determined by stenosis ≥50% (97.5%) and for severe CAD with stenosis \geq 70% (96.3%) were detected, suggesting a good CTA performance for ruling out CAD pre-TAVI procedure.³⁵ Van den Boogert et al. used the DEPICT CTA database to demonstrate higher CTA diagnostic accuracy to rule out left main (LM) and proximal coronary stenosis in patients undergoing work-up for TAVI, with a sensitivity of 96.4% and NPV of 98.0% for a threshold of \geq 50%, and a sensitivity of 96.7% and NPV of 99.0% for a threshold of \geq 70% diameter stenosis.³⁶ Therefore, CTA may become an important tool in the stratification of CAD among TAVI candidates, particularly with the increasing number of lower-risk patients.17

Study	No. of Patients (No. of Lesions)	FFR/iFR Values Pre-TAVI	FFR/iFR Values After TAVI	PCI Treatment After FFR	Follow-up	
Stanojevic et al. 2016 ²³	72 (82 lesions)	FFR ≤0.80 (0.76 ± 0.03) FFR >0.80 (0.88 ± 0.04)	-	37 lesions (45.10%)	9 ± 14 months after TAVI: 4 ACS, no TVR or TLR	
Pesarini et al. 2016 ²¹	54 (133 lesions)	FFR (LAD) ≤0.80 (0.72 ± 0.12) FFR (LAD) >0.80 (0.88 ± 0.12)	FFR (LAD) ≤0.8 (0.69 ± 0.13) FFR (LAD) >0.8 (0.89 ± 0.13)	19 lesions (14.20%)	At 30 days: no sustained angina or hypotension, MI or heart failure	
Scarsini et al. 2018 ²²	62 (141 lesions)	FFR 0.88 ± 0.09 iFR <0.83 (0.69 ± 0.11) iFR 0.83-0.93 (0.88 ± 0.11) iFR >0.93 (0.95 ± 0.11)	FFR 0.87 ± 0.08 iFR <0.83 (0.71 ± 0.13) iFR 0.83–0.93 (0.88 ± 0.10) iFR >0.93 (0.95 ± 0.10)	19 lesions (13.40%)	At 30 days: no death or new coronary revascularisation	
Ahmad et al. 2018 ²⁰	28 (30 lesions)	FFR 0.87 ± 0.08 iFR 0.88 ± 0.09	FFR 0.85 ±0.09 iFR 0.88 ±0.09	-	-	
Lunardi et al. 2019 ²⁴	94 (142 lesions)	FFR 0.87 ± 0.12	FFR 0.87 ±0.08	31 lesions (21.80%)	24.2 ± 17 months after TAVI: 16 death; 3 cardiac deaths; 4 AMI; 1 elective PCI; 1 stroke; 7 MACCE	

Table 1: FFR and iFR use for Myocardial Ischaemia Assessment in TAVI

AMI = acute MI; ACS = acute coronary syndrome; FFR = fractional flow reserve; iFR = instant wave-free ratio; LAD = left anterior descending; MACCE = major adverse coronary and cerebrovascular events; TAVI = transcatheter aortic valve implantation; TLR = target lesion revascularisation; TVR = target vessel revascularisation.

Table 2: Accuracy of CT Angiography for Coronary Artery Disease Assessment Pre-TAVI

Study	Patients (n)	Significant Stenosis (%)	Sensitivity (%)	Specificity (%)	NPV (%)	PPV (%)
Pontone et al. 2011 ³²	60	>50%	89	88	91	85
Andreini et al. 2014 ²⁶	325	>50%	91	99	100	8
Hamdan et al. 2015 ²⁷	115	>50%	93	73	96	62
Harris et al. 2015 ²⁸	100	>50%	98	55	93	85
Opolski et al. 2015 ³¹	475	>50%	98	37	94	67
Chieffo et al. 2015 ³⁴	491	>50%	_	_	_	48
Matsumoto et al. 2017 ²⁹	60	>50%	92	58	91	41
Strong et al. 2019 ³³	200	>50%	100	42	100	48
Meier et al. 2021 ³⁰	127	>50% >70%	81 43	88 98	97 96	44 56

NPV = negative predictive value; PPV = positive predictive value; TAVI = transcatheter aortic valve implantation.

Non-invasive methods for diagnosing ischaemic coronary lesions, such as FFR derived from computed tomography angiography (CT-FFR), use computational flow dynamics and provide both anatomical and functional information, ultimately improving the dynamic assessment of patients with CAD.³⁷ In addition, there are promising clinical data with the selective use of CT-FFR in pre-TAVI patients. Michail et al. in the CAST-FFR study suggested a good correlation between diagnostic accuracy of CT-FFR versus conventional FFR in pre-TAVI assessment and an improved accuracy compared to CTA alone.³⁸

Another non-invasive technology for diagnosis of CAD is the angiographybased quantitative flow ratio (QFR) software that uses the Thrombolysis in MI (TIMI) frame count of a single vessel in two orthogonal projections as the surrogate blood flow marker to calculate the translesional gradient ratio. Mejía-Rentería et al. demonstrated superior diagnostic performance of QFR compared to angiography based on FFR as a reference in assessing the functional relevance of coronary lesions in severe AS patients undergoing TAVI (AUC 0.88; 95% CI [0.82–0.93] versus 0.74; 95% CI [0.66–0.81], respectively; p=0.0002)..³⁹ Particularly when the aortic valvular area (AVA) is \geq 0.80 cm², agreement between both methods was 91%, and it decreased to 79% when the AVA was between 0.60 and 0.80 cm, although coronary microvascular dysfunction probably affects the overall diagnostic performance of QFR.^{39,40} All these promising techniques have some limitations and larger prospective and randomised studies are still warranted.

Percutaneous Coronary Intervention in TAVI Patients

There is a lack of robust data and randomised clinical evidence on the indication for PCI in patients with significant CAD undergoing TAVI. In general, the decision to perform PCI before TAVI commonly relies on recommendations from stable CAD guidelines, including the presence of ischaemic symptoms and the anatomy of the coronary lesions. The American College of Cardiology has proposed a treatment algorithm considering a higher benefit of PCI in patients undergoing TAVI with proximal epicardial coronary stenosis >70% or left main stenosis >50%, patients' symptoms or if CAD access in the future would be limited by TAVI (*Figure 3*).⁴¹

A previous systematic review of nine studies involving 3,858 participants showed that those patients who underwent PCI showed higher rates of major vascular complications and mortality at 30 days.⁷ Nonetheless, there were no differences in effect estimates for 30-day cardiovascular mortality, MI, acute kidney injury, stroke or mortality at 1 year.⁷ The only prospective and randomised controlled trial comparing elective preprocedure PCI versus no PCI in patients undergoing TAVI with significant

Figure 3: Proposed Algorithm for the Management of Coronary Artery Disease in Patients Undergoing TAVI

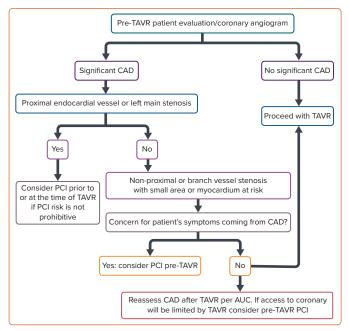

AUC = area under the curve; CAD = coronary artery disease; PCI = percutaneous coronary intervention; TAVI = transcatheter aortic valve implantation; TAVR = transcatheter aortic valve replacement. Source: Ramee et al. 2016.⁴¹ Adapted with permission from Elsevier

CAD is the ACTIVATION trial.⁴² The study randomised 235 patients to the treatment of significant CAD by PCI (test arm) versus no PCI (control arm). Significant coronary disease was defined as \geq 1 lesion of \geq 70% severity in a major epicardial vessel or 50% in a vein graft or protected left main lesion.⁴² There were no differences in the primary endpoints of death or rehospitalisation at 1-year follow-up between the two treatment strategies. However, there was a higher rate of bleeding in the PCI group (44.5% versus 28.4%, p=0.02) in the first 30 days after the TAVI procedure.⁴³

Likewise, Chakravarty et al. evaluated 204 patients with coexisting aortic valve disease and LM coronary disease undergoing TAVI in addition to PCI.⁴⁴ This large case series demonstrated that even for LM disease in patients undergoing TAVI, it is feasible and safe to perform a planned LM PCI before or during TAVI procedures, with clinical outcomes comparable to that of isolated TAVI procedures.⁴⁴

Another important aspect in such patients is the completeness of revascularisation when indicated. Using the residual SYNTAX score (rSS), a previous meta-analysis has shown that patients with a higher rSS have increased mortality after TAVI, suggesting the negative impact of incomplete coronary revascularisation.^{8,45} Although these findings are contradictory and should be evaluated in the context of the presence of ischaemia, it is important to provide complete revascularisation in such patients undergoing TAVI, at least in the main vessels/territories.⁴⁶

Percutaneous Coronary Intervention Before TAVI

Patients may benefit from both therapeutic strategies, either staged versus simultaneous procedures. Some observational studies have suggested that PCI performed 30 days before TAVI may increase the risk of vascular and bleeding complications, probably associated with the additional vascular puncture.⁴⁷ However, this strategy may reduce periprocedural MI as well as protecting patients at high-risk for developing contrast-induced nephropathy from dye overload. This is of greater

importance for those with previous chronic kidney disease (30–50% of the TAVI population), congestive heart failure, anaemia, AF, among other factors that together may also increase mortality.⁴⁸

Collectively, considering the absence of robust data and despite some apparently contradictory results, PCI seems to be safe before TAVI procedures in patients with severe CAD who are symptomatic (angina), or have acute coronary syndrome (ACS), or even have positive ischaemia tests (invasive or non-invasive), without a significant increase in the risk of complications with an improvement in the overall prognosis in selected cases after medium- to long-term follow-up.⁴⁹

Concomitant Percutaneous Coronary Intervention and TAVI

It is possible that simultaneous PCI and TAVI could be an adequate strategy for unstable patients with very elevated aortic gradients who are at high risk for coronary occlusion, such as ostial lesions, low LM height and valve-in-valve (VIV) implant.⁴⁹ Several studies have suggested the safety of performing PCI and TAVI at the same time, probably due to lower vascular bleeding complications, as well as reducing procedure time and minimising the need for dual antiplatelet therapy (DAPT).^{50,51}

Yang et al. compared concomitant versus staged PCI and TAVI through a systematic review of four studies including 209 patients and showed no differences in overall 30-day mortality between the groups, as well as renal failure, peri-procedural MI, life-threatening bleeding and major stroke.⁶ Ochiai et al. investigated the optimal timing for PCI comparing three strategies (PCI pre-TAVI versus PCI concomitant to TAVI versus PCI post-TAVI) and found no differences after 2-year follow-up in the composite of major adverse cardiac and cerebrovascular events (concomitant versus pre-TAVI, HR 0.92; 95% CI [0.52–1.66]; p=0.79; postversus pre-TAVI, HR 0.45; 95% CI [0.18–1.16]; p=0.10).⁵² Therefore, the optimal timing of PCI and TAVI remains unclear and must be individualised for each patient (*Table 3*).

Percutaneous Coronary Intervention After TAVI

As the TAVI procedure become available to patients from all surgical risk categories, a longer life expectancy brings greater possibility of PCI after TAVI, as well as VIV procedures. However, there are a large number of technical difficulties for selective catheterisation of the coronary ostia when the TAVI bioprosthesis is in place and during VIV procedures where it might be unfeasible in approximately a third of patients.^{53,54}

Optimising transcatheter aortic valve commissural alignment in native annulus may avoid coronary artery overlap and facilitate coronary access in the future, especially using certain types of self-expandable transcatheter bioprostheses (Evolut from Medtronic and ACURATE-neo from Boston Scientific).^{52–56} Redondo et al. developed a promising method for proper commissural alignment (ACURATE-neo bioprosthesis) to insert the delivery system with a patient-specific rotation based on CT data analysis, tested in 3D, printed in silico models and *in vivo*.⁵⁶ The results suggested an important reduction in commissural misalignment and coronary artery overlap.⁵⁶

Yudi et al. proposed a catheter selection algorithm depending on the type of bioprosthesis, the procedure (ICA or PCI), and the position of the transcatheter valve commissure with respect to the coronary ostium.⁵⁷ Another study reported technical success in all 46 cases of PCI performed immediately after balloon-expandable TAVI within the same operative session.⁵⁴

Table 3: Timing Comparison of Percutaneous Coronary Intervention Strategies for Patients Undergoing TAVI

	Benefits	Risks		
PCI before TAVI	 Improves coronary flow pre-TAVI Reduces periprocedural MI Easier coronary access Less contrast infusion Less probability of CIN 	 Haemodynamic deterioration during PCI (elevated aortic gradients, ostial lesions) Vascular injury and bleeding (additional vascular puncture) Increase in bleeding risk due to the need for DAPT 		
Simultaneous PCI and TAVI	 Avoids additional vascular puncture (injury and bleeding) Reduces hospitalisations and costs Reduces haemodynamic deterioration for elevated or unstable aortic gradients Reduces DAPT duration 	 Increases volume of contrast infusion (risk of CIN) Increases the procedure duration (X-ray exposure, operator fatigue) 		
PCI after TAVI	 Improves haemodynamic pre-PCI Improves accuracy of functional assessment of CAD Reduces bleeding risk (no previous DAPT) 	Ischaemia during TAVIDifficult coronary cannulation		

CAD = coronary artery disease; CIN = contrast-induced nephropathy; DAPT = dual antiplatelet therapy; PCI = percutaneous coronary intervention; TAVI = transcatheter aortic valve implantation.

Coronary Complications Post-TAVI

Coronary obstruction remains a rare but potentially life-threatening complication of TAVI and it usually occurs after valve implantation and more frequently in women and during VIV procedures.^{58–60} A low coronary ostium take off and shallow sinus of Valsalva are important risk factors during native aortic valve TAVI. In cases of VIV, the main risk factors relate to the type of surgical bioprosthesis (stented with externally mounted leaflets and stentless bioprosthesis) and a shorter virtual valve-tocoronary ostia distance.^{58–60} Persistent severe hypotension immediately after valve implantation, irrespective of the presence or absence of STsegment changes, should prompt the possibility of coronary obstruction, with the evaluation of new segmental abnormalities in the echocardiogram, as well as coronary ostia flow. PCI is a feasible and effective treatment in most cases, although the rates of additional haemodynamic support, conversion to open heart surgery or stent compression requiring the implantation of a second stent remain important challenges. Therefore, preventive measures may also be undertaken, such as using a guidewire, with or without a stent placement, in higher risk patients.

Unplanned PCI following TAVI is not common and ACS is frequently related to an atherothrombotic mechanism, progression of CAD, or failure of a previous PCI. Stefanini et al.'s study, based on multicentre international registry data, reported PCI due to ACS after TAVI at a median time of 191 days.⁶¹ There was PCI success in 96.6%, and no significant differences between patients treated with balloon-expandable and self-expandable bioprostheses (100% versus 94.9%; p=0.150).⁶¹ However, considering a retrospective cohort study, statistical analysis limitations and significant biases may affect the conclusion. Another recent cohort of 779 patients reported an incidence of ~10% of an ACS at a median follow-up of ~2 years.⁶² Of note, a non–ST-segment elevation MI (NSTEMI) type 2 occurred in 36%, unstable angina in 35% and NSTEMI type 1 in 28%, yielding an all-cause mortality rate of 37% after a median follow-up of 21 months post-ACS.⁶²

Other potential mechanisms for coronary events might be impaired flow dynamics and coronary hypoperfusion related to the TAVI bioprosthesis, a coronary embolism related to subclinical leaflet thrombosis in a bioprosthetic aortic valve thrombosis, a late valve migration occluding the coronary ostia and Kounis hypersensitivity-associated thrombotic syndrome.^{62–65}

Dual Anti-platelet Therapy Timing

Medical therapy including antiplatelet therapy is often recommended for asymptomatic patients with ACS or stable CAD, with applicability for the

Figure 4: Algorithm for Oral Anticoagulation or Antiplatelet Therapy in Patients Undergoing TAVI and Recent Coronary Stenting

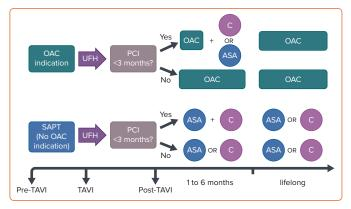

ASA = acetylsalicylic acid (75–100 mg/daily); C = clopidogrel (75 mg/daily); OAC = oral anticoagulation (vitamin K antagonists or direct oral anticoagulants); PCI = percutaneous coronary intervention; SAPT = single antiplatelet therapy; TAVI = transcatheter aortic valve implantation; UFH = unfractionated heparin. Data source: Ten Berg et al. 2021.⁵⁵

TAVI population. Nonetheless, safety of DAPT is an important consideration for PCI in TAVI patients given the higher bleeding risk (HBR) profile that is generally seen among these patients. Although more potent antiplatelet therapy with ticagrelor and prasugrel may be considered for high-risk PCI, especially in patients with a recent ACS, there are no data evaluating its safety in such HBR patients, especially in the periprocedural timing of the TAVI procedure.^{18,19}

Rodes-Cabau et al. suggested a tendency of DAPT (aspirin plus clopidogrel) to increase the incidence of death, MI, ischaemic stroke or transient ischaemic attack, or major or life-threatening bleeding events compared with single antiplatelet therapy (aspirin) at 3-month follow-up. The POPular TAVI trial showed similar results at 1-year follow-up in patients without indication for long-term oral anticoagulation.^{66,67} Thus, the combination of low-dose aspirin plus clopidogrel should be recommended after PCI with therapy duration between 3 to 6 months.^{18,19} However, after this period and for those patients without CAD undergoing TAVI, monotherapy either with low-dose aspirin or clopidogrel is recommended (*Figure 4*).^{55,68}

Finally, among patients undergoing TAVI more than 35% have concomitant AF with an indication for oral anticoagulation (OAC) and without recent PCI

or formal indication to receive antiplatelet therapy.⁶⁹ OAC alone should be indicated in such circumstances (*Figure 4*).^{55,68} In patients with an indication for concomitant use of OAC and antiplatelet therapy, triple therapy (DAPT plus OAC) should be avoided, and only suggested for those patients with a very high thrombotic risk but restricted to a very short period of time (usually for 1 month after recent PCI), followed by clopidogrel alone plus OAC.^{70,71}

Conclusion

CAD concomitant with severe AS in elderly patients undergoing TAVI is very common and therefore requires careful assessment and proper management of ischaemia. Although the standard evaluation of coronary

- Pibarot P, Dumesnil JG. Improving assessment of aortic stenosis. J Am Coll Cardiol 2012;60:169–80. https://doi. org/10.1016/j.jacc.2011.11.078; PMID: 22789881.
- Stewart BF, Siscovick D, Lind BK, et al. Clinical factors associated with calcific aortic valve disease. Cardiovascular Health Study. J Am Coll Cardiol 1997;29:630–4. https://doi. org/10.1016/S0735-1097(96)00563-3; PMID: 9060903.
- Thalji NM, Suri RM, Daly RC, et al. Assessment of coronary artery disease risk in 5463 patients undergoing cardiac surgery: when is preoperative coronary angiography necessary? J Thorac Cardiovasc Surg 2013;146:1055–64.e1. https://doi.org/10.1016/j.jtcvs.2013.06.046; PMID: 24012061.
- Malmberg M, Gunn J, Sipila J, et al. Comparison of longterm outcomes of patients having surgical aortic valve replacement with versus without simultaneous coronary artery bypass grafting. *Am J Cardiol* 2020;125:964–9. https:// doi.org/10.1016/j.amjcard.2019.12.015; PMID: 31948663.
- Lerman DA, Prasad S, Alotti N. Calcific aortic valve disease: molecular mechanisms and therapeutic approaches. *Eur Cardiol* 2015;10:108–12. https://doi.org/10.15420/ ecr.2015.10.2.108; PMID: 27274771.
- Yang Y, Huang FY, Huang BT, et al. The safety of concomitant transcatheter aortic valve replacement and percutaneous coronary intervention: a systematic review and meta-analysis. *Medicine (Baltimore)* 2017;96:e8919. https://doi.org/10.1097/MD.000000000008919; PMID: 29310382.
- Kotronias RA, Kwok CS, George S, et al. Transcatheter aortic valve implantation with or without percutaneous coronary artery revascularization strategy: a systematic review and meta-analysis. J Am Heart Assoc 2017;6 e005960. https://doi. org/10.1161/JAHA.117.005960; PMID: 28655733.
- D'Àscenzo F, Verardi R, Visconti M, et al. Independent impact of extent of coronary artery disease and percutaneous revascularisation on 30-day and one-year mortality after TAVI: a meta-analysis of adjusted observational results. *EuroIntervention* 2018;14:e1169–77. https://doi.org/10.4244/EIJ-D-18-00098; PMID: 30082258.
- Mack MJ, Leon MB, Thourani VH, et al. Transcatheter aorticvalve replacement with a balloon-expandable valve in lowrisk patients. *N Engl J Med* 2019;380:1695–705. https://doi. org/10.1056/NEJMoa1814052; PMID: 30883058.
- Makkar RR, Thourani VH, Mack MJ, et al. Five-year outcomes of transcatheter or surgical aortic-valve replacement. N Engl J Med 2020;382:799–809. https://doi. org/10.1056/NEJMoa1910555; PMID: 31995682.
- Popma JJ, Deeb GM, Yakubov SJ, et al. Transcatheter aorticvalve replacement with a self-expanding valve in low-risk patients. *N Engl J Med* 2019;380:1706–15. https://doi. org/10.1056/NEJMoa1816885; PMID: 30883053.
- Popma JJ, Adams DH, Reardon MJ, et al. Transcatheter aortic valve replacement using a self-expanding bioprosthesis in patients with severe aortic stenosis at extreme risk for surgery. J Am Coll Cardiol 2014;63:1972–81. https://doi.org/10.1016/j.jacc.2014.02.556; PMID: 24657695.
- Reardon MJ, Van Mieghem NM, Popma JJ, et al. Surgical or transcatheter aortic-valve replacement in intermediate-risk patients. N Engl J Med 2017;376:1321–31. https://doi. org/10.1056/NEJMoa1700456; PMID: 28304219.
- Sengupta A, Zaid S, Kamioka N, et al. Mid-term outcomes of transcatheter aortic valve replacement in extremely large annuli with Edwards SAPIEN 3 valve. *JACC Cardiovasc Interv* 2020;13:210–6. https://doi.org/10.1016/j.jcin.2019.08.042; PMID: 31883715.
- Van Mieghem NM, Popma JJ, Deeb GM, et al. Complete 2-year results confirm Bayesian analysis of the SURTAVI trial. *JACC Cardiovasc Interv* 2020;13:323–31. https://doi. org/10.1016/j.jcin.2019.10.043; PMID: 32029248.
- 16. Sankaramangalam K, Banerjee K, Kandregula K, et al.

Impact of coronary artery disease on 30-day and 1-year mortality in patients undergoing transcatheter aortic valve replacement: a meta-analysis. *J Am Heart Assoc* 2017;6:e006092. https://doi.org/10.1161/JAHA.117.006092; PMID: 29021275.

- Faroux L, Guimaraes L, Wintzer-Wehekind J, et al. Coronary artery disease and transcatheter aortic valve replacement: JACC state-of-the-art review. J Am Coll Cardiol 2019;74:362– 72. https://doi.org/10.1016/j.jacc.2019.06.012; PMID: 31319919.
- Fihn SD, Blankenship JC, Alexander KP, et al. 2014 ACC/ AHA/AATS/PCNA/SCAI/STS focused update of the guideline for the diagnosis and management of patients with stable ischemic heart disease: a report of the American College of Cardiology/American Heart Association Task Force on Practice Guidelines, and the American Association for Thoracic Surgery, Preventive Cardiovascular Nurses Association, Society for Cardiovascular Angiography and Interventions, and Society of Thoracic Surgeons. J Am Coll Cardiol 2014;64:1929–49. https://doi.org/10.1016/j. iacc.2014.07.017; PMID: 25077860.
- Neumann FJ, Sousa-Uva M, Ahlsson A, et al. 2018 ESC/ EACTS Guidelines on myocardial revascularization. *Eur Heart* J 2019;40:87–165. https://doi.org/10.1093/eurhearti/ehy394; PMID: 30165437.
- Ahmad Y, Gotberg M, Cook C, et al. Coronary hemodynamics in patients with severe aortic stenosis and coronary artery disease undergoing transcatheter aortic valve replacement: implications for clinical indices of coronary stenosis severity. *JACC Cardiovasc Interv* 2018;11:2019–31. https://doi.org/10.1016/j.jcin.2018.07.019; PMID: 30154062.
- Pesarini G, Scarsini R, Zivelonghi C, et al. Functional assessment of coronary artery disease in patients undergoing transcatheter aortic valve implantation: influence of pressure overload on the evaluation of lesions severity. *Circ Cardiovasc Interv* 2016;9:e004088. https://doi. org/10.1161/CIRCINTERVENTIONS.116.004088; PMID: 27803040.
- Scarsini R, Pesarini G, Lunardi M, et al. Observations from a real-time, iFR-FFR 'hybrid approach' in patients with severe aortic stenosis and coronary artery disease undergoing TAVI. Cardiovasc Revasc Med 2018;19:355–9. https://doi. org/10.1016/j.carrev.2017.09.019; PMID: 29113864.
- Stanojevic Ď, Gunasekaran P, Tadros P, et al. Intravenous adenosine infusion is safe and well tolerated during coronary fractional flow reserve assessment in elderly patients with severe aortic stenosis. *J Invasive Cardiol* 2016;28:357–61. PMID: 27315577.
- Lunardi M, Scarsini R, Venturi G, et al. Physiological versus angiographic guidance for myocardial revascularization in patients undergoing transcatheter aortic valve implantation. *J Am Heart Assoc* 2019;8:e012618. https://doi.org/10.1161/ JAHA 119.012618: PMID: 31718439
- Gotberg M, Cook CM, Sen S, et al. The evolving future of instantaneous wave-free ratio and fractional flow reserve. J Am Coll Cardial 2017;70:1379–402. https://doi.org/10.1016/j. jacc.2017.07.770; PMID: 28882237.
- Andreini D, Pontone G, Mushtaq S, et al. Diagnostic accuracy of multidetector computed tomography coronary angiography in 325 consecutive patients referred for transcatheter aortic valve replacement. *Am Heart J* 2014;168:332–9. https://doi.org/10.1016/j.ahj.2014.04.022; PMID: 25173545.
- Hamdan A, Wellnhofer E, Konen E, et al. Coronary CT angiography for the detection of coronary artery stenosis in patients referred for transcatheter aortic valve replacement. *J Cardiovasc Comput Tomogr* 2015;9:31–41. https://doi. org/10.1016/j.jcct.2014.11.008; PMID: 25576406.

anatomy is still invasive ICA, complementary haemodynamic functional methods such as FFR and iFR and non-invasive methods, such as CTA and FFR-CTA, may improve the diagnosis of ischaemia in such patients and decrease the probability of unnecessary PCI.

Since the prognosis of pre-emptive PCI in patients undergoing TAVI with CAD is uncertain and the optimal timing for PCI is still controversial, an individualised approach should be based on the patient's profile, characteristics, symptoms and preferences, as well as the anatomical feasibility of the procedure. Future studies with a larger number of patients are of utmost importance to better define the best treatment of patients with concomitant CAD undergoing TAVI.

- Harris BS, De Cecco CN, Schoepf UJ, et al. Dual-source CT imaging to plan transcatheter aortic valve replacement: accuracy for diagnosis of obstructive coronary artery disease. *Radiology* 2015;275:80–8. https://doi.org/10.1148/ radiol.14140763; PMID: 25393848.
- Matsumoto S, Yamada Y, Hashimoto M, et al. CT imaging before transcatheter aortic valve implantation (TAVI) using variable helical pitch scanning and its diagnostic performance for coronary artery disease. *Eur Radiol* 2017;27:1963–70. https://doi.org/10.1007/s00330-016-4547-4; PMID: 27562479.
- Meier D, Depierre A, Topolsky A, et al. Computed tomography angiography for the diagnosis of coronary artery disease among patients undergoing transcatheter aortic valve implantation. J Cardiovasc Transl Res 2021. https://doi.org/10.1007/s12265-021-10099-8; PMID: 33543417; epub ahead of press.
- Opolski MP, Kim WK, Liebetrau C, et al. Diagnostic accuracy of computed tomography angiography for the detection of coronary artery disease in patients referred for transcatheter aortic valve implantation. *Clin Res Cardiol* 2015;104:471–80. https://doi.org/10.1007/s00392-014-0806-z; PMID: 25559245.
- Pontone G, Andreini D, Bartorelli AL, et al. Feasibility and accuracy of a comprehensive multidetector computed tomography acquisition for patients referred for balloonexpandable transcatheter aortic valve implantation. *Am Heart* J 2011;161:1106–13. https://doi.org/10.1016/j.ahj.2011.03.003; PMID: 21641357.
- Strong C, Ferreira A, Teles RC, et al. Diagnostic accuracy of computed tomography angiography for the exclusion of coronary artery disease in candidates for transcatheter aortic valve implantation. *Sci Rep* 2019;9:19942. https://doi. org/10.1038/s41598-019-56519-3; PMID: 31882777.
- Chieffo A, Giustino G, Spagnolo P, et al. Routine screening of coronary artery disease with computed tomographic coronary angiography in place of invasive coronary angiography in patients undergoing transcatheter aortic valve replacement. *Circ Cardiovasc Interv* 2015;8:e002025. https://doi.org/10.1161/CIRCINTERVENTIONS.114.002025; PMID: 26160830.
- van den Boogert TPW, Vendrik J, Claessen B, et al. CTCA for detection of significant coronary artery disease in routine TAVI work-up: a systematic review and meta-analysis. *Neth Heart J* 2018;26:591–9. https://doi.org/10.1007/s12471-018-1149-6; PMID: 30178209.
- 36. van den Boogert TPW, Claessen B, Opolski MP, et al. DEtection of ProxImal Coronary stenosis in the work-up for Transcatheter aortic valve implantation using CTA (from the DEPICT CTA collaboration). *Eur Radiol* 2021. https://doi. org/10.1007/s00330-021-08095-2; PMID: 34132873; epub ahead of press.
- Lu MT, Ferencik M, Roberts RS, et al. Noninvasive FFR derived from coronary CT angiography: management and outcomes in the PROMISE trial. *JACC Cardiovasc Imaging* 2017;10:1350–8. https://doi.org/10.1016/j.jcmg.2016.11.024; PMID: 28412436.
- Michail M, Ihdayhid AR, Comella A, et al. Feasibility and validity of computed tomography-derived fractional flow reserve in patients with severe aortic stenosis: The CAST-FFR study. *Circ Cardiovasc Interv* 2021;14:e009586. https:// doi.org/10.1161/CIRCINTERVENTIONS.120.009586; PMID: 33322917.
- Mejia-Renteria H, Lee JM, Lauri F, et al. Influence of microcirculatory dysfunction on angiography-based functional assessment of coronary stenoses. *JACC Cardiovasc Interv* 2018;11:741–53. https://doi.org/10.1016/j. jcin.2018.02.014; PMID: 29673505.
- 40. Mejia-Renteria H, Nombela-Franco L, Paradis JM, et al.

Angiography-based quantitative flow ratio versus fractional flow reserve in patients with coronary artery disease and severe aortic stenosis. *EuroIntervention* 2020;16:e285–92. https://doi.org/10.4244/EIJ-D-19-01001; PMID: 32207408.

- Ramee S, Anwaruddin S, Kumar G, et al. The rationale for performance of coronary angiography and stenting before transcatheter aortic valve replacement: from the Interventional Section Leadership Council of the American College of Cardiology. *JACC Cardiovasc. Interv* 2016;9:2371–5. https://doi.org/10.1016/j.jcin.2016.09.024; PMID: 27931592.
- Khawaja MZ, Wang D, Pocock S, et al. The percutaneous coronary intervention prior to transcatheter aortic valve implantation (ACTIVATION) trial: study protocol for a randomized controlled trial. *Trials* 2014;15:300. https://doi. org/10.1186/1745-6215-15-300; PMID: 25059340.
- Patterson T, Clayton T, Dodd M, et al. ACTIVATION (PercutAneous Coronary inTervention prlor to transcatheter aortic VAIve implantaTION): a randomized clinical trial. JACC Cardiovasc Interv 2021;14:1965–74. https://doi.org/10.1016/j. icin.2021.06.041; PMID: 34556269.
- Chakravarty T, Sharma R, Abramowitz Y, et al. Outcomes in patients with transcatheter aortic valve replacement and left main stenting: the TAVR-LM registry. J Am Coll Cardiol 2016;67:951–60. https://doi.org/10.1016/j.jacc.2015.10.103; PMID: 26916485.
- 45. Witberg G, Zusman O, Codner P, et al. Impact of coronary artery revascularization completeness on outcomes of patients with coronary artery disease undergoing transcatheter aortic valve replacement: a meta-analysis of studies using the residual SYNTAX score (synergy between PCI with taxus and cardiac surgery). *Circ Cardiovasc Interv* 2018;11:e006000. https://doi.org/10.1161/ CIRCINTERVENTIONS.117.006000; PMID: 29870384.
- Paradis JM, Fried J, Nazif T, et al. Aortic stenosis and coronary artery disease: what do we know? What don't we know? A comprehensive review of the literature with proposed treatment algorithms. *Eur Heart J* 2014;35:2069– 82. https://doi.org/10.1093/eurheartj/ehu247; PMID: 24970334.
- van Rosendael PJ, van der Kley F, Kamperidis V, et al. Timing of staged percutaneous coronary intervention before transcatheter aortic valve implantation. *Am J Cardiol* 2015;115:1726–32. https://doi.org/10.1016/j. amjcard.2015.03.019; PMID: 25890631.
- Allende R, Webb JG, Munoz-Garcia AJ, et al. Advanced chronic kidney disease in patients undergoing transcatheter aortic valve implantation: insights on clinical outcomes and prognostic markers from a large cohort of patients. *Eur Heart J* 2014;35:2685–96. https://doi.org/10.1093/eurhearti/ehu175; PMID: 24796337.
- Perez S, Thielhelm TP, Cohen MG. To revascularize or not before transcatheter aortic valve implantation? *J Thorac Dis* 2018;10:s3578–S87. https://doi.org/10.21037/jtd.2018.09.85; PMID: 30505538.
- Barbanti M, Todaro D, Costa G, et al. Optimized screening of coronary artery disease with invasive coronary angiography and ad hoc percutaneous coronary intervention during transcatheter aortic valve replacement. *Circ Cardiovasc Interv* 2017;10:e005234. https://doi.org/10.1161/ CIRCINTERVENTIONS.117.005234; PMID: 28768757.

- Penkalla A, Pasic M, Drews T, et al. Transcatheter aortic valve implantation combined with elective coronary artery stenting: a simultaneous approach. *Eur J Cardiothorac Surg* 2015;47:1083–9. https://doi.org/10.1093/ejcts/ezu339; PMID: 25217500.
- Ochiai T, Yoon SH, Flint N, et al. Timing and outcomes of percutaneous coronary intervention in patients who underwent transcatheter aortic valve implantation. *Am J Cardiol* 2020;125:1361–8. https://doi.org/10.1016/j. amjcard.2020.01.043; PMID: 32106928.
- Blumenstein J, Kim WK, Liebetrau C, et al. Challenges of coronary angiography and intervention in patients previously treated by TAVI. *Clin Res Cardiol* 2015;104:632–9. https://doi.org/10.1007/s00392-015-0824-5; PMID: 25720330.
- Nai Fovino L, Scotti A, Massussi M, et al. Coronary angiography after transcatheter aortic valve replacement (TAVR) to evaluate the risk of coronary access impairment after TAVR-in-TAVR. J Am Heart Assoc 2020;9:e016446. https://doi.org/10.1161/JAHA.120.016446; PMID: 32578484.
- 55. Ten Berg J, Sibbing D, Rocca B, et al. Management of antithrombotic therapy in patients undergoing transcatheter aortic valve implantation: a consensus document of the ESC Working Group on Thrombosis and the European Association of Percutaneous Cardiovascular Interventions (EAPCI), in collaboration with the ESC Council on Valvular Heart Disease. Eur Heart J 2021;42:2265–9. https://doi. org/10.1093/eurheatij/ehab196; PMID: 33822924.
- Redondo A, Valencia-Serrano F, Santos-Martinez S, et al. Accurate commissural alignment during ACURATE neo TAVI procedure. Proof of concept. *Rev Esp Cardiol (Engl Ed)* 2021. https://doi.org/10.1016/j.rec.2021.02.004; PMID: 33781722; epub ahead of press.
- Yudi MB, Sharma SK, Tang GHL, Kini A. Coronary angiography and percutaneous coronary intervention after transcatheter aortic valve replacement. *J Am Coll Cardiol* 2018;711360–78. https://doi.org/10.1016/j.jacc.2018.01.057; PMID: 29566822.
- Ribeiro HB, Nombela-Franco L, Urena M, et al. Coronary obstruction following transcatheter aortic valve implantation: a systematic review. *JACC Cardiovasc Interv* 2013;6:452–61. https://doi.org/10.1016/j.jcin.2012.11.014; PMID: 23602458.
- Ribeiro HB, Rodes-Cabau J, Blanke P, et al. Incidence, predictors, and clinical outcomes of coronary obstruction following transcatheter aortic valve replacement for degenerative bioprosthetic surgical valves: insights from the VIVID registry. *Eur Heart J* 2018;39:687–95. https://doi. org/10.1093/eurhearti/ehx455; PMID: 29020413.
- Ribeiro HB, Webb JG, Makkar RR, et al. Predictive factors, management, and clinical outcomes of coronary obstruction following transcatheter aortic valve implantation: insights from a large multicenter registry. J Am Coll Cardiol 2013;62:1552–62. https://doi.org/10.1016/j.jacc.2013.07.040; PMID: 23954337.
- Stefanini GG, Cerrato E, Pivato CA, et al. Unplanned percutaneous coronary revascularization after TAVR: a multicenter international registry. *JACC Cardiovssc Interv* 2021;14:198–207. https://doi.org/10.1016/j.jcin.2020.10.031; PMID: 33478637.
- 62. Vilalta V, Asmarats L, Ferreira-Neto AN, et al. Incidence,

clinical characteristics, and impact of acute coronary syndrome following transcatheter aortic valve replacement. *JACC Cardiovasc Interv* 2018;11:2523–33. https://doi. org/10.1016/j.jcin.2018.09.001; PMID: 30573061.

- Lugomirski P, McArdle B, Alak A, et al. Late presentation of left main coronary artery impingement post-transcatheter aortic valve replacement. *JACC Cardiovasc Interv* 2015;8:e159–60. https://doi.org/10.1016/j.jcin.2015.03.033; PMID: 26315749.
- Ramirez R, Ovakimyan O, Lasam G, Lafferty K. A very late presentation of a right coronary artery occlusion after transcatheter aortic valve replacement. *Cardiol Res* 2017;8:131–3. https://doi.org/10.14740/cr559w; PMID: 28725331.
- Soufras GD, Hahalis G, Kounis NG. Thrombotic complications associated with transcatheter aortic valve implantation: the role of Kounis hypersensitivity-associated thrombotic syndrome. *Cardiovasc Pathol* 2014;23:383–4. https://doi. org/10.1016/j.carpath.2014.06.004; PMID: 25060387.
- 66. Rodes-Cabau J, Masson JB, Welsh RC, et al. Aspirin versus aspirin plus clopidogrel as antithrombotic treatment following transcatheter aortic valve replacement with a balloon-expandable valve: The ARTE (Aspirin Versus Aspirin + Clopidogrel Following Transcatheter Aortic Valve Implantation) randomized clinical trial. *JACC Cardiovasc Interv* 2017;10:1357–65. https://doi.org/10.1016/j.jcin.2017.04.014; PMID: 28527771.
- Brouwer J, Nijenhuis VJ, Delewi R, et al. Aspirin with or without clopidogrel after transcatheter aortic-valve implantation. *N Engl J Med* 2020;383:1447–57. https://doi. org/10.1056/NEJMoa2017815; PMID: 32865376.
- Otto CM, Nishimura RA, Bonow RO, et al. 2020 ACC/AHA guideline for the management of patients with valvular heart disease: a report of the American College of Cardiology/American Heart Association Joint Committee on Clinical Practice Guidelines. *Circulation* 2021;143:e72–227. https://doi.org/10.1161/CIR.00000000000032; PMID: 33332149.
- 69. Tarantini G, Mojoli M, Windecker S, et al. Prevalence and impact of atrial fibrillation in patients with severe aortic stenosis undergoing transcatheter aortic valve replacement: an analysis from the SOURCE XT prospective multicenter registry. *JACC Cardiovasc Interv* 2016;9:937–46. https://doi. org/10.1016/j.jcin.2016.01.037; PMID: 27085579.
- Valgimigli M, Bueno H, Byrne RA, et al. 2017 ESC focused update on dual antiplatelet therapy in coronary artery disease developed in collaboration with EACTS: The Task Force for dual antiplatelet therapy in coronary artery disease of the European Society of Cardiology (ESC) and of the European Association for Cardio-Thoracic Surgery (EACTS). *Eur Heart J* 2018;39:213–60. https://doi.org/10.1093/ eurhearti/ehx419; PMID: 28886622.
- Kuno T, Yokoyama Y, Briasoulis A, et al. Duration of antiplatelet therapy following transcatheter aortic valve replacement: systematic review and network meta-analysis. J Am Heart Assoc 2021;10:e019490. https://doi.org/10.1161/ JAHA.120.019490; PMID: 33870703.