# **CASE REPORT**

# **Open Access**

# Right ventricular perforation, pneumothorax, and a pneumatocele by a pacemaker lead: a case report



Shihoko Iwata<sup>1\*</sup>, Ayana Hirose<sup>1</sup>, Ikue Furui<sup>1</sup>, Takako Matsumoto<sup>2</sup>, Makoto Ozaki<sup>1</sup> and Yasuko Nagasaka<sup>1</sup>

# Abstract

**Background:** Perforation of the right ventricle by a pacemaker lead is a rare and potentially life-threatening complication. We present a patient who developed right ventricular perforation, pneumothorax, and a cyst and underwent partial lung resection.

**Case presentation:** A 94-year-old woman was diagnosed with sick sinus syndrome and underwent a dual-chamber permanent pacemaker implantation. The next day, pacing failed and chest radiography showed that the right ventricular lead was outside the cardiac silhouette. Computed tomography revealed that the lead had perforated the right ventricular apex, causing a left-sided pneumothorax and a cystic lesion at the site of pulmonary injury by the pacemaker lead. The patient underwent lung resection and a right ventricular lead extraction. Pathological analysis revealed the cystic lesion to be an acute pneumatocele.

**Conclusions:** Pneumothorax and pneumatocele associated with right ventricular pacemaker lead perforation is extremely rare. In our case, a radical surgical intervention provided an excellent outcome.

Keywords: Pacemaker lead, Cardiac perforation, Pneumothorax, Pneumatocele, Lung resection

# Background

Acute pacemaker lead perforation of the right ventricle is rare but accompanies potentially life-threatening complications such as cardiac tamponade, pneumothorax, hemothorax, or death [1]. When the rapid progression of pericardial effusion or neighboring organ injury result in hemodynamic instability, surgical management may be the best treatment option [2]. We present a patient who developed acute right ventricular (RV) perforation, pneumothorax, and a pneumatocele because of a RV pacemaker lead and underwent the lead removal after thoracotomy and partial lung resection two days after the pacemaker implantation.

\* Correspondence: shk\_wt\_0204@ybb.ne.jp

<sup>1</sup>Department of Anesthesiology, Tokyo Women's Medical University Hospital, 8-1, Kawada-cho, Shinjuku-ku, Tokyo 162-8666, Japan

Full list of author information is available at the end of the article

# **Case presentation**

A 94-year-old woman with a history of hypertension, congestive heart failure, and an abdominal aortic aneurysm (55 mm  $\times$  63 mm) presented with recurrent syncope episodes and ventricular pauses up to 8.1 s. Sick sinus syndrome was diagnosed, and she underwent a dual-chamber permanent pacemaker (Medtronic Japan Co., LTD., Tokyo, Japan) implantation via the left axillary vein at an outside hospital. The next day, fusion beats due to oversensing were seen on the electrocardiogram and capture threshold of the pacemaker was raised. Chest radiography was notable for the RV lead outside the cardiac silhouette (Fig. 1). Computed tomography (CT) revealed that the lead had perforated the RV apex, causing a left-sided pneumothorax (Fig. 2). The patient was transferred to our hospital for possible surgical intervention. The CT images demonstrated a cystic lesion (25 mm  $\times$  18 mm) of the left lung at the site of pulmonary injury by the pacemaker lead and associated



© The Author(s). 2021 **Open Access** This article is licensed under a Creative Commons Attribution 4.0 International License, which permits use, sharing, adaptation, distribution and reproduction in any medium or format, as long as you give appropriate credit to the original author(s) and the source, provide a link to the Creative Commons licence, and indicate if changes were made. The images or other third party material in this article are included in the article's Creative Commons licence, unless indicated otherwise in a credit line to the material. If material is not included in the article's Creative Commons licence and your intended use is not permitted by statutory regulation or exceeds the permitted use, you will need to obtain permission directly from the copyright holder. To view a copy of this licence, visit http://creativecommons.org/licenses/by/4.0/.

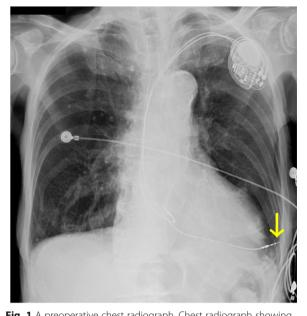

Fig. 1 A preoperative chest radiograph. Chest radiograph showing the pacemaker lead perforating the right ventricle (yellow arrow)

pneumothorax (Fig. 2). The patient did not report any dyspnea and was hemodynamically stable; however, her  $SpO_2$  levels gradually decreased to 90% on room air and oxygen supplementation was started. A multidisciplinary team decided that immediate surgical intervention was necessary.

The patient was transferred to the operating room. Standard anesthesia monitoring was initiated, and arterial and central venous catheters were inserted. After induction of anesthesia, a left-sided double-lumen endotracheal tube (Broncho-Cath<sup>°</sup>, Mallinckrodt Medical, Inc., St Louis, MO, USA) was used for intubation and maintenance of

**Fig. 2** A preoperative chest computed tomography image. Thoracic computed tomography showing a left-sided pneumothorax (yellow arrow) and the pacemaker lead (yellow arrowheads) perforating the right ventricle and lung tissue neighboring a pulmonary cyst (red arrow)

anesthesia. One-lung ventilation was immediately started to prevent tension pneumothorax. Transesophageal echocardiography (TEE; Philips iE33 Ultrasound System, Philips Healthcare, Bothell, WA, USA) revealed two pacemaker leads; however, the location of the perforated myocardium was not identified. Mild aortic regurgitation, mild tricuspid regurgitation, mild reduction of left ventricular systolic motion, and a small pericardial effusion were noted. The pacemaker (DDD) was reprogrammed to asynchronous mode (AOO) at a heart rate of 80 for the usage of unipolar electrocautery.

Thoracotomy was performed at the left anterior 5th intercostal space. Anatomical location of RV lead perforating the apex, with a neighboring swollen area, was consistent with the CT images that presented with the areas of perforation with pneumatocele (Fig. 3). To remove RV lead from the perforated RV apex, RV lead was detached from the generator, and U shape suture with Prolene<sup>™</sup> 4-0 sutures (Ethicon Inc., Somerville, NJ, USA) was placed around the site of perforation. The suture was reinforced with Prolene<sup>™</sup> 4-0 sutures as the lead was extracted from the cardiac wall. Subsequently, the swollen portion of the injured left upper lingular lung segment was resected to prevent worsening of pneumothorax or infection. A new RV lead placement was avoided because the patient demonstrated normal atrioventricular conduction. Pathology of the resected specimen confirmed an aseptic pneumatocele. The clinical course was uneventful. The patient returned to the outside hospital in a stable condition on postoperative day 9.

### Discussion

We report a rare case of RV perforation, pneumatocele and pneumothorax after a pacemaker lead placement, requiring partial lung resection.



**Fig. 3** An intraoperative view of the left upper lobe. An operative image showing the perforation site (black arrow) in the left upper lingular segment, with swollen lung (yellow arrow) containing a pulmonary cyst

RV perforation from pacemaker lead placement occurs rarely (0.3-3%) [1, 3–5]. In contrast to subacute perforation (24 h–1 month after implantation), acute perforation (within 24 h after implantation) with hemodynamic compromise warrants immediate attention. Surgery may be best chosen because of neighboring organ injury, or hemodynamic compromise due to acute cardiac tamponade in the setting of perforated lead removal [2, 6]. On the other hand, in stable conditions, simple direct traction can be considered under close echocardiographic monitoring and with a surgical backup [2, 3, 6]. Because the right heart is a lowpressure system, a perforation may be sealed by the lead itself and/or a combination of muscle contraction and fibrosis over the lead, with minimum sequelae [3, 4].

Strategies should depend on the dynamics of symptoms, pericardial effusion, hemodynamic status, and injured neighboring organs [2, 6].

When the patient is pacing-dependent, lead extraction should be followed by new lead placement in a different location, preferably in the RV outflow tract or the intraventricular septum. In the case of open-chest surgery, the implantation of epicardial leads may be considered [2].

RV lead replacement was avoided in our patient due to patent atrioventricular conduction, considering that the AAI pacing can achieve a clinical outcome similar to that of the DDD. Pneumothorax is a potential complication of vascular access during a pacemaker implantation (0.2–3.87%) [1, 5], frequently seen within the first 24 h after the implantation (1.3–3.87%) [5, 7]. On the other hand, pacemaker lead penetrating the myocardium and causing pneumothorax is rare and usually is found over 24 h after pacemaker implantation [3].

Generally, management of pneumothorax is guided by the amount of air and patient's hemodynamic status [8]. A chest tube should be considered when the patient has respiratory distress, hemopneumothorax, or any pneumothorax larger than 20% of the hemithorax, irrespective of the symptoms [8]. Our patient presented with a pneumothorax that involved almost 10% of the pleural cavity.

Pathological analysis of the resected lung specimen revealed that the cystic space on CT imaging was a pneumatocele. Pneumatocele is an air-filled cystic cavity in the lungs, and frequently caused by severe pneumonia, blunt thoracic trauma, chronic obstructive pulmonary disease, or hydrocarbon ingestion with aspiration [9-12]. Although several mechanisms have been proposed for the development of pulmonary pneumatocele, the exact reasons are unknown [9-11]. On the other hand, pneumatoceles may occur when bronchial injury or inflammation creates a check-valve mechanism for air entry into the lung parenchyma [9, 11, 12]. In general, pneumatocele is a benign, self-limited condition that rarely requires surgical intervention [13]. However, lifethreatening tension pneumatocele with rapid enlargement can result in rupture and pneumothorax. Secondary infection may require surgical interventions [10, 12]. There are no well-established or widely accepted treatment algorithms for pneumatocele [12, 13].

Pneumatocele due to RV pacemaker lead perforation has scarcely been reported, thus, standard of care remains to be determined. In the present case, surgery was chosen because of its potential for infection and pneumothorax, and surgery has better outcomes to avoid recurrent pneumothorax, compared with conservative treatment [14].

# Conclusions

Pneumothorax and pneumatocele associated with RV pacemaker lead perforation is extremely rare, therefore, the treatment is not well established. In our patient, a radical surgical intervention provided an excellent outcome.

#### Abbreviations

RV: Right ventricular; CT: Computed tomography

#### Acknowledgements

The authors thank Dr. Masahide Komagamine for his guidance regarding the cardiac surgical procedures.

#### Authors' contributions

SI wrote and reviewed the manuscript. AH and IF helped in writing the manuscript and perioperative management of anesthesia. TM discussed the surgical implications. MO and YN helped draft and review the manuscript. SI prepared the final draft of the manuscript. The authors read and approved the final manuscript.

#### Funding

None.

#### Availability of data and materials

Not applicable.

#### Declarations

Ethics approval and consent to participate

Not applicable.

#### Consent for publication

Written informed consent for publication of the clinical details was obtained from the patient and her brother.

#### **Competing interests**

The authors declare that they have no competing interests.

#### Author details

<sup>1</sup>Department of Anesthesiology, Tokyo Women's Medical University Hospital, 8-1, Kawada-cho, Shinjuku-ku, Tokyo 162-8666, Japan. <sup>2</sup>Department of Thoracic Surgery, Tokyo Women's Medical University Medical Center East, 2-1-10, Nishiogu, Arakawa-ku, Tokyo 116-8567, Japan.

#### Received: 5 July 2021 Revised: 13 August 2021 Accepted: 18 August 2021 Published online: 09 September 2021

#### References

- Leong KMW, Pollard C, Cooke CJ. Cardiology registrars and permanent pacemaker complication rates in a district general hospital - safety and service implications. Clin Med (Lond). 2014;14(1):34–7. https://doi.org/10. 7861/clinmedicine.14-1-34.
- Banaszewski M, Stępińska J. Right heart perforation by pacemaker leads. Arch Med Sci. 2012;1(1):11–3. https://doi.org/10.5114/aoms.2012.27273.
- Mori H, Kato R, Ikeda Y, Tsutsui K, Hasegawa S, Tanaka S, et al. Percutaneous simple lead traction is a feasible and effective method for right ventricular lead perforations. Int Heart J. 2020;61(1):54–9. https://doi.org/10.1536/ihj.1 9-326.
- Hirschl DA, Jain VR, Spindola-Franco H, Gross JN, Haramati LB. Prevalence and characterization of asymptomatic pacemaker and ICD lead perforation on CT. Pacing Clin Electrophysiol. 2007;30(1):28–32. https://doi.org/10.1111/ j.1540-8159.2007.00575.x.
- Carrión-Camacho MR, Marín-León I, Molina-Doñoro JM, González-López JR. Safety of permanent pacemaker implantation: a prospective study. J Clin Med. 2019;8(1):35. https://doi.org/10.3390/jcm8010035.
- Polin GM, Zado E, Nayak H, Cooper JM, Russo AM, Dixit S, et al. Proper management of pericardial tamponade as a late complication of implantable cardiac device placement. Am J Cardiol. 2006;98(2):223–5. https://doi.org/10.1016/j.amjcard.2006.01.078.
- Ogunbayo GO, Charnigo R, Darrat Y, Morales G, Kotter J, Olorunfemi O, et al. Incidence, predictors, and outcomes associated with pneumothorax during cardiac electronic device implantation: a 16-year review in over 3.7 million patients. Heart Rhythm. 2017;14(12):1764–70. https://doi.org/10.1016/j. hrthm.2017.07.024.
- Tschopp JM, Bintcliffe O, Astoul P, Canalis E, Driesen P, Janssen J, et al. ERS task force statement: diagnosis and treatment of primary spontaneous pneumothorax. Eur Respir J. 2015;46(2):321–35. https://doi.org/10.1183/ 09031936.00219214.
- 9. Quigley MJ, Fraser RS. Pulmonary pneumatocele: pathology and pathogenesis. AJR Am J Roentgenol. 1998;150:1275–7.
- Sugimura A, Takahashi T, Sekihara K, Nagasaka S. Case of rapid formation of intraoperative pulmonary pneumatocele after lobectomy. Ann Thorac Surg. 2020;110(4):e331–2. https://doi.org/10.1016/j.athoracsur.2020.03.028.
- Raoof S, Bondalapati P, Vydyula R, Ryu JH, Gupta N, Raoof S, et al. Cystic lung diseases: algorithmic approach. Chest. 2016;150(4):945–65. https://doi. org/10.1016/j.chest.2016.04.026.
- DiBardino DJ, Espada R, Seu P, Goss JA. Management of complicated pneumatocele. J Thorac Cardiovasc Surg. 2003;126(3):859–61. https://doi. org/10.1016/S0022-5223(03)00367-2.
- Ulutas H, Celik MR, Ozgel M, Soysal O, Kuzucu A. Pulmonary pseudocyst secondary to blunt or penetrating chest trauma: clinical course and diagnostic issues. Eur J Trauma Emerg Surg. 2015;41(2):181–8. https://doi. org/10.1007/s00068-014-0427-2.
- Olesen WH, Katballe N, Sindby JE, Titlestad IL, Andersen PE, Lindahl-Jacobsen R, et al. Surgical treatment versus conventional chest tube drainage in primary spontaneous pneumothorax: a randomized controlled trial. Eur J Cardiothorac Surg. 2018;54(1):113–21. https://doi.org/10.1093/ ejcts/ezy003.

### **Publisher's Note**

Springer Nature remains neutral with regard to jurisdictional claims in published maps and institutional affiliations.

# Submit your manuscript to a SpringerOpen<sup>®</sup> journal and benefit from:

- Convenient online submission
- ► Rigorous peer review
- ► Open access: articles freely available online
- High visibility within the field
- Retaining the copyright to your article

Submit your next manuscript at > springeropen.com