📕 Review Article 🛴

# Isolated Superior Mesenteric Artery Dissection: A Novel Etiology and a Review

Rakan Nasser Eldine, MD, Hassan Dehaini, MD, Jamal Hoballah, MD, and Fady Haddad, MD, FACS

Isolated superior mesenteric artery dissection (ISMAD) is a rare pathology with multifactorial etiology. The aim of this article is to provide a narrative review of the latest literature about ISMAD. Case reports, series, and recent meta-analyses were included. This review is introduced with a brief case report of a rare etiology of ISMAD, followed by a discussion of its etiology, clinical presentation, diagnosis, classification, and treatment, and we report a new cause of ISMAD, that is, blunt abdominal trauma. The etiology of ISMAD is multifactorial, consisting of anatomic, genetic, and systemic components. ISMAD is more common among middle-aged males and in East Asia. Its clinical presentation ranges from asymptomatic to mesenteric ischemia, albeit mortality remains <1%. It is diagnosed and classified mostly by computed tomography angiography, and there are five classification systems for ISMAD, though traumatic etiology may be added. The treatment of ISMAD is mostly conservative, with a success rate exceeding 90%. Endovascular stenting is second line, reserved so far for failed medical management, though its role is expanding to include earlier management of symptomatic patients, while open surgical repair is left for acute mesenteric ischemia with bowel compromise.

**Keywords:** ISMAD, blunt trauma, endovascular, dissection, superior mesenteric artery

Division of Vascular & Endovascular Surgery, Department of Surgery, Faculty of Medicine, American University of Beirut, Beirut, Lebanon

Received: May 13, 2021; Accepted: October 21, 2021 Corresponding author: Fady Haddad, MD, FACS. Division of Vascular & Endovascular Surgery, Department of Surgery, Faculty of Medicine, American University of Beirut, PO Box 11-0236, Riad el Solh 1107 202, Beirut, Lebanon Tel: +961-1-350-000 Ex. 5270, 5272, Fax: N/A E-mail: fh16@aub.edu.lb

**(C) BY-NC-SA** ©2022 The Editorial Committee of Annals of Vascular Diseases. This article is distributed under the terms of the Creative Commons Attribution License, which permits use, distribution, and reproduction in any medium, provided the credit of the original work, a link to the license, and indication of any change are properly given, and the original work is not used for commercial purposes. Remixed or transformed contributions must be distributed under the same license as the original.

#### Introduction

Arterial dissection is a disruption in the arterial wall layers that starts with an intimal tear and progresses to bleeding within the tunica media, forming a false lumen adjacent to the true one. The dissecting flap can obscure orifices of branching arteries, resulting in ischemia of distal organs, while the blood within the false lumen can coagulate and precipitate thromboembolism (**Fig. 1**). Moreover, arterial dissection can damage the tunica adventitia and lead to arterial rupture.<sup>1)</sup> Although arterial dissection is commonly associated with the aorta, any artery is at risk, such as the superior mesenteric artery (SMA).

SMA dissection is usually an extension of aortic dissection,<sup>2)</sup> yet isolated spontaneous SMA dissection (ISMAD) has been reported since 1947,<sup>3)</sup> either as a symptomatic entity or an incidental finding. It remains the most common of the mesenteric vessel dissections.<sup>4,5)</sup> As cases of spontaneous ISMAD continue to be discovered in an increasing manner due to advancement in radiographic technology, this article reviews the most recent updates about ISMAD while simultaneously reporting a novel etiology where ISMAD is secondary to blunt abdominal trauma (BAT).

#### **Case Presentation**

A 59-year-old male, smoker, known to have Hashimoto thyroiditis and dyslipidemia, presented to our clinic for abdominal pain that lasted for three weeks. The pain was diffuse, non-radiating, intermittent, and moderately severe. The patient's vitals were normal, and his physical examination was non-revealing.

Probing more into his history, the patient recalled sustaining a BAT at work, localized to the epigastric region; he tripped and fell onto the corner of a large solid equipment. Initially, the pain was severe, but its intensity abated with time. Nevertheless, the persistence of his pain despite analgesics for 3 days drove him to seek medical advice at another institution, where a computed tomography (CT) of his abdomen, esophagogastroduodenoscopy, and colonoscopy were done. The patient was diagnosed with un-

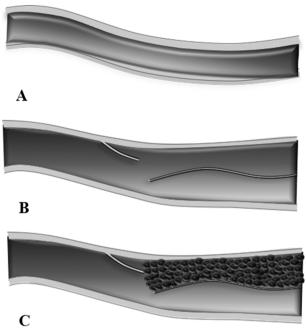

Fig. 1 (A) A patent artery. (B) Arterial dissection with patent true and false lumen. (C) Arterial dissection with patent true lumen and thrombosed false lumen.

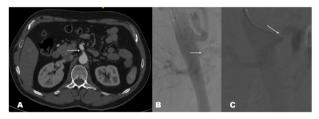

Fig. 2 (A) Computed tomography angiography showing a stenosed superior mesenteric artery with distal perfusion. There is no embolus nor atherosclerotic changes surrounding the lesion. (B) Nonselective angiography showing isolated superior mesenteric artery dissection (ISMAD). (C) Selective angiography showing ISMAD.

complicated, acute partial superior mesenteric vein thrombosis and was started on rivaroxaban 15 mg twice daily, which failed to improve his symptoms after three weeks.

At our clinic, review of the CT scans was not convincing because only 5-mm cuts were provided. A new thin-slice triple phase CT angiography (CTA) showed instead a very focal, severely stenotic SMA, 6 mm from its origin, with no evidence of atherosclerotic disease before or after, compatible with a very localized isolated dissection (Fig. 2A). There was no thrombosis in the arterial nor venous mesenteric system. Due to the persistence of symptoms, which prompted the vascular consult, the patient was consented and prepared for angiography and possible stenting.

Through a left brachial approach, aorto-mesenteric angiogram with anteroposterior and lateral views confirmed the presence of a very focal flap protruding into the SMA

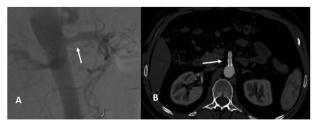

Fig. 3 (A) Angiography post-stenting showing patent superior mesenteric artery (SMA). (B) computed tomography angiography 6 months post repair. The SMA is patent, but there is evidence of minimal intimal hyperplasia.

origin and compatible with dissection. The pig tail was then exchanged to a 6 French (Fr) Envoy guiding catheter (Cordis, Miami Lakes, FL, USA). Coaxial 4 Fr vertebral and 0.035 hydrophilic guide wires helped in crossing the narrowing; distal SMA angiography was done (Figs. 2B and 2C). The system was exchanged to a 0.014 BMW wire (Abbott, Abbot Park, IL, USA), over which stenting was done using a  $6.5 \times 18$ -mm Herculink stent (Abbott, Abbot Park, IL, USA). Excellent angiographic results were obtained (Fig. 3A) with brisk, non-obstructed flow into the distal SMA. Heparin was administered during the procedure, keeping the activated clotting time at >250.

The patient was discharged home the next day on dual antiplatelet therapy for one year, followed by 75 mg clopidogrel. Symptoms resolved completely over the next few days post procedure.

During the two years of follow-up, the patient had no complaints. A CT of the abdomen 6 months postangioplasty showed patent stent with a thin line of intimal hyperplasia and reduction in the collateral network of the pancreaticoduodenal arcade (Fig. 3B). Since then, we followed-up the patient at 6-month intervals with arterial duplex scans. Although the stent remains patent, there is evidence of early, in-stent stenosis documented with increased velocities on the duplex scans. The distal SMA, however, continues to have normal flow and velocity waveform (Fig. 4), and the patient continues to be followed-up.

### Etiology

ISMAD is a rare arterial pathology that has been under investigation since 1947.<sup>3</sup> It is more common among males (88%) in their fifth decade of life.<sup>6</sup> Its etiology appears to be multifactorial, consisting of anatomic, genetic, and systemic components.

#### Systemic

The concurrence of ISMAD with other isolated arterial dissections and aneurysms, such as celiac and renal arteries,<sup>7–9</sup> hints for a systemic component. Certain vascular

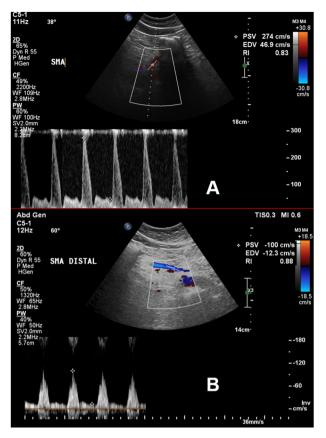

Fig. 4 (A) Duplex ultrasound 2 years post repair. There is increased velocity in the proximal superior mesenteric artery (SMA), indicating stent stenosis. (B) Duplex ultrasound 2 years post repair. The velocity is normal in the distal SMA, indicating patency and normal perfusion.

diseases have already been linked to ISMAD, such as fibromuscular dysplasia, medial degeneration, and atherosclerosis.<sup>10)</sup> There is also an increased risk of ISMAD with neoplasms, such as colon and gastric cancers,<sup>11–13)</sup> which can be explained by the systemic neoplastic inflammation as well as the anatomic disturbance via mass effect.

#### Anatomic

The SMA's anatomy is an etiologic factor as well; certain variants increase its susceptibility to shear stress and therefore dissection. Shear stress develops as the SMA loses its mechanical support from the pancreas and bends freely within the mesenteric root.<sup>14</sup>) The convexity of SMA after bending causes shear stress to push against the anterior wall, which happens to be the most common site of ISMAD.<sup>15</sup>) Furthermore, it has been shown that as the angle between the aorta and the SMA's convex curvature approaches 90°, shear stress and, by extension, ISMAD incidence, increases.<sup>16,17</sup>) The involvement of SMA's anatomy in ISMAD is supported by Kim's computational simulation of blood flow. It illustrates accelerated hemodynamic flow at the transition site of SMA, which

causes abnormal mechanical stress on the anterior wall and precipitate dissection.<sup>18)</sup> It is noteworthy that in the case reported herein, the very first segment of the SMA is involved, whereby the ISMAD usually spares the first 1.5-3 cm.<sup>15)</sup>

#### Genetic

The third causative agent in ISMAD is the genetic component, which has long been hypothesized because most cases reported have been from East Asia.<sup>6</sup>) A recent case reported from China has strengthened this hypothesis, where a familial case of ISMAD was diagnosed and linked to a chromosomal locus of 5q13-14.<sup>19</sup>)

Our patient reported having neither personal nor family history that was relevant to the above predisposing factors, except for the blunt trauma sustained few days prior, before which he had no abdominal symptoms.

## **Clinical Presentation**

ISMAD's clinical presentation is varied and elusive. Up to 33% of patients with ISMAD are asymptomatic and found incidentally.<sup>9)</sup> Symptomatic patients often present with abdominal pain localized to the epigastrium, left hypochondrium, or umbilical region.<sup>20,21)</sup> The abdominal pain can either be acute or chronically postprandial.<sup>20,22)</sup> It can also be associated with nausea, vomiting, hematochezia, diarrhea, or back pain.<sup>6)</sup> These nonspecific symptoms often delay the diagnosis of ISMAD, as in our patient, which puts patients at risk of several life-threatening complications. These include acute mesenteric ischemia, SMA aneurysm, hemorrhagic shock, peritonitis, and associated celiac artery compression syndrome.<sup>6,23–25)</sup> Nevertheless, the mortality rate of ISMAD is at most 0.69%.<sup>6)</sup>

## Diagnosis

Diagnosis of ISMAD is as evasive as its clinical presentation. While angiography is the gold standard for diagnosing arterial pathologies, ultrasonography (US) and CT are used initially. US findings that suggest ISMAD are SMA dilation with luminal narrowing and presence of an intimal flap.<sup>26</sup> Although these findings can be missed,<sup>22</sup> a cohort study done by Bao et al. showed that color Doppler US is 95% sensitive, albeit the study included 19 patients only.<sup>27</sup> CT, on the other hand, shows an extended list of findings: SMA dilation, intimal flap, intramural hematoma, false lumen thrombosis, increased fat attenuation around the SMA, and mesenteric hematoma.<sup>28</sup> Furthermore, an added advantage of CT over US is the ability to classify ISMAD, which has the potential to drive the treatment of choice.

Table 1	Sakamoto, Zerbib, and Li classifications of isolated
	superior mesenteric artery dissection

		Classification systems			
Types	Sakamoto	Zerbib	Li*		
I	Patent false lumen with re-entry site				
П	Patent false lumen without re-entry site				
111	Thrombosed	false lumen with ulcer-li	ke projection		
IV	Thrombosed fa	alse lumen without ulcer	-like projection		
V	А	neurysmal dissection,	Dissecting		
		distal SMA stenosis	aneurysm		
VIa	Т	otal SMA thrombosis			
VI b		Partial SMA			
		thrombosis			

\*Check **Table 2** for Li subtypes.

SMA: superior mesenteric artery

 Table 2
 Subtypes of types II, III, & IV in Li's classification system of isolated superior mesenteric artery dissection

Subtype	
а	Patent true lumen
b	Stenosed true lumen
С	Occluded true lumen

## **Classification of ISMAD**

There are five main classification systems used in ISMAD, all of which depend on imaging findings. The earliest classification system is Sakamoto's, which classifies ISMAD into four: type I has a patent false lumen with re-entry site; type II has a patent false lumen with ulcer-like projection (ULP); and type IV has a thrombosed false lumen with ulcer-like projection and added type V, which has aneurysmal dissection and distal SMA stenosis, and type VIa and VIb, which have total and partial SMA thrombosis, respectively (**Tables 1** and **2**).<sup>30</sup>

A simpler classification system is Yun's (**Table 3**). It categorizes ISMAD into three: false lumen with re-entry site (I); false lumen with no re-entry site that is either patent (IIa) or thrombosed (IIb); and occluded SMA (III).<sup>31</sup>) However, Yun's classification does not correlate with symptomatology; instead, it positively correlates with the dissection length.<sup>31</sup>

Yun's system can be combined with Luan's, which classifies ISMAD based on its location rather than morphology (**Table 4**). Luan's classification system categorizes ISMAD into four types: at the curved part and extending proximally (A), limited to the curved part (B), and at the curved part and extending distally (C), with possible involvement of the ileocolic or distal ileal artery (D).<sup>32)</sup> Type B was the least symptomatic in Luan's report whereas type

#### Table 3 Yun's classification system of isolated superior mesenteric artery dissection

9
erior

SMA: superior mesenteric artery

D was the most.

The fifth classification system is Li's (**Table 1**).<sup>33)</sup> It adapts Sakamoto's four types and subcategorizes types II, III, and IV into a, b, and c: patent true lumen, stenosed true lumen, and occluded true lumen, respectively (**Table 2**). It also adds type V (dissecting aneurysm), as in Zerbib's modification. Hence, Li's classification system is the most extensive and useful thus far, albeit it does not include all the findings found in the literature.

In the case of our patient, the ISMAD had a thrombosed false lumen without an ULP and a stenosed true lumen. Therefore, according to Li's classification, our index case would be categorized into type IVb. Yet the involvement of the SMA origin in blunt trauma tempts us to wonder whether a new subclass or category is required (**Fig. 5**).

## Treatment

The purpose of classifying ISMAD is to guide its management, which continues to be a controversial topic due to the lack of evidence-based guidelines. Surgical revascularization, despite being a definitive treatment, is often used as a last resort or in cases where intestinal ischemia is suspected.<sup>34,35</sup> Conservative management and endovascular approach are often used instead.

Conservative treatment is the first-line option in up to 87% of cases, with a success rate reaching up to 97%.<sup>36,37</sup> It primarily includes pain management, bowel rest, intravenous fluid administration, and hypertension control, with a length of stay reaching two weeks.<sup>6,38</sup> Antiplatelets and anticoagulants are occasionally added to the regimen as well,<sup>39,40</sup> although their therapeutic benefit is yet to be established. In their case series that included 25 patients, Liu et al. reported a beneficial effect of anticoagulants

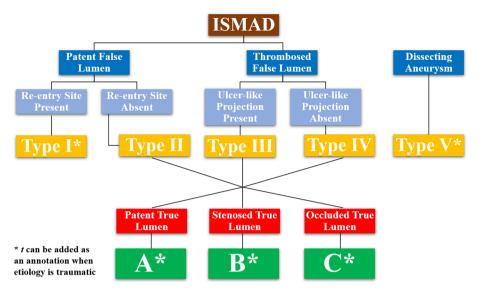

**Fig. 5** Li's classification system of isolated superior mesenteric artery dissection with a proposed addition of subclass *t* to indicate traumatic etiology.

(70% vs. 17%),<sup>41)</sup> whereas several studies with stronger evidence demonstrated their inefficacy.<sup>31,36,42)</sup>

Endovascular repair, such as stent placement and false lumen coiling,<sup>37,43</sup>) is an available treatment for ISMAD. The candidacy for endovascular treatment is still unclear. Failure of conservative treatment, which can reach up to 16%, is the most common reason for escalating to endovascular repair.44) Other advocated indications are pseudoaneurysms larger than 2 cm, aneurysmal changes, and significant stenosis of the true lumen.<sup>33,45)</sup> Luminal stenosis, however, has been shown to respond to expectant management, and is therefore not adopted as an endovascular indication by most practitioners.46-48) This comes in line with the latest published guidelines of the European Society for Vascular Surgery, which, because of the lack of high-quality unequivocal studies in support of early interventions, are still recommending conservative approach initially, with anticoagulation added for symptomatic patients and endovascular interventions for persistent or worsening symptoms.49)

Nevertheless, stenting has been shown recently to have a 99% patency rate and 95.8% event-free survival rate after five years, which is better than that of conservative management (event-free survival rate at three years is 62.5%),<sup>50)</sup> in addition to an 88.3% complete remodeling of the vessel after stenting. Hence, are we watching a paradigm shift in the management in favor of routine invasive therapy?

Our index patient failed conservative treatment, including anticoagulation, since his pain persisted for more than two weeks. Thus, we decided to proceed with endovascular stenting, especially that the lesion was very focal; getting into the distal true lumen was simple, and no bridges were burnt, keeping the option of surgical intervention open in the future if need be.

Despite the high success rate, endovascular intervention carries its own complications. These include restenosis and early thrombosis, failure to stent an expanded dissection, deploying the stent across an aneurysmal false lumen, and occluding arteries that branch off the false lumen, which puts the intestines at risk of necrotic ischemia.<sup>51–53)</sup>

#### Conclusion

ISMAD incidence is expected to increase with advancing imaging technology and utilization. Its symptoms are shared with other abdominal pathologies and should be considered in an acute or chronic setting, particularly with a history of blunt trauma. A dedicated CT of the abdomen is the diagnostic tool of choice, as it can rule out other etiologies and allow classification, to which a traumatic type may be added. Optimal management remains controversial given the lack of high-quality studies, but a conservative approach is applied initially, in which asymptomatic ISMAD is treated with antihypertensive and antiplatelet therapies, while anticoagulants are added for symptomatic cases. For patients with persistent symptoms or worsening aneurysm, an endovascular intervention is advised, keeping surgical revascularization as a last resort. Recently however, there has been a tendency to intervene earlier on symptomatic patients with excellent durable outcomes.

#### Acknowledgments

We would like to thank Ms. Razan Badran for assisting in the synthesis of this article's figures.

## **Disclosure Statement**

All authors have no conflict of interest to declare.

## **Author Contributions**

Data collection: RNE, HD, FH Writing: RNE, HD, FH Critical review and revision: all authors Final approval of the article: all authors Accountability for all aspects of the work: all authors

## References

- 1) Erbel R, Aboyans V, Boileau C, et al. 2014 ESC Guidelines on the diagnosis and treatment of aortic diseases: document covering acute and chronic aortic diseases of the thoracic and abdominal aorta of the adult. The Task Force for the Diagnosis and Treatment of Aortic Diseases of the European Society of Cardiology (ESC). Eur Heart J 2014; 35: 2873-926.
- Patel T, Kuladhipati I, Shah S. Successful percutaneous endovascular management of acute post-traumatic superior mesenteric artery dissection using a transradial approach. J Invasive Cardiol 2010; 22: E61-4.
- 3) Bauersfeld SR. Dissecting aneurysm of the aorta; a presentation of 15 cases and a review of the recent literature. Ann Intern Med 1947; **26**: 873-89.
- 4) Vaidya S, Dighe M. Spontaneous celiac artery dissection and its management. J Radiol Case Rep 2010; 4: 30-3.
- 5) Ullrich LA, Streiff W, Mariner DR, et al. Non-operative management of isolated spontaneous superior mesenteric artery dissection. J Surg Case Rep 2018; 2018: rjy274.
- 6) Kimura Y, Kato T, Inoko M. Outcomes of treatment strategies for isolated spontaneous dissection of the superior mesenteric artery: a systematic review. Ann Vasc Surg 2018; 47: 284-90.
- 7) Aydin S, Ergun E, Fatihoglu E, et al. Spontaneous isolated celiac artery and superior mesenteric artery dissections: a rare case. Pol J Radiol 2015; 80: 470-2.
- 8) Bonardelli S, Battaglia G, Zanotti C, et al. Sequential multiple visceral arteries dissections without aortic involvement. Ann Vasc Surg 2013; 27: 497.e9-13.
- 9) DeCarlo C, Ganguli S, Borges JC, et al. Presentation, treatment, and outcomes in patients with spontaneous isolated celiac and superior mesenteric artery dissection. Vasc Med 2017; 22: 505-11.
- Yasuhara H, Shigematsu H, Muto T. Self-limited spontaneous dissection of the main trunk of the superior mesenteric artery. J Vasc Surg 1998; 27: 776-9.
- 11) Nakamura K, Nozue M, Sakakibara Y, et al. Natural history of a spontaneous dissecting aneurysm of the proximal superior mesenteric artery: report of a case. Surg Today 1997; 27: 272-4.
- 12) Salt Ö, Sayhan MB, Duyar E. Isolated superior mesenteric artery dissection in the emergency department: a rare cause of abdominal pain. Am J Emerg Med 2018; 36: 2341.e1-2.
- 13) Cheng M, Lee KY, Kwok PC. Endovascular management of

isolated spontaneous superior mesenteric artery dissecting aneurysm. EJVES Short Reports 2019; 44: 33-7.

- 14) Solis MM, Ranval TJ, McFarland DR, et al. Surgical treatment of superior mesenteric artery dissecting aneurysm and simultaneous celiac artery compression. Ann Vasc Surg 1993; 7: 457-62.
- 15) Min ZG, Shan HR, Xu L, et al. Spontaneous isolated dissection and atherosclerotic plaques of superior mesenteric artery: the vastly different occurrence site suggests the opposite haemodynamic aetiology. Br J Radiol 2017; 90: 20170178.
- Wu Z, Yi J, Xu H, et al. The significance of the angle between superior mesenteric artery and aorta in spontaneous isolated superior mesenteric artery dissection. Ann Vasc Surg 2017; 45: 117-26.
- 17) Dou L, Tang H, Zheng P, et al. Isolated superior mesenteric artery dissection: CTA features and clinical relevance. Abdom Radiol (NY) 2019; [Epub ahead of print].
- Kim YW. Current understandings of spontaneous isolated superior mesenteric artery dissection. Vasc Spec Int 2016; 32: 37-43.
- 19) Jia Z, Zhang X, Wang W, et al. Spontaneous isolated superior mesenteric artery dissection: genetic heterogeneity of chromosome locus 5q13-14 in 2 male familial cases. Ann Vasc Surg 2015; **29**: 1019.e1-5.
- 20) Daoud H, Abugroun A, Subahi A, et al. Isolated superior mesenteric artery dissection: a case report and literature review. Gastroenterology Res 2018; 11: 374-8.
- 21) Watring NJ, Smith CM, Stokes GK, et al. Spontaneous superior mesenteric artery (SMA) dissection: an unusual cause of abdominal pain. J Emerg Med 2010; **39**: 576-8.
- 22) Lalitha P, Reddy B. Isolated superior mesenteric artery dissection. Indian J Radiol Imaging 2010; 20: 132-4.
- 23) Gouëffic Y, Costargent A, Dupas B, et al. Superior mesenteric artery dissection: case report. J Vasc Surg 2002; 35: 1003-5.
- 24) Vignati PV, Welch JP, Ellison L, et al. Acute mesenteric ischemia caused by isolated superior mesenteric artery dissection. J Vasc Surg 1992; 16: 109-12.
- 25) Tsuchida T, Komiyama A, Saruya S, et al. Isolated superior mesenteric artery dissection and median arcuate ligament syndrome. J Gen Fam Med 2019; 20: 74-6.
- 26) Kato J, Sugihara T, Koda M, et al. Ultrasonographic findings in isolated superior mesenteric artery dissection. J Med Ultrason 2010; 37: 147-8.
- 27) Bao S, Wang T, Jin X, et al. Diagnostic value of color Doppler sonography for spontaneous isolated superior mesenteric artery dissection. Exp Ther Med 2019; 17: 3489-94.
- 28) Suzuki S, Furui S, Kohtake H, et al. Isolated dissection of the superior mesenteric artery. Abdom Imaging 2004; **29**: 153-7.
- 29) Sakamoto I, Ogawa Y, Sueyoshi E, et al. Imaging appearances and management of isolated spontaneous dissection of the superior mesenteric artery. Eur J Radiol 2007; 64: 103-10.
- 30) Zerbib P, Perot C, Lambert M, et al. Management of isolated spontaneous dissection of superior mesenteric artery. Langenbecks Arch Surg 2010; 395: 437-43.
- 31) Yun WS, Kim YW, Park KB, et al. Clinical and angiographic follow-up of spontaneous isolated superior mesenteric artery dissection. Eur J Vasc Endovasc Surg 2009; 37: 572-7.
- 32) Luan JY, Li X. Computed tomography imaging features and classification of isolated dissection of the superior mesenteric

artery. Eur J Vasc Endovasc Surg 2013; 46: 232-5.

- 33) Li D, He Y-y, Alkalei AM, et al. Management strategy for spontaneous isolated dissection of the superior mesenteric artery based on morphologic classification. J Vasc Surg 2014; 59: 165-72.
- 34) Tanaka Y, Tada H, Takeda Y, et al. Spontaneous isolated superior mesenteric artery dissection requiring emergent surgery. Intern Med 2018; 57: 2681-4.
- 35) Yu Z, Kondo N, Chiyoya M, et al. Selection and determination of treatment for the spontaneous isolated dissection of the superior mesenteric artery. Ann Vasc Dis 2018; 11: 101-5.
- 36) Zhu Y, Peng Y, Xu M, et al. Treatment strategies and outcomes of symptomatic spontaneous isolated superior mesenteric artery dissection: a systematic review and metaanalysis. J Endovasc Ther 2018; 25: 640-8.
- 37) Ullah W, Mukhtar M, Abdullah HM, et al. Diagnosis and management of isolated superior mesenteric artery dissection: a systematic review and meta-analysis. Korean Circ J 2019; 49: 400-18.
- 38) Mizuno A, Iguchi H, Sawada Y, et al. Real clinical management of patients with isolated superior mesenteric artery dissection in Japan. J Cardiol 2018; 71: 155-8.
- 39) Asif S, Qureini A, Bennett J. A rare case of spontaneous isolated dissection of the superior mesenteric artery. Cureus 2019; 11: e4725.
- 40) Xu Y, Wu J, Gao X, et al. Management strategy based on disease stages for patients with symptomatic isolated mesenteric artery dissection. Ann Vasc Surg 2019; [Epub ahead of print].
- 41) Liu Q, Li TJ, Zeng R, et al. Effect of adequate anticoagulantion therapy on the outcome of spontaneous isolated dissection of superior mesenteric artery. Zhongguo Yi Xue Ke Xue Yuan Xue Bao 2018; 40: 21-5.
- 42) Ahn S, Mo H, Han A, et al. The use of antithrombotics is not beneficial for conservative management of spontaneous isolated dissection of the superior mesenteric artery: a metaanalysis. Ann Vasc Surg 2019; 60: 415-423.e4.
- 43) Patelis N, Doukas P, Dodos I, et al. Endovascular repair of a

complex isolated dissecting aneurysm of the superior mesenteric artery. EJVES Short Reports 2019; 44: 5-8.

- 44) Karaolanis G, Antonopoulos C, Tsilimigras DI, et al. Spontaneous isolated superior mesenteric artery dissection: systematic review and meta-analysis. Vascular 2019; 27: 324-37.
- 45) Jia Z, Tu J, Jiang G. The classification and management strategy of spontaneous isolated superior mesenteric artery dissection. Korean Circ J 2017; 47: 425-31.
- 46) Kim HK, Jung HK, Cho J, et al. Clinical and radiologic course of symptomatic spontaneous isolated dissection of the superior mesenteric artery treated with conservative management. J Vasc Surg 2014; 59: 465-72.
- 47) Cho BS, Lee MS, Lee MK, et al. Treatment guidelines for isolated dissection of the superior mesenteric artery based on follow-up CT findings. Eur J Vasc Endovasc Surg 2011; 41: 780-5.
- 48) Ahn HY, Cho BS, Mun YS, et al. Treatment results for spontaneous isolated superior mesenteric artery dissection according to our previous guidelines and collective literature review. Ann Vasc Surg 2014; 28: 1595-601.
- 49) Björck M, Koelemay M, Acosta S, et al. Management of the diseases of mesenteric arteries and veins: clinical practice guidelines of the European Society of Vascular Surgery (ESVS). Eur J Vasc Endovasc Surg 2017; 53: 460-510.
- 50) Qiu C, He Y, Li D, et al. Mid-term results of endovascular treatment for spontaneous isolated dissection of the superior mesenteric artery. Eur J Vasc Endovasc Surg 2019; 58: 88-95.
- 51) Li Z, Ding H, Shan Z, et al. Initial and middle-term outcome of treatment for spontaneous isolated dissection of superior mesenteric artery. Medicine (Baltimore) 2015; 94: e2058.
- 52) Chang CF, Lai HC, Yao HY, et al. True lumen stenting for a spontaneously dissected superior mesenteric artery may compromise major intestinal branches and aggravate bowel ischemia. Vasc Endovascular Surg 2014; 48: 83-5.
- 53) Dong Z, Ning J, Fu W, et al. Failures and lessons in the endovascular treatment of symptomatic isolated dissection of the superior mesenteric artery. Ann Vasc Surg 2016; 31: 152-62.